

## Gastric and enteric anisakiasis successfully treated with Gastrografin therapy: A case report

Hiroki Fujikawa, Toshio Kuwai, Toshiki Yamaguchi, Ryoichi Miura, Yuki Sumida, Takeshi Takasago, Yuki Miyasako, Tomoyuki Nishimura, Sumio Iio, Hiroki Imagawa, Atsushi Yamaguchi, Hirotaka Kouno, Hiroshi Kohno

Hiroki Fujikawa, Toshio Kuwai, Toshiki Yamaguchi, Ryoichi Miura, Yuki Sumida, Takeshi Takasago, Yuki Miyasako, Tomoyuki Nishimura, Sumio Iio, Hiroki Imagawa, Atsushi Yamaguchi, Hirotaka Kouno, Hiroshi Kohno, Department of Gastroenterology, National Hospital Organization, Kure Medical Center and Chugoku Cancer Center, Kure 737-0023, Japan

ORCID number: Hiroki Fujikawa (0000-0002-4297-9881); Toshio Kuwai (0000-0001-9956-1358); Toshiki Yamaguchi (0000-0002-6984-1639); Ryoichi Miura (0000-0002-3643-7293); Yuki Sumida (0000-0003-2204-2319); Takeshi Takasago (0000-0003-1585-8555); Yuki Miyasako (0000-0002-4940-5549); Tomoyuki Nishimura (0000-0003-3531-1944); Sumio Iio (0000-0002-7853-4761); Hiroki Imagawa (0000-0003-0623-6594); Atsushi Yamaguchi (0000-0002-4573-5241); Hirotaka Kouno (0000-0003-0041-2462); Hiroshi Kohno (0000-0002-6292-9996).

**Author contributions:** Kuwai T assessed the patients; Fujikawa H and Yamaguchi T wrote the manuscript; Nishimura T and Iio S assisted in performing the diagnostic tests; Miura R, Sumida Y, Takasago T, and Miyasako Y interpreted the data; Imagawa H, Yamaguchi A, Kouno H, and Kohno H critically reviewed the manuscript.

**Informed consent statement:** Informed consent was obtained from the patient.

**Conflict-of-interest statement:** None.

**CARE Checklist (2013) statement:** The authors have read the CARE Checklist (2013), and the manuscript was prepared and revised according to the CARE Checklist (2013).

**Open-Access:** This article is an open-access article which was selected by an in-house editor and fully peer-reviewed by external reviewers. It is distributed in accordance with the Creative Commons Attribution Non Commercial (CC BY-NC 4.0) license, which permits others to distribute, remix, adapt, build upon this work non-commercially, and license their derivative works on different terms, provided the original work is properly cited and the use is non-commercial. See: <http://creativecommons.org/licenses/by-nc/4.0/>

Manuscript source: Unsolicited manuscript

Correspondence to: Toshio Kuwai, MD, PhD, Chief Doctor, Department of Gastroenterology, National Hospital Organization Kure Medical Center and Chugoku Cancer Center, 3-1 Aoyama-cho, Kure 737-0023, Japan. [kuwait@kure-nh.go.jp](mailto:kuwait@kure-nh.go.jp)  
Telephone: +81-823-223111  
Fax: +81-823-210478

Received: July 14, 2017

Peer-review started: July 16, 2017

First decision: January 15, 2018

Revised: January 20, 2018

Accepted: March 1, 2018

Article in press: March 1, 2018

Published online: March 16, 2018

### Abstract

We report a case of a 59-year-old woman who was diagnosed with gastric and small intestinal anisakiasis, which was successfully treated with endoscopic extraction and Gastrografin therapy. She was admitted to our hospital with epigastric pain and vomiting one day after eating raw fish. She exhibited tenderness in the epigastrium without obvious rebound tenderness or guarding. Computed tomography (CT) demonstrated segmental edema of the intestinal wall with proximal dilatation and a small number of ascites. Because enteric anisakiasis was suspected based on the patient's history of recent raw fish consumption and abdominal CT, we performed gastroscopy and confirmed that nine *Anisakis* larvae were attached to the gastric mucosa. All of the *Anisakis* larvae were extracted *via* endoscopy, and the patient was diagnosed with gastric and enteric anisakiasis. Additionally, in the hospital, we performed ileography twice using Gastrografin, which led to shortened hospital stay. Based on the clinical results of this case, we suggest that Gastrografin therapy is a

safe, convenient, and useful method to extract enteric *Anisakis* larvae.

**Key words:** Enteric anisakiasis; Gastrografin; Ileus; Endoscopic extraction; *Anisakis* larvae

© **The Author(s) 2018.** Published by Baishideng Publishing Group Inc. All rights reserved.

**Core tip:** Enteric anisakiasis is difficult to diagnose due to a lack of definitive criteria, and there is currently no curative treatment. This case report describes two important clinical suggestions: (1) Abdominal computed tomography (CT) is useful for the diagnosis of enteric anisakiasis; and (2) Gastrografin administration is a safe, convenient, and useful therapy. In the case of intestinal anisakiasis, CT scan showed submucosal edema of the intestine with proximal dilatation and ascites. We performed ileography using Gastrografin to extract enteric *Anisakis* larvae after placing an ileus tube, which led to shortened hospital stay.

Fujikawa H, Kuwai T, Yamaguchi T, Miura R, Sumida Y, Takasago T, Miyasako Y, Nishimura T, Iio S, Imagawa H, Yamaguchi A, Kouno H, Kohno H. Gastric and enteric anisakiasis successfully treated with Gastrografin therapy: A case report. *World J Gastrointest Endosc* 2018; 10(3): 69-73 Available from: URL: <http://www.wjgnet.com/1948-5190/full/v10/i3/69.htm> DOI: <http://dx.doi.org/10.4253/wjge.v10.i3.69>

## INTRODUCTION

Anisakiasis is a human disease caused by the accidental ingestion of larval nematodes belonging to the Anisakidae family<sup>[1]</sup>. Anisakiasis usually occurs in the stomach, and can easily be diagnosed *via* gastroscopy and treated with endoscopic extraction. On the other hand, enteric anisakiasis is relatively rare. The clinical characteristics of enteric anisakiasis mainly consist of colicky or diffuse abdominal pain, nausea, vomiting, ascites, and peritonitis. In addition, because intestinal obstruction and ileus have been observed<sup>[2]</sup>, patients are often misdiagnosed as having acute appendicitis or terminal ileitis<sup>[1]</sup>. However, enteric anisakiasis can generally be treated with conservative therapy such as analgesic drugs, because the larvae die within approximately one week in the human body. Thus, there is currently no curative treatment for enteric anisakiasis. This case report describes a patient with gastric and enteric anisakiasis who was successfully treated with endoscopic extraction and Gastrografin therapy.

## CASE REPORT

A 59-year-old Japanese woman was suffering from epigastric pain and vomiting since the evening and was brought to our hospital. She had eaten sliced raw horse mackerel and salmon at lunch. She was conscious, her

blood pressure was 120/70 mmHg, her pulse was 75 beats/min, and her body temperature was 37.3 °C. Her medical history was significant for appendectomy. On physical examination, she exhibited tenderness in the epigastrium without obvious rebound tenderness or guarding. Her bowel sounds were slightly decreased. Laboratory examinations showed only increased C-reactive protein (19.7 mg/dL) and were otherwise unremarkable. Abdominal x-ray revealed a nonspecific gas pattern. Abdominal computed tomography (CT) demonstrated segmental edema of the intestinal wall with dilated bowel and a small number of ascites (Figure 1). Small intestinal anisakiasis was suspected based on the patient's recent raw fish consumption and abdominal CT images; therefore, we performed gastroscopy to place an ileus tube. We confirmed that nine *Anisakis* larvae were attached to the gastric mucosa and performed direct endoscopic removal of all of the *Anisakis* larvae with a biopsy forceps (Figure 2). Therefore, she was diagnosed with gastric and enteric anisakiasis and we administered Gastrografin after placing an ileus tube. Ileography, using Gastrografin, on postoperative day 4 revealed that there was no small intestinal obstruction (Figure 3), and this was followed by clinical improvement. The patient was discharged 11 d after the procedure.

## DISCUSSION

The course of this patient provides two important clinical suggestions: (1) Abdominal CT is useful for the diagnosis of enteric anisakiasis; and (2) Gastrografin administration therapy is a safe, convenient, and useful method to extract enteric *Anisakis* larvae.

First, abdominal CT is useful for the diagnosis of enteric anisakiasis. Anisakiasis commonly involves the stomach and rarely involves the intestine. According to Ishikura *et al*<sup>[3]</sup>, gastric anisakiasis accounted for 95.6% of cases, enteric anisakiasis for 4.1% of cases, and other sites for 0.3% of cases. However, as diagnosis *via* gastroscopy is relatively easy, the incidence of enteric anisakiasis is much lower due to a lack of definitive diagnosis criteria<sup>[4]</sup>. Consequently, it is considered that the true number of enteric anisakiasis cases is probably greater than has been reported<sup>[5]</sup>. For this type of infection, ultrasonography<sup>[5,6]</sup> and CT<sup>[7]</sup> have been useful for establishing a diagnosis. Intestinal anisakiasis shows marked submucosal edema of the intestine without showing complete intraluminal occlusion, ascites, or fluid collection in the distal segment of the constricted small intestine on CT<sup>[7]</sup>; these points were confirmed for this case.

Second, Gastrografin administration therapy is a safe, convenient, and useful method to extract enteric *Anisakis* larvae. In several reported cases, scattering Gastrografin over the lesion was useful for patients with gastric anisakiasis<sup>[8]</sup>; however, the effect on enteric anisakiasis is unclear. Regardless, it is known that Gastrografin therapy is effective for tapeworm

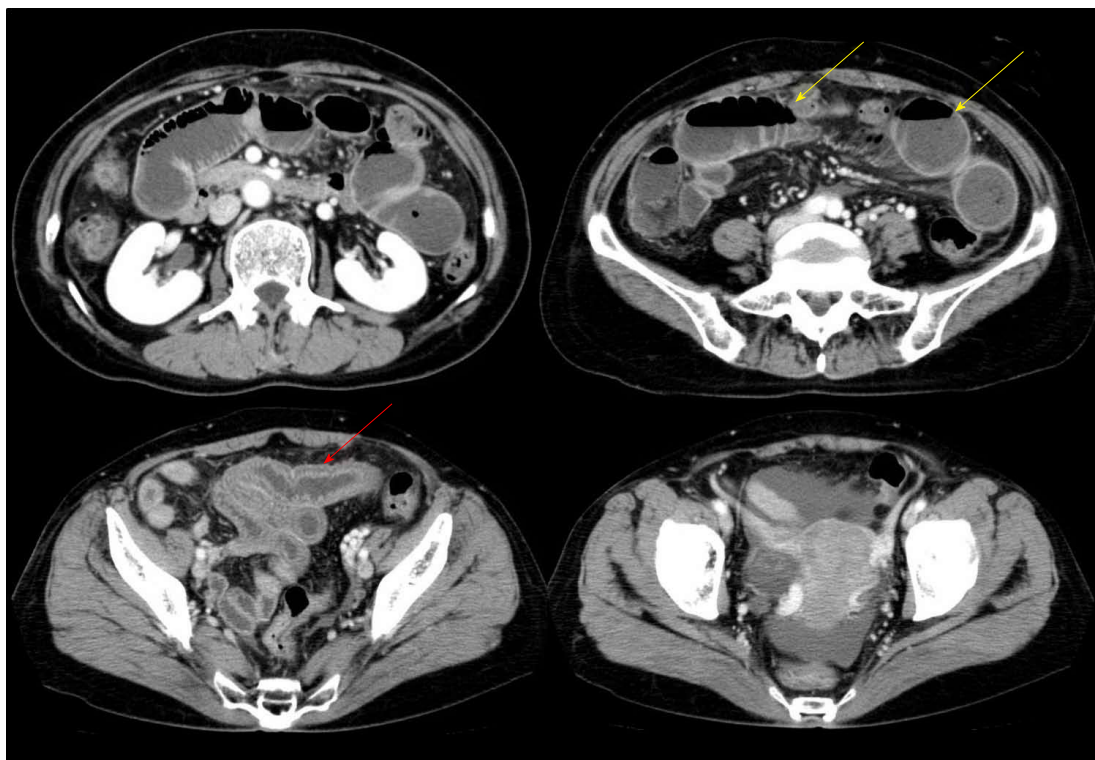

Figure 1 Abdominal computed tomography showing segmental edema of the intestinal wall (red arrow) with proximal dilatation (yellow arrow) and a small number of ascites.

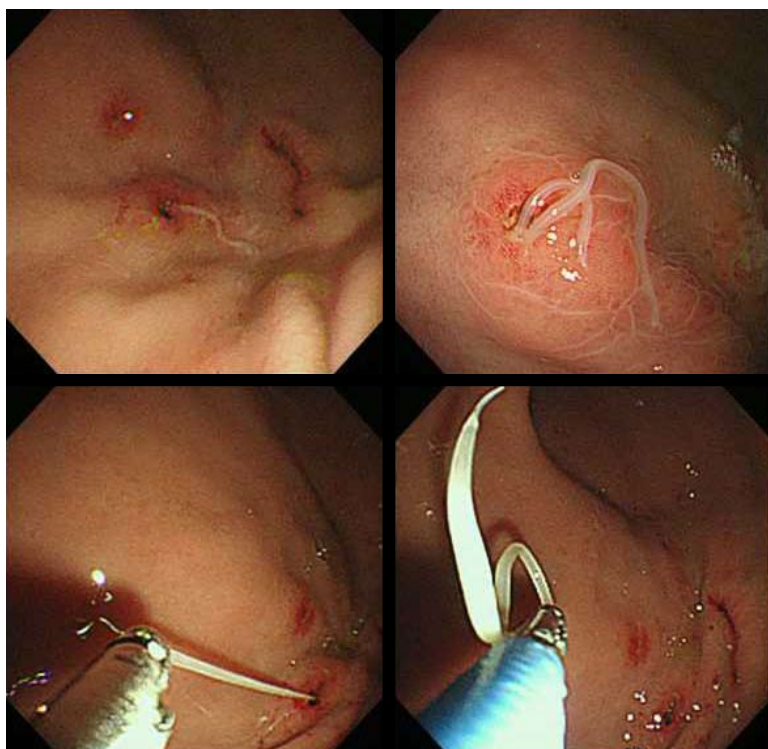

Figure 2 *Anisakis* larvae that are attached to the gastric mucosa can be removed using a biopsy forceps.

infections such as *Taenia saginata* in the intestinal tract<sup>[9]</sup>. Gastrografin is a 76% solution of diatrizoate, a water-soluble contrast medium, and a three-iodine compound. It contains 66% meglumine salt solution

and 10% sodium salt solution. It is a hypertonic solution with a specific gravity of 1.416-1.420, pH 6.0-7.7, iodine content of 370 mg/mL, and osmotic pressure of 1900 mOsm/L<sup>[10]</sup>. Because of its high osmotic pressure,



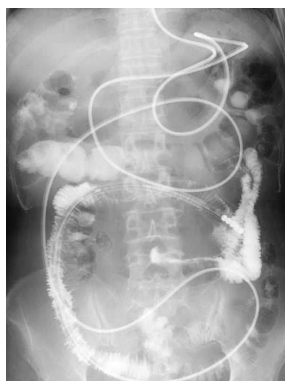

**Figure 3** Ileography using gastrografin. It did not reveal small intestine obstruction.

when Gastrografin is used for patients with upper gastrointestinal symptoms, diarrhea is often a result, and it seems that extraction of *Anisakis* larvae is the result of this purgative effect.

Since *Anisakis* larvae die over time, enteric anisakiasis is generally alleviated through conservative therapy. For example, Amano *et al.*<sup>[11]</sup> suggested that retrieving *Anisakis* larvae through endoscopic extraction using double-balloon enteroscopy *via* the anal approach is useful for treating enteric anisakiasis. However, double-balloon enteroscopy still requires a high-level of expertise and is not routinely performed. Using an antiallergic drug such as Stronger Neo-Minophagen C and steroids is useful; however, it is just one of many conservative therapies and is not a radical treatment<sup>[12,13]</sup>. Kasuya *et al.*<sup>[14]</sup> examined the killing effect of foods such as *Perilla frutescens viridis* Makino, *Zingiber officinale*, *Wasabia japonica*, *Allium sativum*, and ethanol to find the most effective form of prophylaxis, and confirmed that these foods were effective in stopping the motion of worms *in vitro*. However, these foods would need to be consumed in too high of a volume to be practical as an effective prophylaxis. Thus, of the available known treatment options, Gastrografin administration is the most convenient and useful therapy.

In conclusion, based on this case, abdominal CT is useful for the diagnosis of enteric anisakiasis, and Gastrografin administration therapy is useful for the extraction of enteric *Anisakis* larvae. Because most patients with intestinal anisakiasis cause intestinal obstruction and ileus, an ileus tube is indwelled. Our Gastrografin administration therapy is only two times of ileography using Gastrografin after placing an ileus tube, which is less in burdens on a patient. However more studies are necessary to confirm our results.

## ARTICLE HIGHLIGHTS

### Case characteristics

A 59-year-old Japanese woman who had eaten sliced raw horse mackerel and salmon at lunch presented with epigastric pain and vomiting since the evening.

### Clinical diagnosis

Tenderness in the epigastrium without obvious rebound tenderness or guarding.

### Differential diagnosis

Acute abdomen including digestive disorders and gynecological disorders, acute coronary syndromes, urinary system diseases.

### Laboratory diagnosis

All labs were within normal limits, except for increased C-reactive protein (19.7 mg/dL).

### Imaging diagnosis

Computed tomography (CT) scan demonstrated segmental edema of the intestinal wall with dilated bowel and a small number of ascites, and endoscopy revealed that nine *Anisakis* larvae were attached to the gastric mucosa.

### Treatment

Direct endoscopic removal of all of the *Anisakis* larvae in the stomach with a biopsy forceps and Gastrografin administration for enteric anisakiasis.

### Experiences and lessons

Abdominal CT is useful for the diagnosis of enteric anisakiasis and Gastrografin administration therapy is useful for the extraction of enteric *Anisakis* larvae.

## ACKNOWLEDGMENTS

The authors thank Naoko Matsumoto for assistance in collecting data and for office procedures.

## REFERENCES

- 1 **Sakanari JA**, McKerrow JH. Anisakiasis. *Clin Microbiol Rev* 1989; **2**: 278-284 [PMID: 2670191 DOI: 10.1128/CMR.2.3.278]
- 2 **Yasunaga H**, Horiguchi H, Kuwabara K, Hashimoto H, Matsuda S. Clinical features of bowel anisakiasis in Japan. *Am J Trop Med Hyg* 2010; **83**: 104-105 [PMID: 20595486 DOI: 10.4269/ajtmh.2010.09-0780]
- 3 **Ishikura H**, Kikuchi K, Nagasawa K, Ooiwa T, Takamiya H, Sato N, Sugane K. Anisakidae and anisakidosis. *Prog Clin Parasitol* 1993; **3**: 43-102 [PMID: 8420604]
- 4 **Sasaki T**, Fukumori D, Matsumoto H, Ohmori H, Yamamoto F. Small bowel obstruction caused by anisakiasis of the small intestine: report of a case. *Surg Today* 2003; **33**: 123-125 [PMID: 12616375 DOI: 10.1007/s005950300027]
- 5 **Ido K**, Yuasa H, Ide M, Kimura K, Toshimitsu K, Suzuki T. Sonographic diagnosis of small intestinal anisakiasis. *J Clin Ultrasound* 1998; **26**: 125-130 [PMID: 9502034]
- 6 **Shirahama M**, Koga T, Ishibashi H, Uchida S, Ohta Y, Shimoda Y. Intestinal anisakiasis: US in diagnosis. *Radiology* 1992; **185**: 789-793 [PMID: 1438764 DOI: 10.1148/radiology.185.3.1438764]
- 7 **Shibata E**, Ueda T, Akaike G, Saida Y. CT findings of gastric and intestinal anisakiasis. *Abdom Imaging* 2014; **39**: 257-261 [PMID: 24441579 DOI: 10.1007/s00261-014-0075-3]
- 8 **Kushigami M**, Higashi F, Sumitani M, Kunishou N, Tamaki Y, Tamaki H, Tamaki M, Tamaki H, Kawai J, Itoh H, Nishioka S. Usefulness of Gastrografin spray for endoscopic treatment of gastric anisakiasis. *Gastroenterol Endosc* 1994; **36**: 144-149 [DOI: 10.11280/gee1973b.36.144]
- 9 **Waki K**, Oi H, Takahashi S, Nakabayashi T, Kitani T. Successful treatment of *Diphyllobothrium latum* and *Taenia saginata* infection by intraduodenal "Gastrografin" injection. *Lancet* 1986; **2**: 1124-1126 [PMID: 2877274 DOI: 10.1016/S0140-6736(86)90532-5]
- 10 **Oi H**, Nakamura H, Nakabayashi T, Waki K. Method for ejecting cestodes: duodenal tube injection of gastrografin. *AJR Am J Roentgenol* 1984; **143**: 111-113 [PMID: 6610303 DOI: 10.2214/ajr.143.1.111]
- 11 **Amano M**, Fukumoto A, Yamao K, Imagawa H, Hashimoto Y, Iiboshi T, Onogawa S, Hirano N, Hanada K, Yonehara S. Successful treatment of enteric anisakiasis through endoscopic extraction using a double-balloon enteroscope. *Gastroenterol Endosc* 2013; **55**: 1643-1649 [DOI: 10.11280/gee.55.1643]

- 12 **Yamamoto K**, Kurihara T, Fukuo Y. A unique and simple treatment method for anisakiasis. *Nihon Ika Daigaku Zasshi* 2012; **8**: 179-180 [DOI: 10.1272/manms.8.179]
- 13 **Ramos L**, Alonso C, Guilarte M, Vilaseca J, Santos J, Malagelada JR. Anisakis simplex-induced small bowel obstruction after fish ingestion: preliminary evidence for response to parenteral corticosteroids. *Clin Gastroenterol Hepatol* 2005; **3**: 667-671 [PMID: 16206499 DOI: 10.1016/S1542-3565(05)00363-0]
- 14 **Kasuya S**, Goto C, Ohtomo H. Studies on prophylaxis against anisakiasis--a screening of killing effects of extracts from foods on the larvae. *Kansenshogaku Zasshi* 1988; **62**: 1152-1156 [PMID: 3148013 DOI: 10.11150/kansenshogakuzasshi1970.62.1152]

**P- Reviewer:** Bueno-Lledo J, Song HJ **S- Editor:** Cui LJ **L- Editor:** A  
**E- Editor:** Li RF





Published by **Baishideng Publishing Group Inc**  
7901 Stoneridge Drive, Suite 501, Pleasanton, CA 94588, USA  
Telephone: +1-925-223-8242  
Fax: +1-925-223-8243  
E-mail: [bpgoffice@wjgnet.com](mailto:bpgoffice@wjgnet.com)  
Help Desk: <http://www.f6publishing.com/helpdesk>  
<http://www.wjgnet.com>

