

DELAYED EXPANSION OF ATROPHIC MANDIBLE (DEAM): A CASE REPORT

A. SCARANO¹, G. MURMURA¹, G. VANTAGGIATO², D. LAURITANO³, J. SILVESTRE-RANGIL⁴, A. DI CERBO¹, F. LORUSSO¹

- ¹Department of Medical, Oral and Biotechnological Sciences and CeSi-Met, University of Chieti-Pescara, Italy ² Private Practice, Lecce, Italy
- ³ Department of Medicine and Surgery, University of Milano Bicocca, Monza, Italy
- ⁴ Stomatology & Oral Surgery, Dr. Peset University Hospital, Department of Stomatology, University of Valencia, Spain

SUMMARY

Purpose. The present case report presents the clinical results of delayed expansion of mandibles by ultrasonic surgery in case of mono edentulous.

Materials and methods. The patients with a residual alveolar ridge thickness between 2,3 and 4,1 mm in the coronal area of posterior mandible was threated. In the first stage, four linear corticotomies were carried out by ultrasonic surgical device; bone expansion was not performed. After 4 weeks, in the second stage, adequate bone expansion, without compromising cortical vascularisation, by utilising a combination of scalpel, thin chisels and threaded osteotomes was achieved and one implant was placement, after filling the gaps with a cortico bovine biomaterial.

Results. The postoperative course was uneventful and final width ridge was 6,17±0,26mm.

Conclusions. The present case report showed that mandibular ridge expansion using a delayed split-crest technique by means of ultrasonic surgery and association with biomaterial clinically lead to a good horizontal bone gain with no fractures of the buccal plate and high implant success rate.

Key words: bone regeneration, bone resorption, alveolar bone loss, piezosurgery, alveolar ridge augmentation.

Introduction

Insufficiency of bone tissue represents one of the most frequent problems in implant prosthetic rehabilitation in the posterior mandible (1-16).

Localized osseous defects can be treated with various techniques such as grafting with bone blocks or particulates in an onlay form, an inlay technique with or without Guided Bone Regeneration (17).

Bone expansion in oral surgery consists of expanding atrophic bone crests in order to secure sufficient bone width for a proper dental implant placement (18). To avoid these problems, different regenerative surgical techniques have been developed: conventional onlay/inlay grafts, interpositional sandwich osteotomies, guided bone regeneration with semipermeable membranes, piezoelectric stimulation, and alveolar distraction osteogenesis procedures (19). One of the most predictable regenerative technique to increase the amount of buccal bone is the sagittal osteotomy of the ridge (20-22). Such technique has been reported to have a very high success rate (98-100%), and to show a minimal volumetric contraction in the long-term, since the buccal bone is maintained in situ and provided with both endosteal and periosteal blood vessels, limiting secondary bone resorption. Slight separation of a maxillary ridge crest is performed as a hinge-like separation of the buccal cortex. It is more difficult to achieve the same hinge-like separation in the posterior mandible because of the compact outer cortex and external oblique line (23). A previous clinical study we described

delayed expansion of atrophic mandible technique (DEAM) can be used for alveolar ridge augmentation in the posterior mandibular region (24). It is more difficult to achieve the buccal cortex separation in the posterior mandible in case of single edentulous. Aim of the present case report was a clinical evaluation, in human, of delayed expansion of the mandible in single edentulous.

Case report

A 49-year-old woman was referred to the Department of Oral Surgery of the University of Chieti-Pescara by her dentistry for implant placement in left mandible. Intraoral examination revealed healthy mucosa and there was not any sign of infection. Her health history was negative for osteoporosis, irradiation treatment in the head and neck area, immunosuppressed or immunocompromised, treated or under treatment with intravenous amino-bisphosphonates. active periodontitis, poor oral hygiene and motivation, uncontrolled diabetes, pregnant or nursing, substance abusers. Intraoral examination revealed healthy mucosa and there was not any sign of infection. The CBCT showed a good height and insufficient width and was programmed insertion of implant to 4 x 11 mm after DEAM technique.

Prior to surgery, the patient mouth was rinsed with a chlorhexidine digluconate solution 0,2% for 2 minutes. Local anesthesia was obtained with Articaine[®] (Ubistesin 4% - Espe Dental AG Seefeld, Germany) associated with epinephrine 1:100.000. In the first stage, four linear corticotomies were carried out by ultrasonic surgical device (Surgysonic, Esacrom, Imola, Italy): a sagittal corticotomy in the coronal area between mesial and distal toot of the mandibular alveolar crest and two vertical corticotomies in the buccal wall after a supracrestal incision and elevation of a buccal mucoperiosteal flap; and finally a sagittal corticotomy, 2-3 mm above the mandibular canal. At this stage bone expansion was not performed due to the possible loss of the blood supply to the osteotomized segment owing to the full thickness mucoperiosteal flap reflection. The flap was closed with interrupted sutures (Vicryl 4.0, Ethicon FS-2; St. Stevens-Woluwe, Belgium). After 4 weeks, in the second stage, adequate bone expansion, without compromising cortical vascularisation, by utilising a scalpel as obtained. Specifically, a limited reflection of a soft tissue flap, thus maintaining the blood supply to the buccal bone, and a sequential introduction of osteotomes, with an increasing diameter, were performed (Figure 1).

Ridge width was measured at the baseline, after the first surgery, and finally after the second surgery. One submerged implants (Implacil, De Bortoli, Sao Paulo, Brasil) was inserted in the premolar area (Figure 1), after filling the gaps with a cortico-spongious porcine biomaterial (OsteoBiol Gen-Os, Tecnoss, Coazze, Italy). Implant sockets were made using an ultrasonic surgery device and final conventional drill sequence according to implant size. Implant was inserted by using a mechanical system initially, and final turns were completed with a manual wrench. Immediate stability was clinically evaluated, and all implant had insertion torque greater than 25-30 N/cm. The flaps were closed carefully with interrupted suture with Polimid 4.0 (Sweden & Martina, Italy) CBCT were taken after implant insertion to verify the correct implant position. Amoxicillin (500 mg), one capsule every 8 h for 7 days. Ibuprofen 600 mg was prescribed to be taken when needed. In this phase the patient was not allowed to wear removable dentures before implant uncovering. The postsurgical instructions included a softfood diet for 2 weeks and appropriate oral hygiene, including twice daily rinsing with a 0.2% chlorhexidine digluconate mouthwash (Parodontax, GlaxoSmithKline, Milano Italy). Clinical follow-ups were performed one month after the surgery, and after three months, when the healing screws were applied and the bone cores harvested.



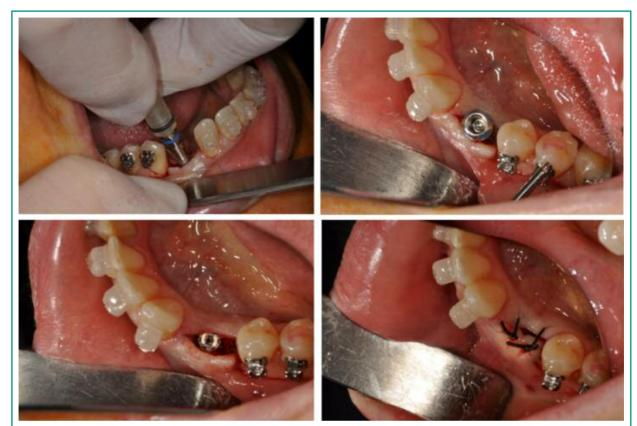

Figure 1

After 4 weeks, in the second stage. The desired crest expansion was achieved by using a combination of scalpel, thin chisels and threaded osteotomes without compromising cortical vascularisation; it was possible to see the crest widening with the osteotomes. The implants have been placed; simultaneous use of grafting material could be seen.

Results

The healing process was uneventful. No lesion to inferior alveolar nerve was recorded. No dehiscence of the suture, wound infection or total fracture of the buccal plate was observed. At implant placement, dehiscence defects or perforation (either vestibularly or apically) did not occur and implant showed good primary stability (59).

Clinically, the intercortical bony gap seemed to be filled by new formed bone (Figure 2). At re-entry, the healed augmented alveolar crest had a width of 6.17 ± 0.26 mm.

Discussion

The rehabilitation of missing teeth can be problematic in cases where bone width is reduced (25-52).

Horizontal bone augmentation is possible using 3 different procedures:

- lateral augmentation, i.e.: guided bone regeneration techniques (53), or cortical bone blocks (54, 60-65);
- 2) interpositional augmentation (split crest) (55); or
- 3) distraction osteogenesis (56).

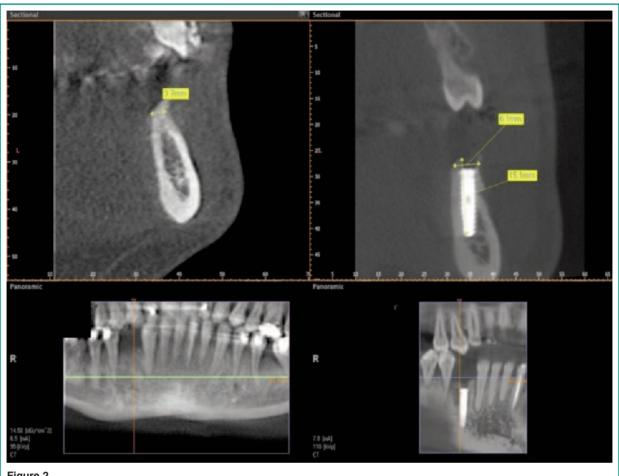

Figure 2

CT image showing alveolar width deficit in zone 44 width ridge 3.1 mm. CBCT after augmented alveolar crest had a width of 6,17±0,26mm

The alveolar crest division technique allows the predictable treatment of clinical conditions that would otherwise be impossible without implementing bone augmentation techniques. However, no definitive recommendations can be made, especially with regard to the best instruments and implant design to be used (57). Mandibular bone has, however, a higher density compared with maxillary bone, requiring a different approach in ridge splitting. The posterior mandible is the most difficult region for reconstruction and early implant placement, in cases of severe alveolar resorption speciality in case of single edentulous. The presence of mesial and distal teeth makes more difficult to achieve the buccal cortex separation. In previous clinical study we showed that ridge splitting with a basal longitudinal discharge osteotomy in addition to the vertical and longitudinal ones the elasticity of the vestibular bony flap can be increased, by minimizing any chance of bone fracture (58). This longitudinal osteotomy increases the bone resilience and eases the mobilization of the vestibular bone flap also in case the single edentulous. Indeed in this phase, there is a risk of fracture with bone resorption than conventional methods (23). These results were confirmed histologically with a recent study (58).

Narrow single edentulous ridges was successfully expanded by a DEAM technique. Obviously,



even with one case, the data presented in this study cannot be considered conclusive. However, these results help to set practice parameters that will assure a study with a large number of patients in the future.

The outcome of present case report to support the hypothesis that DEAM technique can be used for increase width ridge in case of single edentulous.

References

- 1. Rigo L, Viscioni A, Franco M, et al. Overdentures on implants placed in bone augmented with fresh frozen bone. Minerva Stomatol. 2011;60:5-14.
- 2. Carinci F, Brunelli G, Franco M, et al. A retrospective study on 287 implants installed in resorbed maxillae grafted with fresh frozen allogenous bone. Clin Implant Dent Relat Res. 2010;12:91-98.
- Viscioni A, Rigo L, Franco M, et al. Reconstruction of severely atrophic jaws using homografts and simultaneous implant placement: a retrospective study. J Oral Implantol. 2010;36:131-139.
- 4. Franco M, Rigo L, Viscione A, et al. CaPO4 blasted implants inserted into iliac crest homologue frozen grafts. The Journal of oral implantology. 2009;35:176-180.
- 5. Viscioni A, Franco M, Rigo L, et al. Implants inserted into homografts bearing fixed restorations. Int J Prosthodont. 2009;22:148-154.
- Franco M, Viscioni A, Rigo L, et al. Clinical outcome of narrow diameter implants inserted into allografts. J Appl Oral Sci. 2009;17:301-306.
- Viscioni A, Franco M, Rigo L, et al. Retrospective study of standard-diameter implants inserted into allografts. J Oral Maxillofac Surg. 2009;67:387-393.
- 8. Carinci F, Brunelli G, Zollino H, et al. Mandibles grafted with fresh-frozen bone: An evaluation of implant outcome. Implant Dentistry. 2009;18:86-95.
- 9. Carinci F, Brunelli G, Zollino I, et al. Mandibles grafted with fresh-frozen bone: an evaluation of implant outcome. Implant Dent. 2009;18:86-95.
- Franco M, Tropina E, De Santis B, et al. A 2-year follow-up study on standard length implants inserted into alveolar bone sites augmented with homografts. Stomatologija. 2008;10:127-132.
- Falisi G, Severino M, Rastelli C, et al. The effects of surgical preparation techniques and implant macrogeometry on primary stability: An in vitro study. Medicina Oral, Patologia Oral y Cirugia Bucal. 2017; 22:e201-e206.
- 12. Pocaterra A, Caruso S, Bernardi S, et al. Effectiveness of platelet-rich plasma as an adjunctive material to

bone graft: a systematic review and meta-analysis of randomized controlled clinical trials. International Journal of Oral and Maxillofacial Surgery. 2016;45:1027-1034.

- 13. Marrelli M, Pujia A, Palmieri F, et al. Innovative approach for the in vitro research on biomedical scaffolds designed and customized with CAD-CAM technology. International Journal of Immunopathology and Pharmacology. 2016;29:778-783.
- Giuca MR, Pasini M, Giuca G, et al. Investigation of periodontal status in type 1 diabetic adolescents. European journal of paediatric dentistry: official journal of European Academy of Paediatric Dentistry. 2015;16:319-323.
- 15. Giuca MR, Pasini M, Caruso S, et al. Index of orthodontic treatment need in obese adolescents. International Journal of Dentistry. 2015;2015:
- Caruso S, Sgolastra F, Gatto R. Dental pulp regeneration in paediatric dentistry: The role of stem cells. European Journal of Paediatric Dentistry. 2014;15:90-94.
- Fienitz T, Schwarz F, Ritter L, et al. Accuracy of cone beam computed tomography in assessing peri-implant bone defect regeneration: a histologically controlled study in dogs. Clin Oral Implants Res. 2012;23:882-887.
- Scipioni A, Bruschi GB, Calesini G. The edentulous ridge expansion technique: a five-year study. Int J Periodontics Restorative Dent. 1994;14:451-459.
- Barone A, Covani U. Maxillary alveolar ridge reconstruction with nonvascularized autogenous block bone: clinical results. J Oral Maxillofac Surg. 2007;65:2039-2046.
- 20. Chiapasco M, Ferrini F, Casentini P, et al. Dental implants placed in expanded narrow edentulous ridges with the Extension Crest device. A 1-3-year multicenter follow-up study. Clin Oral Implants Res. 2006;17:265-272.
- Blus C, Szmukler-Moncler S. Split-crest and immediate implant placement with ultra-sonic bone surgery: a 3-year life-table analysis with 230 treated sites. Clin Oral Implants Res. 2006;17:700-707.
- 22. Demarosi F, Leghissa GC, Sardella A, et al. Localised maxillary ridge expansion with simultaneous implant placement: a case series. Br J Oral Maxillofac Surg. 2009;47:535-540.
- 23. Basa S, Varol A, Turker N. Alternative bone expansion technique for immediate placement of implants in the edentulous posterior mandibular ridge: a clinical report. Int J Oral Maxillofac Implants. 2004;19:554-558.
- 24. Scarano A, Carinci F, Assenza B, et al. Vertical ridge augmentation of atrophic posterior mandible using an inlay technique with a xenograft without miniscrews and miniplates: case series. Clin Oral Implants Res. 2011;22:1125-1130.
- 25. Danza M, Paracchini L, Carinci F. Tridimensional finite element analysis to detect stress distribution in implants. Dental Cadmos. 2012;80:598-602.

- Danza M, Grecchi F, Zollino I, et al. Spiral implants bearing full-arch rehabilitation: Analysis of clinical outcome. Journal of Oral Implantology. 2011;37:447-455.
- 27. Danza M, Zollino I, Avantaggiato A, et al. Distance between implants has a potential impact of crestal bone resorption. Saudi Dental Journal. 2011;23:129-133.
- Carinci F, Danza M. Clinical outcome of implants inserted in piezo split alveolar ridges: A pilot study. In: eds. Perspectives on Clinical Dentistry. 2011;29-30.
- Danza M, Zollino I, Guidi R, et al. Computer planned implantology: Analysis of a case series. In: eds. Perspectives on Clinical Dentistry. 2011;287-300.
- Danza M, Carinci F. Flapless surgery and immediately loaded implants: a retrospective comparison between implantation with and without computer-assisted planned surgical stent. Stomatologija. 2010;12:35-41.
- Danza M, Quaranta A, Carinci F, et al. Biomechanical evaluation of dental implants in D1 and D4 bone by Finite Element Analysis. Minerva stomatologica. 2010; 59:305-313.
- 32. Danza M, Riccardo G, Carinci F. Bone platform switching: a retrospective study on the slope of reverse conical neck. Quintessence Int. 2010;41:35-40.
- Danza M, Fromovich O, Guidi R, et al. The clinical outcomes of 234 spiral family implants. J Contemp Dent Pract. 2009;10:E049-056.
- Calvo-Guirado JL, Ortiz-Ruiz AJ, Lopez-Mari L, et al. Immediate maxillary restoration of single-tooth implants using platform switching for crestal bone preservation: a 12-month study. Int J Oral Maxillofac Implants. 2009;24:275-281.
- Danza M, Guidi R, Carinci F. Comparison Between Implants Inserted Into Piezo Split and Unsplit Alveolar Crests. Journal of Oral and Maxillofacial Surgery. 2009;67:2460-2465.
- Danza M, Scarano A, Zollino I, et al. Evaluation of biological width around implants inserted in native alveolar crest bone. Journal of Osseointegration. 2009;1:73-76.
- Danza M, Zollino I, Guidi R, et al. A new device for impression transfer for non-parallel endosseus implants. Saudi Dental Journal. 2009; 21:79-81.
- Andreasi Bassi M, Lopez MA, Confalone L, et al. Clinical outcome of a two-piece implant system with an internal hexagonal connection: a prospective study. J Biol Regul Homeost Agents. 2016;30:7-12.
- Danza M, Guidi R, Carinci F. Spiral family implants inserted in postextraction bone sites. Implant Dent. 2009;18:270-278.
- Lucchese A, Carinci F, Saggese V, et al. Immediate loading versus traditional approach in functional implantology. European Journal of Inflammation. 2012; 10:55-58.
- 41. Traini T, Danza M, Zollino I, et al. Histomorphic-metric evaluation of an immediately loaded implant retrieved from human mandible after 2 years. Interna-

tional Journal of Immunopathology and Pharmacology. 2011;24:31-36.

- 42. Scarano A, Murmura G, Carinci F, et al. Immediately loaded small-diameter dental implants: evaluation of retention, stability and comfort for the edentulous patient. European Journal of Inflammation. 2012;10:19-23.
- Degidi M, Piattelli A, Carinci F. Clinical outcome of narrow diameter implants: a retrospective study of 510 implants. J Periodontol. 2008;79:49-54.
- 44. Degidi M, Piattelli A, Iezzi G, et al. Do longer implants improve clinical outcome in immediate loading? Int J Oral Maxillofac Surg. 2007;36:1172-1176.
- 45. Degidi M, Piattelli A, Carinci F. Immediate loaded dental implants: comparison between fixtures inserted in postextractive and healed bone sites. J Craniofac Surg. 2007;18:965-971.
- 46. Degidi M, Piattelli A, Iezzi G, et al. Retrospective study of 200 immediately loaded implants retaining 50 mandibular overdentures. Quintessence Int. 2007;38: 281-288.
- 47. Degidi M, Piattelli A, Iezzi G, et al. Immediately loaded short implants: analysis of a case series of 133 implants. Quintessence Int. 2007;38:193-201.
- 48. Degidi M, Piatelli A, Iezzi G, et al. Wide-diameter implants: Analysis of clinical outcome of 304 fixtures. Journal of Periodontology. 2007;78:52-58.
- 49. Degidi M, Piattelli A, Gehrke P, et al. Five-year outcome of 111 immediate nonfunctional single restorations. J Oral Implantol. 2006;32:277-285.
- 50. Degidi M, Piattelli A, Carinci F. Parallel screw cylinder implants: Comparative analysis between immediate loading and two-stage healing of 1005 dental implants with a 2-year follow up. Clinical Implant Dentistry and Related Research. 2006;8:151-160.
- 51. Degidi M, Piattelli A, Gehrke P, et al. Clinical outcome of 802 immediately loaded 2-stage submerged implants with a new grit-blasted and acid-etched surface: 12month follow-up. Int J Oral Maxillofac Implants. 2006;21:763-768.
- 52. Degidi M, Piattelli A, Felice P, et al. Immediate functional loading of edentulous maxilla: a 5-year retrospective study of 388 titanium implants. J Periodontol. 2005;76:1016-1024.
- 53. Buser D, Bragger U, Lang NP, et al. Regeneration and enlargement of jaw bone using guided tissue regeneration. Clin Oral Implants Res. 1990;1:22-32.
- 54. Pikos MA. Block autografts for localized ridge augmentation: Part II. The posterior mandible. Implant Dent. 2000;9:67-75.
- 55. Ferrigno N, Laureti M. Surgical advantages with ITI TE implants placement in conjunction with split crest technique. 18-month results of an ongoing prospective study. Clin Oral Implants Res. 2005;16:147-155.
- 56. Mayanagi G, Sato T, Shimauchi H, et al. Detection frequency of periodontitis-associated bacteria by polymerase chain reaction in subgingival and supragingival plaque of periodontitis and healthy subjects. Oral Mi-



crobiol Immunol. 2004;19:379-385.

- 57. Waechter J, Leite FR, Nascimento GG, et al. The split crest technique and dental implants: a systematic review and meta-analysis. Int J Oral Maxillofac Surg. 2017;46:116-128.
- 58. Scarano A, Piattelli A, Murmura G, et al. Delayed expansion of the atrophic mandible by ultrasonic surgery: a clinical and histologic case series. Int J Oral Maxillofac Implants. 2015;30:144-149.
- 59. Baj A, Lo Muzio L, Lauritano D, et al. Success of immediate versus standard loaded implants: a short literature review. Journal of biological regulators and homeostatic agents. 2016;30(2 Suppl 1):183-188.
- 60. Lauritano D, Avantaggiato A, Candotto V, et al. Effect of somatostatin on dental pulp stem cells. Journal of biological regulators and homeostatic agents. 2015;29(3 Suppl 1):54-58.
- 61. Baj A, Sollazzo V, Lauritano D, et al. Lights and shadows of bone augmentation in severe resorbed mandible in combination with implant dentistry. Journal of biological regulators and homeostatic agents. 2016;30(2 Suppl 1):177-82.
- 62. Grecchi F, Perale G, Candotto V, et al. Reconstruction of the zygomatic bone with Smartbone®: case report.

Journal of biological regulators and homeostatic agents. 2015;29(3 Suppl 1):42-7.

- 63. Lauritano D, Avantaggiato A, Candotto V, et al. Insulin activity on dental pulp stem cell differentiation: an in vitro study. Journal of biological regulators and homeostatic agents. 2015;29(3 Suppl 1):48-53.
- 64. Baj A, Trapella G, Lauritano D, Candotto V, et al. An overview on bone reconstruction of atrophic maxilla: success parameters and critical issues. Journal of biological regulators and homeostatic agents. 2016;30(2 Suppl 1):209-15.
- Tettamanti L, Bassi MA, Trapella G, et al. Applications of biomaterials for bone augmentation of jaws: clinical outcomes and in vitro studies. Oral Implantol (Rome). 2017 Apr 10;10(1):37-44. eCollection 2017 Jan-Mar.

Correspondence to: Antonio Scarano Department of Medical, Oral and Biotechnological Sciences and CeSi-Met, University of Chieti-Pescara Via dei Vestini 31 66100 Chieti, Italy Fax: +39-0871-3554099 E-mail: ascarano@unich.it