

Carney complex: Two case reports and review of literature

Shuang Li, Lian Duan, Feng-Dan Wang, Lin Lu, Zheng-Yu Jin

Shuang Li, Department of Radiology, State Key Laboratory of Cardiovascular Disease, Fuwai Hospital, National Center for Cardiovascular Diseases, Chinese Academy of Medical Sciences and Peking Union Medical College, Beijing 100037, China

Shuang Li, Feng-Dan Wang, Zheng-Yu Jin, Department of Radiology, Peking Union Medical College Hospital, Beijing 100730, China

Lian Duan, Lin Lu, Department of Endocrinology, Peking Union Medical College Hospital, Beijing 100730, China

ORCID number: Shuang Li (0000-0002-0750-5779); Lian Duan (0000-0002-4107-890X); Feng-Dan Wang (0000-0002-1647-7634); Lin Lu (0000-0002-2555-7281); Zheng-Yu Jin (0000-0001-9724-4850).

Author contributions: Duan L and Lu L designed the report; Wang FD and Jin ZY collected the patients' clinical data; Li S wrote the paper.

Informed consent statement: Consent was obtained from the patients for publication of this report and any accompanying images.

Conflict-of-interest statement: The authors declare that they have no conflicts of interest.

CARE Checklist (2016) statement: The guidelines of the CARE Checklist (2016) have been adopted.

Open-Access: This article is an open-access article which was selected by an in-house editor and fully peer-reviewed by external reviewers. It is distributed in accordance with the Creative Commons Attribution Non Commercial (CC BY-NC 4.0) license, which permits others to distribute, remix, adapt, build upon this work non-commercially, and license their derivative works on different terms, provided the original work is properly cited and the use is non-commercial. See: <http://creativecommons.org/licenses/by-nc/4.0/>

Manuscript source: Unsolicited manuscript

Corresponding author to: Feng-Dan Wang, MD, PhD, Doctor, Department of Radiology, Peking Union Medical College Hospital, No. 1, Shuaifuyuan, Beijing 100730, China. wangfengdan@pumch.cn

Telephone: +86-10-69159608

Received: August 7, 2018

Peer-review started: August 7, 2018

First decision: October 3, 2018

Revised: October 16, 2018

Accepted: October 23, 2018

Article in press: October 23, 2018

Published online: November 26, 2018

Abstract

Carney complex (CNC) is an extremely rare genetic syndrome of pigmented skin lesions, endocrine hyperfunction and myxoma. Given its diverse clinical manifestations, CNC is often misdiagnosed. Recognition of some special clinical manifestations and imaging features may help with the diagnosis. Early diagnosis of CNC would alert ongoing surveillance of tumors and complications; the prognosis of CNC may thus be improved by early treatment. Herein, we report two cases of CNC with bone lesions.

Key words: Carney complex; Osteochondromyxoma; Primary pigmented nodular adrenocortical disease; Computed tomography; Magnetic resonance imaging; Case report

© **The Author(s) 2018.** Published by Baishideng Publishing Group Inc. All rights reserved.

Core tip: Carney complex (CNC) is a very rare disease which is often misdiagnosed because of its diverse clinical characteristics. The imaging features of bone lesions in two cases have been summarized in this paper. Recognition of some special clinical manifestations and imaging features may help with the diagnosis; the prognosis of CNC may thus be improved by early treatment.

Li S, Duan L, Wang FD, Lu L, Jin ZY. Carney complex: Two

case reports and review of literature. *World J Clin Cases* 2018; 6(14): 800-806 Available from: URL: <http://www.wjgnet.com/2307-8960/full/v6/i14/800.htm> DOI: <http://dx.doi.org/10.12998/wjcc.v6.i14.800>

INTRODUCTION

Carney complex (CNC) was first described in 1985 by J Aidan Carney, and its main clinical features are spotty pigmentation, endocrine overactivity, and myxoma^[1].

The mutation of the *PRKAR1A* gene on chromosome 17q22-24 and another gene called *CNC2* on chromosome 2p16 is considered to be associated with the cause of the disease^[2,3]. The prevalence of CNC is unknown, and only about 750 patients have been reported worldwide with CNC by January 2008, based on reports from the National Institutes of Health and the Mayo Clinic (the United States), and the Hospital Cochin (France)^[4,5]. Moreover, the diagnosis is often delayed owing to its rarity and complexity. Although some non-endocrine tumors are rare, they are highly characteristic, such as cardiac myxomas and osteochondromyxomas. Herein, we report two cases of CNC with bone lesions and review the relevant literature.

CASE REPORT

Case 1

A 27-year-old female who had suffered from recurrent fractures for 17 years, visual decline for 12 years, and a gradually rounded face for 7 years was admitted to our hospital. For 17 years, she has often suffered from various fractures (involving almost every part of the body) after mild activity. Twelve years ago, she suffered ocular proptosis, widened eye distance, and decreased binocular vision. In recent years, she has slowly developed a rounded face and her weight has increased significantly. Three years ago, she developed amenorrhea, and both adrenals were found by abdominal computed tomography (CT) to have multiple nodules. Therefore, the patient underwent bilateral adrenalectomy, and primary pigmented nodular adrenocortical disease (PPNAD) was confirmed (Figure 1A). After the surgery, she regained her normal menstrual cycles. Physical examination revealed an overweight female patient with a full moon face, thin skin, multiple purple striae on both sides of the abdomen, and numerous punctate areas of black or brown pigmentation on her lips and buccal mucosa. Detailed enquiry found a family history of "facial asymmetry", as demonstrated in Figure 2.

Laboratory tests revealed an abnormal rhythm of cortisol secretion and increased urine free cortisol. Both the low-dose and high-dose dexamethasone suppression tests were not inhibited, indicating primary hypercortisolism. Serum adrenocorticotropic hormone (ACTH) level was less than 5.00 pg/mL (normal range:

5-50 pg/mL).

Skull CT examination showed that the skull and maxillofacial bones were remarkably enlarged, with both sclerotic and lytic lesions (Figure 3A and B). Head magnetic resonance imaging (MRI) revealed diffused bone lesions in the frontal, occipital, and sphenoid bones, with low to intermediate and high signal intensity on both T1-weighted (WI) and T2WI images. Some of these retained high signal intensity on fat saturated T1WI and were markedly enhanced after the injection of gadolinium (Figure 3C-F). Spine MRI demonstrated multiple flattened vertebrae, with patchy bone lesions that were of low signal intensity on T1WI, mixed signal intensity on T2WI, and high signal intensity on fat saturated T2WI, with enhancement on gadolinium enhanced T1WI (Figure 4).

Case 2

A 26-year-old male with a gradually rounded face and increased abdominal circumference for 2 years was admitted to our hospital. For 2 years, he had noticed his face becoming rounder and redder, the abdominal circumference had increased slowly, and more and more purple lines had developed on both sides of the abdominal skin. Right adrenalectomy was performed because of bilateral adrenal nodular hyperplasia and the postoperative pathology proved to be PPNAD (Figure 1B). On physical examination, the patient had a full, sanguineous moon face and scattered spots of pigmentation on his lips and buccal mucosa, which existed at birth and were similar to his father's (Figure 5).

Laboratory tests confirmed hypercortisolism because both the low-dose and high-dose dexamethasone suppression tests were not inhibited. Serum ACTH level was less than 5.00 pg/mL (normal range: 5-50 pg/mL). An enlarged frontal bone of inhomogeneous density with scattered small lytic lesions was found on skull CT (Figure 6A). The sclerotic lesion on the left part of the frontal bone was of high density on CT and low intensity on T1WI and T2WI MRI. In contrast, the lytic lesion was of low density on CT, low intensity on T1WI, and high intensity on T2WI, and was enhanced on gadolinium enhanced T1WI (Figure 6B-D).

Genetic testing was undertaken by both patients to detect the mutation of the *PRKAR1A* gene, which was negative in the first case and positive in the second case. According to the patients' clinical findings, imaging manifestations, and gene mutation, the diagnosis of CNC was made. Both patients were regularly followed after discharge, which was uneventful.

DISCUSSION

CNC is an autosomal dominant disorder, characterized by multiple endocrine tumors and skin and heart involvement. The diagnostic criteria for CNC are: (1) at least two manifestations out of spotty skin pigmentation with a typical distribution (lips, conjunctiva and inner

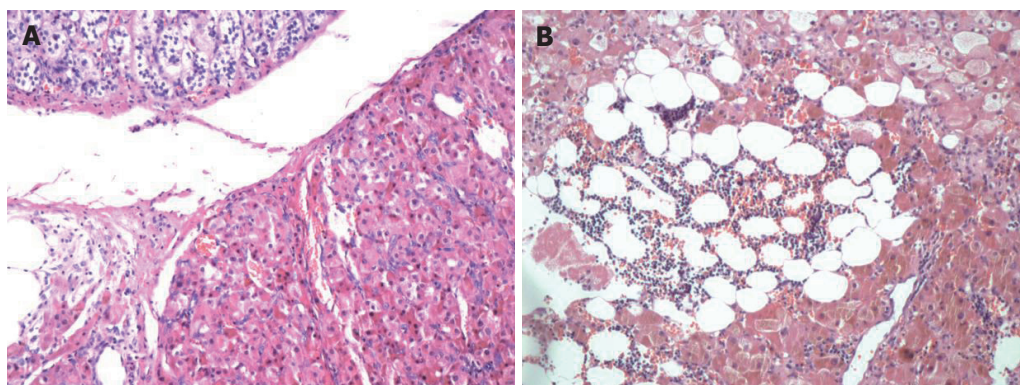

Figure 1 Histopathology (H and E staining, × 100). A: The left adrenal lesion of Patient 1 conforms to primary pigmented nodular adrenocortical disease (PPNAD); B: The right adrenal lesion of Patient 2 conforms to PPNAD with local myelolipoma like change.

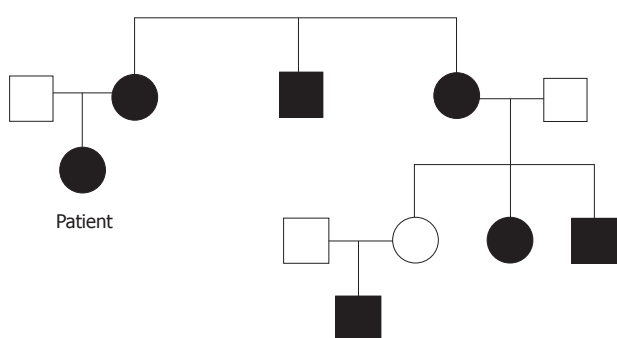

Figure 2 Pedigree chart of Patient 1. Many of the patient's family members had "facial asymmetry". Circles represent females; squares represent males. Graphics in black represent "facial asymmetry".

or outer canthi, vaginal and penile mucosa), myxoma (cutaneous and mucosal), cardiac myxoma, breast myxomatosis, PPNAD, acromegaly due to growth hormone-producing adenoma, large-cell calcifying Sertoli cell tumor, thyroid carcinoma, psammomatous melanotic schwannoma, blue nevus, breast ductal adenoma, and osteochondromyxoma; or (2) one of these manifestations plus one of the supplemental criteria (an affected first-degree relative or an inactivating mutation of the *PRKARIA* gene)^[6]. Both of the cases reported here had a positive family history, typical skin changes, and endocrine abnormalities, and one of them had *PRKARIA* gene mutation. Thus, the diagnosis of CNC was made.

These two cases are interesting because both of them had multiple bone lesions. The most common bone lesions in CNC patients are osteochondromyxoma. Osteochondromyxoma is an extremely rare kind of bone tumor, presenting within the context of 1% of CNC cases^[7], and is specific for the diagnosis. "Osteochondromyxoma" was used as a key word to search the PubMed database; only nine cases were identified after exclusion of repeated cases. All of them were CNC combined with osteochondromyxoma, three of which were in Japanese, Russian, and Italian, respectively^[8-10]; only six cases are reported in English literature^[11-13]. According to these limited reports, osteochondromyxoma usually presents as painless

masses, which are noticed for their compression effects, such as proptosis and nasal obstruction.

Our first case was a young woman whose bone lesions involved the skull and maxillofacial bones; the second case was a young man with only the frontal bone involved. Both of our cases had a mixed pattern of osteosclerotic bone lesions combined with osteolytic lesions, with Patient 1 affected more markedly. Specifically, the cranial bone lesion in the first patient showed regions with high intensity on fat saturated T1WI and T2WI, which may be the "myxoid matrix". Furthermore, the enhanced MRI scan revealed marked enhancement of osteolytic regions, for the tumor may contain rich sinusoidal blood vessels. The first patient also has spinal lesions. Golden *et al*^[14] found spinal osteochondromyxoma, presenting with increased T2WI signal intensity and enhancement on post-contrast studies^[15], which is similar to our patient. But Patient 1 also had flat vertebral bodies, presumably due to osteoporosis. It was proposed by Golden *et al*^[14] that although little was known about the appearance of osteochondromyxoma, it can be distinguished based on its unique site, symptoms, and radiographic appearance which are different from other bone lesions. Therefore, even though there was no bone biopsy in our two cases, osteochondromyxoma was highly suggested on the basis of the imaging features analysed above.

CNC has been previously called NAME (Nevi, Atrial Myxoma, Ephelides) and LAMB (Lentiginos, Atrial myXoma, Blue nevi) syndrome. However, it is different from Carney triad, which presents with gastrointestinal stromal tumours, lung chondromas, and paragangliomas. The clinical features of CNC and some similar genetic syndromes associated with lentiginos are summarized in Table 1^[16-22]. Molecular genetic studies of CNC have shown that it is linked to the regulatory subunit type I alpha of protein kinase A (*PRKARIA*) gene located on 17q22-24, referred to as *CNC1*. *CNC1* encodes PRKAR, which plays an important role in the cAMP signaling pathway^[2]. In addition, the *CNC2* gene located on 2p16 was also detected in CNC, but its role needs to be further studied^[3]. The main causes of CNC

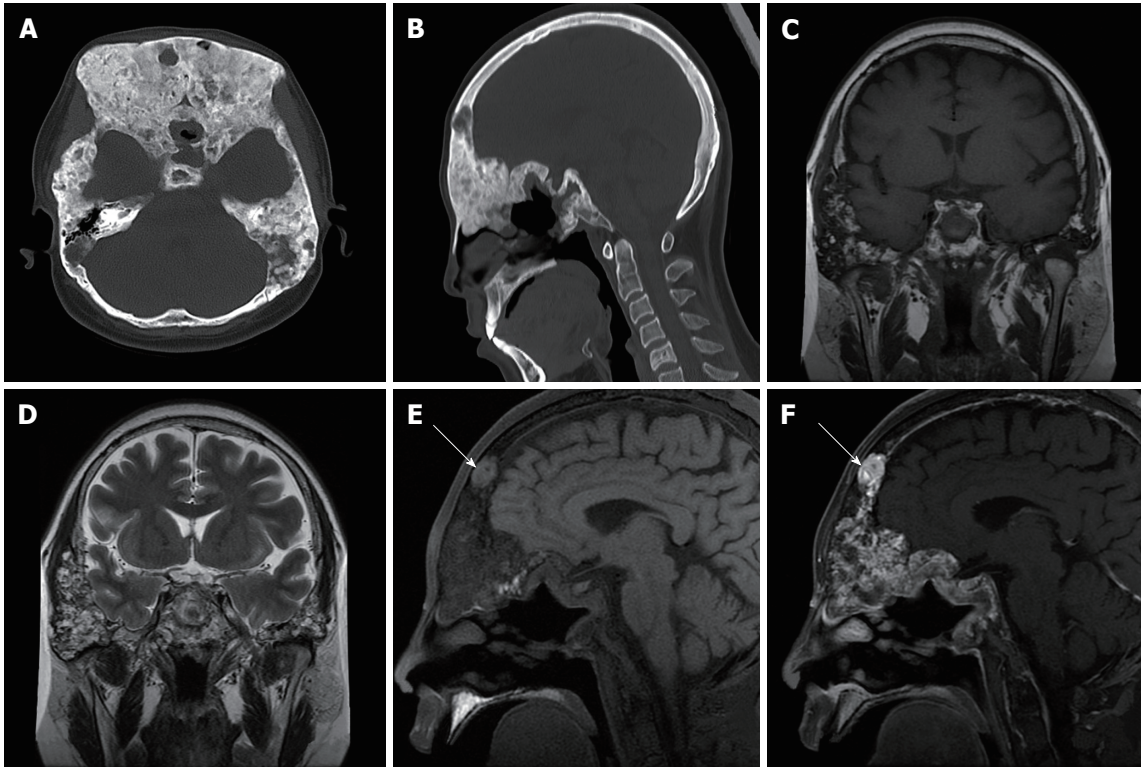

Figure 3 Computed tomography and magnetic resonance imaging images of Patient 1. A and B: Axial and sagittal skull computed tomography images showing that the skull and maxillofacial bones were remarkably enlarged with both sclerotic and lytic lesions; C-F: Coronal T1-weighted image (C) and T2-weighted image (D) showing bone lesions with heterogeneous signal intensity in the temporal and sphenoid bones; hyperintensity in the frontal bone was found on the fat saturated T1-weighted image (E, arrow), indicating mucus; the bone lesions were markedly enhanced after enhancement (F).

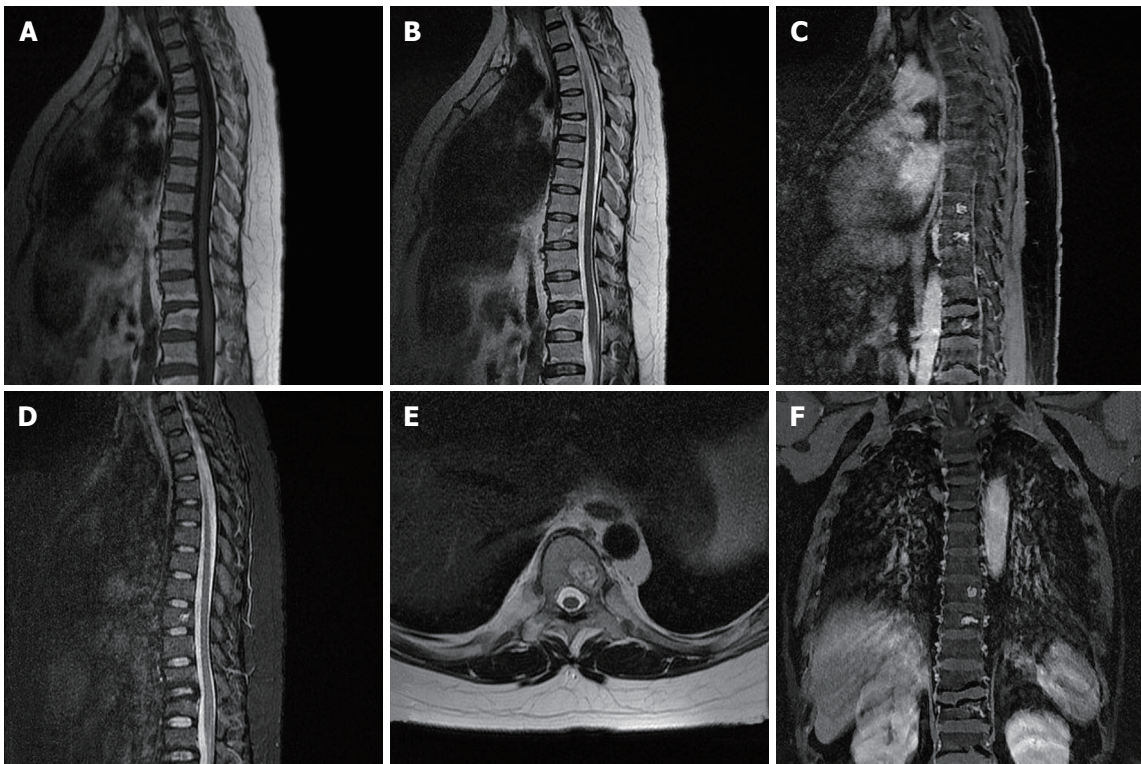

Figure 4 Spine magnetic resonance imaging of Patient 1. A-F: Patchy bone lesions that were of low signal intensity on T1WI (A), mixed signal intensity on T2WI in sagittal (B), axial (E), and coronal images (F), and high signal intensity on fat saturated T2WI (C) with enhancement on gadolinium enhanced T1WI (D).

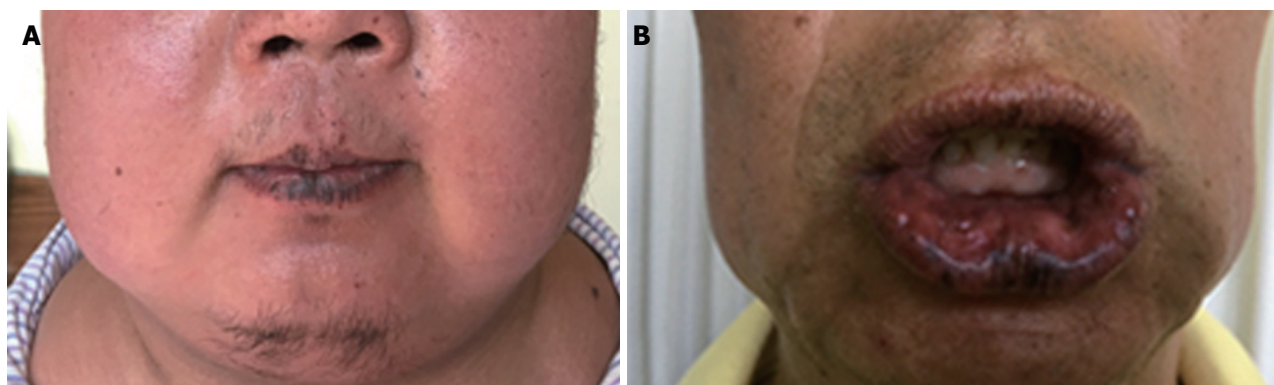

Figure 5 Pigmentation spots on the lips of patient 2 and his father. A: Patient 2 has multiple scattered pigmentation spots on the lips; B: His father has similar spots.

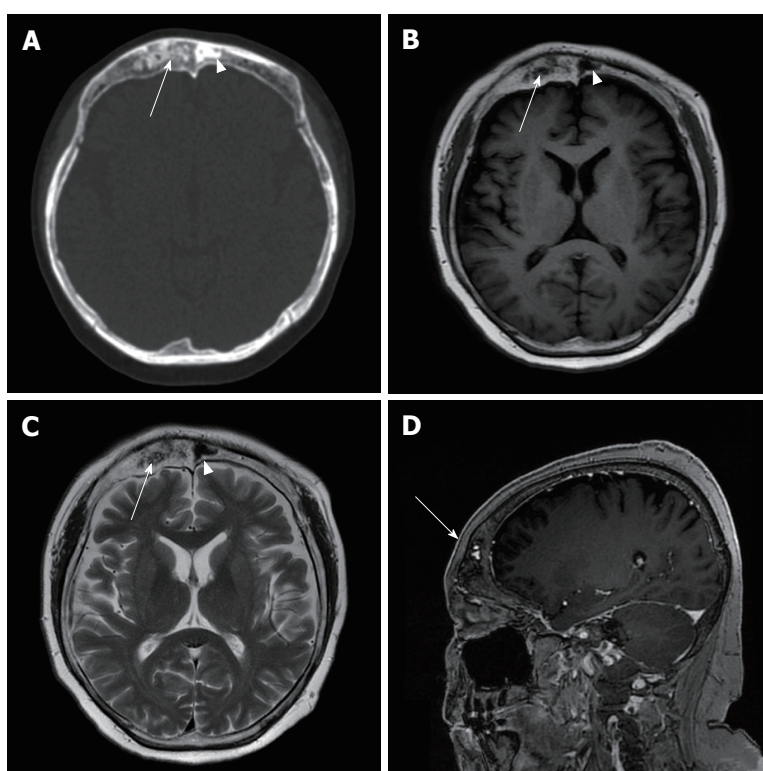

Figure 6 Computed tomography and magnetic resonance imaging images of Patient 2. A: Axial skull computed tomography image showing the thickened frontal bone with both sclerotic lesion (arrow head) and lytic lesion (arrow); B: Axial T1-weighted imaging showing that both the sclerotic lesion and the lytic lesion were hypointense; C: Axial T2-weighted imaging showing that the sclerotic lesion was hypointense and the lytic part was slightly hyperintense; D: Sagittal post-contrast T1-weighted imaging showing that the lytic lesion was remarkably enhanced on sagittal post-contrast T1-weighted imaging (arrow).

death are heart related diseases (57%), mainly cardiac myxomas and complications of operation.

CNC with osteochondromyxoma should be differentiated from McCune–Albright syndrome (MAS) clinically and radiologically. MAS is a syndrome characterized by skin pigmentation, precocious puberty, and fibrous dysplasia (FD)^[23,24]. It is caused by a mutation in the guanine nucleotide-binding protein, alpha-stimulating activity polypeptide (*GNAS*) gene, which lies on chromosome 20q13 and whose mutation leads to adenylyl cyclase over-activity and abnormally increased cyclic adenosine monophosphate (cAMP) levels. Both

of these diseases involve the dysregulation of the cAMP signaling pathway, which may explain their clinical and radiological similarity. However, the location of disease may help to make the differential diagnosis between FD in MAS and osteochondromyxoma in CNC from imaging findings: FD in MAS is the polyostotic FD type, which may involve almost the whole skeleton, but rarely the spine. In contrast, the spine is a common target for osteochondromyxoma. In addition, the majority of FD is surrounded by a sclerotic border that is of low signal intensity on T1WI and T2WI. However, osteochondromyxoma has no capsule and it may even

Table 1 Clinical features of Carney complex and some similar genetic syndromes

	Clinical features	Estimated incidence ^[7-13]
Carney complex	Lentigines	70%-80%
	Blue nevi	40%
	Cutaneous myxomas	Less than 50%
	Primary pigmented nodular adrenocortical disease	25%-45%
	Asymptomatic growth hormone hypersecretion	66%
	Large cell calcifying Sertoli cell tumors	75% of male patients
	Thyroid nodules	75%
	Cardiac myxomas	30%-72%
	Psammomatous melanotic schwannomas	18%
	Benign breast tumor	14% of female patients
	Osteochondromyxomas	< 1%
Peutz-Jeghers syndrome	Mucocutaneous pigmentation	More than 95%
	Hamartomatous polyps	Most of the patients
McCune-Albright syndrome	Peripheral precocious puberty	50% in females at 4 yr in de Sanctis C's research
	Irregular café-au-lait skin pigmentation	Almost all the patients in de Sanctis C's research
	Fibrous dysplasia of bone	50% at 8 yr of age in de Sanctis C's research

show an invasive character, thus its boundary is not very clear. Peutz-Jeghers syndrome also has hyperpigmented macules on the lips and oral mucosa, but it at the same time exhibits benign hamartomatous polyps in the gastrointestinal tract which CNC does not have. Multiple endocrine neoplasia syndromes are inherited as autosomal dominant disorders encompassing several distinct syndromes featuring tumors of endocrine glands, each with its own characteristic pattern. CNC also has a variety of endocrine tumors such as thyroid carcinoma and PPNAD, but there are other symptoms at the same time, for example, spotty skin pigmentation and cardiac myxoma.

If osteochondromyxoma can be removed completely, it is considered to be curable. Although there is a possibility of recurrence at the resection site, no distant metastasis has been reported so far. MRI, the highest resolution imaging modality for soft tissues, can identify the osteolytic lesions and indicate the pathological components through detailed analysis of the signal characteristics in various sequences. Therefore, early identification and preoperative assessment by MRI may help patients to achieve a better prognosis.

Admittedly, there is an obvious limitation of these two cases that there was no bone biopsy since both of them concerned about the invasiveness of the procedure. Nevertheless, the diagnosis of CNC is solid based on the diagnostic criteria.

In conclusion, two cases of CNC with bone lesions have been reported. Detailed analysis of the imaging manifestations of bone lesions may help in the recognition of this rare and complicated syndrome.

ARTICLE HIGHLIGHTS

Case characteristics

Carney complex (CNC) is a very rare disease with diverse clinical characteristics. Osteochondromyxoma is an extremely rare kind of bone tumor, presenting within the context of 1% of CNC cases, and is specific for the diagnosis.

Clinical diagnosis

CNC.

Differential diagnosis

Peutz-Jeghers syndrome and McCune-Albright syndrome.

Laboratory diagnosis

Hypercortisolism.

Imaging diagnosis

Osteochondromyxoma.

Pathological diagnosis

Primary pigmented nodular adrenocortical disease.

Treatment

Surgery.

Related reports

Nine cases were CNC combined with osteochondromyxoma, three of which were in Japanese, Russian and Italian, and only 6 cases are reported in English literature.

Term explanation

CNC.

Experiences and lessons

This case will contribute to improvements in our understanding of the clinical and imaging features, especially osteochondromyxoma, of CNC. In clinical practice, osteochondromyxoma should be taken into account in patients with CNC complicated with skeletal lesions. Early diagnosis will help to improve the prognosis of patients.

REFERENCES

- 1 **Carney JA**, Gordon H, Carpenter PC, Shenoy BV, Go VL. The complex of myxomas, spotty pigmentation, and endocrine overactivity. *Medicine* (Baltimore) 1985; **64**: 270-283 [PMID: 4010501 DOI: 10.1097/00005792-198507000-00007]
- 2 **Kirschner LS**, Carney JA, Pack SD, Taymans SE, Giatzakis C, Cho YS, Cho-Chung YS, Stratakis CA. Mutations of the gene encoding the protein kinase A type I-alpha regulatory subunit in patients with the Carney complex. *Nat Genet* 2000; **26**: 89-92

- [PMID: 10973256 DOI: 10.1038/79238]
- 3 **Matyakhina L**, Paek S, Kirschner LS, Pak E, Mannan P, Jaikumar J, Taymans SE, Sandrini F, Carney JA, Stratakis CA. Chromosome 2 (2p16) abnormalities in Carney complex tumours. *J Med Genet* 2003; **40**: 268-277 [PMID: 12676898 DOI: 10.1136/jmg.40.4.268]
 - 4 **Espiard S**, Bertherat J. Carney complex. *Front Horm Res* 2013; **41**: 50-62 [PMID: 23652670 DOI: 10.1159/000345669]
 - 5 **Bertherat J**, Horvath A, Groussin L, Grabar S, Boikos S, Cazabat L, Libe R, René-Corail F, Stergiopoulos S, Bourdeau I, Bei T, Clauser E, Calender A, Kirschner LS, Bertagna X, Carney JA, Stratakis CA. Mutations in regulatory subunit type 1A of cyclic adenosine 5'-monophosphate-dependent protein kinase (PRKAR1A): phenotype analysis in 353 patients and 80 different genotypes. *J Clin Endocrinol Metab* 2009; **94**: 2085-2091 [PMID: 19293268 DOI: 10.1210/jc.2008-2333]
 - 6 **Stratakis CA**, Kirschner LS, Carney JA. Clinical and molecular features of the Carney complex: diagnostic criteria and recommendations for patient evaluation. *J Clin Endocrinol Metab* 2001; **86**: 4041-4046 [PMID: 11549623 DOI: 10.1210/jcem.86.9.7903]
 - 7 **Kitsoulis P**, Galani V, Stefanaki K, Paraskevas G, Karatzias G, Agnantis NJ, Bai M. Osteochondromas: review of the clinical, radiological and pathological features. *In Vivo* 2008; **22**: 633-646 [PMID: 18853760]
 - 8 **Katsube Y**, Fukuchi T, Ito E. Report of a case of osteochondromyxoma of the chest wall. *Gan No Rinsho* 1965; **11**: 706-709 [PMID: 5895256]
 - 9 **Sokolov AV**, Gretskaia EV, Mazanov GS. Case of a large osteochondromyxoma of the rib. *Vestn Rentgenol Radiol* 1972; **47**: 93-94 [PMID: 5017144]
 - 10 **POLI A**. Giant sacroiliac osteochondromyxoma in dyschondroplasia. *Arch Ortop* 1955; **68**: 539-549 [PMID: 13283722]
 - 11 **Carney JA**, Boccon-Gibod L, Jarka DE, Tanaka Y, Swee RG, Unni KK, Stratakis CA. Osteochondromyxoma of bone: a congenital tumor associated with lentiginos and other unusual disorders. *Am J Surg Pathol* 2001; **25**: 164-176 [PMID: 11176065 DOI: 10.1097/0000478-200102000-00004]
 - 12 **Mountricha A**, Zotalis N, Giannakou N, Xenelis J, Maroudias N. Osteochondromyxoma of Maxilla: Case Report. *Skull Base Surg* 2009; **19**: A101 [DOI: 10.1055/s-2009-1224448]
 - 13 **Waissbluth S**, Winter M, Dreyse X, Solar A, Castro M, Rosenblut A. Osteochondromyxoma of the nasal cavity: Case report and review of the literature. *EJMCR* 2018; **2**: 12-15 [DOI: 10.24911/ejmcr/1/37]
 - 14 **Golden T**, Siordia JA. Osteochondromyxoma: Review of a rare carney complex criterion. *J Bone Oncol* 2016; **5**: 194-197 [PMID: 28008382 DOI: 10.1016/j.jbo.2016.07.002]
 - 15 **Courcoutsakis NA**, Tatsi C, Patronas NJ, Lee CC, Prassopoulos PK, Stratakis CA. The complex of myxomas, spotty skin pigmentation and endocrine overactivity (Carney complex): imaging findings with clinical and pathological correlation. *Insights Imaging* 2013; **4**: 119-133 [PMID: 23315333 DOI: 10.1007/s13244-012-0208-6]
 - 16 **Correa R**, Salpea P, Stratakis CA. Carney complex: an update. *Eur J Endocrinol* 2015; **173**: M85-M97 [PMID: 26130139 DOI: 10.1530/EJE-15-0209]
 - 17 **Carney JA**, Stratakis CA. Ductal adenoma of the breast and the Carney complex. *Am J Surg Pathol* 1996; **20**: 1154-1155 [PMID: 8764753 DOI: 10.1097/00000478-199609000-00014]
 - 18 **Irani AD**, Estrera AL, Buja LM, Safi HJ. Biatrial myxoma: a case report and review of the literature. *J Card Surg* 2008; **23**: 385-390 [PMID: 18384573 DOI: 10.1111/j.1540-8191.2007.00545.x]
 - 19 **Jelsig AM**, Qvist N, Brusgaard K, Nielsen CB, Hansen TP, Ousager LB. Hamartomatous polyposis syndromes: a review. *Orphanet J Rare Dis* 2014; **9**: 101 [PMID: 25022750 DOI: 10.1186/1750-1172-9-101]
 - 20 **Mateus C**, Palangié A, Franck N, Groussin L, Bertagna X, Avril MF, Bertherat J, Dupin N. Heterogeneity of skin manifestations in patients with Carney complex. *J Am Acad Dermatol* 2008; **59**: 801-810 [PMID: 18804312 DOI: 10.1016/j.jaad.2008.07.032]
 - 21 **Maleszewski JJ**, Larsen BT, Kip NS, Castonguay MC, Edwards WD, Carney JA, Kipp BR. PRKAR1A in the development of cardiac myxoma: a study of 110 cases including isolated and syndromic tumors. *Am J Surg Pathol* 2014; **38**: 1079-1087 [PMID: 24618615 DOI: 10.1097/PAS.0000000000000202]
 - 22 **de Sanctis C**, Lala R, Matarazzo P, Balsamo A, Bergamaschi R, Cappa M, Cisternino M, de Sanctis V, Lucci M, Franzese A, Ghizzoni L, Pasquino AM, Segni M, Rigon F, Saggese G, Bertelloni S, Buzi F. McCune-Albright syndrome: a longitudinal clinical study of 32 patients. *J Pediatr Endocrinol Metab* 1999; **12**: 817-826 [PMID: 10614538 DOI: 10.1515/JPEM.1999.12.6.817]
 - 23 **Weinstein LS**, Shenker A, Gejman PV, Merino MJ, Friedman E, Spiegel AM. Activating mutations of the stimulatory G protein in the McCune-Albright syndrome. *N Engl J Med* 1991; **325**: 1688-1695 [PMID: 1944469 DOI: 10.1056/NEJM199112123252403]
 - 24 **Martin-Carreras T**, Sanchez E, Bancroft LW. Polyostotic fibrous dysplasia. *Orthopedics* 2014; **37**: 722-782 [PMID: 25361354 DOI: 10.3928/01477447-20141023-01]

P- Reviewer: Higa K, Carney JA **S- Editor:** Dou Y
L- Editor: Wang TQ **E- Editor:** Song H





Published by **Baishideng Publishing Group Inc**
7901 Stoneridge Drive, Suite 501, Pleasanton, CA 94588, USA
Telephone: +1-925-223-8242
Fax: +1-925-223-8243
E-mail: bpgoffice@wjgnet.com
Help Desk: <http://www.f6publishing.com/helpdesk>
<http://www.wjgnet.com>

