



Published in final edited form as:

Neurobiol Aging. 2018 May ; 65: 201–205. doi:10.1016/j.neurobiolaging.2018.01.014.

Basal forebrain septal nuclei are enlarged in healthy subjects prior to the development of Alzheimer's disease

Tracy Butler^{*}, Patrick Harvey, Anup Deshpande, Emily Tanzi, Yi Li, Wai Tsui, Caroline Silver, Esther Fischer, Xiuyuan Wang, Jingyun Chen, Henry Rusinek, Elizabeth Pirraglia, Ricardo S. Osorio, Lidia Glodzik, and Mony J. de Leon

New York University School of Medicine, NYU Center for Brain Health, Department of Psychiatry, New York, NY, USA

Abstract

Alzheimer's disease (AD) is known to be associated with loss of cholinergic neurons in the nucleus basalis of Meynert, located in the posterior basal forebrain. Structural changes of septal nuclei, located in the anterior basal forebrain, have not been well studied in AD. Using a validated algorithm, we manually traced septal nuclei on high-resolution coronal magnetic resonance imaging (MRI) in 40 subjects with mild cognitive impairment (MCI) or AD, 89 healthy controls, and 18 subjects who were cognitively normal at the time of MRI but went on to develop AD an average of 2.8 years later. We found that cognitively normal subjects destined to develop AD in the future had enlarged septal nuclei as compared to both healthy controls and patients with current MCI or AD. To our knowledge, this is the first time a brain structure has been found to be enlarged in association with risk of AD. Further research is needed to determine if septal enlargement reflects neuroplastic compensation, amyloid deposition, inflammation, or another process and to determine whether it can serve as an early MRI biomarker of AD.

Keywords

Alzheimer's disease; Dementia; Mild cognitive impairment; Septal nuclei; Basal forebrain; MRI; Manual tracing; Acetylcholine; Morphometry

1. Introduction

Based on autopsy and neuroimaging studies, Alzheimer's disease (AD) is associated with loss of cholinergic neurons in the nucleus basalis of Meynert (NBM), located in the posterior basal forebrain (BF) (Teipel et al., 2005; Whitehouse et al., 1981). NBM atrophy occurs early in the course of AD (Grothe et al., 2012) resulting in a cortical cholinergic deficit that

^{*}Corresponding author at: NYU Center for Brain Health, 145 East 32nd Street, New York, NY 10016. Tel.: +1 646 248 6734; fax: +1 212 263 3270. Tracy.butler@nyumc.org (T. Butler).

Disclosure statement

The authors have no actual or potential conflicts of interest.

Appendix A. Supplementary data

Supplementary data associated with this article can be found, in the online version, at <https://doi.org/10.1016/j.neurobiolaging.2018.01.014>.

can be partially ameliorated with cholinergic medication; this is the rationale for the use of acetylcholinesterase inhibitors to treat symptoms of AD.

The role of anterior BF structures in AD, in particular the septal region, has been less studied. The human septal region is located under and contiguous with the septum pellucidum and contains well-developed nuclei including the ventrolateral, dorsolateral, intermedialateral, septofimbrial, and medially, the vertical limb of the diagonal band of Broca (Andy and Stephan, 1968; Mai et al., 2004). Septal nuclei are strongly interconnected with hippocampi via the fimbria/fornix and are critical for generating the hippocampal theta rhythm needed for learning and memory (Buzsaki, 2002; Gu and Yakel, 2011; Hangya et al., 2009; Huerta and Lisman, 1993; Stewart and Fox, 1990; Winson, 1978). Septal lesions impair memory in animals (Baxter et al., 2013; Winson, 1978) and humans (Alexander and Freedman, 1984; Fujii et al., 2002). Larger septal volume has been associated with better contextual memory in young healthy subjects (Butler et al., 2012). One might expect that septal atrophy, like NBM atrophy, would be an early finding in the development of AD. However, there are hints that this is not the case: autopsy studies demonstrate preserved septal cholinergic cell bodies (Mufson et al., 1989; Vogels et al., 1990) with *increased* cholinergic innervation of the hippocampus in early AD (DeKosky et al., 2002; Geddes et al., 1985; Hyman et al., 1987). Neuroimaging studies that divide the BF into anterior and posterior divisions show atrophy in early AD *only* in the posterior BF and NBM, with relative preservation of the anterior BF structure until the late stages of AD (Grothe et al., 2012; Kerbler et al., 2015; Kilimann et al., 2014).

Complicating assessment of the human septal region using neuroimaging is the fact that they are small (~290 mm³) (Butler et al., 2014) and in a location at the base of the brain, in between the ventricles that can be prone to artifacts in magnetic resonance imaging (MRI) studies, especially those that use automated processing. Septal nuclei are not included in any of the standard neuroanatomical parcellation schemes typically used to interpret human neuroimaging studies (Fischl et al., 2002; Tzourio-Mazoyer et al., 2002). To address this issue, we developed a manual tracing algorithm based on histology to accurately measure septal nuclei volume in vivo using MRI (Butler et al., 2014). Here, we used this tracing algorithm to measure septal volume in healthy controls, patients with current MCI or AD, and participants who were clinically normal at the time of MRI but later went on to develop AD.

2. Materials and methods

2.1 Participant selection

All subjects were recruited by the Center for Brain Health (CBH) at the NYU School of Medicine for institutional review board—approved longitudinal studies of aging, cognitive decline, and AD risk factors. A convenience sample was selected from the CBH data set to include all participants scanned on the same 1.5-T MRI, aged older than 55 years and diagnosed as MCI or AD at any time point, as well as a random sample of normal participants. The purpose of this selection strategy was to “enrich” the sample with participants with current or future MCI/AD, which constitutes a low proportion of the CBH data set. Later, we excluded MCI subjects who did not eventually decline to AD to avoid

diagnostic uncertainty and heterogeneity inherent to the diagnosis of MCI. Each subject had an MRI (see acquisition protocol below).

2.2 Participant assessment

All participants underwent medical, psychiatric, and neurological assessments, as well as routine blood tests, electrocardiogram, and detailed neuropsychological testing that included the Mini—Mental Status Examination (Folstein et al., 1975) and Clinical Dementia Rating scale (Morris, 1993) as well as other elements of the National Alzheimer’s Coordinating Center (NACC) Uniform Data Set Neuropsychological Test Battery. A diagnosis of normal, MCI, or AD dementia was made in accord with standard criteria (Albert et al., 2011; McKhann et al., 2011) by an experienced clinician based on the diagnostic interview with the participant and his/her study partner and review of all available information including cognitive test scores and neuroimaging.

2.3 MRI acquisition

MRI was performed on the same quality-controlled high-resolution 1.5-T GE scanner between 1994 and 2013. The scanner did not undergo hardware or software upgrades during this time period. The examination included a T1-weighted spoiled gradient echo sequence with repetition time = 35 ms, time to echo = 2 ms, flip angle = 60°, number of excitations = 1, voxel size = 0.8 × 0.8 × 1.6 mm, field of view = 200 mm, and matrix = 256 × 192 × 124, reconstructed as 256 × 256. Although the examination also included Fluid-attenuated inversion recovery (FLAIR), T2-weighted, and diffusion-weighted sequences, only T1-weighted data were used for septal nuclei volumetric analysis.

2.4 MRI analysis

Tracing was performed on de-identified T1 MRIs by 5 independent tracers. After a training period during which tracers reached consensus on septal boundaries in a set of training scans, each tracer traced between 30 and 60 scans. All tracers traced a random subset of 11 scans (different than the training scans) to evaluate interrater reliability. After tracing was completed, it was found that 1 tracer had not accurately followed the tracing rules, and another had traced scans from only 1 of the 3 diagnostic categories, so their scans were excluded from further analysis.

2.5 Diagnostic classification of scans

Scans were divided into 3 categories as follows: For subjects with a diagnosis of AD at any time point, a scan obtained at least 1 year before the diagnosis of MCI/AD, when the participant was cognitively normal, was selected for analysis if available. This group was deemed “future AD” (n = 18). Scans from AD patients obtained after a diagnosis of MCI or AD had been made were deemed “current MCI/AD” (n = 40). This group included 5 participants scanned at the time they were diagnosed with MCI who later declined to AD and 35 participants scanned after they had been diagnosed with AD. Normal participants had at least 1 year of follow-up and were diagnosed as normal at all time points (n = 89.). For participants with more than 1 MRI scan that qualified for the aforementioned categories, the earliest scan was selected.

Tracing was performed using a validated and published semi-automated tracing algorithm implemented in FireVoxel (Mikheev et al., 2008). As described in more detail in the study by Butler et al., 2014, all scans were first reformatted to coronal planes perpendicular to a line connecting the anterior and posterior commissures. Coronal slices were traced from anterior to posterior. The *anterior septal boundary* was defined as the most anterior coronal slice in which the bilateral globus pallidus was visible and gray matter at the base of the septum pellucidum was present. The *superior extent of septal nuclei* was defined by the plane where the membranous septum pellucidum widened into septal nuclei. *Lateral boundaries* were defined by parallel sagittally oriented planes through the most inferior and medial aspect of each lateral ventricle. When a slice was anterior to the crossing fibers of the anterior commissure, the *inferior boundary* was the base of the brain. When the crossing fibers of the anterior commissure were fully visible, they served as the inferior boundary. The *posterior boundary* was defined by the following rule—A slice was considered to contain septal gray matter if it met at least 2 of the following 3 criteria: (1) the T1-weighted signal intensity indicates the presence of some gray matter (rather than pure white matter intensity); (2) presence of the crossing fibers of the anterior commissure; and (3) lack of cerebrospinal fluid (CSF) space in the center of the septal region (corresponding to CSF space between columns of the fornix). We used these boundaries and landmarks to create an overinclusive 3D region of interest (ROI). In the next step, we identified CSF voxels as having intensity less than half the average intensity of the white matter. The final step consists of automatic removal of CSF voxels from the overinclusive 3D ROI, yielding the septal ROI, whose volume in cubic millimeter was calculated and recorded.

In addition, we measured the width of the lateral ventricles, which could potentially confound septal measurement (marked ventriculomegaly may distort/stretch the septal region; Butler et al., 2013, 2014) and which also provides a measure reflecting overall brain atrophy. The ventricular width was defined as the widest distance in the left-right direction at the superior extent of the ventricles measured on a coronal slice also containing the septal gray matter.

2.6 Statistical analysis

General linear models were used to compare septal volume and ventricular width between groups (normal, future AD, and current MCI/AD.) Tracer was included as a covariate. The dependent variable was residualized against age and height (a proxy for head size). Post hoc pairwise comparisons between groups were Bonferroni corrected for multiple comparisons. Statistical significance was defined as a p value <0.05 . Interrater reliability was assessed using average intraclass correlation coefficient. SPSS (version 22; SPSS, Inc., Chicago, IL) software was used for all analyses.

3. Results

3.1 Participant characteristics

Participant characteristics are presented in Table 1, Participants differed by age at the time of scanning: patients with current MCI/ AD or those destined to develop AD in the future were older than normal controls. As expected, current MCI/AD patients had lower Mini—Mental

Status Examination and higher Clinical Dementia Rating scores than normal controls and future AD patients. In the future AD group, there was an average of 2.8 years (standard deviation 1.36; range: 1.0—5.46 years) of follow-up time between MRI and the diagnosis of MCI/AD. Normal controls were followed up for an average of 6.5 years (standard deviation 4.4; range 1.3—21.4 years) after scanning to confirm that they remained normal.

3.2 Interrater reliability

A high degree of reliability was found between the 3 tracers. The average measure intraclass correlation (ICC) was 0.758 ($p = 0.003$).

3.3 Septal volume

Septal volume differed significantly by subject group ($F[2, 141] = 7.7$; $p = 0.001$.) Average septal volume (and standard deviation) for controls was 224.4 (74.4) mm³, for future AD was 245.5 (74.1) mm³, and for current MCI/AD was 166.2 (69.7) mm³. Pairwise comparisons indicated that all groups differed significantly from each other with future AD > controls > current MCI/AD. Results were similar when also controlling for the ventricular width. Septal tracings in a control, a future AD patient, and a current MCI/AD patient are shown in Fig. 1.

3.4 Ventricular width

Ventricular width—a rough estimate of brain atrophy—was, as expected, significantly greater in patients with current MCI/AD as compared to normal controls and future AD patients ($F[2,137] = 8.0$; $p = 0.001$). Ventricular width did not differ between controls and future AD patients. Average ventricular width for controls was 20.5 (6.2) mm, for future AD was 24.2 (5.4) mm, and for current MCI/AD was 29.4 (7.6) mm.

4. Discussion

Results indicate septal enlargement in healthy controls destined to develop AD in an average of 2.8 years. We are unaware of prior studies demonstrating enlargement of a gray matter structure in individuals at risk of AD. These results contrast markedly with what is known about hippocampal volume: multiple studies have shown that hippocampal volume declines during the transition from normal to MCI to AD, reflecting a gradual neurodegenerative process (De Leon et al., 1989). Our results indicate that something other than neurodegeneration is taking place in the septal region. We postulate that MRI-detectable septal enlargement before cognitive decline reflects a neuroplastic compensatory process involving cholinergic septal neurons. This explanation fits with autopsy studies showing preserved septal cholinergic cell bodies (Mufson et al., 1989; Vogels et al., 1990) with increased cholinergic innervation of the hippocampus in early AD (DeKosky et al., 2002; Geddes et al., 1985; Hyman et al., 1987). Our unique finding of enlargement of a gray matter structure before cognitive decline may relate to the unique propensity of BF cholinergic neurons to express receptors for nerve growth factor throughout life (Chao and Hempstead, 1995) and to enlarge via a nerve growth factor—mediated process in response to various hippocampal pathologies (Conner et al., 2009; Hagg et al., 1989; Higgins et al., 1989; Pearson et al., 1984, 1987; Stroessner-Johnson et al., 1992). Other potential

explanations for septal enlargement include deposition of amyloid in the septal region, which occurs early in AD (Arendt et al., 1988), inflammation (Schliebs, 2005), or neuronal enlargement due to cell cycle dysregulation with polyploidy and failed replication (Atwood and Bowen, 2015).

This study has several limitations: manual tracing is a labor intensive process that requires significant training and may not be suitable for large-scale studies. Our suboptimal interrater reliability (ICC = 0.758) and the fact that results from 1 of our 5 tracers had to be discarded reflect this challenge. Tracing the septum in AD patients was especially challenging because the septal region was in many cases so atrophied as to be untraceable (see Fig. 1.). Despite the limitations of our manual tracing protocol, we believe it is the only currently available method for assessing the septal region in older and AD subjects because we have found that automated measurement of the septal region using SPM, which is accurate in younger subjects (Butler et al., 2014), is highly inaccurate in subjects with significantly enlarged ventricles; these results are presented as supplementary information. Supplementary information also describes automated results showing reduced NBM and hippocampal and enlarged ventricular volume in MCI/AD patients as compared to controls, as expected based on multiple prior studies (e.g., De Leon et al., 1989; Kilimann et al., 2014); it is only automated measurement of the septal region that is inaccurate, likely because of this region's small volume and close proximity to the ventricles. We hope that current findings will spur further work to optimize the measurement (automated and manual) of this understudied region.

In conclusion, we have demonstrated septal enlargement before development of AD. Future studies are needed to determine the nature of this enlargement and whether it can serve as an early biomarker predicting cognitive decline.

Supplementary Material

Refer to Web version on PubMed Central for supplementary material.

Acknowledgements

This study was supported by the following NIH grants: AG12101, AG022374, AG08051, and NS057579.

References

- Albert MS, DeKosky ST, Dickson D, Dubois B, Feldman HH, Fox NC, Gamst A, Holtzman DM, Jagust WJ, Petersen RC, 2011 The diagnosis of mild cognitive impairment due to Alzheimer's disease: recommendations from the National Institute on Aging-Alzheimer's Association workgroups on diagnostic guidelines for Alzheimer's disease. *Alzheimer's Dement.* 7, 270—279. [PubMed: 21514249]
- Alexander MP, Freedman M, 1984 Amnesia after anterior communicating artery aneurysm rupture. *Neurology* 34, 752. [PubMed: 6539437]
- Andy OJ, Stephan H, 1968 The septum in the human brain. *J. Comp. Neurol.* 133, 383—410. [PubMed: 5710964]
- Arendt T, Taubert G, Bigl V, Arendt A, 1988 Amyloid deposition in the nucleus basalis of Meynert complex: a topographic marker for degenerating cell clusters in Alzheimer's disease. *Acta Neuropathol.* 75, 226—232. [PubMed: 3348080]

- Atwood CS, Bowen RL, 2015 A unified hypothesis of early-and late-onset Alzheimer's disease pathogenesis. *J. Alzheimers Dis.* 47, 33—47. [PubMed: 26402752]
- Baxter MG, Bucci DJ, Gorman LK, Wiley RG, Gallagher M, 2013 Selective immunotoxic lesions of basal forebrain cholinergic cells: effects on learning and memory in rats. *Behav. Neurosci.* 127, 619—627. [PubMed: 24128351]
- Butler T, Blackmon K, Zaborszky L, Wang X, DuBois J, Carlson C, Barr WB, French J, Devinsky O, Kuzniecky R, Halgren E, Thesen T, 2012 Volume of the human septal forebrain region is a predictor of source memory accuracy. *J. Int. Neuropsychol. Soc.* 18, 157—161. [PubMed: 22152217]
- Butler T, Zaborszky L, Pirraglia E, Li J, Wang XH, Li Y, Tsui W, Talos D, Devinsky O, Kuchna I, Nowicki K, French J, Kuzniecky R, Wegiel J, Glodzik L, Rusinek H, deLeon MJ, Thesen T, 2014 Comparison of human septal nuclei MRI measurements using automated segmentation and a new manual protocol based on histology. *Neuroimage* 97C, 245—251.
- Butler T, Zaborszky L, Wang X, McDonald CR, Blackmon K, Quinn BT, DuBois J, Carlson C, Barr WB, French J, Kuzniecky R, Halgren E, Devinsky O, Thesen T, 2013 Septal nuclei enlargement in human temporal lobe epilepsy without mesial temporal sclerosis. *Neurology* 80, 487—491. [PubMed: 23303846]
- Buzsaki G, 2002 Theta oscillations in the hippocampus. *Neuron* 33, 325—340. [PubMed: 11832222]
- Chao MV, Hempstead BL, 1995 p75 and Trk: a two-receptor system. *Trends Neurosci.* 18, 321—326. [PubMed: 7571013]
- Conner JM, Franks KM, Titterness AK, Russell K, Merrill DA, Christie BR, Sejnowski TJ, Tuszynski MH, 2009 NGF is essential for hippocampal plasticity and learning. *J. Neurosci.* 29, 10883—10889. [PubMed: 19726646]
- De Leon M, George A, Stylopoulos L, Smith G, Miller D, 1989 Early marker for Alzheimer's disease: the atrophic hippocampus. *Lancet* 334, 672—673.
- DeKosky ST, Ikonomic MD, Styren SD, Beckett L, Wisniewski S, Bennett DA, Cochran EJ, Kordower JH, Mufson EJ, 2002 Upregulation of choline acetyltransferase activity in hippocampus and frontal cortex of elderly subjects with mild cognitive impairment. *Ann. Neurol.* 51, 145—155. [PubMed: 11835370]
- Fischl B, Salat DH, Busa E, Albert M, Dieterich M, Haselgrove C, van der Kouwe A, Killiany R, Kennedy D, Klaveness S, Montillo A, Makris N, Rosen B, Dale AM, 2002 Whole brain segmentation: automated labeling of neuroanatomical structures in the human brain. *Neuron* 33, 341—355. [PubMed: 11832223]
- Folstein MF, Folstein SE, McHugh PR, 1975 "Mini-mental state": a practical method for grading the cognitive state of patients for the clinician. *J. Psychiatr. Res.* 12, 189—198. [PubMed: 1202204]
- Fujii T, Okuda J, Tsukiura T, Ohtake H, Miura R, Fukatsu R, Suzuki K, Kawashima R, Itoh M, Fukuda H, 2002 The role of the basal forebrain in episodic memory retrieval: a positron emission tomography study. *Neuroimage* 15, 501—508. [PubMed: 11848693]
- Geddes JW, Monaghan DT, Cotman CW, Lott IT, Kim RC, Chui HC, 1985 Plasticity of hippocampal circuitry in Alzheimer's disease. *Science* 230, 1179. [PubMed: 4071042]
- Grothe M, Heinsen H, Teipel SJ, 2012 Atrophy of the cholinergic basal forebrain over the adult age range and in early stages of Alzheimer's disease. *Biol. Psychiatry* 71, 805—813. [PubMed: 21816388]
- Gu Z, Yakel J, 2011 Timing-dependent septal cholinergic induction of dynamic hippocampal synaptic plasticity. *Neuron* 71, 155—165. [PubMed: 21745645]
- Hagg T, Fass-Holmes B, Vahlsing HL, Manthorpe M, Conner JM, Varon S, 1989 Nerve growth factor (NGF) reverses axotomy-induced decreases in choline acetyltransferase, NGF receptor and size of medial septum cholinergic neurons. *Brain Res.* 505, 29—38. [PubMed: 2558781]
- Hangya B, Borhegyi Z, Szilagy N, Freund T, Varga V, 2009 GABAergic neurons of the medial septum lead the hippocampal network during theta activity. *J. Neurosci.* 29, 8094—8102. [PubMed: 19553449]
- Higgins GA, Koh S, Chen KS, Gage FH, 1989 NGF induction of NGF receptor gene expression and cholinergic neuronal hypertrophy within the basal forebrain of the adult rat. *Neuron* 3, 247—256. [PubMed: 2560393]

- Huerta PT, Lisman JE, 1993 Heightened synaptic plasticity of hippocampal CA1 neurons during a cholinergically induced rhythmic state. *Nature* 364, 723—725. [PubMed: 8355787]
- Hyman BT, Kromer LJ, van Hoesen GW, 1987 Reinnervation of the hippocampal perforant pathway zone in Alzheimer's disease. *Ann. Neurol.* 21, 259—267. [PubMed: 3606033]
- Kerbler GM, Fripp J, Rowe CC, Villemagne VL, Salvado O, Rose S, Coulson EJ Initiative, A.s.D.N., 2015 Basal forebrain atrophy correlates with amyloid b burden in Alzheimer's disease. *Neuroimage Clin.* 7, 105—113. [PubMed: 25610772]
- Kilimann I, Grothe M, Heinsen H, Alho EJL, Grinberg L, Amaro E, Jr., dos Santos GAB, da Silva RE, Mitchell AJ, Frisoni GB, 2014 Subregional basal forebrain atrophy in Alzheimer's disease: a multicenter study. *J. Alzheimers Dis.* 40, 687—700. [PubMed: 24503619]
- Mai J, Assheuer J, Paxinos G, 2004 Atlas of the Human Brain. Elsevier Academic Press, Boston.
- McKhann GM, Knopman DS, Chertkow H, Hyman BT, Jack CR, Kawas CH, Klunk WE, Koroshetz WJ, Manly JJ, Mayeux R, 2011 The diagnosis of dementia due to Alzheimer's disease: Recommendations from the National Institute on Aging-Alzheimer's Association workgroups on diagnostic guidelines for Alzheimer's disease. *Alzheimer's Dement.* 7, 263—269.
- Mikheev A, Nevsky G, Govindan S, Grossman R, Rusinek H, 2008 Fully automatic segmentation of the brain from T1-weighted MRI using Bridge Burner algorithm. *J. Magn. Reson. Imaging* 27, 1235—1241. [PubMed: 18504741]
- Morris JC, 1993 The Clinical Dementia Rating (CDR): current version and scoring rules. *Neurology* 43, 2412—2414.
- Mufson EJ, Bothwell M, Kordower JH, 1989 Loss of nerve growth factor receptor-containing neurons in Alzheimer's disease: a quantitative analysis across subregions of the basal forebrain. *Exp. Neurol.* 105, 221—232. [PubMed: 2548888]
- Pearson RCA, Sofroniew MV, Powell TPS, 1984 Hypertrophy of immunohistochemically identified cholinergic neurons of the basal nucleus of Meynert following ablation of the contralateral cortex in the rat. *Brain Res.* 311, 194—198. [PubMed: 6488042]
- Pearson RCA, Sofroniew MV, Powell TPS, 1987 The cholinergic nuclei of the basal forebrain of the rat: hypertrophy following contralateral cortical damage or section of the corpus callosum. *Brain Res.* 411, 332—340. [PubMed: 3607437]
- Schliebs R, 2005 Basal forebrain cholinergic dysfunction in Alzheimer's disease—interrelationship with b-amyloid, inflammation and neurotrophin signaling. *Neurochem. Res.* 30, 895—908. [PubMed: 16187224]
- Stewart M, Fox SE, 1990 Do septal neurons pace the hippocampal theta rhythm? *Trends Neurosci.* 13, 163—169. [PubMed: 1693232]
- Stroessner-Johnson H, Rapp P, Amaral D, 1992 Cholinergic cell loss and hypertrophy in the medial septal nucleus of the behaviorally characterized aged rhesus monkey. *J. Neurosci.* 12, 1936—1944. [PubMed: 1578278]
- Teipel SJ, Flatz WH, Heinsen H, Bokde AL, Schoenberg SO, Stöckel S, Dietrich O, Reiser MF, Möller H-J, Hampel H, 2005 Measurement of basal forebrain atrophy in Alzheimer's disease using MRI. *Brain* 128, 2626—2644. [PubMed: 16014654]
- Tzourio-Mazoyer N, Landeau B, Papathanassiou D, Crivello F, Etard O, Delcroix N, Mazoyer B, Joliot M, 2002 Automated anatomical labeling of activations in SPM using a macroscopic anatomical parcellation of the MNI MR! single-subject brain. *Neuroimage* 15, 273—289. [PubMed: 11771995]
- Vogels O, Broere C, Ter Laak H, Ten Donkelaar H, Nieuwenhuys R, Schulte B, 1990 Cell loss and shrinkage in the nucleus basalis Meynert complex in Alzheimer's disease. *Neurobiol. Aging* 11, 3—13. [PubMed: 2183081]
- Whitehouse PJ, Price DL, Clark AW, Coyle JT, DeLong MR, 1981 Alzheimer disease: evidence for selective loss of cholinergic neurons in the nucleus basalis. *Ann. Neurol.* 10, 122—126. [PubMed: 7283399]
- Winson J, 1978 Loss of hippocampal theta rhythm results in spatial memory deficit in the rat. *Science* 201, 160—163. [PubMed: 663646]

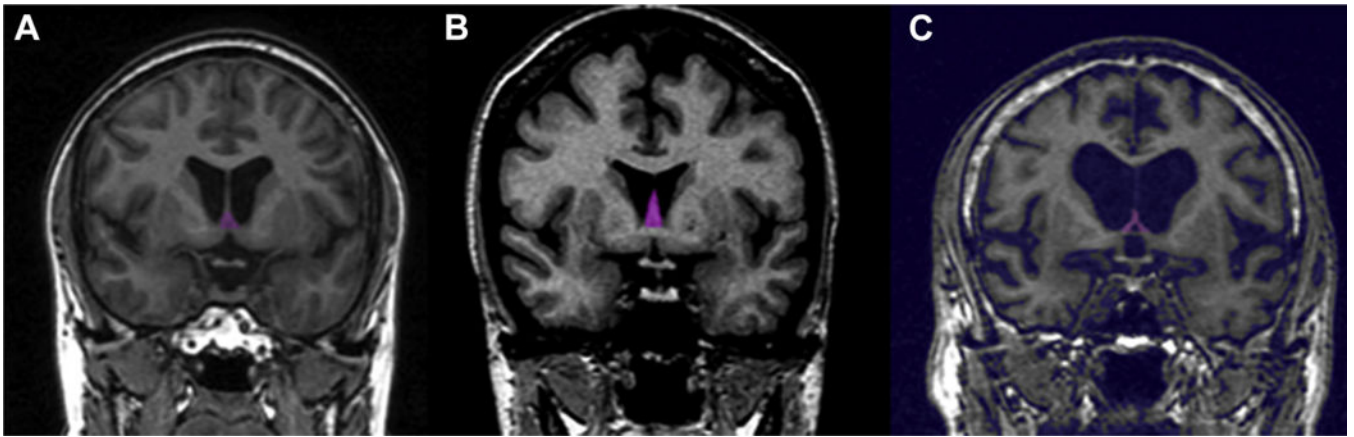

Fig. 1.

Examples of segmented septal nuclei (pink shading) on coronal T1 MRI at the level of the anterior commissure in (A) a normal control, (B) a subject destined to develop AD in the future but clinically normal at the time of scanning, and (C) a patient with current MCI/AD. Note larger septal region in the future AD subject and virtually no septal gray matter in the current MCI/AD patient. Abbreviations: AD, Alzheimer's disease; MCI, mild cognitive impairment; MRI, magnetic resonance imaging. (For interpretation of the references to color in this figure legend, the reader is referred to the Web version of this article.)

Table 1

Demographic and clinical characteristics of the participants

	Controls	Future AD	Current MCI/AD
Age ^a	64.4 ± 7.4 ^b	76.1 ± 7.7	76.1 ± 7.7
Education ^a	17 ± 2.1	14.9 ± 3.1	15.9 ± 3.0
Sex (% female)	67.4	72.2	57.5
APOE4 allele present	24/89; 27%	2/13; 11.1%	18/40; 45%
MMSE ^a	29.4 ± 0.9	29.4 ± 1.3	20.6 ± 7.5 ^b
CDR ^a	0.07 ± 0.17	0.00 ± 0.0	1.3 ± 1.0 ^b

^aValues are mean ± standard deviation.^bStatistically significant difference from other 2 groups ($p < .05$).

Author Manuscript

Author Manuscript

Author Manuscript

Author Manuscript