A Randomized Controlled Study Comparing the Efficacy of Topical 5% Tranexamic Acid Solution versus 3% Hydroquinone Cream in Melasma

Manasa S. Janney¹, Radhakrishnan Subramaniyan², Rajeshwari Dabas³, Sandeep Lal⁴, Niyor M. Das³, Satish K. Godara³

¹Consultant Dermatologist, Matha Pitha Skin Clinic, Bengaluru, ²Prof and HOD, Department of Dermatology, Armed Forces Medical College, Pune, Maharashtra, ³Department of Dermatology, Command Hospital Air Force, Bengaluru, ⁴Government Victoria Hospital, Kollam, Kerala

Abstract

Background and Aims: Melasma is a common, relapsing, acquired, symmetrical facial hypermelanosis with no universally effective therapy. Hydroquinone (HQ) is considered the gold standard in the treatment of melasma till date. Tranexamic acid (TA) is an upcoming molecule being explored in melasma therapy and has shown optimistic results in preliminary trials. This study aimed to compare the efficacy of topical 5% TA solution with 3% HQ cream in the treatment of melasma in Indian skin. Material and Methods: This was a prospective, randomized, single-blind study of 12 weeks' duration. Hundred eligible patients randomly divided into two intervention groups were analyzed after screening 346 patients with melasma. Serial photographs, Melasma Area Severity Index (MASI), and adverse effects were documented at monthly intervals. Patient satisfaction score was noted at the end of 12 weeks. A repeated measurement analysis of variance, independent *t*-test, and χ^2 tests were used for statistical analysis. A *P*-value of <0.05 was considered to be statistically significant. Results: Our study population consisted of 84 females and 16 males. Mixed melasma had the highest prevalence (63%) followed by epidermal (22%) and dermal types (15%). Percentage reduction of MASI was 27% and 26.7% in the TA and HQ group, respectively, at the end of 12 weeks, and the difference between the two groups was not significant (*P* > 0.05). However, patient satisfaction score was significantly higher in TA group (*P* value = 0.03) in view of lesser adverse effects. Conclusions: Topical 5% TA solution is as effective as 3% HQ cream in melasma with enhanced patient satisfaction.

Keywords: Hydroquinone, melasma, tranexamic acid

INTRODUCTION

Melasma, an acquired hypermelanosis of the sun-exposed areas of skin, is the most common pigmentary disorder in India.^[1] Its prevalence varies from 0.25% to 4% in Southeast Asia to 1.5%–33.3% in Latin American population.^[2-4]

Melasma is presumed to have a multifactorial origin with a complex interplay of genetic predisposition, exposure to ultraviolet radiation and visible light, hormonal imbalance, angiogenesis, and drugs.^[5] Despite the availability of a wide range of therapeutic options, it is difficult to achieve satisfactory response and long-term remission. Hence, the quest for a novel therapeutic molecule is the need of the hour.

Topical depigmenting agents have been the standard of care for the treatment of melasma for a very long time

Quick Response Code:

Website:
www.jcasonline.com

DOI:
10.4103/JCAS.JCAS_40_18

now, and hydroquinone (HQ) has been one of the most extensively studied depigmenting agents. Tranexamic acid (TA) has recently been proposed as an effective alternative in the treatment of melasma. It can be administered through topical, intradermal, and oral routes.^[6]

Though there are no extensive studies conducted on topical TA, the preliminary reports have been promising. [7-9] There is a paucity of data on the efficacy and safety of topical TA in the Indian subcontinent, and this study aimed to evaluate

Address for correspondence: Dr. Rajeshwari Dabas, Department of Dermatology, Command Hospital Air Force, Old Airport Road,
Bengaluru – 560 007, Karnataka, India
E-mail: ajay13dabas@yahoo.co.in

This is an open access journal, and articles are distributed under the terms of the Creative Commons Attribution-NonCommercial-ShareAlike 4.0 License, which allows others to remix, tweak, and build upon the work non-commercially, as long as appropriate credit is given and the new creations are licensed under the identical terms.

 $\textbf{For reprints contact:} \ reprints@medknow.com$

How to cite this article: Janney MS, Subramaniyan R, Dabas R, Lal S, Das NM, Godara SK. A randomized controlled study comparing the efficacy of topical 5% tranexamic acid solution versus 3% hydroquinone cream in melasma. J Cutan Aesthet Surg 2019;12:63-7.

the efficacy of topical 5% TA in melasma and compare it with the gold standard molecule 3% HQ in Indian skin type.

MATERIALS AND METHODS

This was a prospective, single-blind, randomized study conducted for 1.5 years at a tertiary care hospital in Bangalore.

All new cases of melasma more than 18 years of age and previously treated cases of melasma who were off topical and systemic therapy for at least 1 and 3 months, respectively, before the entry into the study were included. Pregnant and nursing women, patients on contraceptive pills, photosensitizing drugs, and those with history of hypersensitivity to HQ or TA, deep venous thrombosis, myocardial infarction, stroke, chronic kidney disease, and defective color vision were excluded.

After obtaining a written informed consent, a detailed history and examination of eligible patients was documented by a single examiner with blinding. Patients were assessed to determine the Fitzpatrick skin type and were examined under Wood's lamp to identify the type of melasma. Baseline investigations such as platelet count, prothrombin time and activated partial thromboplastin time were performed for all the patients to rule out any active coagulation disorder.

They were subjected to simple randomization, allocated into two groups, and administered topical 5% TA solution and 3% HQ cream, respectively, for once daily local application and a sunscreen of SPF 30 for a duration of 12 weeks. Topical 5% TA solution was prepared by diluting TA injection (10%) with sterile water. Digital photographs, Melasma Area Severity Index (MASI), and adverse effects were collated by a single examiner periodically. Subjective improvement was assessed by patient satisfaction score at the end of the study. A repeated measurement analysis of variance, independent *t*-test, Cohen's *d*, and χ^2 tests were used to analyze data in SPSS 16.0 software. A *P*-value of <0.05 was considered to be statistically significant.

RESULTS

A total of 346 patients of melasma were assessed for eligibility. About 120 patients satisfying the aforementioned criteria were included in the study. Final

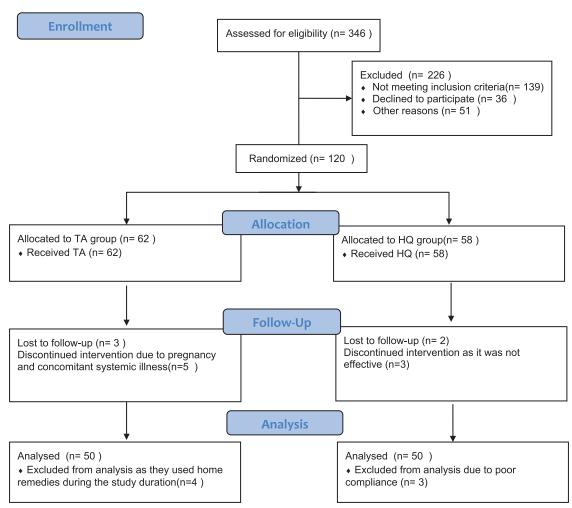

Figure 1: CONSORT flow diagram of the study

Table 1: Clinicodemogra subjects	phic characteristics	of study
	TA group	HQ group
Age (years)		
≤30	13 (26)	17 (34)
31–40	24 (48)	18 (36)
41–50	11 (22)	13 (26)
>50	2 (4)	2 (4)
Mean age (years)	35.86 ± 7.51	36.32 ± 7.65
Gender		
Male	10	6
Female	40	44
Type of melasma		
Dermal	07 (14)	08 (16)
Epidermal	09 (18)	13 (26)
Mixed	34 (68)	29 (58)
Fitzpatrick skin type		
III	02 (04)	02 (04)
IV	26 (52)	24 (48)
V	22 (44)	24 (48)

Figures in parentheses indicate percentages.

data of 100 patients were analyzed after excluding the patients who were noncompliant and lost to follow-up [Figure 1]. The clinicodemographic characteristics of the study subjects are summarized in Table 1.

Majority of the study subjects were less than 40 years of age and had melasma for a duration of 1–3 years. The mean MASI at baseline in TA and HQ groups was 12.39 ± 3.34 and 11.63 ± 3.72 , respectively. However, after 12 weeks, mean MASI reduced to 9.47 ± 2.79 and 9.24 ± 3.26 in TA and HQ groups, respectively [Figure 2]. Percentage reduction of MASI in TA group was 27% and in HQ group was 26.7%, and the difference in the reduction between the two groups was not statistically significant (P > 0.05).

A significant decreasing trend was observed in MASI scores at 4, 8, and 12 weeks in both the groups during the study (P < 0.05). There was no difference in terms of onset of action and rapidity of clinical improvement in both the groups. The evaluation of the intervention magnitude at the end of 12 weeks with reference to effect size was considered "large" within the groups, TA group = 0.94 and HQ group = 0.68, but "small" being 0.08 when compared between the groups.

Patients treated with HQ had a significantly higher incidence of adverse effects [Table 2] and patient satisfaction score was significantly better in TA group (P = 0.03) [Table 3; Figures 3 and 4].

DISCUSSION

Therapy in melasma focuses on sun protection, withdrawal of triggering factors, and reversal of pigmentation. HQ has been regarded as the gold standard in the treatment of melasma for over five decades now. Despite its local

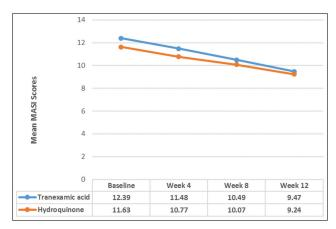

Figure 2: Melasma area severity index (MASI) scores within and between tranexamic acid (TA) and hydroquinone (HQ) groups at baseline, and after 4, 8, and 12 weeks

Table 2: Comparison of adverse effects between the study groups

Treatment group	Frequency of adverse effects		
	Erythema	Irritation	
TA	Nil	3 (6%)	
HQ	10 (20%)	09 (18%)	
<i>P</i> -value < 0.05			

adverse reactions, its efficacy has been unquestionable both alone and in combination with other agents. [10] TA is a well-known antifibrinolytic agent used in menorrhagia. In 1979, Sadako^[11] reported an incidental observation of significant improvement of melasma in patients with chronic urticaria on TA. Ever since its first description, various *in vitro* and *in vivo* studies have been carried out to determine its mechanism of action, efficacy, and adverse effects.

TA inhibits ultraviolet-induced activation of plasminogen by blocking the lysine binding sites on plasminogen and in turn downregulates the activators of melanogenesis.^[12]

Topical TA (2%–5%) in various forms such as cream, gel, emulsion, solution, and mask has been studied in melasma. [13] Initial report on topical 2% TA emulsion by Kondou *et al.* [14] in 2007 showed promising results with improvement in 80% of the patients. Split-face trials on TA and HQ have shown significant clinical improvement in melasma compared with baseline, but the difference between the two groups was not statistically significant. [8,15] A recent randomized study from Tehran comparing 5% TA and 2% HQ in 60 cases of melasma also showed results similar to previous studies indicating that topical TA is as effective as HQ in melasma. [9]

TA is a novel molecule in the armamentarium of dermatologists for the treatment of melasma. The data on topical TA are limited, and to the best of our knowledge, this is the first randomized trial comparing HQ and topical TA in Indian skin. In our study, MASI in TA and HQ groups at baseline was 12.39 + 3.34 and 11.63 + 3.72,

Table 3: Association of patient satisfaction scores with the study groups

Patient satisfaction scores	TA, n (%)	HQ, n (%)	χ^2 (<i>P</i> -value)
Excellent	02 (4)	00(0)	12.37 (0.03)*
Very good	08 (16)	11 (22)	
Good	30 (60)	17 (34)	
Satisfactory	10 (20)	22 (44)	

^{*}Significant P-value.

respectively. Percentage reduction of MASI in TA and HQ groups at the end of 12 weeks was 27% and 26.7%, respectively. This correlates with the results of two studies from Iran, which showed reduction in MASI with TA but the difference between TA and HQ groups was not statistically significant.^[8,9]

Mild erythema and irritation was observed in 19 of 50 patients in HQ group and it occurred during the

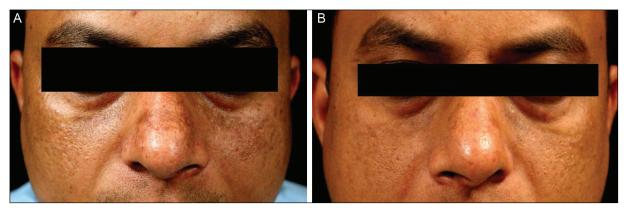

Figure 3: Patient on topical TA solution: (A) at baseline and (B) after 12 weeks

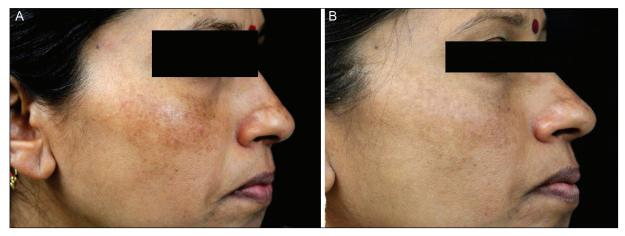

Figure 4: Patient on HQ cream: (A) at baseline and (B) after 12 weeks

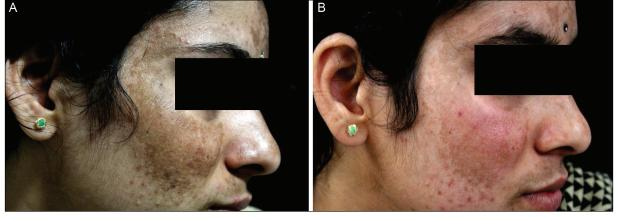

Figure 5: Erythema, telangiectasia, and acneiform eruptions secondary to HQ use: (A) at baseline and (B) after 4 weeks of HQ

beginning of the treatment [Figure 5], whereas only 3 of 50 patients of TA group complained of irritation, which subsided on using freshly prepared solution of TA. The occurrence of adverse effects with HQ was significantly higher when compared to TA (P < 0.05) and this could explain better patient satisfaction with TA observed in our study (P = 0.03).

Topical TA solution is easy to formulate, effective, and safe in the treatment of melasma in Indian skin. However, the limitations in our study include short duration of study and difference in the type of preparations used for comparison. Further large-scale studies are required to find out its ideal concentration, type of vehicle, and frequency of usage, and to evaluate its efficacy in combination with other treatment modalities for long-term benefits.

Declaration of patient consent

The authors certify that they have obtained all appropriate patient consent forms. In the form the patient(s) has/have given his/her/their consent for his/her/their images and other clinical information to be reported in the journal. The patients understand that their names and initials will not be published and due efforts will be made to conceal their identity, but anonymity cannot be guaranteed.

Financial support and sponsorship

Nil.

Conflicts of interest

There are no conflicts of interest.

REFERENCES

- Pasricha JS, Khaitan BK, Dash S. Pigmentary disorders in India. Dermatol Clin 2007;25:343–52.
- 2. Pichardo R, Vallejos Q, Feldman SR, Schulz MR, Verma A, Quandt SA, *et al.* The prevalence of melasma and its association with quality of life in adult male Latino migrant workers. Int J Dermatol 2009;48:22-6.
- Werlinger KD. Prevalence of self-diagnosed melasma among premenopausal Latino women in Dallas and Fort Worth, Tex. Arch Dermatol 2007;143:423-31.
- Sivayathorn A. Melasma in Orientals. Clin Drug Investig 1995;10:34-40.
- Bandyopadhyay D. Topical treatment of melasma. Indian J Dermatol 2009;54:303-9.
- Arora P, Garg V, Sonthalia S, Gokhale N, Sarkar R. Melasma update. Indian Dermatol Online J 2014;5:426-35.
- Kanechorn Na Ayuthaya P, Niumphradit N, Manosroi A, Nakakes A. Topical 5% tranexamic acid for the treatment of melasma in Asians: A double-blind randomized controlled clinical trial. J Cosmet Laser Ther 2012;14:150-4.
- 8. Ebrahimi B, Naeini FF. Topical tranexamic acid as a promising treatment for melasma. J Res Med Sci 2014;19:753–7.
- Atefi N, Dalvand B, Ghassemi M, Mehran G, Heydarian A. Therapeutic effects of topical tranexamic acid in comparison with hydroquinone in treatment of women with melasma. Dermatol Ther (Heidelb) 2017;7:417-24.
- Sheth VM, Pandya AG. Melasma: A comprehensive update: Part I. J Am Acad Dermatol 2011;65:689–97.
- Sadako N. Treatment of melasma with tranexamic acid. Clin Rep 1979;13:3129-31.
- 12. Tse TW, Hui E. Tranexamic acid: An important adjuvant in the treatment of melasma. J Cosmet Dermatol 2013;12:57-66.
- Dashore S, Mishra K. Tranexamic acid in melasma: Why and how? Indian J Drugs Dermatol 2017;3:61-3.
- Kondou S, Okada Y, Tomita Y. Clinical study of effect of tranexamic acid emulsion on melasma and freckles. Skin Res 2007;6:309-15.
- Banihashemi M, Zabolinejad N, Jaafari MR, Salehi M, Jabari A. Comparison of therapeutic effects of liposomal tranexamic acid and conventional hydroquinone on melasma. J Cosmet Dermatol 2015;14:174-7.