

## Cirrhosis complicating Shwachman-Diamond syndrome: A case report

Sandra M Camacho, Lucille McLoughlin, Michael J Nowicki

**ORCID number:** Sandra Mabel Camacho (0000-0001-8392-0897); Lucille McLoughlin (0000-0003-3602-7451); Michael J Nowicki (0000-0001-9395-3027).

**Author contributions:** Camacho SM wrote the case report portion and edited the final manuscript; McLoughlin L reviewed and edited the final manuscript; Nowicki MJ wrote the discussion portion and reviewed and edited the final manuscript.

**Informed consent statement:** Informed consent was given by the parents.

**Conflict-of-interest statement:** None of the authors have any conflict of interest to report.

**Open-Access:** This article is an open-access article which was selected by an in-house editor and fully peer-reviewed by external reviewers. It is distributed in accordance with the Creative Commons Attribution Non Commercial (CC BY-NC 4.0) license, which permits others to distribute, remix, adapt, build upon this work non-commercially, and license their derivative works on different terms, provided the original work is properly cited and the use is non-commercial. See: <http://creativecommons.org/licenses/by-nc/4.0/>

**Manuscript source:** Invited manuscript

**Received:** January 25, 2019

**Peer-review started:** January 25, 2019

**First decision:** March 14, 2019

**Sandra M Camacho, Michael J Nowicki,** Division of Pediatric Gastroenterology, University of Mississippi Medical Center, Jackson, MS 39216, United States

**Sandra M Camacho, Lucille McLoughlin,** Division of Pediatric Gastroenterology, Children's Hospital of San Antonio, San Antonio, TX 78207, United States

**Corresponding author:** Michael J Nowicki, MD, Professor, Division of Pediatric Gastroenterology, University of Mississippi Medical Center, 2500 North State Street, Jackson, MS 39216, United States. [mnowicki@umc.edu](mailto:mnowicki@umc.edu)

**Telephone:** +1-601-9845294

**Fax:** +1-601-8151053

### Abstract

#### BACKGROUND

The features of Shwachman-Diamond syndrome (SDS) include exocrine pancreatic insufficiency, skeletal abnormalities and bone marrow dysfunction; an often overlooked feature is hepatic involvement.

#### CASE SUMMARY

We report a child who initially presented with failure to thrive and mildly elevated transaminase levels and was determined to have pancreatic insufficiency due to SDS. During follow-up he had persistently elevated transaminase levels and developed hepatosplenomegaly. An investigation was performed to determine the etiology of ongoing liver injury, including a liver biopsy which revealed hepatic cirrhosis.

#### CONCLUSION

Cirrhosis has rarely been reported with SDS. While many of the hepatic disorders associated with SDS improve with age, there are rare exceptions with serious implications for long-term outcome.

**Key words:** Shwachman-Diamond syndrome; Cirrhosis; Liver dysfunction; Case report

©The Author(s) 2019. Published by Baishideng Publishing Group Inc. All rights reserved.

**Core tip:** Shwachman-Diamond syndrome (SDS) is an uncommon disorder characterized by skeletal abnormalities, bone marrow dysfunction and exocrine pancreatic insufficiency (EPI); a rarely reported complication is hepatic cirrhosis. Similar to the natural history of EPI, most of the hepatic abnormalities associated with SDS improve or resolve with age. We report this patient to highlight the importance of close follow-up of

**Revised:** April 11, 2019  
**Accepted:** May 2, 2019  
**Article in press:** May 3, 2019  
**Published online:** June 26, 2019

**P-Reviewer:** Borzio M, Rong G  
**S-Editor:** Gong ZM  
**L-Editor:** A  
**E-Editor:** Xing YX



patients with SDS and hepatic dysfunction as some will progress to cirrhosis, which portends a less favorable prognosis.

**Citation:** Camacho SM, McLoughlin L, Nowicki MJ. Cirrhosis complicating Shwachman-Diamond syndrome: A case report. *World J Clin Cases* 2019; 7(12): 1456-1460

**URL:** <https://www.wjnet.com/2307-8960/full/v7/i12/1456.htm>

**DOI:** <https://dx.doi.org/10.12998/wjcc.v7.i12.1456>

## INTRODUCTION

Shwachman-Diamond syndrome (SDS) is a multi-organ, autosomal recessive disorder caused by compound heterozygous or homozygous mutations in SBDS gene located on chromosome 7q11<sup>[1]</sup>. Common features of SDS include exocrine pancreatic insufficiency (EPI), diarrhea, failure to thrive during infancy, normal sweat electrolytes, neutropenia associated with bone marrow hypoplasia, anemia, and elevation in fetal hemoglobin<sup>[2,3]</sup>. Hepatic involvement is also seen, most commonly presenting as mild elevation in transaminase levels and/or hepatomegaly. Rarely, more severe hepatic involvement has been reported. We describe a child with failure to thrive due to SDS who developed cirrhosis.

## CASE PRESENTATION

### *Clinical observations*

A 16-month-old white male presented with a chief complaint of long-standing failure to thrive first noted around 2-mo of age. The parents reported that initially he had poor weight gain but after several months he also developed poor linear growth. He maintained excellent oral intake without vomiting. Bowel movements were described as large, foul-smelling, non-watery and without blood, occurring 3 to 5 times per day. Past medical history revealed the he was delivered via spontaneous vaginal birth following a benign pregnancy and labor. Intrauterine growth restriction was not present. He had no history of recurrent gastrointestinal or sino-pulmonary infections. At presentation he weighed 6.99-kg (50% for a 4-month old infant). There were no cardiac murmurs, the lung examination revealed good air exchange without adventitious sounds. Abdominal examination revealed hepatomegaly without splenomegaly. He had markedly thin extremities with muscle wasting but no edema or clubbing. Laboratory evaluation included a complete blood count, complete metabolic panel, creatinine kinase, thyroid stimulating hormone, free-T4, serum IgA, tissue transglutaminase, and urinalysis, which were all normal except for very mild elevation of the transaminase levels (ALT = 52 U/L, ULN = 41 U/L; AST = 124 U/L, ULN = 40 U/L). Fecal qualitative fat was increased. Sweat chloride testing was normal on two occasions. Due to concern for SDS a skeletal survey was performed revealing abnormal tubulation of the long bones and narrowing of the sacral sciatic notches, suggestive for SDS. Esophagoduodenoscopy (EGD) with biopsies and pancreatic stimulation test was performed. Biopsies of the antrum and duodenum were normal. Pancreatic stimulation test showed a generalized deficiency in pancreatic enzyme activities (trypsin, amylase, lipase, and chymotrypsinogen). Pancreatic enzyme replacement was started. Subsequent gene sequencing confirmed two heterozygous mutations in the SBDS gene confirming the diagnosis.

The patient maintained mildly elevated transaminases (Figure 1). Due to worsening hepatomegaly, and development of splenomegaly, a liver biopsy was performed at 32 mo of age. The biopsy showed hepatocytes with moderate to severe macrovesicular steatosis without necrosis and hepatocyte nodules surrounded by fibrous septa with moderate lymphocytic inflammation consistent with cirrhosis. Further testing for an etiology of cirrhosis was non-diagnostic, including ceruloplasmin, alpha-1-antitrypsin phenotype, autoimmune markers (anti-smooth muscle antibody, anti-liver-kidney-microsomal antibody, and anti-nuclear antibody), carbohydrate deficient transferrin, and the EGL Genetic Cholestasis Panel (a proprietary test that screens for 66 genetic disorders associated with liver disease).

At 5-years of age he was noted to have pancytopenia (hemoglobin = 10.3 g/dL, white blood cell count = 1.5K/cmm, platelet count = 29 K/cmm). Examination revealed mild hepatomegaly and massively enlarged spleen. Bone marrow biopsy



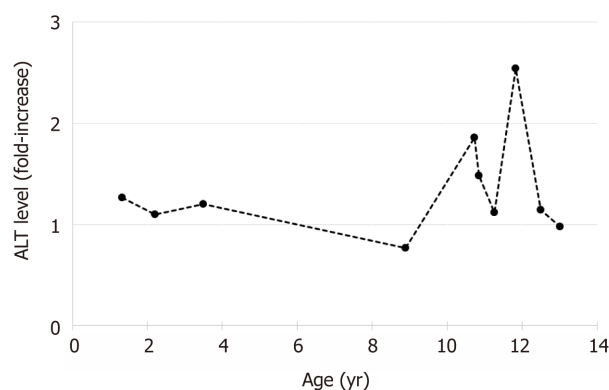

**Figure 1** Changes in alanine aminotransferase levels with age. Alanine aminotransferase levels over time (expressed as fold-increase above upper limit of normal).

showed marrow hypercellularity and erythroid hyperplasia consistent with hypersplenism. He underwent an open splenectomy with normalization of his blood indices.

At 8-years of age, he presented with acute onset of hematemesis and hemochezia. Laboratory studies showed severe acute blood loss anemia (hemoglobin = 4.6 gm/dL); coagulation studies (prothrombin time and partial thromboplastin time) were normal. An EGD was performed revealing four large tortuous esophageal varices with wale signs and two varices in the gastric cardia; the esophageal varices were ablated with banding. The gastric mucosa showed changes consistent with hypertensive gastropathy.

At 13-years of age he remains asymptomatic, without abdominal pain, diarrhea, jaundice, pruritus, easy bruising, or gastrointestinal bleeding. Despite compliance with pancreatic enzyme replacement, his growth remains poor, with a height at the first percentile and a BMI at the second percentile for age and gender. He has no hepatomegaly or cutaneous stigmata of chronic liver disease, to include spider angiomas, palmar erythema, and xanthomas.

## FINAL DIAGNOSES

The final diagnosis of the patient was Shwachman-Diamond syndrome complicated by cirrhosis, portal hypertension and resulting esophageal varices.

## TREATMENT

The patient was treated with pancreatic enzyme replacement for pancreatic insufficiency due to Shwachman-Diamond syndrome. The esophageal varices were treated with band ligation without further bleeding.

## OUTCOME AND FOLLOW-UP

The patient continues to have need for pancreatic enzyme replacement. He has been referred for evaluation for liver transplantation due to cirrhosis.

## DISCUSSION

Typical clinical features of SDS include EPI, neutropenia associated with bone marrow hypoplasia, anemia, skeletal abnormalities, diarrhea, and poor growth; hepatic involvement is less commonly reported<sup>[4,5]</sup>. The spectrum of liver involvement associated with SDS includes asymptomatic elevation of serum transaminase levels, hepatomegaly, fatty-infiltration, and varying degrees of hepatic fibrosis, including cirrhosis.

Biochemical hepatic abnormalities are a common finding in SDS patients, but are limited to elevation in aminotransferase levels; serum bilirubin, alkaline phosphatase,

and gamma glutamyltransferase levels are typically normal<sup>[2,4-11]</sup>. There are five studies that have assessed liver involvement in nearly 140 SDS patients, the overall incidence of elevated aminotransferase levels in these studies ranged from 57% to 100%<sup>[2,7,9-11]</sup>. Mild aminotransferase elevation (< 5X the upper limit of normal) was reported in 38% to 84% of patients<sup>[2,9,10]</sup>. In patients followed longitudinally, normalization of transaminase levels was seen in 56% to 67%, improvement in 33%, and no significant change in 11%<sup>[2,9]</sup>. Three studies reported improvement in aminotransferase levels with increasing age<sup>[7,10,11]</sup>. Mack, *et al*<sup>[7]</sup>, reported that transaminase levels were highest before 2 years of age and normalized over time<sup>[10]</sup>. Similarly, Toivianen-Salo, *et al*<sup>[11]</sup>, reported that transaminase levels were highest in early childhood and normalized by 5-years of age<sup>[11]</sup>. A pattern that mirrors the gradual improvement in pancreatic function seen in patients with SDS.

Hepatomegaly is also a well described finding in SDS, reported in 4% to 62% of affected patients<sup>[2,7,8,10,11]</sup>. The liver tends to be mildly enlarged, although massive hepatomegaly can be seen<sup>[7]</sup>. Hepatomegaly is a more common finding in younger children and tends to normalize in most by 3-years of age (85%-86%), similar to the pattern seen for aminotransferase levels<sup>[2,11]</sup>. Histologic abnormalities on liver biopsy include varying degrees and combinations of steatosis, cellular inflammation, and fibrosis. Patients with hepatomegaly show the same spectrum of histologic findings as those without hepatomegaly<sup>[8,10]</sup>. Steatosis has been reported as microvesicular, macrovesicular, and mixed micro- and macrovesicular. Hepatic steatosis is thought to arise secondary to malnutrition or infection<sup>[2]</sup>. Inflammatory cell infiltrate tends to be mild and localized to the portal and periportal areas. Scarring is frequently reported as portal or periportal fibrosis, and less commonly bridging fibrosis. Cirrhosis has rarely been reported in association SDS, with no reports in over 50 years<sup>[4,5]</sup>. In a review by Bodian *et al*<sup>[4]</sup>, five children were described with SDS and cirrhosis, which was discovered at autopsy in all cases<sup>[4]</sup>. Four of the children were between the ages of 12 years and 14 years, the other child was only 2 years old, and was described as having "early cirrhosis".

The pancreas and liver share a common embryonic origin and precursor cells of these organs may share many phenotypical and functional traits, which may help explain why pancreatic and hepatic function both improve over time in patients with SDS<sup>[11]</sup>. However, the mechanism of improvement remains unclear.

## CONCLUSION

We report a child with SDS discovered to have cirrhosis at an extremely early age; extensive investigation failed to reveal an etiology other than SDS. It is important for Pediatric health care providers to recognize that children with SDS may have hepatic involvement which tends to be mild and improves or resolves with age. Rarely, more severe hepatic disease can occur that will require evaluation by a Pediatric Gastroenterologist. This information may be beneficial to the primary care provider in the care of children with SDS.

## REFERENCES

- 1 **Kusick VA.** Shwachman-Diamond Syndrome; SDS. Omim, 4 June 1986. web. 3 May 2017.
- 2 **Aggett PJ,** Cavanagh NP, Matthew DJ, Pincott JR, Sutcliffe J, Harries JT. Shwachman's syndrome. A review of 21 cases. *Arch Dis Child* 1980; **55**: 331-347 [PMID: 7436469 DOI: 10.1136/adc.55.5.331]
- 3 **Shwachman H,** Diamond LK, Oski FA, Khaw KT. The syndrome of pancreatic insufficiency and bone marrow dysfunction. *J Pediatr* 1964; **65**: 645-663 [PMID: 14221166 DOI: 10.1016/S0022-3476(64)80150-5]
- 4 **Bodian M,** Sheldon W, Lightwood R. Congenital hypoplasia of the exocrine pancreas. *Acta Paediatr* 1964; **53**: 282-293 [PMID: 14158482 DOI: 10.1111/j.1651-2227.1964.tb07237.x]
- 5 **Liebman WM,** Rosental E, Hirshberger M, Thaler MM. Shwachman-Diamond syndrome and chronic liver disease. *Clin Pediatr (Phila)* 1979; **18**: 695-696, 698 [PMID: 498691 DOI: 10.1177/000992287901801106]
- 6 **Mäki M,** Sorto A, Hallström O, Visakorpi JK. Hepatic dysfunction and dysgammaglobulinaemia in Shwachman-Diamond syndrome. *Arch Dis Child* 1978; **53**: 693-694 [PMID: 708113 DOI: 10.1136/adc.53.8.693-b]
- 7 **Mack DR,** Forstner GG, Wilschanski M, Freedman MH, Durie PR. Shwachman syndrome: exocrine pancreatic dysfunction and variable phenotypic expression. *Gastroenterology* 1996; **111**: 1593-1602 [PMID: 8942739 DOI: 10.1016/S0016-5085(96)70022-7]
- 8 **Wilschanski M,** van der Hoeven E, Phillips J, Shuckett B, Durie P. Shwachman-Diamond syndrome presenting as hepatosplenomegaly. *J Pediatr Gastroenterol Nutr* 1994; **19**: 111-113 [PMID: 7965460 DOI: 10.1097/00005176-199407000-00019]
- 9 **Cipolli M,** D'Orazio C, Delmarco A, Marchesini C, Miano A, Mastella G. Shwachman's syndrome: pathomorphosis and long-term outcome. *J Pediatr Gastroenterol Nutr* 1999; **29**: 265-272 [PMID: 10467990 DOI: 10.1097/00005176-199909000-00006]

- 10 **Ginzberg H**, Shin J, Ellis L, Morrison J, Ip W, Dror Y, Freedman M, Heitlinger LA, Belt MA, Corey M, Rommens JM, Durie PR. Shwachman syndrome: phenotypic manifestations of sibling sets and isolated cases in a large patient cohort are similar. *J Pediatr* 1999; **135**: 81-88 [PMID: [10393609](#) DOI: [10.1016/S0022-3476\(99\)70332-X](#)]
- 11 **Toiviainen-Salo S**, Durie PR, Numminen K, Heikkilä P, Marttinen E, Savilahti E, Mäkitie O. The natural history of Shwachman-Diamond syndrome-associated liver disease from childhood to adulthood. *J Pediatr* 2009; **155**: 807-811.e2 [PMID: [19683257](#) DOI: [10.1016/j.jpeds.2009.06.047](#)]



Published By Baishideng Publishing Group Inc  
7041 Koll Center Parkway, Suite 160, Pleasanton, CA 94566, USA  
Telephone: +1-925-2238242  
Fax: +1-925-2238243  
E-mail: [bpgoffice@wjgnet.com](mailto:bpgoffice@wjgnet.com)  
Help Desk: <https://www.f6publishing.com/helpdesk>  
<https://www.wjgnet.com>

