

Initial experience of Ga-68 prostate-specific membrane antigen positron emission tomography/computed tomography imaging in evaluation of biochemical recurrence in prostate cancer patients

ABSTRACT

Gallium-68 labeled prostate-specific membrane antigen (Ga-68 PSMA) ligand (HBED-CC) is a novel tracer used for prostate cancer imaging. The aim of the study was to investigate the performance of Ga-68 PSMA positron emission tomography/computed tomography (PET/CT) in patients with biochemical recurrence (BCR) after definitive treatment. Scans of 96 consecutive patients were analyzed. Sixty-two patients received external beam radiotherapy, 34 underwent radical prostatectomy (RP), and 20 patients were on androgen deprivation therapy. Patients with prostate-specific antigen (PSA) level >0.2 ng/mL following RP and PSA rise by 2 ng/mL or more above the nadir PSA following RT (Phoenix criteria) was considered as BCR, respectively. All patients underwent contrast-enhanced PET/CT after injection of 67–111 MBq Ga-68 PSMA ligand. Detection rates were correlated with serum PSA level. Detection rate for nodal metastases was compared with CT. Results of the scan were validated by using either biopsy or follow-up imaging or clinical follow-up. Seventy-four (77%) patients showed abnormal finding in Ga-68 PSMA PET/CT. The median serum PSA level of the population was 5.5 ng/ml (range 0.2–123 ng/ml). The median PSA of the positive scans was higher than that of the negative scans (6 vs. 1.7 ng/ml) and was statistically significant ($P=0.001$ by Mann–Whitney U-test). In post-RP group, the detection rates were 23%, 50%, and 82% for PSA <1, 1–2, and >2 ng/ml, respectively. For post-RT, the detection was 86%, 85%, and 95% for PSA 2–5, 5.1–10, and >10 ng/ml, respectively. PSMA PET/CT revealed nodal metastases in 52 (54%) patients while CT showed pathological nodes only in 27 (28%) patients. Overall PSMA PET/CT revealed more number of nodes than CT (111 vs. 48 nodal station). PSMA PET/CT showed relapse in prostate/prostatic bed in 26 (27%) patients, nodal metastases in 50 (52%), skeletal metastases in 20 (21%), and other sites in 4 (4%) patients. Ga-68 PSMA PET/CT has high detection rate for localizing the site of recurrence in patients with biochemical failure and is superior to CT scan in the detection of nodal disease.

Keywords: Biochemical failure, biochemical recurrence, Gallium-68 Prostate-specific membrane antigen, positron emission tomography, prostate cancer

INTRODUCTION

Prostate cancer (PCa) is the second-most frequent cancer and sixth leading cause of cancer death in men worldwide.^[1] Reports from 13 different population-based cancer registries in India showed a significant increase in the incidence of PCa.^[2] Definitive treatment for nonmetastatic disease includes radical prostatectomy (RP) (with or without pelvic node dissection) or radiotherapy (RT) (with or without hormone therapy). About 35% of patients receiving definitive treatment present with rise in serum prostate-specific antigen (PSA) level (biochemical recurrence [BCR]) within 10 years of

ARAVINTHO NATARAJAN, ARCHI AGRAWAL, VEDANG MURTHY¹, GANESH BAKSHI², AMIT JOSHI³, NILENDU PURANDARE, SNEHA SHAH, AMEYA PURANIK, VENKATESH RANGARAJAN

Departments of Nuclear Medicine and Molecular Imaging, ¹Radiation Oncology, ²Surgical Oncology and ³Medical Oncology, Uro-Oncology Disease Management Group, Tata Memorial Hospital, Mumbai, Maharashtra, India

Address for correspondence: Dr. Venkatesh Rangarajan, Department of Nuclear Medicine and Molecular Imaging, Tata Memorial Hospital, E. Borges Road, Parel, Mumbai - 400 012, Maharashtra, India.
E-mail: drvrangarajan@gmail.com

This is an open access journal, and articles are distributed under the terms of the Creative Commons Attribution-NonCommercial-ShareAlike 4.0 License, which allows others to remix, tweak, and build upon the work non-commercially, as long as appropriate credit is given and the new creations are licensed under the identical terms.

For reprints contact: reprints@medknow.com

How to cite this article: Natarajan A, Agrawal A, Murthy V, Bakshi G, Joshi A, Purandare N, *et al.* Initial experience of Ga-68 prostate-specific membrane antigen positron emission tomography/computed tomography imaging in evaluation of biochemical recurrence in prostate cancer patients. *World J Nucl Med* 2019;18:244-50.

Submission: 06-May-18, **Accepted:** 12-Jun-18

Access this article online	
Website: www.wjnm.org	Quick Response Code 

DOI: 10.4103/wjnm.WJNM_47_18	

treatment. Among them, one-third of patients progress to metastatic disease within 8 years.^[3]

The evaluation of patients with BCR includes calculation of PSA doubling time, imaging, and TRUS biopsy. Conventional imaging used for evaluation of BCR, such as abdominal and pelvic computed tomography (CT), magnetic resonance imaging (MRI), and bone scan have poor sensitivity for detecting recurrence especially at low-PSA level. Until recently, only bone scintigraphy and F-18 or C-11 Choline positron emission tomography/CT (PET/CT) scan (Choline PET) were the molecular imaging recommended by cancer societies for evaluation of BCR.^[4] The yield of a bone scan is very poor unless the patient is symptomatic for bone pain or the PSA is more than 40 ng/mL.^[5] Choline PET was previously used extensively for detecting disease in BCR, but studies have demonstrated limited sensitivity and specificity particularly in patients with PSA levels below 3 ng/mL.^[6,7]

Recently, Gallium-68 Prostate-specific membrane antigen PET/CT (Ga-68 PSMA PET/CT) has shown promising potential in patients with BCR. PSMA is a transmembrane glycoprotein that is found on prostate epithelial cells, the small intestine, renal tubular cells, celiac ganglia, and salivary glands, but the expression is about 100-fold–1000-fold higher in PCa than in benign tissue.^[8,9] Ga-68 PSMA PET/CT uses PSMA targeting ligand (Glu-urea-Lys (Ahx) conjugated through a acyclic radiometal chelator (HBED-CC), to the radioisotope Ga-68. This retrospective study was performed with an aim to calculate the detection rate of Ga-68 PSMA PET/CT in BCR and correlate it with serum PSA level. The detection rate of Ga-68 PSMA PET/CT for nodal metastases was compared to CT scan.

MATERIALS AND METHODS

Patients

Data of all PCa patients (from January 2014 to December 2017) with BCR following RP or RT who underwent Ga-68 PSMA PET/CT were extracted from institution's database. Patients with PSA level ≥ 0.2 ng/mL following RP and PSA rise by 2 ng/mL or more above the nadir PSA following RT (Phoenix criteria) was considered as BCR, respectively. Patients who were on hormonal treatment at the time of Ga-68 PSMA PET/CT were also included. A total of 96 patients were eligible for analysis. This single institute retrospective study was approved by IRB, and a waiver of consent was obtained.

Synthesis of tracer and acquisition of positron emission tomography/computed tomography

Ga-68 was obtained from a ⁶⁸Ge/⁶⁸Ga radionuclide generator (iTG generator) using dilute Hydrochloric acid (0.05N) as eluent. Labeling with the peptide (PSMA-HBED-CC) was

done by using fluidic labeling module (iQS). Radiochemical purity (RCP) was tested using instant thin layer chromatography. Radiopharmaceutical was injected only if RCP was $>95\%$.

No specific preparation was made for PSMA PET except for 4 h fasting before the scan since all patients underwent simultaneous contrast-enhanced CT scan. PET/CT acquisition was done on Philips Medical Systems, GEMINI TOF 64. Tracer was administered intravenously 60 min before the study and at a dose of 67–111 MBq. CT was acquired in caudocranial direction with parameters of slice thickness-2 mm, pitch-0.83, voltage 120 kV, FOV 600 mm, rotation time-0.5 s, automated mA, and image matrix-512 \times 512. Eighty milliliters of low-osmolar nonionic intravenous contrast was administered in all eligible patients at a rate of 1.8 ml/s, and scan delay was 50 s. All PET scans were acquired in 3D-mode with an acquisition time of 2 min per bed position. Images were reconstructed iteratively using RAMLA algorithm.

Positron emission tomography/computed tomography image interpretation

Images were viewed on display system having extended brilliance workspace software version 4.5.3.40140 (Philips healthcare, cleveland, Ohio, USA), Philips healthcare. PET/CT studies were reviewed by two Nuclear Medicine Physicians. In case of discrepancy, a blind review by a third nuclear medicine physician was taken into consideration to reach a consensus. Focal increased uptake more than background corresponding to the anatomical structure (node, prostate/prostatic bed, and skeletal system) were considered positive for disease recurrence. For a node to be considered positive in CT, short axis measurement of 1 cm for oval and 8 mm for round node was taken as the threshold. PET/CT findings were validated by correlative imaging (CT/bone scan/MRI) or biopsy. In patients where correlative imaging or biopsy was not available, follow-up imaging or clinical follow-up was used for validation.

Statistical analysis

The data were represented as mean, median, or frequency (%) as appropriate. Demographic data were represented as mean or median. Detection rates were represented as frequency. The median PSA level of the positive scans and the negative scans were compared by using Mann–Whitney U-test. $P < 0.05$ was considered statistically significant.

RESULTS

Patient characteristics are shown in Tables 1 and 2. Of the total 96 patients, 34 were post-RP, 62 were post-RT, and 20 patients were on androgen deprivation therapy (ADT) at the time of PET/CT [Table 1]. The median PSA level of the population was 5.5 ng/ml [Table 2].

Detection efficiency of Gallium-68 prostate-specific membrane antigen positron emission tomography/computed tomography

Ga-68 PSMA PET/CT localized the site of recurrence in 74 (77%) patients [Table 3]. It revealed relapse in prostatic bed [Figure 1] in 26 (27%) patients, nodal metastases [Figure 2] in 50 (52%), skeletal metastases [Figure 3] in 20 (21%), and other visceral metastases [Figure 4] in 4 (4%) patients [Figure 5]. Statistically significant difference was noted between the median PSA level of the abnormal scans (6 ng/ml) and the normal scans (1.7 ng/ml) ($P = 0.001$ by Mann–Whitney U-test).

Comparison with computed tomography scan

Out of the total 52 patients, who were positive for nodal recurrence in Ga-68 PSMA PET/CT, only 27 patients were detected by CT scan, demonstrating incremental value for PET/CT in 46% of patients [Figure 6]. Overall Ga-68 PSMA PET/CT revealed more number of nodes than CT (111 vs. 48 nodal station).

Validation of results of Gallium-68 prostate-specific membrane antigen positron emission tomography/computed tomography scan

Out of the 74 patients that were positive for the PET scan, biopsy was done in five patients (7%), correlative imaging was available in 36 (49%), follow-up Ga-68 PSMA PET/CT scan in 11 (15%) [Figure 7], and clinical follow-up with serum PSA was available in 16 (22%). However, in 6 (8%) patients,

the PET scan results could not be validated due to lack of further data.

Detection rate in postradical prostatectomy and radiotherapy group

In the post-RP cohort, the detection rates for Ga-68 PSMA PET/CT at various PSA levels were 23%, 50%, and 82% for PSA <1, 1–2, and >2 ng/ml, respectively, with an overall detection rate of 56% [Figure 8]. Out of 14 patients, with nodal metastases detected by Ga-68 PSMA PET/CT, only 6 (43%) patients were positive in CT scan.

Overall detection rate of Ga-68 PSMA PET/CT for the post-RT group was 89%. Detection rates at various PSA levels were 86%, 85%, and 95% for PSA 2–5, 5.1–10, and >10 ng/ml, respectively [Figure 9]. Nodal recurrence was detected by Ga-68 PSMA PET/CT in 65% with an incremental value of 42% over CT.

DISCUSSION

Salvage treatments of BCR are effective when the PSA level at the time of treatment is low.^[10,11] Determining whether recurrence is local (within the prostate or prostatic bed), regional (pelvic), or distant (outside the pelvis) is critical when considering appropriate further treatment options. Conventional imaging modalities, CT, MRI, and bone scintigraphy have not been much useful for selecting patients

Table 1: Prior treatment

Prior treatment	No of patients
Total number of patients	96
Postradical prostatectomy	34
Postradiotherapy	62
On ADT at the time of scan	20

ADT: Androgen deprivation therapy

Table 2: Patient's characteristics

Patient characteristics	Median	Range
Age (years)	71	45-84
PSA level (ng/ml)	5.5	0.2-123
Gleason's score*	7	4-10

*Gleason's score was not available for 10 patients. PSA: Prostate-specific antigen

Table 3: Detection rate of gallium-68 Prostate-specific membrane antigen positron emission tomography/computed tomography

	PSMA PET positive	PSMA PET negative
Number of patients (%)	74 (77)	22 (23)
Median PSA level (ng/ml)	6	1.7

PSA: Prostate-specific antigen; PSMA PET: Prostate-specific membrane antigen positron emission tomography

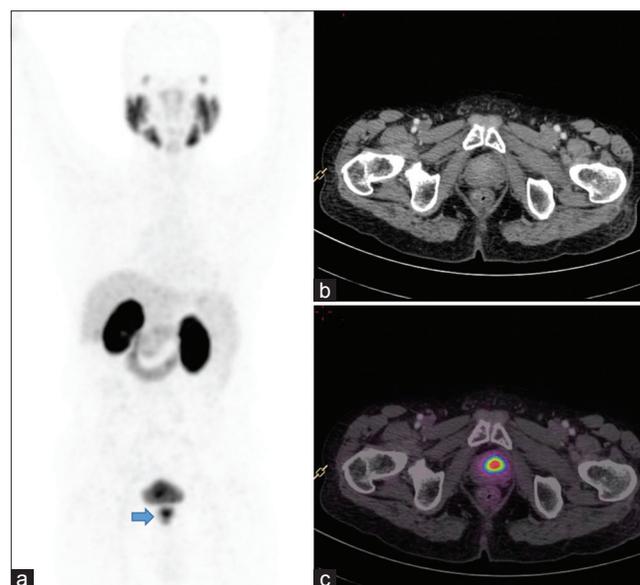

Figure 1: Recurrence in prostate: Patient presented with serum prostate-specific antigen of 3 ng/ml following radical external beam radiotherapy. Maximum intensity projection image (a) shows intense focal tracer uptake in the region of prostate (arrow). Axial view of CT (b) and Fused (c) images confirms the focal uptake in the prostate. Subsequently, the patient responded to salvage Brachytherapy and the serum prostate-specific antigen fell to 0.86 ng/ml

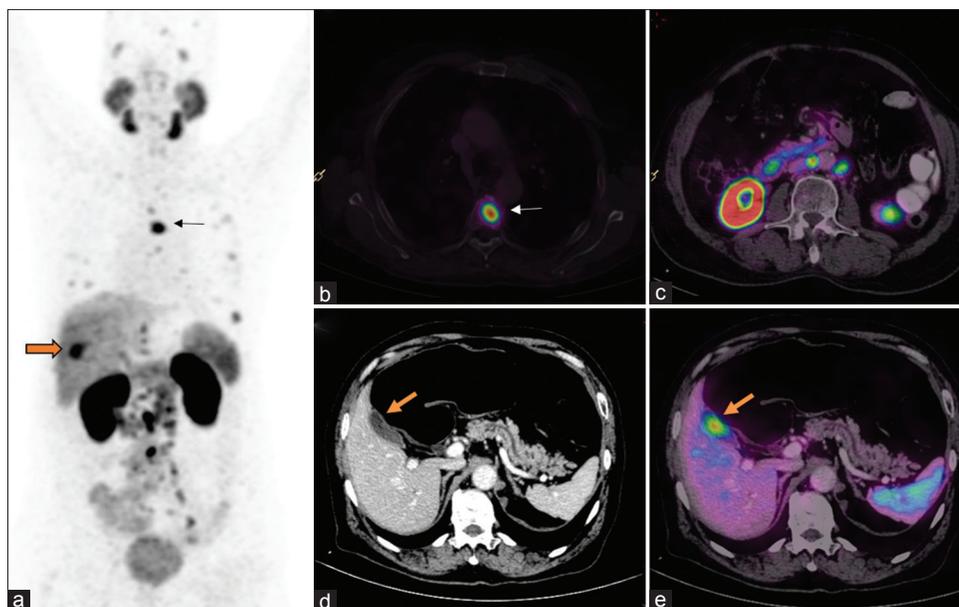

Figure 2: Nodal recurrence: Postexternal beam radiotherapy, the patient presented with serum prostate-specific antigen of 4 ng/ml. Whole body maximum intensity projection (a) image shows multiple focal tracer uptake in mediastinum, abdomen, and pelvis. Axial fusion images (c and e) show intense uptake in subcentimeter-sized retroperitoneal (block arrow) and mediastinal nodes (arrow), respectively. The size of all these nodes was not abnormal in CT (b and d). Patients were subsequently started on androgen deprivation therapy but progressed to castrate resistant disease

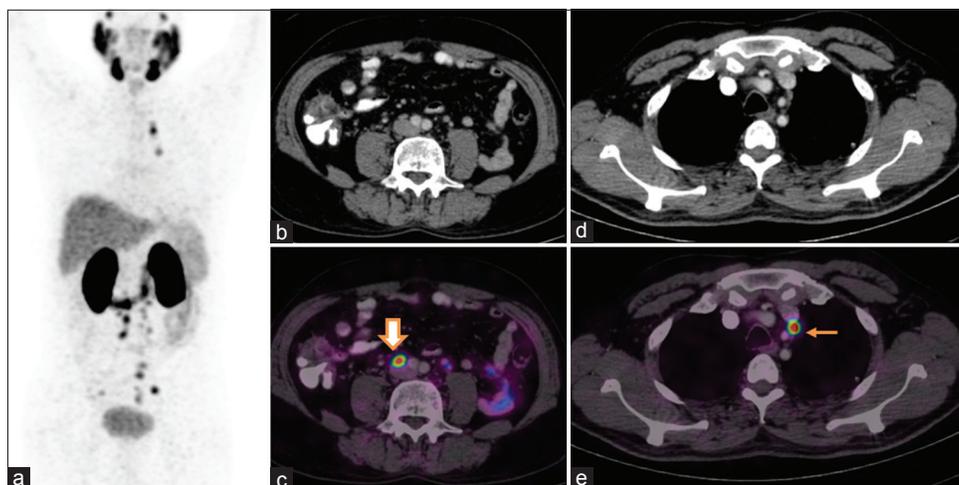

Figure 3: Skeletal metastases: Postexternal beam radiotherapy and adjuvant androgen deprivation therapy presented with prostate-specific antigen of 5.5 ng/ml. Maximum intensity projection images (a) show focal increased uptake in thorax, abdomen, and pelvis. The fused axial images reveal uptake in thoracic vertebrae (arrow) (b) and subcentimeter-sized retroperitoneal nodes (c). (Note: Increased tracer uptake noted in liver (block arrow) actually corresponds to gall bladder (d and e), and is not pathological but a physiological variant)

for salvage treatments, owing to their low-detection rate at low-PSA level.^[12] Threshold size used for defining metastatic node in CT/MRI varied in literature from 0.5 to 2 cm. In general, 1 cm in the short-axis nodal diameter for oval nodes and 0.8 cm for round nodes has been recommended as criteria for the diagnosis of lymph node metastases. A meta-analysis by Hövels *et al.* concluded that both CT and MRI performed poor in detecting nodal metastases in PCa patients with the pooled sensitivity of 42% (26%–56%, 95% confidence interval).^[13] Biopsy is recommended whenever possible, but it is invasive, and not all suspicious lesions can

be sampled. Hence, a whole body imaging which detects disease recurrence with high sensitivity in all sites is highly desirable. Ga-68 PSMA PET/CT is one such novel imaging modality which detects recurrence with high sensitivity.

In this study, Ga-68 PSMA PET/CT scan localized the disease in 77% of the patients (74 of 96). The detection rate reported in literature varies from 33% to 94%.^[14] One of the main reasons for such wide range reported is the difference in the median PSA of the population under study. In the post-RP cohort, our overall detection rate was 56% (19 of 34) with

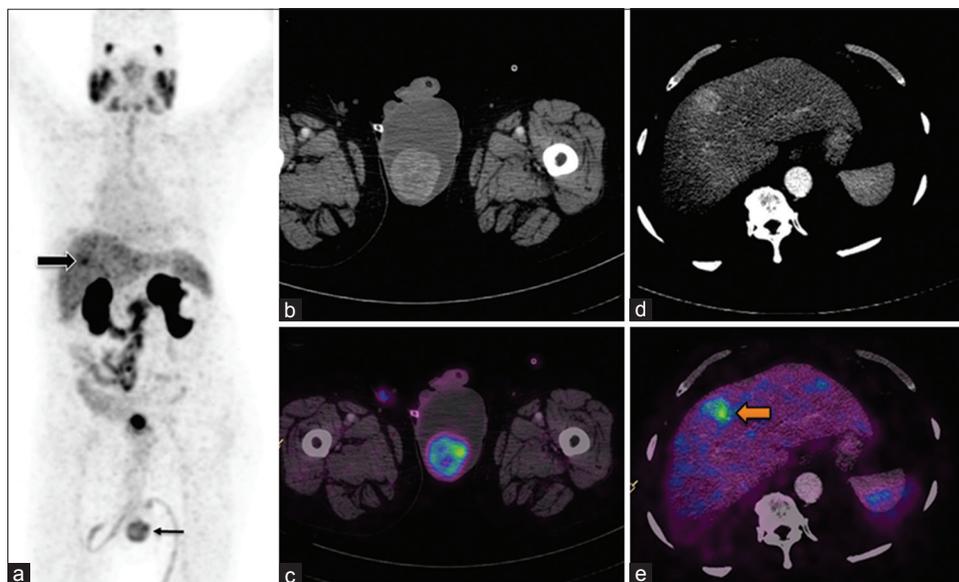

Figure 4: Visceral metastases: Following external beam radiotherapy, patient presented with scrotal swelling and rising prostate-specific antigen of 11.2 ng/ml. Maximum intensity projection (a) image show focal tracer uptake in liver (block arrow) and in scrotum (line arrow). Axial computed tomography (b) and fused images (c) show increased tracer uptake noted in the left testicular swelling. Images (d and e) show focal uptake in enhancing lesion in right lobe of liver. Subsequently, bilateral orchidectomy was done and the histopathology report confirmed metastatic adenocarcinoma and were positive for prostate-specific antigen in immunohistochemistry

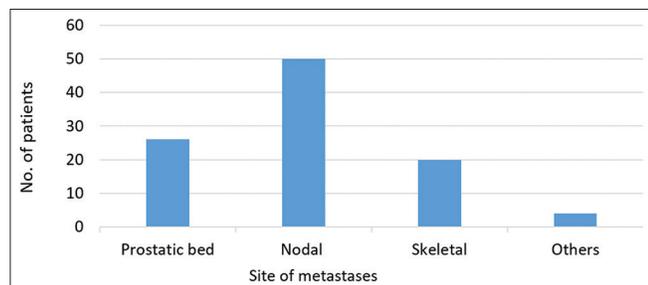

Figure 5: Histogram chart of number of patients with disease recurrence at various sites

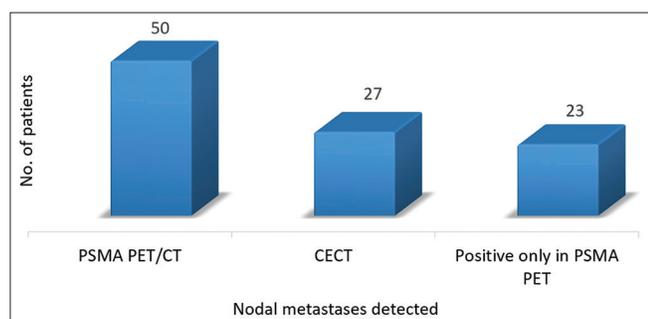

Figure 6: Comparison of detection rate of prostate-specific membrane antigen positron emission tomography/computed tomography and contrast-enhanced computed tomography for nodal metastases

median PSA level of the cohort being 2 ng/ml. The detection at various PSA level were 23%, 50%, and 82% for PSA <1, 1–2, and >2 ng/ml, respectively. Our results were relatively lower when compared to those reported by Eiber *et al.*^[15] Possible explanations could be small study population and influence of other independent variables such as PSA doubling time,

Gleason score, and surgical margin positivity which could not be analysed individually. However, similar results were also observed in studies which had smaller population.^[16,17] About half of the patients with nodal metastases identified in Ga-68 PSMA PET/CT in post-RP group were negative in CT scan by size criteria [Figures 2 and 7].

The detection rate for the post-RT was 89% (55 of 62) and the median PSA level of the population was 6.7 ng/ml. Only few studies investigated the detection efficacy of Ga-68 PSMA PET/CT in patients with BCR as defined by phoenix criteria following RT. Einspieler *et al.* had reported similar detection rate of 90.7% in 118 patients with BCR as defined by Phoenix criteria.^[18] The median PSA level (6.4) of their population was also similar to our cohort. The detection rate was higher for higher PSA level (i.e., 86%, 85%, and 95% for PSA 2–5, 5.1–10, and >10 ng/ml, respectively) as reported in literature. About 21% of the patients had relapse only in prostatic bed, and 10% had only regional node metastases. These patients were eligible for salvage treatment. For detecting nodal metastases, Ga-68 PSMA PET/CT had incremental value over CT in 42% (15 of 36) of the patients.

Due to the limited sensitivity of conventional imaging and slow progression of natural history of PCa, nomograms are generally used for predicting BCR and metastases.^[19] With the development of new sensitive imaging modalities such as Ga-68 PSMA PET/CT, there is a scope for the development of new nomograms. We believe earlier detection of relapse using PSMA PET may offer the option of further targeted

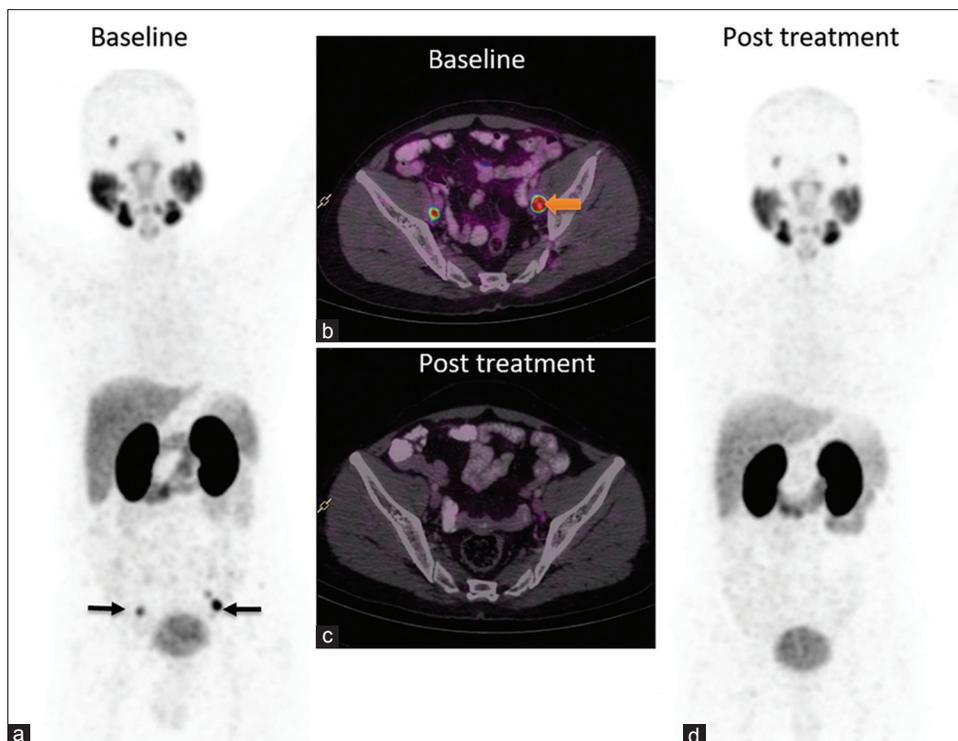

Figure 7: Postradical prostatectomy patient presented with prostate-specific antigen of 3 ng/ml. Whole body maximum intensity projection image (a) and fusion image (b) reveal intense uptake in subcentimeter-sized bilateral pelvic nodes (arrows). Following 6 months of androgen deprivation therapy, prostate-specific antigen decreased to 0.09 and follow-up prostate-specific membrane antigen positron emission tomography images (c and d) revealed complete resolution of prostate-specific membrane antigen expression in the pelvic nodes

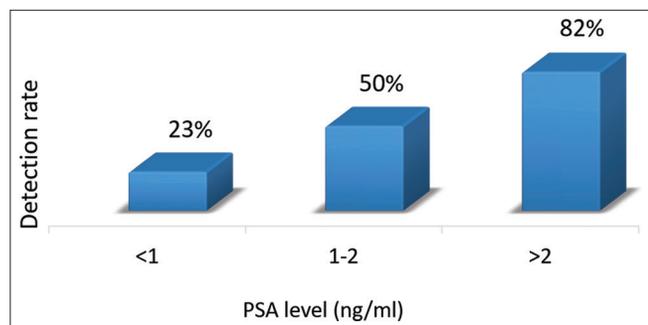

Figure 8: Frequency histogram of detection rate of prostate-specific membrane antigen positron emission tomography at various prostate-specific antigen level in postradical prostatectomy group

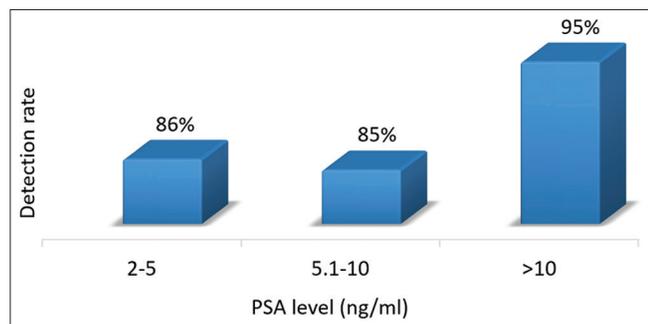

Figure 9: Frequency histogram of detection rate of prostate-specific membrane antigen positron emission tomography at various prostate-specific antigen level in postradical prostatectomy group

therapy with curative intent. Metastases identified in PSMA PET could be treated by novel treatment like PSMA-based radionuclide therapy, especially in patients not responding to conventional treatment.^[20]

One of the main limitations of our study is histopathological correlation was not done in all patients to confirm the disease recurrence. Furthermore, the effect of ADT, Gleason's score, and PSA kinetic could not be analyzed due to small number of patient and lack of data.

CONCLUSION

Ga-68 PSMA PET/CT has high detection rate for identifying disease recurrence and can detect recurrence in prostate/prostatic bed, nodes, skeletal system, and other viscera. Serum PSA level at the time of scan has positive correlation to the scan finding. For detecting nodal metastases, Ga-68 PSMA PET/CT is superior to CT scan.

Financial support and sponsorship

Nil.

Conflicts of interest

There are no conflicts of interest.

REFERENCES

1. Ferlay J, Shin HR, Bray F, Forman D, Mathers C, Parkin DM, *et al.* Estimates of worldwide burden of cancer in 2008: GLOBOCAN 2008. *Int J Cancer* 2010;127:2893-917.
2. Jain S, Saxena S, Kumar A. Epidemiology of prostate cancer in India. *Meta Gene* 2014;2:596-605.
3. Bruce JY, Lang JM, McNeel DG, Liu G. Current controversies in the management of biochemical failure in prostate cancer. *Clin Adv Hematol Oncol* 2012;10:716-22.
4. Cornford P, Bellmunt J, Bolla M, Briers E, De Santis M, Gross T, *et al.* EAU-ESTRO-SIOG guidelines on prostate cancer. Part II: Treatment of relapsing, metastatic, and castration-resistant prostate cancer. *Eur Urol* 2017;71:630-42.
5. Cher ML, Bianco FJ Jr., Lam JS, Davis LP, Grignon DJ, Sakr WA, *et al.* Limited role of radionuclide bone scintigraphy in patients with prostate specific antigen elevations after radical prostatectomy. *J Urol* 1998;160:1387-91.
6. Beer AJ, Eiber M, Souvatzoglou M, Schwaiger M, Krause BJ. Radionuclide and hybrid imaging of recurrent prostate cancer. *Lancet Oncol* 2011;12:181-91.
7. Castellucci P, Ceci F, Graziani T, Schiavina R, Brunocilla E, Mazarrotto R, *et al.* Early biochemical relapse after radical prostatectomy: Which prostate cancer patients may benefit from a restaging 11C-choline PET/CT scan before salvage radiation therapy? *J Nucl Med* 2014;55:1424-9.
8. Bařinka C, Rojas C, Slusher B, Pomper M. Glutamate carboxypeptidase II in diagnosis and treatment of neurologic disorders and prostate cancer. *Curr Med Chem* 2012;19:856-70.
9. Sweat SD, Pacelli A, Murphy GP, Bostwick DG. Prostate-specific membrane antigen expression is greatest in prostate adenocarcinoma and lymph node metastases. *Urology* 1998;52:637-40.
10. Trock BJ, Han M, Freedland SJ, Humphreys EB, DeWeese TL, Partin AW, *et al.* Prostate cancer-specific survival following salvage radiotherapy vs. observation in men with biochemical recurrence after radical prostatectomy. *JAMA* 2008;299:2760-9.
11. Amling CL, Lerner SE, Martin SK, Slezak JM, Blute ML, Zincke H. Deoxyribonucleic acid ploidy and serum prostate specific antigen predict outcome following salvage prostatectomy for radiation refractory prostate cancer. *J Urol* 1999;161:857-62.
12. Kane CJ, Amling CL, Johnstone PA, Pak N, Lance RS, Thrasher JB, *et al.* Limited value of bone scintigraphy and computed tomography in assessing biochemical failure after radical prostatectomy. *Urology* 2003;61:607-11.
13. Hövels AM, Heesackers RA, Adang EM, Jager GJ, Strum S, Hoogeveen YL, *et al.* The diagnostic accuracy of CT and MRI in the staging of pelvic lymph nodes in patients with prostate cancer: A meta-analysis. *Clin Radiol* 2008;63:387-95.
14. Fitzpatrick C, Lynch O, Marignol L. ⁶⁸Ga-PSMA-PET/CT has a role in detecting prostate cancer lesions in patients with recurrent disease. *Anticancer Res* 2017;37:2753-60.
15. Eiber M, Maurer T, Souvatzoglou M, Beer AJ, Ruffani A, Haller B, *et al.* Evaluation of hybrid ⁶⁸Ga-PSMA ligand PET/CT in 248 patients with biochemical recurrence after radical prostatectomy. *J Nucl Med* 2015;56:668-74.
16. Lengana T, van de Wiele C, Lawal I, Maes A, Ebenhan T, Boshomane T, *et al.* ⁶⁸Ga-PSMA-HBED-CC PET/CT imaging in black versus white South African patients with prostate carcinoma presenting with a low volume, androgen-dependent biochemical recurrence: A prospective study. *Nucl Med Commun* 2018;39:179-85.
17. Morigi JJ, Stricker PD, van Leeuwen PJ, Tang R, Ho B, Nguyen Q, *et al.* Prospective comparison of 18F-fluoromethylcholine versus ⁶⁸Ga-PSMA PET/CT in prostate cancer patients who have rising PSA after curative treatment and are being considered for targeted therapy. *J Nucl Med* 2015;56:1185-90.
18. Einspieler I, Rauscher I, Düwel C, Krönke M, Rischpler C, Habl G, *et al.* Detection efficacy of hybrid ⁶⁸Ga-PSMA ligand PET/CT in prostate cancer patients with biochemical recurrence after primary radiation therapy defined by phoenix criteria. *J Nucl Med* 2017;58:1081-7.
19. Cooperberg MR, Hilton JF, Carroll PR. The CAPRA-S score: A straightforward tool for improved prediction of outcomes after radical prostatectomy. *Cancer* 2011;117:5039-46.
20. Ferdinandus J, Violet J, Sandhu S, Hofman MS. Prostate-specific membrane antigen theranostics: Therapy with lutetium-177. *Curr Opin Urol* 2018;28:197-204.