

Sarcopenia and cognitive impairment in liver cirrhosis: A viewpoint on the clinical impact of minimal hepatic encephalopathy

Silvia Nardelli, Stefania Gioia, Jessica Faccioli, Oliviero Riggio, Lorenzo Ridola

ORCID number: Silvia Nardelli (0000-0002-7038-9539); Stefania Gioia (0000-0002-3940-4390); Jessica Faccioli (0000-0001-6960-9701); Oliviero Riggio (0000-0000-2241-3223); Lorenzo Ridola (0000-0002-8596-2609).

Author contributions: Nardelli S and Ridola L drafted the article; Nardelli S, Riggio O and Ridola L contributed to critical revision of the article for important intellectual content; Gioia S and Faccioli J contributed to acquisition of data; Ridola L contributed to conception and design; Riggio O and Ridola L contributed to final approval of the article.

Conflict-of-interest statement: There are no conflicts of interest arising from this work.

Open-Access: This article is an open-access article which was selected by an in-house editor and fully peer-reviewed by external reviewers. It is distributed in accordance with the Creative Commons Attribution Non Commercial (CC BY-NC 4.0) license, which permits others to distribute, remix, adapt, build upon this work non-commercially, and license their derivative works on different terms, provided the original work is properly cited and the use is non-commercial. See: <http://creativecommons.org/licenses/by-nc/4.0/>

Manuscript source: Invited manuscript

Received: July 2, 2019

Peer-review started: July 2, 2019

First decision: August 2, 2019

Silvia Nardelli, Stefania Gioia, Jessica Faccioli, Oliviero Riggio, Lorenzo Ridola, Department of Translational and Precision Medicine, “Sapienza” University of Rome, Rome 00185, Italy

Corresponding author: Lorenzo Ridola, MD, PhD, Doctor, Department of Translational and Precision Medicine, “Sapienza” University of Rome, viale dell’Università 37, Rome 00185, Italy. lorenzo.ridola@uniroma1.it
Telephone: +39-773-6556155
Fax: +39-773-6556155

Abstract

Minimal hepatic encephalopathy (MHE) represents the mildest type of hepatic encephalopathy (HE). MHE is considered as a preclinical stage of HE and is part of a wide spectrum of typical neurocognitive alterations characteristic of patients with liver cirrhosis, particularly involving the areas of attention, alertness, response inhibition, and executive functions. MHE can be detected by testing the patients’ psychometric performance, attention, working memory, psychomotor speed, and visuospatial ability, as well as by means of electrophysiological and other functional brain measures. MHE is very frequent, affecting from 20% up to 80% of patients tested, depending of the diagnostic tools used. Although subclinical, MHE is considered to be clinically relevant. In fact, MHE has been related to the patients’ falls, fitness to drive, and working ability. As a consequence, MHE affects the patients and caregivers lives by altering their quality of life and even their socioeconomic status. Recently sarcopenia, a very common condition in patients with advanced liver disease, has been shown to be strictly related to both minimal and overt HE. Aim of this review is to summarize the most recently published evidences about the emerging relationship between sarcopenia and cognitive impairment in cirrhotic patients and provide suggestions for future research.

Key words: Minimal hepatic encephalopathy; Cognitive impairment; Sarcopenia; Muscle alterations; Cirrhosis

©The Author(s) 2019. Published by Baishideng Publishing Group Inc. All rights reserved.

Core tip: Minimal hepatic encephalopathy (MHE) represents the mildest type of hepatic encephalopathy, is very frequent, affecting from 20% up to 80% of patients tested, depending of the diagnostic tools used and has been related to the patients’ falls, fitness to drive, and working ability. As a consequence, MHE affects the patients and caregivers lives by altering their quality of life and even their socioeconomic status. Sarcopenia has

Revised: August 8, 2019
Accepted: August 24, 2019
Article in press: August 2, 2019
Published online: September 21, 2019

P-Reviewer: Li LJ, Lv Y, Shi YJ
S-Editor: Yan JP
L-Editor: A
E-Editor: Ma YJ



been recently proposed as a risk factor for both minimal and overt Hepatic Encephalopathy. Aim of this review is to summarize the most recently published evidences about the emerging relationship between sarcopenia and cognitive impairment.

Citation: Nardelli S, Gioia S, Faccioli J, Riggio O, Ridola L. Sarcopenia and cognitive impairment in liver cirrhosis: A viewpoint on the clinical impact of minimal hepatic encephalopathy. *World J Gastroenterol* 2019; 25(35): 5257-5265

URL: <https://www.wjgnet.com/1007-9327/full/v25/i35/5257.htm>

DOI: <https://dx.doi.org/10.3748/wjg.v25.i35.5257>

THE BURDEN OF MINIMAL HEPATIC ENCEPHALOPATHY IN LIVER CIRRHOSIS

Hepatic encephalopathy (HE) is a complex neurological syndrome caused by liver failure and shunting of the portal blood into the systemic circulation. HE produces a wide and complex spectrum of nonspecific neurological and psychiatric manifestations^[1]. In its milder expression, the so called minimal HE (MHE)^[2,3], the manifestations are subclinical and detectable only by means of psychometric testing as well as electrophysiological and other functional brain measures^[4,5]. Depending on the population studied and the diagnostic tool used, MHE ranges between 20% and 80% and thus, may be considered the most complication of liver cirrhosis^[6-11]. Although subclinical, MHE involves the areas of attention, alertness, response inhibition, and executive functions as well as the working memory, psychomotor speed, and visuospatial ability^[12-15].

Depending on the population studied and the diagnostic tool used, MHE can be detected in 20%-80% of patients with cirrhosis, MHE is considered as a pre-clinical stage of HE and is part of a wide spectrum of typical neurocognitive alterations in liver cirrhosis, particularly involving the areas of attention, alertness, response inhibition, and executive functions. Although these typical characteristics of MHE reduce the safety and quality of life of patients with cirrhosis together with their caregivers, they are difficult to detect from the clinical point of view. The optimal diagnostic criteria for MHE remain controversial, also because an essential condition for MHE diagnosis is the correct standardization of the tests used by age, education and also employment of the patient. To overcome the difficulties in the execution of complex psychometric batteries, which may require specialist staff for their administration, are time and money consuming, other techniques have been proposed, such as the critical flicker frequency, the smooth pursuit eye movement, and the use of cognitive evoked potentials. Computerized psychometric tests, including the scan test and the inhibitory control test (ICT), which may be more specific and repeatable, have also been proposed. An electroencephalogram is also useful for detecting conditions MHE, especially if a spectral analysis is carried out. A comprehensive summary on the clinical manifestations and diagnosis of MHE has been recently published by our group^[12,16].

Low quality of life, falls, sleep disorders, erectile dysfunction in males, impairment in fitness to drive and car accident incidence have been found to be more frequent in patients with MHE than in those without. Moreover, MHE by reducing the patients' working capacity, may affects their socioeconomic status^[16,17]. Finally, MHE is a clear risk factor for the development of overt HE and for its recurrence, leading to frequent hospitalization of the patients. In summary, MHE, despite subclinical is a burden for the patients and their caregivers, which results in the use of more health care resource than other manifestations of liver disease^[6,18-21]. Recently, a strong statistical correlation between muscle alterations, sarcopenia and myosteatosis, and MHE was found^[22-25]. A first consequence of this observation is that muscle alterations should be investigated in all patients with cirrhosis and cognitive impairment.

PREVALENCE AND CAUSE OF SARCOPENIA IN LIVER CIRRHOSIS

In cirrhotic patients, sarcopenia has been assessed by different techniques such as anthropometry (Triceps-Skinfold-Thickness or Mid-Arm-Muscle-Circumference), the

bioelectrical impedance analysis and the dual-energy X-ray. The functional consequence of sarcopenia is estimable by the Hand Grip or other more composite tests such the six-minute walk test^[26-30]. Moreover, some evidences showed that patients with cirrhosis may develop simultaneously loss of skeletal muscle and gain of intermuscular and intramuscular fat, denominated 'myosteatorsis'^[31].

The gold standard to quantify muscle mass is to date represented by the computed tomography (CT) and magnetic resonance image (MRI) analysis^[32-34]. The CT scan, by using muscle attenuation, is indirectly able to measure muscle fat infiltration and to add informations not only on quantity but also on the quality of muscle tissue^[31,35]. MRI is able to quantify the muscle mass and the fat free muscle mass^[36]. These diagnostic tools are certainly limited by cost, radiation exposure and logistic concerns^[37]. Nevertheless, a CT or MR scan is often performed in cirrhotic patient for clinical reasons, such as the suspicion of hepatocellular carcinoma or portal vein thrombosis. In these patients, sarcopenia can be easily assessed by validated softwares such as SliceOmatic V4.2 software (Tomovision, Montreal, Quebec, Canada), which enables specific tissue demarcation by using previously reported Hounsfield unit (HU) thresholds^[38], as shown in **Figure 1**. Skeletal muscle is identified and quantified by HU thresholds of -29 to +150 as previously described^[34] and with these specific HU thresholds, measurements of the SMI are not influenced by the presence of ascites. Cross-sectional areas (cm²) were automatically computed by summing tissue pixels and multiplying by pixel surface area. Muscle cross-sectional area was normalized for stature (cm²/m²) to obtain the L3 Skeletal Muscle Index (L3 SMI). Sarcopenia was defined according to previously validated cutoff values in cirrhotic patients: L3 SMI: < 39 cm²/m² for females and < 50 cm²/m² for males^[26]. The following HU thresholds were used for adipose tissues: -190 to -30 for subcutaneous and intermuscular adipose tissue^[39], and -150 to -50 for visceral adipose tissue^[40].

Since muscle attenuation indirectly measures fat infiltration in muscles, mean muscle attenuation in HU was reported for the entire muscle area from the same image used to calculate L3 SMI. To define myosteatorsis, we used cutoff values that have been previously associated with mortality: < 41 HU in patients with a body mass index (BMI) up to 24.9, and < 33 in those with a BMI ≥ 25^[27,31].

Using these cut off, sarcopenia, with a prevalence ranging between 65 and 90%, has to be considered a very common condition in patients with advanced liver disease^[41]. The severity and prevalence of sarcopenia correlates with Child-Pugh's Class^[42] and, when added to model for end-stage liver disease (MELD) score, sarcopenia has been shown to improve the prediction of the patients' survival^[22,23]. Sarcopenia contributes to fatigue, limits exercise tolerance and may have a heavy burden on performance status and activities of daily living^[24]. Multiple factors are involved in sarcopenia development. In liver disease dietary intake may be inadequate to the energy expenditure; nutrient absorption compromised and substrate utilization impaired^[25]. Moreover, malabsorption, altered metabolism, hormonal factors, hyperammonemia, may also play a role.

SARCOPENIA AND HE

In Addition to the prognostic impact^[32,43,44], sarcopenia is related to several complications of cirrhosis^[45-49], including overt HE^[22-24,38,50]. The pathophysiological background supporting the relationship between muscle depletion and HE origins from the involvement of muscle tissue in ammonia metabolism and trafficking (**Figure 2**). Ammonia plays a central role in the pathogenesis of cognitive impairment of cirrhosis. Its concentrations is increased because of the inability of the impaired liver in removing ammonia through urea synthesis due to liver failure and porto-systemic shunts. Skeletal muscle may plays a compensatory role in ammonia clearance^[49,50] through glutamine-synthase, which metabolize ammonia into glutamine. Consequently, a muscle depletion may favor the ammonia accumulation. Furthermore, any catabolic increases the glutamine release from muscle. Glutamine metabolism in the small intestine and the kidney to glutamic acid and ammonia, may contribute to the appearance of ammonia in portal circulation where, due to liver failure and the shunts may lead the whole-body ammonia availability^[49,51]. Moreover, on the other hand, ammonia impairs muscle protein synthesis in part through the up regulation of myostatin production^[52], that is upregulated because skeletal muscle removes large quantities of ammonia from the circulation^[53]. Finally, the mitochondrial dysfunction increases reactive oxygen species bringing to autophagy and muscle damage. Therefore, hyperammonemia may be considered the trigger of a vicious circle: By one side the occurrence of hyperammonemia is a consequence of sarcopenia due to the inability of the depleted muscle to metabolize ammonia, on the

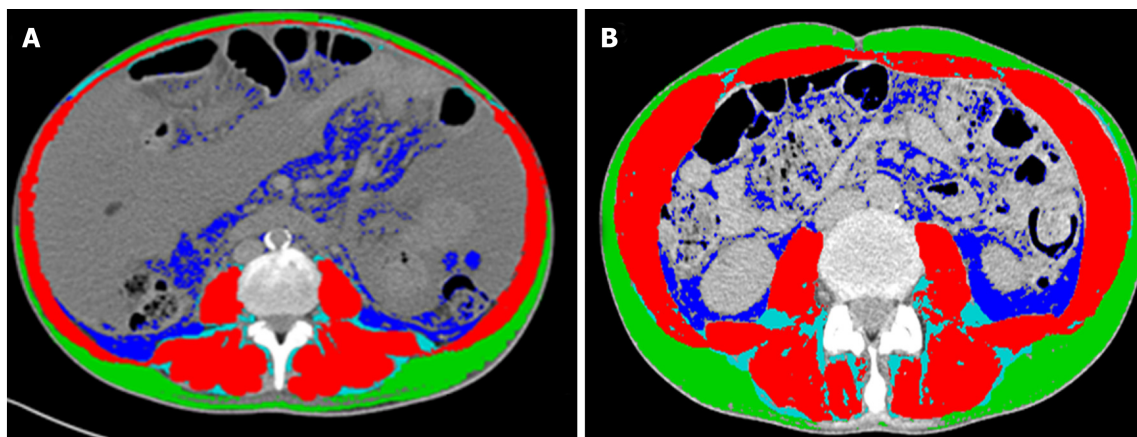

Figure 1 Computed tomography images used for the muscularity assessment of patients with cirrhosis. Comparison of two cirrhotic patients with (A) and without (B) sarcopenia. Muscle mass is highlighted in red, intra and intermuscular fat in light blue, subcutaneous fat in green and visceral fat in blue.

other side, the increase in ammonia concentrations, through the above processes, induces further muscle wasting.

The studies in which the possible association between muscle alterations and MHE was evaluated are summarized in [Table 1](#). In the first one^[47], conducted on 300 hospitalized cirrhotic patients, muscle depletion was evaluated with anthropometry, muscle function with handgrip strength and minimal HE with psychometric tests. At multivariate analysis, muscle depletion was significantly and independently associated with MHE. In another study MHE was found to be higher in patients with sarcopenia than in those without and sarcopenia was an independent predictor of MHE at multivariate analysis^[54]. In a further study, a multivariate analysis showed that the time needed to perform number connection test A (one of the tests used to detect MHE) was independently correlated to age, Child Pugh class, malnutrition and diabetes^[55]. None of the above studies used the CT scan to determine muscle quantity and quality. This limitation was recently filled by a prospective study which used CT scan for the quantitative estimation of sarcopenia and myosteatosi and the Psychometric Hepatic Encephalopathy Score (PHES) for the estimation of the cognitive impairment in order to investigate the link between muscle quantitative alteration and MHE. In this study both myosteatosi and sarcopenia were strongly related to presence of MHE as well as to the development of overt HE during the follow-up^[46]. In particular, a direct correlation was found between the muscle quantity estimated by the SMI and the psychometric performance estimated by the PHES (more muscle = better psychometric performance) while SMI was inversely correlated to ammonia levels. These correlations support the possibility that a reduced muscle mass (and muscle quality) is able at least to contribute to higher ammonia levels and to the cognitive impairment observable in cirrhotic patients. A further evidence on the importance of muscle alteration on both ammonia level and HE is provided by a recently published paper on the modification of muscle mass and the evolution of HE after a transjugular intrahepatic portosystemic shunt (TIPS)^[56,57]. TIPS can ameliorate the muscle mass, at least in some patients. In this setting we described that the patients with a muscle wasting amelioration after TIPS placement obtained an improvement of MHE and a lower number of episodes of overt HE in the follow up supporting a causal relationship between muscle alterations and cognitive impairment. Ammonia was also reduced in the patients with muscle mass amelioration and a significant correlation between muscle and ammonia modifications after TIPS was observed. The last study, recently published by Tapper *et al*^[58] evaluated the cognitive impairment with the ICT, a computerized test previously validated on cirrhotic patients. In this study, hand grip correlated strongly with skeletal muscle area and mildly with ICT performance.

HYPOTHESIS AND FUTURE RESEARCH

Given the above background, a possible hypothetical point of view is that at least some of the clinical effects attributed until now to the presence of MHE may be partially or totally explained by the contemporary presence of sarcopenia. The falls, which have been shown to be more frequent in the cirrhotic patients with MHE could be due to sarcopenia and to their functional consequences. The same could be

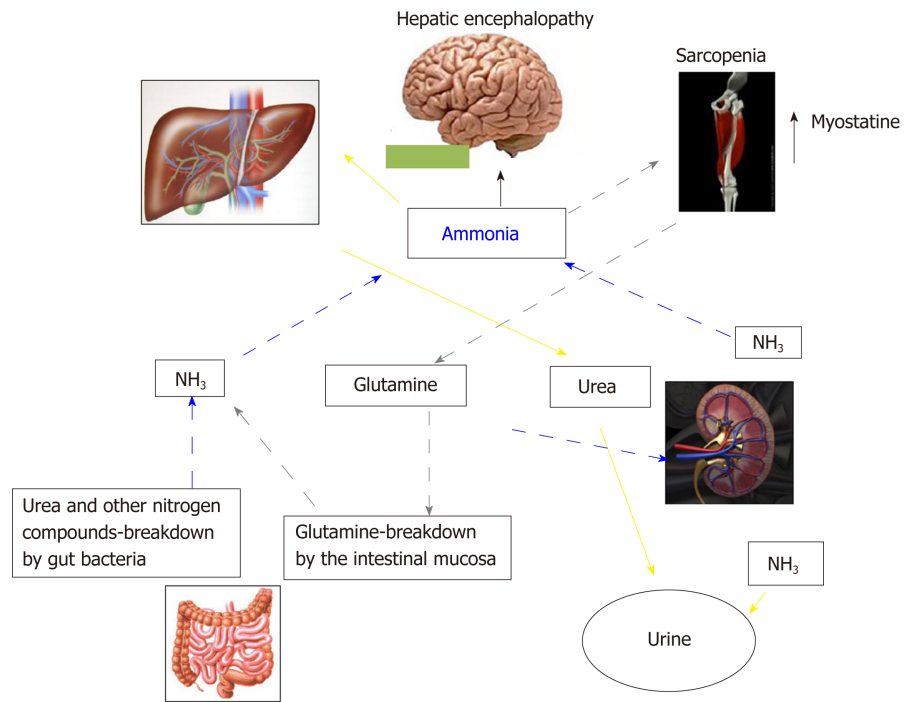

Figure 2 Inter-organ ammonia metabolism showing sites of ammonia generation and disposal. Yellow arrows indicate the ammonia removed by the urea-cycle and disposed in urine. Grey pointed arrows indicate ammonia disposed as glutamine in muscle, which is then broken down in the small intestine to ammonia. This pattern of ammonia disposal does not lead to a net ammonia removal. Ammonia may be also produced by glutamine breakdown in the kidney and by urea and other nitrogen compounds breakdown in the large intestine (blue dashed arrows).

hypothesized for the reduced driven capacity and car accidents. Even the reduced working capacity could be considered as an outcome of muscle alterations. This hypothesis should be supported by studies in which the contemporary assessment of the quantity, quality and functionality of the muscle mass are coupled with the assessment of the cognitive impairment. Multivariate analysis should be used to distinguish, at least statistically, the relative role of these two components, which are expected to covariate. This point of view, which must be supported by adequate observations could open a new perspective on the evaluation of the patients' risk.

Moreover, recent studies showed an improvement of the nutritional assessment after physical exercise in patients with cirrhosis^[59-61], but no study investigated the modifications of cognitive impairment after physical activity. Thus, the management of cirrhotic patients could be also seen from a new perspective. In fact, the amelioration of nutritional status may be a possible goal to decrease the prevalence of MHE and its clinical consequences.

Table 1 Studies evaluating the relationship between muscle alterations and minimal hepatic encephalopathy in cirrhosis

First author (year)	Number of patients	Methods to identify sarcopenia and/or myosteatosi	Tests to detect minimal hepatic encephalopathy	Results
Merli <i>et al</i> ^[23] , (2013)	300 hospitalized cirrhotics	Anthropometric measurements (MAMC) and hand grip strenght	PHES battery (NCT-A, NCT-B, LT, SDT, LTT): 5 paper pencil tests	MHE prevalence was higher in pts with malnutrition compared to those without (49% <i>vs</i> 30%, $P < 0.001$). At multivariate analysis, only protein malnutrition (OR 2.15, 95%CI: 1.1-4.1, $P = 0.002$) and hyponatremia (OR 4.6, 95%CI: 1.9-9, $P = 0.001$) were independent predictors of MHE. Venous blood ammonia levels resulted significantly higher in patients with <i>vs</i> those without muscle depletion (85 ± 64 <i>vs</i> 61 ± 46 $\mu\text{g/dL}$, $P = 0.025$) and in patients with <i>vs</i> those without a decreased muscle strength (81 ± 62 $\mu\text{g/dL}$ <i>vs</i> 63 ± 45 $\mu\text{g/dL}$, $P = 0.047$)
Hanai <i>et al</i> ^[56] , (2017)	120 cirrhotic patients	Bioelectrical impedance analysis and hand grip strenght	NCT-A, NCT-B, DST, BDT	The prevalence of MHE was higher in patients with sarcopenia than in those without sarcopenia ($P = 0.01$). In the multivariate analysis, serum BCAA levels (OR = 2.98, 95%CI: 1.08-8.34, $P = 0.03$) and sarcopenia (OR 3.31, 95%CI: 1.19-9.42, $P = 0.02$) were found to be associated with MHE. Ammonia levels were similar in sarcopenic and non-sarcopenic patients
Kalaitzakis <i>et al</i> ^[57] , (2007)	128 cirrhotic patients	BMI, weight loss, MAMC and triceps skinfold	NCT-A, NCT-B	Multivariate analysis showed that the time needed to perform number connection test was independently associated to age, the Child-Pugh score, diabetes and malnutrition ($P < 0.05$). Plasma ammonium ion was also related to BMI ($r = 0.26$, $P = 0.006$) and to muscle mass expressed as mid-arm muscle circumference ($r = 0.28$, $P = 0.003$) but not to fat mass expressed as triceps skin-fold thickness ($r = 0.02$, NS)
Nardelli <i>et al</i> ^[22] , (2019)	89 cirrhotic patients	CT scan to evaluate sarcopenia and myosteatosi	PHES battery (NCT-A, NCT-B, LT, SDT, LTT): 5 paper pencil tests	Both myosteatosi (62.5% <i>vs</i> 12.5%, $P < 0.001$) and sarcopenia (84% <i>vs</i> 31%, $P < 0.001$) were more frequent in patients with MHE. At multivariate analysis, the variables independently associated to the presence of MHE were: sarcopenia, previous overt HE and myosteatosi. Venous ammonia was significantly higher in patients with sarcopenia (62.6 ± 17.7 $\mu\text{g/dL}$ <i>vs</i> 41.4 ± 16.1 $\mu\text{g/dL}$, $P < 0.001$) and in patients with myosteatosi (65.2 ± 19.2 $\mu\text{g/dL}$ <i>vs</i> 46.7 ± 17.1 $\mu\text{g/dL}$, $P < 0.001$) and inversely correlated to both parameters

Gioia et al ^[25] , (2019)	27 cirrhotic patients submitted to TIPS	CT scan to evaluate sarcopenia and myosteosis before and after TIPS	PHES battery (NCT-A, NCT-B, LT, SDT, LTT): 5 paper pencil tests	PHES and ammonia significantly improved in the patients with amelioration in Skeletal Muscle Index (SMI) > 10% (n = 16) and not in those without (n = 11) (PHES: -1.6 ± 2 vs -4.8 ± 2.1, P = 0.0005; ammonia: 48.5 ± 28.7 µg/dL vs 96 ± 31.5 µg/dL, P = 0.0004). Moreover, the prevalence of minimal HE (12.5% vs 73%, P = 0.001) was significantly reduced in patients with muscle improvement
Tapper et al ^[58] , (2019)	106 cirrhotic patients	Anthropometric measurements (MAMA), hand grip strength and CT scan to evaluate muscle assessment	ICT	Hand grip correlated strongly with skeletal muscle area (correlation coefficient 0.64, P < 0.001) and mildly with ICT performance (0.34, P = 0.002)

MHE: Minimal hepatic encephalopathy; HE: Hepatic encephalopathy; NCT-A: Number connection test part A; NCT-B: Number connection test part B; LTT: Line tracing test; SDT: Symbol digit test; ICT: Inhibitory control test; TIPS: Transjugular intrahepatic portosystemic shunt; PHES: Psychometric Hepatic Encephalopathy Score; CT: Computed tomography; NS: Not significant; BMI: Body mass index.

REFERENCES

- Vilstrup H, Amodio P, Bajaj J, Cordoba J, Ferenci P, Mullen KD, Weissenborn K, Wong P. Hepatic encephalopathy in chronic liver disease: 2014 Practice Guideline by the American Association for the Study of Liver Diseases and the European Association for the Study of the Liver. *Hepatology* 2014; **60**: 715-735 [PMID: 25042402 DOI: 10.1002/hep.27210]
- Gitlin N, Lewis DC, Hinkley L. The diagnosis and prevalence of subclinical hepatic encephalopathy in apparently healthy, ambulant, non-shunted patients with cirrhosis. *J Hepatol* 1986; **3**: 75-82 [PMID: 3745889 DOI: 10.1016/S0168-8278(86)80149-0]
- Lockwood AH. "What's in a name?" Improving the care of cirrhotics. *J Hepatol* 2000; **32**: 859-861 [PMID: 10845675 DOI: 10.1016/S0168-8278(00)80257-3]
- Amodio P, Montagnese S, Gatta A, Morgan MY. Characteristics of minimal hepatic encephalopathy. *Metab Brain Dis* 2004; **19**: 253-267 [PMID: 15554421 DOI: 10.1023/B:MEBR.0000043975.01841.de]
- McCrea M, Cordoba J, Vessey G, Blei AT, Randolph C. Neuropsychological characterization and detection of subclinical hepatic encephalopathy. *Arch Neurol* 1996; **53**: 758-763 [PMID: 8759982 DOI: 10.1001/archneur.1996.00550080076015]
- Bajaj JS, Wade JB, Gibson DP, Heuman DM, Thacker LR, Sterling RK, Stravitz RT, Luketic V, Fuchs M, White MB, Bell DE, Gilles H, Morton K, Noble N, Puri P, Sanyal AJ. The multi-dimensional burden of cirrhosis and hepatic encephalopathy on patients and caregivers. *Am J Gastroenterol* 2011; **106**: 1646-1653 [PMID: 21556040 DOI: 10.1038/ajg.2011.157]
- Groeneweg M, Moerland W, Quero JC, Hop WC, Krabbe PF, Schalm SW. Screening of subclinical hepatic encephalopathy. *J Hepatol* 2000; **32**: 748-753 [PMID: 10845661 DOI: 10.1016/S0168-8278(00)80243-3]
- Saxena N, Bhatia M, Joshi YK, Garg PK, Tandon RK. Auditory P300 event-related potentials and number connection test for evaluation of subclinical hepatic encephalopathy in patients with cirrhosis of the liver: A follow-up study. *J Gastroenterol Hepatol* 2001; **16**: 322-327 [PMID: 11339425 DOI: 10.1046/j.1440-1746.2001.02388.x]
- Schomerus H, Hamster W. Quality of life in cirrhotics with minimal hepatic encephalopathy. *Metab Brain Dis* 2001; **16**: 37-41 [PMID: 11726087 DOI: 10.1023/A:1011610427843]
- Sharma P, Sharma BC, Puri V, Sarin SK. Critical flicker frequency: Diagnostic tool for minimal hepatic encephalopathy. *J Hepatol* 2007; **47**: 67-73 [PMID: 17459511 DOI: 10.1016/j.jhep.2007.02.022]
- Bajaj JS. Management options for minimal hepatic encephalopathy. *Expert Rev Gastroenterol Hepatol* 2008; **2**: 785-790 [PMID: 19090738 DOI: 10.1586/17474124.2.6.785]
- Ridola L, Cardinale V, Riggio O. The burden of minimal hepatic encephalopathy: From diagnosis to therapeutic strategies. *Ann Gastroenterol* 2018; **31**: 151-164 [PMID: 29507462 DOI: 10.20524/aog.2018.0232]
- Bajaj JS, Saeian K, Verber MD, Hirschke D, Hoffmann RG, Franco J, Varma RR, Rao SM. Inhibitory control test is a simple method to diagnose minimal hepatic encephalopathy and predict development of overt hepatic encephalopathy. *Am J Gastroenterol* 2007; **102**: 754-760 [PMID: 17222319 DOI: 10.1111/j.1572-0241.2007.01048.x]
- Ford JM, Gray M, Whitfield SL, Turken AU, Glover G, Faustman WO, Mathalon DH. Acquiring and inhibiting prepotent responses in schizophrenia: Event-related brain potentials and functional magnetic resonance imaging. *Arch Gen Psychiatry* 2004; **61**: 119-129 [PMID: 14757588 DOI: 10.1001/archpsyc.61.2.119]
- Schiff S, Vallesi A, Mapelli D, Orsato R, Pellegrini A, Umiltà C, Gatta A, Amodio P. Impairment of response inhibition precedes motor alteration in the early stage of liver cirrhosis: A behavioral and electrophysiological study. *Metab Brain Dis* 2005; **20**: 381-392 [PMID: 16382348 DOI: 10.1007/s11011-005-7922-4]
- Ridola L, Nardelli S, Gioia S, Riggio O. Quality of life in patients with minimal hepatic encephalopathy. *World J Gastroenterol* 2018; **24**: 5446-5453 [PMID: 30622374 DOI: 10.3748/wjg.v24.i48.5446]
- Bajaj JS, Riggio O, Allampati S, Prakash R, Gioia S, Onori E, Piazza N, Noble NA, White MB, Mullen

- KD. Cognitive dysfunction is associated with poor socioeconomic status in patients with cirrhosis: An international multicenter study. *Clin Gastroenterol Hepatol* 2013; **11**: 1511-1516 [PMID: 23707462 DOI: 10.1016/j.cgh.2013.05.010]
- 18 **Rakoski MO**, McCammon RJ, Piette JD, Iwashyna TJ, Marrero JA, Lok AS, Langa KM, Volk ML. Burden of cirrhosis on older Americans and their families: Analysis of the health and retirement study. *Hepatology* 2012; **55**: 184-191 [PMID: 21858847 DOI: 10.1002/hep.24616]
- 19 **Kappus MR**, Bajaj JS. Covert hepatic encephalopathy: Not as minimal as you might think. *Clin Gastroenterol Hepatol* 2012; **10**: 1208-1219 [PMID: 22728384 DOI: 10.1016/j.cgh.2012.05.026]
- 20 **Bajaj JS**, Hafeezullah M, Hoffmann RG, Varma RR, Franco J, Binion DG, Hammeke TA, Saeian K. Navigation skill impairment: Another dimension of the driving difficulties in minimal hepatic encephalopathy. *Hepatology* 2008; **47**: 596-604 [PMID: 18000989 DOI: 10.1002/hep.22032]
- 21 **Prasad S**, Dhiman RK, Duseja A, Chawla YK, Sharma A, Agarwal R. Lactulose improves cognitive functions and health-related quality of life in patients with cirrhosis who have minimal hepatic encephalopathy. *Hepatology* 2007; **45**: 549-559 [PMID: 17326150 DOI: 10.1002/hep.21533]
- 22 **Nardelli S**, Lattanzi B, Merli M, Farcomeni A, Gioia S, Ridola L, Riggio O. Muscle Alterations Are Associated With Minimal and Overt Hepatic Encephalopathy in Patients With Liver Cirrhosis. *Hepatology* 2019 [PMID: 31038758 DOI: 10.1002/hep.30692]
- 23 **Merli M**, Giusto M, Lucidi C, Giannelli V, Pentassuglio I, Di Gregorio V, Lattanzi B, Riggio O. Muscle depletion increases the risk of overt and minimal hepatic encephalopathy: Results of a prospective study. *Metab Brain Dis* 2013; **28**: 281-284 [PMID: 23224378 DOI: 10.1007/s11011-012-9365-z]
- 24 **Nardelli S**, Lattanzi B, Torrisi S, Greco F, Farcomeni A, Gioia S, Merli M, Riggio O. Sarcopenia Is Risk Factor for Development of Hepatic Encephalopathy After Transjugular Intrahepatic Portosystemic Shunt Placement. *Clin Gastroenterol Hepatol* 2017; **15**: 934-936 [PMID: 27816756 DOI: 10.1016/j.cgh.2016.10.028]
- 25 **Gioia S**, Merli M, Nardelli S, Lattanzi B, Pitocchi F, Ridola L, Riggio O. The modification of quantity and quality of muscle mass improves the cognitive impairment after TIPS. *Liver Int* 2019; **39**: 871-877 [PMID: 30667572 DOI: 10.1111/liv.14050]
- 26 **Carey EJ**, Lai JC, Wang CW, Dasarathy S, Lobach I, Montano-Loza AJ, Dunn MA; Fitness, Life Enhancement, and Exercise in Liver Transplantation Consortium. A multicenter study to define sarcopenia in patients with end-stage liver disease. *Liver Transpl* 2017; **23**: 625-633 [PMID: 28240805 DOI: 10.1002/lt.24750]
- 27 **Martin L**, Birdsell L, Macdonald N, Reiman T, Clandinin MT, McCargar LJ, Murphy R, Ghosh S, Sawyer MB, Baracos VE. Cancer cachexia in the age of obesity: Skeletal muscle depletion is a powerful prognostic factor, independent of body mass index. *J Clin Oncol* 2013; **31**: 1539-1547 [PMID: 23530101 DOI: 10.1200/JCO.2012.45.2722]
- 28 **Giusto M**, Lattanzi B, Albanese C, Galtieri A, Farcomeni A, Giannelli V, Lucidi C, Di Martino M, Catalano C, Merli M. Sarcopenia in liver cirrhosis: The role of computed tomography scan for the assessment of muscle mass compared with dual-energy X-ray absorptiometry and anthropometry. *Eur J Gastroenterol Hepatol* 2015; **27**: 328-334 [PMID: 25569567 DOI: 10.1097/MEG.0000000000000274]
- 29 **Dazzani F**, Micati M, Caraceni P, Drago GM, Domenicali M, Pacilli P, Tomassetti V, Gelonesi E, Trevisani F, Bernardi M. Transthoracic electrical bioimpedance: A non-invasive technique for the evaluation of the haemodynamic alterations in patients with liver cirrhosis. *Dig Liver Dis* 2005; **37**: 786-792 [PMID: 16027054 DOI: 10.1016/j.dld.2005.05.008]
- 30 **Bhanji RA**, Narayanan P, Allen AM, Malhi H, Watt KD. Sarcopenia in hiding: The risk and consequence of underestimating muscle dysfunction in nonalcoholic steatohepatitis. *Hepatology* 2017; **66**: 2055-2065 [PMID: 28777879 DOI: 10.1002/hep.29420]
- 31 **Montano-Loza AJ**, Angulo P, Meza-Junco J, Prado CM, Sawyer MB, Beaumont C, Esfandiari N, Ma M, Baracos VE. Sarcopenic obesity and myosteatosis are associated with higher mortality in patients with cirrhosis. *J Cachexia Sarcopenia Muscle* 2016; **7**: 126-135 [PMID: 27493866 DOI: 10.1002/jcsm.12039]
- 32 **Montano-Loza AJ**, Meza-Junco J, Prado CM, Liefvers JR, Baracos VE, Bain VG, Sawyer MB. Muscle wasting is associated with mortality in patients with cirrhosis. *Clin Gastroenterol Hepatol* 2012; **10**: 166-173, 173.e1 [PMID: 21893129 DOI: 10.1016/j.cgh.2011.08.028]
- 33 **Shen W**, Punnyanya M, Wang Z, Gallagher D, St-Onge MP, Albu J, Heymsfield SB, Heshka S. Total body skeletal muscle and adipose tissue volumes: Estimation from a single abdominal cross-sectional image. *J Appl Physiol (1985)* 2004; **97**: 2333-2338 [PMID: 15310748 DOI: 10.1152/jappphysiol.00744.2004]
- 34 **Mitsiopoulos N**, Baumgartner RN, Heymsfield SB, Lyons W, Gallagher D, Ross R. Cadaver validation of skeletal muscle measurement by magnetic resonance imaging and computerized tomography. *J Appl Physiol (1985)* 1998; **85**: 115-122 [PMID: 9655763 DOI: 10.1152/jappl.1998.85.1.115]
- 35 **Cruz-Jentoft AJ**, Baeyens JP, Bauer JM, Boirie Y, Cederholm T, Landi F, Martin FC, Michel JP, Rolland Y, Schneider SM, Topinková E, Vandewoude M, Zamboni M; European Working Group on Sarcopenia in Older People. Sarcopenia: European consensus on definition and diagnosis: Report of the European Working Group on Sarcopenia in Older People. *Age Ageing* 2010; **39**: 412-423 [PMID: 20392703 DOI: 10.1093/ageing/afq034]
- 36 **Praktikno M**, Book M, Luetkens J, Pohlmann A, Meyer C, Thomas D, Jansen C, Feist A, Chang J, Grimm J, Lehmann J, Strassburg CP, Abrandes JG, Kukuk G, Trebicka J. Fat-free muscle mass in magnetic resonance imaging predicts acute-on-chronic liver failure and survival in decompensated cirrhosis. *Hepatology* 2018; **67**: 1014-1026 [PMID: 29059469 DOI: 10.1002/hep.29602]
- 37 **Dasarathy S**, Merli M. Sarcopenia from mechanism to diagnosis and treatment in liver disease. *J Hepatol* 2016; **65**: 1232-1244 [PMID: 27515775 DOI: 10.1016/j.jhep.2016.07.040]
- 38 **Bhanji RA**, Moctezuma-Velazquez C, Duarte-Rojo A, Ebadi M, Ghosh S, Rose C, Montano-Loza AJ. Myosteatosis and sarcopenia are associated with hepatic encephalopathy in patients with cirrhosis. *Hepatol Int* 2018; **12**: 377-386 [PMID: 29881992 DOI: 10.1007/s12072-018-9875-9]
- 39 **Kvist H**, Sjöström L, Tylén U. Adipose tissue volume determinations in women by computed tomography: Technical considerations. *Int J Obes* 1986; **10**: 53-67 [PMID: 3710689 DOI: 10.1159/000180330]
- 40 **Vehmas T**, Kairemo KJ, Taavitsainen MJ. Measuring visceral adipose tissue content from contrast enhanced computed tomography. *Int J Obes Relat Metab Disord* 1996; **20**: 570-573 [PMID: 8782734 DOI: 10.1006/hbeh.1996.0022]
- 41 **Merli M**, Giusto M, Gentili F, Novelli G, Ferretti G, Riggio O, Corradini SG, Siciliano M, Farcomeni A, Attili AF, Berloco P, Rossi M. Nutritional status: Its influence on the outcome of patients undergoing liver transplantation. *Liver Int* 2010; **30**: 208-214 [PMID: 19840246 DOI: 10.1111/j.1478-3231.2009.02135.x]

- 42 **Kim G**, Kang SH, Kim MY, Baik SK. Prognostic value of sarcopenia in patients with liver cirrhosis: A systematic review and meta-analysis. *PLoS One* 2017; **12**: e0186990 [PMID: 29065187 DOI: 10.1371/journal.pone.0186990]
- 43 **Montano-Loza AJ**, Duarte-Rojo A, Meza-Junco J, Baracos VE, Sawyer MB, Pang JX, Beaumont C, Esfandiari N, Myers RP. Inclusion of Sarcopenia Within MELD (MELD-Sarcopenia) and the Prediction of Mortality in Patients With Cirrhosis. *Clin Transl Gastroenterol* 2015; **6**: e102 [PMID: 26181291 DOI: 10.1038/ctg.2015.31]
- 44 **Kang SH**, Jeong WK, Baik SK, Cha SH, Kim MY. Impact of sarcopenia on prognostic value of cirrhosis: Going beyond the hepatic venous pressure gradient and MELD score. *J Cachexia Sarcopenia Muscle* 2018; **9**: 860-870 [PMID: 30371017 DOI: 10.1002/jcsm.12333]
- 45 **Musumeci G**. Sarcopenia and exercise "The State of the Art". *J Funct Morphol Kinesiol* 2017; **2**: 40 [DOI: 10.3390/jfmk2040040]
- 46 **European Association for the Study of the Liver**. EASL Clinical Practice Guidelines on nutrition in chronic liver disease. *J Hepatol* 2019; **70**: 172-193 [PMID: 30144956 DOI: 10.1016/j.jhep.2018.06.024]
- 47 **Hanai T**, Shiraki M, Nishimura K, Ohnishi S, Imai K, Suetsugu A, Takai K, Shimizu M, Moriwaki H. Sarcopenia impairs prognosis of patients with liver cirrhosis. *Nutrition* 2015; **31**: 193-199 [PMID: 25441595 DOI: 10.1016/j.nut.2014.07.005]
- 48 **Durand F**, Buyse S, Francoz C, Laouénan C, Bruno O, Belghiti J, Moreau R, Vilgrain V, Valla D. Prognostic value of muscle atrophy in cirrhosis using psoas muscle thickness on computed tomography. *J Hepatol* 2014; **60**: 1151-1157 [PMID: 24607622 DOI: 10.1016/j.jhep.2014.02.026]
- 49 **Eslamparast T**, Montano-Loza AJ, Raman M, Tandon P. Sarcopenic obesity in cirrhosis-The confluence of 2 prognostic titans. *Liver Int* 2018; **38**: 1706-1717 [PMID: 29738109 DOI: 10.1111/liv.13876]
- 50 **Lattanzi B**, D'Ambrosio D, Merli M. Hepatic Encephalopathy and Sarcopenia: Two Faces of the Same Metabolic Alteration. *J Clin Exp Hepatol* 2019; **9**: 125-130 [PMID: 30765945 DOI: 10.1016/j.jceh.2018.04.007]
- 51 **Olde Damink SW**, Jalan R, Redhead DN, Hayes PC, Deutz NE, Soeters PB. Interorgan ammonia and amino acid metabolism in metabolically stable patients with cirrhosis and a TIPSS. *Hepatology* 2002; **36**: 1163-1171 [PMID: 12395326 DOI: 10.1053/jhep.2002.36497]
- 52 **Ganda OP**, Ruderman NB. Muscle nitrogen metabolism in chronic hepatic insufficiency. *Metabolism* 1976; **25**: 427-435 [PMID: 1263837 DOI: 10.1016/0026-0495(76)90075-5]
- 53 **Wright G**, Noiret L, Olde Damink SW, Jalan R. Interorgan ammonia metabolism in liver failure: The basis of current and future therapies. *Liver Int* 2011; **31**: 163-175 [PMID: 20673233 DOI: 10.1111/j.1478-3231.2010.02302.x]
- 54 **Dasarathy S**. Myostatin and beyond in cirrhosis: All roads lead to sarcopenia. *J Cachexia Sarcopenia Muscle* 2017; **8**: 864-869 [PMID: 29168629 DOI: 10.1002/jcsm.12262]
- 55 **Qiu J**, Tsien C, Thapalaya S, Narayanan A, Wehl CC, Ching JK, Eghtesad B, Singh K, Fu X, DUBYAK G, McDonald C, Almasan A, Hazen SL, Naga Prasad SV, Dasarathy S. Hyperammonemia-mediated autophagy in skeletal muscle contributes to sarcopenia of cirrhosis. *Am J Physiol Endocrinol Metab* 2012; **303**: E983-E993 [PMID: 22895779 DOI: 10.1152/ajpendo.00183.2012]
- 56 **Hanai T**, Shiraki M, Watanabe S, Kochi T, Imai K, Suetsugu A, Takai K, Moriwaki H, Shimizu M. Sarcopenia predicts minimal hepatic encephalopathy in patients with liver cirrhosis. *Hepatol Res* 2017; **47**: 1359-1367 [PMID: 28199774 DOI: 10.1111/hepr.12873]
- 57 **Kalaitzakis E**, Olsson R, Henfridsson P, Hugosson I, Bengtsson M, Jalan R, Björnsson E. Malnutrition and diabetes mellitus are related to hepatic encephalopathy in patients with liver cirrhosis. *Liver Int* 2007; **27**: 1194-1201 [PMID: 17919230 DOI: 10.1111/j.1478-3231.2007.01562.x]
- 58 **Tapper EB**, Derstine B, Baki J, Su GL. Bedside Measures of Frailty and Cognitive Function Correlate with Sarcopenia in Patients with Cirrhosis. *Dig Dis Sci* 2019 [PMID: 31292783 DOI: 10.1007/s10620-019-05713-4]
- 59 **Zenith L**, Meena N, Ramadi A, Yavari M, Harvey A, Carbonneau M, Ma M, Abraldes JG, Paterson I, Haykowsky MJ, Tandon P. Eight weeks of exercise training increases aerobic capacity and muscle mass and reduces fatigue in patients with cirrhosis. *Clin Gastroenterol Hepatol* 2014; **12**: 1920-1926.e2 [PMID: 24768811 DOI: 10.1016/j.cgh.2014.04.016]
- 60 **Duarte-Rojo A**, Ruiz-Margáin A, Montaña-Loza AJ, Macías-Rodríguez RU, Ferrando A, Kim WR. Exercise and physical activity for patients with end-stage liver disease: Improving functional status and sarcopenia while on the transplant waiting list. *Liver Transpl* 2018; **24**: 122-139 [PMID: 29024353 DOI: 10.1002/lt.24958]
- 61 **Reuter B**, Shaw J, Hanson J, Tate V, Acharya C, Bajaj JS. Nutritional Assessment in Inpatients with Cirrhosis can be Improved after Training and is Associated with Lower Readmissions. *Liver Transpl* 2019 [PMID: 31301208 DOI: 10.1002/lt.25602]