

## Leiomyosarcoma of the stomach: A case report

Wen-Zhe Kang, Li-Yan Xue, Yan-Tao Tian

**ORCID number:** Wen-Zhe Kang (0000-0001-9965-8109); Li-Yan Xue (0000-0001-5185-0126); Yan-Tao Tian (0000-0001-6479-7547).

**Author contributions:** Tian YT, Xue LY designed the report; Kang WZ collected the patient's clinical data, analyzed the data and wrote the paper.

**Supported by** Beijing Municipal Science and Technology Commission, No. Z161100000116045; and National Natural Science Foundation of China, No. 81772642.

**Informed consent statement:**

Consent was obtained from patients for publication of this report and any accompanying images.

**Conflict-of-interest statement:** The authors declare that they have no conflicts of interest.

**CARE Checklist (2016) statement:**

The authors have read the CARE Checklist (2013), and the manuscript was prepared and revised according to the CARE Checklist (2016).

**Open-Access:** This article is an open-access article which was selected by an in-house editor and fully peer-reviewed by external reviewers. It is distributed in accordance with the Creative Commons Attribution Non Commercial (CC BY-NC 4.0) license, which permits others to distribute, remix, adapt, build upon this work non-commercially, and license their derivative works on different terms, provided the original work is properly cited and the use is non-commercial. See: <http://creativecommons.org/licenses/by-nc/4.0/>

**Wen-Zhe Kang, Yan-Tao Tian,** Department of Pancreatic and Gastric Surgery, National Cancer Center, National Clinical Research Center for Cancer, Cancer Hospital, Academy of Medical Sciences and Peking Union Medical College, Beijing 100021, China

**Li-Yan Xue,** Department of Pathology, National Cancer Center, National Clinical Research Center for Cancer, Cancer Hospital, Chinese Academy of Medical Sciences and Peking Union Medical College, Beijing 100021, China

**Corresponding author:** Yan-Tao Tian, MD, Professor, Department of Pancreatic and Gastric Surgery, National Cancer Center, National Clinical Research Center for Cancer, Cancer Hospital, Academy of Medical Sciences and Peking Union Medical College, No. 17, Panjiayuan Nanli, Beijing 100021, China. [tyt67@163.com](mailto:tyt67@163.com)

**Telephone:** +86-10-87787120

**Fax:** +86-10-87787120

### Abstract

#### BACKGROUND

Leiomyosarcoma of the stomach is extremely rare, and only 13 cases have been reported in the literature. Before the advent of *KIT* immunohistochemistry, gastrointestinal stromal tumors (GISTs) were misdiagnosed as leiomyomas and leiomyosarcomas. Leiomyosarcoma rarely occurs in organs besides the uterus and is rarely located in the stomach.

#### CASE SUMMARY

A 57-year-old woman presented with the symptom of melena over a one-month period. She had suffered weight loss, weakness, nausea and vomiting for fifteen days. At a local hospital, computed tomography showed a very large mass in the stomach, and the results of endoscopic examination and histopathological diagnosis were unclear. She received transfusion therapy and was transferred to our hospital. Upon arrival at our hospital, the patient was anemic. She denied any family history and had no specific past history. No signs of pulmonary metastasis were found on chest radiographs. Magnetic resonance imaging and computed tomography confirmed a very large tumor in the stomach, and no visible signs of metastatic disease were found. On October 30, 2013, the patient underwent resection of the stomach tumor and did not undergo any adjuvant treatment. The margins were negative and she had an uneventful recovery and was discharged after 12 d. One year after surgery, the patient died at home, and the cause of death were gastrointestinal obstruction and malnutrition. During that time, she was treated with Chinese medicine but the effect was not ideal. Because of gastrointestinal obstruction, the patient did not receive any re-examination.

#### CONCLUSION

ses/by-nc/4.0/

**Manuscript source:** Unsolicited manuscript

**Received:** August 11, 2019

**Peer-review started:** August 11, 2019

**First decision:** September 9, 2019

**Revised:** September 19, 2019

**Accepted:** October 5, 2019

**Article in press:** October 5, 2019

**Published online:** November 6, 2019

**P-Reviewer:** Arville B, Ashley S

**S-Editor:** Dou Y

**L-Editor:** Wang TQ

**E-Editor:** Qi LL



Surgical resection is the standard treatment for gastric leiomyosarcoma. The diagnosis of this tumor mainly depends on histopathological examination. This case may suggest the aggressive behavior and poor prognosis of this tumor.

**Key words:** Leiomyosarcoma; Stomach; Case report; *KIT*; Gastrointestinal stromal tumor; Targeted next-generation sequencing

©The Author(s) 2019. Published by Baishideng Publishing Group Inc. All rights reserved.

**Core tip:** Leiomyosarcoma of the stomach is extremely rare, and only 13 cases have been reported in the literature. We herein report one case and review the literature. This case might contribute to improving our understanding of the etiology, diagnosis, treatment strategies, and outcome of gastric leiomyosarcoma. This report can also serve as a reminder to gastroenterologists, surgeons, and pathologists who encounter gastric leiomyosarcoma in their clinical practice.

**Citation:** Kang WZ, Xue LY, Tian YT. Leiomyosarcoma of the stomach: A case report. *World J Clin Cases* 2019; 7(21): 3575-3582

**URL:** <https://www.wjnet.com/2307-8960/full/v7/i21/3575.htm>

**DOI:** <https://dx.doi.org/10.12998/wjcc.v7.i21.3575>

## INTRODUCTION

Leiomyosarcoma of the stomach is a malignant tumor that originates from the stomach. Leiomyosarcoma of the stomach is extremely rare, and most cases reported in the “pre-*KIT* era” as leiomyosarcomas of the stomach were actually gastrointestinal stromal tumors (GISTs) of the stomach. Only 13 well-described cases of gastric leiomyosarcoma have been reported in English language literature since the early 2000s<sup>[1-13]</sup>. Due to the low incidence of this tumor, clinicians still have not formed a therapeutic consensus. Currently, the standard treatment is surgical resection of the tumor. Herein, we report one case of gastric leiomyosarcoma. The patient was referred to our hospital with the symptom of melena. Image examination confirmed a very large tumor in the stomach. The patient underwent surgical resection and had an uneventful recovery. The margins were negative and she did not undergo any adjuvant therapy. Histopathological morphology, immunohistochemistry and next-generation sequencing confirmed the presence of gastric leiomyosarcoma. The patient died within one year and the cause of death were gastrointestinal obstruction and malnutrition. We also discuss the clinical features, etiology, symptoms, diagnosis, prognostic factors and treatment strategies of gastric leiomyosarcoma in this report.

## CASE PRESENTATION

### Chief complaints

A 57-year-old woman presented with the symptom of melena and she also suffered weight loss, weakness, nausea and vomiting.

### History of present illness

The patient presented with the symptom of melena over a one-month period. She had suffered weight loss, weakness, nausea and vomiting for fifteen days.

### History of past illness

The patient had no special previous medical history.

### Personal and family history

She denies any family history and has no specific past history.

### Physical examination upon

During the physical examination, no special physical signs were found.

### Laboratory examinations

In details see [Table 1](#).

### Imaging examinations

At a local hospital, computed tomography showed a very large mass in the stomach. Our hospital's magnetic resonance imaging and computed tomography confirmed a very large tumor in the stomach, and no visible signs of metastatic disease were found ([Figure 1](#)). No signs of pulmonary metastasis were found on chest radiographs.

## FINAL DIAGNOSIS

The histopathological diagnosis was gastric leiomyosarcoma, high-grade (differentiation 2, necrosis 1, mitosis 3) (FNCLCC grading system), measuring 13 cm × 13 cm × 5 cm ([Figure 2](#)). The tumor had invaded the mucosa to the serosa. The lymph nodes exhibited no metastasis. Immunohistochemical staining showed SMA(3+), desmin(2+), CD117(-), DOG1(-), CD34(-), S-100(-), and Ki-67 index (50%) ([Figure 3](#)). For a definitive diagnosis, we performed targeted next-generation sequencing. The genes in the panel were *KIT*, *PDGFRA*, *SDHA*, *SDHB*, *SDHC*, *SDHD*, *BRAF*, *KRAS*, *NRAS* and *EGFR*, and no mutations were detected in any of the genes.

## TREATMENT

On October 30, 2013, the patient underwent resection of the stomach tumor and did not undergo any adjuvant treatment. The margins were negative and the patient was discharged successfully after 12 d. After discharge, she received Chinese medicine treatment, but the effect was not good.

## OUTCOME AND FOLLOW-UP

One year after surgery, the patient died at home, and the cause of death were gastrointestinal obstruction and malnutrition. During that time, she was treated with Chinese medicine but the effect was not ideal. Because of gastrointestinal obstruction, the patient did not receive any re-examination.

## DISCUSSION

Before the advent of *KIT* immunohistochemistry, GISTs were misdiagnosed as leiomyomas and leiomyosarcomas. Since the establishment of *KIT* immunohistochemistry in the late 1990s, we have realized that primary gastric leiomyosarcoma is extremely rare and reportedly accounts for fewer than 1% of gastric tumors<sup>[1,2]</sup>. Only 13 well-described cases have been reported in English language literature since 2007<sup>[1-13]</sup> ([Table 2](#)). Before our report, the largest case series of a single cohort of 9 patients with gastric leiomyosarcoma<sup>[4]</sup> was reported by Rou *et al*<sup>[4]</sup>.

The most common location for leiomyosarcoma is the retroperitoneum. In addition, large blood vessels, especially the inferior vena cava, comprise a significant proportion of the sites involved in leiomyosarcoma. In addition to these locations, leiomyosarcoma usually appears in the lower extremity, constituting a third group that accounts for 10%-15% of limb sarcomas<sup>[14]</sup>. Leiomyosarcoma rarely occurs in organs besides the uterus and is rarely located in the stomach<sup>[1]</sup>. Yamamoto *et al*<sup>[6]</sup> reported that among 55 cases of gastrointestinal leiomyosarcoma, only four cases (7.3%) were located in the stomach. According to our statistics, 50% (5/10) of gastric liposarcomas are located in the body of the stomach. In addition, 20% (2/10) of gastric liposarcomas are located in the fundus, with one case in the antrum, one case in the cardia, and one case in the pylorus. The diameters of the tumors described in the literature vary from 1 to 18 cm<sup>[1-13]</sup>. The origin of gastric leiomyosarcoma is usually between the muscularis propria and muscularis mucosa layers<sup>[2]</sup>. Agaimy *et al*<sup>[15]</sup> reported 85 cases of true smooth muscle neoplasms of the gastrointestinal tract and found that only one case of polypoid leiomyosarcoma arose from the muscularis mucosae of the stomach.

Leiomyosarcoma of the stomach is generally common among adults in their fifties, and men and women share the same risk of this disease<sup>[9]</sup>. In the literature, most patients are 50-69 years old. However, we are aware of 3 patients under 29 years old, which may suggest that gastric leiomyosarcoma is not truly rare among young people.

Table 1 Laboratory examinations

Test items	Result
WBC	14.61 G/L
NEUT	13.24 G/L
HGB	68 g/L
RBC	2.51 T/L
PLT	379 G/L
Na	128.4 mmol/L
Cl	82.6 mmol/L
Ca	2.01 mmol/L
LDH	303 U/L
Fe	3.3 $\mu$ mol/L
TP	56.3 g/L
ALB	27.3 g/L
CRP	16.04 mg/dL

WBC: White blood cell; HGB: Hemoglobin; NEUT: Neutrophil; RBC: Red blood cell; PLT: Platelets; LDH: Lactate dehydrogenase; TP: Total protein; ALB: Albumin; CRP: C-reactive protein.

The etiology of gastric leiomyosarcoma is not yet clear. Because a diagnosis of primary leiomyosarcoma of the stomach is so rare, little information is available on its clinical characteristics. The tumor usually develops within the gastric wall, and the patient may remain asymptomatic for a long time. Symptoms in patients with leiomyosarcoma of the stomach can range from weakness, epigastric distress, weight loss, nausea and vomiting to upper gastrointestinal tract bleeding. The kind of symptoms depends on the location and size of the tumor and the presence of ulceration. For patients with very large tumors, the main clinical sign may be the presence of a large abdominal mass of unknown origin. In this case, the first clinical sign was melena.

The diagnosis of gastric leiomyosarcomas mainly relies on pathological examination. In general, SMA, desmin, and h-caldesmon are positive in the majority ( $\geq 70\%$ ) of leiomyosarcoma cases<sup>[14]</sup>, and CD117 (*KIT*), DOG1 and CD 34 are negative. DOG1 is the best marker for GIST, and there have been no gastric leiomyosarcoma cases with positive DOG1 staining<sup>[2]</sup>. Considering that 10% of GISTs are *KIT*-negative, gene analysis of *KIT* or *PDGFRA* leads to a conclusive diagnosis of gastric leiomyosarcoma. To obtain an accurate diagnosis, we performed targeted next-generation sequencing for *KIT*, *PDGFRA*, *SDHA*, *SDHB*, *SDHC*, *SDHD*, *BRAF*, *KRAS*, *NRAS* and *EGFR* in our case. Because the patient had no neurofibromatosis or family history, tests for *NF1* were ruled out. Computed tomography is the most informative method of examination and can also show secondary lesions in the liver, pancreas, lung, peritoneum, lymph node or other sites. In some studies, *in vitro* MRI of the fresh, surgically resected tumor was performed to clarify the correlation between radiological and pathological features. More detailed investigations are necessary to evaluate the clinicopathological and radiological characteristics of true gastric leiomyosarcoma<sup>[10]</sup>. It is difficult to make a precise judgement with endoscopy, and its diagnostic value is unclear. However, endoscopic ultrasonography is very sensitive, with a success rate of up to 97%<sup>[16]</sup> in the diagnosis of leiomyosarcoma of the stomach<sup>[2]</sup>. With the guidance of endoscopic ultrasonography, biopsy may be possible, and a histological examination can be performed. Although metastases to the stomach are unusual, Costa *et al*<sup>[17]</sup> reported a uterine leiomyosarcoma tumor and its metastasis to the stomach. Thus, the antidiastole between primary gastric leiomyosarcoma and metastatic tumors can be important. The patient's unique medical history and imageological examination can contribute to finding the primary tumors.

Currently, the standard treatment for gastric leiomyosarcomas is complete surgical resection of the tumor. We noticed that two patients in the literature underwent endoscopic submucosal dissection. Due to a lack of clinical data, the advantages and disadvantages of this method are unknown. The use of chemotherapy and radiotherapy has been rarely reported in the literature, as leiomyosarcoma of the stomach is extremely rare worldwide. In an imageable patient-derived orthotopic xenograft model, Kawaguchi *et al*<sup>[18]</sup> found that a combination of gemcitabine and docetaxel caused the regress of both gastric leiomyosarcoma proliferation and invasion and provided a potential therapy for gastric leiomyosarcomas.



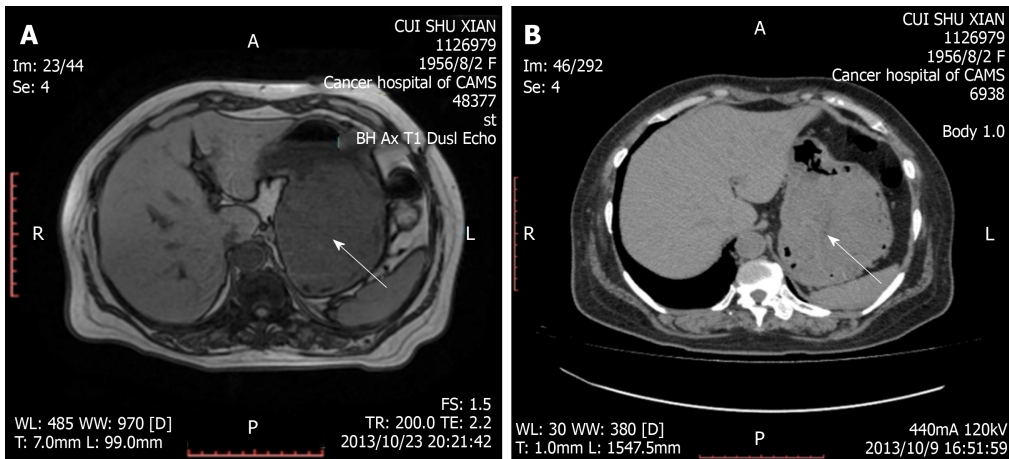

**Figure 1** Magnetic resonance imaging and computed tomography confirmed a giant tumor in the stomach (arrow). A: Magnetic resonance imaging; B: Computed tomography.

The main prognostic factors for these tumors include their histopathological grade and type, tumor size, evidence of synchronous metastasis and parietal gastric infiltration<sup>[9,12]</sup>. The 5-year survival rate for patients with leiomyosarcomas is 22%<sup>[19]</sup>. Unfortunately, there is little data on the prognosis of patients with gastric leiomyosarcomas, and more careful clinical follow-up is advised.

## CONCLUSION

Gastric leiomyosarcomas are extremely rare, and little information is available on their clinical characteristics. The diagnosis of this tumor mainly depends on histopathological examination. Differential diagnoses between gastric leiomyosarcomas and GISTs are important. At present, surgical resection is the standard treatment for leiomyosarcoma, and there is no therapeutic consensus. Because leiomyosarcoma is rarely observed in the stomach, its prognosis remains unclear. Our experience suggests that the outcome for gastric leiomyosarcoma is not optimistic.

**Table 2** Review of literature

Ref.	Age/Sex	Location	Size (cm)	Treatment	R Or M	Outcome
Sato <i>et al</i> <sup>[1]</sup>	74/F	Body	1.5	ESD	No	WR in 36 M
Hasnaoui <i>et al</i> <sup>[2]</sup>	63/F	Cardia	9	Total gastrectomy	No	Unknow
Mehta <i>et al</i> <sup>[3]</sup>	47/M	Body	13 × 13 × 10	Total excision of the greater curvature	Yes, liver	Alive in 35 M
Rou <i>et al</i> <sup>[4]</sup>	48/F	Body	2	Chemotherapy	Yes, lung, liver, pancreas	DOD in 12 M
Weledji <i>et al</i> <sup>[5]</sup>	69/M	Pylorus	8	Partial gastrectomy	Unknow	DOD in 7 D
Yamamoto <i>et al</i> <sup>[6]</sup>	51/M	/	2.5	Surgery	No	WR in 18 M
Damiano <i>et al</i> <sup>[7]</sup>	71/M	Body	9 × 8 × 3	Atypical gastrectomy	No	WR in 28 M
Insabato <i>et al</i> <sup>[8]</sup>	51/M	Fundus	3	Total gastrectomy	No	WR in 10 M
Soufi <i>et al</i> <sup>[9]</sup>	16/F	Fundus	/	Subtotal gastrectomy	No	WR in 18 M
Masuzawa <i>et al</i> <sup>[10]</sup>	29/F	Body	11 × 9.7 × 3.2	Distal gastrectomy	No	WR in 8 M
Pauser <i>et al</i> <sup>[11]</sup>	37/M	Antrum	1	Resected endoscopically	No	WR in 36 M
Geraci <i>et al</i> <sup>[12]</sup>	25/M	Body	18 × 12 × 7	Wedge resection	No	WR in 12 M
Insabato <i>et al</i> <sup>[13]</sup>	65/M	/	8.5	Gastrectomy	Yes, lung	DOD in 24 M

DOD: Death of disease; WR: Without recurrence; R or M: Recurrence or Metastasis; ESD: Endoscopic submucosal dissection.



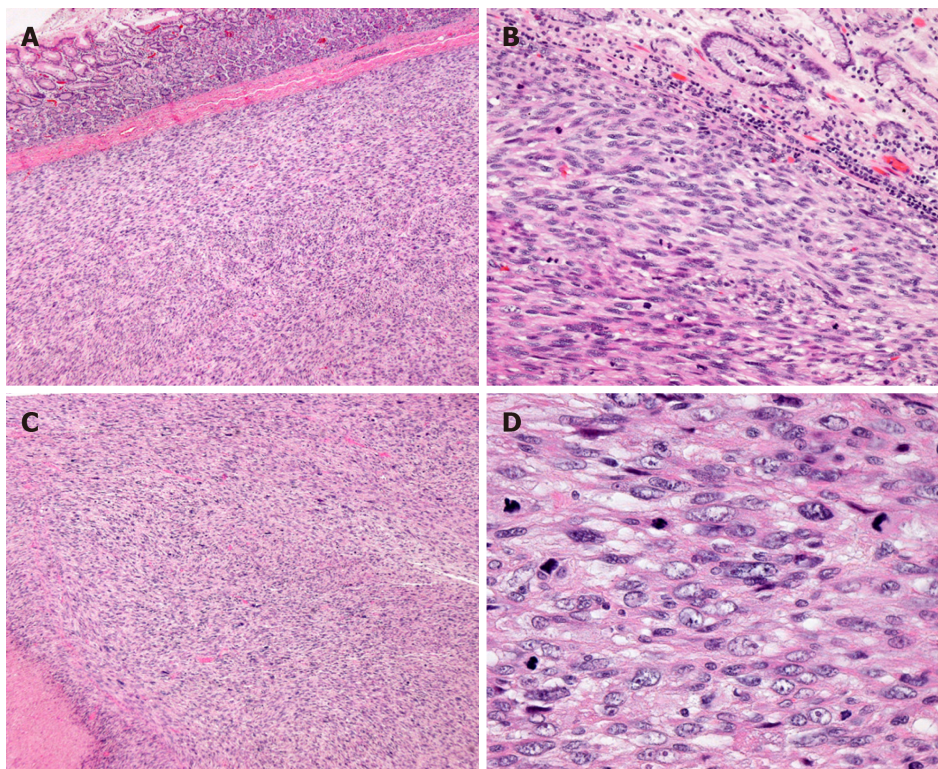

**Figure 2** H and E stain showing gastric mucosa infiltrated by spindle cell tumor. A: × 40; B: × 200; C, D: With presence of tumor necrosis (lower-left corner of C × 40), and high mitotic activity (D × 400).



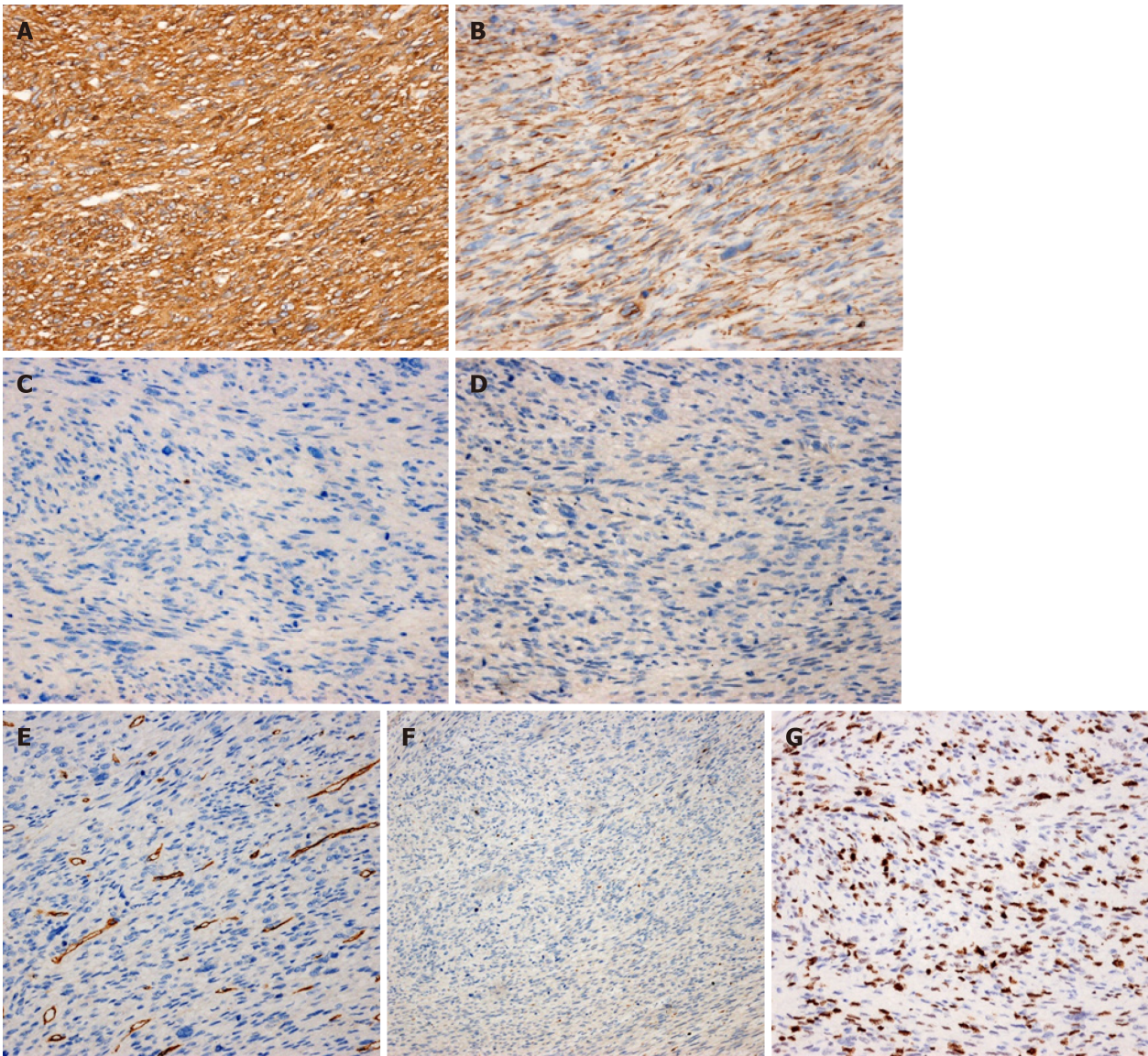

**Figure 3** Immunohistochemistry showing the tumor cells diffusely positive for SMA and Desmin, and negative for CD117, DOG1, CD34, S100. Ki-67 index is 50%. A: SMA ( $\times 200$ ); B: Desmin ( $\times 200$ ); C: CD117 ( $\times 200$ ); D: DOG1 ( $\times 200$ ); E: CD34 ( $\times 200$ ); F: S100 ( $\times 100$ ); G: Ki-67 ( $\times 200$ ).

## REFERENCES

- 1 Sato T, Akahoshi K, Tomoeda N, Kinoshita N, Kubokawa M, Yodoe K, Hiraki Y, Oya M, Yamamoto H, Ihara E. Leiomyosarcoma of the stomach treated by endoscopic submucosal dissection. *Clin J Gastroenterol* 2018; **11**: 291-296 [PMID: 29500609 DOI: 10.1007/s12328-018-0838-4]
- 2 Hasnaoui A, Jouini R, Haddad D, Zaafour H, Bouhafa A, Ben Maamer A, Ben Brahim E. Gastric leiomyosarcoma and diagnostic pitfalls: a case report. *BMC Surg* 2018; **18**: 62 [PMID: 30119659 DOI: 10.1186/s12893-018-0393-4]
- 3 Mehta V, Rajawat M, Rastogi S, Phulwate RH, Mezencev R. Leiomyosarcoma of the stomach with metastasis to the liver: a case report with review of the literature. *Future Sci OA* 2017; **4**: FSO264 [PMID: 29379638 DOI: 10.4155/fsoa-2017-0100]
- 4 Rou WS, Ju JS, Kang SH, Moon HS, Sung JK, Lee BS, Jeong HY, Song KS. [A case of gastric leiomyosarcoma with multiple metastases]. *Korean J Gastroenterol* 2015; **65**: 112-117 [PMID: 25716714 DOI: 10.4166/kjg.2015.65.2.112]
- 5 Weledji EP, Enoworock G, Ngowe MN. Gastric leiomyosarcoma as a rare cause of gastric outlet obstruction and perforation: a case report. *BMC Res Notes* 2014; **7**: 479 [PMID: 25069607 DOI: 10.1186/1756-0500-7-479]
- 6 Yamamoto H, Handa M, Tobo T, Setsu N, Fujita K, Oshiro Y, Mihara Y, Yoshikawa Y, Oda Y. Clinicopathological features of primary leiomyosarcoma of the gastrointestinal tract following recognition of gastrointestinal stromal tumours. *Histopathology* 2013; **63**: 194-207 [PMID: 23763337 DOI: 10.1111/his.12159]
- 7 Damiano G, Di Ganci S, Palumbo VD, Spinelli G, De Luca S, Cudia B, Tomasello G, Lo Monte AI. [Gastric leiomyosarcoma: case report and review of literature]. *Clin Ter* 2012; **163**: e181-e184 [PMID: 23007823]
- 8 Insabato L, Masone S, Campione S, Vigliar E, Staibano S, Tornillo L. Coexistence of primary gastric

- giant cell-rich leiomyosarcoma and gastrointestinal stromal tumor: report of a very rare combination and review of the literature. *Int J Surg Pathol* 2012; **20**: 74-78 [PMID: 21742646 DOI: 10.1177/1066896911414018]
- 9 **Soufi M**, Errougani A, Chekkof RM. Primary gastric leiomyosarcoma in young revealed by a massive hematemesis. *J Gastrointest Cancer* 2009; **40**: 69-72 [PMID: 19728181 DOI: 10.1007/s12029-009-9080-0]
  - 10 **Masuzawa N**, Kishimoto M, Nishimura A, Ichiba N, Aoki E, Yanagibashi K, Hirota S, Yanagisawa A. Gastric leiomyosarcoma manifesting peculiar findings: radiological-pathological correlation. *Pathol Int* 2009; **59**: 306-311 [PMID: 19432672 DOI: 10.1111/j.1440-1827.2009.02370.x]
  - 11 **Pauser U**, Grimm H. Intramucosal leiomyosarcoma of the stomach following hereditary retinoblastoma in childhood - a case report and review of the literature. *World J Surg Oncol* 2008; **6**: 131 [PMID: 19077296 DOI: 10.1186/1477-7819-6-131]
  - 12 **Geraci G**, Pisello F, Sciumè C, Li Volsi F, Platia L, Facella T, Modica G. Unusual acute onset of pedunculated extragastric leiomyosarcoma. Case report. *G Chir* 2007; **28**: 265-269 [PMID: 17626770]
  - 13 **Insabato L**, Di Vizio D, Ciancia G, Pettinato G, Tornillo L, Terracciano L. Malignant gastrointestinal leiomyosarcoma and gastrointestinal stromal tumor with prominent osteoclast-like giant cells. *Arch Pathol Lab Med* 2004; **128**: 440-443 [PMID: 15043462 DOI: 10.1043/1543-2165(2004)128<440:MGLAGS>2.0.CO;2]
  - 14 **Fletcher CDM**, Bridge JA, Hogendoorn PCW. WHO classification of tumours of soft tissue and bone. Lyon: IARC Press 2013; 111-113
  - 15 **Agaimy A**, Wunsch PH. True smooth muscle neoplasms of the gastrointestinal tract: morphological spectrum and classification in a series of 85 cases from a single institute. *Langenbecks Arch Surg* 2007; **392**: 75-81 [PMID: 17021790 DOI: 10.1007/s00423-006-0092-y]
  - 16 **Karila-Cohen P**, Petit T, Kotobi H, Merran S. [Gastric leiomyosarcoma]. *J Radiol* 2004; **85**: 1993-1997 [PMID: 15692409 DOI: 10.1016/s0221-0363(04)97771-2]
  - 17 **Costa M**, Ivanova E, Esteves J. Upper gastrointestinal bleeding due to gastric metastasis from a primary uterine leiomyosarcoma. *Acta Clin Belg* 2016; **71**: 271-272 [PMID: 26400663 DOI: 10.1179/2295333715Y.0000000071]
  - 18 **Kawaguchi K**, Igarashi K, Murakami T, Kiyuna T, Nelson SD, Dry SM, Li Y, Russell TA, Singh AS, Chmielowski B, Unno M, Eilber FC, Hoffman RM. Combination of gemcitabine and docetaxel regresses both gastric leiomyosarcoma proliferation and invasion in an imageable patient-derived orthotopic xenograft (iPDX) model. *Cell Cycle* 2017; **16**: 1063-1069 [PMID: 28426279 DOI: 10.1080/15384101.2017.1314406]
  - 19 **Hsieh CC**, Shih CS, Wu YC, Huang BS, Hsu WH, Huang MH, Wang LS. Leiomyosarcoma of the gastric cardia and fundus. *Zhonghua Yi Xue Za Zhi (Taipei)* 1999; **62**: 418-424 [PMID: 10418174]





Published By Baishideng Publishing Group Inc  
7041 Koll Center Parkway, Suite 160, Pleasanton, CA 94566, USA  
Telephone: +1-925-2238242  
E-mail: [bpgoffice@wjgnet.com](mailto:bpgoffice@wjgnet.com)  
Help Desk: <https://www.f6publishing.com/helpdesk>  
<https://www.wjgnet.com>

