

Use of omental patch and endoscopic closure technique as an alternative to surgery after endoscopic full thickness resection of gastric intestinal stromal tumors: A series of cases

Amit H Sachdev, Shahzad Iqbal, Igor Braga Ribeiro, Diogo Turiani Hourneaux de Moura

ORCID number: Amit H Sachdev (0000-0002-4576-8334); Shahzad Iqbal (0000-0001-7149-9724); Igor Braga Ribeiro (0000-0003-1844-8973); Diogo Turiani Hourneaux de Moura (0000-0002-7446-0355).

Author contributions: Sachdev AH and de Moura DTH conceived and designed the study; Sachdev AH performed the procedure; Ribeiro IB carried out the literature search; Ribeiro IB and de Moura DTH reviewed the case and edited the manuscript; all authors contributed to finalizing the present version of the paper; all authors approved the manuscript for publication.

Informed consent statement: Written informed consent was obtained from the patients.

Conflict-of-interest statement: The authors declare that they have no conflict of interest.

CARE Checklist (2016) statement: The authors have read the CARE Checklist (2016), and the manuscript was prepared and revised according to the CARE Checklist (2016).

Open-Access: This article is an open-access article which was selected by an in-house editor and fully peer-reviewed by external reviewers. It is distributed in accordance with the Creative Commons Attribution Non Commercial (CC BY-NC 4.0) license, which permits others to distribute, remix, adapt, build upon this work non-commercially,

Amit H Sachdev, Diogo Turiani Hourneaux de Moura, Division of Gastroenterology, Hepatology and Endoscopy, Brigham and Women's Hospital, Harvard Medical School, Boston, MA 02115, United States

Shahzad Iqbal, Good Samaritan Hospital, NY 11795, United States

Igor Braga Ribeiro, Diogo Turiani Hourneaux de Moura, Gastrointestinal Endoscopy Unit, Hospital das Clínicas da Faculdade de Medicina da Universidade de São Paulo, São Paulo 05403-000, Brazil

Corresponding author: Igor Braga Ribeiro, MD, Gastrointestinal Endoscopy Unit, Hospital das Clínicas da Faculdade de Medicina da Universidade de São Paulo, Av. Dr Enéas de Carvalho Aguiar, 225, 6º andar, bloco 3, Cerqueira Cesar, São Paulo 05403-000, Brazil.
igorbragal@gmail.com

Abstract

BACKGROUND

Gastrointestinal stromal tumors (GISTs) originate from interstitial cells of *Cajal*. GISTs can occur anywhere along the gastrointestinal tract. Large lesions have traditionally been removed surgically. However, with recent innovations in advanced endoscopy, GISTs located within the stomach are now removed endoscopically. We describe a new innovative endoscopic technique to close large and hard to access defects after endoscopic full-thickness resection of gastric GISTs.

CASE SUMMARY

We present a series of three patients who were diagnosed with a gastric GIST. All patients underwent full-thickness endoscopic resection. In all cases, for closure of the surgical bed, conventional endoscopic techniques including hemoclips, endoloop and suturing were unsuccessful. We performed a new technique in which we pulled omental fat into the gastric lumen and completely closed the defect using endoscopic devices. All patients performed well post-procedure and computed tomography was carried out one day after the procedures which showed no extravasation of contrast.

CONCLUSION

The omental plug technique may be used as an alternative to surgery in selected cases of gastric perforation.

and license their derivative works on different terms, provided the original work is properly cited and the use is non-commercial. See: <http://creativecommons.org/licenses/by-nc/4.0/>

Manuscript source: Invited Manuscript

Received: October 31, 2019

Peer-review started: October 31, 2019

First decision: November 13, 2019

Revised: November 26, 2019

Accepted: December 13, 2019

Article in press: December 13, 2019

Published online: January 6, 2020

P-Reviewer: Ribeiro IB, Kwon KA, Aydin M

S-Editor: Wang YQ

L-Editor: Webster JR

E-Editor: Liu MY



Key words: Gastric perforation; Gastrointestinal stromal tumors; Gastric tumor; Surgery; Endoscopy; Suturing

©The Author(s) 2020. Published by Baishideng Publishing Group Inc. All rights reserved.

Core tip: We present three patients who were diagnosed with gastric gastrointestinal stromal tumors. All patients underwent endoscopic full-thickness resection. We describe a new technique in which the omental fat is pulled into the gastric lumen and clipped to the edges of the defect. Then, continuous endosutures or an endoloop were placed in the surrounding gastric mucosa and cinched leading to complete closure of the defect. This novel closure technique may be an alternative to surgery in selected cases of gastric perforation.

Citation: Sachdev AH, Iqbal S, Ribeiro IB, de Moura DTH. Use of omental patch and endoscopic closure technique as an alternative to surgery after endoscopic full thickness resection of gastric intestinal stromal tumors: A series of cases. *World J Clin Cases* 2020; 8(1): 120-125

URL: <https://www.wjgnet.com/2307-8960/full/v8/i1/120.htm>

DOI: <https://dx.doi.org/10.12998/wjcc.v8.i1.120>

INTRODUCTION

Gastrointestinal stromal tumors (GISTs) originate from interstitial cells of *Cajal*. GISTs can occur anywhere along the GI tract but are most commonly found in the stomach (60%-70% of cases), occurring less frequently in the small intestine (20%-30%), colon and rectum (5%), and esophagus (4%)^[1]. Large lesions have traditionally been removed surgically. However, with recent innovations in advanced endoscopy, GISTs located in the stomach are now removed endoscopically^[2]. If the lesion is located deep in the muscularis propria, the en-bloc removal entails endoscopic full-thickness resection (EFTR). EFTR is limited by the size of the full-thickness defect created. The currently available methods for closing defects endoscopically include metallic clipping (+/- endoloop placement), closure using over-the-scope metal clips, and suturing. However, these closure methods may not be successful for large and hard to access defects especially when operating in the retroflexed position. Hence, such defects will need emergent surgical closure. Here we describe a new innovative endoscopic technique to close large and hard to access defects after EFTR of gastric GISTs.

CASE PRESENTATION

Case one

An 81-year-old female was found to have a 22 mm gastric fundus muscularis propria (layer IV) subepithelial lesion on endoscopic ultrasonography (EUS). EUS-fine needle aspiration was performed and pathology confirmed a GIST. The lesion was initially marked circumferentially by the tip of a Dual Knife electrocautery system (Olympus, Tokyo, Japan). Submucosal solution was injected. The overlying mucosa was incised. The lesion was identified, and removed by a combination of Dual and IT-2 knife electrocautery (Olympus, Tokyo, Japan). A large full-thickness defect was noted. Despite the use of CO₂, capnoperitoneum was diagnosed and decompressed. Initial attempts at closure using endosuturing failed due to the slippage of sutures and T-tags. Attempts to close the defect using hemoclips and an endoloop were also unsuccessful. It was decided to pull omental fat into the gastric lumen and clip to the edges of the defect. Then, hemoclips along with endoloop placement ("tulip-bundle" technique) were used to close the defect (Figure 1). The patient did well post-procedure. Abdominal computed tomography (CT) was performed the next day, and extravasation of contrast was not observed.

Case two

The second case was a 79-year-old gentleman with a 28 mm gastric cardia muscularis propria GIST. The lesion was removed by EFTR. The resulting capnoperitoneum was

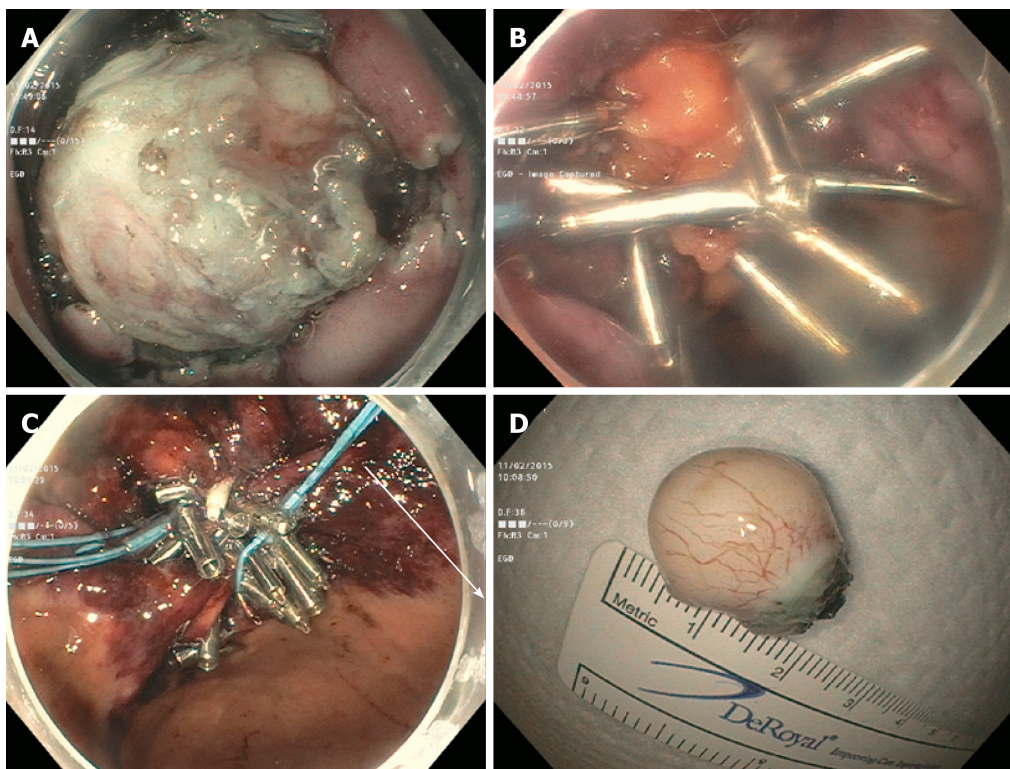

Figure 1 Full thickness resection of a gastrointestinal stromal tumor. A: Endoscopic image of the gastrointestinal stromal tumor; B: Omental Fat Plug; C: Endosutured Site; D: En block resection specimen.

decompressed. However, initial attempts at closing the large defect using an endosuture was only partially successful. Only the distal margin was closed. The proximal margin was difficult to visualize. Attempts at closure using hemoclips and an endoloop were unsuccessful. The omental fat was then pulled into the gastric lumen and clipped to the edges of the defect. Continuous endosutures were placed at four different areas in a purse-string fashion in the surrounding mucosa, and cinched leading to successful closure (Figure 2). A nasogastric tube was inserted, and attached to intermittent suction. No contrast extravasation was noted on abdominal CT the following day. The nasogastric tube was subsequently removed, and the patient was placed on a PO diet.

Case three

The third case was a 54-year-old gentlemen with a 35 mm gastric cardia muscularis propria GIST. The lesion was exophytic in location, and difficult to identify after incision of overlying mucosa. After identification with repeat EUS, the lesion was removed by a combination of IT-2 knife and snare polypectomy. The resulting capnoperitoneum was decompressed. The lesion was closed by the endoscopic omental patch technique as described in case two.

FINAL DIAGNOSIS

The three patients were diagnosed with muscularis propria GIST of the stomach.

TREATMENT

“Omental patching” was initially introduced in 1937 by Roscoe Reid Graham of Toronto to successfully close perforated duodenal ulcers. Generally, three or four full-thickness or seromuscular (as introduced by Lambert) sutures are placed perpendicularly between the edges of the perforation and are laid out on each side of the duodenum. A patch of omentum is then brought upward and the sutures are tied across^[3]. Here we describe omental patching *via* endoscopic techniques to close large and hard to access defects after EFTR of gastric GISTs.

In our practice, we have successfully used either hemoclippping along with

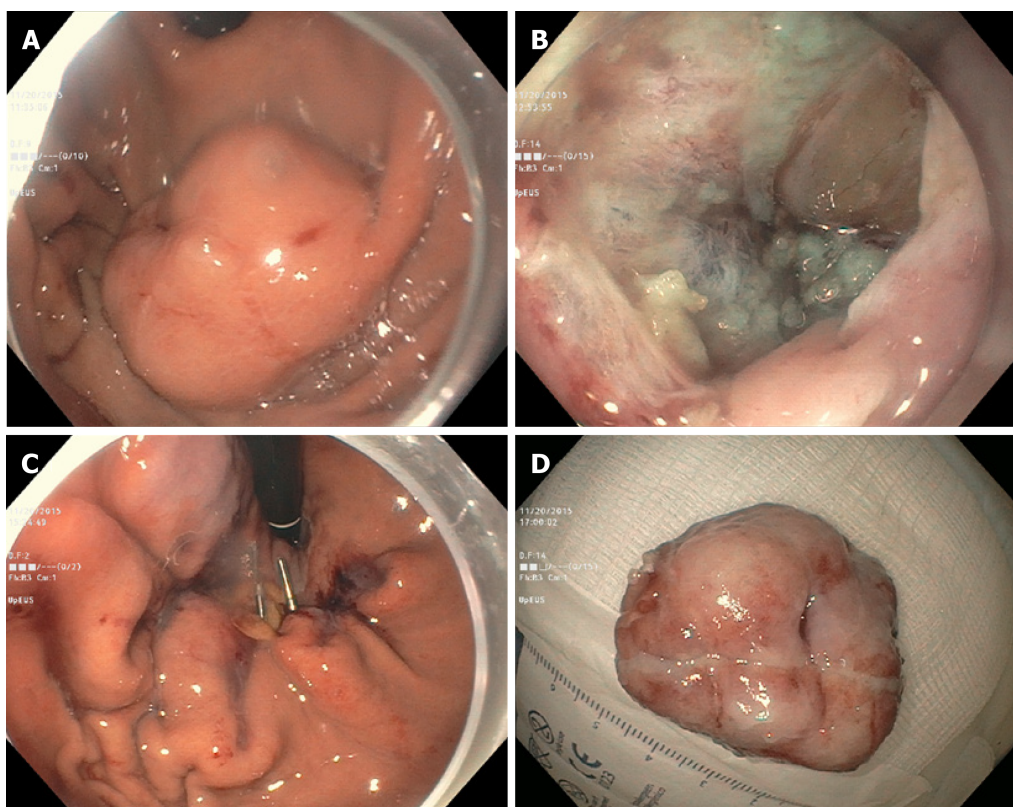

Figure 2 Full thickness resection of a gastrointestinal stromal tumor. A: Endoscopic image of the gastrointestinal stromal tumor; B: Omental fat plug; C: Endosutured site; D: En block resection specimen.

endoloop placement (“tulip-bundle” technique) or endosuturing to close iatrogenic defects. However, when lesions are located in either the gastric fundus or cardia these closure methods do not always succeed. In the three cases presented, the proximal edges (especially) were difficult to access due to the large size of the defects. The omentum was noted nearby. It was pulled inside the gastric lumen, and clipped to the edges of the defect. In two cases, continuous endosutures in a purse-string fashion were placed at four different sites around the defect and cinched. In one case, when endosuturing was not available, we used hemoclips along with endoloop placement (“tulip-bundle” technique). The resulting capnoperitoneum was decompressed in all cases by passing a 10 mL syringe half-filled with sterile saline into the right upper quadrant of the abdomen under aseptic conditions. The plunger was removed to let the CO₂ evacuate. Abdominal CT was performed one day post-procedure to rule out any contrast extravasation. Prophylactic antibiotics were given for 3-5 d. All procedures were performed under general anesthesia.

OUTCOME AND FOLLOW-UP

All lesions were successfully removed and iatrogenic defects were closed endoscopically. No post-procedure complications were noted. Post-procedure hospital length of stay ranged from 3-4 d. Histopathology examination showed GIST with complete R0 resection in all three cases. Pathology showed low-grade dysplasia, with the exception of case two which showed moderate grade dysplasia (with 6 per 50 HPF). No further surgical or oncological treatment was required. Patients were followed clinically in an outpatient setting with surveillance abdominal CT performed at 6 month intervals. The follow-up period ranged from 8-17 mo. No recurrence was noted (Table 1).

DISCUSSION

Traditionally, the majority of localized GISTs larger than 1 cm and involving the muscularis propria are managed *via* surgical resection. The consensus guidelines dictate that all GISTs greater than or equal to 2 cm in size should be resected^[1].

Table 1 Patient characteristics

Patient	Age (yr)	Sex	Lesion location	Indication for EFTR	Size of resected specimen	Length of hospital stay
One	81	F	Gastric fundus, proximal body	GIST	22 mm	3
Two	79	M	Gastric cardia	GIST	28 mm	4
Three	54	M	Gastric cardia	GIST	35 mm	4

EFTR: endoscopic full-thickness resection; GIST: gastrointestinal stromal tumor.

Although a 2 cm cutoff is somewhat arbitrary, the most recent data indicates that this is appropriate^[4]. The goal of surgery is complete resection of the tumor, leaving the pseudocapsule intact and obtaining negative margins. However, with recent innovations in advanced endoscopy, it is feasible to offer patients a less invasive approach for removal of their tumors^[5].

Endoscopic resection of GISTs has been reported; however, as the procedure is technically challenging and numerous obstacles may arise, the role of endoscopic resection is controversial. First, tumors may be difficult to access by endoscopy. Second, if a tumor is located deep in the muscularis propria, removal involves EFTR, which is technically challenging and is limited by the size of the defect created. Thus, it presents the inherent risk of positive margins. Furthermore, full-thickness resection imparts a risk of tumor spillage. Finally, the EFTR results in an iatrogenic perforation. Historically, iatrogenic GI perforations were referred for surgery. However, developments in advanced endoscopy have paved the way for novel endoscopic closure techniques^[6-8].

To date, different techniques have been designed for the closure of GI defects. Certain therapeutic methods have been more thoroughly explored in iatrogenic colonic perforations^[9-11]. With the development of endoscopic mucosal resection and endoscopic submucosal dissection, iatrogenic perforations have been seen more frequently over the last 20-30 years; this has allowed endoscopists additional opportunities to perform endoscopic closure.

A retrospective study from Japan by Minami *et al*^[12] revealed that endoclips are an effective conservative closure method for perforation caused by endoscopic mucosal resection. Multiple studies have reported on the use of the over-the-scope clip technique to close perforations^[13-16]. All studies concluded that this technique is an effective endoluminal closure method; however, the studies in question only assessed method efficacy on relatively small defects. For closure of full-thickness defects, Stavropoulos *et al*^[17] described the effectiveness of endoscopic suturing in clinical practice using the OverStitch. One limitation of this procedure is that it must be performed with a double channel gastroscope, which limits flexibility. Thus, suturing in a location such as the gastric fundus is often challenging.

The previously-noted closure methods may not be successful for large or difficult-to-access defects. Full-thickness resections will inherently leave a large defect. Hence, a novel technique for the closure of large and difficult-to-access defects caused by EFTR of GISTs located in the stomach was assessed in our series. Similar methods have been reported as early as 2001 in porcine models^[18]. Comparable techniques have also been attempted and described in case reports^[19,20]. While our report includes three cases, a larger sample size is needed to accurately assess the efficacy of this technique. If the closure of iatrogenic perforations with an omental patch using endoscopic techniques can be shown to be a reliable and reproducible procedure, it may become an attractive alternative to surgery, with the hope of reducing morbidity and mortality.

CONCLUSION

The omental plug closure technique may be used as an alternative to surgery in selected cases of gastric perforation. However, the technique requires the endoscopist to be experienced and proficient in endoscopic closure devices.

REFERENCES

- 1 Demetri GD, von Mehren M, Antonescu CR, DeMatteo RP, Ganjoo KN, Maki RG, Pisters PW, Raut CP, Riedel RF, Schuetz S, Sundar HM, Trent JC, Wayne JD. NCCN Task Force report: update on the management of patients with gastrointestinal stromal tumors. *J Natl Compr Canc Netw* 2010; 8 Suppl 2:

- S1-41; quiz S42-4 [PMID: 20457867 DOI: 10.6004/jncn.2010.0116]
- 2 **Kim SY**, Kim KO. Management of gastric subepithelial tumors: The role of endoscopy. *World J Gastrointest Endosc* 2016; **8**: 418-424 [PMID: 27298713 DOI: 10.4253/wjge.v8.i11.418]
 - 3 **Joensuu H**, Hohenberger P, Corless CL. Gastrointestinal stromal tumour. *Lancet* 2013; **382**: 973-983 [PMID: 23623056 DOI: 10.1016/S0140-6736(13)60106-3]
 - 4 **Miettinen M**, Lasota J. Gastrointestinal stromal tumors. *Gastroenterol Clin North Am* 2013; **42**: 399-415 [PMID: 23639648 DOI: 10.1016/j.gtc.2013.01.001]
 - 5 **Mori H**, Kobara H, Nishiyama N, Masaki T. Current status and future perspectives of endoscopic full-thickness resection. *Dig Endosc* 2018; **30** Suppl 1: 25-31 [PMID: 29658644 DOI: 10.1111/den.13042]
 - 6 **Al Ghossaini N**, Lucidarme D, Bulois P. Endoscopic treatment of iatrogenic gastrointestinal perforations: an overview. *Dig Liver Dis* 2014; **46**: 195-203 [PMID: 24210991 DOI: 10.1016/j.dld.2013.09.024]
 - 7 **Barrichello Junior SA**, Ribeiro IB, Fittipaldi-Fernandez RJ, Hoff AC, de Moura DTH, Minata MK, de Souza TF, Galvão Neto MDP, de Moura EGH. Exclusively endoscopic approach to treating gastric perforation caused by an intragastric balloon: case series and literature review. *Endosc Int Open* 2018; **6**: E1322-E1329 [PMID: 30410952 DOI: 10.1055/a-0743-5520]
 - 8 **de Moura DTH**, Ribeiro IB, Funari MP, Baptista A, Thompson CC, de Moura EGH. Novel use of a cardiac septal occluder to treat a chronic recalcitrant bariatric fistula after Roux-en-Y gastric bypass. *Endoscopy* 2019; **51**: E111-E112 [PMID: 30791049 DOI: 10.1055/a-0842-6287]
 - 9 **Cho S**, Zanati S, Yong E, Cirocco M, Kandel G, Kortan P, May G, Marcon N. Endoscopic cryotherapy for the management of gastric antral vascular ectasia. *Gastrointest Endosc* 2008; **68**: 895-902 [PMID: 18640673 DOI: 10.1016/j.gie.2008.03.1109]
 - 10 **Ribeiro IB**, de Moura DTH, Thompson CC, de Moura EGH. Acute abdominal obstruction: Colon stent or emergency surgery? An evidence-based review. *World J Gastrointest Endosc* 2019; **11**: 193-208 [PMID: 30918585 DOI: 10.4253/wjge.v11.i3.193]
 - 11 **Inayat F**, Aslam A, Grunwald MD, Hussain Q, Hurairah A, Iqbal S. Omental Patching and Purse-String Endosuture Closure after Endoscopic Full-Thickness Resection in Patients with Gastric Gastrointestinal Stromal Tumors. *Clin Endosc* 2019; **52**: 283-287 [PMID: 30300981 DOI: 10.5946/ce.2018.116]
 - 12 **Minami S**, Gotoda T, Ono H, Oda I, Hamanaka H. Complete endoscopic closure of gastric perforation induced by endoscopic resection of early gastric cancer using endoclips can prevent surgery (with video). *Gastrointest Endosc* 2006; **63**: 596-601 [PMID: 16564858 DOI: 10.1016/j.gie.2005.07.029]
 - 13 **Schlag C**, Wilhelm D, von Delius S, Feussner H, Meining A. EndoResect study: endoscopic full-thickness resection of gastric subepithelial tumors. *Endoscopy* 2013; **45**: 4-11 [PMID: 23254401 DOI: 10.1055/s-0032-1325760]
 - 14 **Voermans RP**, Le Moine O, von Renteln D, Ponchon T, Giovannini M, Bruno M, Weusten B, Seewald S, Costamagna G, Deprez P, Fockens P; CLIPPER Study Group. Efficacy of endoscopic closure of acute perforations of the gastrointestinal tract. *Clin Gastroenterol Hepatol* 2012; **10**: 603-608 [PMID: 22361277 DOI: 10.1016/j.cgh.2012.02.005]
 - 15 **Gubler C**, Bauerfeind P. Endoscopic closure of iatrogenic gastrointestinal tract perforations with the over-the-scope clip. *Digestion* 2012; **85**: 302-307 [PMID: 22614286 DOI: 10.1159/000336509]
 - 16 **Yilmaz B**, Unlu O, Roach EC, Can G, Efe C, Korkmaz U, Kurt M. Endoscopic clips for the closure of acute iatrogenic perforations: Where do we stand? *Dig Endosc* 2015; **27**: 641-648 [PMID: 25919698 DOI: 10.1111/den.12482]
 - 17 **Stavropoulos SN**, Modayil R, Friedel D. Current applications of endoscopic suturing. *World J Gastrointest Endosc* 2015; **7**: 777-789 [PMID: 26191342 DOI: 10.4253/wjge.v7.i8.777]
 - 18 **Hashiba K**, Carvalho AM, Diniz G, Barbosa de Aridrade N, Guedes CA, Siqueira Filho L, Lima CA, Coehlo HE, de Oliveira RA. Experimental endoscopic repair of gastric perforations with an omental patch and clips. *Gastrointest Endosc* 2001; **54**: 500-504 [PMID: 11577318 DOI: 10.1067/mge.2001.118444]
 - 19 **Abidi WM**, Thompson CC. Endoscopic closure of an iatrogenic perforation with an omental patch. *Gastrointest Endosc* 2016; **83**: 652 [PMID: 26386390 DOI: 10.1016/j.gie.2015.09.004]
 - 20 **Mönkemüller K**, Sarker S, Baig KR. Endoscopic creation of an omental patch with an over-the-scope clip system after endoscopic excavation and resection of a large gastrointestinal stromal tumor of the stomach. *Endoscopy* 2014; **46** Suppl 1 UCTN: E451-E452 [PMID: 25314189 DOI: 10.1055/s-0034-1377495]



Published By Baishideng Publishing Group Inc
7041 Koll Center Parkway, Suite 160, Pleasanton, CA 94566, USA
Telephone: +1-925-2238242
E-mail: bpgoffice@wjgnet.com
Help Desk: <https://www.f6publishing.com/helpdesk>
<https://www.wjgnet.com>

