

Dynamic perfluorinated gas MRI reveals abnormal ventilation despite normal FEV₁ in cystic fibrosis

Jennifer L. Goralski, ^{1,2,3} Sang Hun Chung, ⁴ Tyler M. Glass, ⁵ Agathe S. Ceppe, ^{1,2} Esther O. Akinnagbe-Zusterzeel, ⁴ Aaron T. Trimble, ^{1,2} Richard C. Boucher, ^{1,2} Brian J. Soher, ⁶ H. Cecil Charles, ⁷ Scott H. Donaldson, ^{1,2} and Yueh Z. Lee^{1,4}

¹Division of Pulmonary Diseases and Critical Care Medicine, Department of Medicine, ²Marsico Lung Institute, ³Division of Pediatric Pulmonology, Department of Pediatrics, ⁴Biomedical Research Imaging Center, and ⁵School of Medicine, University of North Carolina at Chapel Hill, Chapel Hill, North Carolina, USA. ⁶Center for Advanced Magnetic Resonance Development and ⁷Duke Image Analysis Laboratory, Department of Radiology, Duke University Medical Center, Durham, North Carolina, USA.

We hypothesized that dynamic perfluorinated gas MRI would sensitively detect mild cystic fibrosis (CF) lung disease. This cross-sectional study enrolled 20 healthy volunteers and 24 stable subjects with CF, including a subgroup of subjects with normal forced expiratory volume in the first second (FEV,; >80% predicted, n = 9). Dynamic fluorine-19-enhanced MRI (19 F MRI) were acquired during sequential breath holds while breathing perfluoropropane (PFP) and during gas wash-out. Outcomes included the fraction of lung without significant ventilation (ventilation defect percent, VDP) and time constants that described PFP wash-in and wash-out kinetics. VDP values (mean ± SD) of healthy controls (3.87% ± 2.7%) were statistically different from moderate CF subjects $(19.5\% \pm 15.5\%, P = 0.001)$ but not from mild CF subjects $(10.4\% \pm 9.9\%, P = 0.24)$. In contrast, the fractional lung volume with slow gas wash-out was elevated both in subjects with mild (9.61% \pm 4.87%; P = 0.0066) and moderate CF (16.01% ± 5.01%; P = 0.0002) when compared with healthy controls (3.84% ± 2.16%) and distinguished mild from moderate CF (P = 0.006). 19F MRI detected significant ventilation abnormalities in subjects with CF. The ability of gas wash-out kinetics to distinguish between healthy and mild CF lung disease subjects makes 19F MRI a potentially valuable method for the characterization of early lung disease in CF. This study has been registered at ClinicalTrials.gov (NCT03489590).

Conflict of interest: RCB is the Chairman of the Board of Parion Sciences. Parion Sciences is a privately held UNC spin-out company focused on developing therapies for CF.

RCB reports having equity in Parion Sciences and receiving monetary compensation as board chair. BJS holds patents assigned to Duke related to the ¹⁹F imaging technology. HCC holds patents assigned to Duke related to the ¹⁹F imaging technology. (Patent nos. 13/577926, 2011218194, 2793101, 2011800194020, 11745148.4, and PCTUS11025011.)

Copyright: © 2020, American Society for Clinical Investigation.

Submitted: September 10, 2019 **Accepted:** December 10, 2019 **Published:** January 30, 2020.

Reference information: JCI Insight. 2020;5(2):e133400. https://doi.org/10.1172/jci. insight.133400.

Introduction

In the era of highly effective cystic fibrosis transmembrane conductance regulator (CFTR) modulator therapy, new outcome measures that accurately reflect treatment effects and sensitively detect mild CF lung disease are needed. Typical clinical trial endpoints (e.g., spirometry, exacerbation frequency) require large sample sizes and have limited utility in young and mildly affected patients. Lung clearance index (LCI) is increasingly used in pediatric studies, but it is time consuming and difficult to perform in subjects with more advanced lung disease. Furthermore, these global lung assessments can be insensitive to regional changes in airflow obstruction, inflammation, and bronchiectasis (1). In contrast, high-resolution CT is able to detect focal disease (2) but requires radiation exposure and provides little physiologically relevant functional information outside of gas trapping.

MRI is rapidly emerging as an imaging modality that can detect both structural and functional changes within the lung without radiation exposure (3–7). This capability is particularly useful in CF, where bronchiectasis may be quite focal, especially early in the disease process. Recent advances in MR technology, including the development of ultra-short echo time (UTE) sequences and standardized CF scoring systems, have greatly improved the ability of MRI to visualize lung structure and will be essential for the conduct of multicenter studies (8). The use of inhaled hyperpolarized gases (e.g., ³He, ¹²⁹Xe) allows identification of regional ventilation defects (i.e., a functional assessment), but it requires sophisticated gas polarizers and is generally limited to single breath-hold image acquisitions due to consumption of the hyperpolarized gas. In contrast, fluorine-19–enhanced MRI (¹⁹F MRI), using commercially available perfluoropropane (PFP) as the inhaled



contrast agent, does not require external gas polarization; this feature allows characterization of regional ventilation kinetics using multiple breath sequences. PFP has low blood solubility, no known anesthetic effects, and extremely short spin-lattice relaxation times (~18 ms), making rapid image acquisition possible. Finally, PFP inhalation has been shown to be safe in healthy volunteers and patients with lung disease (9–11).

In this study, we assessed the ability of dynamic ¹⁹F MRI to characterize regional ventilation in healthy volunteers and subjects with CF. We hypothesized that ventilation defects would be identified by ¹⁹F MRI in CF subjects after multiple cycles of PFP inhalation. We further hypothesized that characterization of ventilation kinetics, via calculation of regional gas wash-in and wash-out time constants, would further increase the sensitivity of this modality to detect early ventilation abnormalities.

Results

Forty-four subjects were recruited (20 healthy volunteers and 24 subjects with CF). Thirteen subjects (7 healthy and 6 CF) were excluded from analysis due to (a) withdrawal of consent prior to MRI (n = 1), (b) screen failure due to the presence of Harrington rods (n = 1), and (c) technical issues that interfered with image acquisition (n = 10). Furthermore, 1 healthy male subject was excluded from analysis upon data review, as spirometry demonstrated an abnormal restrictive pattern and the subject was suspected to have undiagnosed lung disease. Figure 1 details the reasons for subject exclusion from analysis. Technical problems were primarily encountered early in the study and waned as the study team gained experience with study procedures. Therefore, 13 healthy controls and 18 subjects with CF had full data sets available for analysis (Table 1).

Mean forced expiratory volume in the first second (FEV₁) percent predicted for healthy controls was $104.8\% \pm 9.6\%$ (range 91-126), and mean FEV₁ percent predicted for all CF subjects was $76.8\% \pm 25.9\%$ (range 37-117). Nine CF subjects in a "mild CF" cohort (defined as FEV₁ $\geq 80\%$ predicted) had an average FEV₁ of $98.2\% \pm 12.1\%$. In the remaining CF subjects, spirometry reflected moderate/severe disease severity (mean FEV₁, $55.4\% \pm 15.9\%$; n = 9).

After gas exposure, no meaningful changes in mean FEV_1 in either healthy control (mean change in FEV_1 , 0.5% \pm 3.1%, P = 0.65) or CF subjects (mean change in FEV_1 , 0.89% \pm 2.14%, P = 0.13) were observed. Oxygen saturation remained over 90% in all subjects during study procedures, and no serious adverse events were noted. Two subjects noted a transient decrease in voice pitch (1 control, 1 CF), which returned to normal within several minutes after cessation of gas inhalation; this response was a known effect related to the increased density of the gas mixture compared with room air.

Table 2 provides the absolute and fractional ventilation defect volumes in each study group. Ventilation defect percentage (VDP) values were significantly higher in CF subjects than healthy volunteers (14.9% \pm 12.4% vs. 3.86% \pm 2.7%, P=0.004). Although a trend of higher VDPs in the mild CF group compared with healthy controls was observed, this difference was not statistically significant (10.4% \pm 9.9% vs. 3.86% \pm 2.7%, P=0.24). In sensitivity analyses, similar statistical results were obtained when using alternative definitions for a ventilation defect (Supplemental Tables 1 and 2; supplemental material available online with this article; https://doi.org/10.1172/jci.insight.133400DS1).

We next examined time constants that describe the rates of gas wash-in (τ_1) and wash-out (τ_2) . The frequency of each time constant within the ventilated lung was plotted. Examination of these histograms (Figure 2, A and B) suggested that τ_2 better discriminated between study groups than τ_1 . Using clustering analysis as described in the methods, the thresholds describing abnormal τ_1 and τ_2 were 64.44 seconds or 175.66 seconds for fast and slow kinetics, respectively. These were applied to quantitate the fraction of lung volume (FLV) occupied by voxels with fast or slow filling (τ_1) or emptying (τ_2) in each subject (Figure 2, C–F). As shown in Figure 2 and Table 3, the FLV with slow wash-out $(\tau_2 > 175.66$ seconds) and fast wash-out $(\tau_2 < 64.44$ seconds) discriminated between each of the study groups, including between healthy volunteers and mild CF subjects $(3.8\% \pm 2.2\% \text{ vs. } 9.6\% \pm 4.9\%, P = 0.007$ for slow wash-out; $74.4\% \pm 12.4\%$ vs. $60.9\% \pm 13.9\%, P = 0.04$ for fast wash-out). No differences were observed in either fast or slow wash-in. Figure 3 provides color-coded heatmaps of τ_2 values in individual subjects from each group.

As spirometry is the most commonly used measurement to assess the presence of lung disease in CF, we examined the relationship between spirometric parameters (FEV₁; FEF₂₅₋₇₅) and MRI ventilation indices (VDP; FLV with slow τ_2) (Figure 4). VDP showed significant negative correlations with FEV₁ (rho = -0.703; P = 0.001) and FEF₂₅₋₇₅ (rho = -0.686; P = 0.0015). Similarly, strong negative correlations between fractional lung volume with slow τ_2 and spirometric parameters were also observed (Figure 4; FEV₁, rho = -0.686, P = 0.0015; FEF₂₅₋₇₅, rho = -0.763, P < 0.0001).



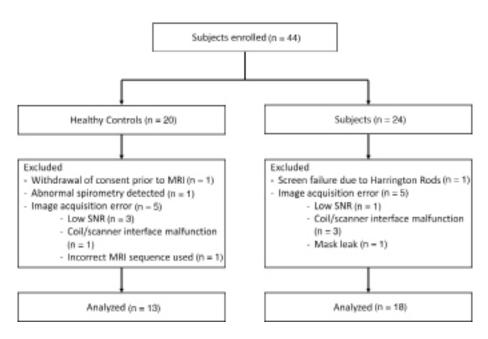

Figure 1. Consort diagram detailing reasons for subject exclusion from analysis.

Discussion

This was the first study to our knowledge using inhaled PFP and ¹⁹F MRI in CF subjects. As observed in other populations, we did not encounter any safety concerns, and the study procedures were quite feasible. Some imaging sessions did not produce adequate data, which is a limitation of this study. These failures primarily reflected patient claustrophobia or minor technical problems (e.g., PFP leak from face mask in subject with a beard) that occurred early in the study. Quality data were routinely obtained from the majority of subjects enrolled later in the study period, reflecting a learning curve with increased experience.

Other MR approaches can be used to characterize ventilation and gas exchange in the lung. Most commonly, hyperpolarized gases (¹²⁹Xe or ³He) are used for this purpose, although availability of these gases and the need for on-site polarization limit broader adoption. Furthermore, the presence of oxygen reduces the available signal from hyperpolarized gases, and decaying magnetization from effects other than ventilation (12) complicate the ability to perform dynamic imaging. Adding to this challenge, VDP analysis thresholds vary among studies using hyperpolarized gas (13–15), making it difficult to compare VDP values across studies.

In this study, we explored the feasibility of performing dynamic 19 F MRI in stable healthy volunteers and CF subjects of varying severity of lung disease. Similar to studies with hyperpolarized gas MRI with single breath VDP analysis (16–19), we observed ventilation defects in CF subjects after multiple cycles of PFP inhalation. These defects were most notable in the subgroup of CF subjects with moderate/severe disease. The numerical, but statistically nonsignificant, difference in VDP between healthy controls and mild CF subjects likely relates to variability in VDP values among the mild CF group. Indeed, 5 of 9 subjects in the mild CF group (FEV $_1 \ge 80\%$ predicted) had significantly abnormal VDPs (above the normal subject mean \pm 1 SD value; 4 of the 9 were above the normal subject mean \pm 2 SD values), suggesting greater sensitivity to disease than spirometry. Whether subjects with greater ventilation defects despite similar spirometry values are at greater risk for disease progression or would benefit from more aggressive interventions is unknown but of interest.

The identification of ventilation abnormalities in CF subjects is consistent with studies that used hyperpolarized helium, where single breath ventilation defects were detected in subjects with CF and preserved lung function (20). The volume of ventilation defects detected with hyperpolarized gas MRI and ¹⁹F MRI are not expected to correspond directly, due to differences in signal/noise ratio, gas density, and gas delivery. Furthermore, because ventilation defects were identified under near-equilibrium conditions in this study (5 breathing cycles of PFP wash-in), as compared with a single breath in hyperpolarized gas MRI studies, the obtained values cannot be directly compared. The ventilation



Table 1. Demographics of study population

	Control (<i>n</i> = 13)	Mild CF (n = 9)	Moderate CF (n = 9)
Male (n)	3	5	4
Female (n)	10	4	5
Age in years (range)	27 (19-41)	27 (22–40)	33 (19-65)
Height (cm ± SD)	169.1 ± 10.4	171.3 ± 8.4	164 ± 8.8
Pre-MRI FEV, (% pred mean ± SD)	104.8% ± 9.6%	98.2% ± 12.1%	55.4% ± 15.9%
Pre-MRI FEV, % pred median (range)	103 (91-126)	104 (82-117)	49 (37–75)
CFTR modulator use	N/A	IVA (n = 1) LUM/IVA (n = 3) TEZ/IVA (n = 1) No modulator (n = 4)	IVA (n = 0) LUM/IVA (n = 3) TEZ/IVA (n = 0) No modulator (n = 5)
Average exacerbations/year	N/A	1.89	2.33

For CF patients, average exacerbations/year indicates the average number of CF exacerbations treated with oral, inhaled, or IV antibiotics over a 4-year time frame. LUM, lumacaftor; IVA, ivacaftor; TEZ, tezacaftor.

defects seen in this study represent a multiple breath VDP (i.e., areas that failed to fill with gas even after multiple breaths of test gas and time allotted for collateral ventilation). VDP values with each method may be differentially impacted by factors such as partial airways obstruction, collateral ventilation, or differences in tracer gas density.

In contrast to comparisons of VDP between groups, the fractional lung ventilation with abnormal gas wash-out time constant values significantly discriminated between healthy volunteers and CF subjects with normal FEV₁ values, while also discriminating between mild and moderate/severe disease severity. This index of dynamic regional ventilation, therefore, appears to be more sensitive than steady-state VDP for the detection of mild CF lung disease. The relative sensitivity of these dynamic indices of ventilation to detect mild disease in CF, in comparison with single breath VDP analyses by traditional hyperpolarized gas MRI, is unknown but a question of interest. Similarly, the relative repeatability and feasibility of these techniques should be assessed and considered in future studies.

Interestingly, in contrast to wash-out kinetics, gas wash-in kinetics were not different in CF and healthy subjects. The reasons for this difference are unclear. Because all subjects inhaled PFP during exactly 5 breathing cycles, a possibility is that we incompletely sampled the slow wash-in phase in CF subjects, which reduced our ability to discriminate between healthy and CF subjects. It is theoretically possible that, if subjects were to continue to breathe PFP beyond the 5 cycles (i.e., reach a true plateau), then a slower gas wash-in tail would have been identified in CF subjects.

In order to develop a robust analytical plan for both static (VDP) and dynamic ventilation indices, we

Table 2. 19F MRI steady state ventilation defect assessments

Variable	Healthy volunteers (n = 13)	All CF (n = 18)	Mild CF (n = 9)	Moderate/severe CF (n = 9)
Anatomic lung Mean (SD) volume (mL) Median (range)	4212.0 (793.9)	4725.1 (842.4)	4829.0 (641.9)	4621.2 (1035.3)
	3890.6 (3173.4-549.4)	4624.7 (3369.7–6204.5)	4647.1 (3938.7–6013.5)	4439.1 (3369.7-6204.5)
Ventilation Mean (SD) defect volume Median (range) (mL)	160.6 (112.0)	722.7 (659.0)	499.7 (460.5)	945.8 (773.8)
	91.4 (50.4–356.8)	519.7 (25.2–2343.8)	448.2 (25.2–1497.1)	654.5 (254.9–2343.8)
Ventilation defect percentage (% of mean)	3.86 (2.7)	14.9 (12.4)	10.4 (9.9) ^A	19.5 (13.5) ⁸

VDP after fifth PFP inhalation cycle in healthy volunteers, all subjects with CF, and subgroups. ANOVA VDP percent = 0.002. Tukey's HSD performed for multiple comparisons. ^Comparison between healthy and mild VDP, P = 0.24. BCOmparison between healthy and moderate VDP, P = 0.001. Comparison between mild and moderate VDP, P = 0.11.



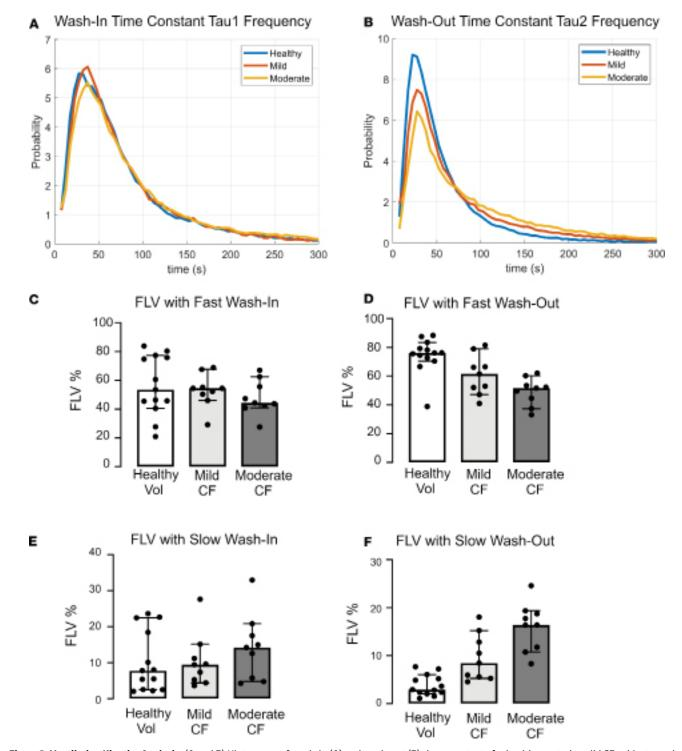

Figure 2. Ventilation Kinetics Analysis. (**A** and **B**) Histograms of wash-in (**A**) and wash-out (**B**) time constants for healthy controls, mild CF subjects, and moderate CF subjects. (**C**-**F**) Scatter and box plots (median ± 95% CI) demonstrating FLV of fast wash-in (**C**), fast wash-out (**D**), slow wash-in (**E**), and slow washout (**F**). ANOVA. Tukey's honest significance test (HSD) was performed for multiple between-group comparisons. Slow emptying fraction: healthy vs. mild CF, *P* = 0.007; mild CF vs. mod CF, *P* = 0.006. Fast emptying fraction: healthy vs. mild CF, *P* = 0.04; mild vs. moderate CF, *P* = 0.13).

were challenged analytically to choose a technique to set useful thresholds that allow discrimination between groups. The threshold that defines a ventilation defect has been empirically defined by several methods in the hyperpolarized gas literature (13–15). To address this issue, we repeated our analyses using literature-defined thresholds and empirically defined thresholds, as well as thresholds defined using unsupervised, normal-mixtures clustering. Importantly, our statistical conclusions did not change, regardless of the threshold definition



Table 3. Kinetics of 19F MRI ventilation wash-in/wash-out

	Variable	Healthy volunteers (n = 13)	All CF (n = 18)	Mild CF (<i>n</i> = 9)	Moderate/severe CF (n = 9)
FLV with fast τ,	Mean (SD)	56.4 (20.8)	50.6 (11.8)	53.2 (11.7)	47.9 (12.1)
	Median (range)	53.6 (21.0-83.9)	50.38 (27.6-68.9)	54.5 (29.2–68.9)	44.4 (27.6–67.1)
FLV with slow τ,	Mean (SD)	10.2 (8.5)	12.3 (8.3)	10.4 (7.4)	14.2 (9.2)
	Median (range)	7.8 (2.0–23.6)	5.8 (3.6–33.0)	9.5 (3.6-27.6)	14.2 (4.2–33.0)
FLV with	Mean (SD)	74.4 (12.4)	55.1 (13.0)	60.9 (13.9) ^B	49.4 (9.6) ^c
fast τ, ^A	Median (range)	76.1 (38.8–88.3)	53.0 (41.0-81.6)	61.5 (41.0–81.6)	51.7 (33.1–62.1)
FLV with slow τ ₂ ^A	Mean (SD)	3.8 (2.2)	12.8 (5.8)	9.6 (4.9) ^D	16.0 (5.0) [€]
	Median (range)	3.0 (1.5–7.7)	11.8 (4.6-24.6)	8.5 (4.6-28.1)	16.4 (8.3–24.6)

Statistical gas kinetic results. Fractional lung volume (FLV) represents the percentage of lung with fast and slow wash-in and wash-out time constants. ^{A}P value via ANOVA < 0.0001 for FLV with fast and slow τ_2 . Tukey's HSD performed for multiple comparisons. B Comparison between healthy and mild FLV with fast τ_2 , P = 0.04. C Comparison between healthy and moderate FLV with fast τ_2 , P = 0.0002. Comparison between mild and moderate FLV with fast τ_2 , P = 0.007. E Comparison between healthy and moderate FLV with fast τ_2 , P = 0.0001. Comparison between mild and moderate FLV with fast τ_2 , P = 0.006.

that was used. Ultimately, we chose to report the values for VDP defined as voxels under 10% of the individual's maximal signal intensity, recognizing that this may serve as a guideline to future investigators.

We took a similar approach to identifying the thresholds that defined τ_1 and τ_2 values that discriminated between groups. Whether thresholds were defined by visual inspection of data histograms or through use of normal mixtures clustering analyses, similar conclusions were reached. Although the FLV with slow and fast τ_2 values differentiated between normal and mild CF subjects, it is possible that even greater discrimination between health and mild CF disease can be achieved by exploring other PFP inhalation patterns that were not tested in this study. One important limitation of this study is the absence of test-retest variability data. Although data in asthma suggest acceptable short-term repeatability (21), this is a critical step in the development of ¹⁹F MRI for CF. Reassuringly, repeatability studies with hyperpolarized gas MRI in CF do suggest that ventilation defects are quite stable (19), lowering the chance the intrinsic biological variability will be limiting. Future studies will address these concerns.

In conclusion, we demonstrated the capability of dynamic ¹⁹F MRI to detect ventilation defects and to visualize slow emptying compartments in subjects with mild CF lung disease. These findings suggest that dynamic assessment of PFP gas wash-out with ¹⁹F MRI is more sensitive to disease than spirometry. After adapting this technology for use in pediatric patients and incorporating emerging MR assessments of lung structure (e.g., UTE ¹H-MRI), this MR technology may provide a safer and more comprehensive means of characterizing early lung disease. As new therapies are developed for CF patients with increasingly mild disease, these techniques could have a profound impact on our ability to assess treatment responses in this population. The combination of these capabilities is likely to make ¹⁹F MRI superior to other lung-imaging modalities. ¹⁹F MRI presents an ionizing radiation–free method of quantitatively measuring lung function in both healthy and diseased populations, offering an alternative outcome measure for CF clinical trials.

Methods

Subject demographics are shown in Table 1. Twenty healthy volunteers (mean age 27 years) and 24 subjects with stable CF (mean age 30 years) were recruited between November 2014 and April 2018. Healthy volunteers were nonsmokers with normal spirometry and no contraindications to MRI. CF subject exclusion criteria included FEV_1 under 35%, active smoking, coexistent asthma, recent pulmonary exacerbation, a contraindication to MRI, or investigational drug use. A subcohort of CF subjects with preserved lung function (FEV₁ > 80% predicted) was specifically targeted for inclusion.

Spirometry. Spirometry was performed using a KoKo spirometer (NSpire Health) according to American Thoracic Society guidelines (22).

MRI procedures. ¹H-MRI GRE VIBE images were acquired during a 15-second breath hold, followed by ¹⁹F MRI with inhaled PFP as the gaseous contrast agent (79% PFP; 21% O₂, premixed medical grade gas; Air Liquide Healthcare). Scans were performed on a Siemens Prisma 3.0 Tesla MRI system (Siemens Medical Systems) with a commercially available 8-channel ¹⁹F-tuned chest coil (ScanMed Inc.). MR parameters



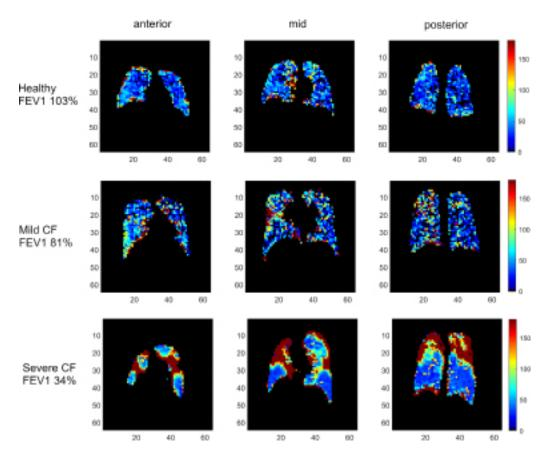

Figure 3. Representative color-coded heatmaps of τ_2 , demonstrating distribution of voxels with prolonged gas washout. The x and y axes are marked in centimeters. (A) Healthy control. (B) Mild CF. (C) Moderate CF.

for proton images were as follows, using Siemens GRE: TE, 3.34 ms; TR, 108 ms; flip angle, 25; resolution, 3.125 mm \times 3.125 mm \times 15 mm. MR parameters for the ¹⁹F images were as follows, using SIEMENS 3D VIBE: repetition time (TR), 13 ms; echo time (TE), 1.61 ms; averages, 2; flip angle (FA), 70; resolution, 6.25 mm \times 6.25 mm; slice thickness, 15 mm; number of slices, 18.

A gas-delivery system using a mask/non-rebreathing circuit was manufactured based on prior work by Halaweish and colleagues (11, 23) and delivered PFP or room air during scans. Ventilation was monitored and coached using a pneumotachometer, and gas-empty bag sensors automatically triggered a switch to room air if the PFP source was depleted during the study.

During gas wash-in cycles, subjects took 1 tidal breath of PFP, exhaled via a 1-way valve, and then inhaled PFP for a deep inspiration and 12-second breath hold while images were obtained. Five imaging cycles were performed without breaks during PFP inhalation (wash-in, lasting approximately 2 minutes). After switching to room air, an identical breathing pattern and imaging was performed to characterize PFP wash-out. A minimum of 5 wash-out imaging cycles were performed, with additional room air cycles repeated if residual PFP signal was visible.

Safety assessments. Pulse oximetry, exhaled CO₂, and heart rate were monitored during the MRI procedure. These signals were digitized and recorded through a pair of digitizing acquisition modules (Windaq, Model DI-149, DataQ Instruments). Spirometry was performed before and after gas inhalation/MRI sequences.

Image processing. MRI processing was performed via semiautomated in-house scripts using MATLAB (Mathworks Inc.), 3D Slicer (http://www.slicer.org, v4.8.1), and custom Python software (Python Software Foundation; available upon request via Material Transfer Agreement). A near steady state image was defined as the fifth wash-in image from the 4D functional ¹⁹F data set (Figure 5 and Supplemental Videos 1–3). Lung boundaries and regions of interest were defined using the steady state image and the proton scan using 3D Slicer, using both semiautomated region growing and manual visual registration. Maximal signal intensity for each subject was defined as the 95th percentile of that individual subject's intensity dis-



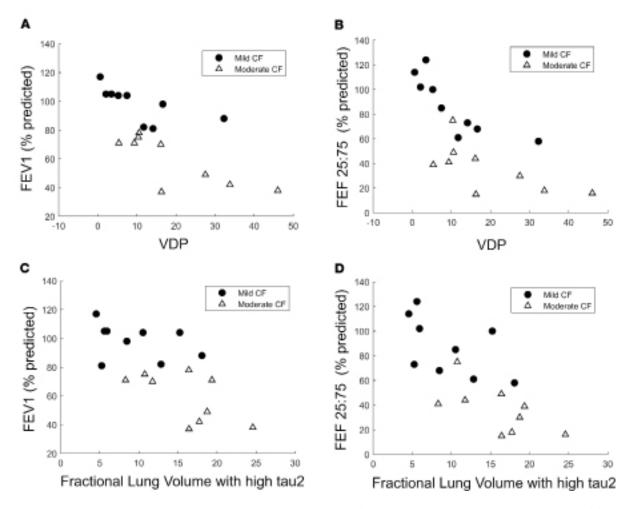

Figure 4. Correlations of VDP and FLV with FEV₁, Scatterplot demonstrating the correlation (via Spearman rank-order correlation) of VDP with FEV₁ (**A**) and FEF₂₅₋₇₅ (**B**) in CF subjects. (**A**) FEV₁ correlation coefficient, -0.703; P = 0.001. (**B**) FEF₂₅₋₇₅ correlation coefficient, -0.686; P = 0.0015. **C** and **D** demonstrate correlation of FLV with slow τ_2 with FEV1 and FEF₂₅₋₇₅ correlation coefficient, -0.686; P = 0.0015. (**D**) FEF₂₅₋₇₅ correlation coefficient, -0.763; P < 0.0001.

tribution to exclude outlying voxels. After noise correction by subtracting mean background signal, VDP was defined as voxels not meeting a threshold of over 10% of the maximal signal intensity.

To evaluate regional dynamic ventilation, PFP signals were analyzed in the time domain for all ventilated voxels with custom Python software. The signal-time curve for each voxel was fitted with an exponential model to estimate the time constants that characterized the kinetics of gas wash-in (τ_1) and wash-out (τ_2), based on a previously described ventilation model (24).

This study has been registered at ClinicalTrials.gov(NCT03489590).

Statistics. Statistical analyses were performed using JMP Pro 14 and SigmaPlot. Changes in FEV₁ percentage predicted before and after gas exposure were analyzed with paired, 2-tailed t tests for healthy and CF subjects separately. The frequency of each time constant in the whole ventilated lung was calculated and displayed via histograms and τ maps. Normal mixture clustering was performed on all τ_1 and τ_2 values in all subjects, specifying a 3-cluster analysis (fast, regular, and slow). Two thresholds for each parameter were defined based on the resulting cluster edges, describing abnormal τ_1 and τ_2 . These thresholds were confirmed by visual inspection of the histograms, and a sensitivity analysis showing that selection of other thresholds did not alter the conclusions is presented in Supplemental Tables 1 and 2. Percentage of lung volume occupied by voxels above and below clustering-defined thresholds were compared between healthy, mild CF, and moderate CF groups with 1-way ANOVA, followed by group comparisons corrected with Tukey's method for multiple comparisons. Correlations between fractional lung volumes and spirometry measurements were performed using Spearman rank order correlation. All tests were 2 sided, and P values less than 0.05 were considered significant.



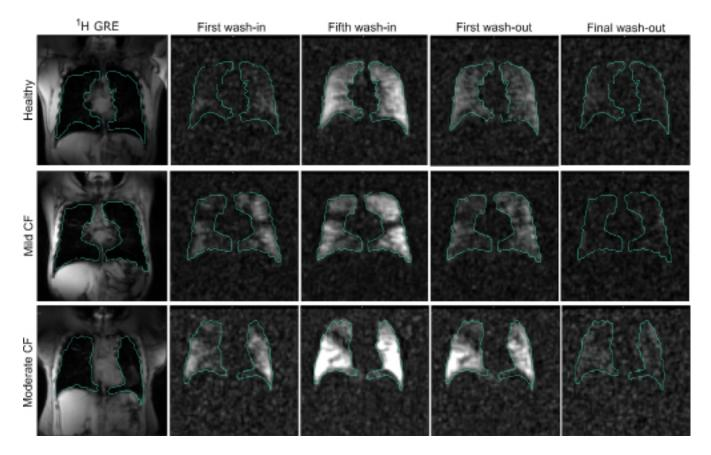

Figure 5. Example 4D ¹⁹F image set for a healthy control, mild CF subject, and moderate CF subject with lung contours. All image sets are 3D so acquisition over time results in a 4D data set. Steady state image for VDP calculation is defined as the fifth wash-in image. Images in sequence: ¹H GRE, first wash-in, fifth wash-in, first wash-out, final wash-out. Signal/noise ratio (SNR) for first wash-in in mild CF subject was 8.342 ± 3.078, compared with SNR of 15.562 ± 4.073 for fifth wash-in image.

Study approval. This study was conducted in accordance with the amended Declaration of Helsinki. The University of North Carolina IRB approved the study, and written informed consent was obtained from all participants.

Author contributions

JLG had full access to all of the data in the study and takes responsibility for the integrity of the data and the accuracy of the data analysis, including and especially any adverse effects. She assumes full responsibility for the integrity of the submission as a whole, from inception to published article. TMG, ASC, EOAZ, ATT, RCB, BJS, and HCC contributed substantially to data analysis and interpretation. JLG, SHC, SHD, and YZL contributed substantially to study design, data acquisition, data analysis, and interpretation. All authors contributed to manuscript writing and/or critical review of the manuscript.

Acknowledgments

This work was supported by NIH P30 DK065988, NIH 4 K12 HL 119998-4, CFF GORALS12L0, CFF PACE GORALS16AC0, and DONALD18Y7. We also acknowledge the regulatory assistance of the North Carolina Translational and Clinical Sciences (NC TraCS) Institute, which is supported by the National Center for Advancing Translational Sciences (NCATS), NIH, through grant award number UL1TR002489. Some of these results have been previously reported in the form of an abstract (25) (North American Cystic Fibrosis Conference, October 27–29, 2016, Orlando, Florida, USA).

Address correspondence to: Jennifer Goralski, Marsico Lung Institute/UNC Cystic Fibrosis Center, University of North Carolina at Chapel Hill, CB 7248, 125 Mason Farm Road, Chapel Hill, North Carolina 27599, USA. Phone: 919.445.0331; Email: jennifer_goralski@med.unc.edu.



ATT's present address is: Division of Pulmonary and Critical Care Medicine, School of Medicine, Oregon Health and Science University, Portland, Oregon, USA.

- Gustafsson PM, De Jong PA, Tiddens HA, Lindblad A. Multiple-breath inert gas washout and spirometry versus structural lung disease in cystic fibrosis. *Thorax*. 2008;63(2):129–134.
- Mott LS, et al. Progression of early structural lung disease in young children with cystic fibrosis assessed using CT. Thorax. 2012;67(6):509-516.
- Puderbach M, et al. Assessment of morphological MRI for pulmonary changes in cystic fibrosis (CF) patients: comparison to thin-section CT and chest x-ray. *Invest Radiol.* 2007;42(10):715–725.
- Eichinger M, et al. Magnetic resonance-compatible-spirometry: principle, technical evaluation and application. Eur Respir J. 2007;30(5):972–979.
- Altes TA, Eichinger M, Puderbach M. Magnetic resonance imaging of the lung in cystic fibrosis. Proc Am Thorac Soc. 2007;4(4):321–327.
- Kruger SJ, Nagle SK, Couch MJ, Ohno Y, Albert M, Fain SB. Functional imaging of the lungs with gas agents. J Magn Reson Imaging. 2016;43(2):295–315.
- Wielpütz MO, et al. Magnetic resonance imaging detects changes in structure and perfusion, and response to therapy in early cystic fibrosis lung disease. Am J Respir Crit Care Med. 2014;189(8):956–965.
- 8. Eichinger M, et al. Morphologic and functional scoring of cystic fibrosis lung disease using MRI. Eur J Radiol. 2012;81(6):1321-1329.
- Couch MJ, et al. Pulmonary ultrashort echo time 19F MR imaging with inhaled fluorinated gas mixtures in healthy volunteers: feasibility. Radiology. 2013;269(3):903–909.
- Gutberlet M, et al. Free-breathing Dynamic ¹⁹F Gas MR Imaging for Mapping of Regional Lung Ventilation in Patients with COPD. Radiology. 2018;286(3):1040–1051.
- Halaweish AF, et al. Perfluoropropane gas as a magnetic resonance lung imaging contrast agent in humans. Chest. 2013;144(4):1300–1310.
- 12. Miller GW, Mugler JP, Sá RC, Altes TA, Prisk GK, Hopkins SR. Advances in functional and structural imaging of the human lung using proton MRI. *NMR Biomed*. 2014;27(12):1542–1556.
- 13. Coxson HO, Leipsic J, Parraga G, Sin DD. Using pulmonary imaging to move chronic obstructive pulmonary disease beyond FEV1. Am J Respir Crit Care Med. 2014;190(2):135–144.
- He M, et al. Extending semiautomatic ventilation defect analysis for hyperpolarized (129)Xe ventilation MRI. Acad Radiol. 2014;21(12):1530–1541.
- Svenningsen S, et al. Hyperpolarized (3) He and (129) Xe MRI: differences in asthma before bronchodilation. J Magn Reson Imaging. 2013;38(6):1521–1530.
- Rayment JH, et al. Hyperpolarised ¹²⁹Xe magnetic resonance imaging to monitor treatment response in children with cystic fibrosis. Eur Respir J. 2019;53(5):1802188.
- Couch MJ, et al. A two-center analysis of hyperpolarized ¹²⁹Xe lung MRI in stable pediatric cystic fibrosis: Potential as a biomarker for multi-site trials. J Cyst Fibros. 2019;18(5):728–733.
- Smith LJ, et al. Patterns of regional lung physiology in cystic fibrosis using ventilation magnetic resonance imaging and multiple-breath washout. Eur Respir J. 2018;52(5):1800821.
- Kirby M, et al. Quantitative evaluation of hyperpolarized helium-3 magnetic resonance imaging of lung function variability in cystic fibrosis. Acad Radiol. 2011;18(8):1006–1013.
- Thomen RP, Walkup LL, Roach DJ, Cleveland ZI, Clancy JP, Woods JC. Hyperpolarized ¹²⁹Xe for investigation of mild cystic fibrosis lung disease in pediatric patients. J Cyst Fibros. 2017;16(2):275–282.
- 21. Cecil C, et al. Short Term Repeatability of Perfluorinated Gas Imaging in a Series of Subjects with Asthma (Mild and Moderate/Severe). Paper presented at: American Thoracic Society 2015 International Conference; May 15–20, 2015; Denver, Colorado, USA. http://www.atsjournals.org/doi/book/10.1164/ajrccm-conference.2015. Accessed January 6, 2020.
- 22. Miller MR, et al. Standardisation of spirometry. Eur Respir J. 2005;26(2):319–338.
- 23. Halaweish AF, Charles HC. Physiorack: an integrated MRI safe/conditional, gas delivery, respiratory gating, and subject monitoring solution for structural and functional assessments of pulmonary function. *J Magn Reson Imaging*. 2014;39(3):735–741.
- Simon BA, Marcucci C, Fung M, Lele SR. Parameter estimation and confidence intervals for Xe-CT ventilation studies: a Monte Carlo approach. J Appl Physiol. 1998;84(2):709–716.
- Goralski J, Akinnagbe E, Charles HC, Donaldson S, Lee Y. 220. Perfluorinated Gas MRI Detects Regional Ventilation Heterogenity in CF. Paper presented at: The 30th Annual North American Cystic Fibrosis Conference; October 27–29, 2016; Orlando, Florida, USA.