

Successful treatment of systemic sclerosis complicated by ventricular tachycardia with a cardiac resynchronization therapy-defibrillator: A case report

Yuan-Yuan Chen, Hui Yan, Jian-Hua Zhu

ORCID number: Yuan-Yuan Chen (0000-0001-8995-2881); Hui Yan (0000-0003-4991-5183); Jian-Hua Zhu (0000-0002-5389-6686).

Author contributions: Chen YY collected the patient's clinical data and drafted the manuscript; Yan H and Zhu JH provided supervision and critical revision of the manuscript.

Informed consent statement: Written informed consent was obtained from the patient for publication of this report and any accompanying images.

Conflict-of-interest statement: The authors declare that there is no conflict of interest regarding the publication of this paper.

CARE Checklist (2016) statement: The authors have read the CARE Checklist (2016), and the manuscript was prepared and revised according to the CARE Checklist (2016).

Open-Access: This article is an open-access article that was selected by an in-house editor and fully peer-reviewed by external reviewers. It is distributed in accordance with the Creative Commons Attribution NonCommercial (CC BY-NC 4.0) license, which permits others to distribute, remix, adapt, build upon this work non-commercially, and license their derivative works on different terms, provided the original work is properly cited and the use is non-commercial. See: <http://creativecommons.org/licenses/by-nc/4.0/>

Yuan-Yuan Chen, Hui Yan, Jian-Hua Zhu, Department of Cardiology, The First Affiliated Hospital, School of Medicine, Zhejiang University, Hangzhou 310003, Zhejiang Province, China

Corresponding author: Jian-Hua Zhu, MD, Chief Doctor, Department of Cardiology, The First Affiliated Hospital, School of Medicine, Zhejiang University, Qingchun Road, No. 79, Hangzhou 310003, Zhejiang Province, China. 1183039@zju.edu.cn

Abstract

BACKGROUND

Systemic sclerosis is a rare connective tissue disease characterized by localized or diffuse skin thickening and fibrosis, which usually accumulates in various organs throughout the body. Tachyarrhythmia is a common clinical manifestation of cardiovascular damage in systemic sclerosis patients. However, few studies have reported the use of catheter ablation and an implantable cardioverter defibrillator in patients with systemic sclerosis complicated by ventricular tachycardia.

CASE SUMMARY

A 39-year woman with an 11-year history of systemic sclerosis was referred to our hospital due to three syncopal episodes in the past 6 mo. The results of an electrocardiogram and a transthoracic echocardiogram revealed ventricular tachycardia and left ventricular systolic and ventricular septum segmental motion abnormalities, respectively. The results of an electrocardiogram showed a sinus rhythm with complete blockage of the left bundle branch. In light of the progressive nature of systemic sclerosis, the presence of a left bundle branch block, and the decreased ejection fraction, a cardiac resynchronization therapy-defibrillator was implanted. The patient's clinical conditions improved, and at the 3-mo follow-up, the patient was free of ventricular tachycardia and all cardiac symptoms.

CONCLUSION

We report the first case of systemic sclerosis complicated by ventricular tachycardia that was successfully treated with a cardiac resynchronization therapy-defibrillator.

Key words: Systemic sclerosis; Ventricular tachycardia; Cardiac resynchronization therapy-defibrillator; Case report

ses/by-nc/4.0/

Manuscript source: Unsolicited manuscript

Received: December 11, 2019

Peer-review started: December 11, 2019

First decision: January 17, 2020

Revised: January 30, 2020

Accepted: March 11, 2020

Article in press: March 21, 2020

Published online: March 26, 2020

P-Reviewer: Barik R, Pastromas S

S-Editor: Gong ZM

L-Editor: Wang TQ

E-Editor: Xing YX



©The Author(s) 2020. Published by Baishideng Publishing Group Inc. All rights reserved.

Core tip: Systemic sclerosis, a rare connective tissue disease, associates with various cardiovascular diseases. Tachyarrhythmia is a common clinical manifestation of cardiovascular damage in systemic sclerosis patients, and the occurrence of ventricular abnormalities is closely correlated with death. We report the first successful case of cardiac resynchronization therapy-defibrillator implantation in a patient with systemic sclerosis complicated by ventricular tachycardia.

Citation: Chen YY, Yan H, Zhu JH. Successful treatment of systemic sclerosis complicated by ventricular tachycardia with a cardiac resynchronization therapy-defibrillator: A case report.

World J Clin Cases 2020; 8(6): 1129-1136

URL: <https://www.wjgnet.com/2307-8960/full/v8/i6/1129.htm>

DOI: <https://dx.doi.org/10.12998/wjcc.v8.i6.1129>

INTRODUCTION

Systemic sclerosis is a rare connective tissue disease characterized by localized or diffuse skin thickening and fibrosis, which usually accumulates within various organs throughout the body. It can be classified into two subtypes: Diffuse cutaneous systemic sclerosis and limited cutaneous systemic sclerosis. Systemic sclerosis patients also present with various cardiovascular diseases, with myocardial fibrosis revealed in 80% of subjects during autopsy^[1]. Tachyarrhythmia is a common clinical manifestation in systemic sclerosis patients. In a previous study, 24-h Holter recordings were carried out on 183 patients with systemic sclerosis. Ventricular ectopic beats were observed in 67% of the patients, and ventricular tachycardia was noticed in 7% of the patients. Most importantly, the occurrence of ventricular abnormalities has been reported to be closely associated with death^[2].

CASE PRESENTATION

Chief complaints

A 39-year-old woman with a history of systemic sclerosis was admitted to our hospital for treatment following three syncopal episodes within the past 6 mo.

History of present illness

The patient's cardiac symptoms started 6 mo ago and worsened in the past 1 mo.

History of past illness

The patient was diagnosed with diffuse systemic sclerosis based on Raynaud's phenomenon and presented with pain; sclerodactyly; sclerotic changes extending from the fingers to the forearms, as well as on the face and trunk; and positive results of an anti-Scl70 antibody test and a skin biopsy at our hospital 11 years ago. Timeline of the diagnosis and treatment is shown in [Table 1](#). The patient was well controlled by treatment with prednisone, colchicine, and hydroxychloroquine until 2017, after which her conditions progressively worsened. The results of an electrocardiogram (ECG) at rest showed a sinus rhythm with QS waves from V1 to V3, an intraventricular conduction block (QRS duration, 118 ms), and a change of the ST-T wave ([Figure 1A](#)). The results of a transthoracic echocardiogram (TTE) showed left ventricular diastolic dysfunction, normal left ventricular systolic function with an ejection fraction of approximately 59%, and tachycardia. The results of coronary computed tomography angiography showed no abnormality ([Figure 1B and C](#)), whereas those of chest computed tomography showed lung nodules. The cardiothoracic ratio was 54%. In laboratory tests, the serum creatine kinase level was 323 IU/L, and the creatine kinase-muscle brain level was 31 IU/L. The erythrocyte sedimentation rate was 30 mm/h, and the cardiac troponin I level was 0.613 ng/mL. The patient's clinical conditions improved greatly after treatment with prednisone and aspirin.

Personal and family history

The patient was a farmer and had no family history of any major diseases.

Table 1 Timeline of the diagnosis and treatment

Time	Events
2007	The patient was diagnosed with diffuse systemic sclerosis based on Raynaud's phenomenon, sclerotic changes, and positive results of an anti-Scl70 antibody test and a skin biopsy
2017	The patient's conditions progressively worsened and electrocardiogram at rest showed a sinus rhythm with QS waves from V1 to V3, and an intraventricular conduction block
January-June 2019	The patient had three syncopal episodes, electrocardiogram revealed monomorphic wide QRS complex ventricular tachycardia, and she was recovered from syncope by electrocardiography
July 2019	Electrocardiogram showed sinus rhythm with complete left bundle branch block (QRS duration 126 ms), and the patient was successfully treated with a cardiac resynchronization therapy-defibrillator (St. Jude Medical Unify CD3231-40) on July 25, 2019

Physical examination

The patient had New York Heart Association class II cardiac status. A physical examination revealed Raynaud's phenomenon, skin tightening, waxy luster, depressed scars, escharosis of the fingertips, and a facial rash. The heart rate ranged from 60 to 90 bpm, and the blood pressure was 92/58 mmHg. On auscultation, no cardiac murmur was detected.

Laboratory examinations

Besides microcytic hypochromic anemia (hemoglobin level, 110 g/L), the results of laboratory tests were normal. Antinuclear antibodies were present at a titer of 1:80, and the patient was positive for the anti-Scl-70 antibody.

Imaging examinations

The results of an ECG performed during attack revealed monomorphic wide QRS complex ventricular tachycardia with a heart rate of 186 bpm (Figure 2A and B). The results of TTE showed left ventricular systolic dysfunction with an ejection fraction of 44% and ventricular septum segmental motion abnormalities. The patient recovered from syncope by electrocardiography at a local hospital and electrocardiogram recorded sinus rhythm and left bundle branch block (LBBB) (QRS duration, 143 ms) (Figure 3A).

The results of an ECG performed during hospitalization showed a sinus rhythm with complete LBBB (QRS duration, 126 ms). The heart rate was 74 bpm (Figure 3B). The results of TTE showed a normal left ventricular ejection fraction (LVEF) of 58% and normal cardiac chamber size with no structural abnormality of both ventricles (Figure 4). The results of a chest X-ray showed a cardiothoracic ratio of 58%.

FINAL DIAGNOSIS

Based on these findings, the final diagnosis was ventricular tachycardia caused by systemic sclerosis.

TREATMENT

In light of the progressive nature of systemic sclerosis, the presence of LBBB, and the decreased ejection fraction, the patient was successfully treated with a cardiac resynchronization therapy-defibrillator (St. Jude Medical Unify CD3231-40) on July 25, 2019.

Implantation was performed under conscious sedation. We performed sinus venography from a left anterior oblique 30° angle and obtained images of the coronary vein. The target vein was subsequently identified (Figure 5A). The leads were advanced through the guidewire towards the right atrium and both ventricles. After setting the parameters of the cardiac resynchronization therapy-defibrillator, the leads were connected to the pulse generator (Figure 5B). Bisoprolol, methylprednisolone, amiodarone, and aspirin were started after the procedure.

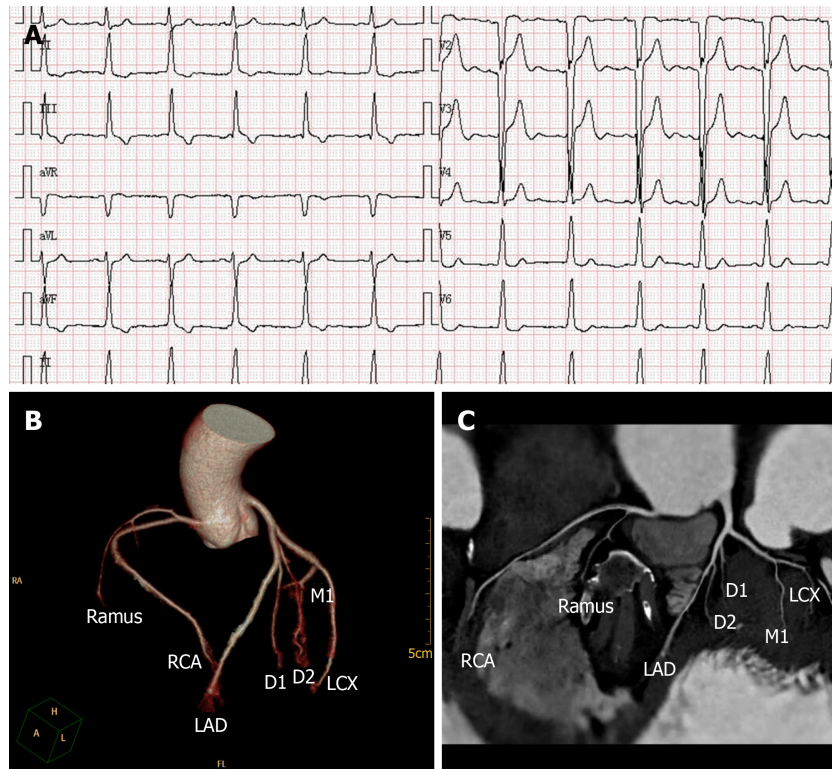

Figure 1 Electrocardiogram and coronary computed tomography angiography. A: Twelve-lead electrocardiogram revealed a sinus rhythm with QS waves, an intraventricular conduction block (QRS duration, 118 ms), and a change of the ST-T wave in 2017. B and C: Coronary computed tomography angiography showed no abnormality in our patient. LAD: Left anterior descending; LCX: Left circumflex coronary artery; RCA: Right coronary artery; D1, D2: Diagonal branches; M1: Marginal branches.

OUTCOME AND FOLLOW UP

The results of an ECG showed biventricular pacing and a reduction of the QRS complex duration by 22 ms (from 126 ms to 104 ms) after successful implantation of the cardiac resynchronization therapy-defibrillator (Figure 5C). During hospitalization, there was no syncopal episode, and the patient's clinical conditions improved greatly.

At the 3-mo follow-up, the patient reported an improvement in exercise tolerance and no cardiac symptoms (Figures 6 and 7) or ventricular tachycardia were observed. The last interrogation (October 2019) revealed a biventricular capture rate > 99%, with no ventricular tachycardia/ventricular fibrillation episodes. At the time of this writing (November 2019), the patient's clinical conditions were stable.

DISCUSSION

We describe a case of hemodynamically unstable ventricular tachycardia with an 11-year history of systemic sclerosis that was treated with a cardiac resynchronization therapy-defibrillator. To the best of our knowledge, this is the first report of sustained monomorphic ventricular tachycardia treatment with a cardiac resynchronization therapy-defibrillator. Previous reports have described the successful treatment of systemic sclerosis patients by catheter ablation and an implantable cardioverter defibrillator for ventricular tachycardia. In 1977, John and colleagues reported the first case of using a cryoprobe to ablate drug-resistant ventricular tachycardia in a systemic sclerosis patient by surgery^[3]. Subsequently, the first implantable cardioverter defibrillator was used to treat patients with systemic sclerosis complicated by ventricular tachycardia^[4]. Seven systemic sclerosis patients with sustained ventricular tachycardia were successfully treated by endocardial catheter mapping and transcatheter ablation in four studies from 1999 to 2012. At the 1-mo follow-up, only one patient died of cardiogenic shock after ablation. The remaining patients did not experience ventricular tachycardia episodes after ablation. These studies demonstrate that catheter ablation is safe and effective for systemic sclerosis patients with sustained ventricular tachycardia^[5-8]. Marsico and colleagues reported that ten

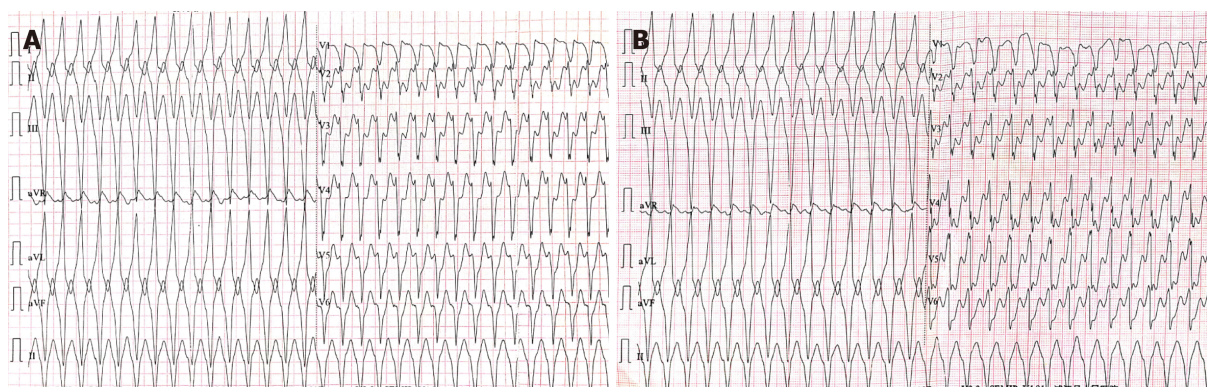

Figure 2 Electrocardiogram. A and B: Twelve-lead electrocardiograms revealed monomorphic wide QRS complex ventricular tachycardia at an emergency room of a local hospital in June and July 2019.

systemic sclerosis patients with heart involvement received an implantable cardioverter defibrillator. Three out of the ten patients experienced ventricular tachycardia but recovered after electric shock. Their clinical conditions were improved at the 36-mo follow-up. Our results indicate that an implantable cardioverter defibrillator may prevent sudden cardiac death in patients with systemic sclerosis complicated by ventricular tachycardia^[9].

Cardiac resynchronization therapy, which is primarily used for the treatment of patients with heart failure, can improve cardiac performance, alleviate cardiac symptoms, improve quality of life, and reduce morbidity and mortality. The high-level recommendations for cardiac resynchronization therapy in the 2016 ESC Guidelines for the diagnosis and treatment of acute and chronic heart failure are mainly for symptomatic patients with a QRS duration >130 ms, a LBBB QRS morphology, and an LVEF \leq 35% despite optimal medical therapy^[10]. A cardiac resynchronization therapy-defibrillator was implanted for several reasons. First, our patient had a LBBB QRS morphology in the sinus rhythm and a progressive increase of the QRS duration that reached 126 ms in two years. Second, our patient complained of breathlessness, tiredness, and reduced exercise tolerance, which are typical symptoms of heart failure, and the patient had NYHA class II cardiac status. Third, the results of an ultrasound cardiogram revealed left ventricular dyssynchrony. Due to the pathological characteristics of scleroderma, it can cause myocardial fibrosis, coronary microvascular damage, and paralysis, which can eventually lead to aggravation of heart failure.

The patient was not a candidate for cardiac ablation because ventricular tachycardia was not induced. Furthermore, the results of the ECG indicated that ventricular tachycardia originated from the right ventricular apex. Due to the poor hemodynamic tolerance and very high heart rate usually reached during tachycardia, successful ablation is uncommon in cases of tachycardia. Thus, the patient was treated by cardiac resynchronization therapy after consultation with members of her family.

Although cardiac resynchronization therapy is not generally recommended for patients with a QRS duration < 130 ms, a LBBB QRS morphology, and an LVEF > 35%, our patient showed improvement of symptoms and quality of life at the 3-mo follow-up, indicating that the therapy has a potential application in patients with systemic sclerosis complicated by ventricular tachycardia. Further studies are needed to evaluate the long-term complications and treatment outcomes.

CONCLUSION

In conclusion, we report the first case of systemic sclerosis complicated by ventricular tachycardia successfully treated with a cardiac resynchronization therapy defibrillator. Further studies are needed to explore the application of this therapy.

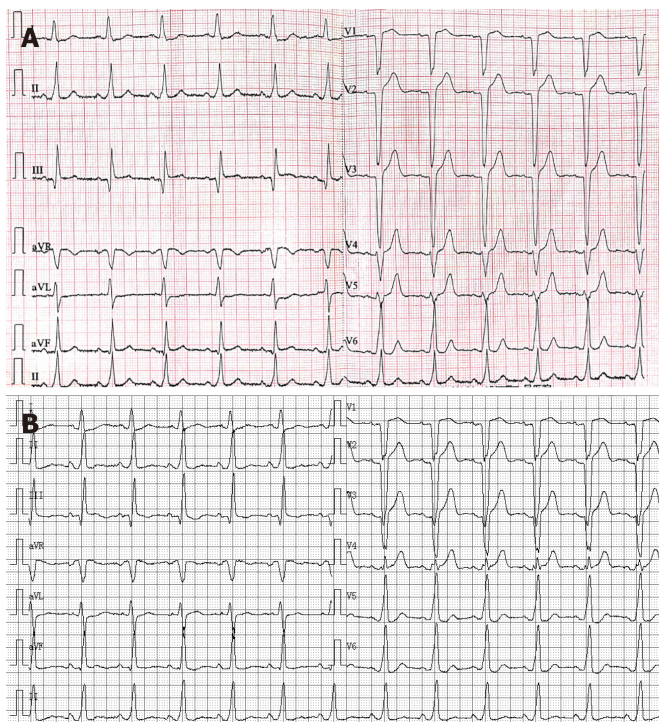

Figure 3 Electrocardiogram. A: Twelve-lead electrocardiogram revealed a sinus rhythm and left bundle branch block (LBBB) (QRS duration, 143 ms) at an emergency room of a local hospital; B: Twelve-lead electrocardiogram revealed a sinus rhythm and LBBB (QRS duration, 126 ms) at rest.

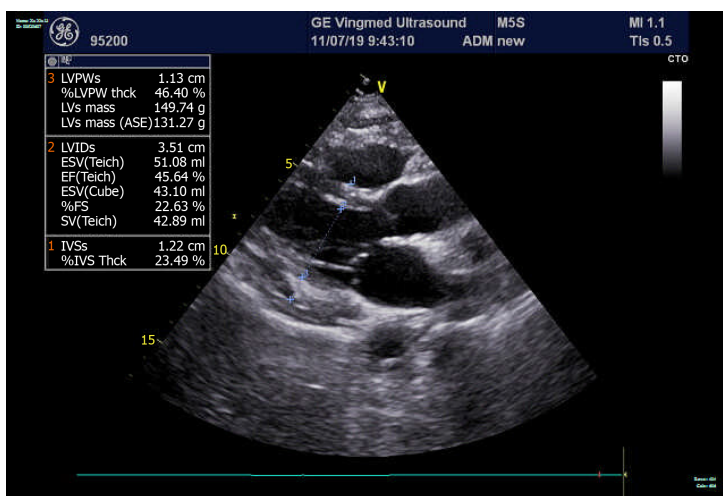

Figure 4 Echocardiogram. Echocardiogram pre-operation showed a normal left ventricular ejection fraction of 58% and normal cardiac chamber size with no structural abnormality of both ventricles. LVPWs: Left ventricular posterior wall systolic thickness; LVPW: Left ventricular posterior wall; LVs mass: Left ventricular end-systolic mass; LVIDs: Left ventricle internal diameter at end-systole; ESV: End-systolic volume; EF: Ejection fraction; FS: Fractional shortening; SV: Systolic volume; IVSs: Interventricular septum end-systolic thickness; IVS: Interventricular septum.

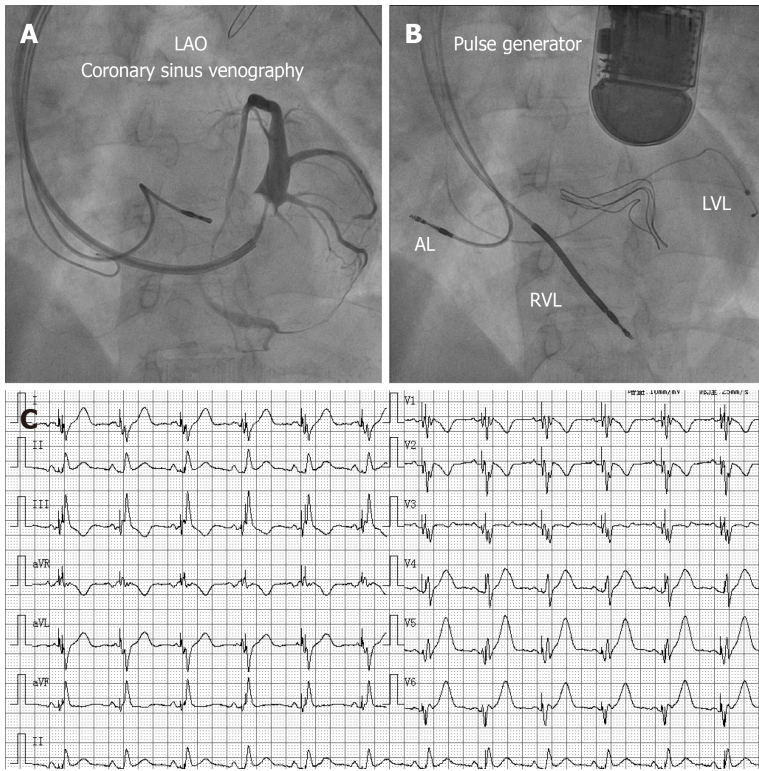

Figure 5 Coronary sinus venography and electrocardiogram. A: Coronary sinus venography performed from a left anterior oblique 30° angle, and presentation of the coronary vein; B: Anteroposterior view of the position of the final leads; C: Twelve-lead electrocardiograms revealed biventricular pacing and a QRS duration of 104 ms after successful implantation of a cardiac resynchronization therapy-defibrillator. AL: Atrial lead; RVL: Right ventricular lead; LVL: Left ventricular lead. LAO: Left anterior oblique.

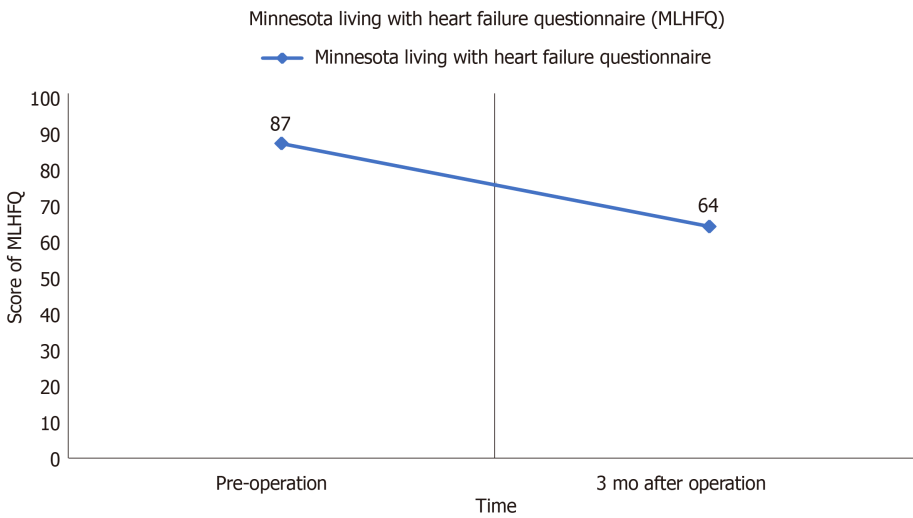

Figure 6 Minnesota living with heart failure questionnaire. Minnesota living with heart failure questionnaire score decreased from 87 to 64 at the 3-mo follow-up.

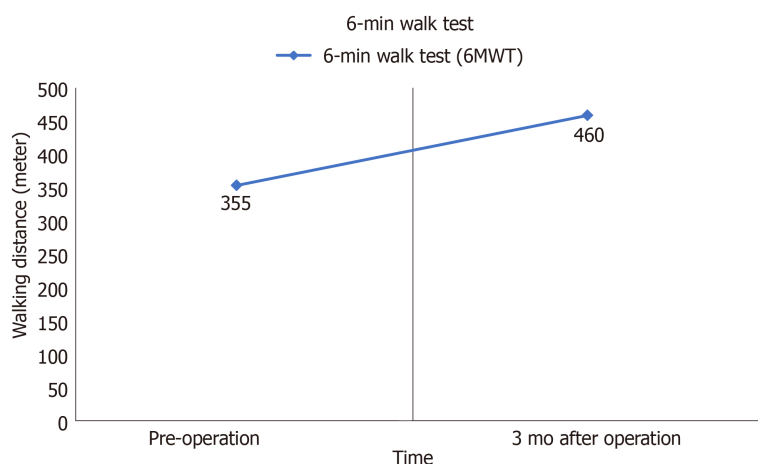

Figure 7 6-min walk test. Walking distance of 6-min walk test was elevated from 355 to 460 meters at the 3-mo follow-up.

REFERENCES

- 1 **Fernandes F**, Ramires FJ, Arteaga E, Ianni BM, Bonfá ES, Mady C. Cardiac remodeling in patients with systemic sclerosis with no signs or symptoms of heart failure: an endomyocardial biopsy study. *J Card Fail* 2003; **9**: 311-317 [PMID: 13680552 DOI: 10.1054/jcaf.2003.51]
- 2 **Kostis JB**, Seibold JR, Turkevich D, Masi AT, Grau RG, Medsger TA, Steen VD, Clements PJ, Szydlo L, D'Angelo WA. Prognostic importance of cardiac arrhythmias in systemic sclerosis. *Am J Med* 1988; **84**: 1007-1015 [PMID: 3376974 DOI: 10.1016/0002-9343(88)90305-1]
- 3 **Gallagher JJ**, Anderson RW, Kasell J, Rice JR, Pritchett EL, Gault HJ, Harrison L, Wallace AG. Cryoablation of drug-resistant ventricular tachycardia in a patient with a variant of scleroderma. *Circulation* 1978; **57**: 190-197 [PMID: 618389 DOI: 10.1161/01.cir.57.1.190]
- 4 **Martinez-Taboada V**, Olalla J, Blanco R, Armona J, Sueiro JF, Rodriguez-Valverde V. Malignant ventricular arrhythmia in systemic sclerosis controlled with an implantable cardioverter defibrillator. *J Rheumatol* 1994; **21**: 2166-2167 [PMID: 7869331]
- 5 **Rankin AC**, Osswald S, McGovern BA, Ruskin JN, Garan H. Mechanism of sustained monomorphic ventricular tachycardia in systemic sclerosis. *Am J Cardiol* 1999; **83**: 633-636, A11 [PMID: 10073883 DOI: 10.1016/s0002-9149(98)00935-7]
- 6 **Camino A**, Madrid AH, Rebollo JM, Peña G, Socas AG, Moro C. [Radiofrequency ablation of recurrent monomorphic ventricular tachycardia in a patient with severe systemic scleroderma]. *Rev Esp Cardiol* 2001; **54**: 405-408 [PMID: 11262381 DOI: 10.1016/s0300-8932(01)76322-1]
- 7 **Lacroix D**, Brigadeau F, Marquié C, Klug D. Electroanatomic mapping and ablation of ventricular tachycardia associated with systemic sclerosis. *Europace* 2004; **6**: 336-342 [PMID: 15172658 DOI: 15172658]
- 8 **Chung HH**, Kim JB, Hong SH, Lee HJ, Joung B, Lee MH. Radiofrequency catheter ablation of hemodynamically unstable ventricular tachycardia associated with systemic sclerosis. *J Korean Med Sci* 2012; **27**: 215-217 [PMID: 22323872 DOI: 10.3346/jkms.2012.27.2.215]
- 9 **Bernardo P**, Conforti ML, Bellando-Randone S, Pieragnoli P, Blagojevic J, Kaloudi O, Guiducci S, Porta F, Padeletti L, Gensini GF, Matucci-Cerinic M. Implantable cardioverter defibrillator prevents sudden cardiac death in systemic sclerosis. *J Rheumatol* 2011; **38**: 1617-1621 [PMID: 21632680 DOI: 10.3899/jrheum.100480]
- 10 **Ponikowski P**, Voors AA, Anker SD, Bueno H, Cleland JGF, Coats AJS, Falk V, González-Juanatey JR, Harjola VP, Jankowska EA, Jessup M, Linde C, Nihoyannopoulos P, Parissis JT, Pieske B, Riley JP, Rosano GMC, Ruilope LM, Ruschitzka F, Rutten FH, van der Meer P; ESC Scientific Document Group. 2016 ESC Guidelines for the diagnosis and treatment of acute and chronic heart failure: The Task Force for the diagnosis and treatment of acute and chronic heart failure of the European Society of Cardiology (ESC) Developed with the special contribution of the Heart Failure Association (HFA) of the ESC. *Eur Heart J* 2016; **37**: 2129-2200 [PMID: 27206819 DOI: 10.1093/eurheartj/ehw128]



Published By Baishideng Publishing Group Inc
7041 Koll Center Parkway, Suite 160, Pleasanton, CA 94566, USA
Telephone: +1-925-3991568
E-mail: bpgoffice@wjgnet.com
Help Desk: <https://www.f6publishing.com/helpdesk>
<https://www.wjgnet.com>

