

CORRECTION

Correction: Soleus muscle weakness in cerebral palsy: Muscle architecture revealed with Diffusion Tensor Imaging

Annika S. Sahrman, Ngaire Susan Stott, Thor F. Besier, Justin W. Fernandez, Geoffrey G. Handsfield

Fig 3 is incorrect. The y-axis ranges 0, 10, 20, 30. The y-axis should range 0, 1.0, 2.0, 3.0. The authors have provided a corrected version here.

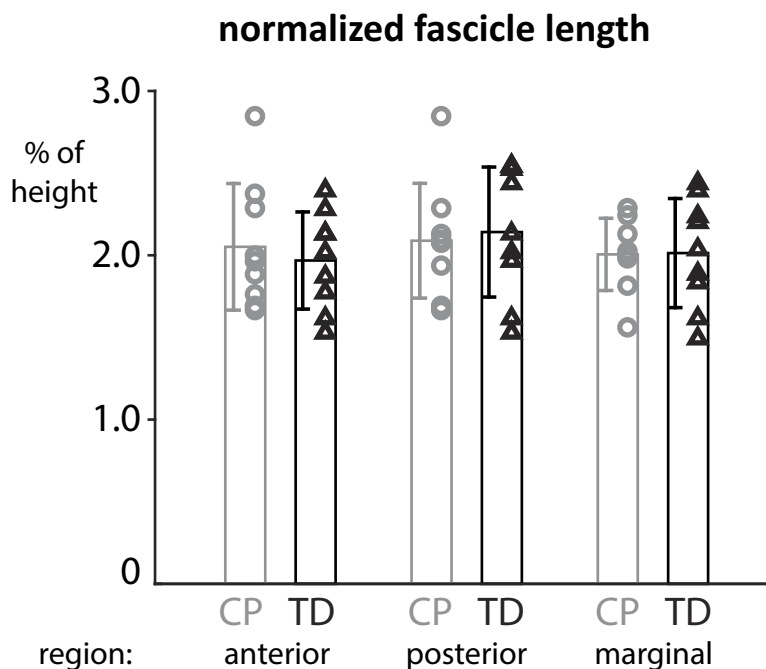

Fig 3. Normalized fascicle lengths in the three regions of the soleus show heterogeneities within and between groups but are not significantly different between CP and TD cohorts.

<https://doi.org/10.1371/journal.pone.0234582.g001>

Reference

- Sahrman AS, Stott NS, Besier TF, Fernandez JW, Handsfield GG (2019) Soleus muscle weakness in cerebral palsy: Muscle architecture revealed with Diffusion Tensor Imaging. PLoS ONE 14(2): e0205944. <https://doi.org/10.1371/journal.pone.0205944> PMID: 30802250



OPEN ACCESS

Citation: Sahrman AS, Stott NS, Besier TF, Fernandez JW, Handsfield GG (2020)

Correction: Soleus muscle weakness in cerebral palsy: Muscle architecture revealed with Diffusion Tensor Imaging. PLoS ONE 15(6): e0234582. <https://doi.org/10.1371/journal.pone.0234582>

Published: June 5, 2020

Copyright: © 2020 Sahrman et al. This is an open access article distributed under the terms of the [Creative Commons Attribution License](https://creativecommons.org/licenses/by/4.0/), which permits unrestricted use, distribution, and reproduction in any medium, provided the original author and source are credited.