

Review Article

MnDPDP: Contrast Agent for Imaging and Protection of Viable Tissue

Per Jynge ¹, Arne M. Skjold,² Ursula Falkmer,³ Rolf G. G. Andersson,⁴ John G. Seland,⁵ Morten Bruvold,⁶ Viggo Blomlie,¹ Willy Eidsaunet,⁷ and Jan O. G. Karlsson⁴

¹Department of Radiology, Innlandet Trust Hospital, Gjøvik Hospital, Gjøvik, Norway

²Department of Radiology, Helse Fonna, Haugesund Hospital, Haugesund, Norway

³Department of Oncology, University Hospital, Aalborg, Denmark

⁴Division of Drug Research/Pharmacology, Linköping University, Linköping, Sweden

⁵Department of Chemistry, University of Bergen, Bergen, Norway

⁶GE Healthcare, Oslo, Norway

⁷IC Targets AS, Oslo, Norway

Correspondence should be addressed to Per Jynge; per.jynge.ha@gmail.com

Received 20 February 2020; Accepted 12 May 2020; Published 10 September 2020

Academic Editor: Enza Torino

Copyright © 2020 Per Jynge et al. This is an open access article distributed under the Creative Commons Attribution License, which permits unrestricted use, distribution, and reproduction in any medium, provided the original work is properly cited.

The semistable chelate manganese (Mn) dipyridoxyl diphosphate (MnDPDP, mangafodipir), previously used as an intravenous (i.v.) contrast agent (Teslascan™, GE Healthcare) for Mn-ion-enhanced MRI (MEMRI), should be reappraised for clinical use but now as a diagnostic drug with cytoprotective properties. Approved for imaging of the liver and pancreas, MnDPDP enhances contrast also in other targets such as the heart, kidney, glandular tissue, and potentially retina and brain. Transmetalation releases paramagnetic Mn²⁺ for cellular uptake in competition with calcium (Ca²⁺), and intracellular (IC) macromolecular Mn²⁺ adducts lower myocardial T₁ to midway between native values and values obtained with gadolinium (Gd³⁺). What is essential is that T₁ mapping and, to a lesser degree, T₁ weighted imaging enable quantification of viability at a cellular or even molecular level. IC Mn²⁺ retention for hours provides delayed imaging as another advantage. Examples in humans include quantitative imaging of cardiomyocyte remodeling and of Ca²⁺ channel activity, capabilities beyond the scope of Gd³⁺ based or native MRI. In addition, MnDPDP and the metabolite Mn dipyridoxyl diethyl-diamine (MnPLED) act as catalytic antioxidants enabling prevention and treatment of oxidative stress caused by tissue injury and inflammation. Tested applications in humans include protection of normal cells during chemotherapy of cancer and, potentially, of ischemic tissues during reperfusion. Theragnostic use combining therapy with delayed imaging remains to be explored. This review updates MnDPDP and its clinical potential with emphasis on the working mode of an exquisite chelate in the diagnosis of heart disease and in the treatment of oxidative stress.

1. Background

MRI is an imaging modality which in its native form produces important diagnostic information with purely instrument-based techniques [1]. Diagnostic routine on the other hand commonly relies upon the use of intravenous (i.v.), extracellular (EC) contrast agents containing gadolinium (Gd). At present, new contrast agent free (native) techniques are advancing into clinical practice whereas a

strong standing of Gd agents seems reaffirmed after linear and semistable chelates were discarded and by paying attention to kidney function [2].

Still, there is a demand for new contrast enhancing techniques with properties beyond the scope of both native and Gd based MRI. Especially, there is a high need for agents that enable imaging and quantification of tissue viability at a cellular or close to molecular level. In addition to ensuring efficacy and safety, preferred new agents should be able to

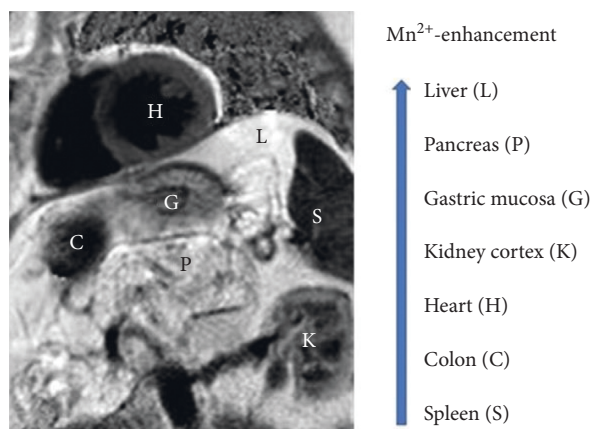

FIGURE 1: MnDPDP: T_1 weighted image (T_1 WI) of heart and abdominal organs. Signal intensity (SI) in Mn^{2+} -enhanced tissue increases from spleen to liver. Imaging 60 min after i.v. infusion of MnDPDP $5 \mu\text{mol/kg}$ in a patient with a recent acute myocardial infarction (AMI) located to left ventricular (LV) septum (Skjold A, unpublished data).

improve upon the treatment of patients undergoing diagnostic imaging. In retrospect, such an agent, manganese (Mn) dipyridoxyl diphosphate (MnDPDP), has already been available but vanished before its potential was recognized by the imaging community.

Paramagnetic Mn^{2+} was the first metal ion studied for contrast enhancement in MRI [3], but fear of cardiotoxicity and rapid progress of Gd agents restrained the development of Mn-ion-enhanced MRI (MEMRI) [4, 5]. As a consequence, MnDPDP (Teslascan[™], GE Healthcare, Oslo, Norway) became the only i.v. Mn agent for human use (Figure 1) approved for imaging of liver and pancreas [6, 7]. After a decade low product earning led to cessation of marketing (USA 2003) or direct market withdrawal (Europe 2011). At that time intracellular (IC) Mn^{2+} was recognized as an excellent biomarker of cellular events in various tissues and organs including heart and brain, but mainly in animals [8–15] and only partly in humans [16–19]. In parallel, human studies of MnDPDP and its key metabolite MnPLED (Mn dipyridoxyl diethyl-diamine) as small molecular catalytic antioxidants controlling reactive

oxygen and nitrogen species (ROS, RNS) were in an early phase [20–25].

The aims of the present review are twofold: to focus on a multifunctional chelate with highly differing functions and mechanisms (basic properties) and with early examples from human use to indicate its future possibilities in MEMRI and therapy (application in humans).

2. Basic Properties

The behavior of MnDPDP as chelated prodrug in medical biology represents a blend of disciplines, ranging from physics and chemistry to pharmacokinetics and physiology in health and disease. From traversing these fields, come the basics of MRI and of antioxidant treatment. In spite of an inherent complexity, interactions between multiple factors seem mostly fortuitous.

2.1. Physics and Chemistry: In Vitro and In Vivo Factors.

MnDPDP (mangafodipir) is a hexadentate and linear chelate in which a dimer of vitamin B₆ (pyridoxal phosphate) forms a metal binding pocket (Figure 2). In this site Mn^{2+} shares 5 unpaired electrons with 4 oxygen and 2 nitrogen atoms of DPDP (fodipir) and may undergo reversible one-electron oxidation-reduction [26–28]. The 5 unpaired electrons of Mn^{2+} yield a strong magnetic moment (5.9 BM (Bohr Magnetom)) while Mn^{3+} with 4 is weaker (4.9 BM) and gadolinium (Gd^{3+}) with 7 is considerably stronger (7.6 BM). Electron spin resonance (ESR) time is longer and more optimal with Mn^{2+} and Gd^{3+} (10^{-8} – 10^{-9} s) than with Mn^{3+} (10^{-10} – 10^{-12} s). The *in vitro* molar longitudinal relaxivity (r_1) is 4 times higher with $MnCl_2$ than MnDPDP.

A prerequisite for diverse functions of MnDPDP and MnPLED is a chelator being able to release and bind biologically active metal ions in a highly hierarchic manner (Figure 2). Accordingly, with DPDP and PLED the log conditional stability constants [27], a main index of metal-chelator affinities, for Mn^{2+} are well above those of calcium (Ca^{2+}) and magnesium (Mg^{2+}) but also well below those of zinc (Zn^{2+}) and of copper (Cu^{2+}) and far below those of iron (Fe^{3+}). Accordingly, in tissue compartments MnDPDP and MnPLED undergo successive transmetallation steps



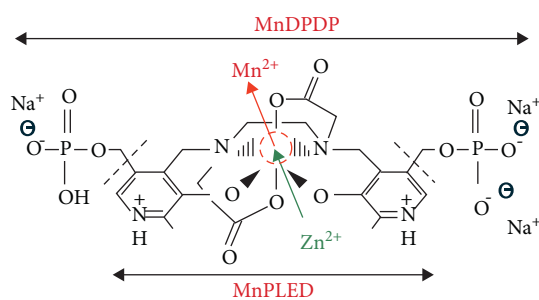

Log conditional stability constants of metal complexes

Ligand	Ca^{2+}	Mn^{2+}	Zn^{2+}	Cu^{2+}	Fe^{3+}
DPDP	9.4	15.1	19.0	22.1	33.5
PLED	—	12.6	16.7	21.5	36.9
HSA	2.2	4.2	7.5	11.2	—
EDTA	10.7	13.6	16.5	18.8	14.3

Mn^{2+} - α_2 macroglobulin (5.0–7.0)

Mn^{2+} -transferrin (3.0–4.1)

FIGURE 2: MnDPDP: structure, transmetallation, and stability. In MnDPDP 3 anionic sites are balanced by 3 sodium ions. MW: MnDPDP ~680 Da, MnPLED ~520 Da. Transmetallation mainly by zinc (Zn^{2+}) releases Mn^{2+} . The enclosed table presents log conditional stability constants for metal complexes with DPDP, PLED, HSA (human serum albumin), and EDTA (ethylene-diamine tetra-acetic acid). Log values for Mn^{2+} binding to main transport proteins in plasma are also included. Material derived from [26–29].

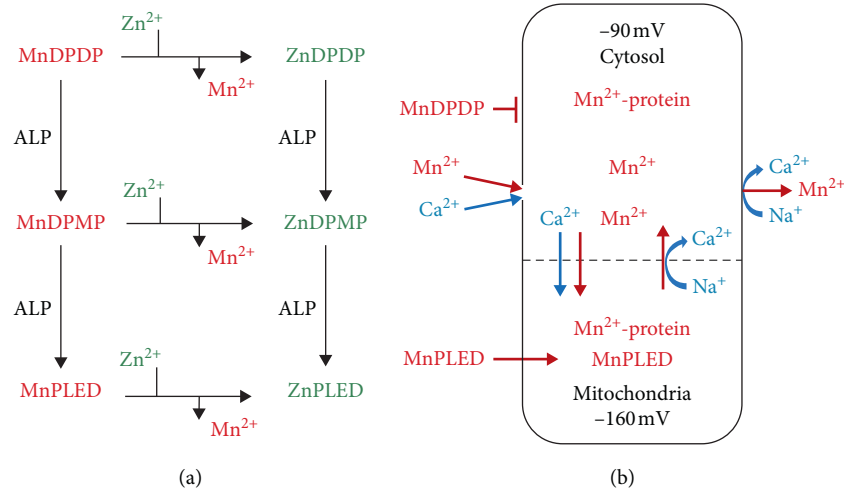

FIGURE 3: MnDPDP: metabolism and Mn^{2+} uptake and retention in excitable cells. (a) MnDPDP is metabolized in plasma, microcirculation, and interstitium by transmetallation, mainly with Zn^{2+} , and by the action of alkaline phosphatase (ALP) before delivering Mn^{2+} and MnPLED for cellular uptake. (b) Mn^{2+} follows Ca^{2+} and electrochemical gradients into and out of cardiomyocytes. Lipid soluble MnPLED is able to enter cells as intact agent. IC Mn^{2+} retention for hours is caused by macromolecular binding, especially in protein-dense mitochondria, and by a slow efflux via bidirectional $\text{Na}^+/\text{Ca}^{2+}$ exchangers (NCXs). Material derived from [29, 35–37].

depending mainly on chelator-metal affinities (log values) and only partly on concentrations of Mn^{2+} and competing cations [26–29]. Of prime importance is that Mn^{2+} displaces Ca^{2+} from binding to physiological ion channels in the cell membrane and to IC storage and release sites.

Zn^{2+} , with log value of 19.0 (16.7) in binding to DPDP (PLED) and relative abundance in plasma and interstitium, is a powerful transmetallator of Mn^{2+} with 15.1 (12.6) and, in retrospect, also of Gd^{3+} in gadodiamide with reported 14.9 [30]. With far higher log values, traces of Fe^{2+} may outstrip any other endogenous cation from binding to DPDP and PLED. Accordingly, i.v. administration of MnDPDP in humans caused a transient fall not only in plasma Zn^{2+} [29] but also in serum Fe^{2+} [6], with bottom reached at 2 hours and returning to baseline at 24 hours. Furthermore, a comparison with clinical chelators reveals that the *in vitro* log values of FeDPDP (33.5) and FePLED (36.9) [27] are as high as or even higher than those reported for, respectively, deferoxamine (31) and deferitazole (33.4) [31].

Like other metal ions, endogenous Mn^{2+} appears bound, mainly to large molecules in plasma and cytosol and in organelles where Mn^{2+} attains catalytic functions [32–34]. A model role is shown in mitochondrial superoxide dismutase (SOD) containing Mn^{2+} - Mn^{3+} as redox pair in its catalytic site (MnSOD). Another consequence of macromolecular binding is an increase in the rotational correlation time between Mn^{2+} and protons in water, thereby greatly enhancing r_1 of potential Mn^{2+} adducts [26].

2.2. Biotransformation in Human Volunteers. According to a thorough review by Toft et al. [29], i.v. administered MnDPDP distributes and releases active metabolites in plasma and interstitium (Figure 3(a)). In one pathway, μmolar Zn^{2+} transmetallates 75–80% of Mn^{2+} in a clinical dose of MnDPDP (5–10 $\mu\text{mol/kg}$) for stepwise uptake in

target cells. After bolus injection of 5 and 10 $\mu\text{mol/kg}$, about 20% of Mn^{2+} is released within 2 min by μmolar Zn^{2+} present in plasma. Thereafter about 50% is released in a delayed manner by gradually available Zn^{2+} and possibly by millimolar Ca^{2+} and Mg^{2+} within the interstitial space.

In another pathway, alkaline phosphatase (ALP) in plasma and microcirculation [29] converts water soluble MnDPDP (ZnDPDP) via monophosphate MnDPMP (ZnDPMP) to lipid soluble MnPLED (ZnPLED). Dephosphorylation enables MnPLED to diffuse across cell membranes and even enter organelles like mitochondria. The 20–25% end product MnPLED disappears from plasma over 60–90 min, whereas ZnPLED remains detectable up to 8 hours. Elimination from the body differs between Mn^{2+} and its ligands [29]. The liver acts as a Mn^{2+} sink with rapid turnover from plasma and hepatobiliary excretion, while the chelating moieties undergo renal elimination. The administered Mn is recovered within 1–2 hours (urine 25%), few days (feces 50–60%), and weeks (feces).

2.3. Cell Mn^{2+} Uptake and Competition with Ca^{2+} . Mn^{2+} is a most potent stalker of Ca^{2+} , conductor of both cell function and energy metabolism. Hence a graded Mn^{2+} uptake and retention in cardiomyocytes and other excitable cells (Figure 3(b)) mirror the activity of Ca^{2+} transporters and IC ligands to which Mn^{2+} has a higher affinity [8, 9, 12, 35–37]. Mn^{2+} entry into target cells like cardiomyocytes occurs predominantly via voltage dependent L-type Ca^{2+} channels that open briefly during depolarization [35]. Transient receptor potential (TRP) operated Ca^{2+} (and Na^+) channels [37] and bidirectional $\text{Na}^+/\text{Ca}^{2+}$ exchangers (NCXs) [36] may also mediate Mn^{2+} influx or retention, probably more in injured than normal cardiomyocytes or in myofibroblasts during repair. Mitochondrial Mn^{2+} entry is via a Ca^{2+} uniport and exit from mitochondria and cytosol occurs via

NCXs. Neuronal Mn^{2+} uptake occurs via N-type Ca^{2+} channels but requires prior transport over the blood-brain-barrier (BBB) and diffusion via cerebrospinal fluid [14–16]. Divalent metal ion transporters [38] are active in longer term cell exchange of Mn^{2+} .

The use of Mn^{2+} as a Ca^{2+} analog to study normal physiology and contrast enhancement in the animal heart and brain have been highlighted in reviews not dealt with here [8, 9, 12–15]. However, repeated notions of MnDPDP being a cardiotoxic agent still deserve comment [4, 8]. Thus the high affinity to Ca^{2+} channels may in theory depress cardiovascular function during high dose and rapid i.v. administration of Mn^{2+} -releasing agents. This was exemplified by Wolf and Baum with $MnCl_2$ in anesthetized animals in the early days of MRI [4].

Later studies by Jynge et al. in isolated buffer-perfused small animal hearts [8, 39, 40] confirmed that myocardial Mn content and longitudinal relaxation rate (R_1) correlated positively with perfusate [Mn^{2+}] and negatively with left ventricular (LV) developed pressure (LVDP); i.e., high dose Mn^{2+} acts as cardiodepressor. Importantly, with perfusate [Mn^{2+}] below $30\ \mu M$, LVDP was not affected but still tissue Mn content rose 5 times and R_1 2.5 times; i.e., there is a wide margin for diagnostic efficacy without cardiodepression. Since interstitial [Mn^{2+}] after clinical doses of MnDPDP in humans is probably less than $1\text{--}5\ \mu M$ [41] and, in non-medicated conscious dogs, high plasma [Mn^{2+}] may activate adrenal release of catecholamines [8], negative inotropy and hypotension will hardly occur in humans. This is also confirmed by broad clinical experience [6, 7, 17–19, 22–25].

2.4. Safety and Brain Accumulation. MnDPDP has an about 10 times higher safety margin than $MnCl_2$ reflecting a more gradual release of Mn^{2+} [8]. In offspring of rats both agents produced skeletal defects related to Mn only [42]. Mn^{2+} -releasing agents are thus contraindicated in early pregnancy and preferably in patients with pheochromocytoma. In humans, mild transient side effects mediated by nitric oxide (NO) [20, 43] like flushing, occasional headache, and mild diarrhoea are observed during high dose infusion or rapid injection of MnDPDP [6].

In the adult human body, the Mn content, $10\text{--}20\ mg$ ($182\text{--}364\ \mu mol$) [32, 33], is in the order of an imaging dose. Still transient accumulation in most tissues seems to be well tolerated. An important exception is the brain where a transient and limited Mn^{2+} uptake may become a safe tool in functional MRI while a persistent Mn elevation in basal ganglia may induce oxidative injuries. Also Parkinson-like symptoms are feared outcomes from long term exposure to Mn metal whether being environmental, following total parenteral nutrition, or being caused by liver failure [33, 44, 45]. Importantly, with MnDPDP, single doses up to $25\ \mu mol/kg$ were applied in phase II trials without reported signs of Parkinsonism [6], and based on the success with MEMRI for study of brain physiology in animals [14, 15] Reich and Koretsky are exploring the possibility of using MnDPDP to image neuronal activity and neural tracts in patients with multiple sclerosis [46]. However, Sudarshana

et al. recently reported [47] that i.v. infusion of a standard imaging dose ($5\ \mu mol/kg$) of MnDPDP in healthy human volunteers raised signal intensity (SI) in exocrine glands in the head and neck, in the choroid plexus, and in the anterior pituitary gland but not beyond the intact BBB.

2.5. MEMRI and Contrast Enhancement. MR properties of IC Mn^{2+} , as the agent that ultimately shortens longitudinal relaxation time ($T_1 = 1/R_1$) but to a lesser degree transversal relaxation time ($T_2 = 1/R_2$) of excited protons, have been studied mostly with use of $MnCl_2$ as Mn^{2+} -delivering agent. Main mechanisms influencing efficacy of Mn^{2+} enhancement in a highly excitable tissue like the LV myocardium have been comprehensively analyzed by Seland et al., Hu et al., and Bruvold [48–50]. Using relaxography to examine small animal hearts, mostly additive factors related to T_1 behavior, R_1 -Mn relationships, macromolecules, and field dependence were studied.

2.5.1. Monoexponential T_1 Relaxation. In the rat heart, a high transmembrane water exchange rate ($\sim 10\ s^{-1}$) caused tissue T_1 relaxation, representing the sum of IC and EC water protons, to become monoexponential. Only after an extreme Mn^{2+} overload was a second, probably mitochondrial, T_1 peak disclosed.

2.5.2. Correlation between R_1 and Mn Content. A linear correlation was found between tissue R_1 and Mn content up to about 10 times normal, i.e., from about 45 to about $500\ \mu mol/kg$ dry wt. This makes R_1 a reliable parameter of Mn^{2+} uptake and cell function whereas MEMRI of mitochondria, otherwise an exciting target, becomes less likely without supplementary MR techniques [48, 50]. As expected, the about one order of magnitude higher R_1 of bound vs. free Mn^{2+} makes MEMRI possible with a low μmol dose of a Mn^{2+} -releasing agent.

2.5.3. Magnetic Dispersion and Resolution: Low vs. High Field Imaging. A limitation is that magnetic dispersion above $0.2\text{--}0.5\ T$ [24] reduced tissue r_1 ($s^{-1}\cdot mM^{-1}$) from $40\text{--}50$ at $0.5\ T$, to $30\text{--}35$ at $2.35\ T$, and to $20\text{--}25$ at $7\ T$ [48, 50]. Conversely, compensating for a reduction in r_1 of Mn^{2+} adducts at higher fields, the signal to noise ratio (SNR) in T_1 weighted images (T_1WI) increases by at least one order of magnitude. Furthermore, the scale for measuring tissue T_1 expanded by about 30% (native gain) and 40% (Mn^{2+} -enhanced gain) when raising the field strength from $0.5\ T$ to $7.0\ T$ [26, 50].

Taken together, MEMRI with IC Mn^{2+} adducts can be applied for both low ($0.5\text{--}1.5\ T$) and high field ($3.0\text{--}7.0\ T$) imaging. In the heart, a further advantage is that MEMRI may comply with and improve upon recent and impressive achievements in native T_1 -based methods [51, 52].

2.5.4. MEMRI vs. Gd-Based MRI. The efficacy of MEMRI is, as expected, also highly influenced by physiologic and pharmacokinetic factors which differ from Gd based MRI. In

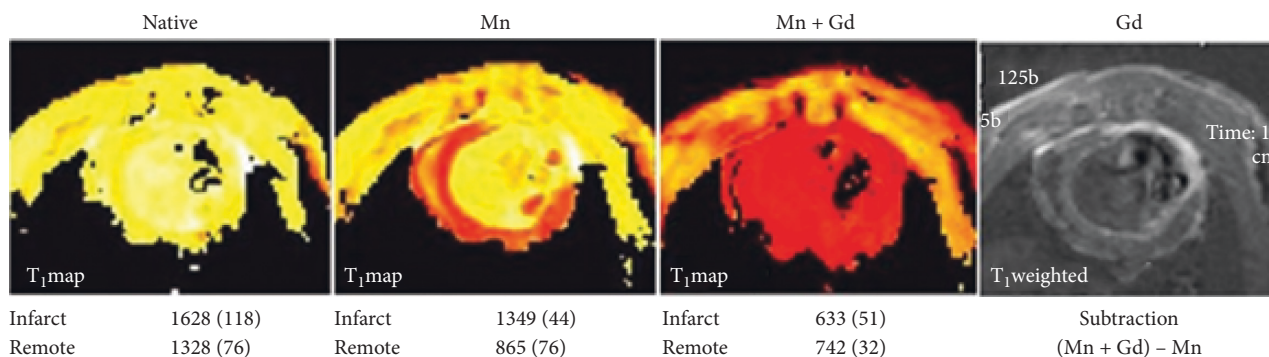

FIGURE 4: Dual contrast imaging with IC Mn and EC Gd in infarcted rat myocardium. Rats with permanently ligated left coronary artery underwent single session cardiac MRI at 7.0 T. The figure displays T_1 maps of LV myocardium: Native; Mn (MnCl_2 infusion ($25 \mu\text{mol/kg}$)); and Mn + Gd (gadodiamide injection $150 \mu\text{mol/kg}$). At the end of the experiment, Gd was obtained by late (10 min) Gd-enhancement and subtraction technique ($T_1\text{WI}$). T_1 values in msec (mean (SD)) are included. IC Mn adducts lower T_1 mainly, but not exclusively, in viable cardiomyocytes whereas EC located gadodiamide lowers T_1 and raises SI mainly inside infarcted tissue (Bruvold M, Seland JG, Jynge P, unpublished data 2006).

theory, IC Mn^{2+} uptake requires an active metabolism and function and requires that healthy cells retain Mn^{2+} by strong IC binding and slow efflux. Contrary to this, EC Gd agents accumulate briefly within the interstitial, including disrupted IC, water phase. Consequently, when measuring myocardial infarct size (IS) in rats with permanent coronary artery ligation (Figure 4), IC Mn^{2+} adducts lower T_1 mainly in viable cardiomyocytes while Gd-complexes do so in dead or severely injured tissue (Bruvold M, Seland JG, Jynge P, unpublished material).

2.6. Tissue Protection in Oxidative Stress. Following a side track from contrast agent research into the field of “oxidative,” i.e., combined oxidative-nitrosative, stress and antioxidants [53–55], Asplund et al. discovered that MnDPDP and MnPLED dilated arteries [20] by mimicking MnSOD, with the proposed mechanism that suppression of superoxide preserved endothelial derived NO for activation of adenylate cyclase and cyclic GMP thereby relaxing vascular smooth muscle cells [43]. Thereafter, electron paramagnetic resonance (EPR) spectroscopy with MnDPDP and MnPLED [21] added to an *in vitro* superoxide-generating (xanthine oxidase) reaction proved that they mimic MnSOD [34] with a half maximal response concentration (EC_{50}) of 5–10 μM , a highly relevant plasma level in humans [29]. MnSOD inactivates superoxide (O_2^-) leaking from the electron chain by instant dismutation to hydrogen peroxide (H_2O_2) and O_2 . Zn-ligands were without SOD activity.

Experimental data indicate that both EC MnDPDP and IC MnPLED can be characterized as small molecular enzyme mimetics endowed with catalytic antioxidant properties (Figure 5). In acute or subacute conditions of oxidative stress and inflammation, they seemingly act in either of two ways: by supplementing SOD activity in plasma and IC and by binding prooxidant metals like Cu^+ and Fe^{2+} which leak from IC sites [34, 56–59]. MnDPDP and MnPLED may thereby improve the balance between salient (low-level) and damaging (high-level) ROS-RNS: by preserving NO and hydrogen peroxide for cell signaling [53, 54, 59] and by inhibiting release of superoxide, hydroxyl (OH), and peroxynitrite (ONOO^-)

[43, 55, 56, 59]. Other secondary mechanisms may include stabilization of lysosomes and mitochondria [60, 61]. Altogether, these properties make MnDPDP a promising drug delaying tissue injury and inhibiting inflammatory responses. A further implication of strong chelator binding of Fe^{2+} , besides inhibiting oxidative stress in severe inflammation, is an apparent potential to slow replication of rapidly dividing malignant cells [58, 62] and microorganisms [63].

In preclinical studies, MnDPDP and/or MnPLED provided significant cytoprotection in chemotherapy of cancer [62, 64, 65], liver failure during paracetamol poisoning [66], the heart and liver during reoxygenation/reperfusion after hypoxia/ischemia [10, 21, 67], and graft protection in transplantation of liver [68]. In AMI in pigs (Figure 6(a)), MnPLED, but not MnDPDP, ameliorated ROS-RNS inflicted reperfusion injury, thereby reducing infarct size by 55%, whereas both agents prevented arrhythmias [10]. These findings imply that MnPLED accessed mitochondrial sites critical for cell survival [61] and that MnDPDP may have acted at the cell membrane level.

Radiation and anticancer drugs produce ROS-RNS [64, 65, 69, 70], and preclinical studies have shown that MnDPDP and/or MnPLED may protect nerve cells, leukocytes, lymphocytes, and cardiomyocytes against toxicity of anticancer drugs (anthracyclines, taxanes, and platinum agents) apparently without loss of anticancer activity [24, 58, 59, 64, 65]. In mice, MnPLED preserved myocardial function (Figure 6(b)) during *ex vivo* exposure to doxorubicin, and MnDPDP tended to enhance *in vivo* tumor reduction (Figure 6(c)) by the same agent [58].

3. MEMRI in Humans

As amply documented in animals and partly confirmed in humans, MEMRI enhances tissue contrast by Mn^{2+} uptake and retention in excitable cells in liver, pancreas, kidney cortex and medulla, myocardium, endocrine and exocrine glands, and potentially retina and brain [4, 8–19, 39, 40]. With MnDPDP, preclinical studies were frequent prior to or just after the millenium shift, and readers are referred to comprehensive reviews from that time [8, 9, 11, 13, 16, 39,

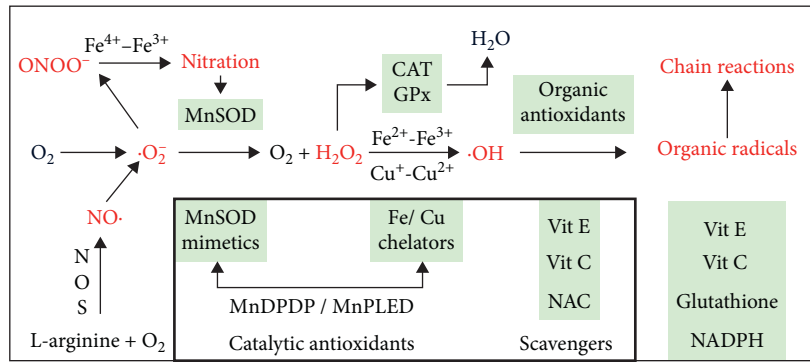

FIGURE 5: ROS-RNS with intrinsic cell defence (outer box) and exogenous antioxidants (inner box). The diagram presents free radicals with unpaired electrons (\cdot , marked) and other oxidizing byproducts of respiration. Secondary pathways activated by ROS-RNS are not included. Observe the dependence of $NO\cdot$ upon MnSOD and H_2O_2 upon CAT and GPx or upon binding of prooxidant Cu^+ and Fe^{2+} . Suboptimal control of $\cdot O_2^-$ and Fe^{2+} or Cu^+ may release highly toxic $ONOO^-$ and $\cdot OH$, radicals which initiate protein nitration and secondary chain reactions attacking most cell constituents. The strategic position of MnDPDP/MnPLED as direct (MnSOD mimetic) and indirect (Fe^{2+}/Cu^+ chelation) catalytic antioxidants is indicated. Material derived from [34, 43, 53–59]. $\cdot O_2^-$, superoxide; H_2O_2 , hydrogen peroxide; $\cdot OH$, hydroxyl radical; $NO\cdot$, nitric oxide; $ONOO^-$, peroxynitrite; NOS, nitric oxide synthase; MnSOD, mitochondrial SOD; CAT, catalase; GPx, glutathione peroxidase; NAC, N-acetyl-cysteine; scavengers, antioxidants consumed by ROS-RNS and chain reactants in a one-to-one manner.

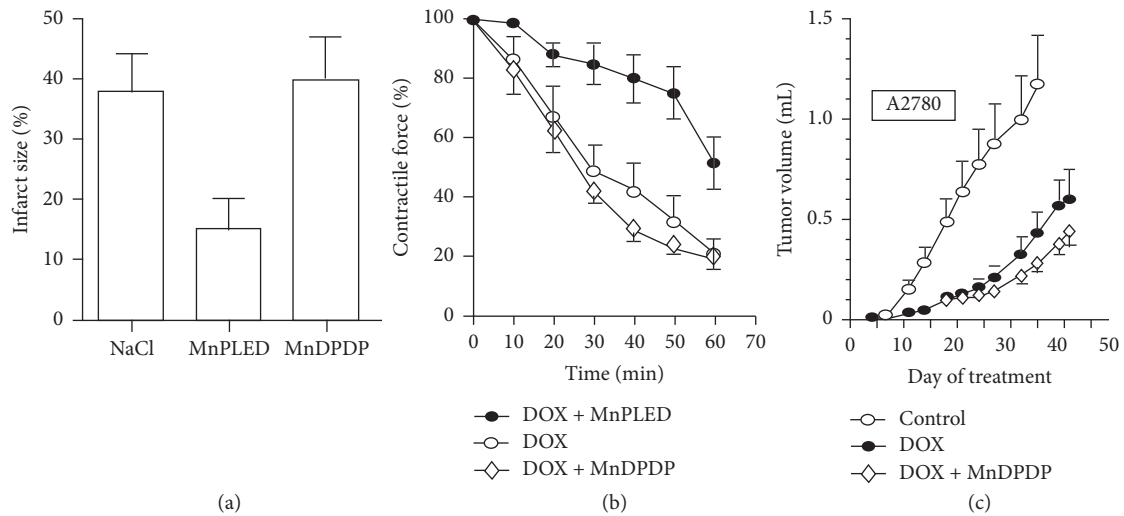

FIGURE 6: Therapy with MnDPDP: preclinical examples. (a) Reperfusion after AMI [10]. In anesthetized pigs MnPLED, but not MnDPDP and NaCl (placebo), infused i.v. prior to and during reperfusion reduced infarct size at the end of the experiments. Reversible ligation of left coronary artery ligation with 30 min ischemia and 120 min reperfusion (reprinted with permission from Acta Radiol). (b) Cardioprotection during chemotherapy with doxorubicin (DOX) [58]. MnPLED but not MnDPDP improved inotropy during in vitro exposure to toxic doses of DOX. Water bath model with paced left atrial preparations excised from mice after pretreatment with MnDPDP ($10 \mu M$) or MnPLED ($10 \mu M$). Groups: DOX alone; DOX + MnDPDP; DOX + MnPLED (reprinted with permission from Transl Oncol). (c) Antitumoral efficacy of doxorubicin (DOX) [58]. Human ovarian tumor (A2780) bearing nude mice were treated with repeated cycles of DOX and prior infusion of MnDPDP. At the end of the study, DOX alone (control) significantly reduced tumor volumes by about 50%. There was a tendency that MnDPDP increased the antitumoral effect of DOX (reprinted with permission from Transl Oncol).

40]. In patients, MnDPDP, i.e., Teslascan™, has been successfully applied for diagnostic imaging of diseases in liver and pancreas where it demonstrated efficacy in detecting tumor lesions including metastatic disease [7]. Off-label use has mainly included cardiac imaging in human volunteers [16–18, 71] and in patients with ischemic cardiomyopathy [19, 72–74]. These early examples in MEMRI are detailed as follows.

3.1. T_1 (R_1) Mapping of Myocardium with MnDPDP. In studies by Skjold et al., T_1 mapping and T_1 weighted imaging (T_1 WI) were applied to short axis slices of LV myocardium (Figure 7) before and after *i.v.* infusion of MnDPDP (range 5–15 $\mu\text{mol/kg}$) [17–19, 74]. T_1 was measured at 1.5 T (Siemens Magnetom Symphony) by use of an inversion recovery (IR) technique [75, 76] with an IR turbo fast low-angle shot (FLASH) sequence and inversion times (TI) ranging from 90 to 5000 ms. Mean values from multiple regions of interest (ROIs) were processed into one mean T_1 (R_1) value representing each of 16–24 transmural LV sectors within a myocardial 8 mm thick slice. In healthy volunteers ($N=25$) mean values of native T_1 in LV cavity blood (~ 1540 ms) were similar to and in LV myocardium (~ 1020 ms) 7% higher than those reported in a more representative reference population ($N=342$) for native T_1 mapping at 1.5 T [77].

3.2. Dose-Response and Mn^{2+} Retention. In human volunteers, as measured by Wang et al. [16], there is an ascending signal intensity (SI) in T_1 WI from minimal in spleen to maximal in kidney cortex, pancreas, and liver following imaging doses (5–10 $\mu\text{mol/kg}$) of MnDPDP. In a similar study Skjold et al. [17] assessed dose-responses in liver and left ventricular LV myocardium (Figure 8) with MnDPDP (5, 10, 15 $\mu\text{mol/kg}$) administered outside magnet and intermittent recording of R_1 over 24 hours.

Peak gains in R_1 (ΔR_1) above the native level were 35%, 40%, and 44% in LV myocardium whereas ΔR_1 values were 3–6 times higher in liver. Myocardial R_1 was stable for up to 3–4 hours, and still after 24 hours half of ΔR_1 remained. In comparison, myocardial ΔR_1 was considerably below that reported after injection (150 $\mu\text{mol/kg}$) of gadopentetate dimeglumine (30%–74% at 2–20 min) [76] but moderately above that after infusion (5 $\mu\text{mol/kg}$) of MnCl_2 (23%) [78].

In LV myocardium, an optimal dose of MnDPDP (5–10 $\mu\text{mol/kg}$) lowered T_1 to midway (~ 725 ms) between native values (1020 ms) and reported Gd-enhanced values (350–550 ms) [76]. Importantly, delayed MEMRI, highly feasible within 3–4 hours, provides an advantage for exploitation in patient turnover, in screening of viability, and potentially in therapeutic use of MnDPDP. In liver, a stable time window was shorter, 1–2 hours. The high tissue R_1 , however, makes it possible to quantify liver function and viability by a dose far lower than 5–10 $\mu\text{mol/kg}$.

3.3. Analysis of Mn^{2+} Uptake. Myocardial Mn^{2+} uptake from MnDPDP was monitored by continuous online recording of R_1 in healthy young adults [18]. With the same dose

(5 $\mu\text{mol/kg}$), duration of infusion (Figure 9) presented different profiles for ΔR_1 and Mn^{2+} uptake, biphasic (5 min) or linear (30 min). On the other hand, ΔR_1 over 40 min did not differ between infusion groups (5 min, 0.32 s^{-1} ; 30 min, 0.35 s^{-1}).

When a tracer kinetic model, based on cell influx of Mn^{2+} from an assumedly reversible (EC) into a largely irreversible (IC) compartment [79], was applied to the R_1 curves, a unidirectional influx constant for Mn^{2+} (K_i) was measured as an index of Ca^{2+} channel activity. As revealed in kinetic (Patlak) plots, the resulting K_i values (arbitrary units) were identical in the two infusion groups, 5 min (5.73) and 30 min (5.72). An attempt to measure tissue fraction of the Mn^{2+} -donating compartment, i.e., the EC volume (ECV), revealed results far from an expected 25% level.

With adjustment of infusion time measurements of K_i and possibly of ECV, the latter a hallmark of Gd-based MRI [1, 80–82], may become exquisite tools in clinical physiology. It is also attractive to assess myocardial L-type Ca^{2+} channel activity [35], with contribution by other Ca^{2+} transporters [36, 37] in disease. Interestingly, the utility of MnDPDP in tracking Ca^{2+} channel activity has been confirmed in a meticulous study of retinal function in light- vs. dark-adapted rats [83].

3.4. Detection of Myocardial Ischemia by Stress Testing. In animals, MEMRI can detect myocardial ischemia on its own [9, 40] by revealing diminished Mn^{2+} uptake and ΔR_1 in an ischemic region. Detection is strengthened, however, by infusion of the β -adrenergic agonist dobutamine which enhances inotropy and Mn^{2+} uptake in non-ischemic remote regions. Efficacy of MEMRI in dobutamine testing requires highly mobile Mn^{2+} in plasma and interstitium, as was first demonstrated by Hu and Koretsky with MnCl_2 in rats [12] and later confirmed by Eriksson and Johansson with a low affinity Mn-chelate in pigs [84]. With MnDPDP, however, Mn^{2+} release is too slow as documented by Amundsen et al. in human volunteers [71]. Hence, infusion of MnDPDP (5 $\mu\text{mol/kg}$ in 5 min) during dobutamine stress (10 min) did not raise myocardial R_1 above the rest level.

Interestingly, native T_1 mapping in patients with coronary artery disease [52] has shown that increases in myocardial blood volume (MBV) during vasodilation by adenosine, minimal in infarcted vs. maximal in remote regions, were paralleled by transient increases in T_1 (0.2% vs. 6.2%). With infusion of adenosine in due time after MnDPDP infusion, an infarct-to-remote T_1 gradient may be no less. Stress testing with adenosine after myocardial Mn^{2+} enhancement with MnDPDP may thus be an interesting option to pursue.

3.5. Cardiac Injury and Repair in Patients. Clinical reports with MnDPDP or other Mn^{2+} -releasing agents concern cardiac remodeling following a previous AMI [19, 72–74]. In 2003, a congress abstract from Abolmaali et al. [72] reported that MnDPDP (10 $\mu\text{mol/kg}$) reduced LV myocardial T_1 at 1.5 T, from 550 ms to 450 ms in healthy volunteers ($n=9$) and from 815 ms to 630 ms in patients with impending heart

FIGURE 7: MnDPDP: cardiac MEMRI in a healthy human volunteer [17]. Short axis T_1 WI and R_1 maps before (native) and 60 min after i.v. infusion of MnDPDP $5 \mu\text{mol/kg}$ are presented. Imaging at 1.5 T. Mean T_1 values of 16 sectors were before MnDPDP 1030 ms and after MnDPDP 725 ms (reproduced with permission from J Magn Reson Imaging).

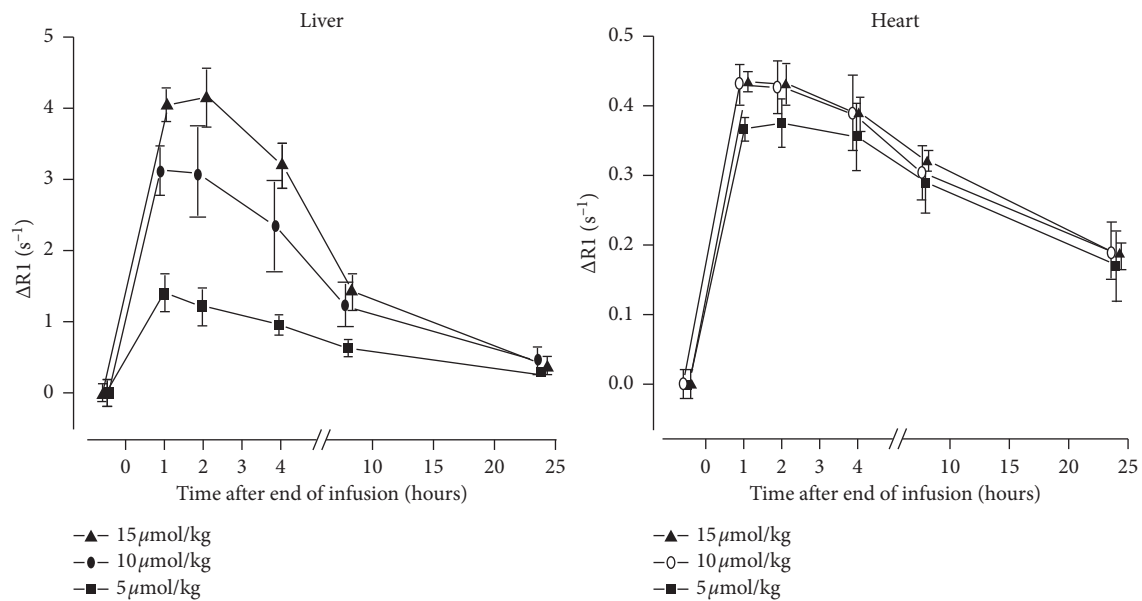

FIGURE 8: MnDPDP: dose-response and Mn^{2+} uptake/retention [17]. R_1 was measured at 1.5 T in liver and LV myocardium before and after MnDPDP (5, 10, or $15 \mu\text{mol/kg}$) administered outside magnet. ΔR_1 values are displayed (reproduced with permission from J Magn Reson Imaging).

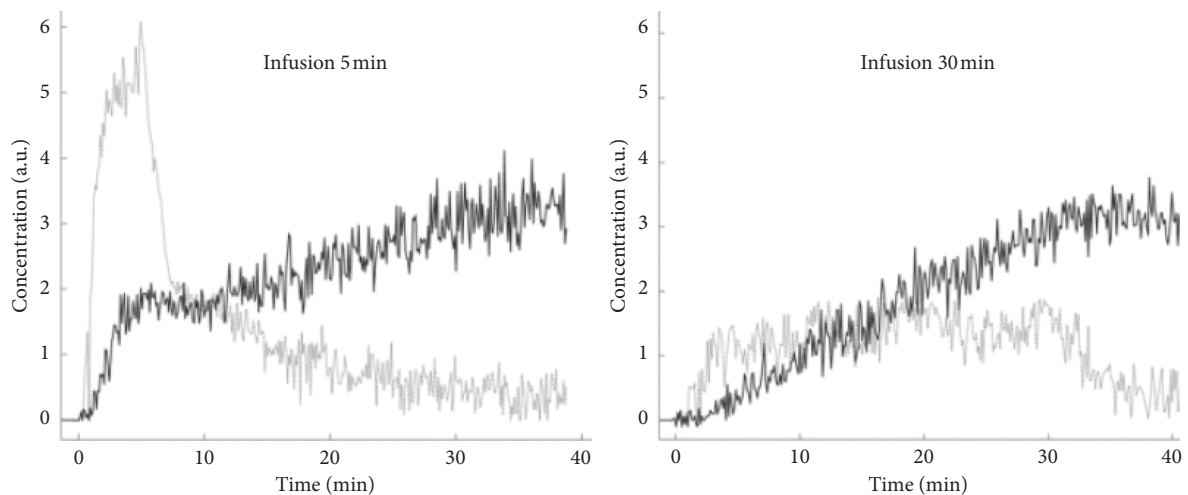

FIGURE 9: MnDPDP: myocardial Mn^{2+} uptake in healthy human volunteers [18]. MnDPDP $5 \mu\text{mol/kg}$ was administered i.v. inside magnet with infusion time of 5 min ($n = 5$) or 30 min ($n = 5$). R_1 values obtained at 1.5 T over 40 min after start of infusion were converted to tissue $[\text{Mn}^{2+}]$ in arbitrary units (a.u.). ΔR_1 values were as follows: 5 min, 0.32 s^{-1} ; 30 min, 0.35 s^{-1} (reproduced with permission from J Magn Reson Imaging).

failure ($n=7$). Unfortunately, these early data were not presented in a complete paper.

Present MRI techniques to describe the complex pathophysiology of cardiac remodeling [85–87] are based on signs of edema and fibrosis by delayed contrast enhancement with EC Gd agents or by native T_1 mapping and detection of deficient contractile function by cine-MRI [1, 5, 80–82]. In 2007 Skjold et al. [19] applied MnDPDP to measure sector-wise myocardial viability by R_1 and systolic wall thickening (SWT) in patients 3–12 weeks after AMI treated with primary Percutaneous Coronary Intervention (pPCI). Ten patients were examined by dual imaging, i.e., before and after i.v. infusion (5 min) of MnDPDP ($5 \mu\text{mol/kg}$). T_1 WI after MnDPDP (Figure 10) demarcated infarcts in 4 patients only but revealed increase in remote wall thickening in 9. Importantly, in these 9 patients sectorial LV maps of R_1 and SWT showed identical directions of growing infarct-to-remote gradients. Mn^{2+} -uptake was biphasic in remote sectors but monophasic and smaller in the infarcted sectors. In one patient no change from normal appeared, and confirmed clinical indices of myocardial salvage.

A limitation to the above technique is the lack of finer details in R_1 distribution since only a single mean R_1 value represented each sector and more detailed R_1 guided colour coding was not applied. Still, the accumulated data from all patients and sectors showed that SWT (range 0–5 mm) correlated significantly with both native R_1 and R_1 after MnDPDP. Moreover, infarct-to-remote R_1 gradients (Figure 11(a)) were significant both before, $0.87\text{--}0.96 \text{ s}^{-1}$ ($\Delta R_1 0.09 \text{ s}^{-1}$), and after, $1.11\text{--}1.35 \text{ s}^{-1}$ ($\Delta R_1 0.24 \text{ s}^{-1}$), MnDPDP. These findings, as also presented in a T_1 -SWT diagram (Figure 11(b)), illustrate in a quantitative manner parallel but supplementary aspects of myocardial injury and remodeling. While native T_1 maps present overall tissue conditions rather evenly [1, 81, 82] with main emphasis on EC events, T_1 maps after Mn^{2+} enhancement encompass conditions in the major IC compartment. Accordingly, native MRI reflects edema plus fibrosis whereas MEMRI mainly reveals energy state and Ca^{2+} control in cardiomyocytes.

R_1 elevation in revascularized infarct sectors with assumedly dead tissue (Figures 10 and 11) seemed a puzzling finding. Partial elevation of R_1 in the infarct, as also observed in rat hearts (Figure 4), may, besides partial volume effects and Mn^{2+}

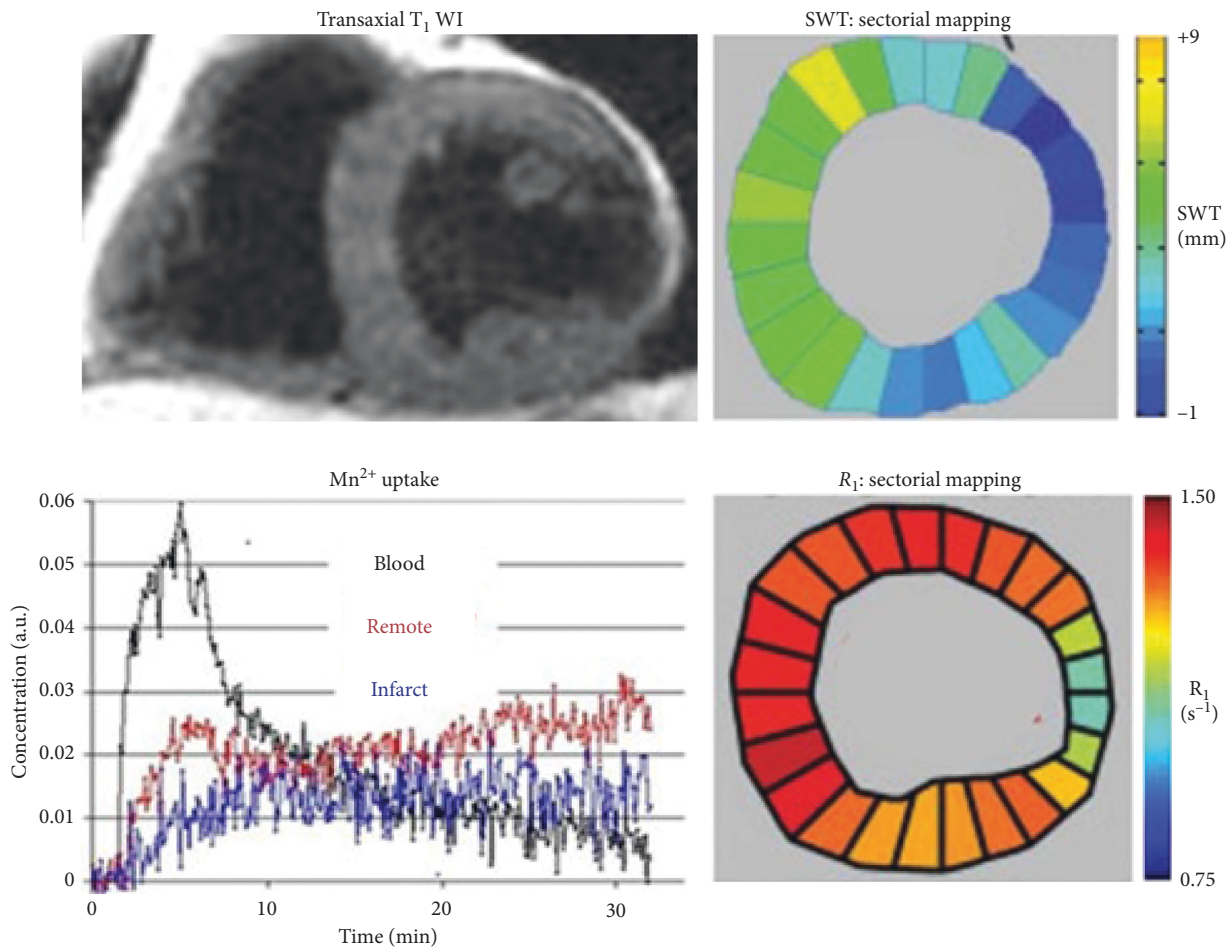

FIGURE 10: MnDPDP: myocardial remodeling in a patient examined 3 weeks after AMI treated with pPCI [19]. One hour after i.v. infusion of MnDPDP ($5 \mu\text{mol/kg}$, 5 min) T_1 WI shows a transmural infarct in the LV lateral wall and an apparent thickening of remote myocardium. LV maps of SWT (mm) and of R_1 (s^{-1}) show parallel directions of rising values from the infarct towards remote sectors. Myocardial Mn^{2+} uptake (arbitrary units (a.u.)) over 30 min is biphasic in remote sectors and monophasic and smaller in the infarct. LV ejection fraction (LVEF): 48%. Reproduced with permission from J Magn Reson Imaging.

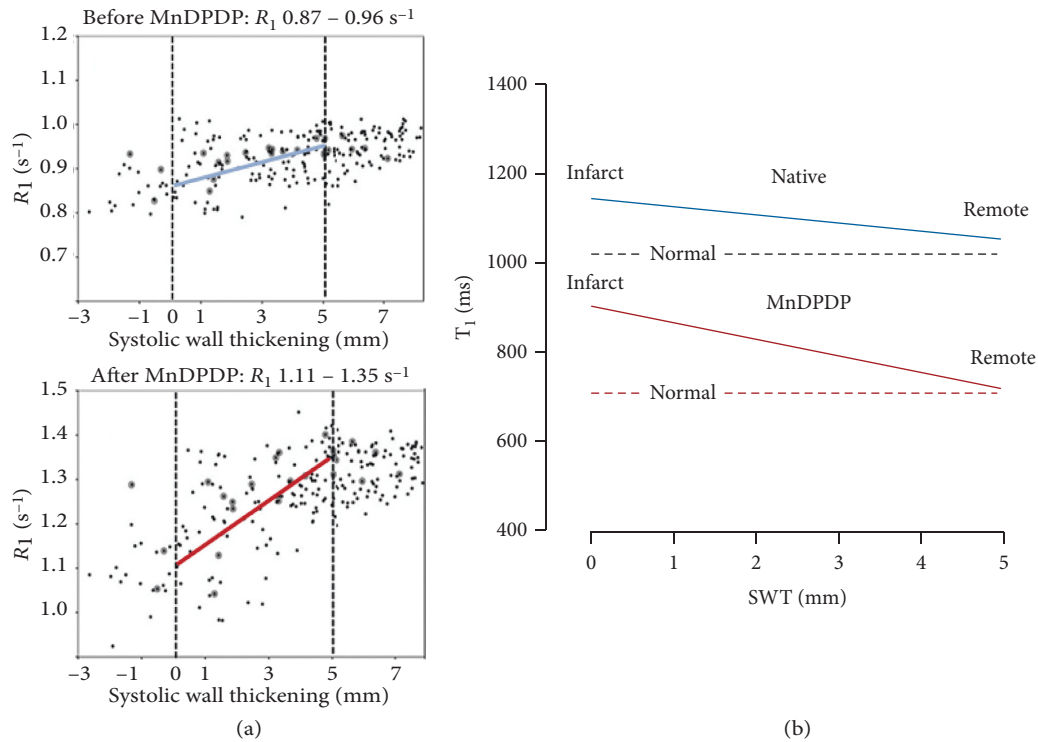

FIGURE 11: MnDPDP: myocardial remodeling—sectorial R_1 (T_1) vs. systolic wall thickening (SWT) [19]. Mapping of SWT and R_1 at 1.5 T was undertaken in 24 sectors of LV myocardium before (native reference) and one hour after i.v. infusion of MnDPDP ($5 \mu\text{mol/kg}$, 5 min). Data were obtained from 10 patients undergoing remodeling after AMI. (a) Measured values of R_1 (s^{-1}) vs. SWT (mm) before and after MnDPDP. Dotted black lines are drawn at SWT 0 and 5 mm; blue and red lines are drawn between mean R_1 values at 0 and 5 mm SWT. In spite of large spread in individual R_1 values, significant correlations were found between infarct-to-remote directional angles for SWT and R_1 both before and after MnDPDP. Figure reproduced with permission from J Magn Reson Imaging. (b) Diagram based on values from (a) but presented as T_1 (ms) vs. SWT (range 0–5 mm). The dotted horizontal lines mark T_1 of normal myocardium [17, 18]. T_1 -SWT correlations are marked by continuous lines. Blue line: native T_1 values (1150–1040 ms). Red line: T_1 values after MnDPDP (900–740 ms).

uptake in scattered live cardiomyocytes, be caused by interstitial Mn^{2+} binding to connective tissue macromolecules. Another explanation is that Mn^{2+} may enter proliferating and Ca^{2+} conducting myofibroblasts which can uphold tensile strength and possess semicontractive properties in infarcted tissue [36, 37, 85–87]. Without delving into further mechanisms, mean sectorial K_i values for Mn^{2+} influx (arbitrary units) of 6.34 (remote) and 5.34 (infarct) and also mean sectorial ECV values of 25.8% (remote) and 35.1% (infarct) as reported by Skjold [74] may be consistent with active or hyperactive cardiomyocytes vs. tissue in extensive repair [85, 87].

Altogether, although small the study Skjold et al. provides a snapshot of how MEMRI might be exploited in the human heart. Both single imaging (MEMRI delayed or online) and dual imaging (native MRI + online MEMRI) may become attractive tools for an in-depth analysis of myocardial pathophysiology, not least when combined with more recently developed mapping techniques.

3.6. Experience with DEMRI plus MEMRI. In 2014, Matsuura et al. [73] reported dual contrast imaging in patients ($N = 5$) with ischemic cardiomyopathy using delayed enhancement MRI (DEMRI) with gadopentetate dimeglumine to be followed by MEMRI with use of EVP1001. The latter is a

rapid Mn^{2+} -releasing gluconate salt supplemented with Ca^{2+} (SeeMore™, Eagle Vision Pharmaceuticals, USA). The DEMRI, infarct plus peri-infarct (PIR), region and the infarcted MEMRI region measured by T_1 mapping at 3.0 T revealed these volumes: DEMRI 34%, MEMRI 14%, and by subtraction PIR 20%. However, being effective in detecting the PIR for potential revascularization, the reported procedure required administering two contrast agents in two separate imaging sessions.

3.7. Recent Studies of MEMRI with MnDPDP in Animals. Two recent reports from *in vivo* rats deserve comment as they apply current techniques to provide up-to-date information on MnDPDP as a biomarker of widely differing tissue injuries.

In 2018, Spath et al. published an *in vivo* rat heart study [88] with measurement of myocardial infarct size (IS) 3 and 12 weeks after AMI. In introductory experiments, the T_1 reducing capacity of EVP1001 ($22 \mu\text{mol/kg}$) and MnCl_2 ($22 \mu\text{mol/kg}$) in normal myocardium at 7.0 T was twice that of MnDPDP ($44 \mu\text{mol/kg}$). Still, AMI measurements of IS by use of EVP1001 ($n = 6$) and MnDPDP ($n = 7$) were obtained with equally high accuracy when compared to histology. DEMRI with gadobenate dimeglumine ($500 \mu\text{mol/kg}$)

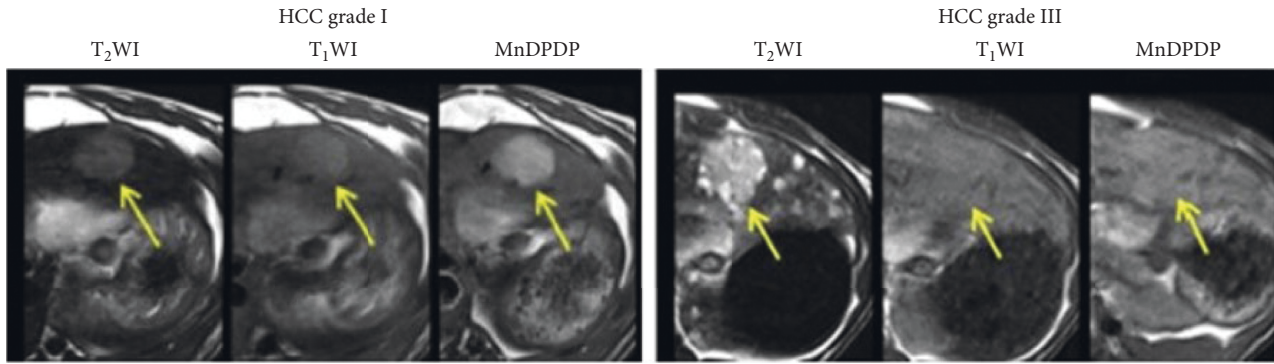

FIGURE 12: Predictive imaging prior to therapy of rat livers with hepatocellular carcinoma (HCC) of high (I) and low (III) grade of differentiation [89]. MnDPDP raised tumor-to-liver contrast in T₁WIs, see arrow, in grade I HCC to the left, but hardly in grade III HCC as depicted to the right (reproduced with permission from Transl Oncol).

applied in prior separate experiments was reported as less accurate than MEMRI in defining IS by including peri-infarct edema and fibrosis.

In 2020, Liu et al. [89] reported on the use of MnDPDP (25 μmol/kg) and MEMRI to predict the therapeutic efficacy of a vascular disrupting anticancer agent (VDA) in rats with primary and secondary malignancies of liver. Tumor-to-liver contrast at 3.0 T was judged by tissue SI, and results were closely compared with postmortem microangiography and histology. VDA-mediated intratumoral necrosis was imaged by use of gadoterate meglumine (200 μmol/kg).

Important findings (Figure 12) were first that tumor-to-liver contrast enhancement by MnDPDP was strong in highly (grade I) and weak in lowly (grade III-IV) differentiated hepatocellular carcinoma (HCC) before treatment. Secondly, the necrotic responses to the VDA assessed by Gd-MRI correlated with the grade of differentiation, i.e., major in high and minor in low grade HCC. 24-hour delay in imaging after infusion of MnDPDP avoided transient blood pool effects and improved the contrast between the HCCs and liver. The study confirms that MEMRI with MnDPDP represents a noninvasive surrogate for biopsy taking in primary liver cancer.

4. Therapy in Humans

Three small scale feasibility studies [23–25] and one case report [22] indicate that MnDPDP may provide clinically relevant cytoprotection in humans.

4.1. *AMI and Reperfusion Injury* [25]. With the aim of preventing reperfusion injury during pPCI, patients submitted with their first episode of AMI were randomized to receive 2 min i.v. infusion of MnDPDP (2 μmol/kg) or placebo (NaCl) immediately after angiography but prior to the reopening of a culprit coronary artery branch. The infusions were without side effects. As reported by Karlsson JE et al., the MnDPDP group revealed an unfavorable distribution of patients (Table 1), fewer intraventricular thrombi, and a trend towards more rapid reversal of ECG changes, but the remaining results did not reveal differences between groups. Thus, a tendency to potential benefit in few patients needs confirmation in a larger phase II trial, preferably based on an improved protocol.

4.2. *Chemotherapy of Cancer and Adverse Events (AEs)*. MnDPDP has been applied to patients with colorectal adenocarcinoma undergoing repeated treatment cycles with the platinum derivative oxaliplatin and 5-fluorouracil [22–24]. Severe adverse events (AEs) of oxaliplatin like painful acute or chronic peripheral sensory neuropathy (PSN) and bone marrow depression are closely related to oxidative stress [24, 62, 65, 66]. Importantly, chronic PSN may be caused by prooxidant platinum ions (Pt²⁺) accumulating in pain-conducting dorsal root ganglion cells [24].

4.2.1. *Case Report*. The first patient to receive MnDPDP for therapy was a young male who received palliation by 14 cycles of oxaliplatin, each supplemented with MnDPDP

TABLE 1: Therapy with MnDPDP: cardioprotective adjunct to pPCI during AMI [25].

Group	Ischemia time (min)	TIMI flow grade I before reflow (patients)	STER (%)	CK-MB (μg/L)	LVEF (%)	Infarct size (%)	LV thrombi (patients)
Placebo (n = 10)	144	3 of 10	73.1	4850	41.8	32.5	5 of 8
MnDPDP (n = 10)	206	0 of 10	84.3	4730	47.7	26.2	1 of 10
<i>p</i> value	0.04	0.07	0.08	0.75	0.50	0.62	0.02

Data are expressed as mean with *p* values (two-tailed) included. Data in three rows to the right were obtained by the use of late Gd-enhancement MRI (gadopentetate dimeglumine). TIMI, grading of coronary flow from 0 to 3; STER, ST segment elevation regression at 48 hours; CK-MB, plasma creatine kinase isoenzyme MB 0–48 hours; LVEF: LV ejection fraction.

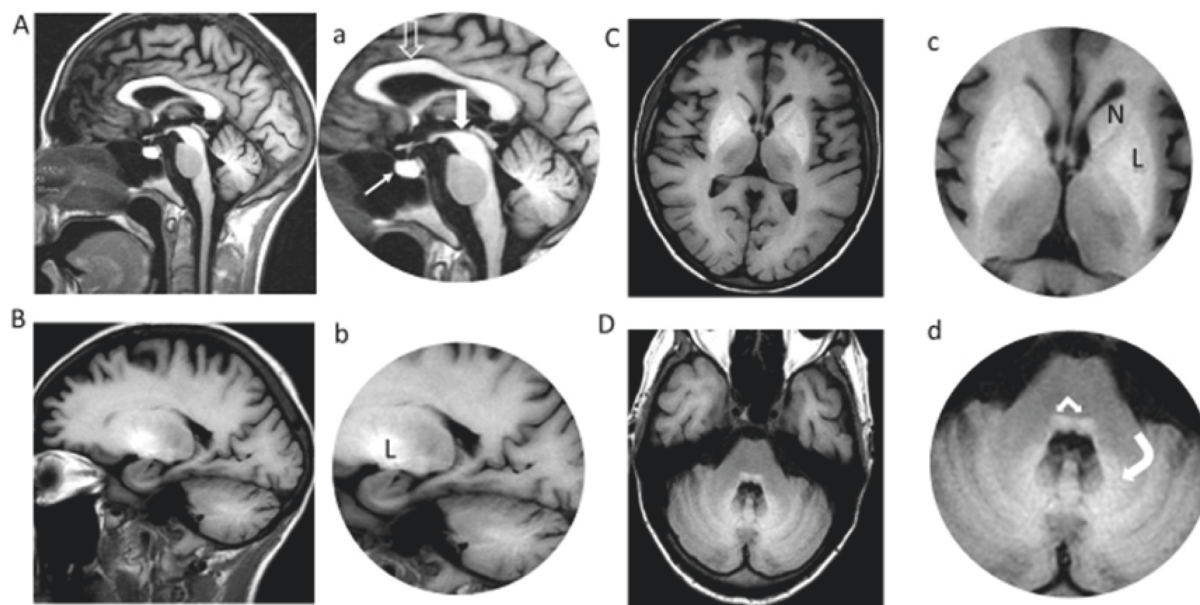

FIGURE 13: Brain MRI in a patient receiving MnDPDP 140 $\mu\text{mol/kg}$ over 8 months [22, 90]. MnDPDP (10 $\mu\text{mol/kg}$) was applied as cytoprotective adjunct to 14 cycles of chemotherapy with oxaliplatin as the primary drug in a patient with cancer of colon. MRI of the brain (1.5 T) was undertaken after the last cycle. Sagittal and parasagittal images (A-B, a-b) were obtained by T_1W -FLAIR and descending axial images (C-D, c-d) by T_1W -SE. High SI reflects marked Mn deposition in: A-a, corpus callosum (open arrow), mesencephalon (thick white arrow), and pituitary gland (thin white arrow); B-b, C-c, putamen and globus pallidus (L nucleus lentiformis) and caput nucleus caudatus (N); D-d, cerebellum with nucleus dentatus (curved white arrow) and brain stem (white angled arrow) (Blomlie V, Jynge P., unpublished images).

10 $\mu\text{mol/kg}$, before he succumbed to disease [22]. The regimen went without PSN or reduction in white blood cell count (WBC), and there was a surprising lowering of pain. After 8 months, the patient developed a mild hand tremor as a potential early sign of Parkinsonism. Then, MRI of the brain (Figure 13) showed widely distributed Mn deposits [44, 45] with maximal SI in basal ganglia including dentate nucleus and globus pallidum. As recently discussed by Blomlie et al. [90] these basal ganglia sites are also noted for deposition of Gd^{3+} [91] indicating a common, possibly Ca^{2+} related, pathway for focal brain storage of these metals.

Mn deposition outside the basal ganglia indicated a most extensive brain overload due to additive predisposing factors: a too high total dose vs. time of MnDPDP; a marked influence by concomitant liver failure; and probably also a BBB weakened by disease and/or by chemotherapy [33, 44]. The case illustrates that, with a potential exception for end stage palliation, there is a need for dose reduction and attention to liver function and BBB integrity in multiple administrations of MnDPDP.

4.2.2. Prevention of Acute Toxicity. In the first feasibility study of cytoprotection of normal tissues, Karlsson et al. [23] examined a small group of patients with locally advanced cancer receiving 3 cycles of oxaliplatin, with each cycle preceded by a low dose of MnDPDP (2 $\mu\text{mol/kg}$) or saline (placebo). Main significant findings with MnDPDP compared to placebo were a higher WBC after these cycles and almost absence of grade II-IV AEs. In particular, life threatening or severe AEs were only observed in the placebo group (Figure 14(a)).

4.2.3. Prevention and Reversal of Neurotoxicity. In another feasibility study, Coriat et al. [24] examined patients with PSN already detected in prior oxaliplatin cycles who received 4–8 further cycles, but now with preinfusion of MnDPDP (5 $\mu\text{mol/kg}$). After introducing MnDPDP, the PSNs became fewer and less severe (Figure 14(b)), indicating both prevention and reversal of nerve toxicity. These benefits were partly explained by acute MnSOD mimetic actions. Another likely mechanism implies chelation and elimination of oxidizing metals including platinum ions (Pt^{2+}) released from oxaliplatin, an interpretation supported by EPR analysis revealing a Pt^{2+} affinity to DPDP close to that of Cu^+ [92]. With an accumulated MnDPDP dose up to 40 $\mu\text{mol/kg}$ over 4 months in Coriat's study, plasma Mn (Figure 14(c)) rose gradually without exceeding normal levels [33]. There were no signs of Parkinsonism or bone marrow depression.

The two latter studies indicate that MnDPDP in a low imaging dose (2–5 $\mu\text{mol/kg}$) at timely intervals (2–4 weeks) and with attention to liver function may prevent and reduce severe AEs in repeated (4–8) cycles of chemotherapy without causing any undue Mn accumulation as shown in the case report. The studies were too small, however, to indicate any effect upon tumor growth.

4.3. Experience with a Derivative of MnDPDP. $[\text{Ca}_4\text{Mn}(\text{DPDP})_5]$ (calmangafodipir, PledOxTM, AladoteTM, PledPharma AB, Sweden) was developed with the aim of combining efficacy in therapy with reduced brain Mn^{2+} uptake [59]. In a phase II trial, PledOx seemingly prevented oxaliplatin-induced PSN after 3 and 6 months of follow-up, but after

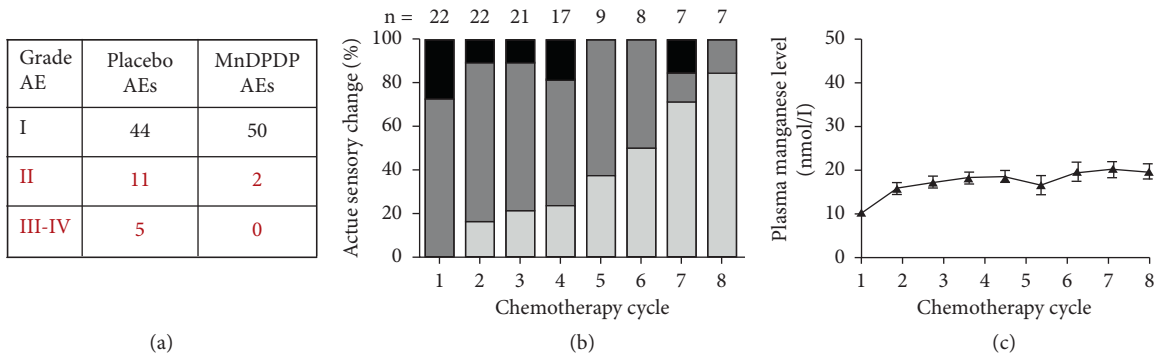

FIGURE 14: MnDPDP as cytoprotective adjunct to chemotherapy. Patients with advanced cancer of colon were treated with repeated cycles with oxaliplatin as primary anticancer drug and MnDPDP as adjunct for protection of normal tissues. (a) Adverse events (AEs) [23]. AEs of grade I (mild), II (moderate), III (severe), and IV (life-threatening) were recorded in 14 patients during 3 therapy cycles with oxaliplatin and with preinfusion of MnDPDP 2 $\mu\text{mol/kg}$ or saline (placebo). There was a major reduction in AEs grade II-IV with MnDPDP. Also plasma leukocyte content was maintained at a higher level with MnDPDP (reprinted with permission from *Translational Oncology*). (b) Peripheral sensory neuropathy (PSN) [24]. Patients that experienced PSN during previous oxaliplatin cycles were followed for up to 8 further cycles, each with preinfusion of MnDPDP 5 $\mu\text{mol/kg}$. In these cycles, MnDPDP gradually reduced the initial severity of PSN (black > dark gray > light gray) indicating a reversal of the underlying nerve injuries (reprinted with permission from J Clin Invest). (c) Plasma [Mn] (nmol/L) during therapy with oxaliplatin and MnDPDP [24]. Patients cited in B showed a gradual rise in plasma [Mn] over 8 cycles in 4 months without exceeding normal levels of 10–20 nmol/L [29, 33] (reprinted with permission from J Clin Invest).

9 and 12 months, there were no differences between treated and nontreated groups [93]. In ongoing trials, paracetamol-overdose patients are given Aladote as supplement to the standard antidote N-acetyl-cysteine (NAC), and initial phase I data indicate suppression of early biomarkers of liver injury [94].

5. Back to the Future

In reappraising principle and agent for diagnostic imaging MEMRI and MnDPDP provide unique possibilities to quantify tissue function and viability at a cellular and subcellular level, with T_1 mapping being more effective than $T_1\text{WI}$. Administration of MnDPDP outside or inside the magnet enables examinations ranging from screening of heart disease and of arrhythmias to in-depth studies of cell Ca^{2+} fluxes and possibly measurement of ECV. Detailed information about injury, repair, and remodeling may also be obtained by dual imaging combining native MRI with MEMRI.

The above options may benefit from and potentially improve recent achievements in native MRI. With sharper delineation of cardiac anatomy, cine imaging and tagging of regional contractile function are distinct possibilities to exploit [51]. The same applies to myocardial T_1 mapping in general and during adenosine stress to quantify MBV [52] or to measure perfusion by arterial spin labeling [95]. Hence, MEMRI with MnDPDP may give comprehensive information about myocardial viability, function, and perfusion, i.e., key indicators predicting the need for invasive coronary angiography or reducing the need for endomyocardial biopsies.

Against a future breakthrough speak a renewed position of Gd based MRI and the greater T_1 shortening capacity of Gd agents compared to MnDPDP. In addition, recent improvements in native MRI may question the need for contrast agents [1, 51, 52, 82]. Notwithstanding, the IC approach with direct access to cardiomyocytes,

multifunctional properties, and a potential to replace isotope scanning support a future role of cardiac MEMRI with MnDPDP. Likewise, quantification of viability is a unique principle which may be adopted for other organs like liver, pancreas, kidney, endocrine, and exocrine glands, subjected to tissue injury and repair.

Of particular advantage is that cytoprotection offered by MnDPDP may both increase the safety and extend the diagnostic applications. A major problem in cardiovascular disease and in diabetes refers to the use of contrast media in patients with impaired kidney function. At present, the intravascular, nanoparticulate, and iron oxide-containing compound Ferumoxytol, mainly a T_2 or T_2^* agent, serves as a safe substitute for Gd compounds in MRI of kidney [96]. Interestingly, with transient renal perfusion with MnDPDP including MnPLED and uptake/retention of paramagnetic Mn^{2+} in the cortex, MnDPDP might become attractive as a safe alternative. What is essential for safety is conservation of NO, a mediator of intrarenal perfusion and key to kidney preservation [97]. With an apparent cortex-to-medulla T_1 gradient and long imaging window [13, 16], MnDPDP might also be effective in imaging of renal diseases. Altogether, combining imaging with potential tissue protection, hitherto not tested in the human kidney, may become an important option to pursue.

Since MnDPDP both images and preserves viable myocardium, theragnostic use seems a distinct possibility, for example, in AMI, the post-cardiac-arrest syndrome, and heart failure with inflammation and oxidative stress. A particularly important scenario may be its use as cytoprotective and diagnostic adjunct to chemotherapy with anthracyclines [58, 70, 98] which cause both acute and chronic heart failure at least partly due to production of ROS-RNS. In spite of limited or no success with scavenging agents [98], it still seems rational to attack the problem with a potent catalytic antioxidant acting at both initial and subsequent steps in a prooxidant cascade. MnDPDP may

here be given as a cytoprotectant at onset of each treatment cycle while serving as a contrast agent for delayed imaging and monitoring of myocardial viability.

A parallel indication concerns the liver in abdominal cancer. In hepatic failure induced by paracetamol [66, 94] or by other etiology (hepatitis), low-dose MnDPDP may become both therapeutic drug and biomarker. A further option is in the transplantation field with imaging and protection of donor cells and organs as well as of the recipient. Stem cells in general [99] and pancreatic islets [100] together with cardiac, liver, and kidney transplants might become likely candidates.

“Manganese and MRI” reveals a current annual publication rate of about 100, but with more focus on new and stable macrocyclic chelates or (nano)particulate matter than on Mn²⁺-releasing agents as is required in MEMRI. Thus Mn²⁺ apparently substitutes for Gd³⁺ in novel highly stable complexes designed for EC, intravascular, or molecular-targeted deliveries [101, 102]. With exception of EVP1001 [73] MEMRI has not materialized in new *i.v.* formulations for trial in humans. Of considerable interest, though, is the recent indication in animals [103] of efficacy of a miniature dose of a ⁵²Mn tracer with MEMRI-like properties in PET of the brain, thereby offering promise for functional PET/MRI.

6. Conclusion

Attempts are now made to reposition MnDPDP for diagnostic use in both the USA [46] and Europe [104]. With current insight into its work mode in MEMRI and in treating conditions of oxidative stress, previous indications are open for immediate use and new possibilities appear ready for off-label assessment of a future potential. The challenge will be to develop MEMRI and MnDPDP for use in daily routine and not only as exciting tools in clinical research. Thorough clinical trials are thus required.

Conflicts of Interest

Jynge, Skjold, and Eidsaunet own shares in the Norwegian R&D company IC Targets AS that attempts to reintroduce MnDPDP for diagnostic use. Andersson and Karlsson own shares in the Swedish company PledPharma AB that promotes derivatives of MnDPDP for therapy. Jynge, Skjold, Andersson, and Karlsson are inventors of patents involving MnDPDP for diagnosis and/or therapy. Falkmer, Bruvold, Seland, and Blomlie declare no conflicts of interest.

Acknowledgments

The authors gratefully acknowledge the long standing support for advancing cardiac MEMRI from the experimental to the clinical stage by the late Torsten Almén (1931–2016), Professor of Radiology at Lund University, Sweden, and the thorough analysis and support for advancing MnDPDP into the antioxidant field by the late Andrew Hurst Henderson (1930–2017), Professor of Cardiology at the Welsh National School of Medicine, Cardiff, UK.

References

- [1] E. H. M. Paiman and H. J. Lamb, “When should we use contrast material in cardiac MRI?” *Journal of Magnetic Resonance Imaging*, vol. 46, no. 6, pp. 1551–1572, 2017.
- [2] European Medicines Agency (EMA) and Pharmacovigilance and Risk Assessment Committee (PRAC), *PRAC Concludes Assessment of Gadolinium Agents Used in the Body Scans and Recommends Regulatory Action, Including Suspension for Some Marketing Authorizations*, EMA, Amsterdam, Netherlands, 2017.
- [3] P. C. Lauterbur, M. H. Mendoca Dias, and A. M. Rudin, “Augmentation of water proton spin-lattice relaxation rates by the in vitro addition of paramagnetic ions,” in *Frontiers of Biological Energetics: Electrons to Tissues*, P. L. Dutton, J. S. Leigh, and A. Scarpa, Eds., Academic Press, New York, NY, USA, pp. 752–759, 1978.
- [4] G. Wolf and L. Baum, “Cardiovascular toxicity and tissue proton T1 response to manganese injection in the dog and rabbit,” *American Journal of Roentgenology*, vol. 141, no. 1, pp. 193–197, 1983.
- [5] A. de Roos and C. B. Higgins, “Cardiac radiology: centenary review,” *Radiology*, vol. 273, no. 2S, pp. S142–S159, 2014.
- [6] D. D. Shaw, “Summary of the clinical experience with S-095 injection (manganese 761 dipyridoxyl diphosphate, Mn-DPDP),” in *New Developments in Contrast Agent Research: Proceedings of the 3rd Special Topic Seminar*, pp. 15–25, European Magnetic 764 Resonance Forum Foundation (EMRF), Hamburg, 763 Germany; 23–25, September, 1992, P. A. Rinck ed.
- [7] D. Regge, S. Macera, S. Cirillo, and G. Galatola, “Mangafodipir trisodium: review of its use as an injectable contrast medium for magnetic resonance imaging,” *Reports in Medical Imaging*, vol. 2, pp. 55–68, 2009.
- [8] P. Jynge, H. Brurok, A. Asplund, R. Towart, H. Refsum, and J. O. G. Karlsson, “Cardiovascular safety of MnDPDP and MnCl₂,” *Acta Radiologica*, vol. 38, no. 5, pp. 740–749, 1997.
- [9] M. F. Wendland, “Applications of manganese-enhanced magnetic resonance imaging (MEMRI) to imaging of the heart,” *NMR in Biomedicine*, vol. 17, no. 8, pp. 581–594, 2004.
- [10] J. O. G. Karlsson, H. Brurok, M. Eriksen et al., “Cardioprotective effects of the MR contrast agent MnDPDP and its metabolite MnPLED upon reperfusion of the ischemic porcine myocardium,” *Acta Radiologica*, vol. 42, no. 6, pp. 540–547, 2001.
- [11] J. Bremerich, M. Saeed, H. Arheden, C. B. Higgins, and M. F. Wendland, “Normal and infarcted myocardium: differentiation with cellular uptake of manganese at MR imaging in a rat model,” *Radiology*, vol. 216, no. 2, pp. 524–530, 2000.
- [12] T. C.-C. Hu, R. G. Pautler, G. A. MacGowan, and A. P. Koretsky, “Manganese-enhanced MRI of mouse heart during changes in inotropy,” *Magnetic Resonance in Medicine*, vol. 46, no. 5, pp. 884–890, 2001.
- [13] Y. Ni, C. Petré, H. Bosmans et al., “Comparison of manganese biodistribution and MR contrast enhancement in rats after intravenous injection of MnDPDP and MnCl₂,” *Acta Radiologica*, vol. 38, no. 5, pp. 700–707, 1997.
- [14] A. C. Silva, “Using manganese-enhanced MRI to understand BOLD,” *Neuroimage*, vol. 62, no. 2, pp. 1009–1013, 2012.
- [15] R. Cloyd, M. Vandsburger, and J. F. Abisambra, “A new opportunity for MEMRI,” *Aging*, vol. 9, no. 8, pp. 1855–1856, 2017.

- [16] C. Wang, P. B. Gordon, S. O. Hustvedt et al., "MR imaging properties and pharmacokinetics of MnDPDP in healthy volunteers," *Acta Radiologica*, vol. 38, no. 5, pp. 665–676, 1997.
- [17] A. Skjold, T. R. Vangberg, A. Kristoffersen, O. Haraldseth, P. Jynge, and H. B. W. Larsson, "Relaxation enhancing properties of MnDPDP in human myocardium," *Journal of Magnetic Resonance Imaging*, vol. 20, no. 6, pp. 948–952, 2004.
- [18] A. Skjold, A. Kristoffersen, T. R. Vangberg, O. Haraldseth, P. Jynge, and H. B. Larsson, "An apparent unidirectional influx constant for manganese as a measure of myocardial calcium channel activity," *Journal of Magnetic Resonance Imaging*, vol. 24, no. 5, pp. 1047–1055, 2006.
- [19] A. Skjold, B. H. Amundsen, R. Wiseth et al., "Manganese dipyridoxyl-diphosphate (MnDPDP) as a viability marker in patients with myocardial infarction," *Journal of Magnetic Resonance Imaging*, vol. 26, no. 3, pp. 720–727, 2007.
- [20] A. Asplund, D. Grant, and J. O. G. Karlsson, "Mangafodipir (MnDPDP) and MnCl_2 induced endothelium-dependent relaxation in bovine mesenteric arteries," *Journal of Pharmacology and Experimental Therapeutics*, vol. 271, pp. 609–661, 1994.
- [21] H. Brurok, J. H. Ardenkjær-Larsen, G. Hansson et al., "Manganese dipyridoxyl diphosphate: MRI contrast agent with antioxidative and cardioprotective properties?" *Biochemical and Biophysical Research Communications*, vol. 254, no. 3, pp. 768–772, 1999.
- [22] O. E. Yri, J. Vig, E. Hegstad, O. Hovde, I. Pignon, and P. Jynge, "Mangafodipir as cytoprotective adjunct to chemotherapy—a case report," *Acta Oncologica*, vol. 48, no. 4, pp. 1–3, 2009.
- [23] J. O. G. Karlsson, K. Adolfsson, B. Thelin, P. Jynge, R. G. G. Andersson, and U. G. Falkmer, "First clinical experience with the magnetic resonance imaging contrast agent and superoxide dismutase mimetic mangafodipir as an adjunct in cancer chemotherapy—a translational study," *Translational Oncology*, vol. 5, no. 1, pp. 32–38, 2012.
- [24] R. Coriat, J. Alexandre, C. Nicco et al., "Treatment of oxaliplatin-induced peripheral neuropathy by intravenous mangafodipir," *Journal of Clinical Investigation*, vol. 124, no. 1, pp. 262–272, 2014.
- [25] J.-E. Karlsson, W. El-Saadi, M. Ali et al., "Mangafodipir as a cardioprotective adjunct to reperfusion therapy: a feasibility study in patients with ST-segment elevation myocardial infarction," *European Heart Journal—Cardiovascular Pharmacotherapy*, vol. 1, no. 1, pp. 39–45, 2015.
- [26] S. M. Rocklage, A. Watson, and M. J. Carvlin, "Contrast agents in magnetic resonance imaging," in *Magnetic Resonance Imaging*, D. D. Stark and W. G. Bradley, Eds., pp. 372–437, Mosby Year Book, StLouis, MO, USA, 1994.
- [27] S. M. Rocklage, W. P. Cacheris, S. C. Quay, F. E. Hahn, and K. N. Raymond, "Manganese(II) $\text{N,N}'$ -dipyridoxylethylenediamine- $\text{N,N}'$ -diacetate 5,5'-bis(phosphate). Synthesis and characterization of a paramagnetic chelate for magnetic resonance imaging enhancement," *Inorganic Chemistry*, vol. 28, no. 3, pp. 477–485, 1989.
- [28] B. Tirkkonen, A. Aukrust, E. Couture et al., "Physicochemical characterisation of mangafodipir trisodium," *Acta Radiologica*, vol. 38, no. 5, pp. 780–789, 1997.
- [29] K. G. Toft, S. O. Hustvedt, D. Grant et al., "Metabolism and pharmacokinetics of MnDPDP in man," *Acta Radiologica*, vol. 38, no. 5, pp. 677–689, 1997.
- [30] S. Laurent, L. V. Elst, and R. N. Muller, "Comparative study of the physicochemical properties of six clinical low molecular weight gadolinium contrast agents," *Contrast Media & Molecular Imaging*, vol. 1, no. 3, pp. 128–137, 2006.
- [31] R. C. Hider, X. Kong, V. Abbate, R. Harland, K. Conlon, and T. Luker, "Deferitazole, a new orally active iron chelator," *Dalton Transactions*, vol. 44, no. 11, pp. 5197–5204, 2015.
- [32] C. L. Keen, J. L. Ensunsa, and M. S. Clegg, "Manganese metabolism in animals and humans including the toxicity of manganese," in *Manganese and its Role in Biological Processes C*, A. Sigel and H. Sigel, Eds., pp. 89–121, Marcel Dekker, New York, NY, USA, 2000.
- [33] J. L. Aschner and M. Aschner, "Nutritional aspects of manganese homeostasis," *Molecular Aspects of Medicine*, vol. 26, no. 4-5, pp. 353–362, 2005.
- [34] J. M. McCord and I. Fridovich, "Superoxide dismutase. An enzymic function for erythrocuprein (hemocuprein)," *The Journal of Biological Chemistry*, vol. 244, no. 22, pp. 6049–6055, 1969.
- [35] D. M. Bers, "Chapter 5. Ca influx via sarcolemmal Ca channels," in *Bers DM. Excitation-Contraction Coupling and Cardiac Contractile Force*, pp. pp101–132, Springer, Dordrecht, Netherlands, 2001.
- [36] M. J. Shattock, M. Ottolia, D. M. Bers et al., " $\text{Na}^+/\text{Ca}^{2+}$ exchange and Na^+/K^+ -ATPase in the heart," *The Journal of Physiology*, vol. 593, no. 6, pp. 1361–1382, 2015.
- [37] M. Freichel, M. Berlin, A. Schürger et al., "TRP channels in the heart," in *Neurobiology of TRP Channels*, T. L. R. Emir, Ed., CRC Press/Taylor & Francis, Boca Raton, FL, USA, 2nd edition, 2017.
- [38] A. Shawki, P. B. Knight, B. D. Maliken, E. J. Niespodzany, and B. Mackenzie, " H^+ -Coupled divalent metal-ion transporter-1," in *Co-Transport Systems*, vol. 70, pp. 169–214, Elsevier, Amsterdam, Netherlands, 2012.
- [39] H. Brurok, J. Schjøtt, K. Berg, J. O. G. Karlsson, and P. Jynge, "Manganese and the heart: acute cardiodepression and myocardial accumulation of manganese," *Acta Physiologica Scandinavica*, vol. 159, no. 1, pp. 33–40, 1997.
- [40] H. Brurok, T. Skoglund, K. Berg, S. Skarra, J. O. G. Karlsson, and P. Jynge, "Myocardial manganese elevation and proton relaxivity enhancement with manganese dipyridoxyl diphosphate *Ex vivo* assessments in normally perfused and ischemic guinea pig hearts," *NMR in Biomedicine*, vol. 12, no. 6, pp. 364–372, 1999.
- [41] P. P. Schmidt, K. G. Toft, T. Skotland, and K. K. Andersson, "Stability and transmetallation of the magnetic resonance contrast agent MnDPDP measured by EPR," *JBIC Journal of Biological Inorganic Chemistry*, vol. 7, no. 3, pp. 241–248, 2002.
- [42] D. Grant, W. F. Blazak, and G. L. Brown, "The reproductive toxicology of intravenously administered MnDPDP in the rat and rabbit," *Acta Radiologica*, vol. 38, no. 5, pp. 759–769, 1997.
- [43] L. J. Ignarro, R. E. Byrns, G. M. Buga, and K. S. Wood, "Endothelium-derived relaxing factor from pulmonary artery and vein possesses pharmacologic and chemical properties identical to those of nitric oxide radical," *Circulation Research*, vol. 61, no. 6, pp. 866–879, 1987.
- [44] J. Crossgrove and W. Zheng, "Manganese toxicity upon overexposure," *NMR in Biomedicine*, vol. 17, no. 8, pp. 544–553, 2004.
- [45] O. M. Ijomone, O. M. Aluko, C. O. A. Okoh, A. C. Martins, and M. Aschner, "Role for calcium signaling in manganese neurotoxicity," *Journal of Trace Elements in Medicine and Biology*, vol. 56, pp. 146–155, 2019.

- [46] D. S., Reich Principal investigator. Manganese-enhanced magnetic resonance imaging in healthy volunteers and people with multiple sclerosis. Clinical Trials.gov NCT01326715.”
- [47] D. M. Sudarshana, G. Nair, J. T. Dwyer et al., “Manganese-enhanced MRI of the brain in healthy volunteers,” *American Journal of Neuroradiology*, vol. 40, no. 8, pp. 1309–1316, 2019.
- [48] J. G. Seland, M. Bruvold, H. Brurok, and P. Jynge, “Dynamic water changes in excised rat myocardium assessed by continuous distribution of T₁ and T₂,” *Magnetic Resonance in Medicine*, vol. 58, pp. 674–686, 2007.
- [49] T. C.-C. Hu, K.-H. Chuang, N. Yanasak, and A. Koretsky, “Relationship between blood and myocardium manganese levels during manganese-enhanced MRI (MEMRI) with T1 mapping in rats,” *NMR in Biomedicine*, vol. 24, no. 1, pp. 46–53, 2011.
- [50] M. Bruvold, “Manganese and water in cardiac magnetic resonance imaging,” vol. 29, Norwegian University of Science and Technology, Trondheim, Norway, Doctoral Thesis, 2008.
- [51] J.-N. Hyacinthe, M. K. Ivancevic, J.-L. Daire, and J.-P. Vallée, “Feasibility of complementary spatial modulation of magnetization tagging in the rat heart after manganese injection,” *NMR in Biomedicine*, vol. 21, no. 1, pp. 15–21, 2008.
- [52] A. Liu, R. S. Wijesurendra, J. M. Francis et al., “Adenosine stress and rest T1 mapping can differentiate between ischemic, infarcted, remote, and normal myocardium without the need for gadolinium contrast agents,” *JACC: Cardiovascular Imaging*, vol. 9, no. 1, pp. 27–36, 2016.
- [53] H. M. Lander and A. Deora, “Role of nitric acid and other radicals in signal transduction,” in *Nitric Oxide: Biology and Pathobiology*, L. J. Ignarro, Ed., Academic Press, San Diego, CA, USA, pp. 251–264, 2000.
- [54] J. R. Stone and S. Yang, “Hydrogen peroxide: a signalling messenger,” *Antioxidants and Redox Signaling*, vol. 8, no. 3–4, pp. 244–270, 2006.
- [55] J. S. Beckman and W. H. Koppenol, “Nitric oxide, superoxide, and peroxynitrite: the good, the bad, and ugly,” *American Journal of Physiology-Cell Physiology*, vol. 271, no. 5, pp. C1424–C1437, 1996.
- [56] I. Batinic Heberle and S. I. Reboucas, “Superoxide dismutase mimetics: chemistry, pharmacology and therapeutic potential,” *Antioxidants and Redox Signaling*, vol. 13, pp. 877–918, 2010.
- [57] D. B. Kell, “Towards a unifying, systems biology understanding of large-scale cellular death and destruction caused by poorly liganded iron: Parkinson’s, Huntington’s, Alzheimer’s, prions, bactericides, chemical toxicology and others as examples,” *Archives of Toxicology*, vol. 84, no. 11, pp. 825–889, 2010.
- [58] T. Kurz, D. Grant, R. G. G. Andersson, R. Towart, M. De Cesare, and J. O. G. Karlsson, “Effects of MnDPDP and ICRF-187 on doxorubicin-induced cardiotoxicity and anticancer activity,” *Translational Oncology*, vol. 5, no. 4, pp. 252–259, 2012.
- [59] J. O. G. Karlsson, L. J. Ignarro, I. Lundström, P. Jynge, and T. Almén, “Calmangafodipir [Ca₄Mn(DPDP)₅], mangafodipir (MnDPDP) and MnPLED with special reference to their SOD mimetic and therapeutic properties,” *Drug Discovery Today*, vol. 20, no. 4, pp. 411–421, 2015.
- [60] A. Laskar, S. Miah, R. G. G. Andersson, and W. Li, “Prevention of 7β-hydroxycholesterol-induced cell death by mangafodipir is mediated through lysosomal and mitochondrial pathways,” *European Journal of Pharmacology*, vol. 640, no. 1–3, pp. 124–128, 2010.
- [61] K. D. Garlid, A. D. T. Costa, C. L. Quinlan, S. V. Pierre, and P. Dos Santos, “Cardioprotective signaling to mitochondria,” *Journal of Molecular and Cellular Cardiology*, vol. 46, no. 6, pp. 858–866, 2009.
- [62] A. Laurent, C. Nicco, C. Chéreau et al., “Controlling tumor growth by modulating endogenous production of reactive oxygen species,” *Cancer Research*, vol. 65, no. 3, pp. 948–956, 2005.
- [63] B. R. Wilson, A. R. Bogdan, M. Miyazawa, K. Hashimoto, and Y. Tsuji, “Siderophores in iron metabolism: from mechanism to therapy potential,” *Trends in Molecular Medicine*, vol. 22, no. 12, pp. 1077–1090, 2016.
- [64] J. Alexandre, C. Nicco, C. Chéreau et al., “Improvement of the therapeutic index of anticancer drugs by the superoxide dismutase mimic mangafodipir,” *JNCI: Journal of the National Cancer Institute*, vol. 98, no. 4, pp. 236–244, 2006.
- [65] J. O. G. Karlsson, R. G. Andersson, and P. Jynge, “Mangafodipir a selective cytoprotectant—with special reference to oxaliplatin and its association to chemotherapy-induced peripheral neuropathy (CIPN),” *Translational Oncology*, vol. 10, no. 4, pp. 641–649, 2017.
- [66] S. Bedda, A. Laurent, F. Conti et al., “Mangafodipir prevents liver injury induced by acetaminophen in the mouse,” *Journal of Hepatology*, vol. 39, no. 5, pp. 765–772, 2003.
- [67] R. Coriat, M. Leconte, N. Kaviani et al., “Mangafodipir protects against hepatic ischemia-reperfusion injury in mice,” *PLoS One*, vol. 6, no. 11, Article ID e27005, 2011.
- [68] B. Mosbach, Y. Mouchel, J. Paiaud et al., “Pretreatment with mangafodipir improves liver graft tolerance to ischemia/reperfusion injury in rat,” *PLoS One*, vol. 7, no. 11, Article ID e50235, 2012.
- [69] J. H. Doroshov, “Redox modulation of chemotherapy-induced tumor cell killing and normal tissue toxicity,” *JNCI: Journal of the National Cancer Institute*, vol. 98, no. 4, pp. 223–225, 2006.
- [70] T. Simunek, M. Sterba, O. Popelova, M. Adamcova, R. Hrdina, and V. Gersl, “Anthracycline-induced cardiotoxicity: overview of studies examining the role of oxidative stress and free cellular iron,” *Pharmacological Reports*, vol. 61, no. 1, pp. 154–171, 2009.
- [71] B. H. Amundsen, A. Thorstensen, A. Skjold et al., “Effect of low-dose dobutamine on myocardial uptake of manganese—a possible viability marker in cardiac MRI,” *Journal of Cardiovascular Magnetic Resonance*, vol. 12, no. S1, p. 113, 2010.
- [72] N. D. Abolmaali, J. Schmitt, C. Schick, and T. J. Vogl, “Manganese enhanced imaging of the healthy myocardium and myocardium in chronic heart failure: preliminary results,” *European Radiology*, vol. 13, p. 305, 2003.
- [73] Y. Matsuura, R. Dash, P. J. Kim et al., “Dual contrast enhanced cardiac MRI using manganese and gadolinium in patients with severe ischemic cardiomyopathy detects the peri-infarct region (PIR),” *Journal of Cardiovascular Magnetic Resonance*, vol. 16, no. S1, p. O96, 2014.
- [74] A. Skjold, “Magnetic resonance kinetics of manganese dipyridoxyl diphosphate (MnDPDP) in human myocardium,” vol. 127, Norwegian University of Science and Technology, Trondheim, Norway, Doctoral Thesis, 2006.
- [75] T. Fritz-Hansen, E. Rostrup, P. B. Ring, and H. B. W. Larsson, “Quantification of gadolinium-DTPA concentrations for different inversion times using an IR-turbo FLASH pulse sequence: a study on optimizing multislice perfusion imaging,” *Magnetic Resonance Imaging*, vol. 16, no. 8, pp. 893–899, 1998.
- [76] D. R. Messroghli, S. Plein, D. M. Higgins et al., “Human myocardium: single-breath-hold MR T1 mapping with high

- spatial resolution—reproducibility study,” *Radiology*, vol. 238, no. 3, pp. 1004–1012, 2006.
- [77] S. K. Piechnik, V. M. Ferreira, A. J. Lewandowski et al., “Normal variation of magnetic resonance T1 relaxation times in the human population at 1.5 T using ShMOLLY,” *Journal of Cardiovascular Magnetic Resonance*, vol. 15, no. 1, p. 13, 2013.
- [78] J. L. Fernandes, P. Storey, J. A. da Silva, G. S. de Figueiredo, J. M. Kalaf, and O. R. Coelho, “Preliminary assessment of cardiac short term safety and efficacy of manganese chloride for cardiovascular magnetic resonance in humans,” *Journal of Cardiovascular Magnetic Resonance*, vol. 13, p. 6, 2011.
- [79] C. S. Patlak, R. G. Blasberg, and J. D. Fenstermacher, “Graphical evaluation of blood-to-brain transfer constants from multiple-time uptake data,” *Journal of Cerebral Blood Flow & Metabolism*, vol. 3, no. 1, pp. 1–7, 1983.
- [80] S. K. White, D. M. Sado, A. S. Flett, and J. C. Moon, “Characterising the myocardial interstitial space: the clinical relevance of non-invasive imaging,” *Heart*, vol. 98, no. 10, pp. 773–779, 2012.
- [81] V. M. Ferreira, S. K. Piechnik, M. D. Robson, S. Neubauer, and T. D. Karamitsos, “Myocardial tissue characterization by magnetic resonance imaging,” *Journal of Thoracic Imaging*, vol. 29, no. 3, pp. 147–154, 2014.
- [82] V. O. Puntmann, E. Peker, Y. Chandrashekar, and E. Nagel, “T1 mapping in characterizing myocardial disease,” *Circulation Research*, vol. 119, no. 2, pp. 277–299, 2016.
- [83] P. S. Tofts, A. Porchia, Y. Jin, R. Roberts, and B. A. Berkowitz, “Toward clinical application of manganese-enhanced MRI of retinal function,” *Brain Research Bulletin*, vol. 81, no. 2–3, pp. 333–338, 2010.
- [84] R. Eriksson, L. Johansson, T. Bjerner, J. O. G. Karlsson, and H. Ahlström, “Contrast enhancement of manganese-hydroxypropyl-tetraacetic acid, an MR contrast agent with potential for detecting differences in myocardial blood flow,” *Journal of Magnetic Resonance Imaging*, vol. 24, no. 4, pp. 858–863, 2006.
- [85] J. Díez and G. Ertl, “A translational approach to myocardial remodelling,” *Cardiovascular Research*, vol. 81, no. 3, pp. 409–411, 2009.
- [86] Y. Sun, “Myocardial repair/remodelling following infarction: roles of local factors,” *Cardiovascular Research*, vol. 81, no. 3, pp. 482–490, 2008.
- [87] Z. Yue, Y. Zhang, J. Xie, J. Jiang, and L. Yue, “Transient receptor potential (TRP) channels and cardiac fibrosis,” *Current Topics in Medicinal Chemistry*, vol. 13, no. 3, pp. 270–282, 2013.
- [88] N. B. Spath, D. M. L. Lilburn, G. Gray et al., “Manganese-enhanced T1 mapping in the myocardium of normal and infarcted hearts,” *Contrast Media & Molecular Imaging*, vol. 2018, Article ID 9641527, 13 pages, 2018.
- [89] Y. Liu, Q. Guan, X. Kong et al., “Predicting therapeutic efficacy of vascular disrupting agent CA4P in rats with liver tumors by hepatobiliary contrast agent Mn-DPDP-Enhanced MRI,” *Translational Oncology*, vol. 13, no. 1, pp. 92–101, 2020.
- [90] V. Blomlie, R. Sivandan, and P. Jynge, “Manganese uptake and accumulation in the human brain,” *American Journal of Neuroradiology*, vol. 41, no. 1, E3 pages, 2020.
- [91] T. Kanda, Y. Nakai, A. Hagiwara, H. Oba, K. Toyoda, and S. Furui, “Distribution and chemical forms of gadolinium in the brain: a review,” *The British Journal of Radiology*, vol. 90, no. 1079, Article ID 20170115, 2017.
- [92] J. E. Stehr, I. Lundström, and J. O. G. Karlsson, “Evidence that fodipir (DPDP) binds neurotoxic Pt²⁺ with a high affinity: an electron paramagnetic resonance study,” *Scientific Reports*, vol. 9, no. 1, Article ID 915813, 2019.
- [93] B. Glimelius, N. Manojlovic, P. Pfeiffer et al., “Persistent prevention of oxaliplatin-induced peripheral neuropathy using calmagafodipir (PledOx®): a placebo-controlled randomised phase II study (PLIANT),” *Acta Oncologica*, vol. 57, no. 3, pp. 402–393, 2018.
- [94] E. E. Morrison, K. Qatey, B. Gallagher et al., “Principal results of a randomised open label exploratory, safety and tolerability study with calmagafodipir in patients treated with a 12 h regimen of N-acetylcysteine for paracetamol overdose (POP trial),” *EBioMedicine*, vol. 43, 2019.
- [95] F. Kober, T. Jao, T. Troalen, and K. S. Nayak, “Myocardial arterial spin labeling,” *Journal of Cardiovascular Magnetic Resonance*, vol. 18, no. 1, p. 22, 2016.
- [96] K.-L. Nguyen, T. Yoshida, N. Kathuria-Prakash et al., “Multicenter safety and practice for off-label diagnostic use of ferumoxytol in MRI,” *Radiology*, vol. 293, no. 3, pp. 554–564, 2019.
- [97] A. W. Cowley Jr., M. Abe, T. Mori, P. M. O’Connor, Y. Ohsaki, and N. N. Zheleznova, “Reactive oxygen species are important determinants of medullary flow, sodium excretion, and hypertension,” *American Journal of Physiology-Renal Physiology*, vol. 308, no. 3, pp. F179–F197, 2015.
- [98] J. V. McGowan, R. Chung, A. Maulik, I. Piotrowska, J. M. Walker, and D. M. Yellon, “Anthracycline chemotherapy and cardiotoxicity,” *Cardiovascular Drugs and Therapy*, vol. 31, no. 1, pp. 63–75, 2017.
- [99] P. Sheshadri and A. Kumar, “Managing odds in stem cells: insights into the role of mitochondrial antioxidant enzyme MnSOD,” *Free Radical Research*, vol. 50, no. 5, pp. 570–584, 2016.
- [100] D. Botsikas, S. Terraz, L. Vinet et al., “Pancreatic magnetic resonance imaging after manganese injection distinguishes type 2 diabetic and normoglycemic patients,” *Islets*, vol. 4, no. 3, pp. 243–248, 2012.
- [101] C. Felton, A. Karmakar, Y. Gartia, P. Ramidi, A. S. Biris, and A. Ghosh, “Magnetic nanoparticles as contrast agents in biomedical imaging: recent advances in iron- and manganese-based magnetic nanoparticles,” *Drug Metabolism Reviews*, vol. 46, no. 2, pp. 142–154, 2014.
- [102] E. M. Gale, H. Y. Wey, I. Ramsay, Y. F. Yen, D. E. Sosnovik, and P. Caravan, “A manganese-based alternative to gadolinium: contrast-enhanced MR angiography, excretion, pharmacokinetics, and metabolism,” *Radiology*, vol. 286, no. 3, 2018.
- [103] G. Saar, C. M. Millo, L. P. Szajek, J. Bacon, P. Herscovitch, and A. P. Koretsky, “Anatomy, functionality, and neuronal connectivity with manganese radiotracers for positron emission tomography,” *Molecular Imaging and Biology*, vol. 20, no. 4, pp. 562–574, 2018.
- [104] D. E., Newby Study Director. Manganese-Enhanced Magnetic Resonance Imaging of the Myocardium. ClinicalTrials.gov NCT03607669”.