

ORIGINAL ARTICLE

Malaria in pregnancy regulates P-glycoprotein (P-gp/*Abcb1a*) and ABCA1 efflux transporters in the Mouse Visceral Yolk Sac

Lilian M. Martinelli¹ | Klaus N. Fontes² | Mila W. Reginatto² | Cherley B. V. Andrade² | Victoria R. S. Monteiro² | Hanailly R. Gomes² | Joao L. Silva-Filho³ | Ana A. S. Pinheiro³ | Annamaria R. Vago¹ | Fernanda R. C. L. Almeida¹ | Flavia F. Bloise² | Stephen G. Matthews^{4,5,6,7} | Tania M. Ortiga-Carvalho²   | Enrico Bloise¹ 

¹Department of Morphology, Institute of Biological Sciences, Federal University of Minas Gerais, Belo Horizonte, Brazil

²Laboratory of Translational Endocrinology, Institute of Biophysics Carlos Chagas Filho, Federal University of Rio de Janeiro, Rio de Janeiro, Brazil

³Laboratory of Immunology and Biochemistry of Parasitic Diseases, Institute of Biophysics Carlos Chagas Filho, Federal University of Rio de Janeiro, Rio de Janeiro, Brazil

⁴Department of Physiology, University of Toronto, Toronto, ON, Canada

⁵Department of Obstetrics and Gynecology, University of Toronto, Toronto, ON, Canada

⁶Department of Medicine, University of Toronto, Toronto, ON, Canada

⁷Lunenfeld-Tanenbaum Research Institute, Mount Sinai Hospital, Toronto, ON, Canada

Correspondence

Enrico Bloise, Department of Morphology N3-292, Institute of Biological Sciences, Federal University of Minas Gerais, Belo Horizonte, Minas Gerais 31270-901, Brazil. Email: ebloise@icb.ufmg.br

Funding information

This study was supported by the Bill & Melinda Gates Foundation (MCTI/CNPq/MS/SCITIE/Decit/Bill and Melinda Gates 05/2013; OPP1107597); the Canadian Institutes for Health Research (SGM: Foundation-148368); Conselho Nacional de Desenvolvimento Científico e Tecnológico (CNPq; 304667/2016-1, 422441/2016-3, 303734/2012-4, 422410/2016-0); Coordenação de Aperfeiçoamento Pessoal de Nível Superior (CAPES, finance Code 001); Fundação de Amparo à Pesquisa do Estado do Rio de Janeiro (FAPERJ, CNE 2015/E26/203.190/2015); and PRPq-Universidade Federal de Minas Gerais (PRPq-UFMG, 26048).

Abstract

Malaria in pregnancy (MiP) induces intrauterine growth restriction (IUGR) and pre-term labour (PTL). However, its effects on yolk sac morphology and function are largely unexplored. We hypothesized that MiP modifies yolk sac morphology and efflux transport potential by modulating ABC efflux transporters. C57BL/6 mice injected with *Plasmodium berghei* ANKA (5×10^5 infected erythrocytes) at gestational day (GD) 13.5 were subjected to yolk sac membrane harvesting at GD 18.5 for histology, qPCR and immunohistochemistry. MiP did not alter the volumetric proportion of the yolk sac's histological components. However, it increased levels of *Abcb1a* mRNA (encoding P-glycoprotein) and macrophage migration inhibitory factor (*Mif* chemokine), while decreasing *Abcg1* ($P < 0.05$); without altering *Abca1*, *Abcb1b*, *Abcg2*, *Snat1*, *Snat2*, interleukin (*Il*)-1 β and C-C Motif chemokine ligand 2 (*Ccl2*). Transcripts of *Il-6*, chemokine (C-X-C motif) ligand 1 (*Cxcl1*), *Glut1* and *Snat4* were not detectible. ABCA1, ABCG1, breast cancer resistance protein (BCRP) and P-gp were primarily immunolocalized to the cell membranes and cytoplasm of endodermic epithelium but also in the mesothelium and in the endothelium of mesodermic blood vessels. Intensity of P-gp labelling was stronger in both endodermic epithelium and mesothelium, whereas ABCA1 labelling increased in the endothelium of the mesodermic blood vessels. The presence of ABC transporters in the yolk sac wall suggests that this fetal membrane acts as an important protective gestational barrier. Changes in

This is an open access article under the terms of the Creative Commons Attribution License, which permits use, distribution and reproduction in any medium, provided the original work is properly cited.

© 2020 The Authors. *Journal of Cellular and Molecular Medicine* published by Foundation for Cellular and Molecular Medicine and John Wiley & Sons Ltd

ABCA1 and P-gp in MiP may alter the biodistribution of toxic substances, xenobiotics, nutrients and immunological factors within the fetal compartment and participate in the pathogenesis of malaria-induced IUGR and PTL.

KEYWORDS

ABCA1, ABCG1, Breast Cancer Resistance Protein (BCRP), malaria in pregnancy (MiP), P-glycoprotein (P-gp), *Plasmodium berghei* ANKA, yolk sac

1 | INTRODUCTION

The harmful effects of malaria in pregnancy (MiP) include high rates of maternal anaemia and death, as well as spontaneous abortion, fetal intrauterine growth restriction (IUGR), preterm labour (PTL), low birthweight, foetal/neonatal demise and impaired postnatal cognitive and neurosensory development.^{1–3} MiP is characterized by adherence of plasmodium falciparum-infected erythrocytes to specific syncytiotrophoblast glycosaminoglycans, a condition referred to as “placental malaria”.^{3,4} In response, the placental barrier may undergo various adaptive changes that comprise activation and migration of immune cells, alteration of cytokine and chemokine output,^{2,5} intervillitis, decreased enrichment of syncytiotrophoblast microvilli and lower expression of placental glucose (GLUT1), amino acid (*SNAT1*, *SNAT2*, *Cat1*, *Lat1* and *4F2hc*), solute carrier (SLC) drug uptake (*Oatp2b1*, *Oct3*, *Ent1* and *Ent2*) and nutrient/drug efflux ABC transport systems (ABCA1, BCRP and P-gp).^{6–11}

The ATP-binding cassette (ABC) transport system is highly expressed in different trophoblastic lineages.^{12–14} Its disruption has been associated with IUGR, PTL, preeclampsia and chorioamnionitis.^{13,15–17} In this context, reports from different groups have demonstrated that it participates in the adaptive trophoblastic responses to maternal infection.^{9,12,14,16–18} Comprised of 50 transporters divided into seven sub-classes ranging from ABCA through ABCG,¹⁹ these transmembrane transporters are expressed in different cell types, including those from biological barriers.¹² They are responsible for the efflux of diverse endogenous and exogenous substrates, from one side to the other of the plasma membrane.²⁰ There are a multitude of endogenous substrates including lipids, phospholipids, cytotoxic oxysterols, amino acids, steroid hormones, folate, metabolites and pro-inflammatory cytokines and chemokines. Exogenous substrates comprise environmental toxins (bisphenol A, ivermectin, pesticides) and clinically relevant drugs (antibiotics, antiretrovirals, antidepressants and synthetic glucocorticoids). ABC transporters are major components of the immune response and mediate nutrient transfer and fetal protection against drugs and environmental toxins that may be circulating in the maternal blood.^{12,20,21}

The lipid transporters, ABCA1 and ABCG1 (encoded by the *ABCA1* and *ABCG1* genes, respectively), and the multidrug resistance transporters, P-glycoprotein (P-gp/*ABCB1*) and breast cancer-related protein (BCRP/*ABCG2*) are amongst the best-described ABC transporters in the syncytial barrier. ABCA1, P-gp and BCRP are predominantly expressed in the apical membrane of the syncytiotrophoblast, and

efflux their substrates from the fetal side into the maternal circulation, whereas ABCG1 is localized in the syncytiotrophoblast's basolateral membrane and efflux cholesterol into the fetal circulation.¹²

Plasmodium berghei ANKA (PBA) infection is largely used to mimic malaria infection in mice. In pregnant BALB/c mice, PBA decreases placental *Abca1*, *Abcb1a* and *Abcb1b* (both encoding P-gp in rodents) and *Abcg2*.¹¹ Similarly, in pregnant C57BL/6 dams, PBA leads to IUGR, PTL and impairs the placental expression of ABCA1/*Abca1*, P-gp/*Abcb1b* and BCRP/*Abcg2*,⁹ suggesting that MiP has the potential to increase fetal exposure to a range of clinically relevant substrates capable of profoundly impacting fetal outcome, via dysfunction of ABC transporters in the placental barrier.

The human yolk sac is the major hematopoietic site²² and is the source of primordial germ cells in early pregnancy.²³ It is estimated that human yolk sac is viable until the 49th day of gestation.²⁴ Emerging evidence suggests the yolk sac is an important nutrient exchange site between the coelomic fluid and the fetal capillaries present in its mid-mesodermal layer; or alternatively, it delivers nutrients to the embryo primitive gut via the vitelline duct.^{24–26} In mice, the visceral portion of the yolk sac involves the embryo amniotic membrane and is functional throughout pregnancy, mediating the transport of critical substances from the mother to the fetus, acting as a syncytiotrophoblast equivalent throughout intrauterine development.^{27,28} It is known that human²⁴ and mouse^{24,29} yolk sac express different ABC transport carriers, suggesting that this membrane acts together with the placenta and other fetal membranes to form an efficient protective barrier during gestation.

Despite the importance of the yolk sac for embryo and fetal development, no studies have investigated the effects of MiP on yolk sac morphology and efflux transport expression. In the present study, we hypothesized that MiP, in a murine model of malaria-induced IUGR and PTL, modifies the yolk sac morphology and efflux transport potential, via modulation of key ABC efflux transporters. Improved knowledge as to how the yolk sac responds to MiP may improve the understanding of the mechanisms by which malaria impacts pregnancy outcome.

2 | MATERIAL AND METHODS

2.1 | Animals

An animal model of severe experimental malaria, which recapitulates many of the features of the human malarial disease in pregnancy,

including placental malarial, IUGR, low birthweight and PTL, was used as previously described.⁹ This model resulted in a 20% rate of PTL in infected dams; however, all analyses were undertaken in the yolk sac of fetuses born at GD18.5 (ie term). Briefly, C57BL/6 female mice (8 to 10 weeks old) were housed at room temperature (22°C), with a light cycle of 12-hours light/12-hours dark and were mated. Animals were maintained on a commercial Nuvilab[®] CR1 (Nuvilab, PR, Brazil) chow and water ad libitum. Mating was confirmed by the presence of a vaginal plug and was defined as gestational day (GD) 0.5. Pregnant dams were injected intraperitoneally (ip) with 5×10^5 erythrocytes infected with *Plasmodium berghei* ANKA (PBA group) or with saline (control group) at GD13.5. Killing was performed at GD18.5, using a pentobarbital overdose (300 mg/kg ip), followed by maternal and fetal decapitation. Six PBA-infected dams from our previous cohort,⁹ which exhibited peripheral parasitaemia (approximately 16% of infected erythrocytes) at GD18.5, were included in this study. Approval was obtained from the Institutional ethics committee (CEUA-190/13), registered within the Brazilian National Council for Animal Experimentation Control (protocol number 01200.001568/2013-8). All procedures followed the "Principles of Laboratory Animal Care" formulated by the National Society for Medical Research and the US National Academy of Sciences Guide for the Care and Use of Laboratory Animals.

2.2 | Volumetric proportion assessment of mouse visceral yolk sac

The visceral yolk sac of PBA-infected and control animals ($n = 6/\text{group}$) was dissected and immediately immersed in buffered 4% paraformaldehyde phosphate solution (24 hours). After fixation, samples were dehydrated in an ethanol series, diaphanized in xylene and embedded in paraffin wax (Histopar, SP, Brazil). Sections (4 μm) were stained with haematoxylin and eosin (H&E). Image acquisition and analysis were performed on a Zeiss Axiolab 1 photomicroscope, coupled with a CCD camera and computer running Zeiss AxioVision (Carl Zeiss, NY, EUA). The histomorphological analysis was undertaken using the Fiji ImageJ 1.0 program (ImageJ, WI, USA). Estimation of relative volume of the different components of the yolk sac (endodermic epithelium, mesodermal connective tissue, mesodermal blood vessels and mesothelium) was undertaken by superimposing yolk sac histological photomicrographs with a grid of equidistant points (measuring 25 μm distance between two points). 1000 points coinciding with each of the histological components evaluated were recorded, yielding a variable number of histological sections evaluated per dam, which corresponded to a total average area of 455 mm^2 per dam. The volumetric proportion (VP) of each histological component was calculated as $\text{VP} = \text{NP} \times 100/1000$, where NP = number of equivalent points on each histological component.³⁰

2.3 | qPCR

Samples of the visceral yolk sac ($n = 6/\text{group}$) were immersed in RNA Later solution (Invitrogen, MA, USA) and frozen at -20°C until further

processing. Extraction of total RNA was undertaken using TRIzol (Invitrogen) with homogenization conducted using a TissueLyser LT (Qiagen, Hilden, Germany). Concentration and purity of samples were determined by spectrophotometric analysis (Implen nanophotometer, Munich, Germany). Total RNA (1 μg) was reverse-transcribed into cDNA, using the High Capacity cDNA Reverse Transcription kit (Applied Biosystems, CA, USA), according to the manufacturer's instructions. cDNA (4 μL) was added to the primer-containing mix (intron-exon spanning) of each gene of interest (Table 1), as well as with the fluorescent DNA interlayer Eva Green (Biotium, CA, USA), in a total volume of 6 μL . The quantification of each gene of interest relative to the reference genes, *Ywhaz*, *Ppib* and *Gapdh* (table 1), was performed in the QuantStudio Real-Time PCR (Applied Biosystems, CA, USA), with the following amplification cycles: initial denaturation at 50°C for 2 minutes and then at 95°C for 10 minutes, followed by 40 cycles of denaturation at 95°C for 15 seconds. Annealing was performed at 60°C for 30 seconds and extension at 72°C for 45 seconds. Differences in mRNA gene expression were calculated according to the $2^{-\Delta\Delta\text{CT}}$ method,³¹ and the assay was considered acceptable when its efficiency ranged from 95% to 105%.

2.4 | Immunohistochemistry

Yolk sac sections (7 μm , $n = 6/\text{group}$) were dewaxed and rehydrated. Term mouse placental sections were processed simultaneously, as positive controls. Endogenous peroxidase activity was blocked using the Hydrogen Peroxide Block Kit (Springer, Berlin, Germany). Antigen retrieval was performed by heating the sections in Tris-EDTA buffer pH 9, followed by microwave heating in citrate buffer (0.1 mol/L, pH 6) allowing to cool on ice (10 minutes). Blocking was performed by incubation with skimmed milk 10% in PBS (30 minutes), followed by Protein Block Kit (Springer; 30 minutes). Sections were then incubated overnight with anti-P-gp (mouse monoclonal; Santa Cruz Biotechnology, EUA; 1:500), anti-ABCA1 (mouse monoclonal; Abcam, EUA; 1:100), anti-BCRP (mouse monoclonal; Merck Millipore, GER; 1:200) and anti-ABCG1 (rabbit polyclonal; Thermo Fisher Scientific, EUA; 1:100) antibodies. Visualization of protein was performed using the Springer Kit following the manufacturer's instructions. Sections were stained with haematoxylin. Omission of the primary antibody provided negative controls.

Evaluation of the area and intensity of the immunolabelled yolk sac components (endodermal epithelium, connective tissue, endodermic epithelium and mesothelium) was performed using a semi-quantitative scoring described previously, with modifications.^{16,32} For the immunolabelled area, the scores were as follows: 0) undetectable; 1) 1%-25%; 2) 26%-50%; 3) 51%-75%; and 4) 76%-100%. For intensity immunolabelling, graded scores were as follows: 0) no detectable staining; 1) weak; 2) moderate; 3) strong; and 4) very strong intensity. At least 5 fields were evaluated (20 \times magnification) for each dam. Two operators blinded to the experimental groups performed independent evaluation. An average of the scores for both evaluations was calculated.

TABLE 1 Primers used for qPCR

Gene	Sequence (5'-3')	Encoded Protein	Reference
<i>Abca1</i>	F:GCAGATCAAGCATCCCAACT R:CCAGAGAATGTTTCATTGTCCA	ABCA1	Hirai <i>et al</i> , 2007
<i>Abcb1a</i>	F:CTCTATTGGACAAGTGCTCACTG R:CTCCTCGTGCATTGGCGAA	P-glycoprotein (P-gp)	Hirai <i>et al</i> , 2007
<i>Abcb1b</i>	F:AAGCCAGTATTCTGCCAAGCAT R:CTCCAGACTGCTGTTGCTGATG	P-glycoprotein (P-gp)	Hirai <i>et al</i> , 2007
<i>Abcg1</i>	F:GCTCCATCGTCTGTACCATCC R:ACGCATTGTCCCTTGACTTAGG	ABCG1	^a
<i>Abcg2</i>	F:GCCGTTAGGACGCTCGCAGA R:TAGCAACGAAGACTTGCCCTCCGC	Breast cancer-related protein (BCRP)	Merrell <i>et al</i> , 2014
<i>Snat1</i>	F:GGACGGAGATAAAGGCACTC R:CAGAGGGGATGCTGATCAAGG	SNAT1	Jones <i>et al</i> , 2014
<i>Snat2</i>	F:ACCTTTGGTGATCAAGGCAT R:AGGACCAGATAGTACCGTT	SNAT2	Jones <i>et al</i> , 2014
<i>Snat4</i>	F:TACAGGCAGGAACGCGAAG R:GGTTGAACACTGACATTCCGA	SNAT4	^a
<i>Glut1</i>	F:CCAGCTGGGAATCGTCGT R:CAAGTCTGCATTGCCCATGAT	GLUT1	Feil <i>et al</i> , 2006
<i>Ccl2</i>	F:AGGTCCTGTATGCTTCTG R:ATCTGGACCCATTCTTCTTG	C-C Motif Chemokine Ligand 2 (CCL2)	Zammit <i>et al</i> , 2013
<i>IL-6</i>	F:GAGGATACCACTCCCAACAGACC R:AAGTGCATCATCGTTGTCATACA	Interleukin (IL-6)	Murakami <i>et al</i> , 2013
<i>IL-1β</i>	F:TTGACGGACCCAAAAGATG R:AGAAGGTGCTCATGTCCTCA	Interleukin (IL-1 β)	^a
<i>Mif</i>	F:GCCAGAGGGGTTTCTGTGCG R:GTTCTGCGCCGCTAAAAGTCA	Macrophage inhibitory factor (MIF)	Zhang <i>et al</i> , 2014
<i>Cxcl1</i>	F:ACCCGCTCGCTTCTCTGT R:AAGGGAGCTTCAGGGTCAAG	C-X-C Motif Chemokine Ligand 1 (CXCL1)	Murakami <i>et al</i> , 2013
<i>Ywhaz</i>	F:GAAAAGTTCTTGATCCCAATGC R:TGTGACTGGTCCACAATTCCTT	YWHAZ	^a
<i>Gapdh</i>	F:TGTGTCCGTCGTGGATCTGA R:TTGCTGTTGAAGTCGCAGGAG	GAPDH	Gong <i>et al</i> , 2014
<i>Ppib</i>	F:GAGACTTACCAGGGG R:CTGTCTGTCTGGTCTCTCC	PIPB	^a

^aGene-specific primers were designed with primer-BLAST (<http://www.ncbi.nlm.gov/tools/primer-blast>).

2.5 | Statistical method

Values are expressed as mean \pm standard error of the mean (SEM) and were analysed using PRISM program (GraphPad Software Inc, CA, USA). Statistical assessment of volumetric dimensions, qPCR and immunohistochemistry data was undertaken in the yolk sac of fetuses exhibiting the closest placental weight to the mean weight of all placentae from each litter. Thus, "n" represents the number of litters.^{9,33,34} After confirming the non-parametric distribution of the data and exclusion of outliers (Grubbs' test), differences between PBA-infected and control groups were assessed by non-parametric Mann-Whitney test, when comparing two variables, and by Kruskal-Wallis test, followed by Dunn's post-test, when comparing more than two variables. Statistical significance was considered when $P < 0.05$.

3 | RESULTS

3.1 | Malaria does not affect visceral yolk sac histomorphological parameters

The wall of the visceral yolk sac in both PBA-infected and control animals exhibited its three typical layers: an outer (uterine-facing) endodermic epithelium, a blood vessel-enriched mesodermal mid-layer and an inner (amnion facing) mesothelial layer. There were no visible differences in gross morphology of these layers between infected and control groups (Figure 1A,B). Additionally, MiP did not affect the volumes of the histological components of the yolk sac, comparing PBA-infected and control groups (Figure 1A). Of note, constitutive endodermic epithelium comprised approximately 66% of the total

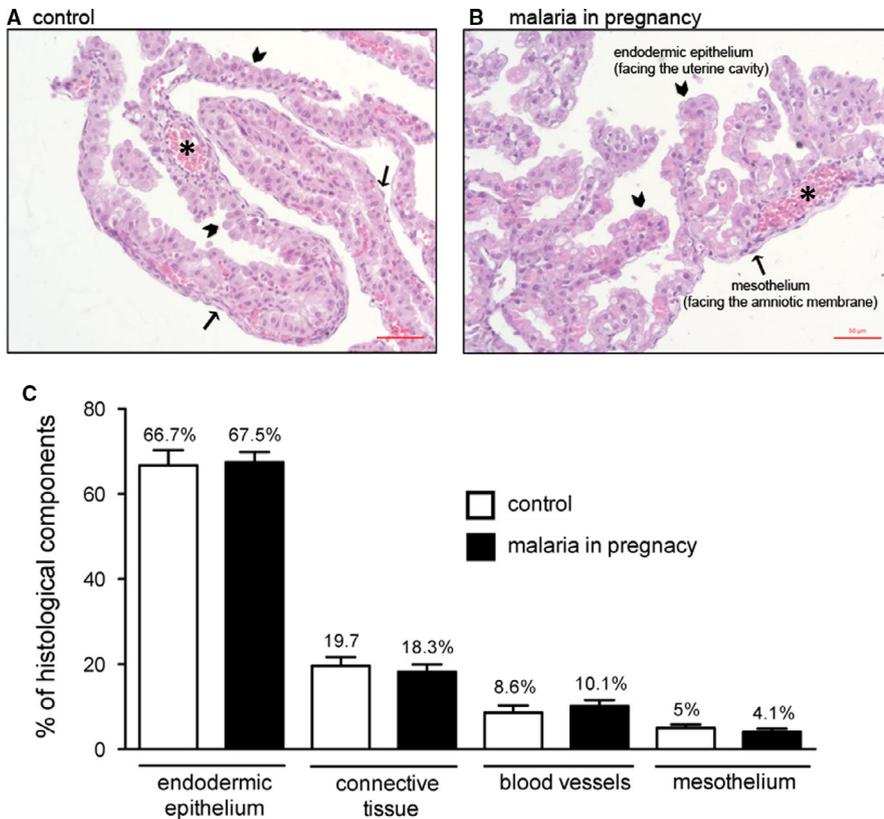

FIGURE 1 Malaria in pregnancy (MiP) does not affect visceral yolk sac morphology and morphometry. A-B, yolk sac photomicrographs (HE) of (A) control and (B) *Plasmodium berghei* ANKA (PBA)-infected dams. C, Volumetric proportion of the yolk sac histological components from control and PBA-infected dams at GD18.5. Arrowheads = endodermic epithelium; thin arrows = mesothelium; * = mesodermic blood vessels. Statistical differences were tested by Kruskal-Wallis test, followed by Dun's post-test. Data are presented as mean \pm SEM ($n = 6$ /group). Magnification bars represent 50 μ m. 1% of structures found were classified as artefacts

yolk sac cell number, whereas the constitutive mesothelium formed approximately 5% of the total number of yolk sac cells (Figure 1C).

3.2 | Malaria modifies expression of ABC efflux transporters and pro-inflammatory factors in the yolk sac

mRNA of all ABC transporters evaluated (*Abca1*, *Abcb1a*, *Abcb1b*, *Abcg1* and *Abcg2*) was detected in the mouse visceral yolk sac at term (GD18.5)

in both control and PBA-infected experimental groups. *Abcb1a* mRNA was up-regulated, whereas *Abcg1* was down-regulated in the yolk sac of infected animals, compared to controls ($P < 0.05$; Figure 2). No changes in *Abca1*, *Abcb1b* and *Abcg2* were observed. Analysis of other active transmembrane (intake) transporters in the yolk sac revealed that *Snat1* and *Snat2* mRNA levels were unaffected by MiP; *Snat4* and *Glut1* transcripts were undetectable in both experimental groups. At the level of the pro-inflammatory genes, we detected increased levels of the macrophage migration inhibitory factor (the *Mif* chemokine) mRNA, while interleukin (*Il*)-1 β and C-C Motif chemokine ligand 2 (*Ccl2*)

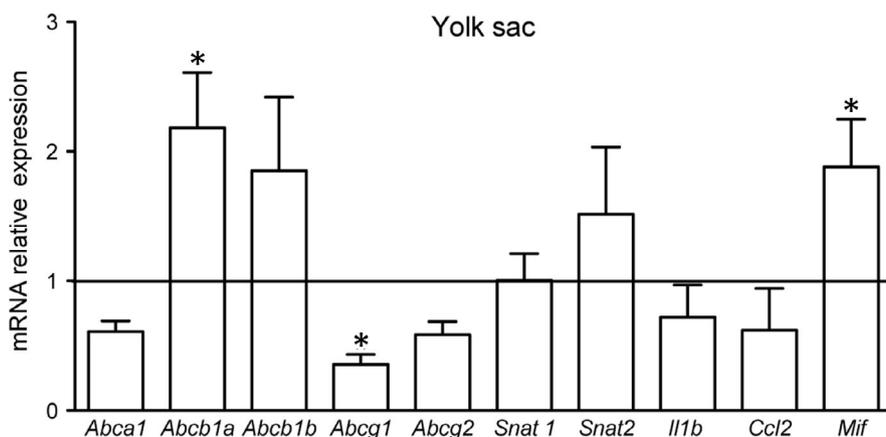

FIGURE 2 Malaria in pregnancy (MiP) modifies the yolk sac gene expression of specific ABC efflux transporters and pro-inflammatory factors. Relative mRNA expression of selected ABC (*Abca1*, *Abcb1a*, *Abcb1b*, *Abcg1* and *Abcg2*) and nutrient (*Snat1* and *Snat2*) transporters, as well as selected cytokines and chemokines (*Il*-1 β , *Ccl2* and *Mif*) in the yolk sac from *Plasmodium berghei* ANKA-infected dams at GD18.5. Transcripts of *Il*-6, *Cxcl1*, *Glut1* and *Snat4* were under detectable limits. Statistical differences were tested by Mann-Whitney test. * $P < 0.05$. Data are presented as mean \pm SEM ($n = 6$ /group)

FIGURE 3 P-glycoprotein (P-gp) is localized in distinct cellular barriers of the murine yolk sac and is up-regulated by malaria in pregnancy (MiP). A-E, Representative immunohistochemistry (IHC) images from murine yolk sac sections of control (A) and (B) *Plasmodium berghei* ANKA-infected dams at GD18.5. C-D: yolk sac (C) and placental (D) negative controls. E, Placental positive control showing P-gp immunoreactivity in labyrinthine and junctional zone cells. F-G: Semi-quantitative evaluation of the area (F) and intensity (G) of P-gp immunolabelling. Arrowheads = endodermic epithelium; thin arrows = mesothelium; * = mesodermal blood vessels. Statistical differences were tested by Mann-Whitney test. * $P < 0.05$. Data are presented as mean \pm SEM ($n = 6$ /group). Magnification bars represent 100 μ m



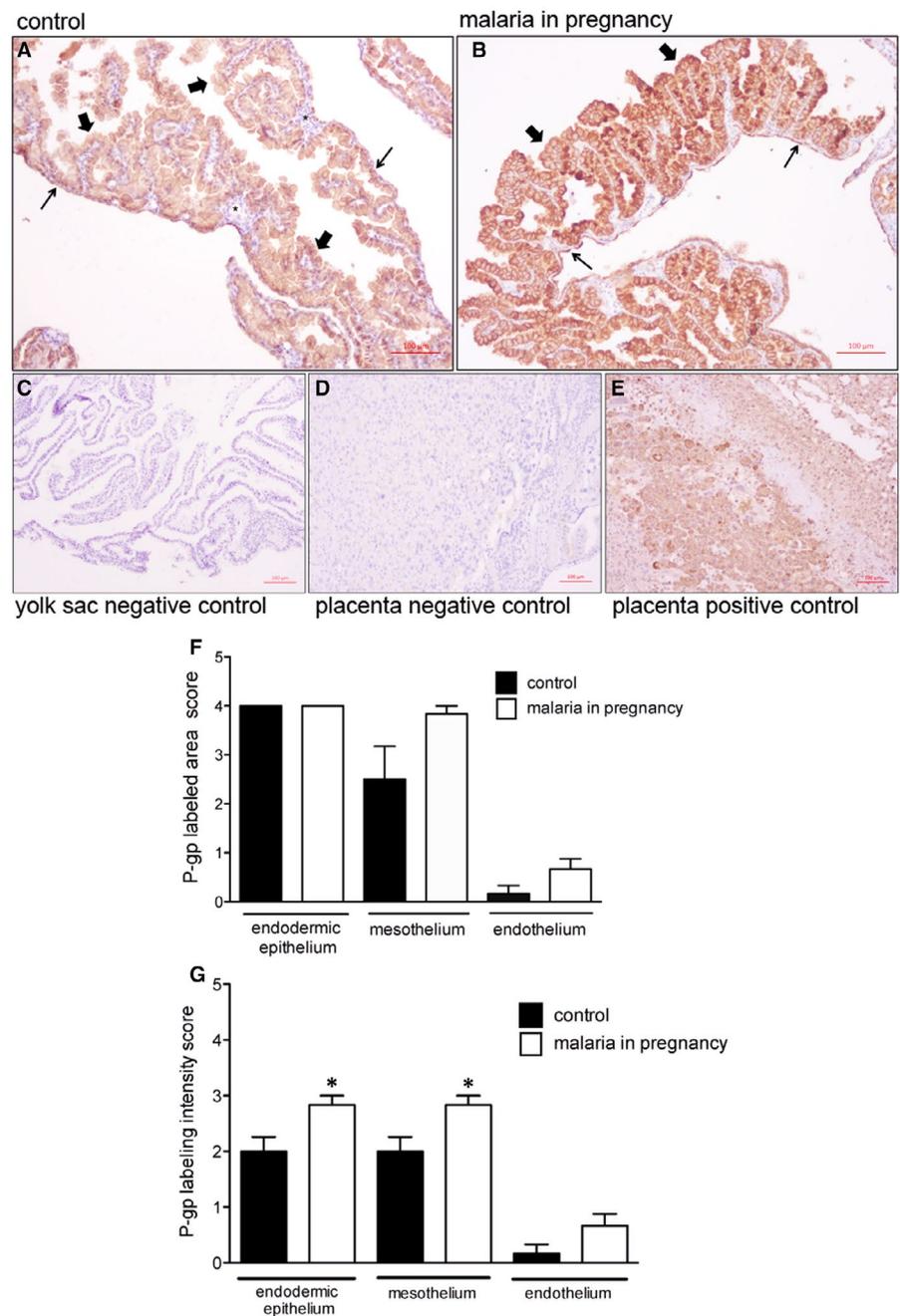

mRNA remained unchanged. Transcripts of *Il-6* and chemokine (C-X-C motif) ligand 1 (*Cxcl1*, a human *Il-8* analog) were not detectable in the yolk sac (Figure 2).

3.3 | Malaria in pregnancy modifies P-gp and Abca1 protein in the yolk sac

We next evaluated the effects of PBA infection on protein localization and expression (semi-quantitative) of the ABC transporter that exhibited altered gene expression following infection. P-gp was enriched in the apical membrane and cytoplasm of the outer endodermic epithelium and inner mesothelial cells. The endothelium of blood vessels,

localized in the mesodermal mid-layer, exhibited faint or no P-gp labelling, whereas the mesodermal layer connective tissue was completely negative for P-gp (Figure 3A,B). In PBA-infected pregnancies, distribution of yolk sac P-gp was similar to controls; however, semi-quantitative analysis revealed increased P-gp protein in the plasma membranes of the endodermic epithelium and mesothelium ($P < 0.05$), with no changes in the total area of P-gp immunolabelling (Figure 3F,G).

ABCG1 protein was detected in both the endodermic epithelium and the endothelium of mesodermal vessels of the yolk sac, with lower levels of ABCG1 detected in the mesothelium. No ABCG1 was detected in the mesodermal layer connective tissue (Figure 4A,B). There were no differences in ABCG1 immunostaining area and intensity between PBA-infected and control pregnancies (Figure 4F,G).

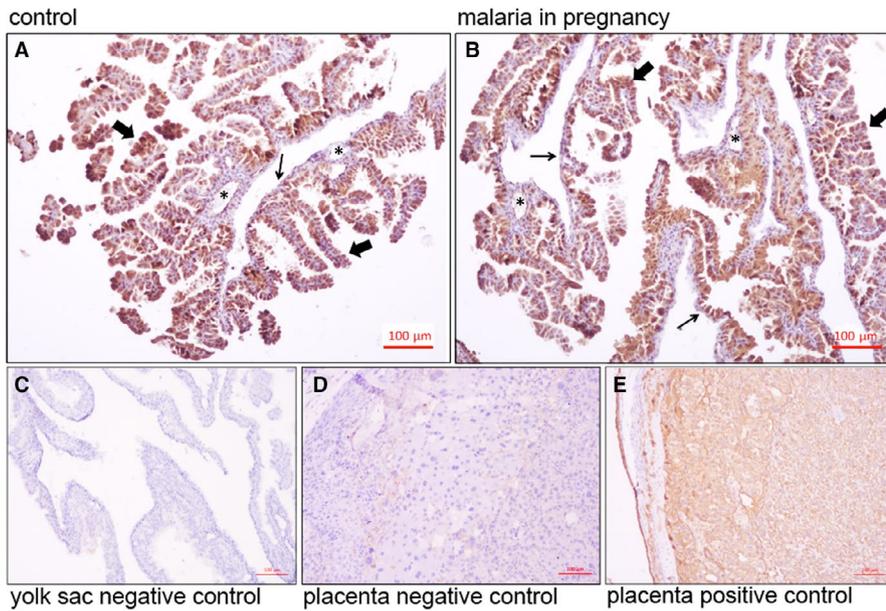

FIGURE 4 ABCG1 immunolocalization in the murine yolk sac. A-E, Representative immunohistochemistry (IHC) images from murine yolk sac sections of control (A) and (B) *Plasmodium berghei* ANKA-infected dams at GD18.5. C-D: yolk sac (C) and placental (D) negative controls. (E) Placental positive control showing ABCG1 immunoreactivity in labyrinthine and junctional zone cells. F-G: Semi-quantitative evaluation of the area (F) and intensity (G) of ABCG1 immunolabelling. Arrowheads = endodermic epithelium; thin arrows = mesothelium; * = mesodermal blood vessels. Statistical differences were tested by Mann-Whitney test. Data are presented as mean \pm SEM (n = 6/group). Magnification bars represent 100 μ m

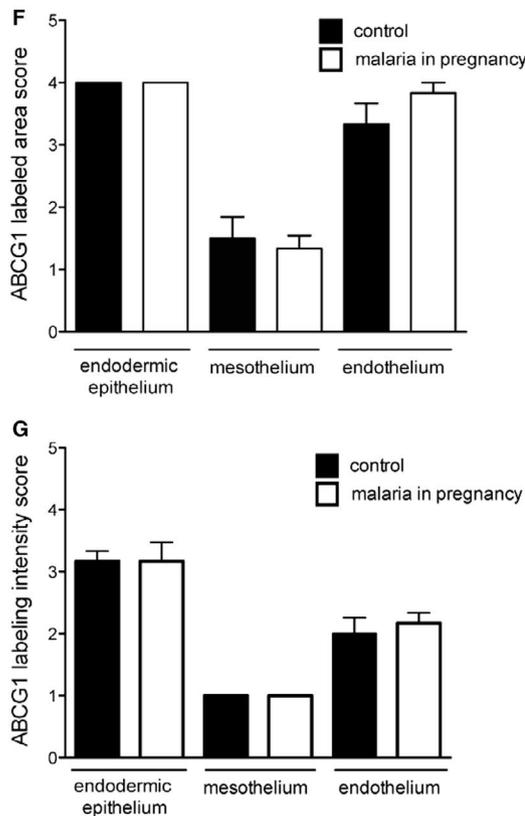

A disconnect between mRNA and protein expression patterns for some ABC transporters has been previously reported in the placenta.^{16,35} As such, we conducted immunohistochemical analysis of ABCA1 lipid and BCRP drug transporters in the mouse yolk sac. ABCA1 was primarily localized to the endodermic epithelium, with heterogeneous intensity. In addition, the cytoplasm of some epithelial cells was positive for ABCA1. The mesothelium and the endothelium of mesodermal vessels were also stained, but with less intensity compared to the endodermic epithelium (Figure 5A,B). No ABCA1 staining was observed in the connective tissue. Semi-quantitative

analysis showed that both area and intensity of ABCA1 staining were increased in the endothelium of the mesodermal blood vessels ($P < 0.05$) in MiP, with no changes in the endodermic epithelium or in the mesothelium (Figure 5F,G).

BCRP staining was localized to the endodermic epithelium and in the endothelium of mesodermal vessels, with lower levels in the mesothelium regions of the yolk sac. Semi-quantitative analysis revealed no effect of MiP on BCRP in any regions of the yolk sac (Figure 6A,B). As predicted, mouse placenta-positive controls exhibited intense ABCA1, ABCG1, BCRP and P-gp staining in

FIGURE 5 ABCA1 staining is increased in the endothelium of the mesodermal blood vessels in malaria-infected dams. A-E, Representative immunohistochemistry (IHC) images from murine yolk sac sections of control (A) and (B) *Plasmodium berghei* ANKA-infected dams at GD18.5. C-D: yolk sac (C) and placental (D) negative controls. (E) Placental positive control showing ABCA1 immunoreactivity in labyrinthine and junctional zone cells. F-G: Semi-quantitative evaluation of the area (F) and intensity (G) of ABCA1 immunolabelling. Arrowheads = endodermic epithelium; thin arrows = mesothelium; * = mesodermal blood vessels. Statistical differences were tested by Mann-Whitney test. * $P < 0.05$. Data are presented as mean \pm SEM ($n = 6$ /group). Magnification bars represent 100 μm



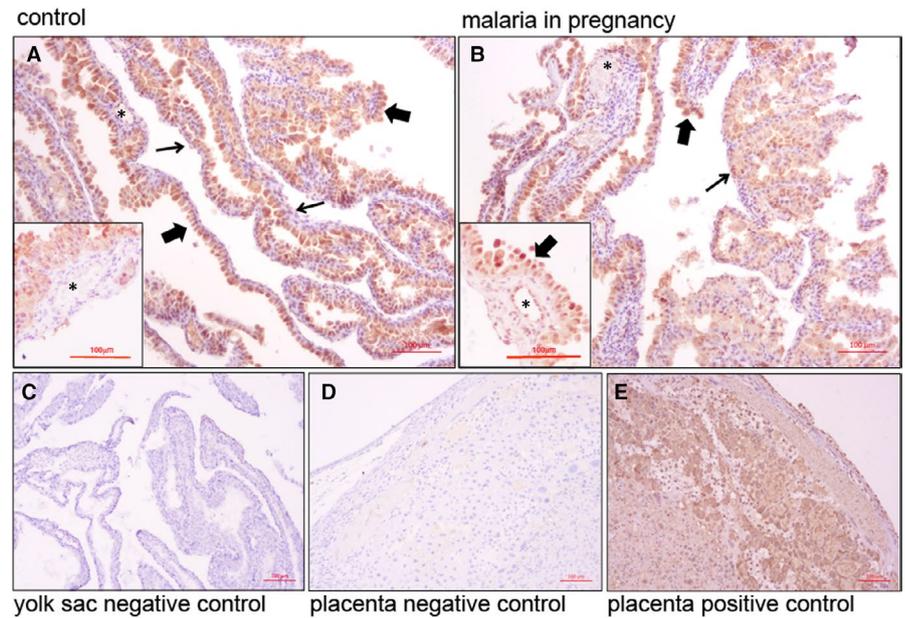

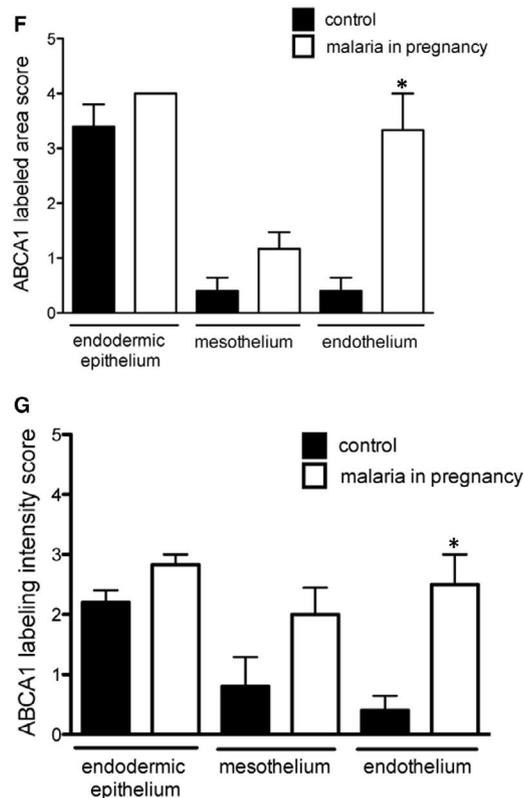

labyrinthine and in junctional zone cells (Figures 3-6E), whereas negative controls showed minimal signal (Figures 3-6C,D).

4 | DISCUSSION

Our study provides new insights into how the yolk sac exerts embryo and foetal protection. We have also demonstrated how MiP impacts the expression of transporters that modulate yolk sac permeability to drugs, environmental toxins and nutrients. Using a mouse model

of malaria-induced IUGR and PTL, we detected increased expression of P-gp/*Abcb1a* and *Mif* chemokine in the yolk sac, and endothelial ABCA1 staining in blood vessels. In contrast, we demonstrated a decrease in yolk sac *Abcg1* mRNA levels in MiP.

Previously, we have demonstrated that MiP impairs the placental expression of ABCA1/*Abca1*, P-gp/*Abcb1b* and BCRP/*Abcg2*, which were accompanied by increased placental levels of *Cxcl1* and *Ccl2* mRNA and up-regulation of maternal *Il1- β* , *Il-6*, *Cxcl1* and *Ccl2*.⁹ In the previous study, we provided evidence that MiP has the potential to increase foetal exposure to drugs and environmental toxins,

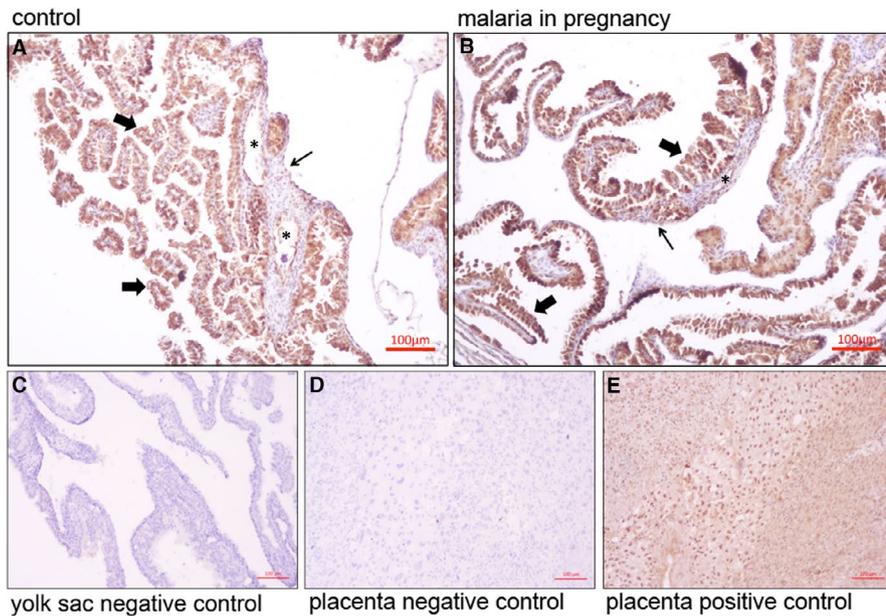

FIGURE 6 BCRP immunolocalization in the murine yolk sac. A-E, Representative immunohistochemistry (IHC) images from murine yolk sac sections of control (A) and (B) *Plasmodium berghei* ANKA-infected dams at GD18.5. C-D: yolk sac (C) and placental (D) negative controls. (E) Placental positive control showing BCRP immunoreactivity in labyrinthine and junctional zone cells. F-G: Semi-quantitative evaluation of the area (F) and intensity (G) of BCRP immunolabelling. Arrowheads = endodermic epithelium; thin arrows = mesothelium; * = mesodermal blood vessels. Statistical differences were tested by Mann-Whitney test. Data are presented as mean \pm SEM (n = 6/group). Magnification bars represent 100 μ m



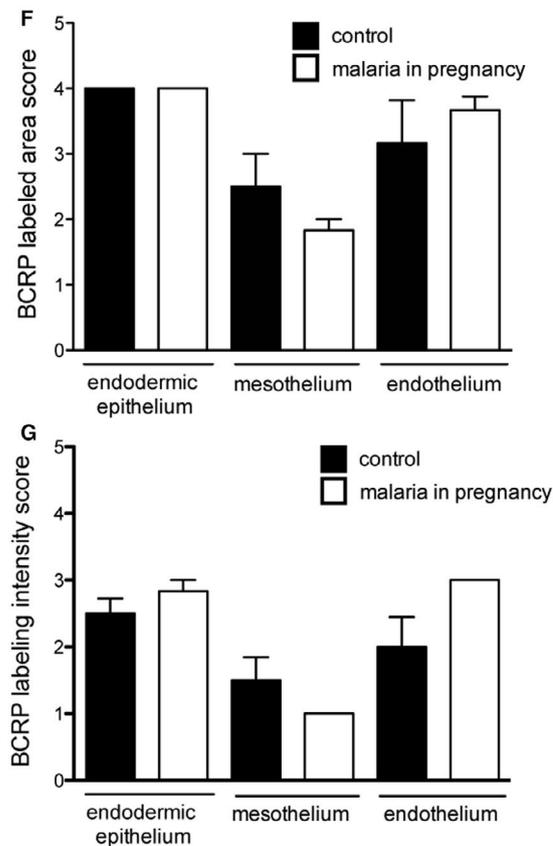

via down-regulation of major placental drug and nutrient ABC efflux transporters.⁹ Moreover, other studies have demonstrated the sensitivity of placental P-gp and BCRP to infection. C57BL/6 mice exposed to sublethal (foetal) LPS in mid-pregnancy, exhibited impaired placental P-gp activity,¹⁸ while polyinosinic:polycytidylic acid (Poly:I:C, a viral mimic) had no effect on placental P-gp activity.³⁶ Human first-trimester placentae exposed to lipopolysaccharide (LPS, a bacterial antigen) exhibited decreased P-gp/ABCB1 and BCRP/ABCG2 levels.³⁷ In contrast, human chorioamnionitis in 2nd trimester, often

resulting from polymicrobial infection,³⁸ resulted in decreased P-gp levels but elevated BCRP expression.¹⁶ Further, extravillous trophoblast (HTR8/SVneo)-like cells treated with LPS and single-stranded RNA (ssRNA, another viral mimic) showed a profound down-regulation of BCRP/ABCG2.¹⁴ Together, these studies demonstrate that the nature of the infective stimuli determines the type of the drug efflux transporter response in different trophoblast lineages.

Notably, in the present study, we did not observe substantial up-regulation of pro-inflammatory factors in the yolk sac following

MiP. Out of the five pro-inflammatory genes investigated, *Mif* chemokine was up-regulated, *Il-1 β* and *Ccl2* were unchanged and *Il-6* and *Cxcl1* were not detectable. In this context, the MIF chemokine is present at high levels in the amniotic fluid of women in PTL with infection and its expression is increased in chorioamniotic membranes during infection.³⁹

The pattern of the pro-inflammatory response observed in the yolk sac is in contrast with our previous report showing placental up-regulation of *Cxcl1* and *Ccl2*, induced by MiP.⁹ Together, these results suggest that the yolk sac mounts a blunted pro-inflammatory response to systemic malarial infection when compared to the placenta. The placenta would appear to be efficient in buffering the transfer of malarial antigens and related pro-inflammatory cytokines/chemokines to the yolk sac and to the embryo/foetus. This may explain, at least in part, the different ABC transporter response pattern in the yolk sac, compared to the placenta.

In rodents, P-gp is encoded by two different gene isoforms, *Abcb1a* and *Abcb1b*. Yolk sac *Abcb1a* was the gene isoform up-regulated by MiP and was associated with increased P-gp immunostaining in both the uterine-facing membrane of endodermic cells and in the inner, amnion side-facing, mesothelial cells. While MiP did not alter the morphology of the yolk sac wall, the changes in P-gp and ABCA1 likely alter the barrier function of the yolk sac. However, our morphometric analysis detected a higher number of constitutive outer endodermic cells ($\approx 66\%$) in comparison with inner mesothelial cells ($\approx 5\%$), in the control and MiP groups. This higher number of constitutive endodermic cells in the yolk sac, in concert with increased cell membrane P-gp, suggests that MiP leads to a greater net outflow of P-gp substrates from the foetal side, towards the uterine cavity (endoderm-mediated), rather than into the foetal side (mesothelium-mediated), likely favouring foetal protection.

Apart from drugs and environmental toxins, P-gp also transports pro-inflammatory compounds, *Il-2*, *INF- γ* , *TNF- α* and *CCL2*. As such, it can play an important role in the regulation of local inflammatory response.^{40,41} Up-regulation of yolk sac P-gp in PBA-infected dams indicates this membrane has the potential to act together with other gestational tissues, such as the placenta, to participate in the immunomodulatory response to MiP. It is currently unknown whether this represents a compensatory mechanism to circumvent decreased placental P-gp and BCRP expression induced by MiP, or if this is an inherent response to MiP infection. This clearly requires further investigation.

Despite reduced yolk sac *Abcg1*, no changes in ABCG1 staining were observed. In contrast, increased ABCA1 levels were detected only in yolk sac endothelial cells of PBA-infected pregnancies. ABCA1 and ABCG1 are important cholesterol transporters, located on both the plasma and endosomal cell membranes.⁴² In gestational tissues, apart from being localized in human syncytiotrophoblasts, ABCA1 and ABCG1 are also present in foetal endothelial cells of the placenta, acting in the exchange of cholesterol and phospholipids in the maternal interface.^{12,43} Importantly, ABCA1 can also be localized in intracellular compartments such as the endoplasmic reticulum, functioning as regulator of intracellular signalling, cell differentiation

and hormone metabolism.⁴⁴ Changes in the expression of cholesterol transporters may adversely impact pregnancy outcome. Inhibition of ABCG1 and ABCA1 expression by siRNA transfection increased the sensitivity of human trophoblast cells to cytotoxic 25-hydroxycholesterol and 7-ketocholesterol oxysteroids, resulting from placental oxidative stress. On the other hand, induction of ABCA1 and ABCG1 in the trophoblast conferred placental protection against these agents,⁴³ demonstrating an important role of these lipid efflux transporters protecting trophoblast cells against cytotoxic lipid derivatives. Furthermore, disruption of ABCA1 and ABCG1 may be harmful to the establishment of pregnancy and placentation, since they regulate hormone synthesis and nutrient transport in the placenta.⁴⁵ Increased vascular ABCA1 may be the result of the yolk sac attempting to maintain normal cholesterol homeostasis in the foetal compartment, given that cholesterol is an essential element for the development and survival of the central nervous and other foetal organ systems.^{16,46}

In addition, we did not identify changes in gene expression of neutral amino acid transporters (*Snat1* and *Snat2*) or of *Snat4* and *Glut1* glucose transporters in the yolk sac in MiP. Such data suggest that gene expression of neutral amino acid and glucose transporters, at least in term pregnancies, is less impacted by malarial infection.

In conclusion, we have shown, for the first time, that yolk sac efflux transport potential may be disrupted by MiP. The presence of ABC transporters in the yolk sac wall and their selective alterations induced by MiP suggest that this foetal membrane acts as an important protective gestational barrier under normal conditions as well as in malaria disease. Changes in the expression pattern of yolk sac ABCA1 and P-gp may alter the biodistribution of toxic substances, xenobiotics, nutrients and immunological factors within the foetal compartment and therefore participate in the pathogenesis of malaria-induced IUGR and PTL. In addition, based on our data, it is possible to hypothesize that MiP, along with other infective processes, has the potential to disrupt the human yolk sac protective barrier and thus impact early pregnancy outcome. This highlights the importance of investigating the human yolk sac response to infection.

ACKNOWLEDGEMENTS

We thank Carlos Henrique da Silva for technical assistance and Drs. Cristina Fonseca Guatimosim and Patricia Massara Martinelli for assistance in imaging analysis and acquisition.

CONFLICT OF INTERESTS

The authors confirm that there are no conflicts of interest.

AUTHOR CONTRIBUTION

Lilian M Martinelli: Data curation (lead); Formal analysis (lead); Investigation (lead); Methodology (lead); Validation (lead); Visualization (lead); Writing-original draft (equal). **Klaus N Fontes:** Investigation (supporting); Methodology (supporting). **Mila W Reginatto:** Formal analysis (supporting); Investigation (supporting); Methodology (supporting); Writing-review & editing (supporting). **Cherley B.V Andrade:** Data curation (supporting); Investigation

(supporting); Methodology (supporting); Writing-review & editing (supporting). **Victoria RS Monteiro:** Investigation (supporting); Methodology (supporting); Writing-review & editing (supporting). **Hanailly R. Gomes:** Methodology (supporting). **Joao L. Silva-Filho:** Methodology (supporting). **Ana AS Pinheiro:** Conceptualization (supporting); Project administration (supporting); Resources (supporting); Supervision (supporting); Writing-review & editing (supporting). **Annamaria R. Vago:** Methodology (supporting); Resources (supporting); Supervision (supporting). **Fernanda RCL Almeida:** Methodology (supporting); Resources (supporting); Supervision (supporting); Writing-review & editing (supporting). **Flavia F. Bloise:** Data curation (supporting); Formal analysis (supporting); Methodology (supporting); Resources (supporting); Supervision (supporting); Validation (supporting); Writing-review & editing (supporting). **Stephen G Matthews:** Conceptualization (supporting); Funding acquisition (supporting); Project administration (supporting); Resources (supporting); Writing-review & editing (supporting). **Tania Maria Ortiga-Carvalho:** Conceptualization (supporting); Funding acquisition (lead); Investigation (supporting); Project administration (lead); Resources (supporting); Writing-review & editing (supporting). **Enrrico Bloise:** Conceptualization (lead); Data curation (equal); Funding acquisition (lead); Investigation (lead); Methodology (supporting); Project administration (lead); Resources (lead); Supervision (lead); Validation (lead); Writing-original draft (lead).

DATA AVAILABILITY STATEMENT

The data that support the findings of this study are available from the corresponding author upon reasonable request.

ORCID

Tania M. Ortiga-Carvalho   <https://orcid.org/0000-0002-0225-1132>

Enrrico Bloise   <https://orcid.org/0000-0003-0275-8686>

REFERENCES

- Desai M, ter Kuile FO, Nosten F, et al. Epidemiology and burden of malaria in pregnancy. *Lancet Infect Dis.* 2007;7:93-104.
- Sharma L, Shukla G. Placental Malaria: a new insight into the Pathophysiology. *Front Med.* 2017;4:117.
- Harrington WE, Kakuru A, Jagannathan P. Malaria in pregnancy shapes the development of fetal and infant immunity. *Parasite Immunol.* 2019;41:e12573.
- Ayres Pereira M, Mandel Clausen T, Pehrson C, et al. Placental sequestration of plasmodium falciparum malaria parasites is mediated by the interaction between VAR2CSA and chondroitin Sulfate A on Syndecan-1. *PLoS Pathog.* 2016;12:e1005831.
- Rogerson SJ, Hviid L, Duffy PE, et al. Malaria in pregnancy: pathogenesis and immunity. *Lancet Infect Dis.* 2007;7:105-117.
- Boeuf P, Aitken EH, Chandrasiri U, et al. Plasmodium falciparum malaria elicits inflammatory responses that dysregulate placental amino acid transport. *PLoS Pathog.* 2013;2:e1003153.
- Umbers AJ, Aitken EH, Rogerson SJ. Malaria in pregnancy: small babies, big problem. *Trends Parasitol.* 2011;27:168-175.
- Najjar N, McColl ER, Weckman A, et al. Dysregulation of solute carrier transporters in malaria-infected pregnant mice. *Parasite Immunol.* 2019;41:e12614.
- Fontes KN, Reginatto MW, Silva NL, et al. Dysregulation of placental ABC transporters in a murine model of malaria-induced preterm labor. *Sci Rep.* 2019;9:11488.
- Chandrasiri UP, Chua CLL, Umbers AJ, et al. Insight into the pathogenesis of fetal growth restriction in placental malaria: decreased Placental Glucose Transporter Isoform 1 expression. *J Infect Dis.* 2013;209:1663-1667.
- Cressman AM, McDonald CR, Silver K, et al. Malaria infection alters the expression of hepatobiliary and placental drug transporters in pregnant mice. *Drug Metab Dispos.* 2014;42:603-610.
- Bloise E, Ortiga-Carvalho TM, Reis FM, et al. ATP-binding cassette transporters in reproduction: a new frontier. *Hum Reprod Update.* 2015;22:164-181.
- Dunk CE, Pappas JJ, Lye P, et al. P-Glycoprotein (P-gp)/ABCB1 plays a functional role in extravillous trophoblast (EVT) invasion and is decreased in the pre-eclamptic placenta. *J Cell Mol Med.* 2018;22:5378-5393.
- Lye P, Bloise E, Nadeem L, et al. Breast Cancer Resistance Protein (BCRP/ABCG2) inhibits extra villous trophoblast migration: the impact of bacterial and viral infection. *Cells.* 2019;8:1150.
- Evseenko DA, Murthi P, Paxton JW, et al. The ABC transporter BCRP/ABCG2 is a placental survival factor, and its expression is reduced in idiopathic human fetal growth restriction. *FASEB J.* 2007;21:3592-3605.
- do Imperio G, Bloise E, Javam M, et al. Chorioamnionitis induces a specific signature of placental ABC transporters associated with an increase of miR-331-5p in the human preterm placenta. *Cell Physiol Biochem.* 2018;45:591-604.
- Mason CW, Buhimschi IA, Buhimschi CS, et al. ATP-binding cassette transporter expression in human placenta as a function of pregnancy condition. *Drug Metab Dispos.* 2011;39:1000-1007.
- Bloise E, Bhuiyan M, Audette MC, et al. Prenatal endotoxemia and placental drug transport in the mouse: placental size-specific effects. *PLoS One.* 2013;8:e65728.
- Imperio GE, Javam M, Lye P, et al. Gestational age-dependent gene expression profiling of ATP-binding cassette transporters in the healthy human placenta. *J Cell Mol Med.* 2019;23:610-618.
- Choudhuri S, Klaassen CD. Structure, function, expression, genomic organization, and single nucleotide polymorphisms of human ABCB1 (MDR1), ABCG2 (MRP), and ABCG2 (BCRP) efflux transporters. *Int J Toxicol.* 2006;25:231-259.
- Tarling EJ, Vallim TQA, Edwards PA. Role of ABC transporters in lipid transport and human disease. *Trends Endocrinol Metab.* 2013;24:342-350.
- McGrath KE, Palis J. Hematopoiesis in the yolk sac: more than meets the eye. *Exp Hematol.* 2005;33:1021-1028.
- Mamsen LS, Br�ochner CB, Byskov AG, M�øllgard K. The migration and loss of human primordial germ stem cells from the hind gut epithelium towards the gonadal ridge. *Int J Dev Biol.* 2012;56:771-778.
- Cindrova-Davies T, Jauniaux E, Elliot MG, et al. RNA-seq reveals conservation of function among the yolk sacs of human, mouse, and chicken. *Proc Natl Acad Sci USA.* 2017;114:E4753-E4761.
- Pereda J, Motta PM. New advances in human embryology: morpho-functional relationship between the embryo and the yolk sac. *Med Electron Microsc.* 1999;32:67-78.
- Zohn IE, Sarkar AA. The visceral yolk sac endoderm provides for absorption of nutrients to the embryo during neurulation. *Birth Defects Res A Clin Mol Teratol.* 2010;88:593-600.
- Jollie WP. Development, morphology, and function of the yolk-sac placenta of laboratory rodents. *Teratology.* 1990;41:361-381.
- Carter AM, Enders AC. Placentation in mammals: definitive placenta, yolk sac and paraplacenta. *Theriogenology.* 2016;86:278-287.
- Kalabis GM, Petropoulos S, Gibb W, Matthews SG. Breast Cancer Resistance Protein (Bcrp1/Abcg2) in mouse placenta and

- yolk sac: ontogeny and its regulation by progesterone. *Placenta*. 2007;28:1073-1081.
30. Mayhew TM. Allometric studies on growth and development of the human placenta: growth of tissue compartments and diffusive conductances in relation to placental volume and fetal mass. *J Anat*. 2006;208:785-794.
 31. Livak KJ, Schmittgen TD. Analysis of relative gene expression data using real-time quantitative PCR and the 2(-Delta Delta C(T)) Method. *Methods*. 2001;25:402-408.
 32. Bloise E, Couto HL, Massai L, et al. Differential expression of folistatin and FLRG in human breast proliferative disorders. *BMC Cancer*. 2009;9(9):320.
 33. Bloise E, Lin W, Liu X, et al. Impaired placental nutrient transport in mice generated by in vitro fertilization. *Endocrinology*. 2012;153:3457-3467.
 34. Connor, KL, Kibschull, M, Matysiak-Zablocki, E, et al. (2020). Maternal malnutrition impacts placental morphology and transporter expression: an origin for poor offspring growth. *The Journal of Nutritional Biochemistry*, 78, 108329. <http://dx.doi.org/10.1016/j.jnutbio.2019.108329>.
 35. Lye P, Bloise E, Nadeem L, et al. Glucocorticoids modulate multidrug resistance transporters in the first trimester human placenta. *J Cell Mol Med*. 2018;22:3652-3660.
 36. Bloise E, Petropoulos S, Iqbal M, et al. Acute effects of viral exposure on p-glycoprotein function in the mouse fetal blood-brain barrier. *Cell Physiol Biochem*. 2017;41:1044-1050.
 37. Lye P, Bloise E, Javam M, et al. Impact of bacterial and viral challenge on multidrug resistance in first- and third-trimester human placenta. *Am J Pathol*. 2015;185:1666-1675.
 38. Conti N, Torricelli M, Voltolini C, et al. Term histologic chorioamnionitis: a heterogeneous condition. *Eur J Obstet Gynecol Reprod Biol*. 2015;188:34-38.
 39. Chaiworapongsa T, Romero R, Chaiworapongsa T, et al. Macrophage migration inhibitory factor in patients with preterm parturition and microbial invasion of the amniotic cavity. *J Matern Fetal Neonatal Med*. 2005;18:405-416.
 40. Pawlik A, Gawrońska-Szklarz B, Baśkiewicz-Masiuk M, et al. Involvement of P-glycoprotein in the release of cytokines from peripheral blood mononuclear cells treated with methotrexate and dexamethasone. *J Pharm Pharmacol*. 2005;57:1421-1425.
 41. Kooij G, Backer R, Koning JJ, et al. P-glycoprotein acts as an immunomodulator during neuroinflammation. *PLoS One*. 2009;8(4):e8212.
 42. Neufeld E, O'Brien K, Walts A, et al. Cellular Localization and Trafficking of the Human ABCG1 Transporter. *Biology*. 2014;3:781-800.
 43. Aye ILMH, Waddell BJ, Mark PJ, Keelan JA. Placental ABCA1 and ABCG1 transporters efflux cholesterol and protect trophoblasts from oxysterol induced toxicity. *Biochim Biophys Acta*. 2010;1801:1013-1024.
 44. Nikitina L, Wenger F, Baumann M, et al. Expression and localization pattern of ABCA1 in diverse human placental primary cells and tissues. *Placenta*. 2011;32:420-430.
 45. Chatuphonprasert W, Jarukamjorn K, Ellinger I. Physiology and pathophysiology of steroid biosynthesis, transport and metabolism in the human placenta. *Front Pharmacol*. 2018;12(9):1027.
 46. Plösch T, van Straten EME, Kuipers F. Cholesterol transport by the placenta: placental liver X receptor activity as a modulator of fetal cholesterol metabolism? *Placenta*. 2007;28:604-610.

How to cite this article: Martinelli LM, Fontes KN, Reginatto MW, et al. Malaria in pregnancy regulates P-glycoprotein (P-gp/*Abcb1a*) and ABCA1 efflux transporters in the Mouse Visceral Yolk Sac. *J Cell Mol Med*. 2020;24:10636–10647. <https://doi.org/10.1111/jcmm.15682>