

Fogging IBD Management: An Unusual Case of IBD Flare-up During the COVID-19 Outbreak

Key Words: COVID-19, inflammatory bowel diseases, flare, management

To the Editors,

We have read with interest the article by Occhipinti and Pastorelli, with particular reference to the management of inflammatory bowel diseases (IBD) relapse during the COVID-19 outbreak.¹ Diagnostic challenges may arise in the presence of symptoms that overlap between active IBD and COVID-19, and concerns about the use of immunosuppressive drugs, mainly corticosteroids, which potentially lead to an increased risk for infections.² Lombardy, in northern Italy where our clinic is located, has been severely hit by COVID-19 since February 2020. We hereby report on a representative case of how COVID-19 has redefined priorities and changed our clinical approach to active IBD patients.

In April 2020, a 29-year-old man with a 1-year history of ulcerative colitis (UC) on maintenance with mesalamine was admitted to our clinic with a 2-week history of fever up to 38.5°C, bloody diarrhea, dry cough, and ageusia. Physical examination revealed tachycardia. Blood tests showed neutrophilia and increased C-reactive protein. Two consecutive nasopharyngeal plus one rectal swabs for SARS-CoV-2 tested negative. A contrast-enhanced

chest-abdomen-pelvis CT scan revealed no signs of pneumonia but a widely thickened and hyper-enhancing colonic wall (Fig. 1A). Abdominal imaging and gastrointestinal symptoms were consistent with IBD relapse. However, the persistence of fever, cough, and ageusia made it necessary to definitely rule COVID-19 out. After a multidisciplinary discussion, a bronchoalveolar lavage was performed, which eventually tested negative for SARS-CoV-2. Ileocolonoscopy, performed 2 days later, showed segmental cobblestone appearance and scattered aphthous erosions in the right and left colon (Fig. 1B), as opposed to a relative sparing of the rectum (Fig. 1C). Histological examination was consistent with IBD colitis. A diagnosis of severe flare of IBD-unclassified was made, and corticosteroid therapy was initiated, with the subsequent rapid improvement of both gastrointestinal and respiratory symptoms.

Gastrointestinal manifestations have occurred in about half of COVID-19 patients and may precede respiratory symptoms.³ Therefore, the differential diagnosis between IBD relapse and SARS-CoV-2 infection has possibly proved challenging at the peak of the COVID-19 outbreak. Currently, ruling out COVID-19 has become a priority for both clinical and public health reasons, and the timing of endoscopic examination, as well as treatment decisions, closely depend on the COVID-19 diagnostic results.⁴ Ageusia and anosmia have been reported in about one third of COVID-19 patients,⁵ whereas they have rarely been observed in IBD patients. Ageusia, as reported by our patient, contributed to increase the suspicion of SARS-CoV-2 infection and made the differential diagnosis trickier.

**Alessandro Rimondi, MD,*
Gian Eugenio Tontini, MD,
PhD,*† Stefano Mazza, MD,†
Flavio Caprioli, MD, PhD,*‡,§
Angelo Sangiovanni, MD,‡
Pietro Lampertico,
MD, PhD,*‡ and Maurizio
Vecchi, MD, PhD*‡**

From the *Department of Pathophysiology and Transplantation, Università degli Studi di Milano, Milan, Italy; †Fondazione IRCCS Ca' Granda Ospedale Maggiore Policlinico, Gastroenterology and Endoscopy Unit, Milan, Italy; ‡Fondazione IRCCS Ca' Granda Ospedale Maggiore Policlinico, Division of Gastroenterology and Hepatology, CRC "A. M. and A. Migliavacca" Center for Liver Disease, Milan, Italy

Address correspondence to: Gian Eugenio Tontini, Department of Pathophysiology and Transplantation, Università degli Studi di Milano, Gastroenterology and Endoscopy Unit, Fondazione IRCCS Ca' Granda Ospedale Policlinico, Via Francesco Sforza 35, 20122, Milan, Italy. E-mail: gianeugeniotontini@libero.it.

ACKNOWLEDGMENTS

Marcello Hinxman-Allegri performed the linguistic revision. The patient gave informed consent.

REFERENCES

- Occhipinti V, Pastorelli L. Challenges in the care of IBD patients during the CoViD-19 pandemic: report from a "Red Zone" area in Northern Italy. *Inflamm Bowel Dis.* 2020;26:793–796.
- Rubin DT, Feuerstein JD, Wang AY, et al. AGA clinical practice update on management of inflammatory bowel disease during the COVID-19 pandemic: expert commentary. *Gastroenterology.* 2020.
- Cheung KS, Hung IF, Chan PP, et al. Gastrointestinal manifestations of SARS-CoV-2 infection and virus load in fecal samples from the Hong Kong cohort and systematic review and meta-analysis. *Gastroenterology.* 2020.
- Iacucci M, Cannatelli R, Labarile N, et al. Endoscopy in inflammatory bowel diseases during the COVID-19 pandemic and post-pandemic period. *Lancet Gastroenterol Hepatol.* 2020;5:598–606.
- Giacomelli A, Pezzati L, Conti F, et al. Self-reported olfactory and taste disorders in SARS-CoV-2 patients: a cross-sectional study. *Clin Infect Dis.* 2020.

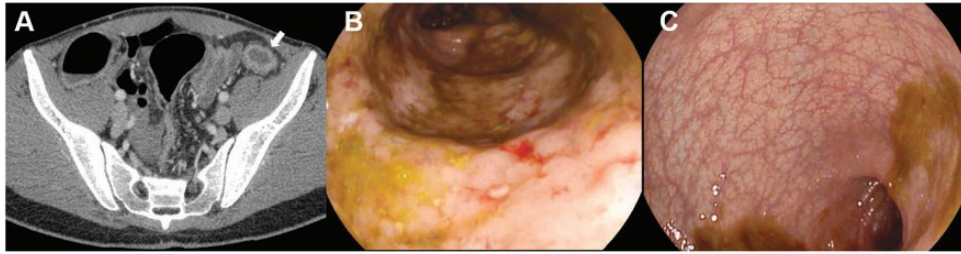

FIGURE 1. A, CT scan image showing a cross-sectioned descending colon (white arrow) with wall thickening and mucosal hyperenhancement. B, Left-colon image showing mucosal oedema, cobblestone appearance, and aphthous erosions. C, Rectum image showing an endoscopically normal appearance of the mucosa.