









Research Article

The Antioxidant and Anti-Inflammatory Effects of *Quercus brantii* Extract on TNBS-Induced Ulcerative Colitis in Rats

Mahvash Alizade Naini ^{1,2}, Shayan Mehrvarzi ³, Asal Zargari-Samadnejadi ³,
Nader Tanideh ⁴, Mohammad Ghorbani⁵, Amirreza Dehghanian ^{6,7},
Maryam Hasanzarrini⁸, Farnaz Banaee ⁹, Omid Koohi-Hosseinabadi^{10,11},
Cambyz Irajie ¹² and Aida Irajii ^{10,13}

¹Gastroenterhepatology Research Center, Shiraz University of Medical Sciences, Shiraz, Iran

²Department of Internal Medicine, Shiraz University of Medical Sciences, Shiraz, Iran

³Student Research Committee, Shiraz University of Medical Sciences, Shiraz, Iran

⁴Stem Cells Technology Research Center, Shiraz University of Medical Sciences, Shiraz, Iran

⁵Health Sciences Research Center, School of Health, Torbat Heydariyeh University of Medical Sciences, Torbat Heydariyeh, Iran

⁶Trauma Research Center, Shiraz University of Medical Sciences, Shiraz, Iran

⁷Molecular Pathology and Cytogenetics Division, Department of Pathology, Shiraz University of Medical Sciences, Shiraz, Iran

⁸Department of Internal Medicine, School of Medicine, Hamedan University of Medical Sciences, Hamedan, Iran

⁹Department of Internal Medicine, School of Medicine, Shiraz University of Medical Sciences, Shiraz, Iran

¹⁰Central Research Laboratory, Shiraz University of Medical Sciences, Shiraz, Iran

¹¹Laparoscopy Research Center, Shiraz University of Medical Sciences, Shiraz, Iran

¹²Department of Medical Biotechnology, School of Advanced Medical Sciences and Technologies,
Shiraz University of Medical Sciences, Shiraz, Iran

¹³Medicinal and Natural Products Chemistry Research Center, Shiraz University of Medical Sciences, Shiraz, Iran

Correspondence should be addressed to Shayan Mehrvarzi; shayanmehrvarz@yahoo.com and Aida Irajii; aida.irajii@gmail.com

Received 5 August 2020; Revised 15 November 2020; Accepted 19 December 2020; Published 7 January 2021

Academic Editor: Qi-Rui Wang

Copyright © 2021 Mahvash Alizade Naini et al. This is an open access article distributed under the Creative Commons Attribution License, which permits unrestricted use, distribution, and reproduction in any medium, provided the original work is properly cited.

Objectives. Ulcerative colitis is a common subtype of persistent inflammatory bowel disease with high morbidity consequences. Despite unknown definite pathogenesis, multiple anti-inflammatory medications are used for its treatment. Traditionally, *Quercus brantii* (QB), mostly available in the Middle East, has been used for gastrointestinal disorders. Other beneficial effects associated with QB include reduction of oxidative stress, inflammations, homeostatic instability, and improvement in clinical conditions. **Materials and Methods.** This experimental study was designed to assess the possible therapeutic effects of QB on UC and compare its effects with those of sulfasalazine. Of the 70 Wistar rats clustered in seven groups, ten received only alcohols and sixty were confirmed to be suffering from trinitrobenzene sulfonic acid- (TNBS-) induced colitis. Four groups received different dosages of QB extract via oral and rectal routes, one received sulfasalazine, and the other remaining two groups received nothing. The effects of QB were evaluated by assessing macroscopic and histologic scoring, measuring inflammatory mediators, and determining oxidative stress markers. **Results.** Comparing to the untreated TNBS-induced control groups, QB-treated groups showed a dose- and route-dependent improvement comparable with sulfasalazine. Treating rats with QB reduced the microscopic and macroscopic damage, decreased TNF- α , IL-6, NO, MPO activity, and MDA content, increased superoxide dismutase (SOD) activity, and reduced body weight loss. **Conclusions.** Our data recommended the anti-inflammatory and antioxidant effects of QB extract in a dose-dependent manner.

1. Introduction

Inflammatory bowel disease (IBD), with two major subtypes, namely, ulcerative colitis (UC) and Crohn's disease (CD), is a chronic condition associated with the inflammation of the alimentary tract and some extraintestinal manifestations [1, 2]. IBD patients are prone to acute and chronic complications, such as bleeding, toxic megacolon, primary sclerosing cholangitis (PSC), and colorectal cancer (CRC). Moreover, IBD has a significant impact on the quality of life with direct or indirect health care costs [3–5]. As a main subgroup of IBD, UC affects the large bowel of the gastrointestinal (GI) tract with a broad spectrum of acute and chronic clinical presentations. Although its exact etiology remains unknown, it has been suggested that genetic susceptibility and the activation of the mucosal immune system in response to bacterial antigens (intestinal IgG⁺ and anti-commensal IgG) can play a role in causing this disease [6].

Epithelial damage, mucosal inflammation, and ulcerations are characterized in UC which are driven by activated cells of the immune system and altered T-cell mediated immunity. Also, the overproduction of circulating monocytes, mucosal macrophages, and gut microbiota has been reported to have a pathogenic effect on UC [7–10]. The activation of the immune system, T-lymphocytes, and T helper cells especially Th2 cells produces large amounts of cytokines and mediators which induce tissue damage and inflammatory responses in patients with UC [11].

Various studies confirmed that cytokines play an important role in the immunopathogenesis of UC. When the balance between proinflammatory and anti-inflammatory cytokines is disrupted, the release of proinflammatory cytokines (TNF, IL-1, IL-6, IL-12, and IL-23, etc.) increases, the tissue will damage, and UC disease progresses. During immunological dysregulation, tumor necrosis factor- α (TNF- α), known as an inflammatory mediator, secreted and promoted apoptosis which in return results in the production of IL-1 and IL-6 [12]. There is strong evidence that IL-6 increases in the serum and the intestinal mucosa of patients triggering and sustaining the intestinal inflammation response [13, 14]. The positive correlation between NO production and increased proinflammatory cytokine levels has been reported [15]. It seems that the high levels of NO as a free radical release in the mucosa cause tissue damage, exacerbate intestinal inflammation, and induce chronic UC.

Sulfasalazine is used to treat UC for more than 60 years. However, it just decreases symptoms such as fever, stomach pain, diarrhea, and rectal bleeding and does not cure this condition [16]. Sulfasalazine is a prodrug of 5-aminosalicylic acid (5-ASA) linked to sulfapyridine via an azo bond. Sulfasalazine is cleaved by azoreductases of intestinal bacterial, thus releasing sulfapyridine and 5-ASA. Active moiety in sulfasalazine is 5-ASA while the sulfapyridine acts as a carrier to prevent absorption of 5-ASA in the small bowel. 5-ASA directly contacts with colonic mucosa to suppress various proinflammatory pathways including both cyclooxygenase- and lipoxygenase-derived products such as prostaglandins and

leukotrienes from arachidonic acid [17, 18]. Also, sulfasalazine may suppress B-cell function and inhibits cytokine release such as TNF- α IL-1, IL-2, IL-6, IL-12, and IgM and IgG production [17]. Current chemical drugs used for the treatment of UC are associated with many side effects. Recent complementary medicines, especially herbal remedies, are used increasingly by patients with inflammatory bowel conditions and have been reported to be effective [19–22]. *Quercus brantii* (QB) also known as Oak, from the Fagaceae family, is widely grown in Zagros mountainous region in the west and southwest of Iran [23, 24]. QB extract is rich in polyphenols, including tannin, gallic, and ellagic acid, which have antioxidant and anti-inflammatory properties [25]. Also, a significant amount of K, Fe, and Zn in fruit and leaves of QB was discovered [26]. Based on the results of the previous studies, the hydroalcoholic extract of QB have anti-inflammatory, antinociceptive, and homeostatic stabilizing effects. Another study showed that the gall of *Quercus brantii* Lindl. can exert antioxidative and anti-inflammatory effects on the biochemical and pathological parameters of colitis [27]. Furthermore, QB ethanolic and methanolic extracts have been shown to have antimicrobial and antioxidant properties [28–30]. Evaluation of *Quercus* in HT-29 cells showed a decrease in the levels of the inflammatory markers COX-2 and IL-8 by modulating the expression of NF- κ B [31]. The other *in vitro* studies confirmed the reduction of inflammatory cytokines and inhibition of lipopolysaccharide-induced production of TNF- α [32].

As far as our literature survey revealed, no studies have been reported so far on the potential application of QB hydroalcoholic extract on UC. Considering the multiple beneficial effects of QB in the literature, this study was aimed to evaluate the effects of QB extract on UC *in vitro* and *in vivo*. The preventive potential and antioxidant capacity of the QB was also evaluated. Moreover, to confirm the potency of treatments, histopathology and macroscopic were assessed.

2. Methods

2.1. Chemicals and Reagents. 2,4,6-trinitrobenzene sulfonic acid (TNBS), carboxymethyl cellulose (CMC), sulfasalazine, and ethanol were purchased from Merck chemical company (Germany). Shiraz University of Medical Sciences (SUMS) supplied the laboratory facilities, including enzyme-linked immunosorbent assay (ELISA) kits for detecting TNF- α , IL-6, and NO. All other chemicals reached analytical grade.

2.2. Ethical Considerations. This experimental study was designed in Shiraz University of Medical Sciences to assess the effects of QB extract in Wistar rats with TNBS-induced ulcerative colitis. All animal experiments were conducted according to the guidelines approved by the SUMS Ethics Committee (No. 91-01-36-4560) and the Animal Research Reporting in Vivo Experiments guidelines (ARRIVE). Plant collection, storage, and hydroalcoholic extract preparation were following international legislation and the guidelines of the Pharmacognosy Department of Shiraz University of

Medical Sciences, Shiraz, Iran. At the end of the experiment, the colon tissues were harvested and deepened in buffered formalin, stored for stereological evaluations. Rats were euthanized with a rapid and humane method using a 30% volume displacement rate of CO₂ increases above 70% in the induction chamber.

2.3. Study Design and Selection of Animals. Seventy male Wistar rats, weighing 200 ± 20 g, were purchased from the Laboratory Animal Center of SUMS. The animals were kept in pathogen-free conditions at a constant temperature of 23 ± 2°C with a relative humidity of 55 ± 5%, on a 12 hrs light/dark cycle, and with a balanced diet and free access to water. The rats were fed adaptively in new surroundings for several days before the beginning of the experiment [33].

2.4. Plant Material and the Preparation of the Extract. QB fruits were purchased from available markets in Fars province, Iran (Herbarium No. 4179), and authenticated by a taxonomist of the Pharmacy School, Shiraz University of Medical Sciences (SUMS). To prepare the extract, the dried fruit barks of the plant were separated and powdered by an electric blender. 100 g of the bark was extracted by percolation with 70% ethanol at room temperature. The process was continued three times, and then, it was filtered and evaporated under reduced pressure to obtain a dry residue [34].

2.5. Gel Preparation. The gel-forming agent was prepared based on the previously reported procedure [35]. Briefly, 5% glycerol was added to 2% sodium carboxymethyl cellulose (NaCMC) and continuously stirred with a mixer. Next, QB extract was dissolved in deionized water and the mixtures were gradually added to the glycerol–NaCMC. Finally, the prepared gel was homogenized for 30 minutes and the prepared gel was collected in an aluminum tube in the refrigerator [36].

2.6. Induction of Colitis. Experimental colitis was induced in rats according to a method suggested in a published article [37]. Shortly, 24 hrs fasted rats were lightly anesthetized with ether; then, a 2-diameter polypropylene catheter was carefully inserted 8 cm through the rectum into the colon. A solution of 2,4,6-trinitrobenzenesulfonic acid (TNBS, 150 mg/kg) was dissolved in 50% (V/V) ethanol to break the intestinal barrier and was slowly injected into the colon while the control group received only 50% ethanol. Animals were hanged in the air vertically for 40 seconds and then returned to their cages [38].

2.7. Experimental Animals and Procedures. Animals were divided into seven equal groups, each of them having ten rats. The groups were classified as follows:

Group 1: Sham control group received normal saline orally

Group 2: Negative control received vehicles (TNBS)

Group 3: They received 200 mg/kg of the QB extract orally

Group 4: They received 400 mg/kg of the QB extract orally

Group 5: They received 200 mg/kg of the gel QB extract rectally

Group 6: They received 400 mg/kg of the gel QB extract rectally

Group 7: They received 500 mg/kg of sulfasalazine orally

All the treatments were administered 12 h after TNBS instillation and continued daily for six consecutive days. The sham control group received normal saline in an equal volume. All treatment regimens were given once a day for six days. During the therapy, body weight, stool appearance, visible stool, and occult bleeding were tested daily [39]. On the last day of the experiment (7th day), blood samples were collected to measure the levels of different inflammatory cytokines. At the end of the experiments, the colon was removed from rats, a 10 cm distal segment of the colon was dissected and flushed with cold saline. The dissections were weighed and cut open to be used for further macroscopic and histological investigation.

2.8. Assessment of Inflammatory Mediators. Measurements of inflammatory mediators, including TNF- α (Diaclone, France, Batch No: 3100–41), IL-6 (ZellBio GmbH, Ulm, Germany, Batch No: ZB-OER11017815), and NO (ZellBio GmbH, Ulm, Germany, Batch No: ZB-A81925) were performed. Blood samples were collected and centrifuged at 4000 RPM for 20 min to obtain the serum for the assessment of cytokines. The assays were carried out according to the manufacturer's instructions with some modifications. The details of the method were reported in our previous study [21].

2.9. Assessment of Colonic Myeloperoxidase (MPO). MPO (KiaZist, Bahar, Hamadan, Iran, Batch No: 0076) activity in the soft tissue of the colon was measured as was described by Krawisz et al. [40]. The samples were weighed, shredded, and homogenized in 10 ml of cold 50 mmole potassium phosphate buffers, pH 6.0, which contained 0.5% hexadecyl trimethyl ammonium bromide (HETAB), and 10 mm ethylenediaminetetraacetic acid (EDTA). Then, the homogenates were sonicated and centrifuged at 2000 RPM for 20 min so that the final supernatant liquid could be used for MPO assay by ELISA kits. The results were expressed as units/mg colonic tissue.

2.10. Assessment of Malondialdehyde (MDA) as Lipid Peroxidation. As described by Ohkawa et al., the MDA (ZellBio GmbH, Ulm, Germany, Batch No: A317725) level (nmol/g wet tissue) is a factor that indicates lipid peroxidation. The increased level of MDA, caused by inflammation, reflects a high thiobarbituric acid (TBA) value [41]. The compound of TBA reaction with lipid peroxidation can be detected by spectrophotometrically (TBARS). Thus, the

increased level of TBARS can be considered as an established indirect measure of the oxidation of polyunsaturated free fatty acids, as the principal end product of tissue inflammation and cell lysis.

2.11. Macroscopic Scoring. To assess macroscopic damage, the removed colons were scored using a 4-point numerical scale ranging from 0 to 4, where 0 indicates no macroscopic changes, 1 indicates only mucosal erythema, 2 indicates mild mucosal edema, slight bleeding, or small erosions, 3 indicates moderate edema, slight bleeding ulcers, or erosions, and 4 indicates severe ulceration, edema, and tissue necrosis [42]. As in previous similar studies, the ratio of wet tissue weight to the length of the colon was calculated to assess the intensity of edema [41, 43].

2.12. Histopathological Study. A blinded expert pathologist of the SUMS evaluated and categorized the tissues based on a 0–4 scale of inflammation, in which inflammatory response was graded (0) when there was no inflammatory cell in lamina propria, (1) when there were only scanty cells in lamina propria, (2) when there were countable inflammatory cells in lamina propria, (3) when there were both marked leukocyte infiltration and increased vascularity and edema, and (4) when there were signs of ulceration, sloughing, and/or transmural infiltration [44].

2.13. Statistical Analysis. Statistical analysis was performed with SPSS statistical software (Version 19.0, Chicago, IL, USA). The results are expressed as mean \pm standard error of the mean (SEM). Kolmogorov-Smirnov test was used for the assessment of normality. Analysis of variance (ANOVA), followed by an appropriate post hoc test (Bonferroni's test), and the Kruskal-Wallis test were used for data analysis. *P* values less than 0.05 were considered statistically significant.

3. Results

3.1. Plant Extract. The percentage yield of crude ethanolic extract of QB was 9.8 g (9.8% yield, w/w concerning the dry plant material). Doses equivalent to 200 and 400 mg of the dried extract per kg body weight were calculated and then suspended in 0.5% CMC solution (as a vehicle) for the experiment.

3.2. The Effects of QB Extract on Body Weight, and Gross Appearance of TNBS-Induced Colitis. As compared to the sham group, after 24 hours, the TNBS-induced rats with acute colitis had hypomotility, gross bleeding, purulent stool, or diarrhea and their body weight decreased significantly. On the second day, sulfasalazine and different doses of QB extracts were administered orally or rectally for six consecutive days. All treated rats, except the rats treated for TNBS-induced colitis, showed improvement in the symptoms mentioned above. The changes which occurred in the bodyweight on the seventh day are reported in Figure 1. No significant difference was observed on body weight between

the 400 mg/kg extract-treated rats and the sulfasalazine-treated group ($P < 0.1163$).

The bodyweight in all treated rats recovered significantly compared with that in the sham group, especially the groups which received 500 mg/kg sulfasalazine and 400 mg/kg of QB extracts. Notably, no significant difference was observed between the 400 mg/kg treated rats and the sulfasalazine-treated group ($P < 0.2041$).

3.3. The Effects of QB on Macroscopic and Histological Changes in the Colon. In the next step, the gross appearance was evaluated in the laboratory. TNBS-induced models revealed severe edema, inflammation, and hyperemia of the colon in comparison with the sham control group, which had no or small inflammation. As shown in Table 1, the six-day administration of QB extracts and sulfasalazine significantly improved the colon macroscopic scores and decreased hyperemia and inflammation of the colon. More pronounced improvement was observed in the group which received 400 mg/kg of the extract rectally; this improvement was comparable with what was observed in the group which received sulfasalazine. It is worth noticing that no cytotoxicity was observed in the treated groups. The histological features of TNBS-induced models included edema, loss of goblet cells, loss of mucosal architecture and epithelium, ulceration of mucous, acute inflammatory cell infiltration, and thickening of colon lamina propria (Table 1). Treating rats with sulfasalazine (500 mg/kg) and different doses of QB extracts (200 and 400 mg/kg) could meaningfully limit the extent and attenuate the severity of the histological effects of TNBS-induced cellular damage. These treatments, i.e., sulfasalazine (500 mg/kg) and different doses of QB extracts (200 and 400 mg/kg), also improved the crypt architecture and edema of the colon. These changes were more prominent in rats that received sulfasalazine and 400 mg/kg of the QB extract rectally than in other rats. The histological changes which occurred after the induction of TNBS colitis and the effects of the treatments are shown in Figure 2.

3.4. The Effects of TNBS Induction and Treatments (QB Extracts and Sulfasalazine) on Cytokines Secretion. Untreated TNBS-induced control rats had higher serum levels of TNF- α in comparison with the rats in the sham control group (75 ± 6.03 vs. 44 ± 5.66 pg/ml, respectively, $P < 0.0001$). After six days of treatment, the level of TNF- α improved in the sulfasalazine ($P < 0.0003$) and QB-extract-treated groups (Figure 3(a)). As displayed in Figure 3(b), the same patterns of increase and decrease were observed for serum IL-6 levels (an increase of 41 ± 2.21 vs. a decrement of 21 ± 2.75 pg/ml, $P < 0.0001$). Serum NO concentration was notably higher in the TNBS-induced control group compared with that of the sham (24 ± 2.17 vs. 6 ± 1.59 μ m, respectively, $P < 0.0001$) while groups treated with QB extracts and sulfasalazine had lower serum NO concentration compared to the nontreated TNBS-induced group (Figure 3(c)), suggesting that QB extract could inhibit the release of this inflammatory cytokine. Interestingly, no significant difference was observed between the 400 mg/kg

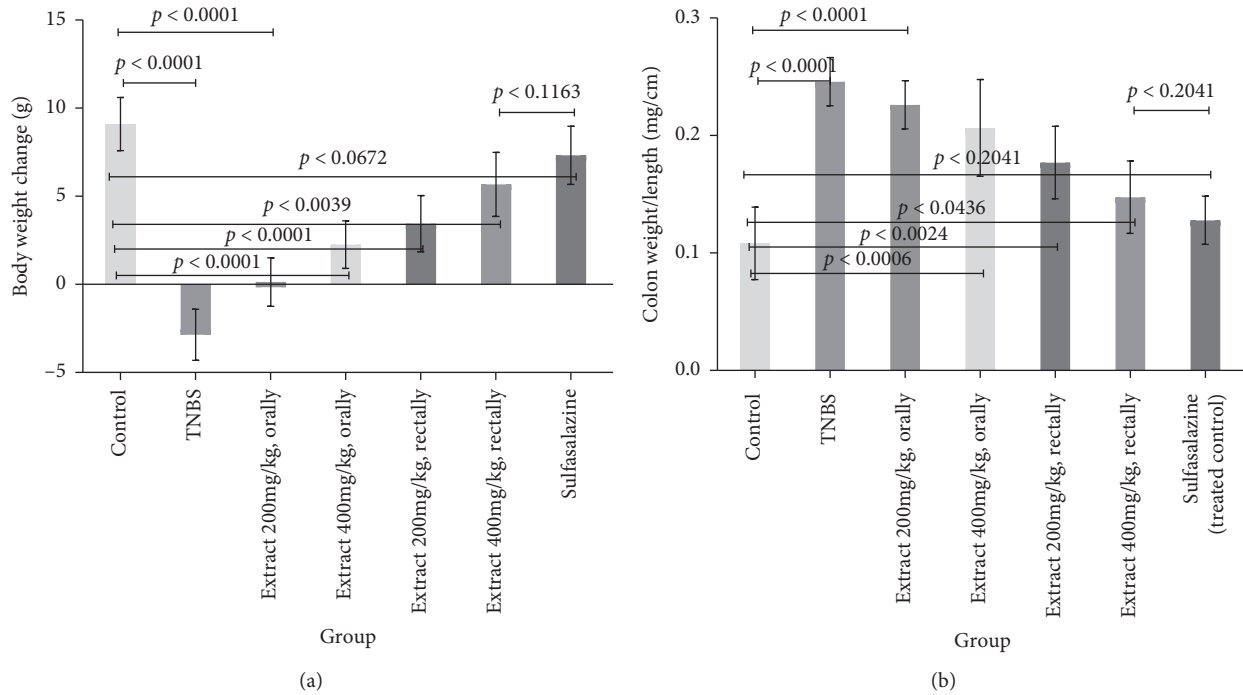

FIGURE 1: Effects of QB extract administration or sulfasalazine on body weight changes (a) and colon weight/length ratio in rats of TNBS experimental colitis (b). The $p < 0.05$ indicates a significant difference.

TABLE 1: Effects of oral and rectal administration of different doses of QB extract (200, 400 mg/kg) and sulfasalazine (500 mg/kg) on colonic macroscopic damage (A) and histological score (B) rats' TNBS-induced colitis.

Group	Macroscopic score	Histological score
Sham control	0.55 ± 0.11	0.78 ± 0.09
Negative control	4.97 ± 0.26 [#]	13.1 ± 0.48 [#]
QB extract 200 mg/kg orally	3.04 ± 0.21 ^{###}	9.1 ± 0.37 ^{###}
QB extract 400 mg/kg orally	2.17 ± 0.18 ^{###}	7.95 ± 0.26 ^{###}
QB extract 200 mg/kg rectally	1.88 ± 0.33 ^{###}	7.23 ± 0.15 ^{###}
QB extract 400 mg/kg rectally	1.43 ± 0.14 ^{###}	6.51 ± 0.22 ^{###}
Sulfasalazine (treated control)	1.24 ± 0.16 ^{**}	6.12 ± 0.41 ^{###}

Data are expressed as means ± SEM. [#] $P < 0.01$ vs. sham control; ^{*} $P < 0.05$, ^{**} $P < 0.01$ vs. TNBS control.

QB-treated rats and the sulfasalazine-treated group ($P < 0.173$). The anti-inflammatory effects of the QB extracts (200 or 400 mg/kg, orally, or rectally) were confirmed in this study. The decreases observed in the levels of inflammatory cytokines were all statistically significant in the treated group compared to those in the nontreated TNBS-induced group. The TNF- α , IL-6, and NO levels improved more significantly in the rats treated with QB extracts at a dose of 400 mg/kg via the rectal route compared to those in other rats; however, there were no statistically significant differences between the rats treated with 400 mg/kg of QB extracts via the rectal route and those treated with sulfasalazine in terms of the TNF- α , IL-6, and NO levels.

3.5. The Effects of QB Extract on Colonic MPO. As an acute inflammatory biomarker, the MPO enzyme is mostly found in neutrophils, and its activity indicates the degree of neutrophil infiltration [45]. The MPO activities in the

homogenates colon of all groups were measured and the results can be seen in Figure 4(a). The MPO activity in the TNBS-induced control group was significantly higher than that in the sham control group (29.38 ± 1.02 vs. 4.24 ± 0.25 U mg⁻¹ colonic tissue, respectively, $P < 0.0001$). Although the MPO activity decreased in the groups treated with sulfasalazine and QB extracts (200 and 400 mg/kg, orally and rectally), a normal value, equal to that in the sham control, was not achieved in any of these treated groups. In this investigation, the rectal administration of QB extract was observed to have a better inhibitory effect on MPO compared to sulfasalazine as the positive control ($P < 0.0001$).

3.6. The Effects of QB Extract on Cell Lipid Peroxidation. The extent changes of lipid peroxidation in the homogenates bowel of all groups were measured, and the results are presented in Figure 4(b). As compared with that of the sham

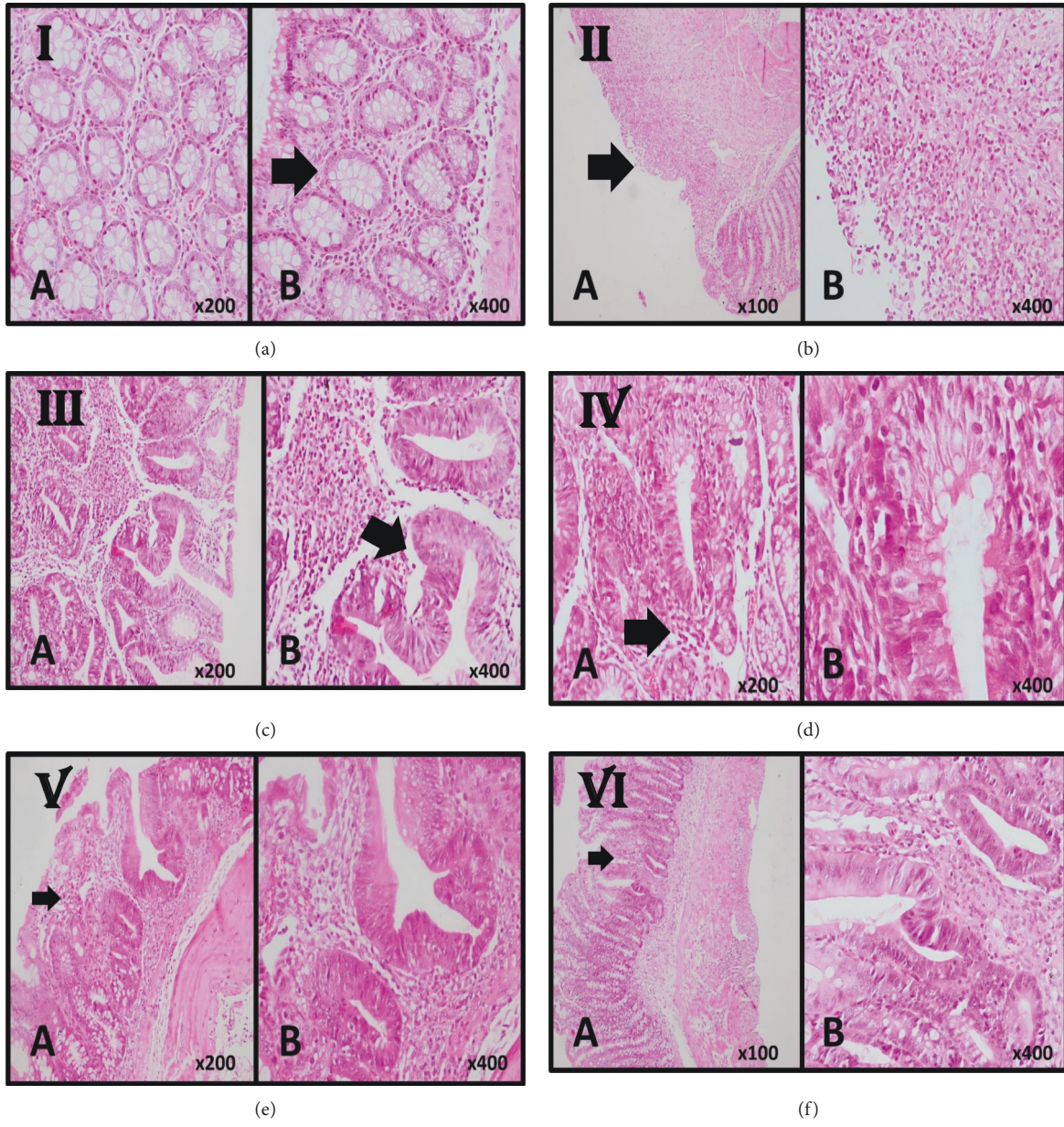

FIGURE 2: Continued.

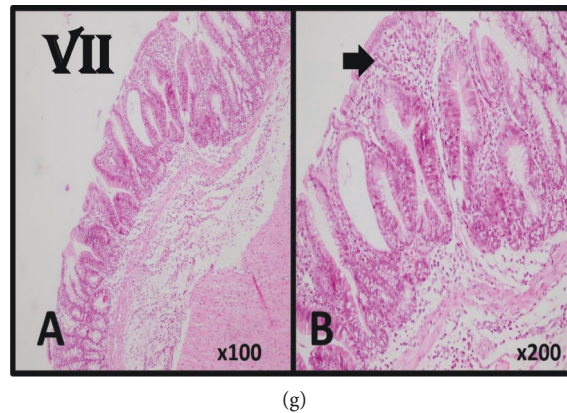

FIGURE 2: Histological sections of colonic mucosa in case and control groups. (a) Normal mucosa with the intact epithelial surface as well as normal colonic crypts (arrow) in the sham control group (A, B H & E stain, $\times 200$, $\times 400$). (b) In the negative control group, the slide shows TNBS-induced colitis with severe destruction with surface ulceration (arrow) and severe inflammatory cell infiltration representative of chronic colitis with severe activity, (A, B H & E stain, $\times 100$, $\times 400$). (c) Colonic mucosa of the cases who received 200 mg/kg QB extract orally shows moderate infiltration of inflammatory cells in lamina propria and mild crypt destruction and loss of goblet cells and cryptitis (arrow) representative of chronic colitis with mild activity (A, B H & E stain, $\times 200$, $\times 400$). (d) Colonic mucosa of the cases who received 400 mg/kg QB extract orally shows mild infiltration of inflammatory cells in lamina propria (arrow) and no crypt destruction and with few crypts with loss of goblet cells (A, B H & E stain, $\times 200$, $\times 400$). (e) Colonic mucosa of the cases who received 200 mg/kg QB extract rectally shows mild infiltration of inflammatory cells in lamina propria (arrow) and no crypt destruction and with few crypts with loss of goblet cells (A, B H & E stain, $\times 200$, $\times 400$). (f) Colonic mucosa of the cases who received 400 mg/kg QB extract rectally shows near-normal colonic mucosa with few inflammatory cell infiltrates in lamina propria (arrow) and focal crypts with loss of goblet cells (A, B H & E stain, $\times 100$, $\times 400$). (g) Colonic mucosa of the treated rats with 500 mg/kg of sulfasalazine shows near-normal colonic mucosa with focal crypts with loss of goblet cells with few inflammatory cell infiltrates in lamina propria (arrow) (A, B H & E stain, $\times 100$, $\times 200$).

control group, the MDA level significantly increased in the TNBS-induced control group (236.35 ± 5.78 vs. $76.41 \pm 1.64 \mu\text{g mg}^{-1}$ wet tissue, respectively, $P < 0.0001$) whereas it significantly decreased in the treated groups (QB extracts (200 and 400 mg/kg, orally, and rectally) and sulfasalazine). The decrease observed in the level of MDA was comparable between the sulfasalazine and QB-extract-treated groups, and there is not significant dereference between sulfasalazine and 400 mg/kg QB extract rectally ($P < 0.5181$).

4. Discussion

The major goal of this study was to assess the effects of QB extract in an animal model of TNBS-induced UC. The findings of this study revealed that the QB hydroalcoholic extract was beneficial in treating TNBS-induced colitis by reducing oxidative states, inflammations, and hemostatic instability.

UC, as a significant type of IBD, is a common illness with various degrees of inflammation, colorectal involvement, and intensity of occurrence. Colon cancer is more prevalent in patients with UC than in a healthy population [46, 47]. Furthermore, the social and economic impacts of this disease could affect UC patients' quality of life [48]. The treatment of IBD is extremely difficult due to the heterogeneity in this disease etiology, pathology, and clinical presentations. The available treatments have been reported to have different efficacy and side effects; some of these side effects are serious, especially during or after lengthy consumption [49, 50].

Sulfasalazine is a common drug used in the treatment of IBD. However, sulfasalazine therapy can cause adverse

reactions, including idiosyncratic, skin reactions, hepatitis, pneumonitis, or hematologic side effects and reduced male fertility. Also, the sulfapyridine moiety of sulfasalazine results in toxic effects including headache, nausea, anorexia, and dyspepsia which limit the usage of sulfasalazine. Due to side effects, limited dosing (no greater than 3 g/day) was allowed to administer. On the other hand, sulfasalazine has a minimal immunosuppressive effect due to only 4-5 h a half-life. Therefore, UC treatment is highly necessary especially with those agents which are not producing side effects such as medicinal plants [51]. Herbal medicine is believed to be relatively safe, efficient, available, and less expensive than conventional medicine. Hence, they are more popular among patients [52]. Based on the literature review, some natural products were introduced with anti-UC effects. El-Abhar et al. [53] evaluated the modulating effects of ginger extract on the extent and severity of UC in rats; they found out that ginger extract (GE) had valuable and beneficial effects, comparable with those of sulfasalazine [53]. Han et al. suggested that *Cordyceps militaris* extract had a downregulatory effect on the production and expression of inflammatory mediators from macrophages, which was found to suppress acute-induced colitis in mice. Accordingly, *Cordyceps militaris* extract can be applied as an agent to prevent or treat IBDs [54]. After that, He et al. showed the anti-inflammatory effects of Pulvis Fellis Suis extract in mice with UC. They hypothesized that the Fellis Suis extract could have anti-inflammatory effects by possibly reducing the production of upregulated TNF- α and IL-6 [55].

Moreover, Han et al. conducted two experimental models of induced colitis, i.e., dextran sulfate sodium (DSS)

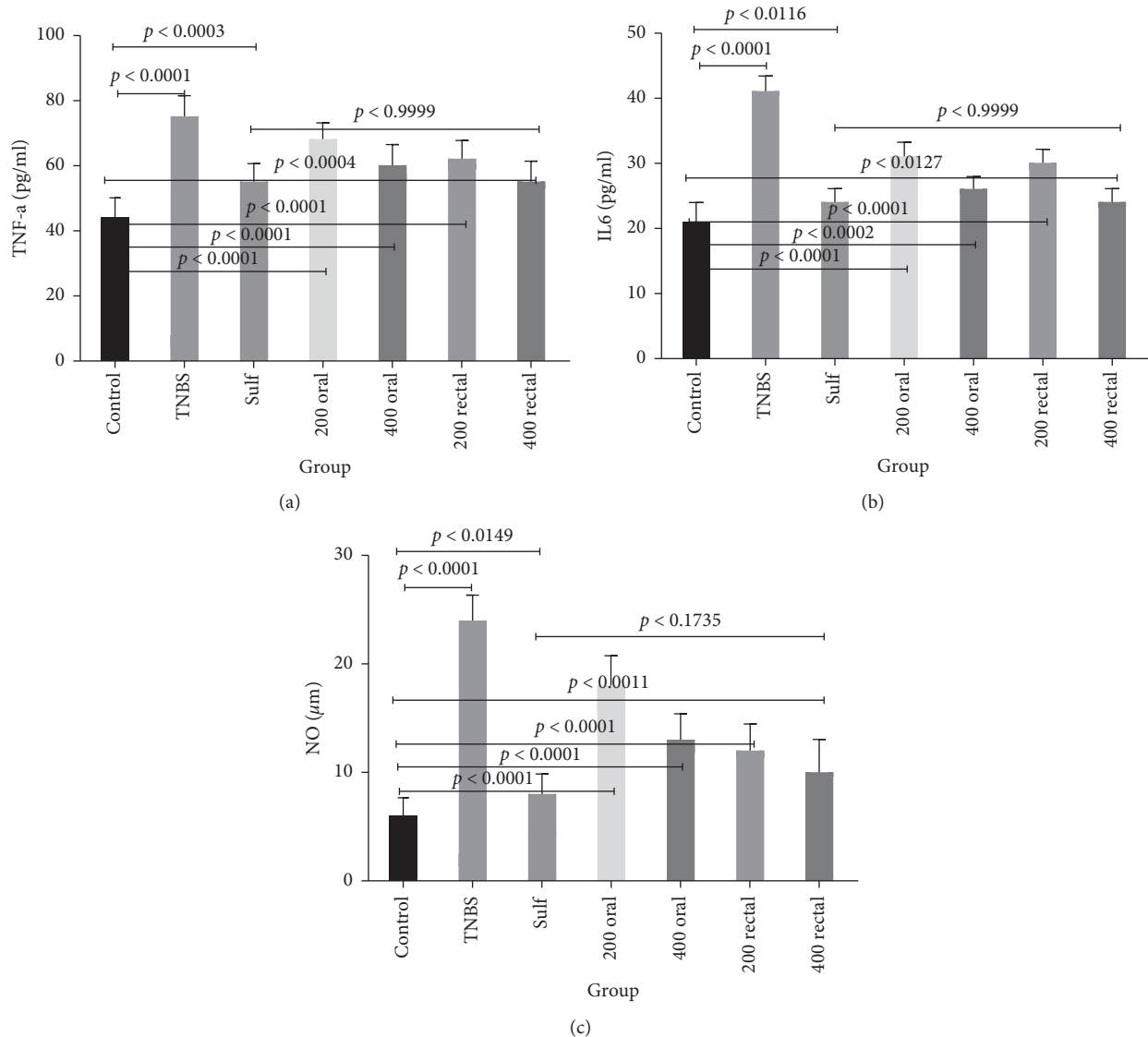

FIGURE 3: The effects of oral and rectal administration of different doses of QB extracts and sulfasalazine on TNF- α (pg/ml serum) (a), IL-6 (pg/ml serum) (b), and NO (μ m) (c) in rats with TNBS-induced colitis. Data are expressed as means \pm SEM. The $P < 0.05$ indicates a significant difference.

in mice and 2, 4-dinitrochlorobenzene (DNCB) in the rat. The results showed that treatment with Suqingwan watered pills could reduce colon injury [56]. However, the assessment of inflammatory cytokines was not included. Takshid et al. evaluated the potential healing effects of licorice extract on acetic acid-induced UC in rats in a controlled study. [57].

There are limited reports about the effect of QB and its derivatives in humans and animals and there are no reports about its effects in UC.

Acorn, the fruit of Oak (*Quercus* tree) has been reported to contain vitamins, nutrients, carbohydrates, and minerals. It also contains considerable amounts of phenolic, tannin, catechin, epicatechin, and gallic acid components [58, 59]. Regarding the role of microbes and the oxidative

inflammatory process in inducing colitis, the initial inferences could be drawn based on the beneficial effects of the antibacterial, antioxidant, and anti-inflammatory properties of QB [25, 27, 60].

In the study on the dietary Persian oak (*Quercus brantii* var. *persica*), Bohlouli et al. [61] reported that the oak fruit extract induced a significant increase in the immunological and hematological parameters but had no effects on survival and growth [61]. Azizi et al. showed the dose-dependent accelerated healing effects of QB active components (tannin = 8.2%) on gastric ulcers, a finding which supports the traditional use of QB [34]. Another strength of this study is the use of hydrogels from CMC. CMC is commercially available water-soluble cellulose with biocompatibility and

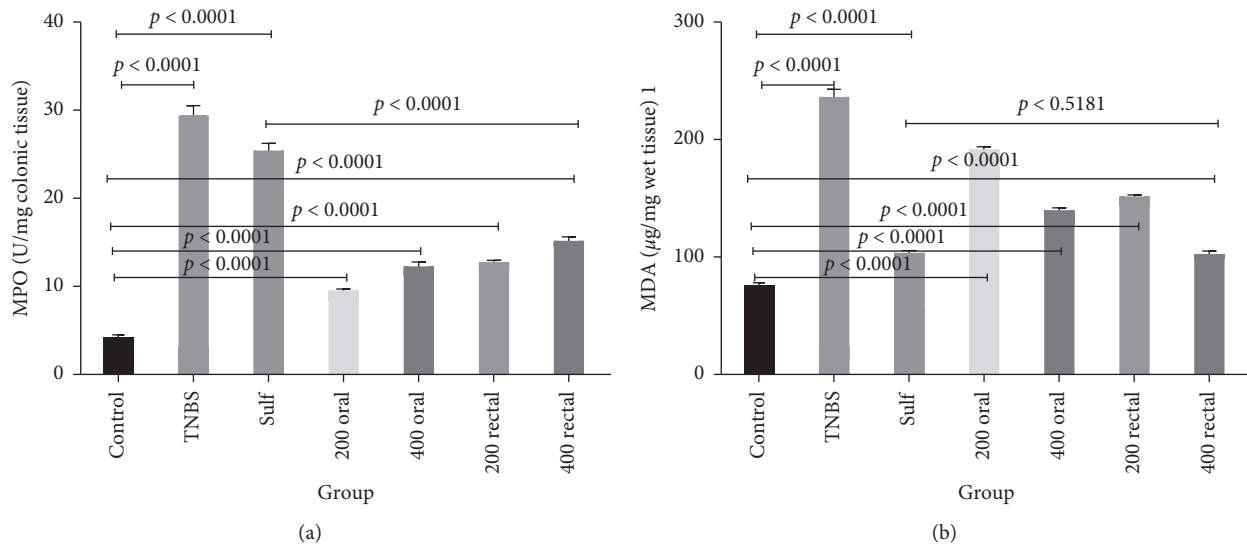

FIGURE 4: The effects of different doses of QB extracts and sulfasalazine (500 mg/kg) on the colonic MPO activity and MDA level in rats with TNBS-induced colitis. Data are expressed as means \pm SEM. The $P < 0.05$ indicates a significant difference.

nontoxicity, which are compulsory conditions for polymers used in biomedical applications. [62]. CMC can absorb and retain a huge proportion of water in the interstitial sites due to their structures. It also keeps and increases the homogeneous and stable mixture of QB extract for several days and improves the interaction between extract and the target tissue [36].

It has been reported that proinflammatory cytokines such as IL6 and TNF- α and inflammatory mediators such as NO rise in primary stages of TNBS-induced colitis in rats. The current study demonstrated the significant dose-dependent reduction of these cytokines in rats treated with QB extract which is close to the positive control and sham groups. The fact that the exact mechanisms of QB improve biochemical and stereological parameters of UC is not clear. The high potency of QB may be due to high phenolic acids (gallic acid, ellagic acid) and flavonoids (quercetin, catechin, naringin) compounds [63]. In detail, gallic, ellagic acid, and quercetin as the most common antioxidant compounds found in QB decreasing damage to proteins, lipids, and macromolecules and moderately increase the total antioxidant capacity of plasma on human subjects. This also supports the anti-inflammatory effects of QB extracts [63]. Studies have suggested that gallic acid and phenolic compounds exert potentially clinically useful anti-inflammatory effects mediated through the suppression of p65-NF- κ B and IL-6/p-STAT3 (Y705) activation [64]. The antibacterial and antifungal activity of QB was also well documented considering the fact that abnormal bacteria can cause inflammation through the impairment of epithelial cell metabolism in UC. It is also suggested that the second mechanism of QB can be related to the antimicrobial properties of the mentioned extract [65]. The other study suggested that gallic acid treatment could modulate the microbiota composition towards a similar proportion to the control group [66].

The other compound in QB was quercetin. Studies on phytoestrogens about bone health in postmenopausal

women and prostate health in men have shown promising results. Quercetin significantly inhibited TNF- α production and gene expression in a dose-dependent manner [67]. Also, it significantly attenuates LPS-induced production of TNF- α and IL-1 β in macrophages. It also causes a significant reduction in the phosphorylation and degradation of inhibitor of κ B α and decreasing the nuclear level of nuclear factor- κ B (NF- κ B) and NF- κ B binding activity [68].

Khavandi et al. investigated the effect of QB in a murine model of colitis induced in rats. They concluded that *Quercus brantii* induced antioxidants especially via inhibition of inflammatory cytokines such as TNF- α , IL-1 β , and MPO. This might relate to a high amount of total phenols ($88.43 \pm 7.23/100$ g of sample) and free gallic acid (3.74% of dry weight) [27]. Recently, Castejón et al. showed that *Quercus ilex* improves TNBS-induced colitis via MAPKs/NF- κ B inhibition and Nrf2/HO-1 activation signaling pathways. This in return results in reducing the production of Th1 proinflammatory cytokines and COX-2 and iNOS overexpression [69].

Considering that the increase in two oxidative enzymes, namely, MAO and MBA, correlates with high inflammation and their reduction with improved symptoms and inflammation, it can be stated that QB extract had antioxidant effects in this study. Histological pieces of evidence indicated a significant improvement in the microscopic features, crypt architecture, and colon edema in rats treated with the mentioned extract which highlights the healing effect of QB in UC. QB extract consumption also resulted in minor bodyweight loss in the treated group compared with the control groups. Also, acute inflammatory cell infiltration and the thickening of lamina propria were diminished. Regarding the biological evaluations of QB extract as a natural product on UC and various diverse effects of sulphasalazine discussed above, it can be seen that 400 mg QC rectally has even good potency compared to that of sulphasalazine. However, merit studies are required to clarify the

pharmacological properties and mechanisms of QB and phenolic compounds in QB extract.

5. Conclusion

Quercus brantii medicinal plant extract showed high TNF- α , IL-6, and NO inhibitory activity, indicating that the bio-active compounds present in the extract have the potential to reduce inflammation. It has shown significant lowering activity of MAO and MBA. This result suggested the promising healing stimulatory and anti-inflammatory properties as well as antioxidant effects of QB which make it an appropriate agent for the treatment of UC. Further studies are required to evaluate its other beneficial properties and confirm its clinical effectiveness in humans.

Data Availability

The datasets used and analyzed during the current study are available from the corresponding author on reasonable request. We have presented all data in the form of tables and figures.

Ethical Approval

The study was approved by the Local Ethics Committee at Shiraz University of Medical Sciences.

Disclosure

These agencies were not involved in the design of the study and collection, analysis, and interpretation of data as well as in writing the manuscript. Study design, analysis, interpretation, and presentation of results were not influenced by the funding sources.

Conflicts of Interest

The authors declare that they have no conflicts of interest.

Acknowledgments

The animals were purchased from the Laboratory Animal Center of SUMS. A taxonomist authenticated the drugs at Shiraz University of Medical Sciences (SUMS) pharmacy school. This research was supported financially by Shiraz University of Medical Sciences. The Vice-Chancellor for Research at Shiraz University of Medical Sciences funded this study (Grant no. 91.01.36.4560).

References

- [1] R. Bhatia, S. W. Yeoh, K. Vaz et al., "Inflammatory bowel disease incidence, prevalence and 12-month initial disease course in Tasmania, Australia," *Internal Medicine Journal*, vol. 49, no. 5, pp. 622–630, 2019.
- [2] K. E. Burke, C. Boumitri, and A. N. Ananthakrishnan, "Modifiable environmental factors in inflammatory bowel disease," *Current Gastroenterology Reports*, vol. 19, p. 21, 2017.
- [3] F. S. Fousekis, V. I. Theopistos, K. H. Katsanos, E. V. Tsianos, and D. K. Christodoulou, "Hepatobiliary manifestations and complications in inflammatory bowel disease: a review," *Gastroenterology Research*, vol. 11, no. 2, p. 83, 2018.
- [4] N. Z. Borren, C. J. van der Woude, and A. N. Ananthakrishnan, "Fatigue in IBD: epidemiology, pathophysiology and management," *Nature Reviews Gastroenterology & Hepatology*, vol. 16, no. 4, pp. 247–259, 2019.
- [5] C. Marinelli, E. Savarino, M. Inferrera et al., "Factors influencing disability and quality of life during treatment: a cross-sectional study on IBD patients," *Gastroenterology Research and Practice*, vol. 2019, 2019.
- [6] A. Goethel, K. Croitoru, and D. J. Philpott, "The interplay between microbes and the immune response in inflammatory bowel disease," *The Journal of Physiology*, vol. 596, no. 17, pp. 3869–3882, 2018.
- [7] T. Castro-Dopico and M. R. Clatworthy, "Mucosal IgG in inflammatory bowel disease—a question of (sub) class?" *Gut Microbes*, vol. 12, no. 1, pp. 1–9, 2019.
- [8] A. Nishida, R. Inoue, O. Inatomi, S. Bamba, Y. Naito, and A. Andoh, "Gut microbiota in the pathogenesis of inflammatory bowel disease," *Clinical Journal of Gastroenterology*, vol. 11, no. 1, pp. 1–10, 2018.
- [9] H. S. P. De Souza and C. Fiocchi, "Immunopathogenesis of IBD: current state of the art," *Nature Reviews Gastroenterology & Hepatology*, vol. 13, no. 1, p. 13, 2016.
- [10] N. Tatiya-aphiradee, W. Chatuphonprasert, and K. Jarukamjorn, "Immune response and inflammatory pathway of ulcerative colitis," *Journal of Basic and Clinical Physiology and Pharmacology*, vol. 30, no. 1, pp. 1–10, 2018.
- [11] W. Strober and I. J. Fuss, "Proinflammatory cytokines in the pathogenesis of inflammatory bowel diseases," *Gastroenterology*, vol. 140, no. 6, pp. 1756–1767, 2011.
- [12] B. Ngo, C. P. Farrell, M. Barr et al., "Tumor necrosis factor blockade for treatment of inflammatory bowel disease: efficacy and safety," *Current Molecular Pharmacology*, vol. 3, no. 3, pp. 145–152, 2010.
- [13] Y. Wang, X. Duan, X. Liu et al., "Rho kinase blockade ameliorates DSS-induced ulcerative colitis in mice through dual inhibition of the NF- κ B and IL-6/STAT3 pathways," *Inflammation*, vol. 43, no. 3, pp. 857–867, 2020.
- [14] B. E. Jones, M. D. Maerz, and J. H. Buckner, "IL-6: a cytokine at the crossroads of autoimmunity," *Current Opinion in Immunology*, vol. 55, pp. 9–14, 2018.
- [15] I. Soufli, R. Toumi, H. Rafa, and C. Touil-Boukoffa, "Overview of cytokines and nitric oxide involvement in immunopathogenesis of inflammatory bowel diseases," *World Journal of Gastrointestinal Pharmacology and Therapeutics*, vol. 7, no. 3, pp. 353–360, 2016.
- [16] R. Khanna, J. K. Marshall, and J. K. Marshall, "Sulfasalazine and 5-aminosalicylates for ulcerative colitis," in *Crohn's Disease and Ulcerative Colitis* Springer, Berlin, Germany, 2017.
- [17] G. L. Plosker and K. F. Croom, "Sulfasalazine," *Drugs*, vol. 65, no. 13, pp. 1825–1849, 2005.
- [18] K. M. Das and S. A. Farag, "Current medical therapy of inflammatory bowel disease," *World Journal of Gastroenterology*, vol. 6, no. 4, pp. 483–489, 2000.
- [19] N. Tanideh, S. Masoumi, M. Hosseinzadeh et al., "Healing effect of pistacia atlantica fruit oil extract in acetic Acid-induced colitis in rats," *Iranian Journal of Medical Sciences*, vol. 39, no. 6, p. 522, 2014.
- [20] A. R. Safarpour, F. Kaviyani, M. Sepehrimanesh et al., "Antioxidant and anti-inflammatory effects of gel and aqueous extract of melilotus officinalis L. in induced ulcerative colitis: a *Rattus norvegicus* model," *Annals of Colorectal Research*, vol. 3, no. 2, p. 0, 2015.

- [21] N. Tanideh, F. Sadeghi, S. Amanat et al., "Protection by pure and genistein fortified extra virgin olive oil, canola oil, and rice bran oil against acetic acid-induced ulcerative colitis in rats," *Food & Function*, vol. 11, no. 1, pp. 860–870, 2020.
- [22] T. Nader, B. Meghdad, J. K. Mohammad et al., "Evaluating the effect of melilotus officinalis L. Aqueous extracts on healing of acetic acid-induced ulcerative colitis in male rats," *Annals of Colorectal Research*, vol. 4, p. 2, 2016. سال چهارم.
- [23] G. Azizi, M. Arsalani, A. Bräuning, and E. Moghimi, "Precipitation variations in the central Zagros Mountains (Iran) since A. D. 1840 based on oak tree rings," *Palaeogeography, Palaeoclimatology, Palaeoecology*, vol. 386, pp. 96–103, 2013.
- [24] A. Olfat and K. Pourtahmasi, "Anatomical characters in three oak species (*Q. libani*, *Q. brantii* and *Q. infectoria*) from Iranian Zagros Mountains," *Australian Journal of Basic and Applied Sciences*, vol. 4, pp. 3230–3237, 2010.
- [25] A. Zare, Z. Moshfeghy, M. M. Zarshenas, B. N. Jahromi, M. Akbarzadeh, and M. Sayadi, "Quercus brantii Lindl. Vaginal cream versus placebo on Bacterial Vaginosis: a randomized clinical trial," *Journal of Herbal Medicine*, vol. 16, p. 100247, 2019.
- [26] A. Mohammadzadeh, A. Samadi-Maybodi, and S. Khodadoust, "Determination of trace elements in soil, leaves and fruits of Quercus brantii grown in southwestern Iran by atomic spectroscopy," *Spectrochimica Acta Part A: Molecular and Biomolecular Spectroscopy*, vol. 113, pp. 423–426, 2013.
- [27] M. Khanavi, M. Sabbagh-Bani-Azad, A. H. Abdolghaffari et al., "On the benefit of galls of Quercus brantii Lindl. in murine colitis: the role of free gallic acid," *Archives of Medical Science*, vol. 6, pp. 1225–1234, 2014.
- [28] A. Karimi and M.-T. Moradi, "Total phenolic compounds and in vitro antioxidant potential of crude methanol extract and the correspond fractions of Quercus brantii L. acorn," *Journal of HerbMed Pharmacology*, vol. 4, 2015.
- [29] E. Alebrahim-Dehkordy, M. Rafeian-Kopaei, H. Amini-Khoei, and S. Abbasi, "In vitro evaluation of antioxidant activity and antibacterial effects and measurement of total phenolic and flavonoid contents of Quercus brantii L. Fruit extract," *Journal of Dietary Supplements*, vol. 16, no. 4, pp. 408–416, 2019.
- [30] A. Safary, H. Motamedi, S. Maleki, and S. M. Seyyedneja, "A preliminary study on the antibacterial activity of Quercus brantii against bacterial pathogens, particularly enteric pathogens," *International Journal of Botany*, vol. 5, no. 2, pp. 176–180, 2009.
- [31] M. R. Moreno-Jimenez, F. Trujillo-Esquivel, M. A. Gallegos-Corona et al., "Antioxidant, anti-inflammatory and anticarcinogenic activities of edible red oak (*Quercus* spp.) infusions in rat colon carcinogenesis induced by 1,2-dimethylhydrazine," *Food and Chemical Toxicology*, vol. 80, pp. 144–153, 2015.
- [32] C. Anlas, T. Bakirel, F. Ustun-Alkan et al., "In vitro evaluation of the therapeutic potential of Anatolian kermes oak (*Quercus coccifera* L.) as an alternative wound healing agent," *Industrial Crops and Products*, vol. 137, pp. 24–32, 2019.
- [33] O. Koochi-Hosseinabadi, Z. Ranjbar, M. Sephehrmanesh et al., "Biochemical, hematological, and pathological related healing effects of *Elaeagnus angustifolia* hydroalcoholic extract in 5-fluorouracil-induced oral mucositis in male golden hamster," *Environmental Science and Pollution Research*, vol. 24, no. 31, pp. 24447–24453, 2017.
- [34] S. Azizi, A. Ghasemi Pirbalouti, and M. Amirmohammadi, "Effect of hydro-alcoholic extract of Persian oak (*Quercus brantii*) in experimentally gastric ulcer," *Iranian Journal of Pharmaceutical Research: IJPR*, vol. 13, no. 3, pp. 967–974, 2014.
- [35] N. Tanideh, S. Masoumi, M. Hosseinzadeh et al., "Healing effect of pistacia atlantica fruit oil extract in acetic Acid-induced colitis in rats," *Iranian Journal of Medical Sciences*, vol. 39, pp. 522–528, 2014.
- [36] S. M. F. Kabir, P. P. Sikdar, B. Haque, M. A. R. Bhuiyan, A. Ali, and M. N. Islam, "Cellulose-based hydrogel materials: chemistry, properties and their prospective applications," *Progress in Biomaterials*, vol. 7, no. 3, pp. 153–174, 2018.
- [37] Y.-H. Zhou, J.-P. Yu, Y.-F. Liu et al., "Effects of Ginkgo biloba extract on inflammatory mediators (SOD, MDA, TNF- α , NF- κ Bp65, IL-6) in TNBS-induced colitis in rats," *Mediators of Inflammation*, vol. 20069 pages, 2006.
- [38] N. Tanideh, M. Bahrani, M. J. Khoshnood-Mansoorkhani et al., "Evaluating the effect of melilotus officinalis L. Aqueous extracts on healing of acetic acid-induced ulcerative colitis in male rats," *Ann. Colorectal Res*, vol. 4, 2016.
- [39] A. Mustafa, A. Elmedany, H. Hagar, and G. Elmedany, "Ginkgo biloba attenuates mucosal damage in a rat model of ulcerative colitis," *Pharmacological Research*, vol. 53, no. 4, pp. 324–330, 2006.
- [40] J. E. Krawisz, P. Sharon, and W. F. Stenson, "Quantitative assay for acute intestinal inflammation based on myeloperoxidase activity," *Gastroenterology*, vol. 87, no. 6, pp. 1344–1350, 1984.
- [41] H. Ohkawa, N. Ohishi, and K. Yagi, "Assay for lipid peroxides in animal tissues by thiobarbituric acid reaction," *Analytical Biochemistry*, vol. 95, no. 2, pp. 351–358, 1979.
- [42] G. P. Morris, P. L. Beck, M. S. Herridge, W. T. Depew, M. R. Szweczuk, and J. L. Wallace, "Hapten-induced model of chronic inflammation and ulceration in the rat colon," *Gastroenterology*, vol. 96, no. 3, pp. 795–803, 1989.
- [43] C. B. Appleyard and J. L. Wallace, "Reactivation of hapten-induced colitis and its prevention by anti-inflammatory drugs," *American Journal of Physiology-Gastrointestinal and Liver Physiology*, vol. 269, no. 1, pp. G119–G125, 1995.
- [44] M. F. Neurath, I. Fuss, B. L. Kelsall, E. Stüber, and W. Strober, "Antibodies to interleukin 12 abrogate established experimental colitis in mice," *Journal of Experimental Medicine*, vol. 182, no. 5, pp. 1281–1290, 1995.
- [45] M. S. da Silva, S. Sánchez-Fidalgo, E. Talero et al., "Anti-inflammatory intestinal activity of Abarema cochliacarpus (Gomes) Barneby & Grimes in TNBS colitis model," *Journal of Ethnopharmacology*, vol. 128, no. 2, pp. 467–475, 2010.
- [46] T. Jess, E. Horváth-Puhó, J. Fallingborg, H. H. Rasmussen, and B. A. Jacobsen, "Cancer risk in inflammatory bowel disease according to patient phenotype and treatment: a Danish population-based cohort study," *American Journal of Gastroenterology*, vol. 108, no. 12, pp. 1869–1876, 2013.
- [47] T. Kinugasa and Y. Akagi, "Status of colitis-associated cancer in ulcerative colitis," *World Journal of Gastrointestinal Oncology*, vol. 8, no. 4, p. 351, 2016.
- [48] F. Habibi, M. E. Habibi, A. Gharavinia et al., "Quality of life in inflammatory bowel disease patients: a cross-sectional study," *Journal of Research in Medical Sciences*, the official journal of Isfahan University of Medical Sciences, vol. 22, 2017.
- [49] L. M. Higuchi and A. Bousvaros, "Clinical presentation and diagnosis of inflammatory bowel disease in children," *Obtendo El*, vol. 30, pp. 2–150, 2017.
- [50] C. N. Bernstein, M. Fried, J. H. Krabshuis et al., "World gastroenterology organization practice guidelines for the diagnosis and management of IBD in 2010," *Inflammatory Bowel Diseases*, vol. 16, no. 1, pp. 112–124, 2010.

- [51] E. P. Halmos and P. R. Gibson, "Dietary management of IBD—insights and advice," *Nature Reviews Gastroenterology & Hepatology*, vol. 12, no. 3, p. 133, 2015.
- [52] S. Kim, B.-H. Lee, X. Zhang, J.-W. Park, S. Lee, and H. Lee, "Adjunctive herbal medicine therapy for inflammatory bowel disease: a systematic review and meta-analysis," *European Journal of Integrative Medicine*, vol. 12, pp. 12–22, 2017.
- [53] H. S. El-Abhar, L. N. A. Hammad, and H. S. A. Gawad, "Modulating effect of ginger extract on rats with ulcerative colitis," *Journal of Ethnopharmacology*, vol. 118, no. 3, pp. 367–372, 2008.
- [54] E. S. Han, J. Y. Oh, and H.-J. Park, "Cordyceps militaris extract suppresses dextran sodium sulfate-induced acute colitis in mice and production of inflammatory mediators from macrophages and mast cells," *Journal of Ethnopharmacology*, vol. 134, no. 3, pp. 703–710, 2011.
- [55] J. He, J. Liang, S. Zhu, J. Li, Y. Zhang, and W. Sun, "Anti-inflammatory effects of Pulvis Fellis Suis extract in mice with ulcerative colitis," *Journal of Ethnopharmacology*, vol. 138, no. 1, pp. 53–59, 2011.
- [56] N. Han, G. Li, R. Kang et al., "Treatment of Suqingwan watered pill reduces colon injury induced by experimental colitis," *Journal of Ethnopharmacology*, vol. 136, no. 1, pp. 144–148, 2011.
- [57] M. A. Takhshid, D. Mehrabani, J. Ai, and M. Zarepoor, "The healing effect of licorice extract in acetic acid-induced ulcerative colitis in rat model," *Comparative Clinical Pathology*, vol. 21, no. 6, pp. 1139–1144, 2012.
- [58] B. M. Popović, D. Štajner, R. Ždero, S. Orlović, and Z. Galić, "Antioxidant characterization of oak extracts combining spectrophotometric assays and chemometrics," *The Scientific World Journal*, vol. 2013, 2013.
- [59] S. Andrenšek, B. Simonovska, I. Vovk, P. Fyhrquist, H. Vuorela, and P. Vuorela, "Antimicrobial and antioxidative enrichment of oak (*Quercus robur*) bark by rotation planar extraction using ExtraChrom[®]," *International Journal of Food Microbiology*, vol. 92, pp. 181–187, 2004.
- [60] A. Soleimanzadeh, M. Kian, S. Moradi, and F. Malekifard, "Protective effects of hydro-alcoholic extract of *Quercus brantii* against lead-induced oxidative stress in the reproductive system of male mice," *Avicenna Journal of Phyto-medicine*, vol. 8, p. 448, 2018.
- [61] S. Bohlouli, G. Ghaedi, M. Heydari, A. Rahmani, and E. Sadeghi, "Effects of dietary Persian oak (*Quercus brantiivar. persica*) fruit extract on survival, growth performance, haematological and immunological parameters in rainbow trout, *Oncorhynchus mykiss*, fingerlings," *Aquaculture Nutrition*, vol. 22, no. 4, pp. 745–751, 2016.
- [62] G. Buhus, M. Popa, and J. Desbrieres, "Hydrogels based on carboxymethylcellulose and gelatin for inclusion and release of chloramphenicol," *Journal of Bioactive and Compatible Polymers*, vol. 24, no. 6, pp. 525–545, 2009.
- [63] E. Burlacu, A. Nisca, and C. Tanase, "A comprehensive review of phytochemistry and biological activities of *Quercus* species," *Forests*, vol. 11, no. 9, p. 904, 2020.
- [64] A. K. Pandurangan, N. Mohebbali, N. Mohd, C. Y. Looi, S. Ismail, and Z. Saadatdoust, "Gallic acid suppresses inflammation in dextran sodium sulfate-induced colitis in mice: possible mechanisms," *International Immunopharmacology*, vol. 28, no. 2, pp. 1034–1043, 2015.
- [65] M. Sasaki and J.-M. A. Klapproth, "The role of bacteria in the pathogenesis of ulcerative colitis," *Journal of Signal Transduction*, vol. 2012, 2012.
- [66] Y. Li, Z. Xie, T. Gao et al., "A holistic view of gallic acid-induced attenuation in colitis based on microbiome-metabolomics analysis," *Food & Function*, vol. 10, no. 7, pp. 4046–4061, 2019.
- [67] M. P. Nair, S. Mahajan, J. L. Reynolds et al., "The flavonoid quercetin inhibits proinflammatory cytokine (tumor necrosis factor Alpha) gene expression in normal peripheral blood mononuclear cells via modulation of the NF- κ B system," *Clinical and Vaccine Immunology*, vol. 13, no. 3, pp. 319–328, 2006.
- [68] Y.-C. Chang, M.-H. Tsai, W. H.-H. Sheu, S.-C. Hsieh, and A.-N. Chiang, "The therapeutic potential and mechanisms of action of quercetin in relation to lipopolysaccharide-induced sepsis in vitro and in vivo," *PLoS One*, vol. 8, Article ID e80744, 2013.
- [69] M. L. Castejón, M. . Á. Rosillo, I. Villegas et al., *Quercus ilex Extract Ameliorates Acute TNBS-Induced Colitis in Rats*, 2019.