



CASE REPORT

REVISED Case Report: An association of the gubernacular canal, supernumerary tooth and odontoma with an impacted canine on cone-beam computed tomography [version 2; peer review: 3 approved]

Previously titled: Case Report: Unusual association of gubernacular canal, supernumerary tooth and odontoma with an impacted canine on cone beam computed tomography

Lubna K. Elsayed ¹, Sara M. El Khateeb ², Suzan A. Alzahrani³, Shatha Subhi ALHarthi⁴, Raidan Ba-Hattab ⁵

¹Oral Surgery Department, Suez Canal University, Ismailia, Egypt

²Basic Dental Sciences Department, College of Dentistry, Princess Nourah bint Abdulrahman University, Riyadh, Saudi Arabia

³Dental Intern, College of Dentistry, Princess Nourah bint Abdulrahman University, Riyadh, Saudi Arabia

⁴Preventive Dental Sciences Department, College of Dentistry, Princess Nourah Bint Abdulrahman University, Riyadh, Saudi Arabia

⁵College of Dental Medicine, Qatar University, Doha, Qatar

v2 First published: 06 Oct 2020, 9:1204
<https://doi.org/10.12688/f1000research.26627.1>
 Latest published: 26 Feb 2021, 9:1204
<https://doi.org/10.12688/f1000research.26627.2>

Abstract

This report describes a clinical case of asymptomatic compound odontoma in the anterior left side of the maxilla associated with an impacted canine and supernumerary tooth with a gubernacular canal of a 47- year-old female with no relevant medical history. Cone-beam computed tomography (CBCT) was performed for precise three-dimensional localization of each structure and assessment of their spatial relationship with the associated structures before surgery. The treatment protocol involved surgical enucleation of the odontoma and open extraction of both impacted and supernumerary teeth. The patient had uneventful healing and proceeded with the prosthodontic treatment plan.

The dentist should be aware of the probability of a close relationship between the development of odontoma and presence of the gubernacular tract, which could be used as a future radiographic diagnostic criterion of an odontoma. Also, we recommend that more studies be performed in this field to deeply analyze the imaging characteristics of GT and its spatial association with various pathological lesions in the future.

Open Peer Review

Reviewer Status

	Invited Reviewers		
	1	2	3
version 2 (revision) 26 Feb 2021		 report	 report
version 1 06 Oct 2020	 report	 report	 report

1. **Hatem W. Amer** , Cairo University, Cairo, Egypt

2. **Prashanth Panta**, MNR Dental College and Hospital, Sangareddy, India

3. **Ronell Bologna-Molina** , Universidad de la República, Montevideo, Uruguay
 Universidad Juárez del Estado de Durango,

Keywords

Gubernacular canal, Compound Odontoma, Supernumerary teeth, Cone Beam CT, Impacted Canine

Durango, Mexico

Any reports and responses or comments on the article can be found at the end of the article.

Corresponding author: Lubna K. Elsayed (lkelsayed@pnu.edu.sa)

Author roles: **Elsayed LK:** Conceptualization, Investigation, Methodology, Project Administration, Resources, Supervision, Visualization, Writing – Original Draft Preparation, Writing – Review & Editing; **El Khateeb SM:** Resources, Writing – Original Draft Preparation, Writing – Review & Editing; **Alzahrani SA:** Visualization; **ALHarthi SS:** Visualization, Writing – Review & Editing; **Ba-Hattab R:** Writing – Review & Editing

Competing interests: No competing interests were disclosed.

Grant information: This research was funded by the Deanship of Scientific Research at Princess Nourah bint Abdulrahman University through the Fast-track Research Funding Program.

Copyright: © 2021 Elsayed LK *et al.* This is an open access article distributed under the terms of the [Creative Commons Attribution License](#), which permits unrestricted use, distribution, and reproduction in any medium, provided the original work is properly cited.

How to cite this article: Elsayed LK, El Khateeb SM, Alzahrani SA *et al.* **Case Report: An association of the gubernacular canal, supernumerary tooth and odontoma with an impacted canine on cone-beam computed tomography [version 2; peer review: 3 approved]** F1000Research 2021, 9:1204 <https://doi.org/10.12688/f1000research.26627.2>

First published: 06 Oct 2020, 9:1204 <https://doi.org/10.12688/f1000research.26627.1>

REVISED Amendments from Version 1

The changes made were mainly at the discussion and conclusion areas, we added further literature about complications associated with odontomas, and syndromes associated with supernumerary teeth and also about the role of the gubernacular tract in differentiation between odontogenic and non-odontogenic tumors. The conclusion focused on gubernacular tract-odontoma connection where it can be used as a future radiographic diagnostic criterion. Histopathologic images 4a & 4b were marked with different sized arrows to point out different contents, also a more detailed description was added to image 4c along with the magnification. A minor edit was made to the title. Dr. Sara used to have both affiliations, but during executing this study, she was on a leave from Ain Shams University and only affiliated by Princess Nourah bint Abdulrahman University, also it is her current affiliation.

Any further responses from the reviewers can be found at the end of the article

Introduction

Odontoma is defined as a benign odontogenic tumor containing enamel, dentin and cementum, and are classified by the World Health Organization into two main types: compound and complex^{1,2}. Compound odontoma consists of a tumorlike malformation (hamartoma) with varying numbers of tooth-like elements (odontoids). The complex odontoma consists of a tumour-like malformation (hamartoma) in which the enamel and dentin, and sometimes cementum, are present³. Pathogenesis of odontoma is still unclear, although some etiologic factors have been suggested such as trauma during primary dentition, genetic factors, and chronic inflammation⁴. They are usually small, asymptomatic and discovered through radiographic examination when patients present with a missing permanent tooth^{5,6}.

Odontomas may cause disturbances in the eruption of teeth such as impaction, delayed eruption, or retention of deciduous or permanent teeth, despite these critical disturbances only a few patients have been described⁷

An impacted tooth is one that fails to fully erupt into the dental arch within the usual range of expected time. The tooth becomes impacted because abnormal tooth orientation, adjacent teeth, dense overlying bone, excessive soft tissue, or a genetic abnormality prevents eruption⁸. Exceptionally, it can be associated with the supernumerary teeth or an odontoma¹.

The gubernacular cord is a structure composed of conjunctive tissue that connects the tooth follicle to the overlying gingiva, this cord guides or directs the course of the tooth eruption. A canal is formed within the bone by the osteoblastic activity to contain the gubernacular cord which is named gubernacular canal⁹⁻¹¹

We present a case of an impacted upper canine with compound odontoma and a supernumerary tooth accompanied by gubernacular canal, where we utilized cone-beam computed tomography (CBCT) to locate each structure precisely prior to surgical treatment.

Case report

A 47-year old female – of African origin - presented to the dental clinic to treat multiple carious teeth, and to replace multiple missing teeth. On Intraoral clinical examination, both the maxillary canines were missing as well as the third molars, and there was a bulge on the buccal cortex of the missing maxillary left canine, which was asymptomatic (Figure 1a). The patient's medical history showed no previous incidence of dental/maxillofacial trauma or infections. She was referred

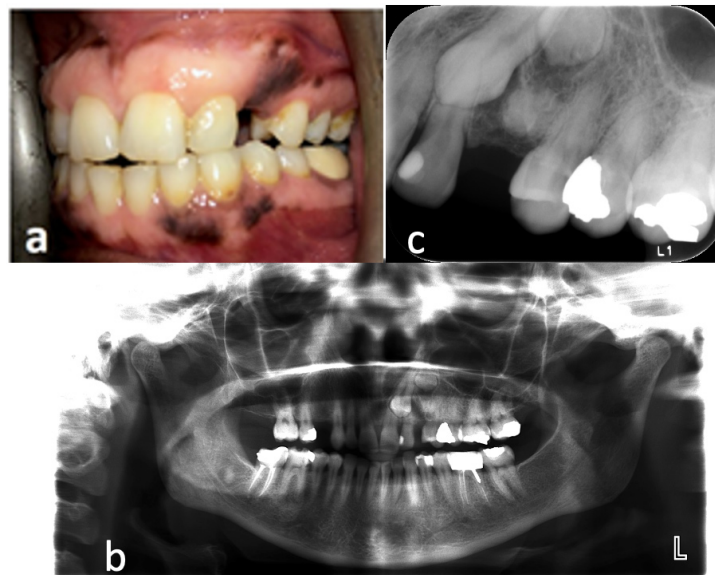

Figure 1. a) Preoperative clinical intraoral photo showing buccal bulging opposite to the area of impacted left maxillary canine. b) preoperative panoramic radiograph showing impacted left maxillary canines and two radiopaque masses distal to it. c) preoperative periapical radiograph showing impacted canine, supernumerary tooth and radiopaque mass.

to the Oral and Maxillofacial Surgery clinic for management. Panoramic radiograph revealed the presence of an impacted maxillary left canine and two small radiopaque masses distal to the impacted canine (Figure 1b) and the periapical radiograph showed that the apical mass is a supernumerary tooth and the coronal mass is a rounded denticle like mass (Figure 1c).

CBCT showed that tooth #23 was palatal impacted between teeth #21 and #22. There was a very small well defined rounded denticle like mass positioned distal to tooth #22 and coronal to the impacted supernumerary tooth (crown only), preventing its eruption. (Figure 2a, b, c).

The sagittal CBCT slice showed radiographic evidence of continuity of the follicular space of the supernumerary tooth along the bone up to its most inferior part at the alveolar ridge. This was determined to most likely be the gubernacular canal as it followed its possible eruption pathway through the bone. However, the denticle like structure was located inside this pathway and prevented the eruption of the supernumerary tooth. (Figure 2d)

The most probable differential diagnosis would be a compound odontoma because of its denticle like density, organization, and coronal position.

Intraoral surgery was planned under local anaesthesia, based on the clinical, radiographic findings and multidisciplinary consultation diagnosis of the radiopaque mass as a compound odontoma.

Local infiltration of the area was performed, a full-thickness mucoperiosteal buccal flap was raised to expose both the mass and supernumerary tooth and soft tissue in between, a palatal flap was raised to expose the impacted canine. The cortical bone was removed utilizing rotary instruments accompanied by normal saline irrigation to minimize heat generation. The calcified mass was identified and ditched all around and then elevated with a Coupland elevator. The incompletely formed supernumerary tooth along with soft tissue attached to it was extracted using straight forceps, and for identification, the soft tissue was tagged with a black silk suture. By access from the palatal region, the impacted canine was sectioned horizontally and extracted (Figure 3 a, b, c), then the whole area was irrigated using normal saline and the flap was stitched back to its original position. A pre-surgical fabricated acrylic stent was placed to prevent falling of the palatal flap and to promote healing. Post-operative analgesia was prescribed in the form of acetaminophen 500mg every 6 hours. Clinical examination was performed 3 months post-surgical; patient was symptoms free and had uneventful recovery.

Macroscopically, the calcified mass measured $0.7 \times 0.5 \times 0.3$ cm (Figure 3 d), while the soft tissue mass measured $1.9 \times 0.4 \times 0.3$ cm (Figure 3e). Both specimens were placed in 10% buffered formalin for histopathological/histological examination and final diagnosis.

Histopathologic examination of the excised mass showed a tooth-like structure with dentin, and some enamel matrix confirming the diagnosis of compound odontoma (Figure 4 a,b).

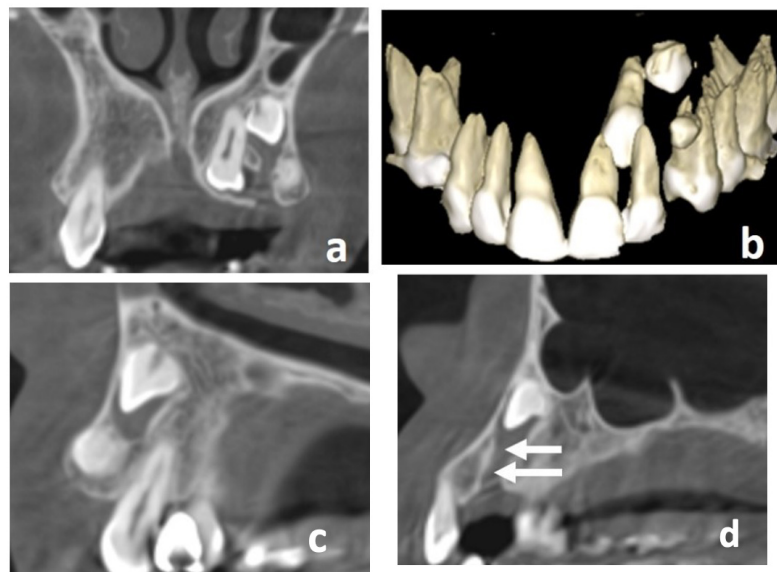

Figure 2. **a)** Coronal cone-beam computed tomography (CBCT) scan showing impacted left maxillary canine, supernumerary tooth and odontoma with continuous follicular space **b)** Three-dimensional CBCT reconstruction showing palatal impacted maxillary left canine together with supernumerary tooth and odontoma **c)** Sagittal CBCT scan showing odontoma occlusal to supernumerary tooth **d)** Sagittal CBCT scan showing the proposed gubernacular canal (white arrow).

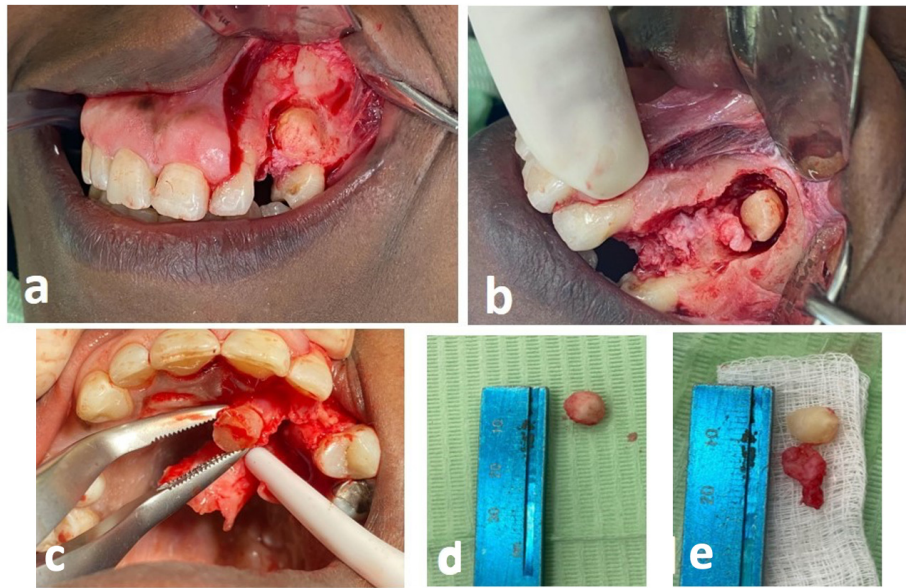

Figure 3. Intra-operative clinical picture showing surgical procedures to extract impacted maxillary left canine, supernumerary and odontoma **a)** Labial approach to expose the odontoma. **b)** Exposing the supernumerary tooth **c)** Palatal approach to extract the impacted maxillary left canine **d&e)** Measuring size of odontoma, supernumerary tooth and follicular tissue.

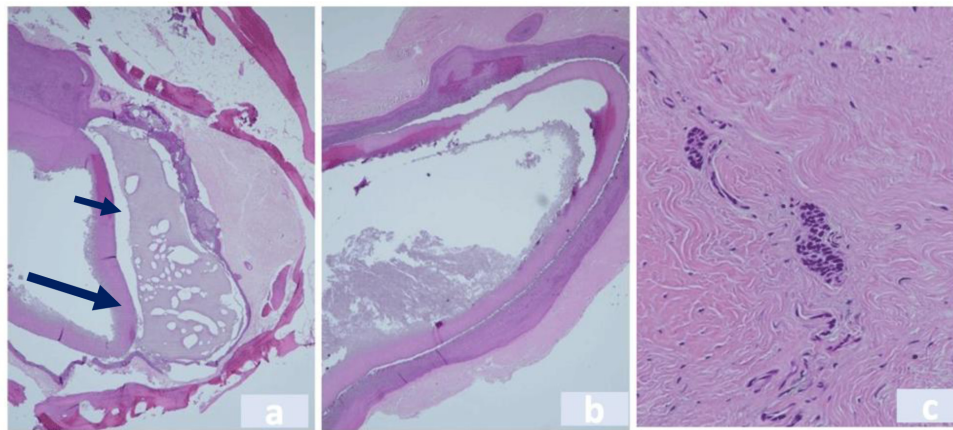

Figure 4. Histopathologic examination of the excised mass showed a tooth-like structure with dentin (long arrow), and enamel matrix (short arrow) confirming the diagnosis of compound odontoma (Figure 4 a,b). Histological examination for the soft tissue mass showed odontogenic epithelial lamina arranged in islands and cords and surrounded by collagenous connective tissue which confirms the diagnosis of gubernacular tissue (Figure 4c) (100X)

Histological examination for the soft tissue mass showed epithelial lamina surrounded by collagenous connective tissue which confirms the diagnosis of gubernacular tissue (Figure 4c).

Discussion

Odontoma is a benign tumour that is usually asymptomatic, diagnosed clinically through routine radiographic examinations, or when investigating other events such as the delayed eruption of

permanent teeth, or ectopic position of teeth¹²⁻¹⁴, as is the case in our findings.

Odontomas are mostly located at the anterior maxilla and associated primarily with permanent teeth, although they can also be associated with deciduous teeth and also can be associated with some complications such as impacted teeth, as in the present case, maxillary sinus complications¹⁵⁻¹⁸ or/and cystic

association¹⁹. Due to its rare recurrence, conservative surgical excision is the treatment of choice for odontomas^{8,20}

Supernumerary teeth occur most frequently at the anterior midline, causing malposition of neighboring teeth or preventing their eruption^{1,6,21}. Occasionally, supernumerary teeth may be associated with some developmental syndromes like, cleidocranial dysostosis, Down's syndrome, Apert syndrome and Gardner's syndrome²²

In the present case, the supernumerary tooth was non-syndromic, incompletely formed, and it was extracted along with the impacted canine and odontoma.

Panoramic and periapical radiographs are conventional two-dimensional radiographic techniques which are widely available and are frequently used for multiple diagnostic purposes like detection of impaction, odontoma, bone loss and various intraosseous lesions. Nevertheless, these radiographs have various limitations in revealing the buccolingual relationship, and presence of superimposition, also having geometric inaccuracy²³. In the current case, we primarily detect the presence of impaction of a supernumerary tooth and odontoma through panoramic and periapical radiograph.

CBCT is an advanced 3D imaging modality that offers precise localization and detection of the spatial relationships of any dental structure with the surroundings, also it lessens the radiation dose in comparison with conventional CT and delivers high spatial resolution²⁴. In our case, we used CBCT for 3D localization of the odontoma, impacted canine and supernumerary tooth before surgical removal^{24,25}.

The role of gubernacular cord (GC) and the canal in tooth eruption is not clear, although it has been suggested that it may have a central role in inducing normal tooth eruption as it constitutes a pathway from the dental follicle to the gingiva for the eruption of permanent teeth¹¹. Oda M. *et al.*²⁶ suggested that the presence of and contact with the gubernacular tract (GT) should be added as a characteristic CT finding of some types odontogenic masses including dentigerous cysts, calcifying odontogenic cysts (Gorlin Cyst), odontomas, Adenomatoid Odontogenic Tumor and perhaps others. Moreover, they concluded that dentists should pay more attention to the association between the GT and odontogenic masses^{26,27}. Our case demonstrated an association between the GT and the odontoma where the odontoma was inside the GT of the supernumerary tooth with the same spatial relationship in agreement with Oda M. *et al.*²⁶ which reports that the majority of odontoma cases

(about 70%) detected with CBCT were inside the GT of the unerupted teeth (Figure 2d). Also, Oda M. *et al.*²⁶ reported that the presence of GT helped in differentiating complex odontomas from bone dysplasia and cemento-ossifying fibromas.

Moreover, Ide F *et al.* 2011²⁸ stated that the Gubernacular cord may act as a source of epithelial remnants of the dental lamina which could be the basis of the development of some odontogenic tumors and/or cysts. Thus, the identification of imaging features of GT in CBCT may assist in the diagnosis of odontogenic cysts and tumors.

Furthermore, oda *et al.*²⁹ found that the continuity of the pathological lesion with the GT could be a characteristic differentiating imaging feature between some types of odontogenic and non-odontogenic tumors as this continuity was detected in CT of almost all of the odontogenic lesions (93.7%) in this study.

This was in harmony with our study, where during surgery, it was apparent that the GT was contiguous with the supernumerary follicle, suggesting that the GT was guiding the eruption of the supernumerary tooth, but the development of the odontoma prevented its eruption. Gaêta-Araujo H *et al.* reported that the most communal attachment site of GC was to the occlusal side of the dental sac of the unerupted tooth (93.2%) and was classified as a usual attachment. These findings were in agreement with our case, where we also found the GT to be attached to the occlusal aspect of the dental sac of the supernumerary tooth²⁷.

Conclusion

The dentist should be aware of the probability of a close relationship between the development of odontoma and presence of the gubernacular tract, which could be used as a future radiographic diagnostic criterion of an odontoma. Also, we recommend that more studies to be performed in this field to deeply analyze imaging characteristics of GT and its spatial association with various pathological lesions in the future.

Consent

Written informed consent for publication of their clinical details and clinical images was obtained from the patient.

Data availability

Underlying data

All data underlying the results are available as part of the article and no additional source data are required.

References

- Krichen G, Hentati H, Hadhri R, *et al.*: **Odontoma associated with supernumerary and impacted teeth.** 2013; 1(4): 47–52. [Reference Source](#)
- Suluk-Tekkesin M, Wright JM: **The world health organization classification of odontogenic lesions: a summary of the changes of the 2017 (4th) edition.** *Turk Patoloji Derg.* 2018; 34(1). [PubMed Abstract](#) | [Publisher Full Text](#)
- Barnes L, Eveson JW, Reichart P, *et al.*: **Pathology and Genetics of Head and**

- Neck Tumours.** Accessed January 8, 2020.
[Reference Source](#)
4. Silva Gomes Ferreira PH, Ferreira S, Faverani LP, et al.: **Compound Odontoma in a Pediatric Patient With Aspects Similar to Complex Odontoma.** *J Craniofac Surg.* 2015; **26**(4): 1429–1431.
[PubMed Abstract](#) | [Publisher Full Text](#)
 5. Kaneko M, Fukuda M, Sano T, et al.: **Microradiographic and microscopic investigation of a rare case of complex odontoma.** *Oral Surg Oral Med Oral Pathol Oral Radiol Endod.* 1998; **86**(1): 131–134.
[PubMed Abstract](#) | [Publisher Full Text](#)
 6. Rajendran R: **Shafer's Textbook Of Oral Pathology (6th Edition).** Elsevier India; 2009.
[Reference Source](#)
 7. Isola G, Cicciù M, Fiorillo L, et al.: **Association Between Odontoma and Impacted Teeth.** *J Craniofac Surg.* 2017; **28**(3): 755–758.
[PubMed Abstract](#) | [Publisher Full Text](#)
 8. Hupp JR, Tucker MR, Ellis E: **Contemporary Oral and Maxillofacial Surgery.** 7th ed. Elsevier; 2018.
[Reference Source](#)
 9. Hodson JJ: **The gubernaculum dentis.** *Dent Pract Dent Rec.* 1971; **21**(12): 423–428.
[PubMed Abstract](#)
 10. Cahill DR, Marks SC Jr: **Tooth eruption: evidence for the central role of the dental follicle.** *J Oral Pathol.* 1980; **9**(4): 189–200.
[PubMed Abstract](#) | [Publisher Full Text](#)
 11. Ferreira DCA, Fumes AC, Consolaro A, et al.: **Gubernacular cord and canal - does these anatomical structures play a role in dental eruption? 5.**
[Reference Source](#)
 12. Choudhary PJ, Gharote HP, Hegde K, et al.: **Compound Odontoma Associated with Impacted Teeth: A Case Report.** 2014; **1**(3): 12.
[Reference Source](#)
 13. Alam MK: **Management of bilateral impacted maxillary canines (BIMC): open surgical exposure and orthodontic traction.** *Bangladesh J Med Sci.* 2019; **19**(1): 169–173.
[Publisher Full Text](#)
 14. Silva Dos Santos SR, Brando Mendes F, Da Silva TE, et al.: **Odontoma Compound Preventing Dental Eruption and Start of Orthodontic Treatment: Case Report.** *Braz J Surg Clin Res.* 2016; **17**(3): 18–23.
[Reference Source](#)
 15. Bereket C, Çakır-Özkan N, Şener İ, et al.: **Complex and compound odontomas: Analysis of 69 cases and a rare case of erupted compound odontoma.** *Niger J Clin Pract.* 2015; **18**(6): 726–730.
[PubMed Abstract](#) | [Publisher Full Text](#)
 16. Hisatomi M, Asaumi JI, Konouchi H, et al.: **A case of complex odontoma associated with an impacted lower deciduous second molar and analysis of the 107 odontomas.** *Oral Dis.* 2002; **8**(2): 100–105.
[PubMed Abstract](#) | [Publisher Full Text](#)
 17. Acton CH, Savage NW: **Odontomes and their behaviour: a review.** *Aust Dent J.* 1987; **32**(6): 430–435.
[PubMed Abstract](#) | [Publisher Full Text](#)
 18. Singer SR, Mupparapu M, Milles M, et al.: **Unusually large complex odontoma in maxillary sinus associated with unerupted tooth. Report of case and review of literature.** *N Y State Dent J.* 2007; **73**(4): 51–53.
[PubMed Abstract](#)
 19. Sales M, Cavalcanti M: **Complex odontoma associated with dentigerous cyst in maxillary sinus: case report and computed tomography features.** *Dentomaxillofacial Radiol.* 2009; **38**(1): 48–52.
[PubMed Abstract](#) | [Publisher Full Text](#)
 20. **Oral and Maxillofacial Pathology - 4th Edition.** Accessed March 2, 2020.
[Reference Source](#)
 21. Nagaraj K, Upadhyay M, Yadav S: **Impacted maxillary central incisor, canine, and second molar with 2 supernumerary teeth and an odontoma.** *Am J Orthod Dentofacial Orthop.* 2009; **135**(3): 390–399.
[PubMed Abstract](#) | [Publisher Full Text](#)
 22. Mangalekar SB, Ahmed T, Zakirulla M, et al.: **Molariform Mesiodens in Primary Dentition.** *Case Rep Dent.* 2013; **2013**: 750107.
[PubMed Abstract](#) | [Publisher Full Text](#) | [Free Full Text](#)
 23. Alqerban A, Jacobs R, Fieuws S, et al.: **Comparison of two cone beam computed tomographic systems versus panoramic imaging for localization of impacted maxillary canines and detection of root resorption.** *Eur J Orthod.* 2011; **33**(1): 93–102.
[PubMed Abstract](#) | [Publisher Full Text](#)
 24. Gürler G, Delilibasi C, Aydin K: **Evaluation of Unerupted Odontomas With Cone Beam Computed Tomography (CBCT).** *J Int Dent Sci.* 2016; **2**(1): 36–42.
[Reference Source](#)
 25. Kapila SD, Nervina JM: **CBCT in orthodontics: assessment of treatment outcomes and indications for its use.** *Dentomaxillofacial Radiol.* 2015; **44**(1): 20140282.
[PubMed Abstract](#) | [Publisher Full Text](#) | [Free Full Text](#)
 26. Oda M, Miyamoto I, Nishida I, et al.: **A spatial association between odontomas and the gubernaculum tracts.** *Oral Surg Oral Med Oral Pathol Oral Radiol.* 2016; **121**(1): 91–95.
[PubMed Abstract](#) | [Publisher Full Text](#)
 27. Gaëta-Araujo H, da Silva MB, Tirapelli C, et al.: **Detection of the gubernacular canal and its attachment to the dental follicle may indicate an abnormal eruption status.** *Angle Orthod.* 2019; **89**(5): 781–787.
[PubMed Abstract](#) | [Publisher Full Text](#)
 28. Ide F, Mishima K, Kikuchi K, et al.: **Development and Growth of Adenomatoid Odontogenic Tumor Related to Formation and Eruption of Teeth.** *Head Neck Pathol.* 2011; **5**(2): 123–132.
[PubMed Abstract](#) | [Publisher Full Text](#) | [Free Full Text](#)
 29. Oda M, Nishida I, Miyamoto I, et al.: **Significance and usefulness of imaging characteristics of gubernaculum tracts for the diagnosis of odontogenic tumors or cysts.** *PLoS One.* 2018; **13**(7): e0199285.
[PubMed Abstract](#) | [Publisher Full Text](#) | [Free Full Text](#)

Open Peer Review

Current Peer Review Status:   

Version 2

Reviewer Report 15 March 2021

<https://doi.org/10.5256/f1000research.54718.r80302>

© 2021 **Panta P.** This is an open access peer review report distributed under the terms of the [Creative Commons Attribution License](#), which permits unrestricted use, distribution, and reproduction in any medium, provided the original work is properly cited.



Prashanth Panta

Department of Oral Medicine and Radiology, MNR Dental College and Hospital, Sangareddy, Telangana, India

The revisions have addressed all posted queries, and the improved version is a good read.

Competing Interests: No competing interests were disclosed.

Reviewer Expertise: Oral medicine and radiology.

I confirm that I have read this submission and believe that I have an appropriate level of expertise to confirm that it is of an acceptable scientific standard.

Reviewer Report 26 February 2021

<https://doi.org/10.5256/f1000research.54718.r80301>

© 2021 **Bologna-Molina R.** This is an open access peer review report distributed under the terms of the [Creative Commons Attribution License](#), which permits unrestricted use, distribution, and reproduction in any medium, provided the original work is properly cited.



Ronell Bologna-Molina

¹ Molecular Pathology Area, School of Dentistry, Universidad de la República, Montevideo, Uruguay

² Universidad Juárez del Estado de Durango, Durango, Mexico

I thank the authors for their effort and for accepting suggestions to improve the article.

Competing Interests: No competing interests were disclosed.

Reviewer Expertise: Oral Pathology, Histopathology, Oral Medicine

I confirm that I have read this submission and believe that I have an appropriate level of expertise to confirm that it is of an acceptable scientific standard.

Version 1

Reviewer Report 04 February 2021

<https://doi.org/10.5256/f1000research.29393.r77029>

© 2021 Bologna-Molina R. This is an open access peer review report distributed under the terms of the [Creative Commons Attribution License](#), which permits unrestricted use, distribution, and reproduction in any medium, provided the original work is properly cited.



Ronell Bologna-Molina 

¹ Molecular Pathology Area, School of Dentistry, Universidad de la República, Montevideo, Uruguay

² Universidad Juárez del Estado de Durango, Durango, Mexico

It is a clear, simple and interesting article, easily understood by the reader. The authors describe a rare case of an odontoma in the anterior left side of the maxilla associated with an impacted canine and supernumerary tooth with a governmental canal.

There are some points that could improve the quality of the article:

- a) The x-ray image is not clearly representative of a composite odontoma, it could also be a complex odontoma. Due to the aforementioned, I suggest that in the histopathological image 4a and 4b) the authors mark and mark each dental tissue that makes up the odontoma (dentin, enamel, cementum). In image 4c, the authors should put the following description: It is observed odontogenic epithelium arranged in islands and cords surrounded by mature connective tissue, suggesting the presence of epithelial lamina surrounded by collagenous. Please indicate the magnification of the image (for example 50X, 100X or 400X).
- b) The reviewer suggests (in the discussion section) to go deeper into the imaging of the gubernacular tract with CBCT and the presence of odontomas or odontogenic tumors, I suggest reading in this article: Chaudhry and Sobti (2020¹).
- c) I believe that the conclusion paragraph that says "The dentist should also be aware of the probability of a close relationship between the development of odontoma and the presence of the governmental tract, which in future could be used as a radiographic diagnostic criterion of an odontoma" is very ambitious. I suggest that the authors clearly explain why they believe that it could become a radiographic criterion for an odontoma and/or not for another odontogenic tumor that has the presence of mineralized tissue.

Minor points:

- In the case report section, the authors describe the patient in the following way: "A 47-year old house wife - of African origin -" I think that this data is not important for the clinical case, I suggest describing only; "A 47-year old female ...".

References

1. Chaudhry A, Sobti G: Imaging characteristics of Gubernacular Tract on CBCT- A pictorial review. *Oral Radiol.* 2020. [PubMed Abstract](#) | [Publisher Full Text](#)

Is the background of the case's history and progression described in sufficient detail?

Yes

Are enough details provided of any physical examination and diagnostic tests, treatment given and outcomes?

Yes

Is sufficient discussion included of the importance of the findings and their relevance to future understanding of disease processes, diagnosis or treatment?

Partly

Is the case presented with sufficient detail to be useful for other practitioners?

Partly

Competing Interests: No competing interests were disclosed.

Reviewer Expertise: Oral Pathology, Histopathology, Oral Medicine

I confirm that I have read this submission and believe that I have an appropriate level of expertise to confirm that it is of an acceptable scientific standard, however I have significant reservations, as outlined above.

Author Response 13 Feb 2021

Lubna Elsayed, Suez Canal University, Ismailia, Egypt

- **a)** *The x-ray image is not clearly representative of a composite odontoma, it could also be a complex odontoma. Due to the aforementioned, I suggest that in the histopathological image 4a and 4b) the authors mark and mark each dental tissue that makes up the odontoma (dentin, enamel, cementum). In image 4c, the authors should put the following description: It is observed odontogenic epithelium arranged in islands and cords surrounded by mature connective tissue, suggesting the presence of epithelial lamina surrounded by collagenous. Please indicate the magnification of the image (for example 50X, 100X or 400X).*
- **Response a:** thanks for your opinion, it was considered and added (changes were added to the newly submitted version of manuscript).
- **b)** *The reviewer suggests (in the discussion section) to go deeper into the imaging of the*

gubernacular tract with CBCT and the presence of odontomas or odontogenic tumors, I suggest reading in this article: Chaudhry and Sobti (2021).

- **Response b:** Thanks for your recommendation and the suggested paper was very valuable.
- **c)** *I believe that the conclusion paragraph that says "The dentist should also be aware of the probability of a close relationship between the development of odontoma and the presence of the gubernacular tract, which in future could be used as a radiographic diagnostic criterion of an odontoma" is very ambitious. I suggest that the authors clearly explain why they believe that it could become a radiographic criterion for an odontoma and/or not for another odontogenic tumor that has the presence of mineralized tissue.*
- **Response c:**
Thanks and a paragraph was added in the discussion to explain the role of GT in differentiating between odontogenic and non-odontogenic lesions based on previous studies.

Minor points:

- *In the case report section, the authors describe the patient in the following way: "A 47-year old housewife - of African origin -" I think that this data is not important for the clinical case, I suggest describing only; "A 47-year old female ...".*

Response for minor point:

The recommendation was considered and changes were made, although it was a request by the editor.

Competing Interests: No competing interests were disclosed.

Reviewer Report 02 February 2021

<https://doi.org/10.5256/f1000research.29393.r78510>

© 2021 **Panta P.** This is an open access peer review report distributed under the terms of the [Creative Commons Attribution License](#), which permits unrestricted use, distribution, and reproduction in any medium, provided the original work is properly cited.



Prashanth Panta

Department of Oral Medicine and Radiology, MNR Dental College and Hospital, Sangareddy, Telangana, India

Odontoma is a common clinical entity and is often spotted on dental radiographs taken to inspect missing permanent teeth. However, this report's merit lies in the CBCT demonstration of an odontoma within the 'gubernacular canal' (GC)-a finding less frequently spotted on radiographs. Although vital in tooth eruption, GC goes unnoticed in dental radiographs due to a lack of focus on this crucial anatomical landmark. As rightly suggested by few previous authors and the authors of this report, this typical association could aid the radiographic diagnosis of odontoma. Because odontomas are closely associated with GC, they cause delayed/failure of eruption of the

underlying permanent tooth. Since many clinicians may still be unaware of some of these aspects, more technical reports are necessary for this direction. The current report by Lubna K. Elsayed *et al.* fills this gap.

Here are a few recommendations which could improve the manuscript:

1. The 'A 47-year old housewife – of African origin presented' can be modified as 'A 47-year old female – of African origin presented'
2. Supernumerary tooth and odontoma are also associated with syndromes. If the patient is non-syndromic, the phrase, 'an otherwise healthy and non-syndromic patient,' can be added to the case history section. A brief discussion on the syndromes associated with odontomas and supernumerary teeth may be a valuable addition to this report.
3. In the conclusion section, the sentence "Thus, early detection and management of odontomas can help correct any dental irregularity and avoid further complications" has been included. When odontomas are asymptomatic entities and discovered incidentally during radiographic surveys taken for evaluation of missing permanent teeth, how is early detection achievable? Consider adding some info regarding the same and mention which are the further complications.
4. Since the report mainly circles around GC, the conclusion paragraph could straightaway focus on the GC-odontoma connection. Consider avoiding conventional odontoma literature in conclusion. The below paragraph seems to be fitting:

'The dentist should be aware of the probability of a close relationship between the development of odontoma and presence of the gubernacular tract, which could be used as a radiographic diagnostic criterion of an odontoma.'
5. The discussion section can also include a brief review of *odontoma-GC literature* and *appropriate differential diagnosis*.
6. To avoid hype, the word 'unusual' can be removed from the title. The title 'Association of the gubernacular canal, supernumerary tooth, and odontoma with an impacted canine on cone-beam computed tomography' seems fitting.

Is the background of the case's history and progression described in sufficient detail?

Yes

Are enough details provided of any physical examination and diagnostic tests, treatment given and outcomes?

Yes

Is sufficient discussion included of the importance of the findings and their relevance to future understanding of disease processes, diagnosis or treatment?

Yes

Is the case presented with sufficient detail to be useful for other practitioners?

Yes

Competing Interests: No competing interests were disclosed.

Reviewer Expertise: Oral medicine and radiology.

I confirm that I have read this submission and believe that I have an appropriate level of expertise to confirm that it is of an acceptable scientific standard, however I have significant reservations, as outlined above.

Author Response 13 Feb 2021

Lubna Elsayed, Suez Canal University, Ismailia, Egypt

- **Recommendation 1:** *The 'A 47-year old housewife – of African origin presented' can be modified as 'A 47-year old female – of African origin presented'*

Answer: Thanks for the recommendation and the change is accepted, although it was a request of the editor to mention "occupation".

- **Recommendation 2:** *Supernumerary tooth and odontoma are also associated with syndromes. If the patient is non-syndromic, the phrase, 'an otherwise healthy and non-syndromic patient,' can be added to the case history section. A brief discussion on the syndromes associated with odontomas and supernumerary teeth may be a valuable addition to this report.*

Answer: Thanks for your opinion, it was considered.

- **Recommendation 3:** *In the conclusion section, the sentence "Thus, early detection and management of odontomas can help correct any dental irregularity and avoid further complications" have been included. When odontomas are asymptomatic entities and discovered incidentally during radiographic surveys taken for evaluation of missing permanent teeth, how is early detection achievable? Consider adding some info regarding the same and mention which are the further complications.*

Answer: Thanks for the suggestion and further complications were added to the discussion section

- **Recommendation 4:** *Since the report mainly circles around GC, the conclusion paragraph could straightaway focus on the GC-odontoma connection. Consider avoiding conventional odontoma literature in conclusion.*

Answer: Thanks for the valuable comment and the recommended phrase was added to the conclusion section.

- **Recommendation 5:** *The discussion section can also include a brief review of odontoma-GC literature and appropriate differential diagnosis.*

Answer: Thanks for the comment and the suggestion was considered and added to the discussion section.

- **Recommendation 6:** *To avoid hype, the word 'unusual' can be removed from the title. The title 'Association of the gubernacular canal, supernumerary tooth, and odontoma with an impacted canine on cone-beam computed tomography' seems fitting.*

Answer: Thanks for the suggestion and it was considered.

Competing Interests: No competing interests were disclosed.

Reviewer Report 17 November 2020

<https://doi.org/10.5256/f1000research.29393.r72618>

© 2020 Amer H. This is an open access peer review report distributed under the terms of the [Creative Commons Attribution License](#), which permits unrestricted use, distribution, and reproduction in any medium, provided the original work is properly cited.



Hatem W. Amer 

Oral and Maxillo-facial Pathology Department, Faculty of Dentistry, Cairo University, Cairo, Egypt

The introduction is well written. The methodology and approach to diagnosis was systematic and the discussion was fruitful. It would have been more fulfilling to provide more past literature about the case and to discuss how the gubernacular canal could affect differential diagnosis both radiographically and histologically. All in all I found it very interesting.

Is the background of the case's history and progression described in sufficient detail?

Yes

Are enough details provided of any physical examination and diagnostic tests, treatment given and outcomes?

Yes

Is sufficient discussion included of the importance of the findings and their relevance to future understanding of disease processes, diagnosis or treatment?

Yes

Is the case presented with sufficient detail to be useful for other practitioners?

Yes

Competing Interests: No competing interests were disclosed.

Reviewer Expertise: Oral and maxillofacial pathology

I confirm that I have read this submission and believe that I have an appropriate level of expertise to confirm that it is of an acceptable scientific standard.

Author Response 13 Feb 2021

Lubna Elsayed, Suez Canal University, Ismailia, Egypt

Thank you for your valuable comments and we appreciate your recommendations, and they were considered, a brief description about how the gubernacular canal could affect differential diagnosis both radiographically and histologically was added to the discussion section.

Competing Interests: No competing interests were disclosed.

Author Response 23 Feb 2021

Lubna Elsayed, Suez Canal University, Ismailia, Egypt

Thank you for your valuable comments, and your recommendations were considered as we added more literature about similar cases and a discussion about how the gubernacular canal could affect differential diagnosis both radiographically and histologically was added in the discussion section.

Competing Interests: No competing interests were disclosed.

The benefits of publishing with F1000Research:

- Your article is published within days, with no editorial bias
- You can publish traditional articles, null/negative results, case reports, data notes and more
- The peer review process is transparent and collaborative
- Your article is indexed in PubMed after passing peer review
- Dedicated customer support at every stage

For pre-submission enquiries, contact research@f1000.com

F1000Research