



# Cerebral venous sinus thrombosis associated with COVID-19: a case series and literature review

Vahid Reza Ostovan<sup>1</sup> · Razieh Foroughi<sup>1</sup> · Mahtab Rostami<sup>1</sup> · Mostafa Almasi-Dooghaee<sup>2</sup> · Manouchehr Esmaili<sup>3</sup> · Ali Akbar Bidaki<sup>1</sup> · Zahra Behzadi<sup>1</sup> · Farzane Farzadfar<sup>1</sup> · Hoda Marbooti<sup>1</sup> · Abbas Rahimi-Jaberi<sup>1</sup> · Maryam Poursadeghfard<sup>1</sup> · Nima Fadakar<sup>1</sup> · Mahnaz Bayat<sup>1</sup> · Maryam Owjifard<sup>1</sup> · Mohammad Saied Salehi<sup>1</sup> · Seyedeh Shaghayegh Zafarmand<sup>1</sup> · Farzad Mardi<sup>3</sup> · Anahid Safari<sup>4</sup> · Shima Shahjouei<sup>5</sup> · Ashkan Mowla<sup>6</sup> · Mahmoud Reza Azarpazhooh<sup>7</sup> · Ramin Zand<sup>8</sup> · Etrat Hooshmandi<sup>1</sup> · Afshin Borhani-Haghighi<sup>1</sup>

Received: 17 November 2020 / Revised: 4 February 2021 / Accepted: 5 February 2021 / Published online: 22 February 2021  
© Springer-Verlag GmbH, DE part of Springer Nature 2021

## Abstract

**Background** Since the emergence of COVID-19 pandemic, several cases of cerebral venous sinus thrombosis (CVST) have been reported in SARS-CoV-2 infected individuals.

**Methods** Consecutive patients with documented SARS-CoV-2 infection, as well as clinical and radiological characteristics of CVST, were reported from three teaching hospitals in the South West, North West, and the center of Iran between June and July 2020. We also searched the abstract archives until the end of August 2020 and gathered 28 reported cases. The diagnostic criteria for SARS-CoV-2 infection were determined according to SARS-CoV-2 detection in oropharyngeal or nasopharyngeal samples in clinically suspected patients. Demographics, prominent COVID-19 symptoms, confirmatory tests for SARS-CoV-2 infection diagnosis, the interval between the diagnosis of SARS-CoV-2 infection and CVST, clinical and radiological features of CVST, therapeutic strategies, CVST outcomes, rate of hemorrhagic transformation, and mortality rate were investigated.

**Results** Six patients (31–62 years-old) with confirmed CVST and SARS-CoV-2 infection were admitted to our centers. Four patients had no respiratory symptoms of SARS-CoV-2 infection. Five patients developed the clinical manifestations of CVST and SARS-CoV-2 infection simultaneously. Three patients had known predisposing factors for CVST. Despite receiving CVST and SARS-CoV-2 infection treatments, four patients died. SARS-CoV-2 associated CVST patients were older (49.26 vs. 37.77 years-old), had lower female/male ratio (1.42 vs. 2.19), and higher mortality rate (35.29% vs. 6.07%) than CVST not associated with COVID-19.

**Conclusions** The role of SARS-CoV-2 as a “cause” versus an “additive contributor” remains to be elucidated. Practitioners should be aware of the possibility of CVST in SARS-CoV-2 infection.

**Keywords** SARS-CoV-2 · COVID-19 · Coronavirus · Sinus thrombosis · Intracranial · Stroke

---

Vahid Reza Ostovan, Razieh Foroughi, and Mahtab Rostami have contributed equally to this work and should be considered as co-first authors.

✉ Etrat Hooshmandi  
ehoshmandi@gmail.com

✉ Afshin Borhani-Haghighi  
neuro.ab@gmail.com

Extended author information available on the last page of the article

## Introduction

Cerebral venous sinus thrombosis (CVST) is far less common than arterial stroke [1]; however, it occupies a prominent place in the field of cerebrovascular medicine due to the involvement of young adults and women of reproductive age [2, 3]. Furthermore, acute-phase survival and favorable long-term prognosis depend strongly on receiving prompt and adequate treatment. This makes early diagnosis of CVST tremendously important [4].

Since the emergence of the Coronavirus Disease 2019 (COVID-19) pandemic, non-respiratory manifestations of

the disease like neurological manifestations [5] and thrombotic events have been progressively appreciated. Although there are some case reports and one case series [6–18] showing the association of the CVST and Severe Acute Respiratory Syndrome Coronavirus 2 (SARS-CoV-2) infection, the data about diagnosis and prognosis in this association are still limited. We investigated the demographic, clinical, radiological, and prognostic characteristics of this association to improve the diagnosis and treatment of patients with CVST and COVID-19.

## Methods

Consecutive patients with documented SARS-CoV-2 infection, as well as clinical and radiological characteristics of CVST, were recruited from three teaching hospitals in the Southwest, Northwest, and the center of Iran between June and July 2020. Only patients with either simultaneous CVST and COVID-19 presentation or CVST within two weeks of the typical presentations of COVID-19 were included. Patients who were admitted to the hospital with a diagnosis of CVST and developed COVID-19 as a nosocomial infection were excluded.

The diagnostic criteria for COVID-19 were determined according to SARS-CoV-2 detection in oropharyngeal or nasopharyngeal samples in clinically suspected patients [19]. CVST diagnosis was performed according to the American Heart Association/American Stroke Association statement [20]. Criteria for the diagnosis of CVST were the presence of relevant neurological syndromes (headache, intracranial hypertension, focal neurologic deficits, and/or encephalopathic states), and radiological confirmation (computed tomography (CT), CT venography, brain magnetic resonance imaging (MRI), and/or MR venography). Patients, whose manifestations could be better explained by any other neurological diseases were excluded.

We collected a wide range of variables including, sociodemographic and vascular risk factors. We also assessed COVID-19 symptoms, confirmatory tests for SARS-CoV-2 infection diagnosis, the interval between the clinical suspicion of SARS-CoV-2 infection and CVST onset. Clinical and radiological characteristics of CVST, including areas of involvement, therapeutic strategies, and outcomes were collected for all cases.

The possible predisposing factors for CVST were categorized into hormone-related causes (pregnancy, post-partum and oral contraceptive use), dehydration (including religious fasting), obesity, mechanical and traumatic causes, infections rather than SARS-CoV-2, hereditary thrombophilia (particularly proteins C and S deficiency, factor V Leiden, antithrombin III deficiency, hyperhomocysteinemia), malignancies, hematologic disorders (particularly sickle cell

disease and paroxysmal nocturnal hemoglobinuria), inflammatory disorders (collagen vascular diseases, Behcet disease, vasculitis, inflammatory bowel disease), drug-induced, multifactorial, and idiopathic.

We also searched the abstract archives including PubMed, Web of Science, Scopus, and Google Scholar published until the end of August 2020. Searches were conducted using the following MeSH terms: “SARS-CoV-2”, “COVID-19”, “Coronavirus”, “Sinus Thrombosis”, and “Intracranial” and relevant full texts were found. At the end, we compared the cumulative data, which refer to data of SARS-CoV-2 associated CVST cases, with previous non-COVID-19 CVST studies.

This study was approved by the ethics committee and institutional review board of Shiraz University of Medical Sciences (IR.sums.rec.1399–235).

## Results

Eight patients were initially recruited. In two patients, a diagnosis of SARS-CoV-2 infection was suspected due to the presence of pathognomonic findings in chest high-resolution computerized tomography or the presence of SARS-CoV-2-specific IgM antibody. For the sake of the highest specificity, these patients were excluded. Six patients with CVST and SARS-CoV-2 infection were presented. Demographics, main COVID-19 symptoms, confirmatory tests for COVID-19 diagnosis, the interval between the clinical suspicion to COVID-19 and the diagnosis of CVST, clinical and radiological characteristics of CVST, therapeutic strategies, and outcomes of patients with CVST associated with SARS-CoV-2 infection were investigated and presented in Table 1. Four out of six patients had no respiratory symptoms of SARS-CoV-2 infection. Five out of six patients had the clinical manifestations of CVST and SARS-CoV-2 infection, simultaneously. Three patients had known predisposing factors for CVST including pregnancy, protein C deficiency, and Hepatitis C. One patient had a previous history of CVST following an oral contraceptive usage. One patient was not a known case of systemic lupus erythematosus (SLE) or antiphospholipid antibody syndrome (APLS) but showed positive lupus anticoagulant during SARS-CoV-2 infection. Despite receiving CVST and COVID-19 treatments, four out of six patients died (between the day of admission until 21 days after admission). In two patients, death was primarily due to neurological deterioration and in two patients, death was primarily due to COVID-19. Endovascular intervention was performed for one of our patients; this proved to be futile despite initial recanalization. Case no.1, as an illustrative case, is presented in detail. The clinical vignettes of the other patients (case no. 2–6) were provided in the supplementary file.

**Table 1** Clinical features and outcomes of six patients with CVST correlated to COVID-19

Case no	Age (years)/ Sex/ location (region)	Time of COVID-19 presentation (month of 2020)	COVID-19 clinical symptoms*	Confirmatory COVID-19 results	COVID-19 clinical syndrome**	Baseline parenchymal lesions (Hemorrhagic or infarct)	CVST tempo***	Interval between COVID-19 and CVST (days)	CVST radiological features	CVST predisposing factors	Other thrombotic events	Significant thrombophilia laboratories	Treatment Strategy for COVID-19	CVST	Prognosis	Most probable cause of mortality	
1	62/Female/ south west of Iran	June	Non-respiratory	+	Suspicious due to sub-pleural bands	A	Yes (Hemorrhagic)	Subacute	0	Multiple sinuses, cortical veins	Lupus anticoagulant	DVT, suspicious MAT	Lymphopenia, Thrombocytopenia, Elevated CRP, Elevated D-dimer, Elevated LDH, Lupus	Antiviral Medications, Corticosteroid	Unfractionated Heparin, Thrombectomy, Neurosurgical Intervention (craniotomy, ventriculostomy)	Dead on 10 <sup>th</sup> day	CVST
2	68/Female/ Center of Iran	July	Non-respiratory	+	-	B	No	Subacute	0	Multiple sinuses	Protein C deficiency	PTE	Thrombocytopenia, Elevated CRP, Elevated LDH	Antiviral Medications, Hydroxychloroquine	Unfractionated Heparin	Dead on 21 <sup>th</sup> day	COVID-19
3	40/Male/ south west of Iran	July	Non-respiratory	+	+	A	Yes (Infarct)	Subacute	0	Multiple sinuses, cortical veins	Chronic hepatitis C	DVT	Elevated LDH	Con-servative Treatment	Unfractionated Heparin	Dead on 1 <sup>st</sup> day	COVID-19
4	46/Male/ north west of Iran	July	Respiratory, Non-respiratory	+	+	A	Yes (Hemorrhagic)	Acute	15	Cortical vein	Idiopathic	-	Thrombocytopenia, Elevated CRP, Elevated D-dimer, Elevated LDH	Antiviral Medications, Corticosteroid	Low Molecular Weight Heparin	Dead on 15 <sup>th</sup> day	CVST
5	32/Female/ South West of Iran	August	Non-respiratory	+	ND	A	Yes (Hemorrhagic)	Subacute	0	Deep veins	Pregnancy	-	Elevated CRP, Elevated D-dimer	Con-servative Treatment	Unfractionated Heparin	Alive after 2 months	NA

**Table 1** (continued)

Case no	Age (years)/ Sex/ location (region)	Time of COVID-19 presentation (month of 2020)	COVID-19 clinical symptoms*	Confirmatory COVID-19 results	CVST clinical syndrome**	Baseline parenchymal lesions (Hemorrhagic or infarct)	CVST tempo***	Interval between COVID-19 and CVST (days)	CVST radiological features	CVST predisposing factors	Other thrombotic events	Significant thrombophilia laboratories	Treatment Strategy for COVID-19	Prognosis	Most probable cause of mortality	
6	31/Female/ West of Iran	August	Respiratory, non-respiratory	+ Naso-pharyngeal Swap PCR + Chest HRCT	A	Yes (Hemorrhagic)	Subacute	0	Sphenoparietal sinus and superficial middle cerebral vein	Previous CVST	-	Lymphopenia, Elevated CRP, Elevated D-dimer	Antiviral Medications, Corticosteroid	Low	Alive after 2 months	NA

CVST cerebral venous sinus thrombosis, COVID-19 Coronavirus Disease 2019, PCR polymerase chain reaction, HRCT high-resolution computed tomography, ND not determined to be checked, DVT Deep venous thrombosis of lower extremities, MAT Mesenteric artery thrombosis, PTE pulmonary thromboembolism

\*Non-respiratory: (headache, malaise, neurological symptoms, decrease level of consciousness, gastrointestinal symptom)  
 \*\*CVST clinical syndrome: A—stroke-like: Brain Infarct with or without hemorrhagic transformation and focal neurologic deficit; B—encephalopathy syndrome with no brain infarct or raised intracranial pressure syndrome (RICP)

\*\*\*CVST Tempo: acute (<48 h); subacute (48 h to 30 days)

A cumulative data were defined as an amalgam of the current series and the previously reported CVST associated with COVID-19 cases [6–18]. A comparison between this cumulative data and some large-volume CVST studies performed before the COVID-19 pandemic [1, 3, 4, 21, 22], has been made (Table 3).

### Illustrative patient

A 62-year-old Iranian woman was admitted to the Emergency Department of Namazi Hospital, Shiraz, in the southern part of Iran in June 2020. She reported a 5-day history of a gradual and progressive throbbing right-sided occipital headache associated with nausea and vomiting. She developed blurred vision and left side weakness three days after the onset of headache.

Except for episodes of migraine headache, which were manageable with first-line analgesics, her medical or family history was unremarkable. Her family history did not indicate any potential prothrombotic conditions.

On arrival at the hospital, she was awake and oriented with a *Glasgow Coma Scale* (GCS) of 15 out of 15. Her vital signs and oxygen saturation were within normal limits. A neurological examination demonstrated bilateral papilledema, left-sided hemianopia, and left-sided hemiparesis. The plantar reflex was extensor on the left side.

Initial blood studies showed the following: white cell ( $8 \times 10^3/\mu\text{l}$ , with lymphocyte count 7.7%, normal:  $4\text{--}10 \times 10^3/\mu\text{l}$ ), hemoglobin (14.9 gm/dl, normal: 12–16 gm/dl), platelet ( $140 \times 10^3/\text{mm}^3$ , normal:  $150\text{--}450 \times 10^3/\text{mm}^3$ ), C-reactive protein (CRP) (40 mg/l, normal: 0–6 mg/l), erythrocyte sedimentation rate (ESR) (12 mm/hr, normal: 0–30 mm/hr), lactate dehydrogenase (LDH) (751 u/l, normal: < 480 u/l), ferritin level (144 ng/ml, normal: 4–204 ng/ml), D-dimer (> 10,000 ng/ml FEU, normal: up to 500 ng/ml FEU), and normal liver function test (LFT). Viral markers including human immunodeficiency virus (HIV), the hepatitis C virus (HCV) antibody and the hepatitis B surface antigen (HBs Ag) were negative.

Due to the COVID-19 pandemic and elevated CRP, real-time reverse-transcriptase polymerase chain reaction (RT-PCR) for SARS-CoV-2 using oropharyngeal/nasopharyngeal swabs and lung high-resolution computed tomography (HRCT) was performed. RT-PCR was positive and lung HRCT revealed bilateral lower lobes subpleural bands.

Spiral brain CT demonstrated a hemorrhagic venous infarct in the right parieto-occipital area associated with dense clot sign in the posterior part of the superior sagittal sinus (Fig. 1a). Brain MRI and MRV confirmed the diagnosis of CVST with displaying widespread thromboses in cortical veins, superior sagittal, transverse, and sigmoid sinuses (Fig. 1b–d). Consequently, the patient was promptly treated

**Fig. 1** **a** Axial non-enhanced spiral brain computed tomography (CT) scan shows a large hematoma with surrounding edema in the right parieto-occipital lobe (black thin arrows); Note the dense clot sign in the posterior part of the superior sagittal sinus, characteristic of thrombosis (white thick arrow). **b** Axial T2-weighted magnetic resonance (MR) image shows a large heterogeneous lesion with surrounding edema in the right parieto-occipital lobe (white thin arrows) associated with loss of signal void in the posterior region of the superior sagittal sinus (white thick arrow) suggestive of the venous sinus thrombosis with hemorrhagic venous infarction. **c** Axial contrast-enhanced T1-weighted MR image shows a filling defect in the posterior part of the superior sagittal sinus suggestive of thrombosis (white thick arrow). **d** Brain MR venography shows extensive thrombosis in the superior sagittal, right transverse, and sigmoid sinuses as well as the right internal jugular vein (white thin arrows)



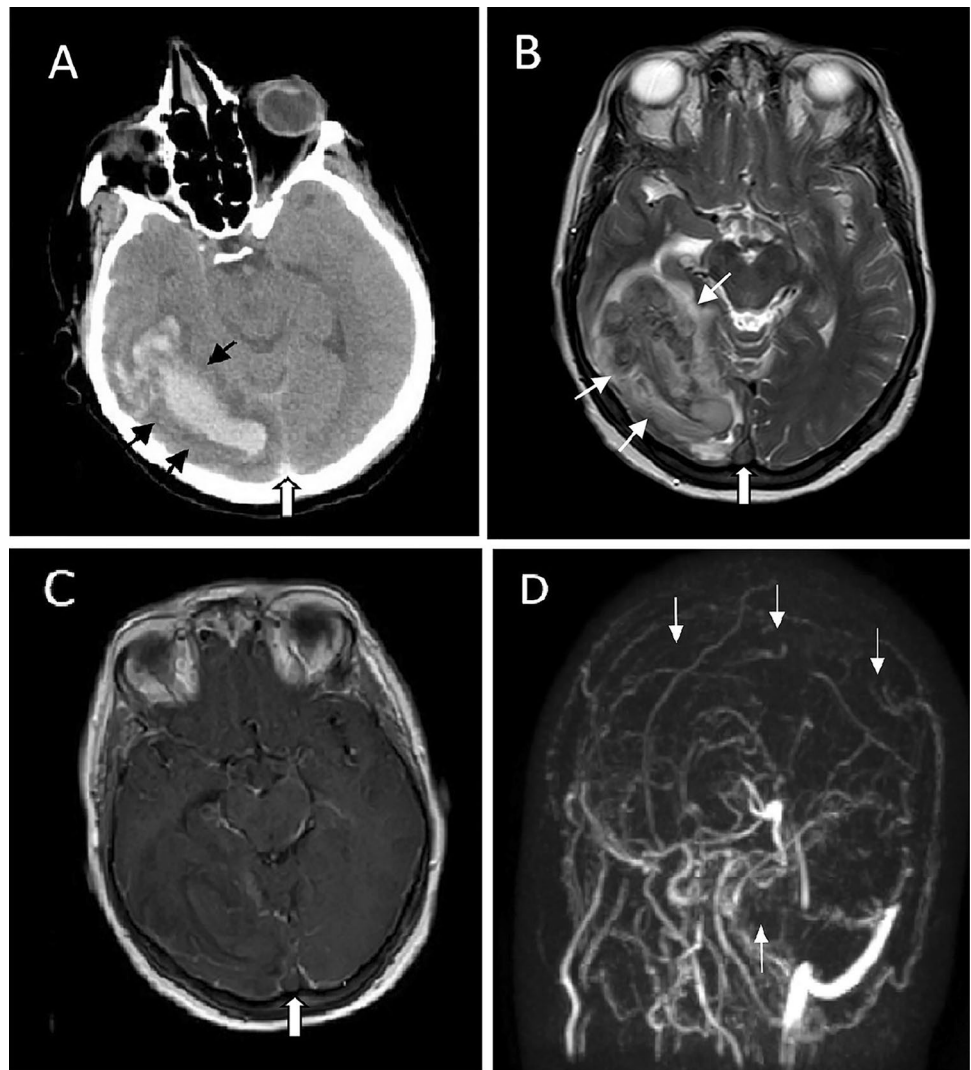

with unfractionated heparin 1000 units/hr as a continuous IV infusion, acetazolamide 250 mg P.O. twice daily, furosemide 20 mg P.O. twice daily, hypertonic saline (NaCl 5%) 1 vial IV q8h, lopinavir/ritonavir 400/100 mg P.O. twice daily, and dexamethasone 8 mg IV once daily.

On the 4th day of admission, despite receiving a therapeutic dose of anticoagulant, she was still suffering from a severe headache and developed an altered mental status. The subsequent brain CT showed slight hematoma expansion and aggravation of the brain edema. Intrasinus thrombolysis and mechanical thrombectomy were considered for her. Recombinant tissue plasminogen activator (rTPA) 20 mg was infused slowly into the superior sagittal sinus followed by manual thrombosuction with a satisfactory result. However, despite the initial recanalization, her clinical condition deteriorated within the next two days. She developed a decreased level of consciousness (GCS 8 out of 15) and gasping respiration. Afterward, she developed sustained metabolic acidosis. Mesenteric artery thrombosis could be

one of the differential diagnoses; however, mesenteric artery CT angiography could not be performed owing to her poor condition.

On the 7th day of admission, she became febrile (T: 38.5 °C) and blood culture was positive for enterobacter species. Ampisulbactam 3 gr IV q8h and vancomycin 1 gr IV q12h were administered. Due to the right-sided leg swelling and significant size difference between right and left calves' circumference, a color doppler ultrasound of both lower extremities was performed which revealed partial thrombosis of the right saphenofemoral vein.

Hypercoagulable workup was substantial for elevated lupus anticoagulant (> 120 s, normal: 28–45 s), positive antiphospholipid IgM antibody (1.3, normal: < 1.2), antinuclear antibody (1.5, normal: < 1.2), and anti-double-stranded DNA (27 IU/ml, normal: < 18 IU/ml). The other vasculitis and hypercoagulable markers were normal.

The brain CT on the 8th day demonstrated evidence of a midline shift to the left side about 10 mm. She underwent a

decompressive craniectomy. On the ninth day of admission, she became hypotensive and had coffee-ground nasogastric tube drainage. Blood investigation showed leukocytosis ( $13.8 \times 10^3/\text{ul}$ ), significant hemoglobin drop (from 14.9 to 10.3 gm/dl), thrombocytopenia ( $65 \times 10^3/\text{mm}^3$ ), elevated partial thromboplastin time (159 s, normal:25–36 s), and prothrombin time (22.8, normal:10–13 s) as well as low fibrinogen level (102 mg/dl, normal: 200–400 mg/dl). The putative differential diagnosis was septic shock and disseminated intravascular coagulation (DIC). She died on the 10th day of admission.

## Discussion

This study represents a case series of CVST associated with SARS-CoV-2 infection, diagnosed and treated at multiple institutions throughout Iran. We provided a brief overview of all previously reported cases in Table 2 as well [6–18].

Several months after the spread of SARS-CoV-2, the association of the infection with thromboembolic events such as cerebrovascular disease seems to be stronger than considered incidental. SARS-CoV-2 infection can deplete angiotensin-converting enzyme 2 (ACE2) via receptor engulfment, make ACE1 unopposed with the production of angiotensin II, and induce thrombosis as a result [23]. Sepsis-induced coagulopathy (SIC) is associated with the SARS-CoV-2 infection. Both viral particles and damage-associated molecular patterns can trigger the coagulation pathway via an inflammatory cascade [24]. There are some reports on the possible role of antiphospholipid antibodies and lupus anticoagulants in arterial stroke associated with SARS-CoV-2 infection as well [25]. Hence, it seems that a hypercoagulable and hyperinflammatory state following SARS-CoV-2 infection might be associated with CVST; as reported in some cases with COVID-19 and ischemic stroke [26].

Whether SARS-CoV-2 infection “triggers” the coagulation cascade in patients with other underlying diseases or directly “causes” CVST remains to be elucidated [27]. Since 48% of the cumulative data (data of CVST associated with COVID-19) group had other predisposing factors for CVST, the role of SARS-CoV-2 as a principal contributor versus an additive factor is still unclear.

The mean age of the patients in the CVST associated with COVID-19 group is greater than the former reports of CVST without SARS-CoV-2 infection (49.26 vs. 37.77 years old). Since older patients seem to be more susceptible to SARS-CoV-2 infection [28], the mean age of CVST patients is expected to be higher in the setting of SARS-CoV-2 infection. Meanwhile, the proportion of women was much higher in the former reports of CVST without COVID-19 (2.19 vs. 1.42). Given that men are

more vulnerable to the severe consequences of COVID-19 [29] and as mentioned before, the incidence of thrombotic events is greater in seriously affected patients with COVID-19 [30], a reduction in the dominance of women over men in the context of SARS-CoV-2 infection might be reasonable.

Besides, three patients of the current study and three of the previously reported cases developed other thrombotic events such as deep vein thrombosis, pulmonary thromboembolism, or arterial thrombosis, simultaneously with CVST or during hospitalization. It might be due to a higher load of thrombophilia caused by SARS-CoV-2 [27].

The mortality rate in CVST associated with SARS-CoV-2 infection is higher (35.29%) than the former reports of CVST (6.07%) (shown in Table 3). A higher burden of thrombosis, the involvement of several dural sinuses, and the wide range of COVID-19 complications [31] may contribute to the worse outcomes in these patients. These complications demand a high level of vigilance from physicians about CVST in COVID-19 patients.

The lack of respiratory symptoms of COVID-19 has been observed in four of our patients and four of the previously reported cases, indicating the absence of correlation between the presence of the respiratory symptoms and the risk of developing CVST. Besides, in five cases of the current series and three of the previously reported cases, there was no gap between the diagnosis of COVID-19 and CVST, suggesting that CVST might be the primary manifestation of COVID-19. Therefore, a high level of suspicion of SARS-CoV-2 infection is essential in all patients with CVST within the pandemic.

Endovascular intervention was performed for one of our patients (case no.1 in Table 1) and one of the patients reported by Cavalcanti et al. [10] with relative success and recanalization of the thrombosed sinuses; however, the patients' outcomes were not changed and both patients died.

As limitations of the current study, some inflammatory or coagulation biomarkers of the patients were missing. This can be justified because of the dismal clinical condition of some of our patients. Meanwhile, we did not have more accurate diagnostic modalities than brain CT scan to diagnose CVST due to unanticipated death in two patients.

As a major drawback, it should be stressed that with the small sample size of the current study and with the non-matched control group of patients with CVST not associated with COVID-19 from previous studies, it is impossible to speculate about the causative effect of COVID-19 on CVST. Besides, three out of the six patients had known predisposing factors for CVST. It also may be against the causative speculation. In the same way, it cannot be concluded that COVID-19 has any detrimental effect on CVST natural history. Larger case-controlled studies about this “association” are highly recommended.



**Table 2** A brief overview of clinical features and outcomes of the published cases diagnosed with CVST and COVID-19

Case Number/ Country	Age & Sex	COVID-19 Clinical Symptoms*	Confirmatory COVID-19 Results	COVID-19	CVST Clinical Syndrome**	Baseline Parenchymal Lesions (Hemorrhagic or infarct)	CVST Tempo***	Interval Between COVID-19 and CVST (days)	CVST Radiological Features	CVST Pre-disposing Factors #	Other Thrombotic Events	Significant Thrombophilia Laboratories	Treatment for COVID-19	Mortality
Baudar, et al. [6] Belgium	33 Y/O, F	Respiratory	+ Naso-pharyngeal Swab PCR	-	C	Yes (Infarct)	Subacute	21	Cortical Veins	Female Gender Related Causes, Obesity	NM	Elevated D-dimer, Elevated fibrinogen	NM	Dabigatran
Klein, et al. [7] United States	29 Y/O, F	Respiratory	+ Chest HRCT	NM	A	Yes (Hemorrhagic)	Subacute	7	Multiple Sinuses	Hematologic Diseases	NM	Lymphopenia, Elevated CRP, Elevated D-dimer, Elevated LDH, Elevated Antiphospholipid Antibody	NM	Unfractionated Heparin, LMWH
Garaci, et al. [8] Italy	44 Y/O, F	Respiratory	+ Swab PCR	+	A	NM	Subacute	14	Multiple Sinuses	Idiopathic	Disseminated Intra-vascular Coagulation, Superior Vena Cava & Right Pulmonary Artery Thrombosis	Lymphopenia, Thrombocytopenia, Elevated D-dimer	Hydroxychloroquine, Azithromycin, Tocilizumab	NM
Hughes, et al. [9] UK	59 Y/O, M	Non-respiratory	+ Swab PCR	NM	A	NM	Subacute	0	Multiple Sinuses	Idiopathic	NM	Elevated CRP, Elevated fibrinogen	NM	LMWH
Cavalcanti, et al. [10] United States	38 Y/O, M	Non-respiratory	+ Swab PCR	+	B	No	Subacute	3	Multiple Sinuses	Dehydration	NM	Lymphopenia, Thrombocytopenia, Elevated D-dimer	Lopinavir-Ritonavir	LMWH, Endovascular Intervention (Thrombectomy) + tPA

Table 2 (continued)

Case Number/ Country	Age & Sex	COVID-19 Clinical Symptoms*	Confirmatory COVID-19 Results		CVST Clinical Syndrome**	Baseline Parenchymal Lesions (Hemorrhagic or infarct)	CVST Tempo***	Interval Between COVID-19 and CVST (days)	CVST Radio- logical Features	CVST Pre- disposing Factors #	Other Throm- botic Events	Significant Thrombo- philia Labo- ratories	Treatment for COVID-19	Mortal- ity	
			Naso- pharyn- geal Swab PCR	Chest HRCT Positive Serum Anti- body											
Cavalcanti, et al. [10] United States	41 Y/O, F	NM	NM	+	NM	A	Yes (Hemorrhagic)	Acute	NM	Multiple Sinuses	Female Gender Related Causes	Lymphopenia, Elevated D-dimer	Hydroxychloroquine, Azithromycin	Unfractionated Heparin, Neurosurgical Intervention (Craniectomy, Ventriculostomy)	+
Cavalcanti, et al. [10] United States	23 Y/O, M	Respiratory	NM	+	NM	D	Yes (Hemorrhagic)	Subacute	7	Multiple Sinuses	Dehydration	Thrombocytopenia, Elevated D-dimer	Hydroxychloroquine, Azithromycin	NM	+
Hemasi and Ansari [11] Iran	65 Y/O, M	Non-respiratory	+	+	NM	A	Yes (Hemorrhagic)	Acute	0	Multiple Sinuses	Idiopathic	Lymphopenia, Elevated LDH	Hydroxychloroquine, Co-amoxiclav	Anticoagulant Therapy (NM)	-
Poillon, et al. [12] France	62 Y/O, F	Respiratory	+	+	NM	A	Yes (Hemorrhagic)	Acute	15	Multiple Sinuses	Obesity	Elevated D-dimer	NM	NM	NM
Poillon, et al. [12] France	54 Y/O, F	Respiratory	NM	+	NM	A	Yes (Hemorrhagic)	Acute	14	Single Sinus	Malignancies	Elevated CRP, Elevated D-dimer	NM	NM	NM
Malentacchi, et al. [13] Italy	81 Y/O, M	Respiratory	+	NM	NM	D	Yes (Infarct)	Subacute	Few Days	Single Sinus	Malignancies, Drug-induced	Elevated CRP, Elevated D-dimer, Elevated LDH, Elevated fibrinogen	Darunavir/Ritonavir, Hydroxychloroquine, Steroid	Anticoagulant Therapy (NM)	+



**Table 2** (continued)

Case Number/ Country	Age & Sex	COVID-19 Clinical Symptoms*	Confirmatory Results	COVID-19 Clinical Syn- drome**	Baseline Parenchy- mal Lesions (Hemor- rhagic or infarct)	CVST Tempo***	Interval Between COVID- 19 and CVST (days)	CVST Radio- logical Features	CVST Pre- disposing Factors #	Other Throm- botic Events	Significant Thrombo- philia Labo- ratories	Treatment for	Mortal- ity
Bolaji, et al. [14] UK	63 Y/O, M	Respira- tory	+	NM	NM	Acute	7	Multiple Sinuses	Idiopathic	NM	Lympho- penia, Elevated CRP, Elevated D-dimer, Elevated Ferritin, Elevated Lupus Antico- agulant, Elevated fibrinogen	Clarithromycin	LMWH, Edoxaban
Roy-Gash, et al. [15] France	63 Y/O, F	Respira- tory	-	+	Yes (Hem- orrhagic)	Acute	12	Multiple Sinuses	Idiopathic	NM	Elevated Ferritin, Elevated fibrinogen	NM	Unfractionated Heparin, Neurosurgi- cal Intervenc- tion (Craniec- tomy, Ventriculos- tomy)
Aghayari Sheikh Neshin, et al. [16] Iran	43 Y/O, F	Non-res- piratory	+	NM	Yes (Infarct)	Acute	0	Multiple Sinuses	Idiopathic	NM	Elevated CRP, Elevated LDH	Hydroxychloroquine, Oseltamivir,Ceftriaxone	LMWH
Sugiyama, et al. [17] Japan	56 Y/O, M	Respira- tory	+	NM	NM	Acute	16	Single Sinus	Idiopathic	Bilateral Pulmo- nary Embo- lism	Elevated CRP, Elevated D-dimer, Elevated Ferritin	Ciclesonide, Azithromycin, Favipiravir, Methylpred- nisolone	Unfractionated Heparin, Edoxaban

Table 2 (continued)

Case Number/ Country	Age & Sex	COVID-19 Clinical Symptoms*	Confirmatory COVID-19 Results		CVST Clinical Syn- drome**	Baseline Parenchymal Lesions (Hemor- rhagic or infarct)	CVST Tempo***	Interval Between COVID- 19 and CVST (days)	CVST Radio- logical Features	CVST Pre- disposing Factors #	Other Throm- botic Events	Significant Thrombo- philia Labo- ratories	Treatment for COVID-19	Mortal- ity	
			Naso- pharyn- geal Swab PCR	Chest HRCT											Posi- tive Serum Anti- body
Mowla, et al., [18] Iran, Singa- pore, and the United States	32-71 Y/O, 8 F & 5 M	1, no Symptom 12, Respir- atory	+ for 12	NM	6, A 7, B	6 Yes (4, Hemor- rhagic; 2, Infarct), 7, No	NM	Range: 1-14 Days	4, Multiple Sinuses 9, Single Sinus	3, Female Gender Related Causes 10, None Reported	None	D-dimer, 3/13 Avaible and All Elevated CRP, 12/13 Avaible and in 11 /12 Were Elevated Lympho- Thrombo- penia, 4/13 Thrombo- cytopenia, Data Avail- able in 12/13, and 1/12 had Thrombo- cytopenia	NM	12, Anticoagu- lant Therapy (NM) 1, Anticoagu- lant Therapy (NM) + Neu- rosurgical Intervention (Craniec- tomy, Ventriculos- tomy)	3/13 Died

CVST cerebral venous sinus thrombosis, COVID-19 Coronavirus Disease 2019, F Female, M Male, PCR polymerase chain reaction, HRCT high-resolution computed tomography, NM: not men-  
tioned

\*Non-respiratory: (headache, malaise, neurological symptoms, decrease level of consciousness, gastrointestinal symptom); \*\*CVST clinical syndrome: A—stroke-like; Brain Infarct with or  
without hemorrhagic transformation and focal neurologic deficit; B—raised intracranial pressure syndrome (RICP); C—encephalopathy syndrome with no brain infarct or RICP; D—particular  
syndromes (cavernous sinus syndrome, inferior petrosal sinus syndrome,...)

\*\*\* CVST Tempo: acute (< 48 h); subacute (48 h to 30 days)

#Female gender-related causes: (pregnancy, post-partum and oral contraceptive pill (OCP) use); LMWH: low-molecular weight heparin; tPA: tissue plasminogen activator

**Table 3** Comparison of the cumulative data (current cases and previous reported cases with CVST associated COVID-19) with previously published large-volume studies on CVST without COVID-19

	Cumulative data*	Borhani-Haghighi, et al. [4]	Ferro, et al. [21]	Wasay, et al. [1]	Shakibajahromi, et al. [22]	Borhani-Haghighi, et al. [3]
Date	2020	1993–2010	1998–2001	2009–2012	2012–2016	2000–2007
Number of patients	34	465	624	812	174	568
Ethnicity	Mostly Iranian	Iranian	Mostly European and American	Asian	Iranian	American
Mean age (years)	49.26	29.5–43.8	39.1	31	37.8	46.9
Female/male ratio	1.42	2.8	2.92	1.43	2.8	1.8
Most common predisposing factors	Idiopathic	gender-related causes (mainly OCP)	Thrombophilia; gender-related causes (mainly OCP)	gender-related causes (pregnancy/peri-partum)	gender-related causes (mainly OCP)	Systemic malignancy
Hemorrhagic transformation	55%	11–58%	39.3%	26.7%(MRI), 9.6%(CT)	40.1%	NM
Mortality	35.29%	11.4%	8.3%	3.3% (in hospital)	5.2%	3.5%

CVST cerebral venous sinus thrombosis, COVID-19 coronavirus Disease 2019, OCP oral contraceptive pill, MRI magnetic resonance imaging, CT computed tomography, NM not mentioned

\*Cumulative data (cases with CVST and COVID-19) were obtained from Iran, Singapore, United States, Belgium, Italy, UK, France, Netherlands, and Japan

Nevertheless, based on the current small series, in the COVID-19 pandemic era, a high index of suspicion of CVST should be considered [32], particularly in patients with headache, focal neurological deficit, symptoms/signs of increased intracranial pressure, and encephalopathy; whether they present respiratory symptoms of SARS-CoV-2 infection or not.

**Supplementary Information** The online version contains supplementary material available at <https://doi.org/10.1007/s00415-021-10450-8>.

**Author contributions** All authors contributed to the study conception and design. Material preparation, data collection, and analysis were performed by MAD, ME, AAB, ZB, FF, HM, ARJ, MP, NF, MB, MO, MSS, SSZ, FM, AS, SS, AM, MRA, and RZ. The first draft of the manuscript was written by ABH, EH, VRO, RF, MR, and all authors commented on previous versions of the manuscript. All authors read and approved the final manuscript.

**Funding** None.

## Compliance with ethical standards

**Conflict of interest** The authors declare that they have no conflict of interest.

**Ethical standards** This study was approved by the ethics committee and institutional review board of Shiraz University of Medical Sciences (IR.sums.rec.1399–235).



**Informed consent** For this type of study, formal consent is not required.

## References

1. Wasay M, Kaul S, Menon B, Dai AI, Saadatnia M, Malik A, et al (2019) Asian study of cerebral venous thrombosis. *J Stroke Cerebrovasc Dis Off J Natl Stroke Assoc* 28(10):104247
2. Ashjzadeh N, Borhani-Haghighi A, Poursadeghfard M, Azin H (2011) Cerebral venous-sinus thrombosis: a case series analysis. *Iran J Med Sci* 36(3):178–182
3. Borhani-Haghighi A, Edgell RC, Cruz-Flores S, Feen E, Piriayat P, Vora N et al (2012) Mortality of cerebral venous-sinus thrombosis in a large national sample. *Stroke* 43(1):262–264
4. Borhani-Haghighi A, Ashjzadeh N, Safari A, Cruz-Flores S (2012) Cerebral venous sinus thrombosis in iran: cumulative data, shortcomings and future directions. *Iran Red Crescent Med J* 14(12):805–810
5. Gklines P (2020) Neurological manifestations of COVID-19: a review of what we know so far. *J Neurol* 26:1–5
6. Baudar C, Duprez T, Kassab A, Miller N, Rutgers MP (2020) COVID-19 as triggering co-factor for cortical cerebral venous thrombosis? *J Neuroradiol* S0150–9861(20):30205–30214
7. Klein DE, Libman R, Kirsch C, Arora R (2020) Cerebral venous thrombosis: a typical presentation of COVID-19 in the young. *J Stroke Cerebrovasc Dis Off J Natl Stroke Assoc* 29(8):104989
8. Garaci F, Di Giuliano F, Picchi E, Da Ros V, Floris R (2020) Venous cerebral thrombosis in COVID-19 patient. *J Neurol Sci* 414:116871
9. Hughes C, Nichols T, Pike M, Subbe C, Elghenzai S (2020) Cerebral venous sinus thrombosis as a presentation of COVID-19. *Eur J Case Rep Intern Med* 7(5):001691
10. Cavalcanti DD, Raz E, Shapiro M, Dehkharghani S, Yaghi S, Lilllemoe K et al (2020) Cerebral venous thrombosis associated with COVID-19. *AJNR Am J Neuroradiol* 41(8):1370–1376
11. Hemasian H, Ansari B (2020) First case of Covid-19 presented with cerebral venous thrombosis: a rare and dreaded case. *Rev Neurol (Paris)* 176(6):521–523

12. Poillon G, Obadia M, Perrin M, Savatovsky J, Lecler A (2020) Cerebral venous thrombosis associated with COVID-19 infection: causality or coincidence? *J Neuroradiol*. <https://doi.org/10.1016/j.neurad.2020.05.003>
13. Malentacchi M, Gned D, Angelino V, Demichelis S, Perboni A, Veltri A et al (2020) Concomitant brain arterial and venous thrombosis in a COVID-19 patient. *Eur J Neurol*. <https://doi.org/10.1111/ene.14380>
14. Bolaji P, Kukoyi B, Ahmad N, Wharton C (2020) Extensive cerebral venous sinus thrombosis: a potential complication in a patient with COVID-19 disease. *BMJ Case Rep* 13(8):e236820
15. Roy-Gash F, De Mesmay M, Devys JM, Vespignani H, Blanc R, Engrand N (2020) COVID-19-associated acute cerebral venous thrombosis: clinical, CT, MRI and EEG features. *Crit Care* 24(1):419
16. Aghayari Sheikh Neshin S, Basirjafari S, Saberi A, Shahhosseini B, Zarei M (2020) Liver abnormality may develop cerebral vein thrombosis in COVID-19. *J Neurol Sci* 417:117076
17. Sugiyama Y, Tsuchiya T, Tanaka R, Ouchi A, Motoyama A, Takamoto T et al (2020) Cerebral venous thrombosis in COVID-19-associated coagulopathy: a case report. *J Clin Neurosci* 79:30–32
18. Mowla A, Shakibajahromi B, Shahjouei S, Borhani-Haghighi A, Rahimian N, Baharvahdat H, et al (2020) Cerebral venous sinus thrombosis associated with SARS-CoV-2; a multinational case series. *J Neurol Sci*:117183
19. Ellul MA, Benjamin L, Singh B, Lant S, Michael BD, Easton A et al (2020) Neurological associations of COVID-19. *Lancet Neurol* 19(9):767–783
20. Saposnik G, Barinagarrementeria F, Brown RD Jr, Bushnell CD, Cucchiara B, Cushman M et al (2011) Diagnosis and management of cerebral venous thrombosis: a statement for healthcare professionals from the American Heart Association/American Stroke Association. *Stroke* 42(4):1158–1192
21. Ferro JM, Canhão P, Stam J, Boussier MG, Barinagarrementeria F (2004) Prognosis of cerebral vein and dural sinus thrombosis: results of the International Study on Cerebral Vein and Dural Sinus Thrombosis (ISCVT). *Stroke* 35(3):664–670
22. Shakibajahromi B, Borhani-Haghighi A, Salehi A, Vardanjani HM, Ghaedian M, Safari A et al (2020) Clinical and radiological characteristics and predictors of outcome of cerebral venous sinus thrombosis, a hospital-based study. *Acta Neurol Belg* 120(4):845–852
23. Kim JS (2020) Coronavirus disease 2019 and stroke. *J Stroke* 22(2):157–158
24. Iba T, Levy JH, Levi M, Thachil J (2020) Coagulopathy in COVID-19. *J Thromb Haemost* 18(9):2103–2109
25. Rothstein A, Oldridge O, Schwennesen H, Do D, Cucchiara BL (2020) Acute cerebrovascular events in hospitalized COVID-19 patients. *Stroke* 51(9):e219–e222
26. Beyrouti R, Adams ME, Benjamin L, Cohen H, Farmer SF, Yen Goh Y et al (2020) Characteristics of ischaemic stroke associated with COVID-19. *J Neurol Neurosurg Psychiatry* 91(8):889–891
27. Bhatia R, Srivastava MVP (2020) COVID-19 and stroke: incidental, triggered or causative. *Ann Indian Acad Neurol* 23(3):318–324
28. Zhang J, Wang X, Jia X, Li J, Hu K, Chen G et al (2020) Risk factors for disease severity, unimprovement, and mortality in COVID-19 patients in Wuhan. *China Clin Microbiol Infect* 26(6):767–772
29. Goyal P, Choi JJ, Pinheiro LC, Schenck EJ, Chen R, Jabri A et al (2020) Clinical characteristics of covid-19 in New York City. *N Engl J Med* 382(24):2372–2374
30. Klok FA, Kruip M, van der Meer NJM, Arbous MS, Gommers D, Kant KM et al (2020) Confirmation of the high cumulative incidence of thrombotic complications in critically ill ICU patients with COVID-19: an updated analysis. *Thromb Res* 191:148–150
31. McIntosh K, Hirsch MS, Bloom A (2020) Coronavirus disease 2019 (COVID-19): epidemiology, virology, clinical features, diagnosis, and prevention. *Lancet Infect Dis* 1:2019–2020
32. Shakibajahromi B, Borhani-Haghighi A, Haseli S, Mowla A (2020) Cerebral venous sinus thrombosis might be under-diagnosed in the COVID-19 era. *eNeurological Sci* 20:100256.

## Authors and Affiliations

Vahid Reza Ostovan<sup>1</sup> · Razieh Foroughi<sup>1</sup> · Mahtab Rostami<sup>1</sup> · Mostafa Almasi-Dooghaee<sup>2</sup> · Manouchehr Esmaili<sup>3</sup> · Ali Akbar Bidaki<sup>1</sup> · Zahra Behzadi<sup>1</sup> · Farzane Farzadfar<sup>1</sup> · Hoda Marbooti<sup>1</sup> · Abbas Rahimi-Jaberi<sup>1</sup> · Maryam Poursadeghfard<sup>1</sup> · Nima Fadakar<sup>1</sup> · Mahnaz Bayat<sup>1</sup> · Maryam Owjifard<sup>1</sup> · Mohammad Saied Salehi<sup>1</sup> · Seyedeh Shaghayegh Zafarmand<sup>1</sup> · Farzad Mardi<sup>3</sup> · Anahid Safari<sup>4</sup> · Shima Shahjouei<sup>5</sup> · Ashkan Mowla<sup>6</sup> · Mahmoud Reza Azarpazhooh<sup>7</sup> · Ramin Zand<sup>8</sup> · Etrat Hooshmandi<sup>1</sup>  · Afshin Borhani-Haghighi<sup>1</sup> 

<sup>1</sup> Clinical Neurology Research Center, Shiraz University of Medical Sciences, P.O.Box: 7193635899, Shiraz, Iran

<sup>2</sup> Neurology Department, Firoozgar Hospital, Iran University of Medical Sciences, Tehran, Iran

<sup>3</sup> Neurology Department, Naghadeh Hospital, Urmia University of Medical Sciences, Urmia, Iran

<sup>4</sup> Stem Cells Technology Research Center, Shiraz University of Medical Sciences, Shiraz, Iran

<sup>5</sup> Neurology Department, Neuroscience Institute, Geisinger Health System, Danville, PA, USA

<sup>6</sup> Division of Stroke and Endovascular Neurosurgery, Department of Neurological Surgery, Keck School of Medicine, University of Southern California, Los Angeles, CA, USA

<sup>7</sup> Department of Clinical Neurological Sciences and Stroke Prevention and Atherosclerosis Research Center, Western University, London, Canada

<sup>8</sup> Neuroscience Institute, Geisinger Health System, Danville, PA, USA