

COVID-19 multisystemic inflammatory syndrome in adults: a not to be missed diagnosis

Yale Tung-Chen,¹ Ana Algora-Martín,² Sonia Rodríguez-Roca,² Alberto Díaz de Santiago³

¹Internal Medicine, Hospital Universitario Puerta de Hierro Majadahonda, Majadahonda, Spain

²Emergency Medicine, La Paz University Hospital, Madrid, Spain

³Internal Medicine, Hospital Universitario Clínica Puerta de Hierro, Majadahonda, Spain

Correspondence to

Dr Alberto Díaz de Santiago; ddsalbertorubio@hotmail.com

Accepted 29 March 2021

SUMMARY

We report COVID-19 multisystemic inflammatory syndrome in an adult patient with an atypical presentation (mild abdominal pain) and a negative (repeated) reverse transcriptase-PCR, in the absence of lung involvement on lung ultrasound. In this case, focused cardiac ultrasound revealed signs of myopericarditis and enabled us to focus on the problem that was putting our patient in a perilous situation, with a quick, non-time-consuming and easy-to-access technique. Serology test was performed and SARS-CoV-2 infection was confirmed more than a week after admission to the coronary unit. As the patient had a general good appearance, the potential implications of missing this diagnosis could have been fatal.

BACKGROUND

Eight months after the declaration of the COVID-19 pandemic, the scientific community continues to detail its varied clinical presentations. Clinical features have predominantly been respiratory tract symptoms including cough, fever, fatigue and pneumonia. Worst case scenarios could evolve into acute respiratory distress syndrome.¹ However, COVID-19 has proven to be most diverse, with a wide scope of extrapulmonary sets of symptoms.²

As we start to elucidate the different symptomatic patterns which COVID-19 can produce, recent reports describe the concurrence of cardiovascular, gastrointestinal, dermatological and neurological symptoms without respiratory illness, compatible with a multisystemic inflammatory syndrome in adults (MIS-A),^{3–5} resembling the multisystemic inflammatory syndrome in children that has been described since the beginning of the pandemic.^{6,7}

CASE PRESENTATION

The present report describes a probable case of MIS-A in a patient suspected to be affected by COVID-19.

An otherwise healthy 25-year-old white man without medical history and no prescribed medications presented to the emergency department (ED) with diffuse abdominal pain and nausea for the past 24 hours. He described fever (up to 38°C), fatigue, orthopnoea, anosmia and sore throat the week before, which he had treated with over-the-counter acetaminophen and oral hydration. He denied vomiting, chest pain or any other symptoms.

On arrival, physical examination revealed blood pressure of 109/66 mm Hg, heart rate of 86 beats per minute, oxygen saturation of 98%

while breathing ambient air and body temperature of 36.9°C. Physical examination was completed with a focused cardiac and lung ultrasound assessment, which showed normal left and right ventricular dimensions, severe global hypokinesia and moderate-severe left ventricle (LV) dysfunction. There was a small pericardial effusion without signs of cardiac tamponade. Lung ultrasound showed a physiological A-line pattern (figure 1).

Based on clinical history and due to the COVID-19 pandemic, we performed chest CT, which showed no abnormalities.

Blood test was remarkable for lymphopaenia ($0.43 \times 10^9/L$, normal value (NV): 1.00–4.80) and elevated fibrinogen ($>1200 \text{ mg/dL}$, NV: 150–450). In view of these results and the sonography findings, high-sensitivity troponin T (hs-TnI) and N-terminal probrain natriuretic peptide (NT-proBNP) were ordered, displaying increased levels of myocyte necrosis markers (hs-TnI 6182.1 ng/mL, NV: 0.0–53.5; NT-proBNP 1340 pg/mL, NV: 0–125) and C reactive protein of 337.1 mg/L (NV: 0.0–5.0). A 12-lead ECG showed sinus tachycardia with no other abnormalities. QTc was normal. Chest X-ray was unremarkable.

Based on clinical history and due to the COVID-19 pandemic, a nasopharyngeal swab on real-time reverse transcriptase-PCR assay (RT-PCR) was performed showing a negative result for SARS-CoV-2.

TREATMENT

Despite all negative imaging and blood test results for COVID-19, we maintained a high level of suspicion as a result of the extremely high local transmission of COVID-19 in the area (Madrid, Spain), so he was provisionally classified as a high-risk patient for COVID-19.

He was treated with empirical antibiotics (amoxicillin clavulanate 2g/8 hours), acetaminophen (1g/8 hours), glucose and saline solution. Beta blockers and ACE inhibitors were contraindicated due to the low systolic arterial pressure.

OUTCOME AND FOLLOW-UP

Shortly after his arrival to the ED, the patient's condition worsened, becoming hypotensive (systolic pressure less than 90 mm Hg) and losing consciousness.

We transferred him to the COVID-19 coronary unit with a diagnosis of acute myopericarditis. At his arrival, he remained hypotensive, requiring inotropic support (norepinephrine and milrinone)



© BMJ Publishing Group Limited 2021. No commercial re-use. See rights and permissions. Published by BMJ.

To cite: Tung-Chen Y, Algora-Martín A, Rodríguez-Roca S, et al. *BMJ Case Rep* 2021;**14**:e241696. doi:10.1136/bcr-2021-241696

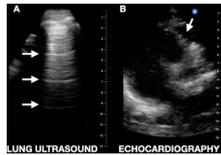

Figure 1 Lung ultrasound performed with a hand-held ultrasound device revealing normal lung A-lines reverberation artefact (white arrows) (A). Parasternal long axis of the heart showing a pericardial effusion (white arrow) (B).

and diuretics (furosemide 40 mg/day, spironolactone 50 mg/day), together with empirical antimicrobial treatment (piperacillin tazobactam 4 g/6 hours, ganciclovir 300 mg/12 hours), fluids and analgesics. Despite the high suspicion, off-label COVID-19 treatment was not administered since there was no positive result on RT-PCR and no abnormal chest CT was observed.

During his stay in the COVID-19 coronary unit, comprehensive echocardiography revealed normal LV dimensions, severe global hypokinesia and severe LV dysfunction (29.7%).

COVID-19 antibody testing was positive for IgM and IgG. Search for other common cardiotropic infectious microorganisms (*Cytomegalovirus*, HIV, Epstein-Barr virus, *Coxiella burnetii*, measles morbillivirus, varicella zoster virus, mumps orthorubulavirus, rubella virus, herpes simplex, *Mycoplasma pneumoniae* and *Rickettsia conorii*) yielded negative results.

After 5 days, his condition stabilised and he was able to reduce and finally withdraw from inotropic support. After 8 days, focused cardiac ultrasound (FoCUS) reported significant improvement in LV function.

At the time of submission, the patient remained hospitalised in the COVID-19 coronary unit with progressive clinical and haemodynamic improvement.

DISCUSSION

This case illustrates why myocardial events and complications should be searched for in patients with COVID-19,⁸ in order to identify potential cases of MIS-A, which might affect patients beyond the paediatric age.⁵ As previously reported in adults, this complication might occur several weeks after a symptomatic or asymptomatic SARS-CoV-2 infection, which reinforces the notion that MIS-A might be a hyperinflammatory and immune-mediated systemic response that causes cardiac damage. This would explain the finding of a negative RT-PCR (but positive serology) and the lack of lung infiltrates or skin lesions.

Patients should be closely monitored for any haemodynamic changes as their condition can turn critical in a very short period of time. In our case, FoCUS was paramount. It enabled us to focus on the problem that was putting our patient in a perilous situation, with a quick, non-time-consuming and easy-to-access technique. Treatment of myopericarditis within MIS-A caused by SARS-CoV-2 did not differ from any other viral myopericarditis.⁹

New triage algorithms have been developed, many of which do not include a comprehensive physical examination.¹⁰

This case ratifies the crucial importance of completing such a thorough examination, including FoCUS and lung ultrasound,¹¹ in patients as they may initially present with unrelated symptoms.

Due to these reasons and the high incidence of COVID-19 infection, further research should be conducted and clinicians should maintain a very high level of suspicion as it would not be rare to start identifying more MIS-A cases within COVID-19.

Learning points

- ▶ SARS-CoV-2 acute myopericarditis and multisystem inflammatory syndrome can occur in the absence of lung involvement in patients presenting with vague symptoms and negative reverse transcriptase-PCR.
- ▶ Focused cardiac ultrasound should be considered as part of physical examination of patients with COVID-19 as it might reveal signs of myopericarditis and raise suspicion for a multisystem inflammatory syndrome and cardiac damage.
- ▶ We propose an easy-to-complete, extended physical examination including cardiac, vein and lung ultrasound of these patients, which might allow early identification of this potentially fatal disease.

Contributors All authors contributed to this work. Conception and design: YT-C. Data collection: YT-C, AAM. Writing the article: SRR, ADdS. Critical revision of the article: YT-C, AAM, ADdS, SRR. Final approval of the article: YT-C, AAM, SRR, ADdS. Overall responsibility: YT-C, AAM.

Funding The authors have not declared a specific grant for this research from any funding agency in the public, commercial or not-for-profit sectors.

Competing interests None declared.

Patient consent for publication Obtained.

Provenance and peer review Not commissioned; externally peer reviewed.

This article is made freely available for use in accordance with BMJ's website terms and conditions for the duration of the covid-19 pandemic or until otherwise determined by BMJ. You may use, download and print the article for any lawful, non-commercial purpose (including text and data mining) provided that all copyright notices and trade marks are retained.

REFERENCES

- 1 Inciardi RM, Lupi L, Zaccone G, *et al*. Cardiac involvement in a patient with coronavirus disease 2019 (COVID-19). *JAMA Cardiol* 2020;5:819.
- 2 Gupta A, Madhavan MV, Sehgal K, *et al*. Extrapulmonary manifestations of COVID-19. *Nat Med* 2020;26:1017–32.
- 3 Chau VQ, Giustino G, Mahmood K, *et al*. Cardiogenic shock and hyperinflammatory syndrome in young males with COVID-19. *Circ Heart Fail* 2020;13:e007485.
- 4 Morris SB, Schwartz NG, Patel P, *et al*. Case Series of Multisystem Inflammatory Syndrome in Adults Associated with SARS-CoV-2 Infection - United Kingdom and United States, March-August 2020. *MMWR Morb Mortal Wkly Rep* 2020;69:1450–6.
- 5 Hékimian G, Kerneis M, Zeitouni M, *et al*. Coronavirus disease 2019 acute myocarditis and multisystem inflammatory syndrome in adult intensive and cardiac care units. *Chest* 2021;159:657–62.
- 6 CDC. Multisystem inflammatory syndrome in children (MIS-C). Available: <https://www.cdc.gov/mis-c/cases/index.html> [Accessed 6 Mar 2021].
- 7 Feldstein LR, Rose EB, Horwitz SM, *et al*. Multisystem inflammatory syndrome in U.S. children and adolescents. *N Engl J Med* 2020;383:334–46.
- 8 Yu C-M, Wong RS-M, Wu EB, *et al*. Cardiovascular complications of severe acute respiratory syndrome. *Postgrad Med J* 2006;82:140–4.
- 9 Liu PP, Mason JW. Advances in the understanding of myocarditis. *Circulation* 2001;104:1076–82.
- 10 Zhang J, Zhou L, Yang Y, *et al*. Therapeutic and triage strategies for 2019 novel coronavirus disease in fever clinics. *Lancet Respir Med* 2020;8:e11–12.
- 11 Liu RB, Tayal VS, Panebianco NL, *et al*. Ultrasound on the Frontlines of COVID-19: report from an international Webinar. *Acad Emerg Med* 2020;27:523–6.

Copyright 2021 BMJ Publishing Group. All rights reserved. For permission to reuse any of this content visit <https://www.bmj.com/company/products-services/rights-and-licensing/permissions/>
BMJ Case Report Fellows may re-use this article for personal use and teaching without any further permission.

Become a Fellow of BMJ Case Reports today and you can:

- ▶ Submit as many cases as you like
- ▶ Enjoy fast sympathetic peer review and rapid publication of accepted articles
- ▶ Access all the published articles
- ▶ Re-use any of the published material for personal use and teaching without further permission

Customer Service

If you have any further queries about your subscription, please contact our customer services team on +44 (0) 207111 1105 or via email at support@bmj.com.

Visit casereports.bmj.com for more articles like this and to become a Fellow