

Optimal tissue sampling during ERCP and emerging molecular techniques for the differentiation of benign and malignant biliary strictures

Eline J. C. A. Kamp, Winand N. M. Dinjens, Michail Doukas, Marco J. Bruno, Pieter Jan F. de Jonge, Maikel P. Peppelenbosch and Annemarie C. de Vries 

Ther Adv Gastroenterol

2021, Vol. 14: 1–24

DOI: 10.1177/
17562848211002023

© The Author(s), 2021.
Article reuse guidelines:
sagepub.com/journals-
permissions

Abstract: Patients with cholangiocarcinoma have poor survival since the majority of patients are diagnosed at a stage precluding surgical resection, due to locally irresectable tumors and/or metastases. Optimization of diagnostic strategies, with a principal role for tissue diagnosis, is essential to detect cancers at an earlier stage amenable to curative treatment. Current barriers for a tissue diagnosis include both insufficient tissue sampling and a difficult cyto- or histopathological assessment. During endoscopic retrograde cholangiopancreatography, optimal brush sampling includes obtaining more than one brush within an individual patient to increase its diagnostic value. Currently, no significant increase of the diagnostic accuracy for the new cytology brush devices aiming to enhance the cellularity of brushings *versus* standard biliary brush devices has been demonstrated. Peroral cholangioscopy with bile duct biopsies appears to be a valuable tool in the diagnostic work-up of indeterminate biliary strictures, and may overcome current technical difficulties of fluoroscopic-guided biopsies. Over the past years, molecular techniques to detect chromosomal instability, mutations and methylation profiling of tumors have revolutionized, and implementation of these techniques on biliary tissue during diagnostic work-up of biliary strictures may be awaited in the near future. Fluorescence *in situ* hybridization has already been implemented in routine diagnostic evaluation of biliary strictures in several centers. Next-generation sequencing is promising for standard diagnostic care in biliary strictures, and recent studies have shown adequate detection of prevalent genomic alterations in *KRAS*, *TP53*, *CDKN2A*, *SMAD4*, *PIK3CA*, and *GNAS* on biliary brush material. Detection of DNA methylation of tumor suppressor genes and microRNAs may evolve over the coming years to a valuable diagnostic tool for cholangiocarcinoma. This review summarizes optimal strategies for biliary tissue sampling during endoscopic retrograde cholangiopancreatography and focuses on the evolving molecular techniques on biliary tissue to improve the differentiation of benign and malignant biliary strictures.

Keywords: chromosomal imbalance, epigenetics, immunohistochemistry, mutation, next-generation sequencing

Received: 8 February 2021; revised manuscript accepted: 15 February 2021.

Introduction

Biliary strictures are an important clinical condition that may lead to severe symptoms and complications, including jaundice, cholangitis, liver

abscesses, and secondary biliary cirrhosis. Transpapillary biliary drainage with stent placement or balloon dilation through endoscopic retrograde cholangiopancreatography (ERCP) is a

Correspondence to:
Annemarie C. de Vries
Department of
Gastroenterology &
Hepatology, Erasmus
MC, University Medical
Center Rotterdam, Doctor
Molewaterplein 40, Room
Na-609, Rotterdam, 3015
GD, The Netherlands
a.c.devries@erasmusmc.nl

Eline J. C. A. Kamp
Marco J. Bruno
Pieter Jan F. de Jonge
Maikel P. Peppelenbosch
Department of
Gastroenterology and
Hepatology, Erasmus
MC, University Medical
Center Rotterdam, The
Netherlands

Winand N. M. Dinjens
Michail Doukas
Department of Pathology,
Erasmus MC Cancer
Institute, University
Medical Center Rotterdam,
The Netherlands

well-established treatment for these patients and allows for symptom relief of jaundice, pruritus, and pain, and improvement of liver functions.¹⁻⁴

A biliary stricture may be caused by either benign or malignant etiology. Malignant strictures account for approximately 70% of cases, and most often concern pancreatic cancer, followed by cholangiocarcinoma (CCA), and at a lesser frequency other malignancies (such as gallbladder carcinoma, ampullary carcinoma, metastatic lesions).⁵ The determination of the etiology of a stricture often requires the combination of several diagnostic modalities, including clinical evaluation, laboratory findings, and endoscopic and radiological imaging.^{6,7} In addition, tissue sampling for cyto- or histopathological assessment is of paramount importance.⁸ The level of serum tumor markers, in particular CA-19.9 and CEA, is often evaluated in clinical practice during evaluation of biliary strictures; however, it should be noted that elevated levels of these markers are compatible with both benign and malignant causes of biliary obstruction. Therefore, before ordering tumor markers, consideration of the consequence of elevated levels is warranted, and interpretation of the test results requires combination with other diagnostic modalities, including cross-sectional imaging.⁹

Although the majority of biliary strictures prove malignant after diagnostic work-up or follow-up, a number of benign conditions, such as primary sclerosing cholangitis (PSC), chronic pancreatitis, and IgG4-related sclerosing cholangitis, frequently mimic malignancy, and differentiation can be challenging.¹⁰⁻¹⁴

Despite the combination of the above-mentioned diagnostics, current strategies for the assessment of biliary strictures have a very low diagnostic accuracy. As a result, biliary strictures remain indeterminate in up to 20% of cases.¹⁵ Since consequences are devastating when a malignant cause of a biliary stricture is missed or diagnosed at a later stage precluding surgery, improved diagnostic methods with adequate sensitivity are required. In addition to a high sensitivity, these diagnostic methods should also demonstrate a high specificity to avoid unnecessary large surgical procedures (such as pancreaticoduodenectomy). The importance of a high specificity is underlined by the observation that in approximately 15–25% of patients undergoing surgical resection for biliary

strictures with a high suspicion of malignancy, pathological examination of the resected specimens reveals benign disease.^{16,17}

A tissue diagnosis remains key for an adequate differentiation of the etiology of biliary strictures. Current barriers for a tissue diagnosis include both insufficient tissue sampling and a difficult cyto- or histopathological assessment mostly in an inflammatory background. Therefore, optimization of diagnostic strategies requires both improved tissue sampling during ERCP in combination with development and implementation of novel molecular diagnostic tools on biliary tissue.

In this review, we summarize current knowledge regarding optimal biliary tissue sampling of biliary strictures during ERCP, and elaborate on promising molecular techniques to differentiate between benign and malignant strictures. It should be noted that these diagnostic strategies will be included in a complex diagnostic algorithm in clinical practice.

Optimizing tissue sampling techniques during ERCP

Cytology

Brush cytology is the most commonly used tissue sampling technique during ERCP. Since the majority of CCAs develop distal (40%) or in the perihilar (50%) region, most strictures are amenable to this technique.¹⁸ After transpapillary biliary cannulation, a brush catheter is inserted over a guidewire into the biliary tree, and is advanced to the stricture. After advancing the brush from the catheter, the brush is moved back and forth along the stricture, resulting in attachment of epithelial cells to the brush. Thereafter, the brush is retracted in the catheter and withdrawn from the endoscope. The brush is cut off the catheter and can be smeared onto glass slides or can be stored in CytoLyt fixative solution.¹⁹

Due to low diagnostic yield of brush cytology (which is described in detail in the following paragraph on ‘Cytology’), multiple studies have investigated modified techniques and new cytology brush designs to increase its diagnostic yield. These techniques aim at enhancement of exfoliation of epithelial cells and subsequently making material more representative by increasing cellularity.

Repeat brushing (>1 brush per patient) increases cancer detection,²⁰ whereas obtaining brush cytology after stricture dilation by a balloon or passage dilating catheter does not result in higher cancer detection rates.^{20,21} The newest brushes are larger and/or have different types of bristles oriented at an angle greater than the conventional 45 degree angle. However, these more expensive Infinity[®] brushes (Infinity sampling device, US Endoscopy, Mentor, OH, USA) and the Cytolong[®] brush (Cook Endoscopy, Winston-Salem, NC, USA) demonstrated an equal diagnostic performance as compared with the conventional brush, and have therefore not widely replaced conventional brushes in clinical practice.^{22–24} The use of other devices to disrupt the biliary epithelium, such as a scraping brush and stent retriever have been studied in the past years, but study results were inconclusive due to small series.^{25–27}

In several patients it is a challenge to obtain cyto- or histological specimens with brushing or biopsies due to technical difficulties. Intraductal bile aspiration cytology is an easy and established method and a suitable alternative diagnostic strategy to investigate the morphology of biliary epithelial cells when other methods, in particular brush cytology, fail.²⁸ Biliary aspiration can be performed during either ERCP, *via* an endoscopic nasobiliary catheter, or a percutaneous transhepatic biliary catheter.²⁹ In general, 10–50 ml bile is aspirated and centrifuged to separate the cells for preparation of a smear, whereafter the slide is stained by standard Papanicolaou technique for cellular examination. These cells are well preserved and can be observed singly, in monolayer, or folded sheets.³⁰ The most important drawbacks of this technique is the low abundance of epithelial cells in bile and the lack of knowledge about the ideal bile volume and the ideal sampling site.³¹

Finally, another technique that has been described in literature to obtain cytological specimens is by fine needle aspiration (FNA) of the biliary lesion during ERCP. This procedure is performed with a biliary catheter with a retractable needle that can be placed into the target lesion under fluoroscopic guidance.³² The needle is moved back and forth into the lesion, after which the aspirations are processed into smears or are stored in CytoLyt.³³ This technique is not commonly applied in routine practice, since its additional value to brush cytology has not been proven.

Histology

Brushes are often combined with fluoroscopy-guided biliary biopsies to increase diagnostic accuracy for malignant biliary strictures. Obtaining ductal biopsies can, however, be technically challenging. Under fluoroscopic guidance, the biopsy forceps are advanced to the level of the stricture, and opened and closed to grasp a specimen from the stricture. It usually provides a sample of bile duct lining epithelium sometimes together with underlying stroma. In patients with an indeterminate biliary stricture it has been shown to improve diagnostic performance as compared with brush cytology alone.³⁴ Endoscopic retrograde transpapillary forceps biopsy demonstrates sensitivities ranging from 40% to 60% and specificities from 97% to 100%.^{35–40} Because of a limited sampling area for biliary biopsies, obtaining multiple biopsies or complementary biliary brushing is recommended. When biopsy is combined with brush cytology, sensitivity increases from 47% to 86%, while specificity remains close to 100%.⁴¹ Furthermore, the combination of bile aspiration cytology, brush cytology, and forceps biopsy results in a sensitivity of 85% and a specificity of 100%.⁴²

Over recent years, many new tools have been developed to optimize the success rate of adequate tissue sampling in the bile duct. One of those methods is the wire-guided biopsy forceps, which can be advanced over a wire through the common bile duct. This technique may overcome the difficulties encountered by freehand insertion of the forceps across the major papilla. In the direct method, the forceps are directly inserted into the bile duct alongside the guidewire. Both direct and wire-grasping methods for obtaining transpapillary forceps biopsies have been explored, resulting in a significantly higher success rate of obtaining adequate specimens using the wire-grasping method (100% *versus* 50%).⁴³

Cholangioscopy targeted biopsies

Peroral cholangioscopy (POC) allows targeted biopsies by direct endoscopic visualization of the biliary stricture, resulting in a superior diagnostic performance as compared with ERCP-guided cytology brushing and forceps biopsies.^{44,45} In POC, a slim endoscope is introduced through a working channel of a duodenoscope. The cholangioscope is then introduced into the bile duct, either freehand or over a guidewire. This technique

enables direct intraductal visualization of strictures, targeted biopsy sampling of suspected areas and in case of stones, intraductal lithotripsy. POC is considered to be a well-tolerated technique with relatively few complications. The nature and frequency of complications are comparable with those reported for conventional ERCP, including pancreatitis, perforation and bleeding, with a possible exception for the occurrence of cholangitis.⁴⁶ Retrospective studies have found higher rates of cholangitis among patients undergoing POC as compared with conventional ERCP, although prospective data are lacking.⁴⁷ In clinical practice, the use of antibiotic prophylaxis could be considered before POC to prevent cholangitis. The success rate with peroral cholangioscopy to achieve a visual diagnosis and a histological diagnosis is reported to be high (up to 90% and 80%, respectively).^{48–51} The addition of peroral cholangioscopy to biliary brushes or forceps biopsies resulted in a sensitivity of 100% and a specificity of 87%.⁵² In up to 15% of cases the cholangioscope is not able to pass through the stricture, with PSC as an important risk factor for failed cannulation.^{44,53} The disposable through the scope Spyglass® single-operator cholangioscopy is a popular tool to obtain visual assessment and (fluoroscopic-guided) targeted biopsies of biliary lesions with a reported sensitivity as well as specificity of 83% for visual diagnosis, and a sensitivity and specificity of 66–86% and 94–100% for representative biopsies.^{54–59} Further improvement of sensitivity is reached when increasing the number of biopsies for histological assessment.⁶⁰ However, a critical look at the studies is needed. Many studies have included a small series of samples, a high risk of selection bias exists, and histological assessment is not blinded for clinical characteristics. Furthermore, in the above-mentioned studies, only representative samples were included, meaning that the real sensitivity is lower than the reported sensitivity. Nevertheless, peroral cholangioscopy with bile duct biopsies appears to be a valuable tool in the diagnostic work-up of indeterminate biliary strictures. Although at present the use of cholangioscopy with biopsies is often limited to expert centers, more widespread use can be awaited during coming years.

Confocal laser endomicroscopy

A novel technique for the distinction of benign and malignant biliary strictures is probe-based confocal laser endomicroscopy (pCLE), which

provides *in vivo* evaluation of gastrointestinal mucosal histology.⁶¹ A laser illuminates the tissue with a wavelength of 488 nm.⁶² The light is locally absorbed by fluorophores and the reflected fluorescence is detected by the probe, resulting in multiple two-dimensional images, which can reconstruct a true microscopic three-dimensional structure in real time.⁶³ This technique has shown an excellent sensitivity of 89–98% to detect malignant strictures, but the diagnostic value is hampered by a disappointing interobserver agreement and a low specificity of 67%, mostly due to false positive results in cases with a benign inflammatory stricture.^{64–66} The Miami and Paris classifications have been developed to improve diagnostic accuracy of the confocal laser endomicroscopy for benign strictures caused by inflammation.^{67,68} Up to writing, only a small number of studies in a low number of expertise centers have investigated the diagnostic performance of pCLE. Therefore, prior to implementation of this technique in clinical practice, prospective studies need to be awaited to establish the additional diagnostic value of pCLE to existing diagnostic strategies.

Optimizing tissue analysis and new molecular techniques

Cytology

Several processing options exist for biliary brush samples to optimize the assessment of cytology, including smears on glasses, generally stained with May Grünwald–Giemsa (MGG) stain, and fixation in CytoLyt. After fixation in CytoLyt, cellular material can be further processed into sections by the use of ThinPrep® or Cellient™, which are suitable for cytological assessment (Supplementary Figure 1).^{69–71}

Brush cytology is scored by morphological examination and can be classified into the following categories according to the Papanicolaou classification: nondiagnostic, negative for malignancy, atypical, neoplastic (benign or other), suspicious for malignancy, or malignant (Figure 1).^{72,73} Specimens scored as nondiagnostic cannot be interpreted due to technical or sample issues, including absence of epithelial cells.⁷⁴ In malignant smears, cells have among others, enlarged nuclei and an irregular nuclear membrane.

The diagnostic accuracy of brush cytology has been investigated in several studies. Table 1

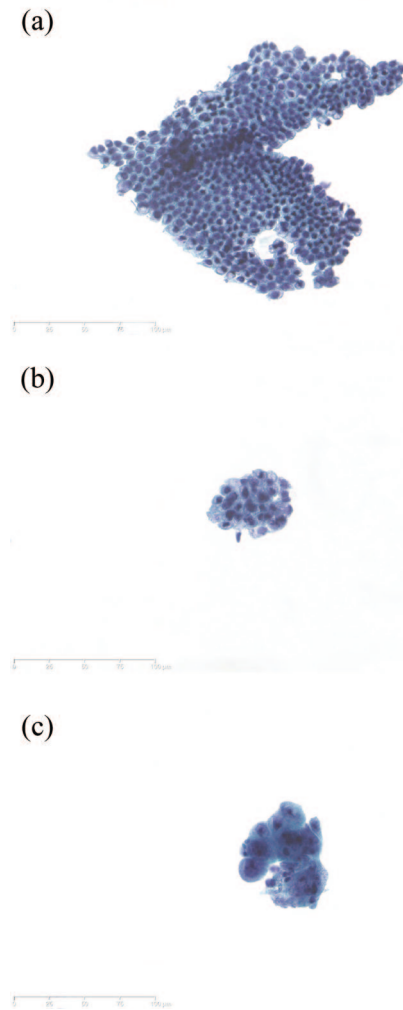

Figure 1. Examples of routine cytology of biliary brush samples. (a) Normal biliary epithelial cells. (b) Atypia; reactive changes with variation in nuclear size, often observed in PSC. (c) Adenocarcinoma, showing variation in nuclear architecture and size. Papanicolaou staining. Original magnification, $\times 25$. PSC, primary sclerosing cholangitis.

provides an overview of the accuracy to detect CCA of biliary brush cytology in available studies, including reports on PSC patients.^{8,26,35,36,40,73,75–128} Specificity has been shown to be close to 100% in all these studies. However, sensitivity rates of brush cytology are rather disappointing, reported within a considerable range from 15% to 70%.^{104,107,129,130} Main reasons for the high rate of false-negative results are sampling errors and low tissue yield due to technical challenges, including difficult anatomic sites and poor visualization.¹⁰⁶ Moreover, the pathological assessment is difficult as illustrated by reports on a considerable

interobserver disagreement.^{102,131} Especially in PSC the distinction between benign and malignant cytology on brush is notoriously difficult due to altered cellular morphology caused by inflammation. Predictors of a positive yield of brush cytology include advanced age, mass size > 1 cm, stricture dilation before sampling, stricture length of > 1 cm, and increased serum levels of CA-19.9, alanine aminotransferase (ALT), and total bilirubin.^{114,132}

Similar to biliary brush cytology, bile aspiration cytology specimens from neoplastic biliary strictures demonstrate identical cellular alterations as compared with specimens from inflammatory biliary strictures, including hyperplasia or regenerative or degenerative alterations. In order to confirm neoplasia, increased nuclear–cytoplasmic ratio, variation in shape, and clumping of chromatin are essential features in cytological material.³⁰ Further research is required to explore the diagnostic accuracy of cytological examination from bile aspiration, since mainly small series were published with conflicting results and large ranges of sensitivity. Although promising results of bile aspiration were reported with a significantly higher sensitivity as compared with routine brushes (89% *versus* 37%), no difference in sensitivity between brushing and bile aspiration were observed when only adequate samples were examined and bile aspiration cytology needed to be repeated several times to obtain an acceptable sensitivity.^{29,133} Moreover, other studies did not confirm these findings and reported markedly lower sensitivities of 41–55%.^{30,134,135}

Immunohistochemistry

Immunohistochemical staining is a widely available method in order to investigate specific tumorigenesis-related protein expression patterns in brush and biopsy samples. In CCA, patterns of multiple antibodies have been evaluated in several studies, including insulin-like growth factor II mRNA-binding protein-3 (IMP3), tumor-associated protein p53, Mac-2 binding protein (Mac-2BP), interferon α -inducible protein 27 (IFI27), urokinase-type plasminogen activator (uPA), and S100P. Sensitivity and specificity of immunohistochemical staining of these proteins are reported in Table 2.^{101,136–149}

IMP3 is an oncofetal RNA-binding protein expressed in embryologic epithelial cells, myocytes

Table 1. Review of literature. Sensitivity and specificity of brush cytology and FISH analysis in sporadic and PSC-associated CCA.

Author	No. of brush samples	Brush cytology		FISH		Analysis
		Sensitivity (%)	Specificity (%)	Sensitivity (%)	Specificity (%)	
Bang <i>et al.</i> ²⁶	114	75	100			
Bardales <i>et al.</i> ⁸⁴	38	75	93			
Baron <i>et al.</i> ⁸⁵	110	18	98			
Binek <i>et al.</i> ⁸⁶	89	67	92			
Chaiterakij <i>et al.</i> ⁸⁷	99	38	100	55	100	
De Peralta-Venturina <i>et al.</i> ⁸⁸	74	89	96			
Desa <i>et al.</i> ⁸⁹	24	40	NR			
Eiholm <i>et al.</i> ⁹³	75	66	100			
Elek <i>et al.</i> ⁹⁰	103	53	100			
Farrell <i>et al.</i> ⁹⁴	46	57	80			
Ferrari <i>et al.</i> ⁹⁵	74	56	100			
Fritcher <i>et al.</i> ⁹¹	284	15	100	44	81	Polysomy or trisomy 7
Fritcher <i>et al.</i> ⁹⁷	498	20	99	43	99	
Fritcher <i>et al.</i> ⁹²	272	19	100	65	93	Probes 1q21, 7p12, 8q24, and 9p21
Foutch <i>et al.</i> ⁹⁶	7	57	100			
Glasbrenner <i>et al.</i> ⁹⁸	86	56	91			
Gonda <i>et al.</i> ⁹⁹	100	32	100	51	100	FISH + cytology
Govil <i>et al.</i> ¹⁰⁰	278	68	100			
Hamada <i>et al.</i> ¹⁰¹	60	57	100			
Harewood <i>et al.</i> ¹⁰²	113	18	100			
Howell <i>et al.</i> ¹⁰³	28	58	100			
Kipp <i>et al.</i> ¹⁰⁴	131	15	98	34	91	
Kitajima <i>et al.</i> ¹⁰⁵	51	73	100			
Kocjan and Smith ¹⁰⁶	267	44	100			
Kurzawinski <i>et al.</i> ¹⁰⁷	100	69	100			
Kushnir <i>et al.</i> ¹⁰⁸	101	26	98	39	100	HGD samples included
Layfield <i>et al.</i> ¹⁰⁹	108	44	98			

(Continued)

Table 1. (Continued)

Author	No. of brush samples	Brush cytology		FISH		Analysis
		Sensitivity (%)	Specificity (%)	Sensitivity (%)	Specificity (%)	
Lee <i>et al.</i> ¹¹⁰	149	37	100			
Liew <i>et al.</i> ¹¹¹	30	54	82	31	100	
Logrono <i>et al.</i> ¹¹²	183	48	98			
Macken <i>et al.</i> ¹¹³	123	63	96			
Mahmoudi <i>et al.</i> ¹¹⁴	199	61	98			
Mehmood <i>et al.</i> ⁷³	142	65	100			
Mohammad Alizadeh <i>et al.</i> ¹¹⁵	105	33	100			
Ponchon <i>et al.</i> ³⁵	210	35	97			
Pugliese <i>et al.</i> ¹¹⁶	22	73	100			
Pugliese <i>et al.</i> ³⁶	42	53	100			
Rabinovitz <i>et al.</i> ¹¹⁷	65	40	100			
Rösch <i>et al.</i> ¹¹⁸	50	46	100			
Ryan ¹¹⁹	69	44	100			
Salomao <i>et al.</i> ¹²⁰	73	40	94	64	94	
Schoeffl <i>et al.</i> ¹²¹	65	47	100			
Scudera <i>et al.</i> ¹²²	25	50	100			
Singhi <i>et al.</i> ¹²³	132	35	98			
Smoczynski <i>et al.</i> ¹²⁸	81	35	100	52	89	
Sugiyama <i>et al.</i> ¹²⁴	43	48	100			
Weber <i>et al.</i> ⁴⁰	58	41	100			
Zhai ¹²⁵	22	14	100	55	62	
<i>PSC-associated CCA</i>						
Bangarulingam <i>et al.</i> ⁸²	235			72	57	Polysomy or trisomy 3/7
Boberg <i>et al.</i> ⁷⁵	61	73	95			
Charatcharoenwitthaya <i>et al.</i> ¹²⁶	230	46	97	88	73	Polysomy or trisomy

(Continued)

Table 1. (Continued)

Author	No. of brush samples	Brush cytology		FISH		Analysis
		Sensitivity (%)	Specificity (%)	Sensitivity (%)	Specificity (%)	
Furmanczyk <i>et al.</i> ⁷⁶	107	63	100			
Halme <i>et al.</i> ¹²⁷	102	58	62			
Lal <i>et al.</i> ⁷⁷	21	67	94			
Levy <i>et al.</i> ⁸	34	7	100	29	100	
Lindberg <i>et al.</i> ⁷⁸	20	71	100			
Moreno Luna <i>et al.</i> ⁷⁹	86	18	100	70	86	
Ponsioen <i>et al.</i> ⁸⁰	47	60	89			
Singhi <i>et al.</i> ¹²³	37	8	100			
Siqueira <i>et al.</i> ⁸¹	318	46	100			
Von Seth <i>et al.</i> ⁸³	208			80	74	FISH + cytology

CCA, cholangiocarcinoma; FISH, fluorescence *in situ* hybridization; HGD, high grade dysplasia; NR, not reported; PSC, primary sclerosing cholangitis.

and placental tissue during embryogenesis.¹³⁷ In several, mainly gastrointestinal malignancies, protein expression can be significantly upregulated.¹³⁶ It has been demonstrated that 58–78% of bile duct carcinomas show intermediate to strong cytoplasmic staining of IMP3.^{137,143} IMP3 is also expressed in biliary tissue with low or high-grade dysplasia.¹³⁷ Sensitivity and specificity of IMP3 immunohistochemistry for the diagnosis of CCA are 64% and 100%, respectively. When staining is combined with routine cytology, sensitivity increases to 72% with a specificity of 100%.¹³⁶ Positive IMP3 immunohistochemistry is often associated with concurrent p53 overexpression and enhanced tumor proliferation, indicated by a significantly higher ki-67 staining in tumor tissue with a strong IMP3 expression, and is associated with reduced survival rates.

The protein p53 is a product of the *TP53* tumor suppressor gene, in which mutations occur in many cancers, including biliary carcinomas.¹⁵⁰ Staining biliary brush cytology and biopsies for p53 may be helpful to identify malignant strictures in samples showing indeterminate results on conventional brush cytology, since the majority of CCAs with *TP53* mutations demonstrates overexpression of p53 protein.^{148,151} In 17–60% of CCAs, an increased p53 protein expression is observed, more often in poorly differentiated neoplasia as compared with well differentiated neoplasia.^{140,146,147,152}

Mac-2BP is a cytoplasmic glycoprotein that interacts with galectin-3 on tumor cell surfaces and plays an important role in cell adhesion.¹⁵³ Approximately 94% of bile duct carcinomas show Mac-2BP expression, suggesting that this protein could be a diagnostic marker for biliary carcinomas.¹⁴² Nevertheless, due to a lack of data, Mac-2BP immunohistochemistry is not recommended at present for differentiation between benign and malignant biliary strictures.

IFI27 is an oncogene involving the innate immune system and cell proliferation.¹³⁹ High expression leads to cell proliferation and invasion. IFI27 knockdown in CCA has been shown to lead to cell cycle arrest in the S-phase, resulting in a lower cell proliferation rate.¹⁵⁴ In addition to diagnostic applications, this finding suggests that IFI27 might also be a potential treatment target.

Immunohistochemical analysis of uPA has been performed in a pilot study with 11 patients with

Table 2. Review of literature. Sensitivity and specificity of immunohistochemistry in CCA.

Author	Protein	No. of samples	Immunohistochemistry	
			Sensitivity (%)	Specificity (%)
Hart <i>et al.</i> ¹³⁶	IMP3	64	64	100
Riener <i>et al.</i> ¹³⁷	IMP3	113	47	100
Diamantis <i>et al.</i> ¹⁴⁰	p53	39	54	NR
Stewart <i>et al.</i> ¹⁴⁶	p53	66	46	98
Tascilar <i>et al.</i> ¹⁴⁷	p53	49	40	100
Yeo <i>et al.</i> ¹⁴⁸	p53	139	65	93
Ordonez <i>et al.</i> ¹⁴⁵	Mesothelin	19	37	NR
Yu <i>et al.</i> ¹⁴⁹	Mesothelin	24	33	NR
Koopmann <i>et al.</i> ¹⁴²	Mac-2	36	94	NR
Chiang <i>et al.</i> ¹³⁹	IFI27	96	45	NR
Gibbs <i>et al.</i> ¹⁴¹	uPA	11	73	NR
Hamada <i>et al.</i> ¹⁰¹	S100P	85	83	92
	S100P + cytology		90	92
Ali <i>et al.</i> ¹³⁸	KOC	99	67	99
	S100P		81	100
	Mesothelin		55	98
	MUC1		33	86
Levy <i>et al.</i> ¹⁴³	S100P	72	90	100
	IMP3		78	94
	VHL		93	94
	S100P + IMP3 + VHL		70	97
Ligato <i>et al.</i> ¹⁴⁴	KOC	44	92	95
	S100A4		79	95
	KOC + S100A4		100	95

CCA, cholangiocarcinoma; KOC, K homology domain-containing protein overexpressed in cancer; NR, not reported; uPA, urokinase-type plasminogen activator; VHL, von Hippel-Lindau.

known or suspected malignant strictures, demonstrating expression of this protein in 73% of the biliary cytology samples obtained during ERCP.¹⁴¹ uPA plays a role in tumor invasion, growth, and cellular migration leading to the development of metastases.

S100P is a member of the S100 calcium-binding proteins and is involved in multiple cellular processes, including cell cycle progression and differentiation. An increased expression level is frequently observed in CCA, while no expression is seen in healthy bile duct tissue.¹⁰¹ It has also

been shown that S100P expression level increases during pancreatic carcinogenesis.¹⁵⁵ Moreover, cell proliferation, survival, motility, and invasion are stimulated by S100P expression in an *in vitro* culture of cancer cells.¹⁵⁶

Lastly, biomarker panels have been suggested in the detection of CCAs, including KOC, S100P, and mesothelin.¹³⁸ At least two of these biomarkers need to be positive to achieve a sensitivity of 100% and a specificity of 99%. K homology domain-containing protein overexpressed in cancer (KOC) is an oncofetal RNA-binding protein, frequently positively expressed in pancreatic carcinomas.¹⁵⁷ In addition, one-third of CCAs demonstrates mesothelin overexpression, a differentiation antigen with expression normally limited to mesothelial cells.^{145,149} Another suggested immunohistochemical biomarker panel includes S100P, von Hippel-Lindau gene product (pVHL), and IMP3. Negative staining of S100P and IMP3 combined with positive staining of pVHL can be found in a significant number (69%) of biliary adenocarcinomas.¹⁴³ The VHL protein has a tumor suppression function, meaning that carcinogenic development can occur in case of inactivation of both VHL alleles.¹⁵⁸

In summary, many immunohistochemical tumor markers have been investigated with varying success rates. However, full appreciation of these ancillary techniques is hindered by the low number of carcinomas evaluated in these studies. Due to this lack of data, none of the available immunohistochemical markers is recommended for routine use in clinical practice.

Chromosomal instability

Biliary tract tumors are genomically unstable, leading to chromosomal copy-number alterations.¹⁵⁹ Several techniques can be used to demonstrate DNA quantity and abnormalities, including digital image analysis, microsatellite instability, fluorescence *in situ* hybridization and next-generation sequencing (NGS).

Digital image analysis (DIA) quantifies DNA content, chromatin distribution, and nuclear morphology, by using a camera interfaced with a microscope. The determination of these characteristics may help to distinguish between benign and malignant biliary strictures. However, the accuracy of DIA is quite disappointing and

comparable to routine brush cytology with a described sensitivity of 40% and specificity ranging between 77% and 92%.^{85,91}

Analysis of microsatellite DNA is also widely used for detecting different types of cancer. Microsatellites are short highly polymorphic DNA fragments composed of nucleotide repeats, located on many positions within the genome.¹⁶⁰ In genomic unstable tumor cells, microsatellites may be gained or lost, implying allelic imbalance. In addition, in tumor cells, defective in DNA mismatch repair, microsatellites are prone to deletion and insertion mutations during DNA replication. This phenomenon is known as microsatellite instability (MSI) and can be the result of defects in mismatch repair genes, including mutL homolog 1 (*MLH1*), mutS homolog 2 (*MSH2*), and mutS homolog 6 (*MSH6*).¹⁶¹ In addition, tumor clonality can be explored with microsatellite analysis. Microsatellite assays are able to detect identical genetic alterations in body fluids as found in the corresponding primary tumors, illustrating the clonality of the tumors.¹⁶²

Furthermore, fluorescence *in situ* hybridization (FISH) is a valuable strategy to add to the diagnostic work-up of biliary strictures. This technique utilizes fluorescently labelled complementary DNA probes targeting specific chromosomes or chromosomal loci of individual cells.¹⁶³ It allows detecting aneuploidy of chromosomes in biliary brushes or biopsies in order to distinguish between CCA and benign bile duct strictures (Figure 2). Several studies have investigated sensitivity and specificity of FISH on biliary brush samples in CCA and PSC-associated CCA. Table 1 provides an overview of 60 studies on both diagnoses. For CCA (non-PSC) reported sensitivity ranges from 31% to 65% and specificity is consistently reported close to 100%, and for PSC-associated CCA sensitivity ranges from 29% to 88% and specificity from 57% to 100%. All but one studies have included invasive carcinoma as study samples for FISH analysis; only Kushnir *et al.*¹⁰⁸ have included both invasive carcinoma and high-grade dysplasia. The range of reported sensitivities is considerable, which may be caused by various methods and endpoints used in the studies, including different probe sets and polysomy and/or trisomy as endpoints. Mostly, FISH leads to an enhanced accuracy of CCA diagnosis in addition to brush cytology assessment.^{87,111,120} Polysomy of chromosomes 3, 7, and 17, and loss of chromosome

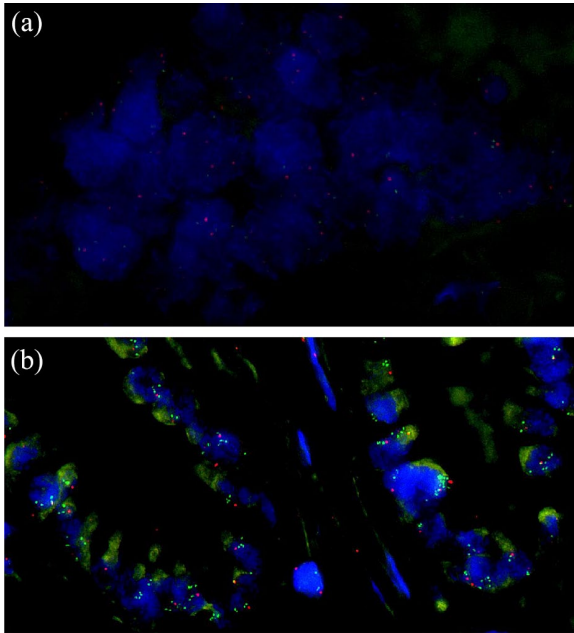

Figure 2. Examples of FISH negative (a) and positive (b) cases for *MYC* copy-number assessment. (a) Tumor cells with two signals for each of the two probes. (b) Tumor cells with *MYC* amplification. *MYC* (green); centromere-bounded probe (red).

locus 9p21 are well-known genetic alterations in malignancies.^{99,164} Also in patients with PSC, polysomy is suspicious for the presence of biliary neoplasia, especially in combination with an elevated serum CA-19.9 level.^{165,166} For the detection of CCA an optimized set of four probes has been suggested, containing DNA probes directed to chromosomes 1q21, 7p12, 8q24, and 9p21.⁹² *CDKN2A* is a 9p21 gene of which homozygous deletion and loss of heterozygosity is regularly found in CCA (5% and 20%, respectively).¹⁶⁷ In addition, *FGFR* genetic aberrations are also common in CCA, including *FGFR2* fusions and amplification of *FGFR19* and *FGFR3*.^{168,169} *FGFR2* fusions are typically observed in small-duct intrahepatic CCA.¹⁷⁰ Amplification of *ERBB2* and *EGFR* are less common in CCA, but both are also described in around 5–8% of patients.^{150,171} Amplification of these genes leads to overexpression of the corresponding proteins.

Finally, chromosomal imbalance can also be detected by NGS. Several algorithms have been currently developed to identify copy-number variations based on targeted amplicon sequencing data.^{172–175} In addition, single-nucleotide polymorphism (SNP) analysis is another suitable

NGS strategy to detect chromosomal imbalance.¹⁷⁶ During this analysis highly polymorphic SNP amplicons are included in the NGS panel, after which the status of each SNP can be interpreted as homozygous (noninformative), balanced heterozygous, or imbalanced heterozygous (loss or amplification of one allele).

Mutation profiling

Many studies have identified mutations in resection specimens of CCA, including in the genes *TP53*, *KRAS*, *ARID1A*, and *IDH1*.^{150,164,177–180} Mutations in *TP53* are most common in biliary tumors with a prevalence of 26%.¹⁵⁰ Also *KRAS* mutations are frequently detected in CCA (17%). Some studies have even reported a prevalence of *KRAS* mutations in resection specimens and biliary brushes up to 30–40%.^{181–185} In addition to the previous described chromosomal imbalance of *FGFR*, also mutations have been identified in this gene family, more often in *FGFR2* than in *FGFR1*, *FGFR3*, and *FGFR4*.¹⁶⁸ In contrast to an aggressive tumor progression in case of *TP53* and *KRAS* mutations, *FGFR* mutations correlate with a significantly indolent disease course.¹⁸⁶ Furthermore, in addition to the previously described amplification of *EGFR* in a small number of CCA patients, somatic mutations of the *EGFR* gene have also been described in biliary tract cancer.¹⁸⁷ Patients with these mutations might benefit from *EGFR* inhibitors, such as gefitinib or erlotinib, which are used in *EGFR* mutant lung cancer.^{188–190} Mutations in *GNAS* and *PIK3CA* are less frequently observed alterations in CCA.^{183,191}

Mutations differ between intrahepatic and extrahepatic CCA. *TP53* and *KRAS* mutations are more common in extrahepatic than in intrahepatic CCA (45% versus 35% and 40% versus 24%, respectively). Furthermore, mutations in *IDH1*, *ARID1A*, *BAP1*, *MCL1*, *NRAS*, and *PBRM1* are mainly detected in intrahepatic CCA, while *ERBB2*, *SMAD4*, *FBXW7*, *BRAF*, and *CDKN2A* alterations are mainly identified in extrahepatic CCA.^{192–196} A systematic review reported frequencies of *IDH1* mutations in intrahepatic CCA ranging from 5% to 56%, while less than 1% of the extrahepatic CCA showed *IDH1* mutations.¹⁹⁷ Mutations in PSC-associated CCA (PSC-CCA) are largely identical to mutations in sporadic (non-PSC-related) CCA, including alterations in *TP53*, *KRAS*, *IDH1*, and *SMAD4*.¹⁹⁸

In comparison to sporadic CCA, *ERBB2* mutations and amplification are more often observed in PSC-CCA.^{198,199}

NGS in both intraductal brushes and biopsies is promising for standard diagnostic care in biliary strictures. Different sequencing technologies are available, including Sanger, targeted sequencing, whole exome sequencing, and whole genome sequencing.²⁰⁰ All methods have unique characteristics, leading to differences in coverage, read length, ideal DNA input, and limit of detection for mutations, and are therefore not all appropriate for mutation profiling in brush cytology. Singhi *et al.*¹²³ have identified mutations in a considerable number of biliary brushes and biopsies by performing targeted NGS with a large gene panel. With this gene panel a sensitivity of 73% and specificity of 100% was reached for biliary neoplasia. The most prevalent genomic alterations consisted of mutations in *KRAS*, *TP53*, *CDKN2A*, *SMAD4*, *PIK3CA*, and *GNAS*. Overall, when routine cytology was combined with targeted NGS with a large gene panel, sensitivity increased from 36% to 60–80% with a specificity of 99%.^{123,185} Kushnir *et al.*¹⁰⁸ demonstrated that the combination of brush cytology, FISH analysis, and mutation profiling of *KRAS* resulted in an increase of the diagnostic performance with a sensitivity of 66% and a specificity of 100%. When a large gene panel of 39 potentially interesting genes was added to brush cytology examination, sensitivity increased to 85%, with a maintained high specificity of 96%.¹⁶⁴ The promising data of mutation profiling need further confirmation.

Mutation profiling on liquid biopsies is a promising technique for the diagnosis of CCA, especially when tissue sampling fails, and to monitor tumor response to (targeted) therapy.^{201–204} Genetic profiles of cell-free (cf)DNA in blood samples have been shown to match the profiles in CCA.^{205–207} As an alternative, the mutation profiles may be investigated in bile samples. According to a small case series, cfDNA genetic profile analysis in bile has a higher diagnostic value as compared with blood samples for the detection of mutation profiles of CCA.²⁰⁸ In addition, mutations may also be found in cfDNA from the supernatant fluids after biliary flushing during ERCP, similar to observations in samples obtained during bronchoscopy.²⁰⁹ This technique requires further evaluation for biliary lesions. Another promising

technique is the detection of circulating free microRNAs. MicroRNAs are small noncoding RNAs (21–23 nucleotides) that play an important role in cancer development by influencing many cellular processes, such as differentiation, proliferation, and apoptosis.^{210,211} Due to the remarkable stability of cfmicroRNAs in blood, these can be detected by various methods, including northern blotting, *in situ* hybridization, RT-PCR, microarray, and deep sequencing.^{212,213} Bernuzzi *et al.*²¹⁴ have identified several promising microRNAs as biomarkers for the diagnosis of PSC and CCA, including miR-200c for PSC and miR-194 for CCA. The analysis of microRNAs in serum might differentiate between PSC and CCA. According to a cohort study of 40 PSC, 40 CCA, 20 primary biliary cholangitis patients and 40 controls, the miR-483-5p and miR-222 were significantly more upregulated in CCA as compared with PSC. More data on the diagnostic value of microRNAs for the differentiation of benign and malignant biliary strictures are eagerly awaited.

In addition to diagnostic purposes, identifying mutations might also be important for the treatment of CCA. In several cancer types, suitable molecular targets have been identified for individualized targeted therapy, including *EGFR* and *BRAF* mutations in lung cancer and melanoma, respectively.^{215,216} The development of molecular targeted therapies in CCA is challenging due to the large variety of genetic aberrations.^{217–219} However, mutations in genes as *ERBB2*, *EGFR*, and *PIK3CA* are detected and agents with these genes as targets have been suggested for targeted therapy in CCA.²²⁰ Bankov *et al.*²²¹ identified 79 mutations in 39 intraductal biopsies of 16 CCA patients with targeted NGS, resulting in potentially therapeutic targets in 6/16 patients: *EPHA2*, *ERBB2*, *PIK3CA*, and *PTEN*. Unfortunately, several clinical trials have been performed in CCA with inhibitors of various targets in oncogenic pathways, including *MEK1/2*, *EGFR*, *ERBB2*, and *BRAF/VEGFR*, all of which did not show a pronounced clinical benefit.^{222–225} Also in PSC-CCA, potentially actionable molecular targets were identified, including *ERBB2*, *EGFR*, *MET*, and *MYC*.¹⁹⁹ However, clinical data of targeted therapy in PSC-CCA is scarce.

Methylation

Aberrant DNA methylation contributes to carcinogenesis in several types of tumors by inactivating

tumor suppressor genes.²²⁶ Normally, DNA methylation occurs at CpG sites, which are DNA regions where a guanine nucleotide follows a cytosine nucleotide. Hypermethylation is mostly located in the promoter regions, while dense CpG islands are usually devoid. Promoter hypermethylation of the CpG islands leads to transcriptional repression.²²⁷ In addition, global hypomethylation is also often found in neoplastic cells.²²⁸ However, the precise role of the hypomethylation and the mechanism to silence tumor suppressor genes are unclear. The epigenetic change of aberrant DNA methylation induces silencing of tumor suppressor genes and appears to be an early event in carcinogenesis.²²⁹ In many tumor types, including lung cancer, methylation plays a critical role in the initiation and progression of neoplasia.^{230,231} Tumor suppressor genes *MLH1*, *p14ARF*, *CDKN2A*, *CDH1*, *NPTX2*, *TFPI-2*, *APC*, *TIMP3*, *RASSF1*, and *DAPK* are commonly methylated in CCA.^{226,232,233} Approximately 80–85% of the biliary tract tumors shows methylation in at least one known tumor suppressor gene, while around 70% of CCA demonstrates methylation in at least three genes.^{226,234}

In addition, inactivation of tumor suppressor microRNAs by DNA methylation is frequently found in CCA.²³² MicroRNAs are involved in several pathways and deregulation of these small molecules can lead to progressive carcinogenesis of different types of cancer.²³⁵ For example, tumor suppressor miR-370 can be inactivated by DNA methylation in tumor cells of bile duct carcinomas.²³⁶ MiR-370 is downregulated by a high expression of interleukin-6, a pro-inflammatory cytokine. Overexpression of interleukin-6 is often found in CCA and may contribute to tumor cell growth by miRNAs deregulation, including miR-370.²³⁷

Detection of DNA methylation of tumor suppressor genes and microRNAs could be a valuable diagnostic tool for CCA. Besides, DNA methylation inhibitors might be promising for the treatment of these tumors. Further investigations of these techniques are required.

Conclusion

CCA is commonly diagnosed at an advanced stage and has a devastating prognosis. A low diagnostic yield of currently available diagnostic methods contributes to the late diagnosis of CCA. Genetic factors and a variety of signaling pathways are

involved in the carcinogenesis and are potential diagnostic targets. Current diagnostic work-up consists mainly of routine cytology examination, and in some centers the standard is assisted by FISH analysis or p53 immunohistochemistry. Genetic alterations and aberrant DNA methylation in biliary brushes and/or biopsies are promising diagnostic and prognostic markers for CCA, which are already implemented in the diagnostic work-flow of some laboratories. Amplification of 1q21, 7p12, 8q24, *ERBB2*, *EGFR*, and *FGFR* genes are observed in biliary tumors, as well as *CDKN2A* loss and *FGFR2* fusions. The majority of these potential markers could be identified by FISH or NGS and aid in a timely diagnosis of CCA. Prompted by the described considerations, in case of a high suspicion of malignant stricture, we would recommend obtaining both brush cytology and fluoroscopic-guided biopsies. NGS should be performed on this biliary material when results are inconclusive. A prominent position of molecular analyzes for the diagnosis of CCA may be awaited in the near future.

Conflict of interest statement

The authors declare that there is no conflict of interest.

Funding

The authors received no financial support for the research, authorship, and/or publication of this article.

ORCID iD

Annemarie C. de Vries  <https://orcid.org/0000-0001-5410-9878>

Supplemental material

Supplemental material for this article is available online.

References

1. Visrodia KH, Tabibian JH and Baron TH. Endoscopic management of benign biliary strictures. *World J Gastrointest Endosc* 2015; 7: 1003–1013.
2. Graziadei IW, Schwaighofer H, Koch R, *et al.* Long-term outcome of endoscopic treatment of biliary strictures after liver transplantation. *Liver Transpl* 2006; 12: 718–725.
3. Draganov P, Hoffman B, Marsh W, *et al.* Long-term outcome in patients with benign biliary

- strictures treated endoscopically with multiple stents. *Gastrointest Endosc* 2002; 55: 680–686.
4. Ponsioen CY, Vrouenraets SM, Prawirodirdjo W, *et al.* Natural history of primary sclerosing cholangitis and prognostic value of cholangiography in a Dutch population. *Gut* 2002; 51: 562–566.
 5. Tummala P, Munigala S, Eloubeidi MA, *et al.* Patients with obstructive jaundice and biliary stricture +/- mass lesion on imaging: prevalence of malignancy and potential role of EUS-FNA. *J Clin Gastroenterol* 2013; 47: 532–537.
 6. Weber A, Schmid RM and Prinz C. Diagnostic approaches for cholangiocarcinoma. *World J Gastroenterol* 2008; 14: 4131–4136.
 7. European Association for the Study of the Liver. EASL clinical practice guidelines: management of cholestatic liver diseases. *J Hepatol* 2009; 51: 237–267.
 8. Levy MJ, Baron TH, Clayton AC, *et al.* Prospective evaluation of advanced molecular markers and imaging techniques in patients with indeterminate bile duct strictures. *Am J Gastroenterol* 2008; 103: 1263–1273.
 9. Tsen A, Barbara M and Rosenkranz L. Dilemma of elevated CA 19-9 in biliary pathology. *Pancreatol* 2018; 18: 862–867.
 10. Karlsen TH, Folseraas T, Thorburn D, *et al.* Primary sclerosing cholangitis - a comprehensive review. *J Hepatol* 2017; 67: 1298–1323.
 11. Sharma S, Gurakar A and Jabbour N. Biliary strictures following liver transplantation: past, present and preventive strategies. *Liver Transpl* 2008; 14: 759–769.
 12. Thuluvath PJ, Pfau PR, Kimmey MB, *et al.* Biliary complications after liver transplantation: the role of endoscopy. *Endoscopy* 2005; 37: 857–863.
 13. Shah BB and Goenka MK. Approach to management of indeterminate biliary stricture. *Adv Res Gastroentero Hepatol* 2018; 10: 86–90.
 14. Ma MX, Jayasekeran V and Chong AK. Benign biliary strictures: prevalence, impact, and management strategies. *Clin Exp Gastroenterol* 2019; 12: 83–92.
 15. Xie C, Aloreidi K, Patel B, *et al.* Indeterminate biliary strictures: a simplified approach. *Expert Rev Gastroenterol Hepatol* 2018; 12: 189–199.
 16. Gerhards MF, Vos P, van Gulik TM, *et al.* Incidence of benign lesions in patients resected for suspicious hilar obstruction. *Br J Surg* 2001; 88: 48–51.
 17. Clayton RA, Clarke DL, Currie EJ, *et al.* Incidence of benign pathology in patients undergoing hepatic resection for suspected malignancy. *Surgeon* 2003; 1: 32–38.
 18. Razumilava N and Gores GJ. Cholangiocarcinoma. *Lancet* 2014; 383: 2168–2179.
 19. Brugge WR, De Witt J, Klapman JB, *et al.* Techniques for cytologic sampling of pancreatic and bile duct lesions: the Papanicolaou Society of Cytopathology guidelines. *Cytojournal* 2014; 11: 2.
 20. de Bellis M, Fogel EL, Sherman S, *et al.* Influence of stricture dilation and repeat brushing on the cancer detection rate of brush cytology in the evaluation of malignant biliary obstruction. *Gastrointest Endosc* 2003; 58: 176–182.
 21. Ornellas LC, Santos Gda C, Nakao FS, *et al.* Comparison between endoscopic brush cytology performed before and after biliary stricture dilation for cancer detection. *Arq Gastroenterol* 2006; 43: 20–23.
 22. Bank JS, Witt BL, Taylor LJ, *et al.* Diagnostic yield and accuracy of a new cytology brush design compared to standard brush cytology for evaluation of biliary strictures. *Diagn Cytopathol* 2018; 46: 234–238.
 23. Kylanpaa L, Boyd S, Ristimaki A, *et al.* A prospective randomised study of dense infinity cytological brush versus regularly used brush in pancreaticobiliary malignancy. *Scand J Gastroenterol* 2016; 51: 590–593.
 24. Fogel EL, deBellis M, McHenry L, *et al.* Effectiveness of a new long cytology brush in the evaluation of malignant biliary obstruction: a prospective study. *Gastrointest Endosc* 2006; 63: 71–77.
 25. Nakahara K, Michikawa Y, Morita R, *et al.* Diagnostic ability of endoscopic bile cytology using a newly designed biliary scraper for biliary strictures. *Dig Dis Sci* 2019; 64: 241–248.
 26. Bang KB, Kim HJ, Park JH, *et al.* Comparison of brush and basket cytology in differential diagnosis of bile duct stricture at endoscopic retrograde cholangiopancreatography. *Hepatobiliary Pancreat Dis Int* 2014; 13: 622–627.
 27. Sakuma Y, Kodama Y, Sogabe Y, *et al.* Diagnostic performance of a new endoscopic scraper for malignant biliary strictures: a multicenter prospective study. *Gastrointest Endosc* 2017; 85: 371–379.
 28. Tsuchiya T, Yokoyama Y, Ebata T, *et al.* Randomized controlled trial on timing and

- number of sampling for bile aspiration cytology. *J Hepatobiliary Pancreat Sci* 2014; 21: 433–438.
29. Abdelghani YA, Arisaka Y, Masuda D, *et al.* Bile aspiration cytology in diagnosis of bile duct carcinoma: factors associated with positive yields. *J Hepatobiliary Pancreat Sci* 2012; 19: 370–378.
 30. Kurzawinski T, Deery A and Davidson BR. Diagnostic value of cytology for biliary stricture. *Br J Surg* 1993; 80: 414–421.
 31. De Bellis M, Sherman S, Fogel EL, *et al.* Tissue sampling at ERCP in suspected malignant biliary strictures (part 1). *Gastrointest Endosc* 2002; 56: 552–561.
 32. Howell DA, Beveridge RP, Bosco J, *et al.* Endoscopic needle aspiration biopsy at ERCP in the diagnosis of biliary strictures. *Gastrointest Endosc* 1992; 38: 531–535.
 33. Selvaggi SM. Biliary brushing cytology. *Cytopathology* 2004; 15: 74–79.
 34. Karlsen TH, Vesterhus M and Boberg KM. Review article: controversies in the management of primary biliary cirrhosis and primary sclerosing cholangitis. *Aliment Pharmacol Ther* 2014; 39: 282–301.
 35. Ponchon T, Gagnon P, Berger F, *et al.* Value of endobiliary brush cytology and biopsies for the diagnosis of malignant bile duct stenosis: results of a prospective study. *Gastrointest Endosc* 1995; 42: 565–572.
 36. Pugliese V, Conio M, Nicolo G, *et al.* Endoscopic retrograde forceps biopsy and brush cytology of biliary strictures: a prospective study. *Gastrointest Endosc* 1995; 42: 520–526.
 37. Nanda A, Brown JM, Berger SH, *et al.* Triple modality testing by endoscopic retrograde cholangiopancreatography for the diagnosis of cholangiocarcinoma. *Therap Adv Gastroenterol* 2015; 8: 56–65.
 38. Naitoh I, Nakazawa T, Kato A, *et al.* Predictive factors for positive diagnosis of malignant biliary strictures by transpapillary brush cytology and forceps biopsy. *J Dig Dis* 2016; 17: 44–51.
 39. Navaneethan U, Njei B, Lourdasamy V, *et al.* Comparative effectiveness of biliary brush cytology and intraductal biopsy for detection of malignant biliary strictures: a systematic review and meta-analysis. *Gastrointest Endosc* 2015; 81: 168–176.
 40. Weber A, von Weyhern C, Fend F, *et al.* Endoscopic transpapillary brush cytology and forceps biopsy in patients with hilar cholangiocarcinoma. *World J Gastroenterol* 2008; 14: 1097–1101.
 41. Aabakken L, Karlsen TH, Albert J, *et al.* Role of endoscopy in primary sclerosing cholangitis: European Society of Gastrointestinal Endoscopy (ESGE) and European Association for the Study of the Liver (EASL) clinical guideline. *Endoscopy* 2017; 49: 588–608.
 42. Lee SJ, Lee YS, Lee MG, *et al.* Triple-tissue sampling during endoscopic retrograde cholangiopancreatography increases the overall diagnostic sensitivity for cholangiocarcinoma. *Gut Liver* 2014; 8: 669–673.
 43. Yamashita Y, Ueda K, Kawaji Y, *et al.* The wire-grasping method as a new technique for forceps biopsy of biliary strictures: a prospective randomized controlled study of effectiveness. *Gut Liver* 2016; 10: 642–648.
 44. Kawakami H, Kuwatani M, Etoh K, *et al.* Endoscopic retrograde cholangiography versus peroral cholangioscopy to evaluate intraepithelial tumor spread in biliary cancer. *Endoscopy* 2009; 41: 959–964.
 45. Draganov PV, Chauhan S, Wagh MS, *et al.* Diagnostic accuracy of conventional and cholangioscopy-guided sampling of indeterminate biliary lesions at the time of ERCP: a prospective, long-term follow-up study. *Gastrointest Endosc* 2012; 75: 347–353.
 46. Hammerle CW, Haider S, Chung M, *et al.* Endoscopic retrograde cholangiopancreatography complications in the era of cholangioscopy: is there an increased risk? *Dig Liver Dis* 2012; 44: 754–758.
 47. Moon JH and Choi HJ. The role of direct peroral cholangioscopy using an ultraslim endoscope for biliary lesions: indications, limitations, and complications. *Clin Endosc* 2013; 46: 537–539.
 48. Korrapati P, Ciolino J, Wani S, *et al.* The efficacy of peroral cholangioscopy for difficult bile duct stones and indeterminate strictures: a systematic review and meta-analysis. *Endosc Int Open* 2016; 4: E263–E275.
 49. Nishikawa T, Tsuyuguchi T, Sakai Y, *et al.* Comparison of the diagnostic accuracy of peroral video-cholangioscopic visual findings and cholangioscopy-guided forceps biopsy findings for indeterminate biliary lesions: a prospective study. *Gastrointest Endosc* 2013; 77: 219–226.
 50. Navaneethan U, Hasan MK, Kommaraju K, *et al.* Digital, single-operator cholangiopancreatography in the diagnosis and management of pancreatobiliary disorders: a multicenter clinical

- experience (with video). *Gastrointest Endosc* 2016; 84: 649–655.
51. Sioulas AD, El-Masry MA, Groth S, *et al.* Prospective evaluation of the short access cholangioscopy for stone clearance and evaluation of indeterminate strictures. *Hepatobiliary Pancreat Dis Int* 2017; 16: 96–103.
 52. Fukuda Y, Tsuyuguchi T, Sakai Y, *et al.* Diagnostic utility of peroral cholangioscopy for various bile-duct lesions. *Gastrointest Endosc* 2005; 62: 374–382.
 53. Kalaitzakis E, Webster GJ, Oppong KW, *et al.* Diagnostic and therapeutic utility of single-operator peroral cholangioscopy for indeterminate biliary lesions and bile duct stones. *Eur J Gastroenterol Hepatol* 2012; 24: 656–664.
 54. Laleman W, Verraes K, Van Steenberghe W, *et al.* Usefulness of the single-operator cholangioscopy system SpyGlass in biliary disease: a single-center prospective cohort study and aggregated review. *Surg Endosc* 2017; 31: 2223–2232.
 55. Manta R, Frazzoni M, Conigliaro R, *et al.* SpyGlass single-operator peroral cholangioscopy in the evaluation of indeterminate biliary lesions: a single-center, prospective, cohort study. *Surg Endosc* 2013; 27: 1569–1572.
 56. Navaneethan U, Hasan MK, Lourdasamy V, *et al.* Single-operator cholangioscopy and targeted biopsies in the diagnosis of indeterminate biliary strictures: a systematic review. *Gastrointest Endosc* 2015; 82: 608–614.e2.
 57. Ramchandani M, Reddy DN, Gupta R, *et al.* Role of single-operator peroral cholangioscopy in the diagnosis of indeterminate biliary lesions: a single-center, prospective study. *Gastrointest Endosc* 2011; 74: 511–519.
 58. Siddiqui AA, Mehendiratta V, Jackson W, *et al.* Identification of cholangiocarcinoma by using the Spyglass Spyscope system for peroral cholangioscopy and biopsy collection. *Clin Gastroenterol Hepatol* 2012; 10: 466–471; quiz e48.
 59. Tieu AH, Kumbhari V, Jakhete N, *et al.* Diagnostic and therapeutic utility of SpyGlass® peroral cholangioscopy in intraductal biliary disease: single-center, retrospective, cohort study. *Dig Endosc* 2015; 27: 479–485.
 60. Hartman DJ, Slivka A, Giusto DA, *et al.* Tissue yield and diagnostic efficacy of fluoroscopic and cholangioscopic techniques to assess indeterminate biliary strictures. *Clin Gastroenterol Hepatol* 2012; 10: 1042–1046.
 61. Dunbar K and Canto M. Confocal endomicroscopy. *Curr Opin Gastroenterol* 2008; 24: 631–637.
 62. Kiesslich R, Goetz M, Angus EM, *et al.* Identification of epithelial gaps in human small and large intestine by confocal endomicroscopy. *Gastroenterology* 2007; 133: 1769–1778.
 63. Shieh FK, Drumm H, Nathanson MH, *et al.* High-definition confocal endomicroscopy of the common bile duct. *J Clin Gastroenterol* 2012; 46: 401–406.
 64. Meining A, Chen YK, Pleskow D, *et al.* Direct visualization of indeterminate pancreaticobiliary strictures with probe-based confocal laser endomicroscopy: a multicenter experience. *Gastrointest Endosc* 2011; 74: 961–968.
 65. Slivka A, Gan I, Jamidar P, *et al.* Validation of the diagnostic accuracy of probe-based confocal laser endomicroscopy for the characterization of indeterminate biliary strictures: results of a prospective multicenter international study. *Gastrointest Endosc* 2015; 81: 282–290.
 66. Talreja JP, Sethi A, Jamidar PA, *et al.* Interpretation of probe-based confocal laser endomicroscopy of indeterminate biliary strictures: is there any interobserver agreement? *Dig Dis Sci* 2012; 57: 3299–3302.
 67. Caillol F, Filoche B, Gaidhane M, *et al.* Refined probe-based confocal laser endomicroscopy classification for biliary strictures: the Paris classification. *Dig Dis Sci* 2013; 58: 1784–1789.
 68. Kahaleh M, Giovannini M, Jamidar P, *et al.* Probe-based confocal laser endomicroscopy for indeterminate biliary strictures: refinement of the image interpretation classification. *Gastroenterol Res Pract* 2015; 2015: 675210.
 69. Siddiqui MT, Gokaslan ST, Saboorian MH, *et al.* Comparison of ThinPrep and conventional smears in detecting carcinoma in bile duct brushings. *Cancer* 2003; 99: 205–210.
 70. Ylagan LR, Liu LH and Maluf HM. Endoscopic bile duct brushing of malignant pancreatic biliary strictures: retrospective study with comparison of conventional smear and ThinPrep techniques. *Diagn Cytopathol* 2003; 28: 196–204.
 71. Prendeville S, Brosnan T, Browne TJ, *et al.* Automated Cellient™ cytoblocks: better, stronger, faster? *Cytopathology* 2014; 25: 372–380.
 72. Pitman MB and Layfield LJ. Guidelines for pancreaticobiliary cytology from the Papanicolaou Society of Cytopathology: a review. *Cancer Cytopathol* 2014; 122: 399–411.

73. Mehmood S, Loya A and Yusuf MA. Biliary brush cytology revisited. *Acta Cytol* 2016; 60: 167–172.
74. Pitman MB, Centeno BA, Ali SZ, *et al.* Standardized terminology and nomenclature for pancreatobiliary cytology: the Papanicolaou Society of Cytopathology guidelines. *Cytojournal* 2014; 11(Suppl. 1): 3.
75. Boberg KM, Jebsen P, Clausen OP, *et al.* Diagnostic benefit of biliary brush cytology in cholangiocarcinoma in primary sclerosing cholangitis. *J Hepatol* 2006; 45: 568–574.
76. Furmanczyk PS, Grieco VS and Agoff SN. Biliary brush cytology and the detection of cholangiocarcinoma in primary sclerosing cholangitis: evaluation of specific cytomorphologic features and CA19-9 levels. *Am J Clin Pathol* 2005; 124: 355–360.
77. Lal A, Okonkwo A, Schindler S, *et al.* Role of biliary brush cytology in primary sclerosing cholangitis. *Acta Cytol* 2004; 48: 9–12.
78. Lindberg B, Arnelo U, Bergquist A, *et al.* Diagnosis of biliary strictures in conjunction with endoscopic retrograde cholangiopancreatography, with special reference to patients with primary sclerosing cholangitis. *Endoscopy* 2002; 34: 909–916.
79. Moreno Luna LE, Kipp B, Halling KC, *et al.* Advanced cytologic techniques for the detection of malignant pancreatobiliary strictures. *Gastroenterology* 2006; 131: 1064–1072.
80. Ponsioen CY, Vrouenraets SM, van Milligen de Wit AW, *et al.* Value of brush cytology for dominant strictures in primary sclerosing cholangitis. *Endoscopy* 1999; 31: 305–309.
81. Siqueira E, Schoen RE, Silverman W, *et al.* Detecting cholangiocarcinoma in patients with primary sclerosing cholangitis. *Gastrointest Endosc* 2002; 56: 40–47.
82. Bangarulingam SY, Bjornsson E, Enders F, *et al.* Long-term outcomes of positive fluorescence in situ hybridization tests in primary sclerosing cholangitis. *Hepatology* 2010; 51: 174–180.
83. von Seth E, Ouchterlony H, Dobra K, *et al.* Diagnostic performance of a stepwise cytological algorithm for biliary malignancy in primary sclerosing cholangitis. *Liver Int* 2019; 39: 382–388.
84. Bardales RH, Stanley MW, Simpson DD, *et al.* Diagnostic value of brush cytology in the diagnosis of duodenal, biliary, and ampullary neoplasms. *Am J Clin Pathol* 1998; 109: 540–548.
85. Baron TH, Harewood GC, Rumalla A, *et al.* A prospective comparison of digital image analysis and routine cytology for the identification of malignancy in biliary tract strictures. *Clin Gastroenterol Hepatol* 2004; 2: 214–219.
86. Binek J, Lindenmann N, Meyenberger CM, *et al.* Malignant biliary stenosis: conventional cytology versus DNA image cytometry. *Surg Endosc* 2011; 25: 1808–1813.
87. Chaiteerakij R, Barr Fritcher EG, Angsuwatcharakon P, *et al.* Fluorescence in situ hybridization compared with conventional cytology for the diagnosis of malignant biliary tract strictures in Asian patients. *Gastrointest Endosc* 2016; 83: 1228–1235.
88. de Peralta-Venturina MN, Wong DK, Purslow MJ, *et al.* Biliary tract cytology in specimens obtained by direct cholangiographic procedures: a study of 74 cases. *Diagn Cytopathol* 1996; 14: 334–348.
89. Desa LA, Akosa AB, Lazzara S, *et al.* Cytodiagnosis in the management of extrahepatic biliary stricture. *Gut* 1991; 32: 1188–1191.
90. Elek G, Gyokeres T, Schafer E, *et al.* Early diagnosis of pancreatobiliary duct malignancies by brush cytology and biopsy. *Pathol Oncol Res* 2005; 11: 145–155.
91. Barr Fritcher EG, Kipp BR, Slezak JM, *et al.* Correlating routine cytology, quantitative nuclear morphometry by digital image analysis, and genetic alterations by fluorescence in situ hybridization to assess the sensitivity of cytology for detecting pancreatobiliary tract malignancy. *Am J Clin Pathol* 2007; 128: 272–279.
92. Barr Fritcher EG, Voss JS, Brankley SM, *et al.* An optimized set of fluorescence in situ hybridization probes for detection of pancreatobiliary tract cancer in cytology brush samples. *Gastroenterology* 2015; 149: 1813–1824.
93. Eiholm S, Thielsen P and Kromann-Andersen H. Endoscopic brush cytology from the biliary duct system is still valuable. *Dan Med J* 2013; 60: A4656.
94. Farrell RJ, Jain AK, Brandwein SL, *et al.* The combination of stricture dilation, endoscopic needle aspiration, and biliary brushings significantly improves diagnostic yield from malignant bile duct strictures. *Gastrointest Endosc* 2001; 54: 587–594.
95. Ferrari Júnior AP, Lichtenstein DR, Slivka A, *et al.* Brush cytology during ERCP for the diagnosis of biliary and pancreatic malignancies. *Gastrointest Endosc* 1994; 40: 140–145.

96. Foutch PG, Harlan JR, Kerr D, *et al.* Wire-guided brush cytology: a new endoscopic method for diagnosis of bile duct cancer. *Gastrointest Endosc* 1989; 35: 243–247.
97. Fritcher EG, Kipp BR, Halling KC, *et al.* A multivariable model using advanced cytologic methods for the evaluation of indeterminate pancreatobiliary strictures. *Gastroenterology* 2009; 136: 2180–2186.
98. Glasbrenner B, Ardan M, Boeck W, *et al.* Prospective evaluation of brush cytology of biliary strictures during endoscopic retrograde cholangiopancreatography. *Endoscopy* 1999; 31: 712–717.
99. Gonda TA, Viterbo D, Gausman V, *et al.* Mutation profile and fluorescence in situ hybridization analyses increase detection of malignancies in biliary strictures. *Clin Gastroenterol Hepatol* 2017; 15: 913–919.
100. Govil H, Reddy V, Kluskens L, *et al.* Brush cytology of the biliary tract: retrospective study of 278 cases with histopathologic correlation. *Diagn Cytopathol* 2002; 26: 273–277.
101. Hamada S, Satoh K, Hirota M, *et al.* Calcium-binding protein S100P is a novel diagnostic marker of cholangiocarcinoma. *Cancer Sci* 2011; 102: 150–156.
102. Harewood GC, Baron TH, Stadheim LM, *et al.* Prospective, blinded assessment of factors influencing the accuracy of biliary cytology interpretation. *Am J Gastroenterol* 2004; 99: 1464–1469.
103. Howell DA, Parsons WG, Jones MA, *et al.* Complete tissue sampling of biliary strictures at ERCP using a new device. *Gastrointest Endosc* 1996; 43: 498–502.
104. Kipp BR, Stadheim LM, Halling SA, *et al.* A comparison of routine cytology and fluorescence in situ hybridization for the detection of malignant bile duct strictures. *Am J Gastroenterol* 2004; 99: 1675–1681.
105. Kitajima Y, Ohara H, Nakazawa T, *et al.* Usefulness of transpapillary bile duct brushing cytology and forceps biopsy for improved diagnosis in patients with biliary strictures. *J Gastroenterol Hepatol* 2007; 22: 1615–1620.
106. Kocjan G and Smith AN. Bile duct brushings cytology: potential pitfalls in diagnosis. *Diagn Cytopathol* 1997; 16: 358–363.
107. Kurzawinski TR, Deery A, Dooley JS, *et al.* A prospective study of biliary cytology in 100 patients with bile duct strictures. *Hepatology* 1993; 18: 1399–1403.
108. Kushnir VM, Mullady DK, Das K, *et al.* The diagnostic yield of malignancy comparing cytology, FISH, and molecular analysis of cell free cytology brush supernatant in patients with biliary strictures undergoing endoscopic retrograde cholangiography (ERC): a prospective study. *J Clin Gastroenterol* 2019; 53: 686–692.
109. Layfield LJ, Wax TD, Lee JG, *et al.* Accuracy and morphologic aspects of pancreatic and biliary duct brushings. *Acta Cytol* 1995; 39: 11–18.
110. Lee JG, Leung JW, Baillie J, *et al.* Benign, dysplastic, or malignant—making sense of endoscopic bile duct brush cytology: results in 149 consecutive patients. *Am J Gastroenterol* 1995; 90: 722–726.
111. Liew ZH, Loh TJ, Lim TKH, *et al.* Role of fluorescence in situ hybridization in diagnosing cholangiocarcinoma in indeterminate biliary strictures. *J Gastroenterol Hepatol* 2018; 33: 315–319.
112. Logrono R, Kurtycz DF, Molina CP, *et al.* Analysis of false-negative diagnoses on endoscopic brush cytology of biliary and pancreatic duct strictures: the experience at 2 university hospitals. *Arch Pathol Lab Med* 2000; 124: 387–392.
113. Macken E, Drijkoningen M, Van Aken E, *et al.* Brush cytology of ductal strictures during ERCP. *Acta Gastroenterol Belg* 2000; 63: 254–259.
114. Mahmoudi N, Enns R, Amar J, *et al.* Biliary brush cytology: factors associated with positive yields on biliary brush cytology. *World J Gastroenterol* 2008; 14: 569–573.
115. Mohammad Alizadeh AH, Mousavi M, Salehi B, *et al.* Biliary brush cytology in the assessment of biliary strictures at a tertiary center in Iran. *Asian Pac J Cancer Prev* 2011; 12: 2793–2796.
116. Pugliese V, Barone D, Saccomanno S, *et al.* Tissue sampling from the common bile duct through endoscopic retrograde cholangiopancreatography, endoscopic papillo(sphincter)otomy and drainage in juxtapapillary malignancies. *Surg Endosc* 1987; 1: 83–87.
117. Rabinovitz M, Zajko AB, Hassanein T, *et al.* Diagnostic value of brush cytology in the diagnosis of bile duct carcinoma: a study in 65 patients with bile duct strictures. *Hepatology* 1990; 12: 747–752.

118. Rosch T, Hofrichter K, Frimberger E, *et al.* ERCP or EUS for tissue diagnosis of biliary strictures? A prospective comparative study. *Gastrointest Endosc* 2004; 60: 390–396.
119. Ryan ME. Cytologic brushings of ductal lesions during ERCP. *Gastrointest Endosc* 1991; 37: 139–142.
120. Salomao M, Gonda TA, Margolskee E, *et al.* Strategies for improving diagnostic accuracy of biliary strictures. *Cancer Cytopathol* 2015; 123: 244–252.
121. Schoefl R, Haefner M, Wrba F, *et al.* Forceps biopsy and brush cytology during endoscopic retrograde cholangiopancreatography for the diagnosis of biliary stenoses. *Scand J Gastroenterol* 1997; 32: 363–368.
122. Scudera PL, Koizumi J and Jacobson IM. Brush cytology evaluation of lesions encountered during ERCP. *Gastrointest Endosc* 1990; 36: 281–284.
123. Singhi AD, Nikiforova MN, Chennat J, *et al.* Integrating next-generation sequencing to endoscopic retrograde cholangiopancreatography (ERCP)-obtained biliary specimens improves the detection and management of patients with malignant bile duct strictures. *Gut*. Epub ahead of print 10 April 2019. DOI: 10.1136/gutjnl-2018-317817.
124. Sugiyama M, Atomi Y, Wada N, *et al.* Endoscopic transpapillary bile duct biopsy without sphincterotomy for diagnosing biliary strictures: a prospective comparative study with bile and brush cytology. *Am J Gastroenterol* 1996; 91: 465–467.
125. Zhai J. UroVysion multi-target fluorescence in situ hybridization assay for the detection of malignant bile duct brushing specimens: a comparison with routine cytology. *Acta Cytol* 2018; 62: 295–301.
126. Charatcharoenwitthaya P, Enders FB, Halling KC, *et al.* Utility of serum tumor markers, imaging, and biliary cytology for detecting cholangiocarcinoma in primary sclerosing cholangitis. *Hepatology* 2008; 48: 1106–1117.
127. Halme L, Arola J, Numminen K, *et al.* Biliary dysplasia in patients with primary sclerosing cholangitis: additional value of DNA ploidy. *Liver Int* 2012; 32: 783–789.
128. Smoczynski M, Jablonska A, Matyskiel A, *et al.* Routine brush cytology and fluorescence in situ hybridization for assessment of pancreatobiliary strictures. *Gastrointest Endosc* 2012; 75: 65–73.
129. Volmar KE, Vollmer RT, Routbort MJ, *et al.* Pancreatic and bile duct brushing cytology in 1000 cases: review of findings and comparison of preparation methods. *Cancer* 2006; 108: 231–238.
130. Stewart CJ, Mills PR, Carter R, *et al.* Brush cytology in the assessment of pancreatobiliary strictures: a review of 406 cases. *J Clin Pathol* 2001; 54: 449–455.
131. Adamsen S, Olsen M, Jendresen MB, *et al.* Endobiliary brush biopsy: intra- and interobserver variation in cytological evaluation of brushings from bile duct strictures. *Scand J Gastroenterol* 2006; 41: 597–603.
132. Kuzu UB, Odemis B, Turhan N, *et al.* The diagnostic value of brush cytology alone and in combination with tumor markers in pancreatobiliary strictures. *Gastroenterol Res Pract* 2015; 2015: 580254.
133. Curcio G, Traina M, Mocciaro F, *et al.* Intraductal aspiration: a promising new tissue-sampling technique for the diagnosis of suspected malignant biliary strictures. *Gastrointest Endosc* 2012; 75: 798–804.
134. Hattori M, Nagino M, Ebata T, *et al.* Prospective study of biliary cytology in suspected perihilar cholangiocarcinoma. *Br J Surg* 2011; 98: 704–709.
135. Nieburgs HE, Dreiling DA, Rubio C, *et al.* The morphology of cells in duodenal-drainage smears: histologic origin and pathologic significance. *Am J Dig Dis* 1962; 7: 489–505.
136. Hart J, Parab M, Mandich D, *et al.* IMP3 immunocytochemical staining increases sensitivity in the routine cytologic evaluation of biliary brush specimens. *Diagn Cytopathol* 2012; 40: 321–326.
137. Riener MO, Fritzsche FR, Clavien PA, *et al.* IMP3 expression in lesions of the biliary tract: a marker for high-grade dysplasia and an independent prognostic factor in bile duct carcinomas. *Hum Pathol* 2009; 40: 1377–1383.
138. Ali A, Brown V, Denley S, *et al.* Expression of KOC, S100P, mesothelin and MUC1 in pancreatobiliary adenocarcinomas: development and utility of a potential diagnostic immunohistochemistry panel. *BMC Clin Pathol* 2014; 14: 35.
139. Chiang KC, Huang ST, Wu RC, *et al.* Interferon alpha-inducible protein 27 is an oncogene and highly expressed in cholangiocarcinoma patients with poor survival. *Cancer Manag Res* 2019; 11: 1893–1905.

140. Diamantis I, Karamitopoulou E, Perentes E, *et al.* p53 protein immunoreactivity in extrahepatic bile duct and gallbladder cancer: correlation with tumor grade and survival. *Hepatology* 1995; 22: 774–779.
141. Gibbs JF, Schlieman M, Singh P, *et al.* A pilot study of urokinase-type Plasminogen Activator (uPA) overexpression in the brush cytology of patients with malignant pancreatic or biliary strictures. *HPB Surg* 2009; 2009: 805971.
142. Koopmann J, Thuluvath PJ, Zahurak ML, *et al.* Mac-2-binding protein is a diagnostic marker for biliary tract carcinoma. *Cancer* 2004; 101: 1609–1615.
143. Levy M, Lin F, Xu H, *et al.* S100P, von Hippel-Lindau gene product, and IMP3 serve as a useful immunohistochemical panel in the diagnosis of adenocarcinoma on endoscopic bile duct biopsy. *Hum Pathol* 2010; 41: 1210–1219.
144. Ligato S, Zhao H, Mandich D, *et al.* KOC (K homology domain-containing protein overexpressed in cancer) and S100A4-protein immunoreactivity improves the diagnostic sensitivity of biliary brushing cytology for diagnosing pancreaticobiliary malignancies. *Diagn Cytopathol* 2008; 36: 561–567.
145. Ordonez NG. Application of mesothelin immunostaining in tumor diagnosis. *Am J Surg Pathol* 2003; 27: 1418–1428.
146. Stewart CJ and Burke GM. Value of p53 immunostaining in pancreatico-biliary brush cytology specimens. *Diagn Cytopathol* 2000; 23: 308–313.
147. Tascilar M, Sturm PD, Caspers E, *et al.* Diagnostic p53 immunostaining of endobiliary brush cytology: preoperative cytology compared with the surgical specimen. *Cancer* 1999; 87: 306–311.
148. Yeo MK, Kim KH, Lee YM, *et al.* The usefulness of adding p53 immunocytochemistry to bile drainage cytology for the diagnosis of malignant biliary strictures. *Diagn Cytopathol* 2017; 45: 592–597.
149. Yu L, Feng M, Kim H, *et al.* Mesothelin as a potential therapeutic target in human cholangiocarcinoma. *J Cancer* 2010; 1: 141–149.
150. Wardell CP, Fujita M, Yamada T, *et al.* Genomic characterization of biliary tract cancers identifies driver genes and predisposing mutations. *J Hepatol* 2018; 68: 959–969.
151. Kamp EJCA, Peppelenbosch MP, Doukas M, *et al.* THU-014: Primary sclerosing cholangitis-associated biliary neoplasia demonstrates a high inter- and intratumour heterogeneity. *J Hepatol* 2019; 70: e141–e382.
152. Itoi T, Takei K, Shinohara Y, *et al.* K-ras codon 12 and p53 mutations in biopsy specimens and bile from biliary tract cancers. *Pathol Int* 1999; 49: 30–37.
153. Sasaki T, Brakebusch C, Engel J, *et al.* Mac-2 binding protein is a cell-adhesive protein of the extracellular matrix which self-assembles into ring-like structures and binds beta1 integrins, collagens and fibronectin. *EMBO J* 1998; 17: 1606–1613.
154. Wang H, Qiu X, Lin S, *et al.* Knockdown of IFI27 inhibits cell proliferation and invasion in oral squamous cell carcinoma. *World J Surg Oncol* 2018; 16: 64.
155. Downen SE, Crnogorac-Jurcevic T, Gangeswaran R, *et al.* Expression of S100P and its novel binding partner S100PBPR in early pancreatic cancer. *Am J Pathol* 2005; 166: 81–92.
156. Arumugam T, Simeone DM, Van Golen K, *et al.* S100P promotes pancreatic cancer growth, survival, and invasion. *Clin Cancer Res* 2005; 11: 5356–5364.
157. Yantiss RK, Woda BA, Fanger GR, *et al.* KOC (K homology domain-containing protein overexpressed in cancer): a novel molecular marker that distinguishes between benign and malignant lesions of the pancreas. *Am J Surg Pathol* 2005; 29: 188–195.
158. Iliopoulos O, Kibel A, Gray S, *et al.* Tumour suppression by the human von Hippel-Lindau gene product. *Nat Med* 1995; 1: 822–826.
159. Shiraishi K, Okita K, Kusano N, *et al.* A comparison of DNA copy number changes detected by comparative genomic hybridization in malignancies of the liver, biliary tract and pancreas. *Oncology* 2001; 60: 151–161.
160. Ashley MV and Dow BD. The use of microsatellite analysis in population biology: background, methods and potential applications. *EXS* 1994; 69: 185–201.
161. Sideris M and Papagrigoriadis S. Molecular biomarkers and classification models in the evaluation of the prognosis of colorectal cancer. *Anticancer Res* 2014; 34: 2061–2068.
162. Mao L, Lee DJ, Tockman MS, *et al.* Microsatellite alterations as clonal markers for the detection of human cancer. *Proc Natl Acad Sci USA* 1994; 91: 9871–9875.
163. Adler DG and Witt B. Cytologic diagnosis of biliary strictures: FISH or cut the sensitivity rate? *Dig Dis Sci* 2018; 63: 549–550.

164. Dudley JC, Zheng Z, McDonald T, *et al.* Next-generation sequencing and fluorescence in situ hybridization have comparable performance characteristics in the analysis of pancreaticobiliary brushings for malignancy. *J Mol Diagn* 2016; 18: 124–130.
165. Barr Fritcher EG, Voss JS, Jenkins SM, *et al.* Primary sclerosing cholangitis with equivocal cytology: fluorescence in situ hybridization and serum CA 19-9 predict risk of malignancy. *Cancer Cytopathol* 2013; 121: 708–717.
166. Eaton JE, Gossard AA and Talwalkar JA. Recall processes for biliary cytology in primary sclerosing cholangitis. *Curr Opin Gastroenterol* 2014; 30: 287–294.
167. Tannapfel A, Benicke M, Katalinic A, *et al.* Frequency of p16(INK4A) alterations and K-ras mutations in intrahepatic cholangiocarcinoma of the liver. *Gut* 2000; 47: 721–727.
168. Jain A, Borad MJ, Kelley RK, *et al.* Cholangiocarcinoma with FGFR genetic aberrations: a unique clinical phenotype. *JCO Precis Oncol* 2018; 2: 1–12.
169. Mahipal A, Tella SH, Kommalapati A, *et al.* FGFR2 genomic aberrations: achilles heel in the management of advanced cholangiocarcinoma. *Cancer Treat Rev* 2019; 78: 1–7.
170. Kendall T, Verheij J, Gaudio E, *et al.* Anatomical, histomorphological and molecular classification of cholangiocarcinoma. *Liver Int* 2019; 39(Suppl. 1): 7–18.
171. Nakazawa K, Dobashi Y, Suzuki S, *et al.* Amplification and overexpression of c-erbB-2, epidermal growth factor receptor, and c-met in biliary tract cancers. *J Pathol* 2005; 206: 356–365.
172. Frampton GM, Fichtenholtz A, Otto GA, *et al.* Development and validation of a clinical cancer genomic profiling test based on massively parallel DNA sequencing. *Nat Biotechnol* 2013; 31: 1023–1031.
173. Boeva V, Popova T, Lienard M, *et al.* Multi-factor data normalization enables the detection of copy number aberrations in amplicon sequencing data. *Bioinformatics* 2014; 30: 3443–3450.
174. Grasso C, Butler T, Rhodes K, *et al.* Assessing copy number alterations in targeted, amplicon-based next-generation sequencing data. *J Mol Diagn* 2015; 17: 53–63.
175. Pritchard CC, Salipante SJ, Koehler K, *et al.* Validation and implementation of targeted capture and sequencing for the detection of actionable mutation, copy number variation, and gene rearrangement in clinical cancer specimens. *J Mol Diagn* 2014; 16: 56–67.
176. Dubbink HJ, Atmodimedjo PN, van Marion R, *et al.* Diagnostic detection of allelic losses and imbalances by next-generation sequencing: 1p/19q co-deletion analysis of gliomas. *J Mol Diagn* 2016; 18: 775–786.
177. Yoo KH, Kim NK, Kwon WI, *et al.* Genomic alterations in biliary tract cancer using targeted sequencing. *Transl Oncol* 2016; 9: 173–178.
178. Yoon KA, Woo SM, Kim YH, *et al.* Somatic mutations from whole exome sequencing analysis of the patients with biliary tract cancer. *Genomics Inform* 2018; 16: e35.
179. Braconi C, Roessler S, Kruk B, *et al.* Molecular perturbations in cholangiocarcinoma: is it time for precision medicine? *Liver Int* 2019; 39(Suppl. 1): 32–42.
180. Nakamura H, Arai Y, Totoki Y, *et al.* Genomic spectra of biliary tract cancer. *Nat Genet* 2015; 47: 1003–1010.
181. Ahrendt SA, Rashid A, Chow JT, *et al.* p53 overexpression and K-ras gene mutations in primary sclerosing cholangitis-associated biliary tract cancer. *J Hepatobiliary Pancreat Surg* 2000; 7: 426–431.
182. Boberg KM, Schrupf E, Bergquist A, *et al.* Cholangiocarcinoma in primary sclerosing cholangitis: K-ras mutations and Tp53 dysfunction are implicated in the neoplastic development. *J Hepatol* 2000; 32: 374–380.
183. Hsu M, Sasaki M, Igarashi S, *et al.* KRAS and GNAS mutations and p53 overexpression in biliary intraepithelial neoplasia and intrahepatic cholangiocarcinomas. *Cancer* 2013; 119: 1669–1674.
184. Kipp BR, Fritcher EG, Clayton AC, *et al.* Comparison of KRAS mutation analysis and FISH for detecting pancreaticobiliary tract cancer in cytology specimens collected during endoscopic retrograde cholangiopancreatography. *J Mol Diagn* 2010; 12: 780–786.
185. Sturm PD, Rauws EA, Hruban RH, *et al.* Clinical value of K-ras codon 12 analysis and endobiliary brush cytology for the diagnosis of malignant extrahepatic bile duct stenosis. *Clin Cancer Res* 1999; 5: 629–635.
186. Jain A, Kwong LN and Javle M. Genomic profiling of biliary tract cancers and implications for clinical practice. *Curr Treat Options Oncol* 2016; 17: 58.

187. Leone F, Cavalloni G, Pignochino Y, *et al.* Somatic mutations of epidermal growth factor receptor in bile duct and gallbladder carcinoma. *Clin Cancer Res* 2006; 12: 1680–1685.
188. Geurts-Giele WR, Dirx-van der Velden AW, Bartalits NM, *et al.* Molecular diagnostics of a single multifocal non-small cell lung cancer case using targeted next-generation sequencing. *Virchows Arch* 2013; 462: 249–254.
189. Paez JG, Janne PA, Lee JC, *et al.* EGFR mutations in lung cancer: correlation with clinical response to gefitinib therapy. *Science* 2004; 304: 1497–1500.
190. Faris JE and Zhu AX. Targeted therapy for biliary tract cancers. *J Hepatobiliary Pancreat Sci* 2012; 19: 326–336.
191. Moon A, Chin S, Kim HK, *et al.* EGFR, COX2, p-AKT expression and PIK3CA mutation in distal extrahepatic bile duct carcinoma. *Pathology* 2016; 48: 35–40.
192. Churi CR, Shroff R, Wang Y, *et al.* Mutation profiling in cholangiocarcinoma: prognostic and therapeutic implications. *PLoS One* 2014; 9: e115383.
193. Lee H, Wang K, Johnson A, *et al.* Comprehensive genomic profiling of extrahepatic cholangiocarcinoma reveals a long tail of therapeutic targets. *J Clin Pathol* 2016; 69: 403–408.
194. Putra J, de Abreu FB, Peterson JD, *et al.* Molecular profiling of intrahepatic and extrahepatic cholangiocarcinoma using next-generation sequencing. *Exp Mol Pathol* 2015; 99: 240–244.
195. Weinberg BA, Xiu J, Lindberg MR, *et al.* Molecular profiling of biliary cancers reveals distinct molecular alterations and potential therapeutic targets. *J Gastrointest Oncol* 2019; 10: 652–662.
196. Jiao Y, Pawlik TM, Anders RA, *et al.* Exome sequencing identifies frequent inactivating mutations in BAP1, ARID1A and PBRM1 in intrahepatic cholangiocarcinomas. *Nat Genet* 2013; 45: 1470–1473.
197. Boscoe AN, Rolland C and Kelley RK. Frequency and prognostic significance of isocitrate dehydrogenase 1 mutations in cholangiocarcinoma: a systematic literature review. *J Gastrointest Oncol* 2019; 10: 751–765.
198. Kamp EJCA, Dinjens WNM, Doukas M, *et al.* THU-015: Mutational signatures during the neoplastic cascade towards cholangiocarcinoma in primary sclerosing cholangitis. *J Hepatol* 2019; 70: e141–e382.
199. Goeppert B, Folseraas T, Roessler S, *et al.* Genomic characterization of cholangiocarcinoma in primary sclerosing cholangitis reveals therapeutic opportunities. *Hepatology* 2020; 72: 1253–1266.
200. Rehm HL, Bale SJ, Bayrak-Toydemir P, *et al.* ACMG clinical laboratory standards for next-generation sequencing. *Genet Med* 2013; 15: 733–747.
201. Shen N, Zhang D, Yin L, *et al.* Bile cell-free DNA as a novel and powerful liquid biopsy for detecting somatic variants in biliary tract cancer. *Oncol Rep* 2019; 42: 549–560.
202. Husain H, Melnikova VO, Kosco K, *et al.* Monitoring daily dynamics of early tumor response to targeted therapy by detecting circulating tumor DNA in urine. *Clin Cancer Res* 2017; 23: 4716–4723.
203. Rizzo A, Ricci AD, Tavolari S, *et al.* Circulating tumor DNA in biliary tract cancer: current evidence and future perspectives. *Cancer Genomics Proteomics* 2020; 17: 441–452.
204. Benesova L, Belsanova B, Suchanek S, *et al.* Mutation-based detection and monitoring of cell-free tumor DNA in peripheral blood of cancer patients. *Anal Biochem* 2013; 433: 227–234.
205. Ettrich TJ, Schwerdel D, Dolnik A, *et al.* Genotyping of circulating tumor DNA in cholangiocarcinoma reveals diagnostic and prognostic information. *Sci Rep* 2019; 9: 13261.
206. Zill OA, Greene C, Sebisano D, *et al.* Cell-free DNA next-generation sequencing in pancreatobiliary carcinomas. *Cancer Discov* 2015; 5: 1040–1048.
207. Pishvaian MJ, Joseph Bender R, Matrisian LM, *et al.* A pilot study evaluating concordance between blood-based and patient-matched tumor molecular testing within pancreatic cancer patients participating in the Know Your Tumor (KYT) initiative. *Oncotarget* 2016; 8: 83446–83456.
208. Driescher C, Fuchs K, Haeberle L, *et al.* Bile-based cell-free DNA analysis is a reliable diagnostic tool in pancreatobiliary cancer. *Cancers (Basel)* 2020; 13: 39.
209. Kawahara A, Fukumitsu C, Taira T, *et al.* Epidermal growth factor receptor mutation status in cell-free DNA supernatant of bronchial washings and brushings. *Cancer Cytopathol* 2015; 123: 620–628.

210. Di Leva G, Garofalo M and Croce CM. MicroRNAs in cancer. *Annu Rev Pathol* 2014; 9: 287–314.
211. Kong YW, Ferland-McCollough D, Jackson TJ, *et al.* MicroRNAs in cancer management. *Lancet Oncol* 2012; 13: e249–e258.
212. Schwarzenbach H. The clinical relevance of circulating, exosomal miRNAs as biomarkers for cancer. *Expert Rev Mol Diagn* 2015; 15: 1159–1169.
213. Mitchell PS, Parkin RK, Kroh EM, *et al.* Circulating microRNAs as stable blood-based markers for cancer detection. *Proc Natl Acad Sci U S A* 2008; 105: 10513–10518.
214. Bernuzzi F, Marabita F, Lleo A, *et al.* Serum microRNAs as novel biomarkers for primary sclerosing cholangitis and cholangiocarcinoma. *Clin Exp Immunol* 2016; 185: 61–71.
215. Gray-Schopfer V, Wellbrock C and Marais R. Melanoma biology and new targeted therapy. *Nature* 2007; 445: 851–857.
216. Janku F, Stewart DJ and Kurzrock R. Targeted therapy in non-small-cell lung cancer—is it becoming a reality? *Nat Rev Clin Oncol* 2010; 7: 401–414.
217. Zhu AX and Hezel AF. Development of molecularly targeted therapies in biliary tract cancers: reassessing the challenges and opportunities. *Hepatology* 2011; 53: 695–704.
218. Lamarca A, Barriuso J, McNamara MG, *et al.* Molecular targeted therapies: ready for “prime time” in biliary tract cancer. *J Hepatol* 2020; 73: 170–185.
219. Hezel AF, Deshpande V and Zhu AX. Genetics of biliary tract cancers and emerging targeted therapies. *J Clin Oncol* 2010; 28: 3531–3540.
220. Rahnemai-Azar AA, Abbasi A, Acher AW, *et al.* Emerging pathways for precision medicine in management of cholangiocarcinoma. *Surg Oncol* 2020; 35: 47–55.
221. Bankov K, Doring C, Schneider M, *et al.* Sequencing of intraductal biopsies is feasible and potentially impacts clinical management of patients with indeterminate biliary stricture and cholangiocarcinoma. *Clin Transl Gastroenterol* 2018; 9: 151.
222. Bekaii-Saab T, Phelps MA, Li X, *et al.* Multi-institutional phase II study of selumetinib in patients with metastatic biliary cancers. *J Clin Oncol* 2011; 29: 2357–2363.
223. Philip PA, Mahoney MR, Allmer C, *et al.* Phase II study of erlotinib in patients with advanced biliary cancer. *J Clin Oncol* 2006; 24: 3069–3074.
224. Ramanathan RK, Belani CP, Singh DA, *et al.* A phase II study of lapatinib in patients with advanced biliary tree and hepatocellular cancer. *Cancer Chemother Pharmacol* 2009; 64: 777–783.
225. Bengala C, Bertolini F, Malavasi N, *et al.* Sorafenib in patients with advanced biliary tract carcinoma: a phase II trial. *Br J Cancer* 2010; 102: 68–72.
226. Lee S, Kim WH, Jung HY, *et al.* Aberrant CpG island methylation of multiple genes in intrahepatic cholangiocarcinoma. *Am J Pathol* 2002; 161: 1015–1022.
227. Andresen K, Boberg KM, Vedeld HM, *et al.* Novel target genes and a valid biomarker panel identified for cholangiocarcinoma. *Epigenetics* 2012; 7: 1249–1257.
228. Baylin SB, Herman JG, Graff JR, *et al.* Alterations in DNA methylation: a fundamental aspect of neoplasia. *Adv Cancer Res* 1998; 72: 141–196.
229. Timmer MR, Beuers U, Fockens P, *et al.* Genetic and epigenetic abnormalities in primary sclerosing cholangitis-associated cholangiocarcinoma. *Inflamm Bowel Dis* 2013; 19: 1789–1797.
230. Fujiwara K, Fujimoto N, Tabata M, *et al.* Identification of epigenetic aberrant promoter methylation in serum DNA is useful for early detection of lung cancer. *Clin Cancer Res* 2005; 11: 1219–1225.
231. Belinsky SA, Nikula KJ, Palmisano WA, *et al.* Aberrant methylation of *p16^{INK4a}* is an early event in lung cancer and a potential biomarker for early diagnosis. *Proc Natl Acad Sci USA* 1998; 95: 11891–11896.
232. Nakaoka T, Saito Y and Saito H. Aberrant DNA methylation as a biomarker and a therapeutic target of cholangiocarcinoma. *Int J Mol Sci* 2017; 18: 1111.
233. Wong N, Li L, Tsang K, *et al.* Frequent loss of chromosome 3p and hypermethylation of RASSF1A in cholangiocarcinoma. *J Hepatol* 2002; 37: 633–639.
234. Yang B, House MG, Guo M, *et al.* Promoter methylation profiles of tumor suppressor genes in intrahepatic and extrahepatic cholangiocarcinoma. *Mod Pathol* 2005; 18: 412–420.

Visit SAGE journals online
[journals.sagepub.com/
home/tag](http://journals.sagepub.com/home/tag)

 SAGE journals

235. Calin GA and Croce CM. MicroRNA signatures in human cancers. *Nat Rev Cancer* 2006; 6: 857–866.
236. Meng F, Wehbe-Janek H, Henson R, *et al.* Epigenetic regulation of microRNA-370 by interleukin-6 in malignant human cholangiocytes. *Oncogene* 2008; 27: 378–386.
237. Meng F, Yamagiwa Y, Ueno Y, *et al.* Over-expression of interleukin-6 enhances cell survival and transformed cell growth in human malignant cholangiocytes. *J Hepatol* 2006; 44: 1055–1065.