



Correction to: The clinical features, management options and complications of paediatric femoral fractures

Sean Duffy¹ · Yael Gelfer² · Alex Trompeter² · Anna Clarke³ · Fergal Monsell³

Published online: 31 May 2021
© The Author(s) 2021

Correction to:

European Journal of Orthopaedic Surgery & Traumatology
<https://doi.org/10.1007/s00590-021-02933-1>

The original version of this article unfortunately contained a mistake. Figure 3 was incorrect.

The corrected Fig. 3 is given in the following page.

The original article has been corrected.

Open Access This article is licensed under a Creative Commons Attribution 4.0 International License, which permits use, sharing, adaptation, distribution and reproduction in any medium or format, as long as you give appropriate credit to the original author(s) and the source, provide a link to the Creative Commons licence, and indicate if changes were made. The images or other third party material in this article are included in the article's Creative Commons licence, unless indicated otherwise in a credit line to the material. If material is not included in the article's Creative Commons licence and your intended use is not permitted by statutory regulation or exceeds the permitted use, you will need to obtain permission directly from the copyright holder. To view a copy of this licence, visit <http://creativecommons.org/licenses/by/4.0/>.

Publisher's Note Springer Nature remains neutral with regard to jurisdictional claims in published maps and institutional affiliations.

The original article can be found online at <https://doi.org/10.1007/s00590-021-02933-1>.

✉ Fergal Monsell
fergal.monsell@me.com

¹ Severn Deanery, Bristol, UK

² St George's Hospital, London, UK

³ Bristol Children's Hospital, Bristol, UK



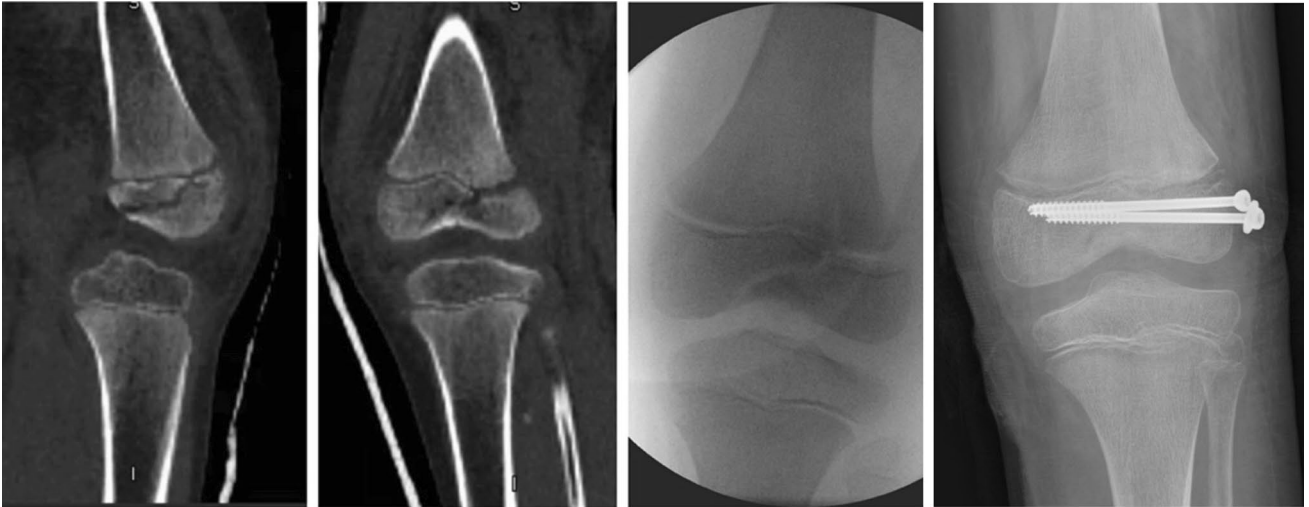

Fig. 3 CT scan and intraoperative image demonstrating a SH III fracture with subsequent screw fixation