



Assessment of Blood–Brain Barrier Integrity in Tuberculous Meningitis Using Dynamic Contrast-Enhanced MR Perfusion

Shruti Kumar¹ Paramjeet Singh¹ Sameer Vyas¹ Manish Modi² Vivek Agarwal¹
Manoj Kumar Goyal² Naveen Sankhyan³

¹Department of Radiodiagnosis and Imaging, Post Graduate Institute of Medical Education and Research (PGIMER), Chandigarh, India

²Department of Neurology, Post Graduate Institute of Medical Education and Research (PGIMER), Chandigarh, India

³Department of Pediatric Neurology, Post Graduate Institute of Medical Education and Research (PGIMER), Chandigarh, India

Address for correspondence Paramjeet Singh, MD Radiodiagnosis, Department of Radiodiagnosis and Imaging, Post Graduate Institute of Medical Education and Research (PGIMER), Chandigarh 160012, India (e-mail: param.pgidr@yahoo.in).

Indian J Radiol Imaging 2021;31:30–36.

Abstract

Objective Tuberculous meningitis (TBM) is the most common form of central nervous system tuberculosis. The aim of the study was to quantitatively evaluate blood–brain barrier (BBB) perfusion changes in TBM patients using dynamic contrast-enhanced (DCE) MR perfusion.

Methods and Material Thirty untreated patients of TBM and 10 healthy controls were prospectively evaluated by conventional imaging and DCE MR perfusion. Mean permeability indices— K_{trans} and V_e —were calculated from multiple regions of interest (ROIs) placed in basal cisterns and comparison was done between the patients and controls.

Results The permeability indices were significantly higher (where $p < 0.001$) in cisterns of TBM patients who showed basal meningeal enhancement when compared with healthy controls. Significant differences in permeability were observed between “enhancing” cases and controls as well as in “enhancing” cases when compared with the “non-enhancing” cases. However, no significant difference was observed in the mean cisternal value between “non-enhancing” cases and the controls. K_{trans} with a cutoff value of > 0.0838 had 81.6% sensitivity and 78.6% specificity in differentiating cases and controls while V_e mean value with a cutoff value of 0.0703 showed 86.8% sensitivity and 91.4% specificity in predicting the permeability difference between the cases and controls.

Conclusion DCE MR perfusion is useful in the quantitative measurement of disruption of BBB and perfusion alterations in patients of TBM.

Keywords

- ▶ blood–brain barrier
- ▶ MR perfusion
- ▶ tuberculous meningitis

DOI <https://doi.org/10.1055/s-0041-1729119>
ISSN 0971-3026

© 2021. Indian Radiological Association

This is an open access article published by Thieme under the terms of the Creative Commons Attribution-NonDerivative-NonCommercial-License, permitting copying and reproduction so long as the original work is given appropriate credit. Contents may not be used for commercial purposes, or adapted, remixed, transformed or built upon. (<https://creativecommons.org/licenses/by-nc-nd/4.0/>).

Thieme Medical and Scientific Publishers Private Ltd. A-12, Second Floor, Sector -2, NOIDA -201301, India

Introduction

Central nervous system (CNS) infection due to TB includes two clinical categories: tuberculous meningitis (TBM) and parenchymal disease of brain and spine.¹ TBM remains the commonest cause of chronic meningitis in developing countries like India. TBM is the most lethal form of extrapulmonary TB and remains a major global health problem with a high mortality rate.² Prompt diagnosis and institution of proper treatment is essential because the clinical outcome depends greatly on the stage at which treatment is initiated. The causative organism of TBM is *Mycobacterium tuberculosis*, which spreads via hematogenous route to the meninges as well as brain parenchyma. The dissemination occurs from the lungs which is the primary source of infection in majority of the cases. Following this, multiple tubercular granulomas are formed in the subpial location of the brain. The tubercular bacteria are released in the CSF after their rupture which leads to the pathogenesis of TBM. The hallmark of TBM is meningeal inflammation and formation of thick gelatinous exudates in the basal parts of the brain.^{3,4}

Meningeal inflammation in TB is attributed to inflammatory cytokines and chemokines as well as factors released by the infectious organisms which lead to disruption of blood-brain barrier (BBB).⁵⁻⁷ Methods to quantitatively measure the disruption of BBB and the ongoing inflammation have been limited in the past, owing to the complexity of the techniques involved. Hitherto, MRI in meningitis is used to demonstrate meningeal enhancement and other intracranial complications associated with the disease.^{8,9} dynamic contrast-enhanced magnetic resonance (DCE MR) perfusions and their physiological indices of permeability (K_{trans}) and leakage (V_e) give information related to the integrity of BBB and changes in the extravascular extracellular space and help in the quantitative measurement of BBB disruption, which is not possible by routine post-contrast T1-weighted MRI.¹⁰⁻¹² We have tried to highlight MRI's capability to provide quantitative data on BBB functionality in patients of TB meningitis by acquiring quantifiable permeability parameters. We hypothesize that leakiness of BBB in TBM leads to perfusion changes which can be measured quantitatively using DCE perfusion MR imaging.

Materials and Methods

Patients

This was a prospective study performed in a tertiary care hospital with Institutional ethical clearance in which 30 consecutive patients with clinical diagnostic criteria of TB meningitis were included. Taking the clinical picture, CSF changes, and the presence of extra neural TB into account, diagnostic criteria for TBM, modified from Ahuja et al, were used.¹³ The criteria included clinical picture of meningitis like fever, headache, vomiting, neck stiffness, altered mentation, etc., along with supporting CSF evidence of the disease (high protein, low glucose and raised lymphocytes, and acid fast bacilli), and presence of extra neural site of tuberculosis as evidenced by appropriate mycobacterial tests and radiology,

along with response to antituberculosis therapy (ATT). The gold standard for confirmation in our study was TB PCR of CSF samples and only those patients who tested positive were included in the final study.

Informed and written consent was taken from all the patients or guardians before the study. All patients were evaluated for their demographical profile (age and sex), clinical symptoms (seizure, fever, signs of meningitis, etc.) and laboratory findings. Only those cases of TBM were included in the study who had either not been started on ATT or were in early stage of empirical treatment (< 2 weeks) on the basis of clinical findings, on the assumption that short period of treatment would not alter the permeability characteristics. Apart from the patients, we also included 10 controls in our study who underwent brain MRI for nonspecific complaints and were found to have normal structural brain MRI findings. These were patients who underwent MRI brain for other clinical conditions like headache, vertigo, and neuropsychiatric illnesses; and were found to have normal structural brain MRI findings. Informed and written consent was taken from all the controls as well.

MRI Protocol

All patients underwent DCE MRI using a dedicated 16 element head coil at 1.5T MR Unit (Siemens, Magnetom Aera; Siemens Healthcare, Erlangen, Germany). DCE was performed after acquiring routine brain sequences. DCE imaging was performed using a three-dimensional-spoiled gradient recalled echo (3D-SPGR) sequence (repetition time or TR: 4.65 milliseconds; echo time or TE: 1.6 seconds; field of view (FOV): 230 × 100; matrix: 230 × 230; flip angle of 12 degrees; slice thickness: 3.6). At the fourth acquisition, gadolinium contrast agent gadodiamide (Gd-DTPA-BMA), at a dose of 0.1 mmol/kg of body weight was administered intravenously at a rate of injection of 2.5 to 3 mL/s (using an MR compatible power injector, MEDRAD, Spectris Solaris EP), followed by a bolus injection of 15 to 20 mL saline flush. A total of three series were acquired. To calculate the baseline T1 relaxation time per pixel (baseline T1 map), two T1 reference series with different flip angles (2 and 15 degrees, respectively) were acquired. The two-reference series were identical to the DCE series in terms of field of view, orientation, resolution, slice thickness, number of slices with a TR of 3.79 milliseconds and TE of 1.38 milliseconds. A DCE series was acquired with 40 dynamics, with high temporal resolution and flow artifact reduction.

Image Processing and Analysis

Parametric maps that reflected different permeability indices were generated on the Syngo MR workplace for post-processing. Bilateral symmetrical region of interests (ROIs) were placed on seven regions (area: 2–2.5 cm²) of the brain (► **Fig. 1**): (1) Suprasellar cistern; (2) Interpeduncular cistern; (3) Prepontine cistern; (4) Ambient cistern; (5) Bilateral sylvian fissures (right and left); (6) Quadrigeminal cistern. Two ROIs were placed symmetrically in each of the areas described above and a mean of those two ROIs was taken. Detailed analysis of the parametric maps was done,

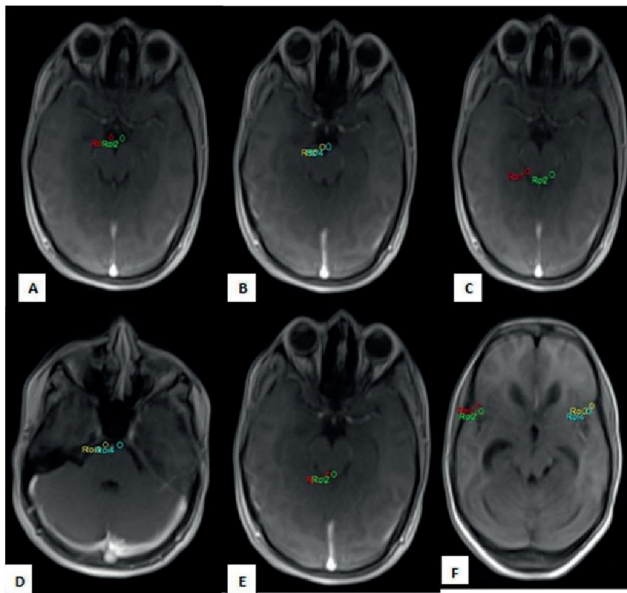

Fig. 1 Axial MR images showing placement of ROIs in the basal cisterns. Bilateral symmetrical ROIs were placed in the following basal cisterns-suprasellar cistern (A), interpeduncular cistern (B), ambient cistern (C), prepontine cistern (D), quadrigeminal cistern (E), and bilateral sylvian fissures (F). MR, magnetic resonance; ROI, region of interests.

and the mean permeability indices were accordingly calculated. This was done by an independent observer who was blinded to the clinical data. The pharmacokinetic calculation was done on a pixel-by-pixel basis using a two-compartment model. The calculation was done based on the Extended Tofts Model.¹⁴ The results were provided as parametric maps and in tabular form. The perfusion parameters consisting of K_{trans} , V_e thus obtained at the end of the study were analyzed to look for BBB disruption as a result of meningeal inflammation. DCE MR perfusion results were interpreted by two experienced neuroradiologists having 15 and 10 years of experience, respectively.

Statistical Analysis

Analysis was conducted using IBM SPSS statistics (version 22.0). All statistical tests were two-sided and were performed at a significance level of $\alpha = 0.05$. Mann-Whitney test for comparison of permeability indices between two groups (cases vs. controls, basal enhancement vs. controls, no basal enhancement vs. controls) was made for each ROI. Receiver operating characteristic (ROC) curves were calculated to find maximal cutoff values of permeability indices by plotting of sensitivity versus specificity.

Results

There were 20 males and 10 females with age ranged from 11 to 68 years (mean age: 29.5 years). Nine patients in their early stages of the disease presented with fever, headache, neck stiffness, vomiting, etc. Thirteen patients showed focal neurological deficits in addition to the above-mentioned symptoms while eight cases were brought in

comatose state (►Table 1 showing clinical findings in the patients). Distributions of structural MRI changes are shown in ►Table 2 and distributions of location of basal exudates are shown in ►Table 3. The basal cisterns showed variable enhancing exudates in 17 patients. Tuberculomas were seen in 17 patients. Hydrocephalus was seen in 16 patients. Cerebral infarction was seen in 14 patients. Convexity/leptomeningeal enhancement was seen in only eight patients. Ten cases showed basal exudates in interpeduncular cistern, eight in suprasellar cistern, and seven in ambient cistern. Five cases showed basal exudates in the sylvian fissures, five in prepontine, and three in quadrigeminal cisterns.

Comparison of mean permeability indices: among the cases analyzed, the mean cistern $K_{trans} \pm SD$ value for patients showing visible meningeal enhancement (“enhancing cases”) was 0.1382 ± 0.06636 while the mean cisternal $V_e \pm SD$ value was 0.2841 ± 0.22813 and showed higher permeability (►Fig. 2). The mean cisternal $K_{trans} \pm SD$ value for patients not showing visible meningeal enhancement (“non-enhancing cases”) was 0.0506 ± 0.05279 while the mean cisternal $V_e \pm SD$ value was 0.0403 ± 0.05074 and showed lower permeability (►Fig. 3). Among the controls analyzed, the mean cisternal $K_{trans} \pm SD$ value was 0.0566 ± 0.0686 while the mean cisternal $V_e \pm SD$ value was 0.0331

Table 1 Clinical findings in the patients

Clinical features	Number of patients
Fever, headache, vomiting, neck stiffness (stage 1)	9
Meningeal signs associated with focal neurological deficit (stage 2)	13
Comatose (stage 3)	8

Table 2 Distribution of structural MRI changes

Structural MRI changes	Number of patients
Basal exudates	17
Tuberculomas	17
Hydrocephalus	16
Cerebral infarction	14
Convexity enhancement	8

Table 3 Distribution of location of basal exudates

Location of basal exudates	Number of patients
Interpeduncular	10
Suprasellar	8
Ambient	7
Sylvian fissures (right, left)	5
Prepontine	5
Quadrigeminal	3

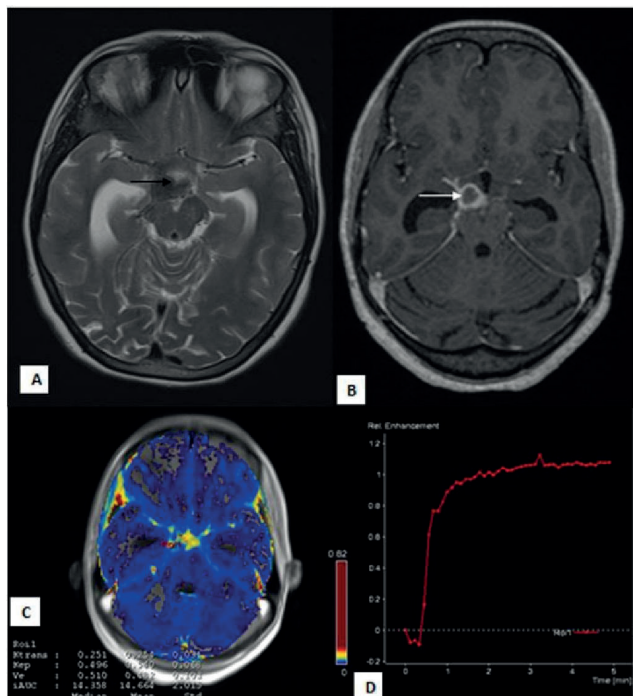

Fig. 2 Perfusion changes in patient with “enhancing” basal exudates: 21-year female presented with complaints of headache and signs of meningeal irritation. T2W (A) image shows dilated temporal horns of bilateral lateral ventricles with hypointense exudates in the suprasellar cistern (black arrow). T1 post contrast (B) image shows thick basal exudates involving the suprasellar cistern (white arrow). Physiological map (C) shows (mean Ktrans 0.254 minute⁻¹ and mean Ve 0.482) high permeability of contrast in the cistern. Signal intensity-time curve (D) shows increased intensity above the baseline.

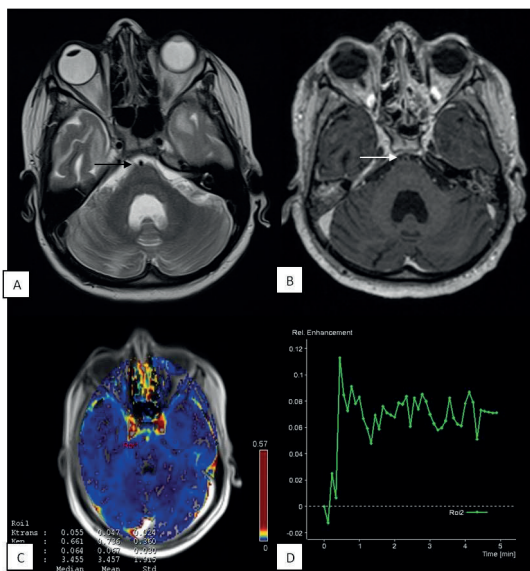

Fig. 3 Perfusion changes in patient with “non-enhancing” basal cisterns: 35-year male presented with headache, fever, and altered sensorium. CSF PCR was positive for *Mycobacterium tuberculosis*. T2W (A) image shows normal appearing prepontine cistern (black arrow). T1 post contrast (B) image shows no enhancement in the prepontine cistern (white arrow). Physiological map (C) shows (mean Ktrans 0.047 minute⁻¹ and mean Ve 0.067) low permeability of contrast in the cistern. Signal intensity-time curve (D) of the cistern shows reduced intensity with flattened baseline. CSF, cerebrospinal fluid; PCR, polymerase chain reaction.

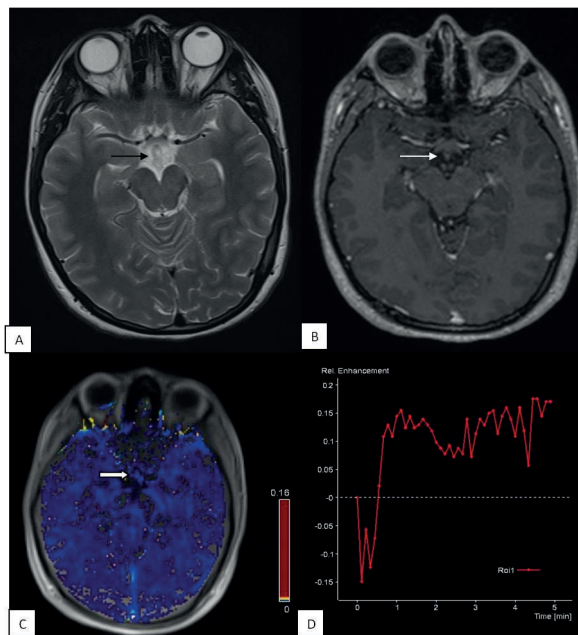

Fig. 4 Perfusion changes in control: 17-year female presented with neuropsychiatric complaints. Contrast-enhanced MRI brain was normal. T2W (A) image shows normal suprasellar cistern (black arrow). T1 post contrast (B) image shows no enhancement in the suprasellar cistern (white arrow). Physiological map (C) shows low permeability of contrast in the cistern (solid white arrow). Signal intensity-time curve (D) shows flattened curve with reduced perfusion. MRI, magnetic resonance imaging.

Table 4 Mean Ktrans and Ve values in cases and controls and their statistical significance (*p*-value <0.001 in differentiating between “enhancing” cases and controls as well as between “enhancing” cases and “non-enhancing” cases; Note nonsignificant *p*-value between “non-enhancing” cases and controls)

Patient category	Ktrans mean ± SD	Ve mean ± SD
“Enhancing” cases	0.1382 ± 0.06636	0.2841 ± 0.22813
“Non-enhancing” cases	0.0506 ± 0.05279	0.0403 ± 0.05074
Controls	0.0566 ± 0.06867	0.0331 ± 0.04179

Abbreviation: SD, standard deviation.

± 0.04179 and also showed lower permeability (►Fig. 4). The mean cisternal permeability indices analyses among the cases as well as the controls are summarized in ►Table 4. Statistically significant difference in the permeability indices was observed (*p* < 0.001) between “enhancing cases” versus the controls. There was also statistically significant difference in the permeability indices (*p* < 0.001) between “enhancing cases” versus “non-enhancing cases,” but no statistically significant difference as observed in any of the permeability indices between “non-enhancing” cases versus the controls. ROC curve analysis (►Fig. 5) showed Ktrans with a cutoff value of > 0.0838 had 81.6% sensitivity and 78.6% specificity in differentiating cases and controls, while Ve with a cutoff value of > 0.0703 had 86.8% sensitivity and 91.4% specificity in differentiating cases and controls (►Table 5). Statistically significant positive correlation was seen between clinical

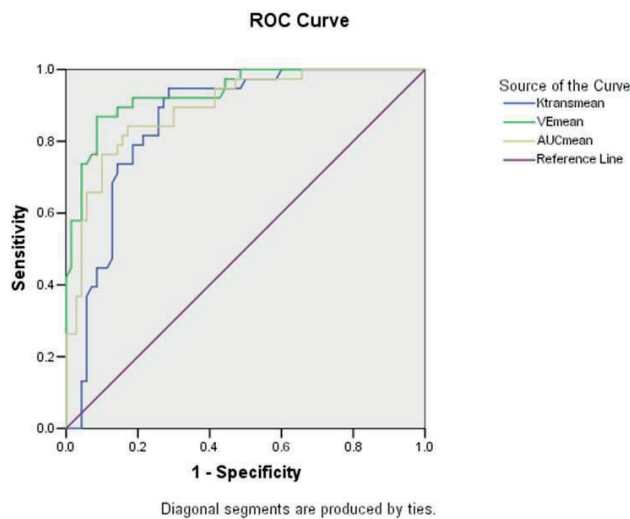

Fig. 5 ROC curve displaying the capability of V_e mean and K_{trans} mean in differentiating between cases and controls. ROC, receiver operating characteristic.

Table 5 Diagnostic performance of K_{trans} and V_e for differentiation between cases and controls

Variable (mean)	Cut-off	Sensitivity	Specificity
K_{trans}	> 0.0838	81.6%	78.6%
V_e	> 0.0703	86.8%	91.4%

staging and V_e mean (where $p < 0.05$). No significant correlation was seen between clinical staging and K_{trans} mean in our study.

Discussion

DCE MRI-derived permeability indices provide information about the distribution of contrast in the pathological tissues and thus the functional and structural composition of the tissues and integrity of BBB. BBB disruption and leakiness are increasingly being recognized in various pathological conditions like stroke, multiple sclerosis, dementia, infections, and intracranial tumors.^{12,15-19} Limited literature is available on the role of DCE MRI in assessing the integrity of BBB in infective conditions. We found highly significant difference ($p < 0.001$) in the permeability values of “enhancing cases” and normal controls. Some authors have used permeability indices to distinguish between various intracranial pathologies. Singh et al showed statistical significance between various intracranial space occupying lesions using physiological perfusion indices.²⁰ They found that the mean K_{trans} as well as the mean V_e values were significantly higher in tuberculomas compared with gliomas. Another study by Haris et al used mean K_{trans} and mean V_e in the differentiation of infective lesions from neoplastic lesions and found significantly higher permeability indices in infective lesions.¹⁸ Recently, Haris et al have performed DCE-MRI in 13 patients with brain tuberculomas and have found a significant positive correlation between K_{trans} and matrix metalloproteinase

9 (MMP-9) expression, which is a marker of BBB disruption in excised tuberculomas.¹⁰ Correlation between K_{trans} and MMP-9 suggests that K_{trans} can be used as a marker of BBB disruption. In another study, Haris et al showed a decrease in K_{trans} at the end of 4 months of ATT in the patients of brain tuberculomas who showed either clinical or imaging improvement or were clinically stable. The serial decrease in K_{trans} suggested a gradual reduction in BBB permeability owing to the low expression of inflammatory mediators in response to treatment.¹⁴ Brandt et al in their experimental model on rats affected by pneumococcal meningitis demonstrated increased vascular permeability in cases of rats affected by meningitis. Following intracisternal infection of rats with *Streptococcus pneumoniae*, dynamic MRI was used to assess BBB permeability and subsequently obtain cerebral perfusion. The BBB permeability as well as the ventricular size was significantly increased among the infected rats. The evolution of the disease was also followed with MRI with increasing breakdown as the disease progressed.¹¹ Their study used semiquantitative techniques like signal intensity profiles for the analysis of cases. They found significant differences in perfusion between cases and controls. Our study not only corroborated the findings of their experimental model but also gave quantitative values to the meningeal enhancement. The most important mediator in loss of BBB integrity in cases of TBM is vascular endothelial growth factor (VEGF).^{10,21} Due to BBB disruption, there is increased leakiness of the contrast material into the cerebral microvasculature which is responsible for significant increase in the permeability indices in the pathological tissues affected by TBM as compared with the controls.

The degree of breakdown of BBB also differed within the subset of cases as was demonstrated by the significant differences in permeability parameters between “enhancing cases” compared with the “non-enhancing” ones. This difference was noted because the kinetics of meningeal inflammation is such that it progresses with the course and severity of the disease. Hence, early stages of disruption of BBB with no visible contrast enhancement on routine MRI sequences did not show raised permeability indices. On the other hand, with increase in organization of the exudates and more severe neuroinflammation, we noted visible meningeal enhancement as well as significantly raised perfusion parameters. We did not find any significant difference in the mean cisternal value between “non-enhancing” cases and the controls. These findings can be explained by the fact that in early stages of pathogenesis of the disease, the disruption of BBB has just started, and it takes some time before florid inflammation sets in. Hence, in the early course of the disease, visible contrast enhancement is not noted on routine MRI sequences and there are subtle perfusion alterations which are not significant when compared with normal healthy controls. Although DCE MRI is a useful sequence as it provides quantitative data on BBB functionality, its role needs to be explored further in cases showing low levels of BBB disruption. Hence, more work needs to be done in this field to determine the role of DCE-derived variables in quantifying perfusion alterations before structural changes are

noted in routine MRI imaging. To the best of our knowledge, it is the first study of its kind which compared the permeability changes in the inflamed basal meninges with clinical parameters. No significant correlation could be established between clinical staging and mean K_{trans} . However, it was observed that clinical staging of the disease correlated well with DCE derived V_e mean (where $p < 0.05$). This can be explained by the fact that along with the upregulation of neuroinflammatory markers and recruitment of inflammatory cells during the course of disease, the disruption of the BBB also increases which manifests as perfusion changes in the inflamed meninges. Hence, DCE-derived V_e mean can be used as a marker for staging of the disease and can prognosticate the patients with respect to the clinical severity and expected outcome. However, this area needs further exploration as concrete evidence of a positive correlation would have ideally required significant correlations between clinical staging and both the permeability parameters (mean K_{trans} and V_e mean) rather than with V_e mean alone. One major limitation of our study is its small sample size. As the prevalence of tuberculosis is high in our country, a larger population size would have enabled us to validate our results with greater accuracy and confidence. There is also lack of histopathological confirmation of the final diagnosis. In our study, we also recruited patients who were in early stage of treatment (< 2 weeks), based on assumption that short period of treatment would not alter the permeability characteristics of the inflamed basal meninges. However, subtle alterations in permeability parameters because of the commencement of the treatment could not be accounted for in our study. Temporal changes in permeability parameters were also not evaluated as all the patients could not be followed up.

Conclusion

Although DCE MRI has diverse applications in brain imaging, its role in the quantitative measurement of BBB integrity in infectious lesions and meningitis is still not well established. We conclude that DCE MR perfusion is useful in the quantitative measurement of disruption of BBB and perfusion alterations in patients of TBM. It makes it possible to differentiate between infected individuals and healthy controls more objectively than routine contrast-enhanced MRI. However, its role is limited in cases with low level of BBB disruption and minor inflammatory changes that occur in early stages of disease. DCE MRI may play a promising role in the assessment of BBB integrity in cases of TBM which in future could have a role in prognostication of patients and in optimization of therapeutic strategies in patients of TBM.

Ethical Approval

All procedures performed in the studies involving human participants were in accordance with the ethical standards of the institutional and/or national research committee and with the 1964 Helsinki Declaration and its later amendments or comparable ethical standards.

Informed Consent

Informed consent was obtained from all individual participants included in the study.

Financial Support and Sponsorship

None.

Conflicts of Interest

None declared.

References

- Shirani K, Talaei Z, Yaran M, Ataei B, Mehrabi-Koushki A, Khorvash F. Diagnosed tuberculous meningitis using cerebrospinal fluid polymerase chain reaction in patients hospitalized with the diagnosis of meningitis in referral hospitals in Isfahan. *J Res Med Sci* 2015;20(3):224–227
- Kashyap RS, Agarwal NP, Chandak NH, et al. The application of the Mancini technique as a diagnostic test in the CSF of tuberculous meningitis patients. *Med Sci Monit* 2002;8(6):MT95–MT98
- Garg RK, Malhotra HS, Jain A. Neuroimaging in tuberculous meningitis. *Neurol India* 2016;64(2):219–227
- Schoeman JF, Donald PR. Tuberculous meningitis. *Handb Clin Neurol* 2013;112:1135–1138
- Abbott NJ, Friedman A. Overview and introduction: the blood-brain barrier in health and disease. *Epilepsia* 2012;53 (suppl 6):1–6
- Sharma S, Goyal MK, Sharma K, et al. Cytokines do play a role in pathogenesis of tuberculous meningitis: a prospective study from a tertiary care center in India. *J Neurol Sci* 2017; 379:131–136
- Domingo-Gonzalez R, Prince O, Cooper A, Khader SA. Cytokines and chemokines in mycobacterium tuberculosis infection. *Microbiol Spectr* 2016;4(5):10
- Abdelmalek R, Kanoun F, Kilani B, et al. Tuberculous meningitis in adults: MRI contribution to the diagnosis in 29 patients. *Int J Infect Dis* 2006;10(5):372–377
- Sanei Taheri M, Karimi MA, Haghghatkhah H, Pourghorban R, Samadian M, Delavar Kasmaei H. Central nervous system tuberculosis: an imaging-focused review of a reemerging disease. *Radiol Res Pract* 2015;2015:202806
- Haris M, Husain N, Singh A, et al. Dynamic contrast-enhanced (DCE) derived transfer coefficient (K_{trans}) is a surrogate marker of matrix metalloproteinase 9 (MMP-9) expression in brain tuberculomas. *J Magn Reson Imaging* 2008;28(3):588–597
- Brandt CT, Simonsen H, Liptrot M, et al. In vivo study of experimental pneumococcal meningitis using magnetic resonance imaging. *BMC Med Imaging* 2008;8:1
- Heye AK, Culling RD, Valdés Hernández MdelC, Thrippleton MJ, Wardlaw JM. Assessment of blood-brain barrier disruption using dynamic contrast-enhanced MRI. A systematic review. *Neuroimage Clin* 2014;6:262–274
- Ahuja GK, Mohan KK, Prasad K, Behari M. Diagnostic criteria for tuberculous meningitis and their validation. *Tuber Lung Dis* 1994;75(2):149–152
- Tofts PS, Kermode AG. Measurement of the blood-brain barrier permeability and leakage space using dynamic MR imaging. 1. Fundamental concepts. *Magn Reson Med* 1991;17(2):357–367
- Kassner A, Roberts T, Taylor K, Silver F, Mikulis D. Prediction of hemorrhage in acute ischemic stroke using permeability MR imaging. *AJNR Am J Neuroradiol* 2005;26(9):2213–2217
- Varatharaj A, Liljeroth M, Darekar A, Larsson HBW, Galea I, Cramer SP. Blood-brain barrier permeability measured using dynamic contrast-enhanced magnetic resonance imaging: a validation study. *J Physiol* 2019;597(3):699–709

- 17 Starr JM, Farrall AJ, Armitage P, McGurn B, Wardlaw J. Blood-brain barrier permeability in Alzheimer's disease: a case-control MRI study. *Psychiatry Res* 2009;171(3):232–241
- 18 Haris M, Gupta RK, Singh A, et al. Differentiation of infective from neoplastic brain lesions by dynamic contrast-enhanced MRI. *Neuroradiology* 2008;50(6):531–540
- 19 Ghosh RN, Vyas S, Singh P, Khandelwal N, Sankhyan N, Singhi P. Perfusion magnetic resonance imaging in differentiation of neurocysticercosis and tuberculoma. *Neuroradiology* 2019;61(3):257–263
- 20 Singh A, Haris M, Rathore D, et al. Quantification of physiological and hemodynamic indices using T(1) dynamic contrast-enhanced MRI in intracranial mass lesions. *J Magn Reson Imaging* 2007;26(4):871–880
- 21 van der Flier M, Hoppenreijns S, van Rensburg AJ, et al. Vascular endothelial growth factor and blood-brain barrier disruption in tuberculous meningitis. *Pediatr Infect Dis J* 2004;23(7):608–613