



Since January 2020 Elsevier has created a COVID-19 resource centre with free information in English and Mandarin on the novel coronavirus COVID-19. The COVID-19 resource centre is hosted on Elsevier Connect, the company's public news and information website.

Elsevier hereby grants permission to make all its COVID-19-related research that is available on the COVID-19 resource centre - including this research content - immediately available in PubMed Central and other publicly funded repositories, such as the WHO COVID database with rights for unrestricted research re-use and analyses in any form or by any means with acknowledgement of the original source. These permissions are granted for free by Elsevier for as long as the COVID-19 resource centre remains active.



## Autoimmune hepatitis after COVID-19 vaccine – more than a coincidence

Isabel Garrido<sup>a,b,\*</sup>, Susana Lopes<sup>a,b</sup>, Manuel Sobrinho Simões<sup>c</sup>, Rodrigo Liberal<sup>a,b</sup>, Joanne Lopes<sup>d</sup>, Fátima Carneiro<sup>d</sup>, Guilherme Macedo<sup>a,b</sup>

<sup>a</sup> Gastroenterology and Hepatology Department, Centro Hospitalar e Universitário de São João, Porto, Portugal

<sup>b</sup> World Gastroenterology Organization (WGO) Porto Training Center, Porto, Portugal

<sup>c</sup> Department of Clinical Hematology, Centro Hospitalar Universitário de São João, Porto, Portugal

<sup>d</sup> Pathology Department, Centro Hospitalar Universitário de São João, Porto, Portugal

### ARTICLE INFO

#### Keywords:

COVID-19 vaccine  
Moderna mRNA vaccine  
Autoimmune hepatitis

### ABSTRACT

The COVID-19 pandemic is still raging across the world and vaccination is expected to lead us out of this pandemic. Although the efficacy of the vaccines is beyond doubt, safety still remains a concern.

We report a case of a 65-year-old woman who experienced acute severe autoimmune hepatitis two weeks after receiving the first dose of Moderna-COVID-19 vaccine. Serum immunoglobulin G was elevated and antinuclear antibody was positive (1:100, speckled pattern). Liver histology showed a marked expansion of the portal tracts, severe interface hepatitis and multiple confluent foci of lobular necrosis. She started treatment with prednisolone, with a favorable clinical and analytical evolution.

Some recent reports have been suggested that COVID-19 vaccination can lead to the development of autoimmune diseases. It is speculated that the vaccine can disturb self-tolerance and trigger autoimmune responses through cross-reactivity with host cells. Therefore, healthcare providers must remain vigilant during mass COVID-19 vaccination.

There have been some concerns regarding the possibility of COVID-19 vaccine-induced autoimmunity [1]. Molecular mimicry was suggested as a potential mechanism for this association. Indeed, antibodies against the spike protein S1 of SARS-CoV-2 had a high affinity against some human tissue proteins [2]. As vaccine mRNA codes the same viral protein, they can trigger autoimmune diseases in predisposed patients.

We report the case of a 65-year-old woman, with JAK2 V617F-positive polycythemia vera diagnosed in 2006, under pegylated interferon since 2019. Her routine medication also included acetylsalicylic acid 100 mg/day, sertraline 25 mg/day and esomeprazole 20 mg/day for over two years. She had no history of liver disease and was known to have normal routine liver tests (AST 28U/L, ALT 24U/L, GGT 24U/L, ALP 108U/L, total bilirubin 0.72 mg/dL). Moreover, she had no personal or family history of autoimmune disease.

After receiving the first dose of Moderna-COVID-19 vaccine, the patient presented mild abdominal pain. Two weeks later, routine liver function tests showed AST 1056U/L, ALT 1092U/L, GGT 329U/L, ALP 24U/L, total bilirubin 1.14 mg/dL. Complete blood cell count and international normalized ratio were normal. She denied recent changes in

drug therapy. The serology for hepatitis A virus, human immunodeficiency virus, cytomegalovirus, Epstein-Barr virus and herpes simplex virus type 1 and 2 were all negative. Polymerase chain reaction for hepatitis B, C and E viruses were also negative. Ceruloplasmin, alpha-1 antitrypsin and iron tests were normal, as well as thyroid function. Antinuclear antibody was positive (1:100, speckled pattern), detected by indirect immunofluorescence assay on HEP-20-10 cells/monkey liver (initial dilution 1/100; final dilution 1/1000). Anti-mitochondrial, anti-smooth muscle, anti-liver-kidney microsomal, anti-soluble liver antigen and antineutrophil cytoplasmic antibodies were all negative. At this point, serum IgA, IgM and IgG levels were normal. Abdominal Doppler ultrasound showed hepatomegaly without cirrhotic morphology, and no biliary dilation or thrombosis.

Five weeks after vaccination, the patient presented with jaundice and choloria. Liver profile was worsening and IgG levels were now elevated (Fig. 1). The patient was admitted for clinical management. A percutaneous liver biopsy was performed, revealing a marked expansion of the portal tracts due to dense inflammatory infiltrate, with aggregates of plasma cells; severe interface hepatitis and multiple confluent foci of

\* Corresponding author. Gastroenterology and Hepatology Department, Centro Hospitalar e Universitário de São João, Alameda Prof. Hernâni Monteiro, 4200-319, Porto, Portugal.

E-mail address: [isabelmng@hotmail.com](mailto:isabelmng@hotmail.com) (I. Garrido).

<https://doi.org/10.1016/j.jaut.2021.102741>

Received 15 September 2021; Received in revised form 13 October 2021; Accepted 19 October 2021

Available online 26 October 2021

0896-8411/© 2021 Elsevier Ltd. All rights reserved.



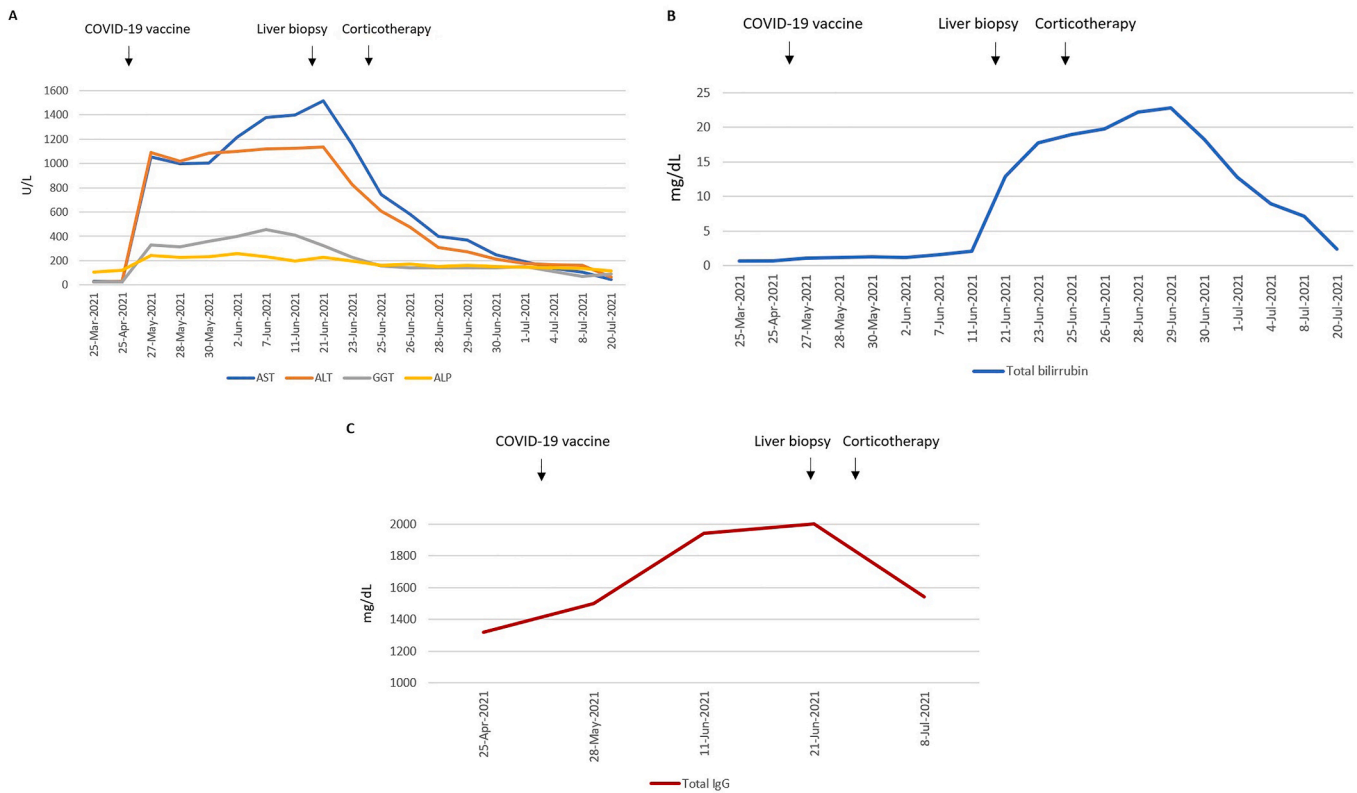

**Fig. 1.** – Evolution of liver function tests (A), total bilirubin (B) and total IgG levels (C) over time. AST - aspartate aminotransferase, ALT - alanine aminotransferase, GGT - gamma-glutamyl transferase, ALP - alkaline phosphatase, IgG - Immunoglobulin G.



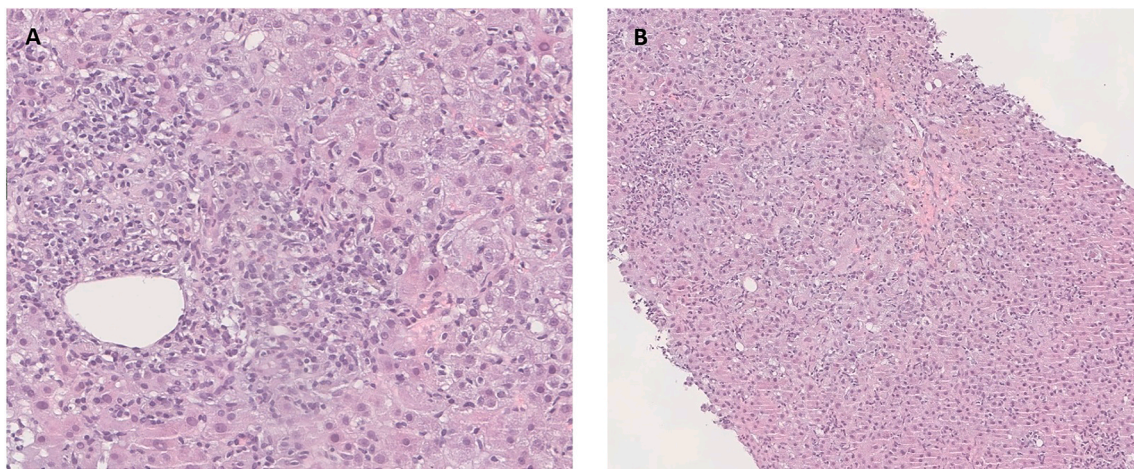

**Fig. 2.** Liver biopsy findings – (A) Marked portal tract inflammation with intense lymphoplasmacytic infiltrate and interface hepatitis (HE, 30x). The inflammation consists primarily of lymphocytes and aggregates of plasma cells, with few eosinophils. (B) Intense lobular activity associated with centrilobular necrosis (HE 20x).

lobular necrosis were also observed (Fig. 2).

The score of simplified diagnostic criteria of the International Autoimmune Hepatitis Group was 8 [definite diagnosis of autoimmune hepatitis (AIH)]. Treatment with prednisolone 60 mg/day was started with a quick improvement of liver function tests and normalization of IgG levels. One month after initial diagnosis, the patient remains well on a tapering course of corticosteroids.

Recently, some cases of AIH that developed after COVID-19 vaccination have been reported [3,4]. There are some similarities between the previously described cases and the present case, such as a short interval between vaccination and symptoms onset [3]. Although our patient received the Moderna mRNA vaccine, there are already other

reports of AIH induced by the Pfizer-BioNTech and Oxford-AstraZeneca vaccines, supporting the idea that the COVID-19 vaccine triggers autoimmune phenomena regardless of its mechanism of action [4].

In contrast to other cases, our patient did not have confounding factors such as pregnancy or autoimmune conditions [3,4]. However, she was under treatment with pegylated interferon for polycythemia vera. In fact, this drug has been linked to induction of autoimmune conditions, including AIH [5]. Nevertheless, this side effect usually arises within 1–2 months of starting therapy and our patient had already started pegylated interferon for over two years. In addition, the timing of the liver injury, the extensive exclusion of other causes of hepatic disease and the normalization of liver function tests and IgG levels after

treatment, make it very likely that AIH was triggered by COVID-19 vaccination.

Only long-term follow-up will confirm whether COVID-19 vaccination increases the risk of AIH. Nevertheless, it should not distract healthcare providers from the overwhelming benefits of mass COVID-19 vaccination.

#### Credit author statement

Susana Lopes: Conceptualization. Rodrigo Liberal: Conceptualization. Isabel Garrido: Writing – original draft, Visualization, Project administration. Joanne Lopes: Writing – original draft. Susana Lopes, Writing – review & editing. Manuel Sobrinho Simões, Writing – review & editing. Rodrigo Liberal: Writing – review & editing. Fátima Carneiro: Supervision. Guilherme Macedo: Supervision. Isabel Garrido did literature review and drafted the manuscript. Isabel Garrido, Susana Lopes, Manuel Sobrinho Simões, Rodrigo Liberal, Fátima Carneiro, Joanne Lopes and Guilherme Macedo have critically revised and finalized the manuscript. All authors have approved the final version of the manuscript.

#### Author's contributions

Isabel Garrido did literature review and drafted the manuscript. Isabel Garrido, Susana Lopes, Manuel Sobrinho Simões, Rodrigo Liberal, Fátima Carneiro, Joanne Lopes and Guilherme Macedo have critically

revised and finalized the manuscript. All authors have approved the final version of the manuscript.

#### Financial support

None.

#### Declaration of competing interest

The authors have no disclosures to report.

#### References

- [1] E.J. Lee, D.B. Cines, T. Gernsheimer, C. Kessler, M. Michel, M.D. Tarantino, Thrombocytopenia following pfizer and moderna SARS-CoV-2 vaccination, *Am. J. Hematol.* (2021), <https://doi.org/10.1002/ajh.26132>.
- [2] A. Vojdani, D. Kharratian, Potential antigenic cross-reactivity between SARS-CoV-2 and human tissue with a possible link to an increase in autoimmune diseases, *Clin. Immunol.* 217 (2020) 108480.
- [3] F. Bril, S. Al Diffalha, M. Dean, D.M. Fetting, Autoimmune hepatitis developing after coronavirus disease 2019 (COVID-19) vaccine: causality or casualty? *J. Hepatol.* 75 (1) (2021) 222–224, <https://doi.org/10.1016/j.jhep.2021.04.003>.
- [4] A. Rocco, C. Sgamato, D. Compare, G. Nardone, Autoimmune hepatitis following SARS-CoV-2 vaccine: may not be a casualty, *J. Hepatol.* S0168–8278 (21) (2021) 412–418.
- [5] LiverTox, Clinical and research information on drug-induced liver injury [Internet]. Available from: <https://www.ncbi.nlm.nih.gov/books/NBK547867/>. (Accessed 15 September 2021). Accessed.