



## Video Review

# High Yield Injection Targets and Danger Zones for Facial Filler Injection

Christopher C. Surek, DO

Editorial Decision date: August 31, 2021; online publish-ahead-of-print September 22, 2021.

Aesthetic Surgery Journal Open Forum 2021, 1–2

© 2021 The Aesthetic Society.

This is an Open Access article distributed under the terms of the Creative Commons Attribution License (<https://creativecommons.org/licenses/by/4.0/>), which permits unrestricted reuse, distribution, and reproduction in any medium, provided the original work is properly cited.

<https://doi.org/10.1093/asjof/ojab034>  
[www.asjopenforum.com](http://www.asjopenforum.com)

**OXFORD**  
UNIVERSITY PRESS



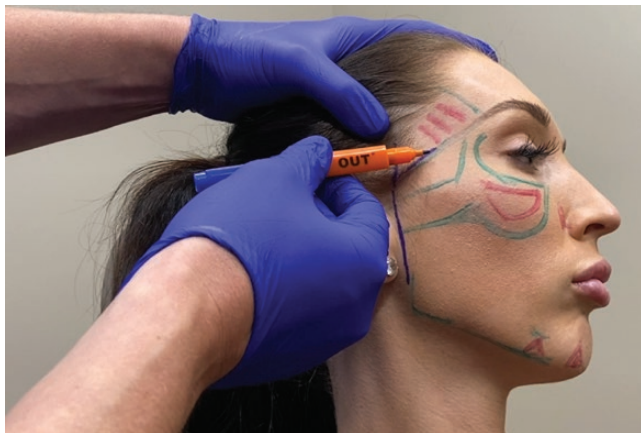

**Video.** Watch now at <http://academic.oup.com/asjof/article-lookup/doi/10.1093/asjof/ojab034>

This video will discuss high yield 3-dimensional surface topography landmarks for facial filler injections.<sup>1-13</sup> Vascular pathways and danger zones will be addressed coupled with key retaining ligament architecture. Injection targets including fat compartments and potential spaces will be outlined in key facial aesthetic subunits, including temple, cheek, lip, and jawline.

## Supplemental Material

This article contains supplemental material located online at [www.asjopenforum.com](http://www.asjopenforum.com).

## Disclosures

Dr Surek is a consultant for Galderma (Lausanne, Switzerland), Allergan (Dublin, Ireland), and Cyprus Medical (Chicago, IL, USA).

## Funding

The author received no financial support for the research, authorship, and publication of this article.

## REFERENCES

1. Lamb J, Surek C. *Facial Volumization: An Anatomic Approach*. 1st ed. Thieme Medical Publishers; 2017.
2. Pessa J, Rohrich R. *Facial Topography: Clinical Anatomy of the Face*. Quality Medical Publishing; 2012.
3. Surek CC. Facial anatomy for filler injection: the superficial musculoaponeurotic system (SMAS) is not just for facelifting. *Clin Plast Surg*. 2019;46(4):603-612. doi: [10.1016/j.cps.2019.06.007](https://doi.org/10.1016/j.cps.2019.06.007)
4. Barros MD, Pinto AC, Liquidato BM, Montor WR. Tip chapter: anatomy of the face, neck, hands, and genital area. In: Da Costa A, ed. *Minimally Invasive Aesthetic Procedures, A Guide for Dermatologists and Plastic Surgeons*, 1 ed. Springer; 2020:271-292.
5. Wollina U, Goldman A. Facial vascular danger zones for filler injections. *Dermatol Ther*. 2020;33(6):e14285.
6. Hufschmidt K, Bronsard N, Foissac R, et al. The infraorbital artery: clinical relevance in esthetic medicine and identification of danger zones of the midface. *J Plast Reconstr Aesthet Surg*. 2019;72(1):131-136.
7. Scheuer JF 3rd, Sieber DA, Pezeshk RA, Campbell CF, Gassman AA, Rohrich RJ. Anatomy of the facial danger zones: maximizing safety during soft-tissue filler injections. *Plast Reconstr Surg*. 2017;139(1):50e-58e.

Dr Surek is a clinical assistant professor of plastic surgery, University of Kansas Medical Center, Kansas City, KS, USA.

## Corresponding Author:

Dr Christopher C. Surek, 7901 W. 135th St, Overland Park, KS 66223, USA.

E-mail: [csurek@gmail.com](mailto:csurek@gmail.com); Instagram: @dr.chrissurek

8. Ferneini EM, Hapelas S, Watras J, Ferneini AM, Weyman D, Fewins J. Surgeon's guide to facial soft tissue filler injections: relevant anatomy and safety considerations. *J Oral Maxillofac Surg.* 2017;75(12):2667.e1-2667.e5.
9. Woodward J. Review of periorbital and upper face: pertinent anatomy, aging, injection techniques, prevention, and management of complications of facial fillers. *J Drugs Dermatol.* 2016;15(12):1524-1531.
10. Brennan C. Avoiding the "danger zones" when injecting dermal fillers and volume enhancers. *Plast Surg Nurs.* 2014;34(3):108-11; quiz 112.
11. Kim HS, Lee KL, Gil YC, Hu KS, Tansatit T, Kim HJ. Topographic anatomy of the infraorbital artery and its clinical implications for nasolabial fold augmentation. *Plast Reconstr Surg.* 2018;142(3):273e-280e.
12. Juhász ML, Marmur ES. Temporal fossa defects: techniques for injecting hyaluronic acid filler and complications after hyaluronic acid filler injection. *J Cosmet Dermatol.* 2015;14(3):254-259.
13. Freytag DL, Frank K, Haidar R, et al. Facial safe zones for soft tissue filler injections: a practical guide. *J Drugs Dermatol.* 2019;18(9):896-902.