

Brittle Biballism-Dystonia in a Pediatric Patient with GNAO1 Mutation Managed Using Pallidal Deep Brain Stimulation

Pavlina Danhofer, PhD,^{1*} Michael Zech, PhD,^{2,3} Zdenka Bálintová,¹ Marek Baláz, PhD,⁴ Robert Jech, PhD,⁵ and Hana Ošlejšková, PhD¹

Early onset movement disorders are a clinically and genetically heterogeneous group of disorders. Mutations in GNAO1 were first reported in patients with Ohtahara syndrome and early infantile epileptic encephalopathy 17 (EIEE17).^{1,2} GNAO1 (guanine nucleotide-binding protein 1) encodes the α -subunit of a heterotrimeric guanine nucleotide-binding protein (G α) which is the most abundant membrane protein in the mammalian central nervous system.³ The early recognition of worsening extrapyramidal symptoms may facilitate intervention or prevent progression to status dystonicus.⁴ A dystonia severity and action plan (DSAP, grades 1–5) can be very useful in assessing the threat of status dystonicus.⁴

We report a case of a 12-year-old boy with GNAO1 mutation who presented with severe biballistic symptomatology with dystonic features (DSAP 3) and required emergency deep brain stimulation (DBS) to avoid life-threatening symptoms. The boy was first examined at the Department of Pediatric Neurology at the age of 2 years. The clinical course is summarized in Table 1. At the age of 12 years, the patient deteriorated after respiratory infection and worsening of extrapyramidal symptomatology with dominating biballism and dystonic features developed with the threat of status dystonicus (Video S1). He experienced almost continuous generalized ballistic movements combined with dystonic postures, which were very painful and limited his normal activity, feeding, or sleep (DSAP 3). The patient was hospitalized in the ICU with the necessity of muscle relaxation. The course of treatment is summarized in Table 1. Taking into consideration the seriousness of this condition, DBS of bilateral globus pallidus internus (DBS-GPi) was performed. The sedative medication was gradually tapered off over the next 14 days and his condition rapidly improved to DSAP 1 (Video S2). Half a year after DBS, motor functions returned to the condition before the brittle biballism-dystonia developed. Whole exome sequencing (WES)

identified a heterozygous missense variant in GNAO1 gene *c.625 C > T*; *p. (Arg209Cys)* previously described in the study by Koy et al. (2018)⁵ and considered as pathogenic. The mutation was absent in the patient's parents and considered as de novo.

When pre-status dystonicus persists despite orally active anti-dystonia drugs and unsuccessful weaning from sedative or anesthetic agents, intrathecal baclofen or deep brain stimulation should be considered.⁴ Several case reports and one small series have been published in which DBS was effective in patients with a GNAO1 mutation.^{3,5} DBS may be effective due to its general effects in modulating aberrant synchronization in the basal ganglia-thalamo-cortical loops. The effect of DBS in our patient was very fast, with the improvement to DSAP 1 in 14 days. The patient tolerated the stimulation very well; however, only 3 months after initiation he developed generalized epileptic seizure. It is uncertain whether this occurred as a result of DBS (potentially triggered by tapering off the medication during the switching on and adjusting the DBS parameters) or was merely a coincidence in a patient with a history of epilepsy. In any case, stimulation should be increased cautiously and mildly in patients with epilepsy. After the introduction of levetiracetam, no further seizures occurred.

In patients with GNAO1 mutation and severe dystonia, GPi-DBS could be a treatment option with life-saving potential.

Acknowledgments

Many thanks to Ass. Prof. Jan Chrastina, Ph.D. (Faculty of Medicine of Masaryk University Brno, University Hospital of St. Anne, Czech Republic) for DBS implantation. Thanks to Anne Johnson for grammatical assistance.

¹Department of Child Neurology, Faculty of Medicine of Masaryk University Brno, University Hospital Brno, Brno, Czech Republic; ²Institute of Neurogenomics, Helmholtz Zentrum München, Munich, Germany; ³Institut für Humangenetik, Technische Universität München, Munich, Germany; ⁴^{1st} Department of Neurology, Faculty of Medicine of Masaryk University Brno, University Hospital of St. Anne, Brno, Czech Republic; ⁵Department of Neurology, Charles University, 1st Faculty of Medicine and General, University Hospital in Prague, Prague, Czech Republic

*Correspondence to: Dr. Pavlina Danhofer, Department of Pediatric Neurology, Faculty of Medicine of Masaryk University Brno, University Hospital Brno, Cernopolská 9, 613 00 Brno, Czech Republic; E-mail: pavlina.cahova@seznam.cz

Keywords: dystonia, biballism, epilepsy, neurosurgery, next-generation sequencing.

Received 13 July 2020; revised 20 October 2020; accepted 27 October 2020.

Published online 28 December 2020 in Wiley Online Library (wileyonlinelibrary.com). DOI: 10.1002/mdc3.13118

TABLE 1 Clinical course and therapy

Age	Clinical characteristics	Neurological and psychological examination	Therapy	Effect	Note
3 months	episodes of apnoe and cyanosis - gastroesophageal reflux	normal	none	spontaneous remission	
2 years	epilepsy - generalised tonic-clonic seizures (GTCs)		valproic acid	seizure freedom	discontinuation at the age of 10
		severe central hypotonia, developmental delay, speech delay	physiotherapy, speech therapy		
3 years		generalised spasticity with persistent axial hypotonia, dystonic postures, developmental delay, speech delay	physiotherapy, speech therapy		
5 years	severe dystonic storm after thiethylperazin (DSAP 4)		i.v. continuous clonazepam i.v. continuous midazolam baclofen p.o.	partial with sedation partial with sedation good effect	
12 years	brittle ballism-dystonia (DSAP 3) after respiratory infection		i.v. continuous clonazepam i.v. continuous midazolam i.v. pulses of phenobarbital i.v. pulses of propofol tetrabenazine p.o. i.v. tiapride i.v. valproic acid gabapentin p.o. GPi-DBS ^a	partial with sedation partial with sedation partial with sedation very good effect worsened no effect no effect no effect very good effect	used with precaution for the risk of propofol infusion syndrome initial stimulation: 0.5 V/130 Hz/90usec actual parameters: 3.2 V/130 Hz/120usec
12 years - 3 months after DBS	GTCs		levetiracetam	seizure freedom	

^aGPi-DBS electrodes position: contacts 0 and 9, with distal contacts of electrodes on the right side: 1.6 mm anteriorly, 3.1 mm caudally and 18.1 mm laterally from mid-commisural point. On the left side: 2.6 mm anteriorly, 3.7 mm caudally and 19.8 mm laterally from mid-commisural point.

Author Roles

1. Research Project: A. Conception, B. Organization, C. Execution;

2. Statistical Analysis: A. Design, B. Execution, C. Review and Critique;

3. Manuscript Preparation: A. Writing of the first draft, B. Review and Critique;

PD: 1A, 1B, 1C, 2A, 2B, 3A

MZ: 1C, 2C, 3B

ZB: 1A, 2B, 2C, 3B

MB: 1C, 2B, 3B

RJ: 1C, 2C, 3B

HO: 1C, 2C, 3B

Disclosures

Ethical Compliance Statement: The study was approved by the Ethical Committee of the institutions concerned and both parents and the patient agreed with the publication after receiving all information relevant to the study. We confirm that we have read the Journal's position on issues involved in ethical publication and affirm that this work is consistent with those guidelines.



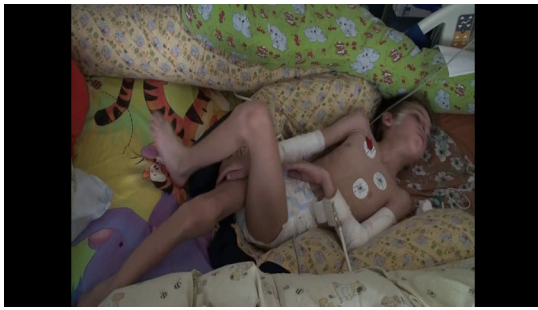

Video 1. Clinical condition before DBS implantation. Deterioration into the picture of brittle biballism-dystonia and impending status dystonicus. Almost continuous biballistic movements with dystonic postures that impede normal movement, they are painful and exhaust the patient.

Funding Sources and Conflict of Interest: PD: This work was supported by funds from the Faculty of Medicine of the University of Masaryk to junior researcher Pavlína Danhofer, M.D., Ph.D. (2744 - IRP 2019-ROZV/23/LF3/19). MZ was supported by an internal research program at Helmholtz Zentrum München, Munich, Germany (Physician Scientists for Groundbreaking Projects). RJ: This project was also supported by the Czech Ministry of Education under the frame of EJP RD, the European Joint Programme on Rare Diseases (EJP RD COFUND-EJP N° 825,575) and by the Czech Ministry of Health - AZV grant NV19-04-00233. None of the authors has any conflict of interest to disclose. We confirm that we have read the Journal's position on issues involved in ethical publication and affirm that this report is consistent with those guidelines. Other authors declare that there are no additional disclosures to report.



Video 2. Clinical condition of the patient 2 months after DBS implantation. He is able to climb independently on all fours. Motor skills and coordination of movements are improved.

Financial Disclosures for the previous 12 months: All authors declare that there are no disclosures to report. ■

References

1. Nakamura K, Kodera H, Akita T, et al. De Novo mutations in GNAO1, encoding a G α subunit of heterotrimeric G proteins, cause epileptic encephalopathy. *Am J Hum Genet* 2013;93:496–505.
2. Ananth AL, Robichaux-Viehoever A, Kim YM, et al. Clinical course of six children with GNAO1 mutations causing severe and distinctive movement disorder. *Pediatr Neurol* 2016;59:81–84.
3. Waak M, Mohammad SS, Coman D, et al. GNAO1-related movement disorder with life-threatening exacerbations: movement phenomenology and response to DBS. *J Neurol Neurosurg Psychiatry* 2018;89:221–222.
4. Allen NM, Lin J-P, Lynch T, King MD. Status dystonicus: a practice guide. *Dev Med Child Neurol* 2014;56:105–112.
5. Koy A, Cirak S, Gonzalez V, et al. Deep brain stimulation is effective in pediatric patients with GNAO1 associated severe hyperkinesia. *J Neurol Sci* 2018;391:31–39.