

Available online at www.sciencedirect.com

ScienceDirect

journal homepage: www.elsevier.com/locate/radcr

Case Report

Malignant transformation of a dysembryoplastic neuroepithelial tumor presenting with intraventricular hemorrhage[☆]

Hiroataka Takita, MD^{a,*}, Taro Shimono, MD, PhD^a, Takehiro Uda, MD, PhD^b, Hayato Ikota, MD, PhD^c, Toshiyuki Kawashima, MD, PhD^b, Daisuke Horiuchi, MD^a, Eisaku Terayama, MD^a, Taro Tsukamoto, MD, PhD^a, Yukio Miki, MD, PhD^a

^aDepartment of Diagnostic and Interventional Radiology, Graduate School of Medicine, Osaka City University, 1-4-3 Asahi-machi, Abeno-ku, Osaka, 545-8585, Japan

^bDepartment of Neurosurgery, Graduate School of Medicine, Osaka City University, 1-4-3 Asahi-machi, Abeno-ku, Osaka, 545-8585, Japan

^cClinical Department of Pathology, Gunma University Hospital, 3-39-22 Showa-machi, Maebashi, Gunma, 371-8511, Japan

ARTICLE INFO

Article history:

Received 4 January 2022

Accepted 5 January 2022

Available online 17 January 2022

Keywords:

Dysembryoplastic neuroepithelial tumor

Malignant transformation

Intraventricular hemorrhage

ABSTRACT

Dysembryoplastic neuroepithelial tumors (DNTs) are benign brain tumors classified as grade 1 in the 2021 World Health Organization (WHO) classification of central nervous system tumors. DNTs rarely undergo malignant transformation and cause symptomatic intracranial hemorrhage. We report a case of malignant transformation of DNT presenting with intraventricular hemorrhage and review the literature on malignant transformation of DNTs. An 18-year-old woman with a history of epilepsy presented with a sudden headache and vomiting. Radiological examination revealed a mass lesion in the left parietal lobe and intraventricular hemorrhage. The patient underwent an emergency craniotomy for brain tumor resection. The lesion was pathologically diagnosed as a malignant transformation of DNT. She had been followed up without tumor recurrence for 2 years after surgery.

© 2022 The Authors. Published by Elsevier Inc. on behalf of University of Washington.

This is an open access article under the CC BY-NC-ND license

(<http://creativecommons.org/licenses/by-nc-nd/4.0/>)

Introduction

Dysembryoplastic neuroepithelial tumors (DNTs) are glioneuronal neoplasms arising from the cerebral cortex of children

or young adults, typically with drug-resistant focal epilepsy, characterized by the occurrence of a pathognomonic glioneuronal element that may be associated with glial nodules and activating mutations in FGFR1 [1]. DNTs are benign brain tumors classified as grade 1 in the 2021 World Health Organiza-

[☆] Competing Interests: The authors declare that they have no known competing financial interests or personal relationships that could have appeared to influence the work reported in this paper.

* Corresponding author. H. Takita

E-mail address: takita.rad@gmail.com (H. Takita).

<https://doi.org/10.1016/j.radcr.2022.01.014>

1930-0433/© 2022 The Authors. Published by Elsevier Inc. on behalf of University of Washington. This is an open access article under the CC BY-NC-ND license (<http://creativecommons.org/licenses/by-nc-nd/4.0/>)

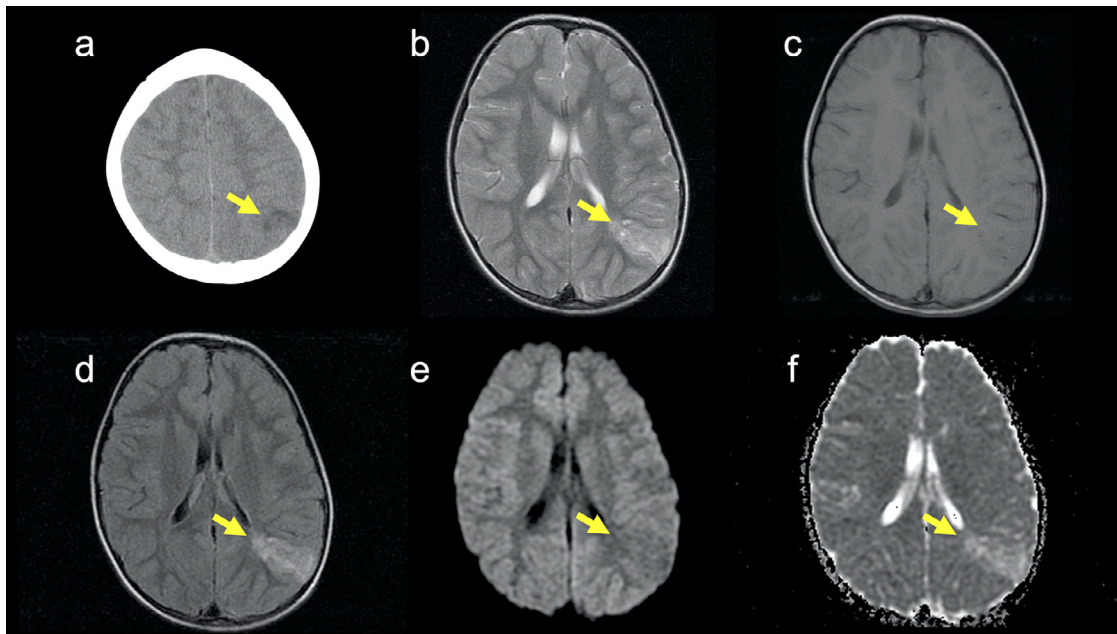

Fig. 1 – CT and MRI at the age of 4. (A) An unenhanced CT image shows a hypoattenuation area in the left parietal lobe (arrow). **(B)** A T2-weighted image shows a hyperintense area from the left parietal cortex to the left parietal subcortical white matter (arrow). **(C)** A T1-weighted image shows a slightly hypointense area (arrow). **(D)** A FLAIR image shows a hyperintense area (arrow). **(E)** A diffusion-weighted image shows a slightly hypointense area (arrow). **(F)** An apparent diffusion coefficient map shows no diffusion restriction (arrow). Post-contrast-enhanced MRI was not performed at the age of 4.

tion (WHO) classification of central nervous system tumors. DNTs rarely undergo malignant transformation and cause symptomatic intracranial hemorrhage [2–16]. Here, we report a case of malignant transformation of DNT presenting with intraventricular hemorrhage.

Case report

An 18-year-old woman with a history of epilepsy presented to our hospital for further investigation. When she was 4 years old, seizures occurred repeatedly. Hence, she was admitted to another hospital. Unenhanced computed tomography (CT) at the age of 4 revealed a hypoattenuation area in the left parietal lobe (Fig. 1). On magnetic resonance imaging (MRI) at the age of 4, the lesion was hyperintense on T2-weighted and fluid-attenuated inversion recovery (FLAIR) images and slightly hypointense on T1-weighted and diffusion-weighted images (Fig. 1). She was clinically diagnosed with epilepsy due to an old infarction in the left parietal lobe at another hospital and had taken antiepileptic drugs until 14 years of age. When she was 14 years old, she stopped taking antiepileptic drugs since seizures had stopped. She hoped to further investigate epilepsy at the age of 18 years, so she presented to our hospital, and imaging examinations were performed. On MRI at the age of 18 (Fig. 2), T2-weighted images revealed a hyperintense mass lesion from the left parietal cortex to the trigone of the left lateral ventricle. The lesion at the side of the trigone of the lateral ventricle was hyperintense, and the

lesion at the side of the left parietal cortex was hypointense on T1-weighted images. Post-contrast-enhanced T1-weighted images showed several ring-enhanced areas in the mass lesion. The mass lesion was larger at the age of 18 years than at 4. She was suspected to have a low-grade brain tumor. Therefore, she was scheduled to undergo surgery for the mass lesion and was followed up. One month later, she was transported to our hospital because of a sudden headache and vomiting. An unenhanced CT scan after emergency transport revealed intraventricular and intratumoral hemorrhage (Fig. 2). The patient underwent emergency craniotomy for brain tumor resection. Most of the specimens showed specific glioneuronal elements, and some specimens showed a perivascular pseudorosette. In addition, some tumor cells showed high cellularity and marked nuclear atypia (Fig. 3). In the immunohistochemical analysis, the tumor cells showed immunoreactivity for OLIG2, S100, synaptophysin, MAP2, and ATRX and no immunoreactivity for GFAP, NeuN, IDH1-S, IDH1-H, BRAF V600E, and p53. Genetic analysis revealed FGFR1 D650G and K654E mutations in the tumor. Thus, the mass lesion was pathologically diagnosed as an anaplastic glioneuronal tumor, including DNT, namely malignant transformation of DNT. She had been followed up without tumor recurrence for 2 years after surgery.

Discussion

To our knowledge, only 14 cases of malignant transformation of DNTs have been reported, including the present case

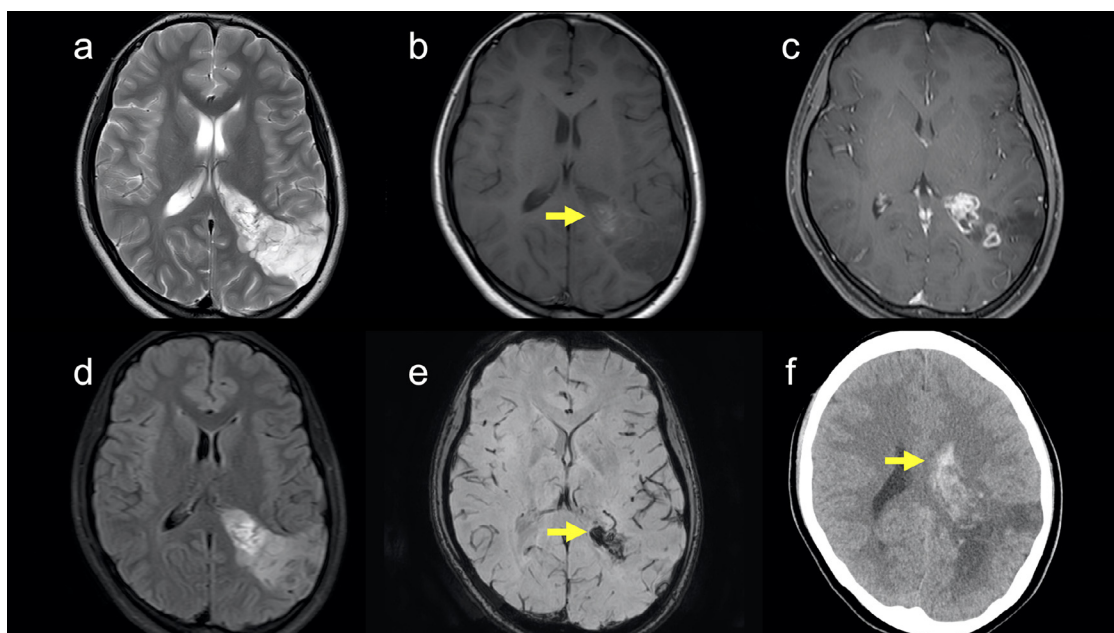

Fig. 2 – CT and MRI at the age of 18. (A) A T2-weighted image shows a hyperintense area from the left parietal cortex to the left trigone of lateral ventricle. The lesion at the age of 18 is larger than that at the age of 4. (B) A T1-weighted image shows a hyperintense area (arrow) in the side of the trigone of the left lateral ventricle and a hypointense area in the side of the left parietal cortex. (C) A post-contrast-enhanced image shows several ring-enhanced areas in the lesion. (D) A FLAIR image shows a hyperintense area in the side of the left trigone of lateral ventricle and a hypointense area in the side of the left parietal cortex. (E) A susceptibility-weighted image shows a hypointense area (arrow) in the side of the trigone of the left lateral ventricle. This finding suggests intratumoral hemorrhage. (F) An unenhanced CT after emergency transport shows intraventricular hemorrhage (arrow).

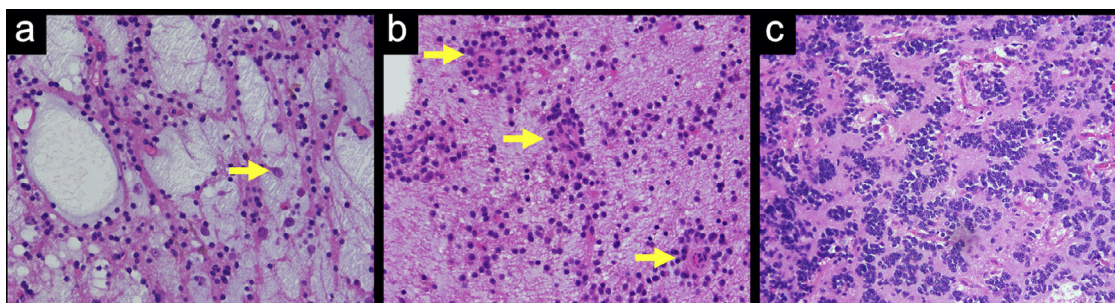

Fig. 3 – Hematoxylin and eosin staining of the tumor. (A) The tumor cells exhibit oligodendroglia-like morphology embedded in mucoid matrix with floating neurons (arrow), which is the so-called specific glioneuronal element. (B) The tumor cells are arrayed radiating towards a capillary (arrows), which is a perivascular pseudorosette. (C) The tumor cells show high cellularity and marked nuclear atypia.

[4–16]. A summary of the cases of malignant transformation of DNTs is presented in Table 1. In DNTs with WHO grade 1, 70% of cases occur in the temporal lobe and 20%–30% of cases show enhancement on post-contrast-enhanced T1-weighted images [11,17–19]. Contrastingly, in the above 14 cases of malignant transformation of DNTs, 9 of 14 (65%) cases occurred outside the temporal lobe, and 13 of 14 (93%) cases showed enhancement on post-contrast-enhanced T1-weighted images. Therefore, in suspected DNT cases, malignant transformation of DNTs should be considered as differential diagnoses when tumors occur outside the temporal lobe and show enhance-

ment on post-contrast-enhanced T1-weighted images, as in our case.

In DNTs with WHO grade 1, 2%–3% of cases have intratumoral hemorrhage [17,20]. Some authors have reported that DNTs with WHO grade 1 cause symptomatic intracranial hemorrhage [2,3]. In contrast, no previous case reports of malignant transformation of DNTs have mentioned hemorrhage. Our case suggests that malignant transformation of DNTs can also cause symptomatic intracranial hemorrhage.

In DNTs with WHO grade 1, 58%–82% of cases have FGFR1 mutations [21,22]. Matsumura et al. [4] reported a case with

Table 1 – Summary of cases of malignant transformation of DNTs.

	Age (year)	Sex	Site	Enhancement/Hemorrhage	Pathology*
Present case	18	F	P	+/+	Anaplastic glioneuronal tumor
Matsumura et al. [4]	1	F	P	+ / N/A	Anaplastic glioneuronal tumor
Heiland et al. [5]	28	M	O	+ / N/A	Glioblastoma
Aggarwal et al. [6]	29	M	Fr	+ / N/A	Diffuse astrocytoma
Moazzam et al. [7]	22	F	T	+ / N/A	Oligoastrocytoma
Chuang et al. [8]	2	F	Fr, P	+ / N/A	Glioblastoma
Chao et al. [9]	15	F	T	+ / N/A	Diffuse astrocytoma
Mano et al. [10]	4	F	F	+ / N/A	DNT and anaplastic oligodendroglioma
Thom et al. [11]	56	M	T	+ / N/A	Anaplastic glioneuronal tumor
Ray et al. [12]	12	F	Fr, P	+ / N/A	Anaplastic astrocytoma
Tsuboi et al. [13]	35	F	T	+ / N/A	Anaplastic oligoastrocytoma
Hammond et al. [14]	29	M	Fr	+ / N/A	Glioblastoma
Gonzales et al. [15]	47	F	Fr	+ / N/A	Oligoastrocytoma
Rushing et al. [16]	14	M	T, P	N/A / N/A	Anaplastic astrocytoma

DNT, dysembryoplastic neuroepithelial tumor; F, female; Fr, frontal lobe; M, male.

MRI, magnetic resonance imaging; N/A, not applicable; O, occipital lobe; P, parietal lobe; T, temporal lobe.

* In the present case and the case of Mano et al. [10], primary tumors were malignant transformation of DNTs. In the other above cases, primary tumors were DNTs with WHO grade 1 and recurrent tumors were the above brain tumors with WHO grade 2, 3, or 4.

an identical FGFR1 mutation between primary DNT with WHO grade 1 and recurrent malignant transformation of DNT. Our case suggests that malignant transformation of DNTs can also result in FGFR1 mutations.

Conclusion

DNTs can undergo malignant transformation, cause symptomatic intracranial hemorrhage, and have FGFR1 mutations. In cases suspected of DNTs, malignant transformation of DNTs should be considered as differential diagnoses when tumors occur outside the temporal lobe and show enhancement on post-contrast-enhanced T1-weighted images.

Patient consent

A written informed consent was obtained from the patient.

REFERENCES

- Pietsch T, Ellison DW, Jacques TS, Hirose T, Varlet P, Schüller UWHO Classification of Tumours Editorial Board. Dysembryoplastic neuroepithelial tumour. Central nervous system tumours [Internet], Lyon (France): International Agency for Research on Cancer; 2021. [cited 2021 November 24th]. (WHO classification of tumours series, 5th ed.; vol. 6). Available from: <https://tumourclassification.iarc.who.int/chapters/45>.
- Singh S, Kedia S, Garg A, Kumar H, Singh G. DNET presenting with bleed: an infrequent event – Histopatho-radio-surgical report. *Interdiscip Neurosurg* 2021;23. doi:10.1016/j.inat.2020.100890.
- Pollo C, Pizzolato GP, Fransen P, Cox JN, Rilliet B. Dysembryoplastic neuroepithelial tumour as a cause of coma. *J Clin Neurosci* 1998;5(4):453–7. doi:10.1016/S0967-5868(98)90288-0.
- Matsumura N, Natsume A, Maeda S, Aoki K, Yamazaki T, Nobusawa S, et al. Malignant transformation of a dysembryoplastic neuroepithelial tumor verified by a shared copy number gain of the tyrosine kinase domain of FGFR1. *Brain Tumor Pathol* 2020;37(2):69–75. doi:10.1007/s10014-020-00361-3.
- Heiland DH, Staszewski O, Hirsch M, Masalha W, Franco P, Grauvogel J, et al. Malignant transformation of a dysembryoplastic neuroepithelial tumor (DNET) characterized by genome-wide methylation analysis. *J Neuropathol Exp Neurol* 2016;75(4):358–65. doi:10.1093/jnen/nlw007.
- Aggarwal A, Salunke P, Sodhi HBS, Vasishtha RK, Gowda KK. Dysembryoplastic neuroepithelial tumor transforming into malignancy: a case report. *Neurol India* 2014;62(3):323–5. doi:10.4103/0028-3886.137011.
- Moazzam AA, Wagle N, Shiroishi MS. Malignant transformation of DNETs: a case report and literature review. *NeuroReport* 2014;25(12):894–9. doi:10.1097/WNR.000000000000184.
- Chuang NA, Yoon JM, Newbury RO, Crawford JR. Glioblastoma multiforme arising from dysembryoplastic neuroepithelial tumor in a child in the absence of therapy. *J Pediatr Hematol Oncol* 2014;36(8):e536–9. doi:10.1097/MPH.0000000000000063.
- Chao L, Tao XB, Jun YK, Xia HH, Wan WK, Tao QS. Recurrence and histological evolution of dysembryoplastic neuroepithelial tumor: A case report and review of the literature. *Oncol Lett* 2013;6(4):907–14. doi:10.3892/ol.2013.1480.
- Mano Y, Kumabe T, Shibahara I, Saito R, Sonoda Y, Watanabe M, et al. Dynamic changes in magnetic resonance imaging appearance of dysembryoplastic neuroepithelial tumor with or without malignant transformation. *J Neurosurg Pediatr* 2013;11(5):518–25. doi:10.3171/2013.1.PEDS11449.
- Thom M, Toma A, An S, Martinian L, Hadjivassiliou G, Ratilal B, et al. One hundred and one dysembryoplastic

- neuroepithelial tumors: an adult epilepsy series with immunohistochemical, molecular genetic, and clinical correlations and a review of the literature. *J Neuropathol Exp Neurol* 2011;70(10):859–78. doi:10.1097/NEN.0b013e3182302475.
- [12] Ray WZ, Blackburn SL, Casavilca-Zambrano S, Barrionuevo C, Orrego JE, Heinicke H, et al. Clinicopathologic features of recurrent dysembryoplastic neuroepithelial tumor and rare malignant transformation: a report of 5 cases and review of the literature. *J Neurooncol* 2009;94(2):283–92. doi:10.1007/s11060-009-9849-9.
- [13] Tsuboi Y, Kurimoto M, Nagai S, Kamiyama H, Endo S. Malignant transformation of oligoastrocytoma: a case report. *Brain Tumor Pathol* 2007;24(2):63–8. doi:10.1007/s10014-007-0217-1.
- [14] Hammond RR, Duggal N, Woulfe JM, Girvin JP. Malignant transformation of a dysembryoplastic neuroepithelial tumor. Case report. *J Neurosurg* 2000;92(4):722–5. doi:10.3171/jns.2000.92.4.0722.
- [15] Gonzales M, Dale S, Susman M, Nolan P, Ng WH, Maixner W, et al. Dysembryoplastic neuroepithelial tumor (DNT)-like oligodendrogliomas or Dnts evolving into oligodendrogliomas: two illustrative cases. *Neuropathology* 2007;27(4):324–30. doi:10.1111/j.1440-1789.2007.00783.x.
- [16] Rushing EJ, Thompson LD, Mena H. Malignant transformation of a dysembryoplastic neuroepithelial tumor after radiation and chemotherapy. *Ann Diagn Pathol* 2003;7(4):240–4. doi:10.1016/s1092-9134(03)00070-4.
- [17] Campos AR, Clusmann H, von Lehe M, Niehusmann P, Becker AJ, Schramm J, et al. Simple and complex dysembryoplastic neuroepithelial tumors (DNT) variants: clinical profile, MRI, and histopathology. *Neuroradiology* 2009;51(7):433–43. doi:10.1007/s00234-009-0511-1.
- [18] Nolan MA, Sakuta R, Chuang N, Otsubo H, Rutka JT, Snead OC, et al. Dysembryoplastic neuroepithelial tumors in childhood: long-term outcome and prognostic features. *Neurology* 2004;62(12):2270–6. doi:10.1212/01.wnl.0000130495.69512.6f.
- [19] Stanescu Cosson R, Varlet P, Beuvon F, Daumas Duport C, Devaux B, Chassoux F, et al. Dysembryoplastic neuroepithelial tumors: CT, MR findings and imaging follow-up: a study of 53 cases. *J Neuroradiol* 2001;28(4):230–40.
- [20] Daghistani R, Miller E, Kulkarni AV, Widjaja E. Atypical characteristics and behavior of dysembryoplastic neuroepithelial tumors. *Neuroradiology* 2013;55(2):217–24. doi:10.1007/s00234-013-1135-z.
- [21] Rivera B, Gayden T, Carrot-Zhang J, Nadaf J, Boshari T, Faury D, et al. Germline and somatic FGFR1 abnormalities in dysembryoplastic neuroepithelial tumors. *Acta Neuropathol* 2016;131(6):847–63. doi:10.1007/s00401-016-1549-x.
- [22] Qaddoumi I, Orisme W, Wen J, Santiago T, Gupta K, Dalton JD, et al. Genetic alterations in uncommon low-grade neuroepithelial tumors: BRAF, FGFR1, and MYB mutations occur at high frequency and align with morphology. *Acta Neuropathol* 2016;131(6):833–45. doi:10.1007/s00401-016-1539-z.