

Teaching NeuroImage: Needle-like Occipital Spikes in Children With Visual Impairment

Fábio A. Nascimento, MD, John R. McLaren, MD, Patricia L. Musolino, MD, PhD, and Elizabeth A. Thiele, MD, PhD

Neurology® 2022;99:537-538. doi:10.1212/WNL.0000000000201034

Correspondence

Dr. Nascimento
nascimento.fabio.a@gmail.com

Figure Routine EEG



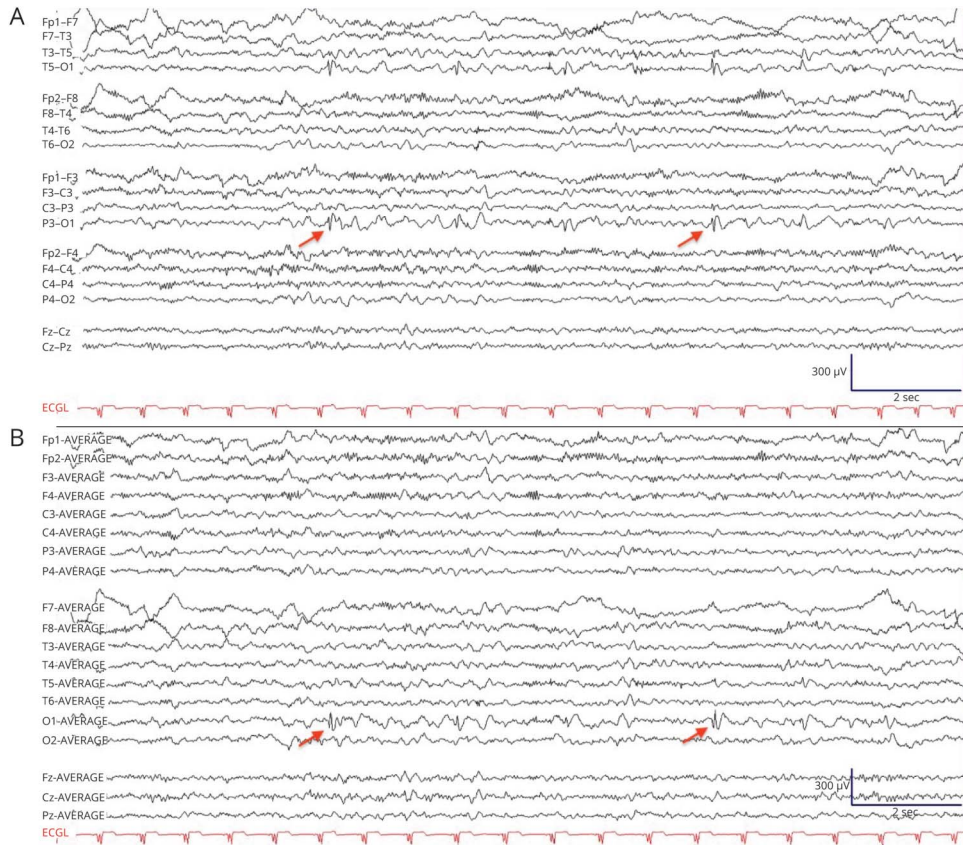

Sensitivity 15 µV/mm, low frequency 1 Hz, high frequency 70 Hz, notch on/60 Hz. Bipolar (A) and average reference (B) showing a run of 100–150 µV focal spike-and-wave discharges with a needle-like morphology in the left occipital region (red arrows)—maximal negativity at O1.

Case Description

We report an 8-year-old boy with bilateral optic nerve hypoplasia and cortical visual impairment with an *ASTN1* (OMIM#600904) variant. EEG was ordered for screening purposes because there was no history of seizures/epilepsy. EEG showed absence of posterior dominant rhythm and focal needle-like spike-and-wave discharges in the left occipital region (Figure). It is unclear whether the *ASTN1* mutation contributed to this patient's phenotype. EEGs of children with visual dysfunction commonly show absence of posterior dominant rhythm and may show occipital needle-like spikes, which are considered innocuous and unrelated to epilepsy thus a normal EEG variant, and may be due to functional deafferentation.^{1,2}

MORE ONLINE

Teaching slides

links.lww.com/WNL/C236

From the Department of Neurology, Massachusetts General Hospital, Harvard Medical School, Boston and the Department of Neurology, Washington University School of Medicine, St. Louis, MO.

Go to Neurology.org/N for full disclosures. Funding information and disclosures deemed relevant by the authors, if any, are provided at the end of the article.

Acknowledgment

The authors thank Dr. Douglas Maus for the substantial intellectual contributions to this manuscript.

Study Funding

No targeted funding reported.

Disclosure

F.A. Nascimento is a former member of the Neurology Resident and Fellow Section Editorial Team. The other authors report no relevant disclosures. Go to [Neurology.org/N](https://www.neurology.org/N) for full disclosures.

Publication History

Received by *Neurology* March 1, 2022. Accepted in final form June 13, 2022. Submitted and externally peer reviewed. The handling editor was Roy Strowd III, MD, Med, MS.

Appendix Authors

Name	Location	Contribution
Fábio A. Nascimento, MD	Department of Neurology, Massachusetts General Hospital, Harvard Medical School, Boston	Drafting/revision of the manuscript for content, including medical writing for content; major role in the acquisition of data; study concept or design; analysis or interpretation of data

Appendix (continued)

Name	Location	Contribution
John R. McLaren, MD	Department of Neurology, Massachusetts General Hospital, Harvard Medical School, Boston	Drafting/revision of the manuscript for content, including medical writing for content; study concept or design; analysis or interpretation of data
Patricia L. Musolino, MD, PhD	Department of Neurology, Massachusetts General Hospital, Harvard Medical School, Boston	Drafting/revision of the manuscript for content, including medical writing for content; study concept or design; analysis or interpretation of data
Elizabeth A. Thiele, MD, PhD	Department of Neurology, Massachusetts General Hospital, Harvard Medical School, Boston	Drafting/revision of the manuscript for content, including medical writing for content; study concept or design; analysis or interpretation of data

References

1. Jeavons PM. The electro-encephalogram in blind children. *Br J Ophthalmol*. 1964; 48(2):83-101.
2. Chang BS, Schomer DL, Niedermeyer E. Epilepsy in adults and the elderly. In: Lopes da Silva FH, Schomer DL, eds. *Niedermeyer's Electroencephalography: Basic Principles, Clinical Applications, and Related Fields*. Wolters Kluwer/Lippincott Williams & Wilkins Health; 2011:541-562.



Without Borders – A curated collection featuring advances in global neurology

This *Neurology*[®] special interest website is the go-to source for tracking science and politics of neurology beyond the United States, featuring up-to-the-minute blogs, scholarly perspectives, and academic review of developments and research from *Neurology* journals and other sources.

Expand your world view at [Neurology.org/woborders](https://www.neurology.org/woborders).