

Neonatal Cri du chat syndrome with atypical facial appearance: A case report

Meng-Meng Bai, Wen Li, Lin Meng, Yan-Feng Sang, Yu-Jie Cui, Hui-Ying Feng, Zhi-Tao Zong, Hong-Bo Zhang

Specialty type: Clinical neurology

Provenance and peer review:

Unsolicited article; Externally peer reviewed.

Peer-review model: Single blind

Peer-review report's scientific quality classification

Grade A (Excellent): 0

Grade B (Very good): B, B

Grade C (Good): 0

Grade D (Fair): 0

Grade E (Poor): 0

P-Reviewer: Farouk S, Egypt;
Gazouli M, Greece

Received: April 24, 2022

Peer-review started: April 24, 2022

First decision: June 8, 2022

Revised: July 4, 2022

Accepted: September 23, 2022

Article in press: September 23, 2022

Published online: October 26, 2022



Meng-Meng Bai, Department of Pediatrics, Maternal and Child Health Hospital of Hubei Province, Wuhan 430070, Hubei Province, China

Wen Li, Lin Meng, Yan-Feng Sang, Yu-Jie Cui, Hui-Ying Feng, Department of Pediatrics, Chengde Central Hospital, Chengde Medical University, Chengde 067000, Hebei Province, China

Zhi-Tao Zong, Department of Neurosurgery, Jiujiang Hospital of Traditional Chinese Medicine, Jiujiang 332005, Jiangxi Province, China

Hong-Bo Zhang, Department of Neurosurgery, The Second Affiliated Hospital of Nanchang University, Nanchang 330006, Jiangxi Province, China

Corresponding author: Wen Li, MD, PhD, Professor, Department of Pediatrics, Chengde Central Hospital, Chengde Medical University, No. 66 Guangren Avenue, Shuangqiao District, Chengde 067000, Hebei Province, China. wenwen9155@sina.com

Abstract

BACKGROUND

Cri du chat syndrome (CdCS), also known as 5p deletion syndrome (5p-) is a syndrome caused by partial deletion of the 5p chromosome in human beings. The incidence accounts for 1/50000 and the cause of CdCS is related to partial deletion of chromosome 5 short arm (p). CdCS is a sporadic event. Only one case of CdCS was detected by chromosome screening in 125 and 170 pregnant Iranian women [1]. The most prominent clinical manifestations of CdCS are typical high-pitched cat calls, severe mental retardation or mental retardation and is most harmful to both language and growth retardation[2]. CdCS is a chromosome mutation disease which occurs during embryonic development and the symptoms of some cases are extremely atypical. It is difficult to make an early diagnosis and screening in clinic. We can suspect the disease from its atypical manifestations in the weak crying of cats, and chromosome karyotype analysis can find some questionable gene deletion fragments to assist the clinical diagnosis and prognosis of CdCS.

CASE SUMMARY

A 2-d-old male child who was admitted to our hospital with a poor postnatal reaction and poor milk intake. The baby's crying and sucking is weak, reaction and feeding time is poor and the baby has nausea and vomiting. Karyotype analysis showed that the chromosomes were 46, XY, deletion (5) p15. Whole

genome microarray analysis (named ISCN2013) showed that the chromosomes of the child were male karyotypes and contained three chromosomal abnormalities. Among them, loss of 5p15.2pter (113576-13464559) was associated with cat call syndrome. After 3 mo of follow-up, the child still vomited repeatedly, had poor milk intake, did not return to normal growth, had developmental retardation and a poor directional response.

CONCLUSION

Therefore, when cat crying and laryngeal sounds occur in the neonatal period, it should be considered that they are related to CdCS. Chromosome karyotype and genome analysis are helpful for the diagnosis of CdCS.

Key Words: CdCS; Gene; Chromosome karyotype; Neonatal; Case report

©The Author(s) 2022. Published by Baishideng Publishing Group Inc. All rights reserved.

Core Tip: A 2-d-old male child presented to our hospital with poor postnatal reaction and poor milk intake. The baby's crying and sucking is weak, reaction and feeding time is poor and the baby has nausea and vomiting. Karyotype analysis showed that the chromosomes were 46, XY, deletion (5) p15. Whole genome microarray analysis (named ISCN2013) showed that the chromosomes of the child were male karyotypes and contained three chromosomal abnormalities. Among them, loss of 5p15.2pter (113576-13464559) was associated with cat call syndrome. After a 3 mo of follow-up, the child still vomited repeatedly, had poor milk intake, did not return to normal growth, had developmental retardation and had a poor directional response.

Citation: Bai MM, Li W, Meng L, Sang YF, Cui YJ, Feng HY, Zong ZT, Zhang HB. Neonatal Cri du chat syndrome with atypical facial appearance: A case report. *World J Clin Cases* 2022; 10(30): 11031-11036

URL: <https://www.wjgnet.com/2307-8960/full/v10/i30/11031.htm>

DOI: <https://dx.doi.org/10.12998/wjcc.v10.i30.11031>

INTRODUCTION

In 1963, French physician and geneticist Jerome Lejeune first described Cri du chat syndrome (CdCS) as a partial chromosome deletion syndrome with an incidence of about 1/15000-1/50000. Among the population with IQ (Intelligence Quotient) values less than 50, the proportion could reach 1:350[3]. CdCS is caused by a partial or total deletion of the short arm of chromosome 5. The size of CdCS is about 10-45 Mb and only about 12% of CdCS deletion is caused by an unbalanced translocation or recombination of the chromosome of one parent. The main clinical manifestations of this syndrome are as follows: Crying like a cat in infancy, severe mental retardation and retardation of development, microcephaly, round face, wide eye spacing, hypotropia of cleft eye, low ear position, epicanthus, penetrating hand, *etc.* We report a case of neonatal CdCS, who lacked typical round face features and only had a weak cry like a cat. Finally, CdCS was diagnosed by chromosome karyotype detection and genomic analysis.

CASE PRESENTATION

Chief complaints

Poor postnatal reaction and poor milk intake.

History of present illness

The intrauterine pregnancy 39 + 1w, G1P1A0, spontaneous delivery. Birth weight was 2690 g (between 3 and 10 percentiles, Fenton curve), head circumference of 31.5 cm (below 3 percentiles), length of 48 cm. After birth, the baby's cry is weak, reaction is poor with poor feeding and weak sucking with nausea and vomiting.

History of past illness

Early pregnancy has a history of fetal protection and mild anemia. Prenatal premature rupture of membranes which lasted about 11 h.

Personal and family history

Normal healthy parents of the child. Non-inmate marriage, deny any family genetic history, no special maternal contact history.

Physical examination

Body temperature 37.0 °C, respiratory rate 68 bpm, blood pressure 70/52 mmHg, blood oxygen saturation 92%, weight 2520 g, head circumference 31.5 cm, body length 48 cm, poor stimulation response. The cry was weak, hoarse and catlike. The skin and sclera were yellow stained. The front fontanel was flat and the tension was not high and there was no facial deformity. Respiratory shortness of breath, inspiratory laryngeal ringing, heart rate 118 bpm, no murmur was heard in the valves on auscultation. Muscles tension have a slightly lower, weak sucking reflex, weak foraging reflex, normal grip reflex and incomplete hug reflex.

Laboratory examinations

White blood cell count: $6.4 \times 10^9/L$; Red blood cell count: $5.33 \times 10^{12}/L$; Hemoglobin: 190 g/L; Platelet count: $159 \times 10^9/L$; NE: 40.5% and Lymphocyte level: 49.9%; Procalcitonin level: 0.78 ng/mL. Karyotype analysis showed that the chromosomes were 46, XY, del (5) p15[20] (Figure 1). Whole genome microarray analysis (named ISCN2013) showed that the chromosomes of the child were male karyotypes and contained three chromosomal abnormalities. Among them, loss 5p15.2pter (113576-13464559) was associated with cat call syndrome, while gain (14q32.33) and loss (14q11.2) were benign cytomegalovirus changes and no pathological reports were found (Table 1 and Figure 2).

Imaging examinations

Cranio-cerebral ultrasound showed an intraventricular hemorrhage absorption period, cardiac ultrasound showed foramen ovale and patent ductus arteriosus, other examination results were normal.

FINAL DIAGNOSIS

Cri du chat syndrome.

TREATMENT

The child was given symptomatic treatment and discharged after their clinical symptoms improved.

OUTCOME AND FOLLOW-UP

After 3 mo of follow-up, the child was still vomiting repeatedly, had poor milk intake, 38 cm head circumference, 5000 g body weight, 55 cm body length (all below 3%), did not return to normal growth and development retardation, and had poor directional response. After stimulation, the crying of the child still resembled high-profile cat calls, with no special facial changes. After 12 mo of follow-up, the growth and development of the child were normal, but they could not make laughter or sound. They could only blur out a single syllable and react slowly to external stimuli.

DISCUSSION

Lejeune first described CdCS as the first chromosome partial deletion syndrome in 1963. The incidence of CdCS was 1/50000[3]. The cause was related to the partial deletion of the short arm (p) of chromosome 5. Typical clinical symptoms of CdCS are high-profile cat crying in infancy, growth retardation, small head with a round face deformity and mental retardation[4]. High-pitched cat calls in infancy are a typical clinical phenotype of the disease, which may be related to laryngeal development. Hassink G found that MARCH6 (TEB4) (9035025-9546,120) is an E3 ubiquitin ligase located in the endoplasmic reticulum and a key gene associated with high-profile cat calls in children with 5p deletion. MARCH6 (TEB4) is involved in the protein degradation pathway. In gene expression experiments of animal embryos, it was found that MARCH6 is highly expressed in the chest and scalp tissues. It is speculated that MARCH6 (TEB4) may be involved in the cat barking sound[5]. 5p ranges from 5791886 to 7539901 in a 1.7 Mb area, 10361807 to 15728105 in a 5.4 Mb area, 22178 to 5539182 in a 5.5 Mb area and are all related to high-pitched cat calls[6]. This case was diagnosed by a genetic test because of the suspected high-profile cat calls. A notable clinical phenotype of CdCS is developmental retardation, but lack of clinical specificity[7]. In infants, poor feeding, frequent gastroesophageal reflux,

Table 1 Peripheral blood whole genome microarray analysis the results showed that the patient's chromosome was male karyotype, and there were three chromosomal abnormalities

Chromosome	Exception type	Chromosome abnormal zones and genome coordinates (ISCN2013)	Abnormal size in kbp	Clinical significance
5	Loss	arr (hg19) 5p 15.2 pter (113576-13464559) × 1	13351	Abnormal correlation of hereditary diseases
14	Loss	arr (hg19)14q 11.2 (22510337-22969566) × 1	459	Benign CNV changes
14	Gain	arr (hg19) 14q 32.33 (106251069-106751178) × 3	500	-

CNV: Choroidal neovascularization.

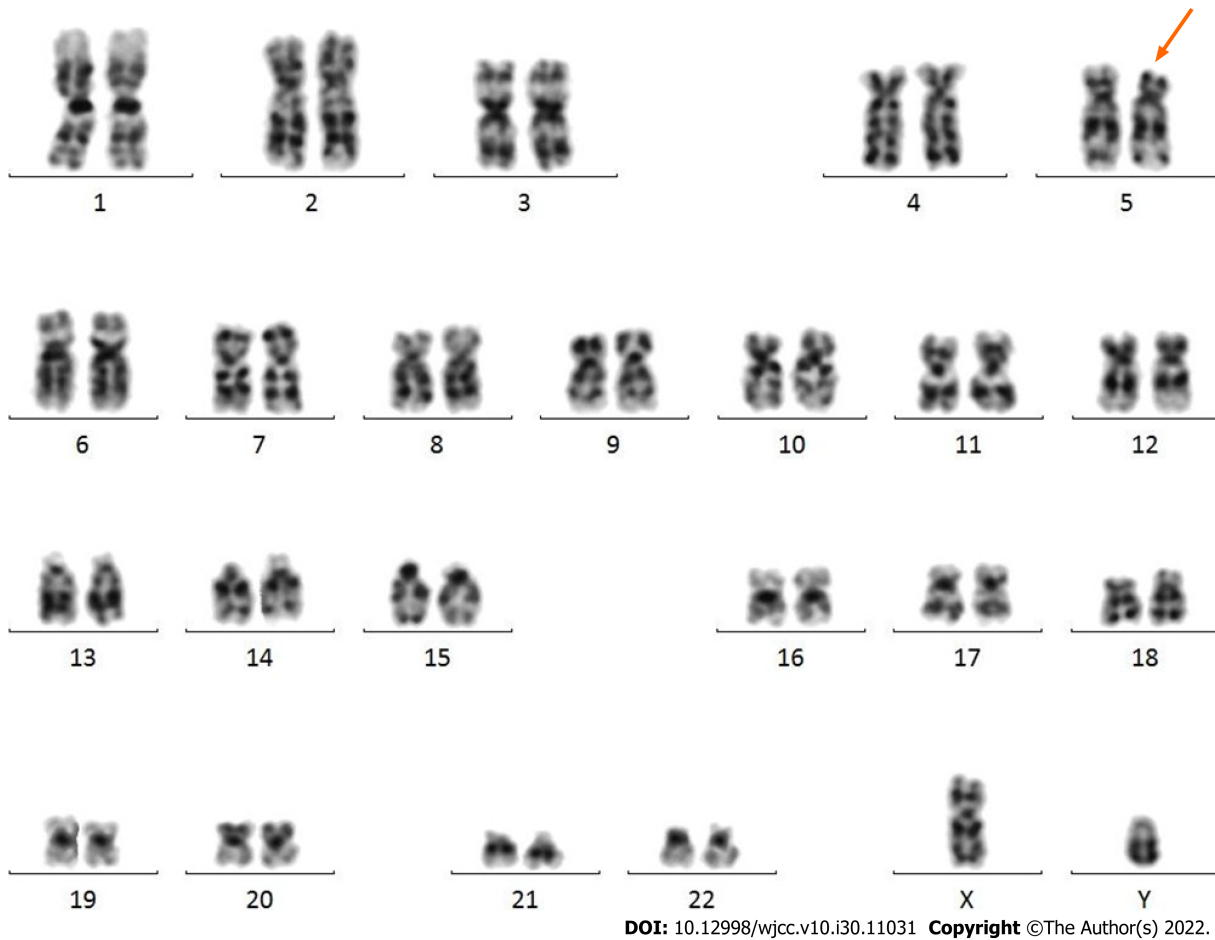

Figure 1 Karyotype analysis of peripheral blood cells. A total of 20 metaphase phase cells were detected, and the results showed a deletion of chromosome 5 (orange arrow), namely 46, XY, del(5)(P15), which was a partial monosomic 5P syndrome (Cri du chat syndrome).

and suffocation can also occur. This affects both growth and development of the child. The clinical phenotype associated with CdCS is hTERT (1253166-1295625)[8]. The infant's birth weight was 2690 g and head circumference was 31.5 cm which was below the 10th percentile. There was intrauterine growth retardation, slow feeding, repeated breast-feeding, growth retardation, postnatal weight index of 2.43, body length/head circumference was 1.52 and other indicators are lower than those of normal newborns. These manifestations are consistent with the clinical manifestations caused by the deletion of this gene's phenotype.

Small head and round face deformity in infancy CdCS is more obvious which is manifested by a small head and round face deformity, widened eye cracks and low nasal bridge equality. This facial feature gradually becomes longer and narrower as the age increases to adolescence and adulthood and the facial features may become less obvious[3]. This case lacks the typical facial features but exhibits cat-like crying, inspiratory laryngitis and slow action which are difficult to diagnose. The serious harm of this disease is that it causes severe mental retardation and language development disorders which can assist early recognition of CdCS[9]. The most common deletion of the key genes of SEMA5A (9035025-

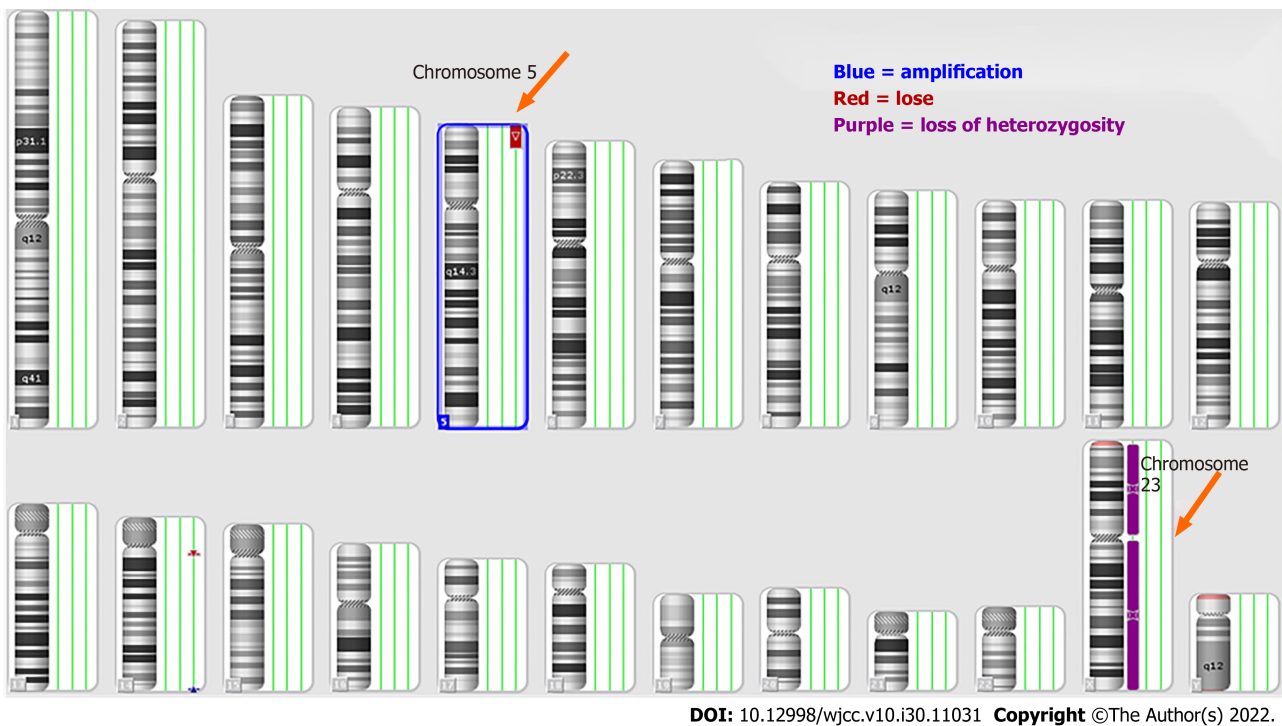

Figure 2 Analysis of 24 human chromosomes by whole genome microarray in peripheral blood. Autosomes 1-22 and sex chromosomes X and Y were detected. The results of chromosomal abnormalities showed deletion of chromosome 5 (orange), amplification of chromosome 5 (blue) and heterozygous deletion of chromosome 23 (purple).

9546120) and CTNND2 (10971951-11904154) in children with CdCS is related to the development of the nervous system. The deletion of these genes exists in the 5p15.2 region which will affect brain development and lead to neurodevelopmental retardation[10,11]. We consulted the OMIM website and identified TERT (1253166-1295625)[12], SEMA5A (9035025-9546120)[13], MARCH6 (10353638-10440387) [14], CTNND2 (10971951-11904154)[15], which is a single dose sensitive gene. The prognosis of CdCS is unsatisfactory, mainly due to language and mental retardation. During the follow-up of this case, mental retardation, language disorders and nervous system development retardation were found in the same age infants.

CONCLUSION

Therefore, the diagnosis of neonatal CdCS should be considered when cat crying and laryngeal sounds occur in the neonatal period. Chromosome analysis and gene screening can identify CdCS early. Its clinical phenotype and prognosis are related to the difference of deleted CdCS gene fragments.

ACKNOWLEDGEMENTS

The authors are grateful to the family members and patients for their participation in this study.

FOOTNOTES

Author contributions: Bai MM and Meng L carried out the data collection and drafted the manuscript; Sang YF, Cui YJ and Feng HY carried out the editing of the manuscript and contributed to review of the data; Li W, Zong ZT and Zhang HB conceived the study, participated in its design, coordinated and frequently edited the manuscript; All authors read and approved the final manuscript.

Informed consent statement: All study participants, or their legal guardian, provided informed written consent prior to study enrollment.

Conflict-of-interest statement: All the authors report no relevant conflicts of interest for this article.

CARE Checklist (2016) statement: The authors have read the CARE Checklist (2016), and the manuscript was prepared and revised according to the CARE Checklist (2016).

Open-Access: This article is an open-access article that was selected by an in-house editor and fully peer-reviewed by external reviewers. It is distributed in accordance with the Creative Commons Attribution NonCommercial (CC BY-NC 4.0) license, which permits others to distribute, remix, adapt, build upon this work non-commercially, and license their derivative works on different terms, provided the original work is properly cited and the use is non-commercial. See: <https://creativecommons.org/licenses/by-nc/4.0/>

Country/Territory of origin: China

ORCID number: Hong-Bo Zhang 0000-0002-4104-8831.

S-Editor: Xing YX

L-Editor: Filipodia

P-Editor: Xing YX

REFERENCES

- 1 **Niebuhr E.** The Cri du Chat syndrome: epidemiology, cytogenetics, and clinical features. *Hum Genet* 1978; **44**: 227-275 [PMID: 365706 DOI: 10.1007/bf00394291]
- 2 **Seyyed Kavoozi E, Younessi S, Farhud DD.** Screening of Fetal Chromosome Aneuploidies in the First and Second Trimester of 125,170 Iranian Pregnant Women. *Iran J Public Health* 2015; **44**: 791-796 [PMID: 26258091 DOI: 10.1046/j.1469-0705.1995.05030161.x]
- 3 **Kodra Y, Cavazza M, de Santis M, Guala A, Liverani ME, Armeni P, Masini M, Taruscio D.** Social Economic Costs, Health-Related Quality of Life and Disability in Patients with Cri Du Chat Syndrome. *Int J Environ Res Public Health* 2020; **17** [PMID: 32824402 DOI: 10.3390/ijerph17165951]
- 4 **Rodríguez-Caballero A, Torres-Lagares D, Rodríguez-Pérez A, Serrera-Figallo MA, Hernández-Guisado JM, Machuca-Portillo G.** Cri du chat syndrome: a critical review. *Med Oral Patol Oral Cir Bucal* 2010; **15**: e473-e478 [PMID: 20038906 DOI: 10.4317/medoral.15.e473]
- 5 **Hassink G, Kikkert M, van Voorden S, Lee SJ, Spaapen R, van Laar T, Coleman CS, Bartee E, Früh K, Chau V, Wiertz E.** TEB4 is a C4HC3 RING finger-containing ubiquitin ligase of the endoplasmic reticulum. *Biochem J* 2005; **388**: 647-655 [PMID: 15673284 DOI: 10.1042/BJ20041241]
- 6 **Nguyen JM, Qualmann KJ, Okashah R, Reilly A, Alexeyev MF, Campbell DJ.** 5p deletions: Current knowledge and future directions. *Am J Med Genet C Semin Med Genet* 2015; **169**: 224-238 [PMID: 26235846 DOI: 10.1002/ajmg.c.31444]
- 7 **Borrell A, Grande M, Pauta M, Rodríguez-Revenga L, Figueras F.** Chromosomal Microarray Analysis in Fetuses with Growth Restriction and Normal Karyotype: A Systematic Review and Meta-Analysis. *Fetal Diagn Ther* 2018; **44**: 1-9 [PMID: 28889126 DOI: 10.1159/000479506]
- 8 **Wu Q, Niebuhr E, Yang H, Hansen L.** Determination of the 'critical region' for cat-like cry of Cri-du-chat syndrome and analysis of candidate genes by quantitative PCR. *Eur J Hum Genet* 2005; **13**: 475-485 [PMID: 15657623 DOI: 10.1038/sj.ejhg.5201345]
- 9 **Honjo RS, Mello CB, Pimenta LSE, Nunes-Vaca EC, Benedetto LM, Khoury RBF, Befi-Lopes DM, Kim CA.** Cri du Chat syndrome: Characteristics of 73 Brazilian patients. *J Intellect Disabil Res* 2018; **62**: 467-473 [PMID: 29460462 DOI: 10.1111/jir.12476]
- 10 **Lin S, Rawlins L, Turner C, Doyle E, Sleep T.** Novel ocular findings with 5p deletion and partial trisomy of distal 4q. *Can J Ophthalmol* 2018; **53**: e89-e90 [PMID: 29784183 DOI: 10.1016/j.jcjo.2017.09.010]
- 11 **Hofmeister W, Nilsson D, Topa A, Anderlid BM, Darki F, Matsson H, Tapia Páez I, Klingberg T, Samuelsson L, Wirta V, Vezzi F, Kere J, Nordenskjöld M, Syk Lundberg E, Lindstrand A.** CTNND2-a candidate gene for reading problems and mild intellectual disability. *J Med Genet* 2015; **52**: 111-122 [PMID: 25473103 DOI: 10.1136/jmedgenet-2014-102757]
- 12 **Lin S, Nascimento EM, Gajera CR, Chen L, Neuhöfer P, Garbuzov A, Wang S, Artandi SE.** Distributed hepatocytes expressing telomerase repopulate the liver in homeostasis and injury. *Nature* 2018; **556**: 244-248 [PMID: 29618815 DOI: 10.1038/s41586-018-0004-7]
- 13 **Weiss LA, Arking DE; Gene Discovery Project of Johns Hopkins & the Autism Consortium, Daly MJ, Chakravarti A.** A genome-wide linkage and association scan reveals novel loci for autism. *Nature* 2009; **461**: 802-808 [PMID: 19812673 DOI: 10.1038/nature08490]
- 14 **Park SE, Kim JM, Seok OH, Cho H, Wadas B, Kim SY, Varshavsky A, Hwang CS.** Control of mammalian G protein signaling by N-terminal acetylation and the N-end rule pathway. *Science* 2015; **347**: 1249-1252 [PMID: 25766235 DOI: 10.1126/science.aaa3844]
- 15 **Matter C, Pribadi M, Liu X, Trachtenberg JT.** Delta-catenin is required for the maintenance of neural structure and function in mature cortex in vivo. *Neuron* 2009; **64**: 320-327 [PMID: 19914181 DOI: 10.1016/j.neuron.2009.09.026]



Published by **Baishideng Publishing Group Inc**
7041 Koll Center Parkway, Suite 160, Pleasanton, CA 94566, USA
Telephone: +1-925-3991568
E-mail: bpgoffice@wjgnet.com
Help Desk: <https://www.f6publishing.com/helpdesk>
<https://www.wjgnet.com>

