

Management of the giant sacral decubitus ulcer

Uswa A Iqbal , Aurelie Tran, Mary R Shen, Gary A VercruyseAcute Care Surgery, University
of Michigan, Ann Arbor, MI, USACorrespondence to
Uswa A Iqbal; uiqbal@med.
umich.edu

THE CASE

We accepted a transfer of a paraplegic female with spina bifida aged 34 years who presented to an outside hospital with left-sided sacropelvic and femoral osteomyelitis resulting from very large pressure ulcers ([figure 1](#)). Following initial debridement of the ulcers, she became acutely ill. Plastic surgery, orthopedics, and acute care surgery all recommended a palliative care consult. Her parents came to us for a second opinion. On arrival, we found the patient to be septic, obtunded, malnourished, and in renal failure. For acute management, she was intubated, resuscitated, and initiated on broad-spectrum antibiotics. She was then taken to the operating room (OR) where her wound was thoroughly explored and debrided, and antibiotics were tailored to her cultures. She responded well to initial management, regained renal function, and was successfully weaned off the ventilator. As she was lucid, she was included in a conversation about possible wound management options.

WHAT WOULD YOU DO?

- A. Palliative care consult
- B. Negative pressure wound vacuum-assisted closure



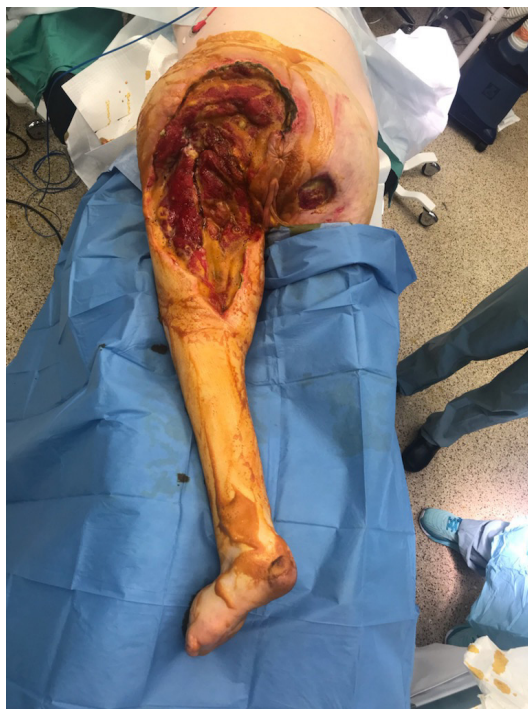

Figure 1 Extent of the decubitus ulcer is shown. Posterior pelvis and femur are exposed in the base of the wound. The small contralateral decubitus ulcer was treated successfully with local wound care.



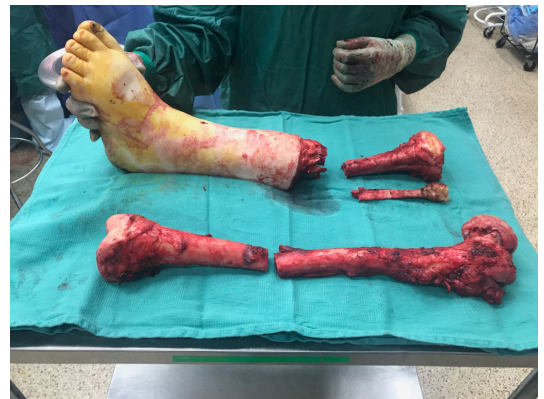

Figure 2 Mid-shank guillotine amputation followed by removal of the remaining tibia and fibula and disarticulation of the femur.

- C. Gluteal artery-based myocutaneous flap
- D. Fillet of leg flap
- E. Hemicorporectomy

WHAT WE DID AND WHY

Once she was stabilized from an infectious perspective, which included an end sigmoid colostomy to optimize wound care, we established nasoduodenal nutrition with the goal of giving her 2 g/kg of protein per day. We then had a long discussion with the patient, her family, and the plastic surgery team before concluding that if we did not achieve coverage of her wound and give her a durable, well-vascularized weight-bearing surface, any attempt at closure would ultimately fail. In this context,

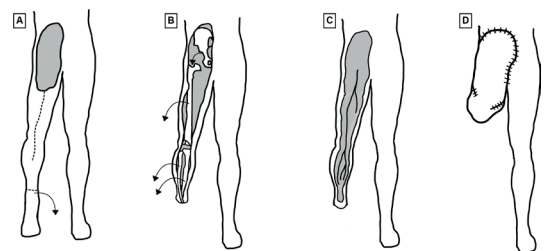

Figure 3 A step-by-step drawing of the surgical process. (A) Incision from the gluteal cleft to popliteal fossa and guillotine distal shank amputation. (B) Sever all knee ligaments. Remove the tibia and fibula. Remove femur after distal mobilization and disarticulate hip posteriorly through the decubitus ulcer. (C) Define vascular anatomy to avoid injury. (D) The folded newly created final flap. Created by approximating the skin of the most distal portion of the flap (the mid-shank) to the superior most aspect of the sacral decubitus ulcer and suturing laterally and medially flap to pelvis, then flap to flap to close the wound.

© Author(s) (or their employer(s)) 2022. Re-use permitted under CC BY-NC. No commercial re-use. See rights and permissions. Published by BMJ.

To cite: Iqbal UA, Tran A, Shen MR, et al. *Trauma Surg Acute Care Open* 2022;7:e001019.

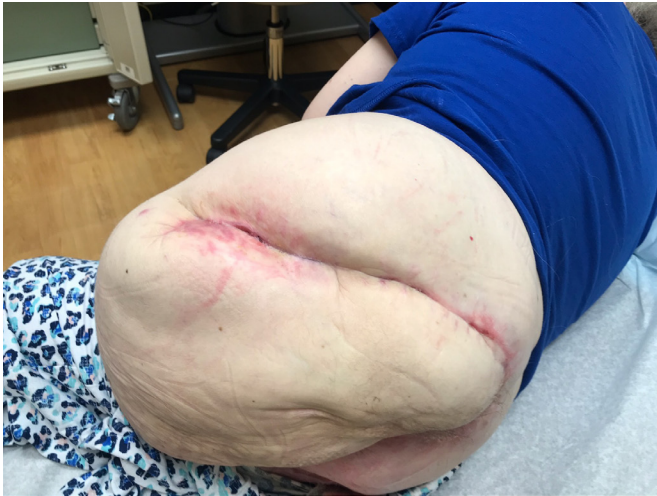

Figure 4 The mature flap several months postoperatively.

particularly given the fact that she did not use her legs, we agreed that the least complex operation with the greatest chance of long-term success was a fillet of leg flap.

We proceeded to the OR the next day with our plastic surgery colleagues on standby in case we were unsuccessful, and she required another solution. As her ulcer was quite large, it afforded easy access to her pelvis and femur. To create our flap, we made an incision from the gluteal cleft to popliteal fossa, dissected out and preserved the popliteal complex, and performed a mid-shank guillotine amputation. Next, we severed all knee ligaments, removed the tibia and fibula from the shank, disarticulated the left femur from the pelvis, and deboned the femur from the thigh (figure 2). This process resulted in the appropriately named ‘fillet of leg’ flap. The flap was folded, approximating the skin of the most distal portion of the flap (the mid-shank) to the superior most aspect of the sacral decubitus ulcer. We sutured laterally and medially flap to pelvis, then flap

to flap to close the wound. Figure 3 shows a step-by-step line drawing of this process.

The patient recovered in the hospital for 2 weeks, followed by 4 weeks in subacute rehabilitation. She made a full recovery with her mature flap shown in figure 4. She has not had recurrence of any ulcers and has resumed working from home.

From the surgeon’s perspective, the fillet of leg flap offers ample bulk unlike a myocutaneous or perforator-based flap, does not require a vascular anastomosis, provides versatility in coverage and surface area of wound type, and does not require ligation of the aorta, vena cava, or thecal sac as in a hemicolectomy. This flap also reduces donor site morbidity by repurposing lower extremity tissue that is available and not otherwise used and can result in improved functional outcomes allowing resumption of activities of daily living and wheelchair use.

Ultimately, the fillet of leg flap is a good flap for a bad problem.

Twitter Uswa A Iqbal @_Uswalqbal, Aurelie Tran @AurelieTMed and Mary R Shen @Mary_Shen

Contributors GAV is the attending surgeon who cared for the patient and contributed to the conception, design, and critical revision of the manuscript. UAI drafted the initial body of the manuscript and created additional figures. AT and MRS contributed to the content of the manuscript and provided critical revisions. All authors have seen and approved the final manuscript as submitted.

Funding The authors have not declared a specific grant for this research from any funding agency in the public, commercial or not-for-profit sectors.

Competing interests None declared.

Patient consent for publication Not applicable.

Ethics approval Not applicable.

Provenance and peer review Not commissioned; internally peer reviewed.

Open access This is an open access article distributed in accordance with the Creative Commons Attribution Non Commercial (CC BY-NC 4.0) license, which permits others to distribute, remix, adapt, build upon this work non-commercially, and license their derivative works on different terms, provided the original work is properly cited, appropriate credit is given, any changes made indicated, and the use is non-commercial. See: <http://creativecommons.org/licenses/by-nc/4.0/>.

ORCID iD

Uswa A Iqbal <http://orcid.org/0000-0001-7852-8102>