









# ESGO/ESHRE/ESGE Guidelines for the fertility-sparing treatment of patients with endometrial carcinoma<sup>†,‡</sup>

Alexandros Rodolakis <sup>1\*</sup>, Giovanni Scambia <sup>2</sup>,  
François Planchamp <sup>3</sup>, Maribel Acien <sup>4</sup>, Attilio Di Spiezio Sardo<sup>5</sup>,  
Martin Farrugia<sup>6</sup>, Michael Grynberg<sup>7,8,9</sup>, Maja Pakiz <sup>10</sup>,  
Kitty Pavlakis<sup>11,12</sup>, Nathalie Vermeulen <sup>13</sup>, Gianfranco Zannoni <sup>14</sup>,  
Ignacio Zapardiel <sup>15</sup>, and Kirsten Louise Tryde Macklon<sup>16</sup>

<sup>1</sup>Unit of Gynaecologic Oncology, Alexandra Hospital, National and Kapodistrian University of Athens School of Health Sciences, Athens, Greece <sup>2</sup>Fondazione Policlinico Universitario A. Gemelli IRCCS—Università Cattolica del Sacro Cuore, Roma, Italy <sup>3</sup>Clinical Research Unit, Institut Bergonie, Bordeaux, France <sup>4</sup>Obstetrics and Gynecology Department, San Juan University Hospital, Miguel Hernández University, Alicante, Spain <sup>5</sup>Gynecology and Obstetrics Unit, Department of Public Health, School of Medicine, University of Naples Federico II, Napoli, Campania, Italy <sup>6</sup>Spencer Private Hospitals, East Kent, UK <sup>7</sup>AP-HP, Department of Reproductive Medicine & Fertility Preservation, Hôpital Antoine-Béclère, Clamart, France <sup>8</sup>AP-HP, Department of Reproductive Medicine & Fertility Preservation, Hôpital Jean Verdier, Bondy, France <sup>9</sup>University Paris-Saclay, Saint-Aubin, France <sup>10</sup>Department for Gynecologic and Breast Oncology, University Medical Centre, Maribor, Slovenia <sup>11</sup>1st Pathology Department, Alexandra Hospital, National and Kapodistrian University of Athens School of Health Sciences, Athens, Greece <sup>12</sup>Pathology Department, "IASO" Women's Hospital, Athens, Greece <sup>13</sup>European Society of Human Reproduction and Embryology, Strombeek-Bever, Belgium <sup>14</sup>Department of Pathology, Dipartimento Scienze della Salute della Donna e del Bambino e di Sanità Pubblica, Fondazione Policlinico Universitario Agostino Gemelli IRCCS, Rome, Italy <sup>15</sup>Department of Gynecologic Oncology, La Paz University Hospital, Madrid, Spain <sup>16</sup>Fertility Department, Copenhagen University Hospital, Copenhagen, Denmark

\*Correspondence address. Unit of Gynaecologic Oncology, Alexandra Hospital, National and Kapodistrian University of Athens School of Health Sciences, Athens 115 28, Greece. E-mail: a.rodolaki@gmail.com  <https://orcid.org/0000-0001-9283-4480>

Submitted on November 18, 2022; ; editorial decision on November 24, 2022

**STUDY QUESTION:** How should fertility-sparing treatment of patients with endometrial carcinoma be performed?

**SUMMARY ANSWER:** Forty-eight recommendations were formulated on fertility-sparing treatment of patients with endometrial carcinoma.

**WHAT IS KNOWN ALREADY:** The standard surgical treatment of endometrial carcinoma consisting of total hysterectomy with bilateral salpingo-oophorectomy drastically affects the quality of life of patients and creates a challenge for clinicians. Recent evidence-based guidelines of the European Society of Gynaecological Oncology (ESGO), the European Society for Radiotherapy & Oncology (ESTRO) and the European Society of Pathology (ESP) provide comprehensive guidelines on all relevant issues of diagnosis and treatment in endometrial carcinoma in a multidisciplinary setting. While addressing also work-up for fertility preservation treatments and the management and follow-up for fertility preservation, it was considered relevant to further extend the guidance on fertility-sparing treatment.

**STUDY DESIGN, SIZE, DURATION:** A collaboration was set up between the ESGO, the European Society of Human Reproduction and Embryology (ESHRE) and the European Society for Gynaecological Endoscopy (ESGE), aiming to develop clinically relevant and evidence-based guidelines focusing on key aspects of fertility-sparing treatment in order to improve the quality of care for women with endometrial carcinoma across Europe and worldwide.

**PARTICIPANTS/MATERIALS, SETTING, METHODS:** ESGO/ESHRE/ESGE nominated an international multidisciplinary development group consisting of practising clinicians and researchers who have demonstrated leadership and expertise in the care and research of endometrial carcinoma (11 experts across Europe). To ensure that the guidelines are evidence-based, the literature published since 2016, identified from a systematic search was reviewed and critically appraised. In the absence of any clear scientific evidence, judgement was based on the professional experience and consensus of the development group. The guidelines are thus based on the best available

<sup>†</sup>ESHRE pages content is not externally peer reviewed. The manuscript has been approved by the Executive Committees/Boards of ESGO, ESHRE and ESGE.

<sup>‡</sup>These guidelines were developed by ESGO, ESHRE and ESGE and are published in the *International Journal of Gynecological Cancer*, *Human Reproduction Open* and *Facts, Views, & Vision in ObGyn*. Initiated through ESGO, the decision to develop multidisciplinary guidelines has been made jointly by the ESGO, ESHRE and ESGE. The ESGO has provided administrative support. The ESGO, ESHRE and ESGE are non-profit knowledgeable societies.

© The Author(s) 2023. Published by Oxford University Press on behalf of European Society of Human Reproduction and Embryology.

This is an Open Access article distributed under the terms of the Creative Commons Attribution License (<https://creativecommons.org/licenses/by/4.0/>), which permits unrestricted reuse, distribution, and reproduction in any medium, provided the original work is properly cited.

evidence and expert agreement. Prior to publication, the guidelines were reviewed by 95 independent international practitioners in cancer care delivery and patient representatives.

**MAIN RESULTS AND THE ROLE OF CHANCE:** The multidisciplinary development group formulated 48 recommendations in four sections; patient selection, tumour clinicopathological characteristics, treatment and special issues.

**LIMITATIONS, REASONS FOR CAUTION:** Of the 48 recommendations, none could be based on level I evidence and only 16 could be based on level II evidence, implicating that 66% of the recommendations are supported only by observational data, professional experience and consensus of the development group.

**WIDER IMPLICATIONS OF THE FINDINGS:** These recommendations provide guidance to professionals caring for women with endometrial carcinoma, including but not limited to professionals in the field of gynaecological oncology, onco-fertility, reproductive surgery, endoscopy, conservative surgery and histopathology, and will help towards a holistic and multidisciplinary approach for this challenging clinical scenario.

**STUDY FUNDING/COMPETING INTEREST(S):** All costs relating to the development process were covered from ESGO, ESHRE and ESGE funds. There was no external funding of the development process or manuscript production. G.S. has reported grants from MSD Italia S.r.l., advisory boards for Storz, Bayer, Astrazeneca, Metronic, TESARO Bio Italy S.r.l and Johnson & Johnson, and honoraria for lectures from Clovis Oncology Italy S.r.l. M.G. has reported advisory boards for Gedeon Richter and Merck. The other authors have reported no conflicts of interest.

**DISCLAIMER:** *This document represents the views of ESHRE, ESGO and ESGE which are the result of consensus between the relevant stakeholders and where relevant based on the scientific evidence available at the time of preparation.*

*The recommendations should be used for informational and educational purposes. They should not be interpreted as setting a standard of care, or be deemed inclusive of all proper methods of care nor exclusive of other methods of care reasonably directed to obtaining the same results. They do not replace the need for application of clinical judgement to each individual presentation, nor variations based on locality and facility type.*

**Key words:** uterine cancer / guideline / fertility preservation / endometrial carcinoma / oncofertility

## WHAT DOES THIS MEAN FOR PATIENTS?

Even if not very common, endometrial carcinoma is diagnosed in pre-menopausal women. The standard treatment for endometrial carcinoma is removal of the uterus and ovaries (total hysterectomy with bilateral salpingo-oophorectomy). While effectively increasing the chances of surviving the disease, this treatment is devastating for young women, who would no longer be able to carry a pregnancy. This article provides clinical guidance to oncologists and fertility specialists on fertility-sparing treatments in endometrial carcinoma, being medical treatments that can pause further progression of the cancer and allow patients to achieve a pregnancy before the removal of the uterus and ovaries. The guidance includes recommendations for the most effective treatments, and also on how to select patients that could benefit from this approach. Upfront, the guidance recommends that patients with endometrial carcinoma undergoing fertility-sparing treatments are supported by a multidisciplinary team, including at least an oncologist and fertility specialist.

## Introduction

Endometrial carcinoma is the sixth most commonly diagnosed cancer in women worldwide, with increasing incidence in post-menopausal women (Sung et al., 2021). The estimated number of new cases of endometrial carcinoma in Europe in 2020 was 130 051 with 29 963 deaths, and the incidence has been rising with ageing and increased obesity of the population (World Health Organization, 2020). Although not that common in pre-menopausal women, endometrial carcinoma and its standard treatment of total hysterectomy with bilateral salpingo-oophorectomy drastically affects the quality of life of patients and creates a challenge for clinicians. Recent evidence-based guidelines of the European Society of Gynecological Oncology (ESGO), the European Society for Radiotherapy and Oncology (ESTRO) and the European Society of Pathology (ESP) provide comprehensive guidelines on all relevant issues of diagnosis and treatment in endometrial carcinoma in a multidisciplinary setting (Concin et al.,

2021a,b,c). While addressing also work-up for fertility preservation treatments and the management and follow-up for fertility preservation, it was considered relevant to further extend the guidance on fertility-sparing treatment for endometrial carcinoma.

A collaboration was set up between the ESGO, the European Society of Human Reproduction and Embryology (ESHRE) and the European Society for Gynecological Endoscopy (ESGE), aiming to develop clinically relevant and evidence-based guidelines focusing on key aspects of fertility-sparing treatment (patient selection, tumour clinicopathological characteristics, medical treatment and special issues). These guidelines are intended for use by all health professionals who are involved in the fertility-sparing treatment of patients with endometrial carcinoma, across all allied disciplines. Even though our aim is to present the highest standard of evidence in an optimal fertility-sparing treatment, ESGO, ESHRE and ESGE acknowledge that there will be broad variability in practices between the various centres worldwide and also significant differences in infrastructure, access to medical and

surgical technology, and training, medicolegal, financial and cultural aspects that will affect the implementation of any treatment guidelines.

## Responsibilities

These guidelines are a statement of evidence and consensus of the multidisciplinary development group based on their views and perspectives of currently accepted approaches for the fertility-sparing treatment of patients with endometrial carcinoma. Any clinician applying or consulting these guidelines is expected to use independent medical judgement in the context of individual clinical circumstances to determine any patient's care or treatment. These guidelines make no warranties of any kind regarding their content, use or application and the authors disclaim any responsibility for their application or use in any way.

## Materials and methods

The guidelines were developed using a five-step process as defined by the ESGO Guideline Committee standard operative procedures manual (Fig. 1). The strengths of the process include creation of a multidisciplinary international development group, use of scientific evidence and international expert consensus to support the guidelines, and an international external review process (physicians and patients). This development process involved three meetings of the international development group, chaired by Professor Alexandros Rodolakis (National and Kapodistrian University of Athens, Greece, for ESGO), Dr Kirsten Louise Tryde Macklon (University Hospital of Copenhagen, Denmark, for ESHRE) and Professor Giovanni Scambia (Fondazione Policlinico Universitario A Gemelli IRCCS, Rome, Italy, for ESGE).

ESGO/ESHRE/ESGE nominated practising clinicians involved in the management of patients with endometrial carcinoma and who have demonstrated leadership through their expertise in clinical care and research, national and international engagement, and profile as well as dedication to the topics addressed to serve on the expert panel. The objective was to assemble a multidisciplinary development group. It was therefore essential for the validity and acceptability of the guidelines to include professionals from all relevant disciplines—that is, gynaecological oncology, onco-fertility, reproductive surgery, endoscopy, conservative surgery and histopathology. To ensure that the statements were evidence-based, the current literature was reviewed

and critically appraised. A systematic, unbiased literature review of relevant studies published between September 2016 and September 2021 was carried out using the Medline database (see [Supplementary Data 1](#)). The bibliography was also supplemented by additional older relevant references (if any). The literature search was limited to publications in English. Priority was given to high-quality systematic reviews, meta-analyses, and randomized controlled trials, but studies of lower levels of evidence were also evaluated. The search strategy excluded editorials, letters and *in vitro* studies. The reference list of each identified article was reviewed for other potentially relevant articles. Based on the collected evidence and clinical expertise, the development group drafted guidelines for all the topics. These guidelines were discussed and retained if they were supported by sufficiently high-level scientific evidence and/or when a large consensus among experts was obtained. An adapted version of the Infectious Diseases Society of America–United States Public Health Service Grading System was used to define the level of evidence and grade of recommendation for each of the recommendations (Dykewicz, 2001) (Fig. 2). In the absence of any clear scientific evidence, judgement was based on the professional experience and consensus of the development group.

ESGO/ESHRE/ESGE established a large multidisciplinary panel of practising clinicians who provide care to patients with endometrial carcinoma to act as independent expert reviewers for the guidelines developed. These reviewers were selected according to their expertise and active involvement in clinical practice or research, while geographical balance ensured a global perspective. Patients with endometrial carcinoma were also included. The independent reviewers were asked to evaluate each recommendation according to its relevance and feasibility in clinical practice (only physicians), so that comprehensive quantitative and qualitative evaluations of the guidelines were completed. Patients were asked to evaluate qualitatively each recommendation (according to their experience, personal perceptions, etc). Evaluations of the external reviewers (n = 95) were pooled and discussed by the international development group before finalizing the guidelines. The list of the 95 external reviewers is available in [Supplementary Data 2](#).

## Results and discussion

### Patient selection

Fertility-sparing treatment in endometrial carcinoma is an option for a subgroup of women who are selected based on thorough evaluation of reproductive potential. Fertility-sparing treatments should be exclusively applied in women with early-stage, non-metastatic disease. Implicit patient evaluation should take into consideration the reproductive potential and also risk factors that affect the potential for the patient to carry a pregnancy successfully, including the status of the uterus.

To date, no literature exists on the reproductive potential specifically for women with endometrial carcinoma, although it must be assumed that the same markers of fertility apply to this group of patients as to any woman of fertile age. Markers of ovarian reserve, such as anti-Müllerian hormone, antral follicle count and Day 2–5 FSH levels as well as age and BMI of the patients can possibly all be used to estimate the ovarian function and the capacity of ovaries to produce mature oocytes after controlled ovarian stimulation. Patients with a diminished



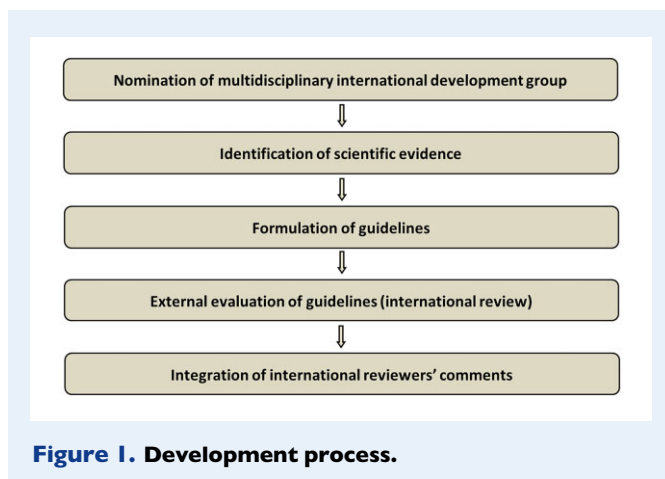

### LEVELS OF EVIDENCE

<b>I</b>	Evidence from at least one large randomised, controlled trial of good methodological quality (low potential for bias) or meta-analyses of well-conducted, randomised trials without heterogeneity
<b>II</b>	Small, randomised trials or large randomised trials with a suspicion of bias (lower methodological quality) or meta-analyses of such trials or of trials with demonstrated heterogeneity
<b>III</b>	Prospective cohort studies
<b>IV</b>	Retrospective cohort studies or case-control studies
<b>V</b>	Studies without control group, case reports, experts' opinions

### GRADES OF RECOMMENDATIONS

<b>A</b>	Strong evidence for efficacy with a substantial clinical benefit, strongly recommended
<b>B</b>	Strong or moderate evidence for efficacy but with a limited clinical benefit, generally recommended
<b>C</b>	Insufficient evidence for efficacy or benefit does not outweigh the risk or the disadvantages (adverse events, costs, ...), optional
<b>D</b>	Moderate evidence against efficacy or for adverse outcome, generally not recommended
<b>E</b>	Strong evidence against efficacy or for adverse outcome, never recommended

**Figure 2. Levels of evidence and grades of recommendations.**

ovarian reserve might still benefit from fertility-sparing surgery, attempting a pregnancy with heterologous oocytes.

As with any woman seeking to become pregnant, age is a prognostic factor for success also in women with endometrial carcinoma. In a recent meta-analysis, it was found that the highest chance of achieving a live birth for women with endometrial carcinoma was in those younger than 35 years (live birth rate 30.7%). In studies including women up to age 40 years, a live birth rate of 23.0% was reported (Herrera Cappelletti et al., 2022).

Several lines of evidence indicate a strong relationship between weight and endometrial carcinoma. Indeed, maintaining a healthy weight or BMI, as well as weight loss through bariatric surgery or lifestyle changes in obese women, reduced the risk of endometrial carcinoma (Sundar et al., 2017). Being overweight or obese is considered to have a negative effect on fertility, conception, time to pregnancy and pregnancy outcomes (Ribeiro et al., 2022). In overweight and obese women who have received endometrial carcinoma fertility-sparing therapy, weight loss could positively affect pregnancy rate and improve live birth rate (Gonthier et al., 2014; Chen et al., 2016; Obermair et al., 2020). A recent study showed that  $\geq 5\%$  weight loss increased pregnancy and live birth rates significantly in overweight and obese women (Zhang et al., 2021). Studies have demonstrated the positive effects of bariatric surgery for positive response rates to intra-uterine progestin, a reduction in systemic inflammation and recruitment of immune cell types protective to the endometrium and a reduction in circulating biomarkers of insulin resistance (HbA1c and HOMA-IR (homeostasis model assessment of insulin resistance)) and inflammation (hsCRP (high-sensitivity C-reactive protein) and IL-6 (interleukin 6)) (MacKintosh et al., 2019; Barr et al., 2021; Naqvi et al., 2022).

Polycystic ovary syndrome is an endocrine system disorder among women of reproductive age represented by polycystic ovarian morphology with abnormal uterine bleeding. It is known as one of the

causes of endometrial carcinoma, owing to prolonged exposure to oestrogen as well as persistent progesterone deficiency (Hardiman et al., 2003; Shao et al., 2014). Polycystic ovary syndrome is frequently found among patients with endometrial carcinoma who are under 35 years of age. These patients are more often obese, insulin-resistant or diagnosed with more advanced disease (Okamura et al., 2017). Insulin resistance, a condition with hyperinsulinaemia and hyperglycaemia due to the inability of muscle, liver and fat cells to take up and store glucose sufficiently, is often seen in obese patients and can in the worst cases lead to type 2 diabetes. Women with polycystic ovary syndrome and endometrial carcinoma have been found to more often fail to respond to medroxyprogesterone acetate therapy (Okamura et al., 2017). Associated abnormalities, such as obesity, nulliparity, infertility and diabetes, can all independently act as risk factors for endometrial carcinoma. Obesity and polycystic ovary syndrome additively contribute to the evolution of metabolic syndrome. Polycystic ovarian morphology (not necessarily polycystic ovary syndrome) may be a prognostic factor in patients with endometrial carcinoma who achieved complete remission after fertility-sparing therapy with progestin, independently of BMI (Fukui et al., 2017). Because of the risks associated with metabolic syndrome, it is important that women with polycystic ovary syndrome are aware of the positive effects of lifestyle changes and medical treatment to reduce their risk of cardiovascular disease and type 2 diabetes.

Lynch syndrome is associated with the development of endometrial carcinoma, often with an earlier age at onset, together with a detectable and treatable pre-malignant or early malignant stage (Dominguez-Valentin et al., 2020). With regards to fertility-sparing treatment, there is no consensus as to whether patients with endometrial carcinoma and Lynch syndrome could be considered as appropriate candidates, since there is no evidence on the safety of the conservative approach in this population (La Russa et al., 2018). Recently, a systematic review

evaluating the potential prognostic factors of patients with early-stage endometrial carcinoma and complex atypical endometrial hyperplasia who received fertility-sparing treatment was published, but among the 1099 patients only 9 (0.8%) had a family history of Lynch syndrome (Li *et al.*, 2019). Outcomes of women treated with this conservative approach are good, even if fatalities following this treatment have been described (Ferrandina *et al.*, 2005; Kothari *et al.*, 2008).

Considering the specificities of Lynch syndrome and its association with other malignancies, some points should be taken into account on decision-making, in particular:

- (1) Younger age of endometrial carcinoma diagnosis and probably higher risk of disease progression.
- (2) Risk of synchronous ovarian cancer, which represents the third most common cancer in women with this syndrome (Nakamura *et al.*, 2014).
- (3) Different molecular mechanisms cause the disease, and it is not clear if hormonal therapy can be effective. Indeed, in this syndrome, lesions are caused by genetic mutations, and the molecular mechanisms involved in the disease appear different from those of sporadic cancers (Corrado *et al.*, 2021). However, patients with Lynch syndrome may at the same time also have a hyper-oestrogenic state, which could be the cause of the endometrial carcinoma and that could potentially be treated with progestins.
- (4) Resistances to conservative treatment and recurrences are more common in mismatch repair-deficient patients (Zakhour *et al.*, 2017; Chung *et al.*, 2021; Raffone *et al.*, 2021). In this case, hysteroscopic resection has been described as an option for improving outcome (Chung *et al.*, 2021).

No data about the difference in management of endometrial carcinoma and complex endometrial hyperplasia are available—in particular, in the Lynch syndrome population.

## Recommendations

### General recommendations

- Patients with a pregnancy wish should be referred to specialized care, especially those with genetic syndrome (Level of evidence V, Grade A).
- Joint care and counselling with a multidisciplinary team of at least gynaecologic oncologists, fertility specialists, pathologists and radiologists should be proposed to all patients with a pregnancy wish (Level of evidence V, Grade A).

### Reproductive potential

- No recommendations can be given based on the literature. However, evaluation of the reproductive potential and consultation with fertility specialists should be performed prior to fertility-sparing treatment (Level of evidence V, Grade B).

### Age-specific age limits

- Women should be counselled about their reduced chances of achieving a live birth with their own gametes with increased age (Level of evidence II, Grade A).

### Health status, obesity

- Following fertility-sparing therapy for endometrial carcinoma, weight loss in overweight and obese women or maintaining a healthy BMI is important for improving the chances of pregnancy (natural or after ARTs) and live birth. Therefore, weight loss in overweight and obese women or maintaining a healthy BMI after fertility-sparing treatment is strongly suggested as soon as possible (Level of evidence II, Grade A).

### Lynch syndrome

- The presence of any concurrent/metachronous cancer should be determined (Level of evidence II, Grade A).
- Patients should be informed about the higher risk of persistence/recurrence as compared with other patients (Level of evidence II, Grade A).
- Fertility-sparing treatment in women with Lynch syndrome should be discussed on a case-by-case basis (Level of evidence II, Grade A).

## Tumour clinicopathological characteristics

Pathological diagnosis of endometrial hyperplasia and endometrial carcinoma is of critical importance for optimal risk stratification and treatment decisions; therefore, diagnostic errors may strongly influence patient outcome. It was shown that using a World Health Organization (WHO) two-tier classification with two diagnostic categories, hyperplasia without atypia and endometrial hyperplasia/endometrioid intra-epithelial neoplasia, improved reproducibility (Kendall *et al.*, 1998; Bergeron *et al.*, 1999; Trimble *et al.*, 2006; Ordi *et al.*, 2014). The distinction between atypical endometrial hyperplasia and well-differentiated endometrial carcinoma showed poor intra-observer and inter-observer agreement (Grevenkamp *et al.*, 2017). Moreover, poor inter-observer agreement exists when evaluating the grade of endometrial carcinomas specifically in curettage material (Lax *et al.*, 2000; Scholten *et al.*, 2004). Three additional retrospective single-institutional studies demonstrated a poor correlation between pre-operative endometrial sampling and final diagnosis (Garcia *et al.*, 2017; Lago *et al.*, 2018; Piotto *et al.*, 2020). Although the International Society of Gynaecological Pathologists recommends the use of a binary grading system by combining Grades 1 and 2 into a single low-grade category which reduces the degree of disagreement, for patients desiring a fertility-sparing treatment approach, it will continue to be necessary to distinguish Grades 1 and 2 (Soslow *et al.*, 2019).

Endometrial sampling has suboptimal accuracy in predicting the tumour grade compared with the final surgical specimen, especially in early-stage endometrial carcinoma in low/intermediate grade tumours (G1–G2). Therefore, as suggested in a multicentre prospective study on fertility-preserving surgery in endometrial carcinoma, a second opinion from an expert pathologist is important to minimize risk associated with preserving the uterus (Ushijima *et al.*, 2007).

Recent publications advocate the use of the immunohistochemical evaluation of several biomarkers such as PTEN, PAX2, ARID1A or  $\beta$ -catenin in order to detect endometrial hyperplasia/endometrioid intra-epithelial neoplasia, increasing thereafter inter-observer agreement. Yet, the use of the above markers for diagnostic purposes is still



debated (Mutter *et al.*, 2014; Ayhan *et al.*, 2015; Sanderson *et al.*, 2017; Yen *et al.*, 2018).

The differentiation of endometrial carcinoma is the most important predictor of stage and response to treatment with progestins. Women with Grade 1 Stage IA endometrioid endometrial carcinoma (without myometrial invasion) seem to have a greater chance of responding to treatment with progestins, whereas the likelihood of presenting with advanced disease in the future is really low. In the available literature, there are few reported cases of conservative treatment of Grade 2 Stage IA endometrial carcinoma. In a multicentre worldwide project endorsed by the Gynaecologic Cancer Intergroup, among 23 patients with Grade 2 Stage IA endometrioid endometrial carcinoma treated by hysteroscopic resection plus progestin, 17 patients showed complete response. The recurrence rate was 41.1% (Falcone *et al.*, 2020). Five young women with Grade 2 Stage IA endometrial adenocarcinoma who wished to preserve fertility treated with combined oral medroxyprogesterone acetate/levonorgestrel-intra-uterine device showed a complete response in three of the five cases, with partial response in the other two patients (Hwang *et al.*, 2017). Among four patients with Grade 2 Stage IA endometrial carcinoma treated with oral megestrol acetate (160 mg per day), with metformin (500 mg, three times a day) in cases of metabolic syndrome, 75% (3/4) of the patients had a complete response; one of whom relapsed and achieved again complete response and a fourth patient who had myometrial invasion during fertility-sparing treatment (Shan *et al.*, 2021). Of eight patients with Grade 2 presumed Stage IA endometrioid adenocarcinoma who underwent fertility-sparing treatment, complete response was found in seven of the eight cases, with three developing a recurrence and were treated with second-line fertility-sparing therapy (Yu *et al.*, 2020).

The cornerstone investigation for the diagnosis of endometrial carcinoma is an endometrial biopsy. Several methods to obtain endometrial tissue samples are in use, such as curettage techniques using a Pipelle, Novak, Vabra or dilation and curettage using metal sharp curettes as well as hysteroscopic guided endometrial biopsy (Narice *et al.*, 2018; Di Spiezio Sardo *et al.*, 2020). Dilation and curettage has long been considered the standard method to obtain a histological diagnosis and despite its many deficiencies is still preferred by many authors (Rodolakis *et al.*, 2015). Falcone *et al.* showed that, compared with Pipelle biopsy, dilation and curettage is associated with the lowest rate (<10%) of histological under-grading and correlates better with the histological result of the final specimen (Auclair *et al.*, 2019; Falcone *et al.*, 2017). Several other studies dispute this and argue that a blind approach will sample <50% of the endometrial cavity. Consequently, nearly 10% of endometrial lesions could be missed—in particular, focal abnormalities, with a high percentage of false-negative results (Bettocchi *et al.*, 2001; Goldstein, 2010). It is suggested that blind techniques should no longer be offered to obtain endometrial histology and a visually oriented hysteroscopic approach to diagnose endometrial carcinomas should be favoured (Ramshaw and Narayansingh, 2019).

Over the past 25 years, hysteroscopy and directed endometrial biopsy has been recognized as the gold standard in diagnosing endometrial malignancy. The endometrial biopsy with 'grasp' technique has replaced the traditional hysteroscopic 'punch' biopsy, as it allows removal of larger portion of endometrial tissue. This technique achieves a high concordance of histologic type and tumour grade, especially in

the presence of an endometrioid-type tumour (Auclair *et al.*, 2019) (Fig. 3). Once the area to biopsy has been identified, the alligator forceps is positioned with the jaws opened at the level of the endometrium to be sampled (Fig. 3A). Next, the jaws are dragged across the tissue for about 0.5–1 cm (Fig. 3B). At this point, the jaws are closed, grasping the piece of tissue to be examined (Fig. 3C and D), which is then retrieved—together with the hysteroscope—from the uterine cavity, without retracting the tip of the forceps into the operating channel of the hysteroscope (Fig. 3E and F).

Where the area to be biopsied is noted to be hypotrophic/atrophic, a different technique is more appropriate. Using a bipolar electrode or 5-Fr scissors, precise cuts can be made to collect adequate tissue samples, which are then removed with the grasping forceps. Another option can be the use of an intra-uterine tissue removal device, which allows collection of a larger amount of tissue, or of a 15-Fr bipolar office resectoscope, with a cutting loop, which allows tissue to be collected also from the subendometrial layer, when needed.

A meta-analysis of 65 studies on the accuracy of hysteroscopy in the diagnosis of endometrial carcinoma including 26 346 women (29% post-menopausal), assessed the diagnostic accuracy of hysteroscopy for the detection of endometrial carcinoma and hyperplasia (Clark *et al.*, 2002). The overall sensitivity of hysteroscopy was 86.4% with a specificity of 99.2% for the detection of endometrial carcinoma (Clark *et al.*, 2002). A meta-analysis evaluated the diagnostic accuracy of endometrial biopsy performed under direct hysteroscopic visualization versus blind or hysteroscopic oriented for diagnosis of endometrial pathology (Di Spiezio Sardo *et al.*, 2022). Studies included a total of 1470 women and showed that hysteroscopic guided endometrial biopsy is more accurate for the diagnosis of endometrial pathology than blind or hysteroscopic oriented biopsy (Di Spiezio Sardo *et al.*, 2022).

Whether hysteroscopy might increase the dissemination of tumour cells into the peritoneal cavity is an old debate; actually, the possible spread of malignant endometrial cells into the peritoneal cavity following diagnostic hysteroscopy has been shown not to alter tumour staging and has not been shown to adversely affect the patient's prognosis (Chang *et al.*, 2011). Tissue removal devices also do not result in increased dissemination of malignant cells into the peritoneal cavity when used as an initial biopsy method in the diagnosis of endometrial carcinoma and are not associated with surgical upstaging of patients compared with conventional endometrial biopsy methods (Kelly *et al.*, 2021). The International Federation of Gynecology and Obstetrics (FIGO) staging system states that the confirmed diagnosis of a positive peritoneal washing does not alter the tumour stage and is recorded separately from the report issued on the staging itself (Amant *et al.*, 2018).

The absence of myometrial invasion should be determined before making the decision to proceed with the fertility-sparing approach. The great majority of published trials are focused on evaluating performance of different imaging modalities on assessment of deep myometrial invasion. The methodology and statistical analysis are therefore set to estimate sensitivity and specificity to discriminate 50% of myometrial invasion. There are no specific data for discriminating between no myometrial invasion and shallow myometrial invasion. So, the performance of transvaginal ultrasound (US) or MRI for



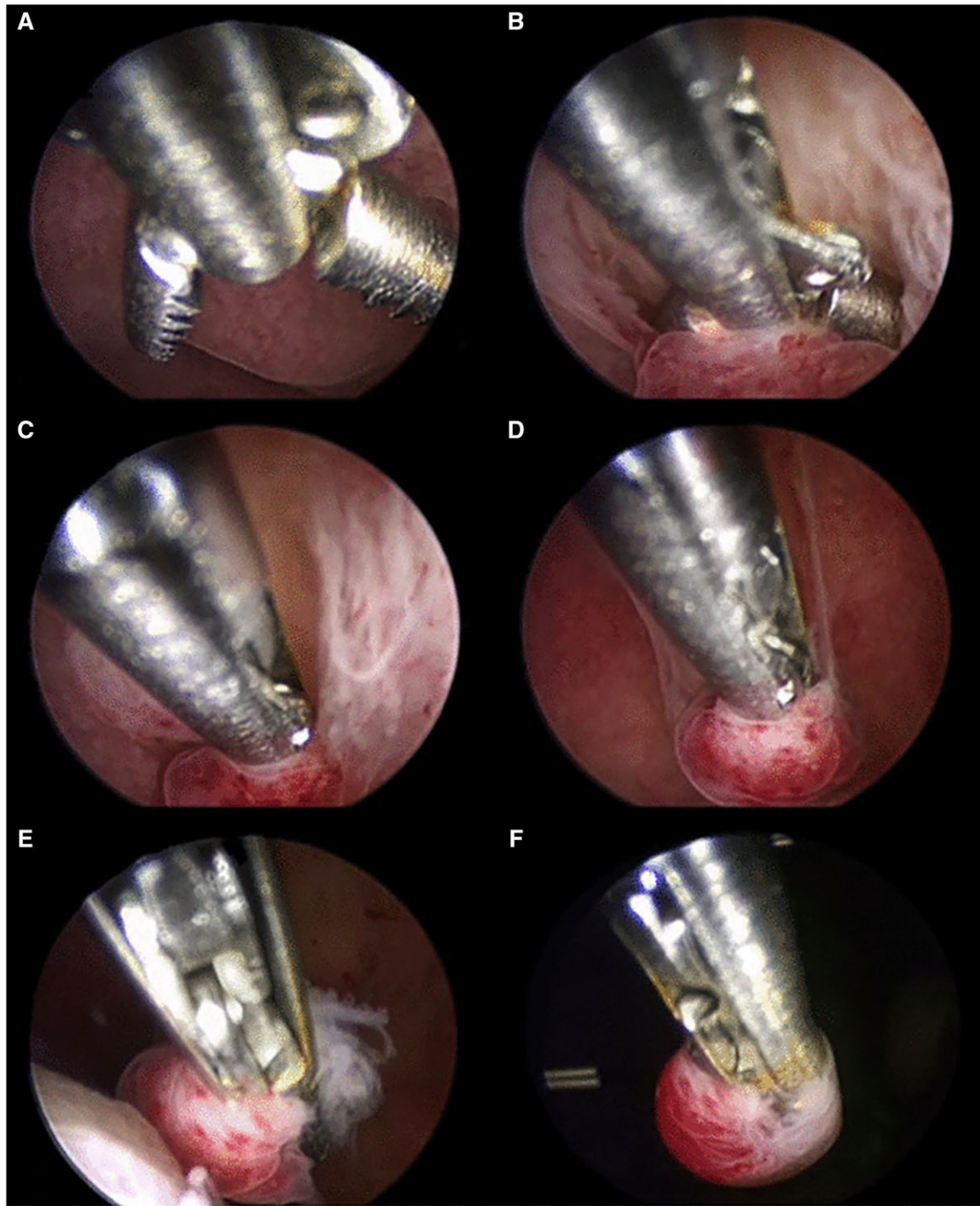

**Figure 3. Hysteroscopic endometrial biopsy with ‘grasp technique’ (sequentially ordered from A to F).**

determining absence of myometrial invasion or shallow myometrial invasion is being extrapolated from the data about diagnosing deep myometrial invasion.

Myometrial invasion can be evaluated using different techniques, including transvaginal US and pelvic MRI (Kim *et al.*, 1995; Manfredi

*et al.*, 2004; Alcazar *et al.*, 2015; Christensen *et al.*, 2016; Fruhauf *et al.*, 2017; Bi *et al.*, 2020; Costas *et al.*, 2022). Transvaginal US and pelvic MRI show comparable diagnostic performances in assessing myometrial invasion and cervical stromal invasion in early endometrial carcinoma. A systematic review and meta-analysis showed the

sensitivity and specificity of transvaginal US for diagnosing deep myometrial invasion are 75% and 82%, respectively. The sensitivity and specificity for MRI according to the same review is 83% and 82%, respectively, without any statistical differences observed (Alcazar et al., 2017). The vast majority of trials report similar results, with sensitivity and specificity ranging between 75% and 84% for transvaginal US and between 82% and 90% for MRI (for diagnosing deep myometrial invasion). The sensitivity and specificity for cervical stromal invasion ranges between 69% and 82% and between 93% and 96%, both for transvaginal US and MRI (Christensen et al., 2016; Pineda et al., 2016; Rodriguez-Trujillo et al., 2016; Guo et al., 2017; Lin et al., 2017; Masroor et al., 2018; Yildirim et al., 2018; Alcazar et al., 2019; Gil et al., 2019; Goel et al., 2019; Sanchez et al., 2019; Bi et al., 2020; Capozzi et al., 2021; Chen et al., 2021; Cubo-Abert et al., 2021; Gaston et al., 2021; Jónsdóttir et al., 2021; Nagar et al., 2021; Sobocan et al., 2021; Tong et al., 2021; Wang et al., 2021; Yang et al., 2021; Bi et al., 2021a,b; Costas et al., 2022).

Subjective assessment of myometrial invasion yields the highest diagnostic accuracy (overall accuracy of 75.7%) compared with objective methods, such as deepest invasion/normal myometrium ratio (overall accuracy of 67.3%) or tumour/uterine anteroposterior diameter ratio (overall accuracy of 68.1%) (Fruhauf et al., 2017). The diagnostic accuracies of transvaginal US and MRI are the highest when performed by expert practitioners. The advantage of MRI over transvaginal US is mainly the contribution of MRI for assessing extra-uterine disease (i.e. lymph node assessment).

The probability of extra-uterine disease or lymph node involvement for early-stage, low-risk endometrial carcinoma is extremely low. However, the basic clinical-radiologic staging should be performed (as surgical staging is not possible in a fertility-sparing approach). Chest radiology, either a computed tomography (CT) scan or a plain X-ray examination, should be performed in all women with endometrial carcinoma to exclude pulmonary spread (Sundar et al., 2017). Abdominal US or CT can be used for evaluating the spread to abdominal organs. Lymph nodes can be assessed using CT, MRI or positron emission tomography (PET)-CT. MRI is a good diagnostic tool for detecting pelvic or para-aortic lymph nodes with a low to moderate sensitivity but a high specificity. PET-CT shows the highest specificity but a moderate sensitivity for detecting lymph node metastasis. The choice of the diagnostic tool (US, CT, PET-CT, MRI) should be made individually according to the patient's characteristics and imaging accessibility (Xu et al., 2019; Yang et al., 2019; Bi et al., 2020; Bus et al., 2021). Synchronous or metastatic ovarian cancer occurs in 5–29% of patients with endometrial carcinoma, and younger women <45 years of age are five times more likely to have synchronous ovarian cancer than women aged >45 years (Obermair et al., 2020). However, in women with low-risk disease (no myometrial invasion, Grade I endometrioid histology, normal looking ovaries) no cases of ovarian cancer were detected (Knez et al., 2021). Adnexal involvement can be identified using pelvic MRI or transvaginal US (Guillon et al., 2019; Obermair et al., 2020). There are no data about systematic use of sentinel lymph node biopsy in a fertility-sparing setting. The probability of lymph node involvement in low-risk endometrial carcinoma without myometrial invasion is

extremely low and therefore sentinel lymph node biopsy is not recommended in a fertility-sparing approach.

## Recommendations

### Review of initial pathology by an experienced histopathologist

- A request for a second opinion by an experienced histopathologist is recommended if fertility-sparing treatment is considered (Level of evidence III, Grade A).
- The G1, G2, G3 grading system is recommended. The binary grading system for endometrial carcinoma should not be used for these patients (Level of evidence III, Grade A).
- The use of immunohistochemistry (PTEN, ARID1A, etc) for the evaluation of several biomarkers is not recommended for diagnostic purposes (Level of evidence IV, Grade D).

### Differentiation of the tumour

- Fertility-sparing treatment is considered for endometrioid patients with endometrial carcinoma with Grade I, Stage IA without myometrial invasion and without risk factors (Level of evidence V, Grade A).
- Evidence for Grade 2 endometrioid endometrial carcinoma is limited. Therefore, fertility-sparing treatment should be discussed on a case-by-case basis (Level of evidence IV, Grade C).

### Establishing a reliable histopathology

- Hysteroscopic-guided endometrial biopsy is preferred over blind biopsy for confirming diagnosis of endometrial carcinoma (Level of evidence III, Grade A).

### Myometrial invasion

- Pre-operative assessment of myometrial invasion in patients with endometrial carcinoma should be performed using MRI or transvaginal US by a specialized radiologist/sonographer. Standardized high-quality protocols for MRI should be used to reach the highest possible accuracy (Level of evidence III, Grade A).
- CT should not be used for pre-operative assessment of myometrial invasion in patients with endometrial carcinoma (Level of evidence III, Grade A).

### Exclude extra-uterine disease/synchronous or metastatic

- MRI or CT scan is recommended for detecting pelvic or para-aortic lymph nodes and distant metastases (Level of evidence II, Grade B).
- Adnexal involvement should be ruled out by pelvic MRI or transvaginal US (Level of evidence II, B).

## Treatment

The cornerstone of the fertility-sparing treatment for endometrial carcinoma and its precursor endometrial hyperplasia has traditionally been continuous progestin-based therapy. To date, there are no randomized controlled trials comparing the different types of medical treatment in women with endometrial hyperplasia or Grade I endometrioid endometrioid carcinoma.



A meta-analysis assessed the safety and efficacy of the available medical treatment (Piatek *et al.*, 2021). Medroxyprogesterone acetate and megestrol acetate are the most used progestins. Both have been administered orally every day, but dosage varied among studies, while medroxyprogesterone acetate has also been given intra-muscularly twice a week. Megestrol acetate has been shown to result in higher remission rates than medroxyprogesterone acetate and other hormonal treatments, possibly due to its relatively higher bioavailability following oral administration (Lucchini *et al.*, 2021). Patients who received an oral progestin as monotherapy are more likely to experience disease recurrence and more systemic adverse effects. An alternative way of progestin administration is the use of levonorgestrel-intra-uterine device, but its efficacy has not been compared with oral progestins (Floyd *et al.*, 2021). This device in combination with oral progestins or GnRH analogues has been shown to have a satisfactory remission rate and low recurrence rate, with higher cumulative effectiveness compared with the levonorgestrel-intra-uterine device alone (Fang *et al.*, 2021; Gallo *et al.*, 2021). Gonadotropin-releasing hormone analogues show a satisfactory response rate when used alone, and in combination with intra-uterine progestin therapy or oral aromatase inhibitors. In obese patients, GnRH analogues in combination with levonorgestrel-intra-uterine device or oral aromatase inhibitors seem to be preferable (Emons and Grundker, 2021).

Tamoxifen has been evaluated in the treatment of advanced stage and recurrent endometrial carcinoma, giving inconsistent results, so this form of treatment has not been used in early-stage endometrial carcinoma (Kim *et al.*, 2018; van Weelden *et al.*, 2019). Different medical treatment regimens have been described in the literature, including the use of hydroxyprogesterone caproate, norethisterone acetate, natural progesterone, aromatase inhibitors (letrozole, anastrozole) and combined oral contraceptives. There are no comparative studies to determine their efficacy (Peiretti *et al.*, 2019; Zhou *et al.*, 2021). Few studies have evaluated them and no studies assessing efficacy separately are available (Peiretti *et al.*, 2019; Zhou *et al.*, 2021).

Combined treatment with hysteroscopic resection followed by either oral/intra-uterine-released progestins or GnRH analogues appears to be an effective alternative to traditional fertility-sparing treatment in young women with endometrial endometrioid carcinoma and endometrial hyperplasia (Falcone *et al.*, 2017; Casadio *et al.*, 2019; Giampaolino *et al.*, 2019; Gallo *et al.*, 2021). It has been shown to provide certainty on tumour staging as well as myometrial involvement and to allow optimal cytoreduction, facilitating the subsequent therapeutic effect of progestins (Casadio *et al.*, 2019).

Mazzon *et al.* (2005) first described the three-step hysteroscopic resection of focal endometrial endometrioid carcinoma, consisting of resection of the tumour lesion (Step 1), the endometrium adjacent to the lesion (4–5 mm outside) (Step 2) and the myometrium underlying the lesion (3–4 mm) (Step 3); once the pathology report confirmed Grade I (G1) endometrial carcinoma without myometrial invasion, then medical therapy with megestrol acetate (160 mg daily) for 6 months was administered (see Fig. 4).

Giampaolino *et al.* (2019) described a combined fertility-sparing treatment, but they made a distinction between early endometrial carcinoma and endometrial hyperplasia. Patients diagnosed with early endometrial carcinoma underwent hysteroscopic resection following the three-steps technique by Mazzon *et al.* (2005), adding multiple random endometrial biopsies; a levonorgestrel-intra-uterine device was



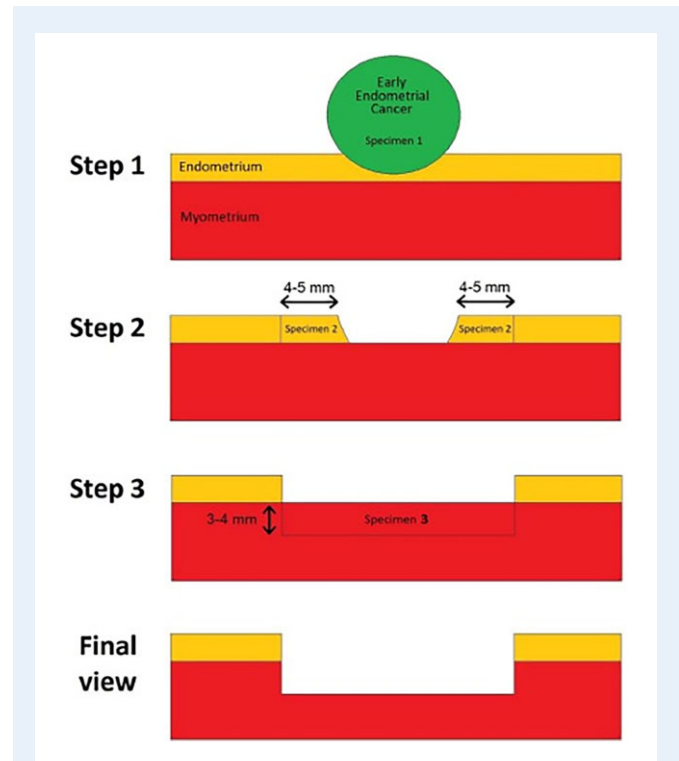

**Figure 4. Schematic representation of hysteroscopic resection of focal endometrial endometrioid carcinoma following the 'three steps' technique.**

inserted when the histologic report confirmed early endometrial carcinoma G1 on the lesion, with the surrounding endometrium and the underlying myometrium free of disease. When endometrial hyperplasia is diagnosed, the surgical treatment consisted of superficial endometrial resection, preserving the basal layer of the endometrium, followed by insertion of the levonorgestrel-intra-uterine device right after the procedure (Giampaolino *et al.*, 2019).

A systematic review suggests a higher effectiveness of a high-dose progestins protocol (Piatek *et al.*, 2021). As monotherapy, the dose recommendations for megestrol acetate are 160–320 mg/day and for medroxyprogesterone acetate 400–600 mg/day (Concin *et al.*, 2021a,b,c). Levonorgestrel at a dose of 52 mg is the only intra-uterine-released progestin ever evaluated.

The exact duration of treatment has not been clearly defined. However, most studies have found a median time to regression of 4–6 months. The presence of risk factors, such as obesity and insulin resistance, may require a longer treatment time (Floyd *et al.*, 2021). Therefore, 6–12 months is the recommended duration of therapy within which a complete response should be achieved. If there is no response after 6–12 months, radical surgery is suggested (Gallo *et al.*, 2021). The cut-off point for the duration of treatment for obtaining a complete response has been proposed to be 15 months, and after that time no response has been observed and/or oncological safety cannot be assessed (Shim *et al.*, 2021).

The aim of conservative treatment is to obtain a complete response, defined as a negative biopsy. The global response rates after conservative medical treatment, with or without previous surgical hysteroscopic

excision, in early-stage, low-grade endometrial carcinoma are high, from 75% to 79.4% (Guillon et al., 2019; Li et al., 2019; Peiretti et al., 2019; Lucchini et al., 2021). The significant highest complete response rates are obtained with the combination of hysteroscopic resection followed by progestin treatment, either by oral or by intra-uterine device administration, which varies from 90% to 95.3%. High-dose oral progestins showed a complete response rate of between 76.3% and 77.7%, and levonorgestrel-intra-uterine device with oral progestins between 71.3% and 72.9% (Chen et al., 2016; Qin et al., 2016; Falcone et al., 2017; Fan et al., 2018; Garzon et al., 2021; Lucchini et al., 2021). Partial response rates vary from 4.7% to 7% and the no response rates from 17.2% to 20.9% (Piatek et al., 2021; Roh et al., 2021).

Factors affecting response rates are not completely defined, but they include the molecular profile of the disease, the weight of the patient (improved response rates in patients with a BMI <25 kg/m<sup>2</sup>), low serum marker HE4 and low histological grade, and polycystic ovarian morphology on US scan, among others; although there is a lack of evidence on their clinical utility for them to be used routinely (Fukui et al., 2017; Li et al., 2019; Baxter et al., 2020; Behrouzi et al., 2020; Chung et al., 2021).

No randomized controlled trial is available to set a clear and strict interval or assessment method for the follow-up of patients after fertility preservation in endometrial carcinoma. However, since intensive follow-up to assess the endometrial response is needed, most authors recommend endometrial sampling every 3–6 months either by dilation and curettage or by hysteroscopic biopsy (Zapardiel et al., 2016; Falcone et al., 2017; Casadio et al., 2020; Cho et al., 2021; Novikova et al., 2021). The most established and reasonable option for surveillance seems to be a hysteroscopic endometrial biopsy at 3 and 6 months. Two consecutive complete response endometrial biopsies with a minimal interval of 3 months are necessary to consider the success of the fertility-sparing treatment and to recommend pregnancy (Giampaolino et al., 2019). Then, if complete response is achieved, a 3- to 6- month follow-up biopsy is required until pregnancy or until definitive surgery is performed (Gallo et al., 2021). Due to this frequent follow-up, patient agreement is essential for early detection of complete response or relapse after fertility-sparing management (Obermair et al., 2020).

The correct method of performing a hysteroscopic endometrial biopsy has been described above, but it is to be noted that the levonorgestrel-intra-uterine device should not be removed to perform biopsy (Clark et al., 2002) (Fig. 5). In addition, pelvic examination and US scan might be recommended during the follow-up visits (Cho et al., 2021; Novikova et al., 2021). If recurrent disease is diagnosed during the follow-up, a second attempt at fertility preservation could obtain a complete response, even if the complete response rate is slightly lower than for first treatment (Wang et al., 2019).

Different systematic reviews have suggested the importance of applying ART to achieve pregnancy in women who have had fertility-sparing treatment for endometrial carcinoma or endometrial hyperplasia, to minimize time prior to definitive surgery and thereby minimize the risk of relapse (Zapardiel et al., 2016; Zhang et al., 2017; Fan et al., 2021; Floyd et al., 2021). Previous studies have shown a higher probability of recurrence when the time to achieve complete response is longer (Koskas et al., 2014). The type of ovarian stimulation and the ART protocol should be tailored based on the characteristics of each patient, in consultation with a multidisciplinary team, as there is no clear optimal duration, protocol or number of attempts for ovarian

stimulation in these patients. As with stimulation protocols in patients with breast cancer, the use of letrozole with gonadotropins has shown further protection in endometrial carcinoma (Zapardiel et al., 2016).

There seems to be higher pregnancy rates and live birth rates after fertility-sparing treatments with oral progestins compared with the levonorgestrel-intra-uterine device only. A meta-analysis and systematic review including 28 studies and 1038 patients found a pregnancy rate in the group that received oral progestin of 34% and live birth rate of 20% (Wei et al., 2017). In the groups that received the levonorgestrel-intra-uterine device only, or both levonorgestrel-intra-uterine device and progestin, the pregnancy rates were 18% and 40%, respectively, and live birth rates 14% and 35%, respectively (Wei et al., 2017). Combined treatment, with hysteroscopic resection followed by hormonal therapy, was found to achieve higher live birth rates than with oral progestogen alone (Zhang et al., 2017; Herrera Cappelletti et al., 2022). A meta-analysis including 54 studies found a live birth rate of 53% in the hysteroscopy group compared with 33% in the progestin only group ( $P=0.09$ ) (Zhang et al., 2017). Certain factors have been associated with a superior pregnancy outcome. In a retrospective study of 68 women with early-stage endometrioid cancer or endometrial hyperplasia, a multivariate analysis revealed that a normal BMI, shorter time to complete remission, a prolonged 3-month treatment, fewer hysteroscopic procedures, and a thicker endometrium were all associated with successful pregnancy (Fan et al., 2021).

There is a lack of studies directly comparing ART with expectant management in women with endometrial carcinoma and no history of infertility. Younger patients with no known infertility history may attempt a natural pregnancy, as long as close monitoring is provided and within a defined time, encouraging broader use of ART without significant delay (Park et al., 2013; Novikova et al., 2021; Vaugon et al., 2021). In a prospective study of 232 women with early endometrial carcinoma or endometrial hyperplasia, who attempted conception, 38% used ART. In contrast to previous data, pregnancy rates as well live birth rates were superior in the natural conception group than in the ART group (54.7% vs 40.7% and 49% vs 34%, respectively;  $P=0.04$ ). In that study, women using ART were significantly older ( $P=0.03$ ) (Novikova et al., 2021). Therefore, patients would benefit from being referred to a fertility specialist for an early consultation (Kohn et al., 2021). Using ART shortens the time to conception and avoids prolonged, unopposed oestrogen stimulation, which results in oncological safety and reduction of the risk of relapse and disease progression. No data are reported for obstetrical and neonatal outcomes in babies born to mothers with endometrial carcinoma.

Patients who decline definitive surgery after delivery and those who do not plan their second pregnancy immediately after the first should be recommended to restart maintenance therapy with a levonorgestrel-intra-uterine device (Novikova et al., 2021).

Gunderson et al. (2012) analysed 45 studies, including 280 patients with G1 endometrial carcinoma treated with progestins. They found a complete response rate of 48% with a median time to response of 6 months; in addition, recurrence rate after complete response was 35% and, finally, persistent or progressive disease was found in 25% of enrolled subjects. Another meta-analysis including young women with early-stage endometrial carcinoma has shown that a complete response to treatment occurs in about 80% of patients, and the plateau of response occurs after 12 months of progestin treatment. Recurrence occurred in 17% after 12 months and in 29% after 24 months after treatment (Koskas et al., 2014). Qin et al. (2016)



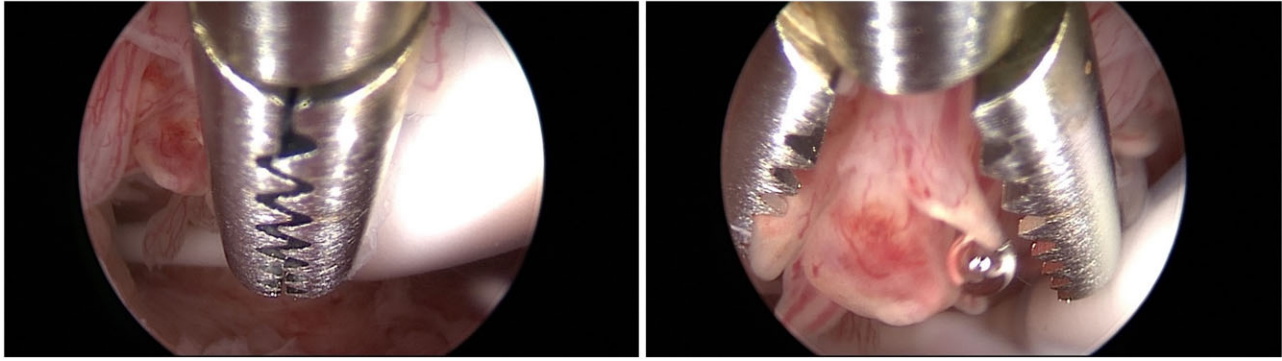

**Figure 5. Hysteroscopic endometrial biopsy with the grasp technique, with a levonorgestrel-intra-uterine device *in situ* (the device should not be removed to perform endometrial biopsy during follow-up. Be careful not to catch the strings of the device in the branches of the grasping forceps, so as not to accidentally remove it).**

reported more or less similar results with regression rate of 82.4% (95% CI 75.3% to 88.7%) and a relapse rate of 25.0% (95% CI 15.8% to 35.2%). Long-term oncological outcomes for hysteroscopic resection have not been adequately studied, but relapse rates in studies of women treated by combined therapy are reported to be lower than those in most recent studies on progestin therapies alone (Falcone *et al.*, 2017). Casadio *et al.* (2020) carried out the longest follow-up, with a median period of 36 months (range 24–60) and reported a relapse rate of 8.7% in women with endometrial hyperplasia and of 11.1% in women with G1 endometrial carcinoma.

Complete response to progestins has been shown to be less frequent among obese than among non-obese patients (4/12 (33%) vs 35/41 (85%);  $P=0.001$ ), and in patients with a BMI  $\geq 25$  kg/m<sup>2</sup> ( $P=0.0007$ , odds ratio (OR)=2.5; 95% CI 1.4 to 4.3) (Chen *et al.*, 2016; Li *et al.*, 2019). Furthermore, during the median follow-up of 39 months, 22.3% of the women developed recurrence. One patient (0.09%) died of the disease. Limited evidence indicates that metformin may improve the recurrence risk for patients with BMI  $\geq 25$  kg/m<sup>2</sup> (Mitsuhashi *et al.*, 2016, 2019). Although Novikova *et al.* (2021) reported that the levonorgestrel-intra-uterine device + GnRH analogues + three dilation and curettage procedures was superior to other treatments (complete response=96%,  $P=0.026$ ) where two dilation and curettages were performed or oral medroxyprogesterone acetate was prescribed, most other data failed to show a difference in efficacy and recurrence rate between oral progestins and the levonorgestrel-intra-uterine device (Lucchini *et al.*, 2021; Novikova *et al.*, 2021). A meta-analysis showed that hysteroscopic resection followed by progestin therapy led to a complete response and a recurrence rate of 95.3% (95% CI 87.8% to 100%) and 14.1% (95% CI 7.1% to 26.1%), respectively (Fan *et al.*, 2018).

Patients who partially respond to progestin treatment at 6 months may be advised to continue the treatment for an additional 3–6 months, and non-responders at the 6-month follow-up with persistent disease confirmed by biopsy should be counselled about whether to undergo hysterectomy (Obermair *et al.*, 2020).

The indications for post-pregnancy management, failure to conceive and post-treatment conservative relapse in these patients are still

unclear. There are no universally agreed guidelines for this management. All reports are limited to small sample sizes. In the absence of guidelines and unanimous consent, management is entrusted to recommendations, retrospective studies and reviews.

Definitive surgical treatment consists of total hysterectomy with or without bilateral salpingo-oophorectomy and surgical staging. It should be recommended after completion of childbearing due to a high recurrence rate, in cases of recurrence or no response at 6–12 months of hormonal treatment, as well as in cases of disease progression either in the uterus or elsewhere (Floyd *et al.*, 2021; Gallo *et al.*, 2021; Concin *et al.*, 2021a,b,c).

The aim of the definitive surgical treatment is to remove the uterus, where the recurrence most commonly appears. Hence, the *a priori* removal of ovaries is not warranted (as staging of the disease after primary conservative treatment is not indicated any more). Furthermore, removal of ovaries has no therapeutic effect. A meta-analysis showed that there is no significant difference in overall survival if the ovaries were or were not removed at the time of hysterectomy for early-stage endometrial carcinoma (Gu *et al.*, 2017). Removal of the ovaries should therefore be individualized according to the patient's age, probability of ovarian involvement, genetic/familial high risk of primary ovarian cancer or the presence of adnexal disease. In cases of ovarian preservation, salpingectomy is recommended (Concin *et al.*, 2021a,b,c). The balance between the risks of ovarian cancer versus the consequences of surgical menopause should be considered, and oestrogen replacement after pre-menopausal bilateral salpingo-oophorectomy may be considered. In patients considered to be high risk for surgery or refuse definitive surgery, a second course of conservative treatment (medical therapy or combined treatment) could be performed (Obermair *et al.*, 2020).

As some women may still wish to maintain their reproductive potential despite recurrence, repeating fertility-sparing treatment may be considered (Kalogera *et al.*, 2014; Wang *et al.*, 2019). There are limited reports in the related literature on the efficacy of fertility-preserving re-treatment in patients with relapse, and no consensus has been reached on the treatment of recurrence after fertility preservation. In a single-centre retrospective study, 51 patients were enrolled who had

persistent disease (residual carcinoma or endometrial hyperplasia on endometrial biopsy) confirmed by dilation and curettage biopsy after 9 months of progestin-based therapy (Cho et al., 2021). All patients received the same dose and type of progestin as their initial therapy: 72.5% achieved complete response at a median time of 17.3 months; among these patients, 32.4% experienced recurrence. If the disease is progressive, a total hysterectomy with bilateral salpingo-oophorectomy and surgical staging is strongly recommended (Tock et al., 2018).

## Recommendations

### Selection of medication

- A combined approach consisting of hysteroscopic tumour resection, followed by oral progestins and/or levonorgestrel-intra-uterine device, is the most effective fertility-sparing treatment both for complete response rate and live birth rate compared with other treatment options (Level of evidence II, Grade B).
- Gonadotropin-releasing hormone analogues should not be considered as a first-line treatment (Level of evidence II, Grade B).

### The role of hysteroscopic resection

- If an early and focal myometrial invasion (1–2 mm) is suspected from the resection material, a fertility-sparing approach may be discussed on a case-by-case basis. In this circumstance, complete hysteroscopic lesion resection, followed by oral progestins and/or levonorgestrel-intra-uterine device, can be proposed as fertility-sparing treatment (Level of evidence IV, Grade C).

### Dose of progestins

- Orally administered megestrol acetate at a dose of 160–320 mg/day or medroxyprogesterone acetate at a dose of 400–600 mg/day is recommended (Level of evidence III, Grade B).
- A levonorgestrel-intra-uterine device at a dose of 52 mg, alone or in combination with oral progestins, is a safe and effective approach (Level of evidence III, Grade B).

### Duration of treatment

- The recommended duration of therapy is 6–12 months, within which a complete response should be achieved (Level of evidence III, Grade B).
- The maximum time to achieve complete response should not exceed 15 months (Level of evidence IV, Grade C).
- In the absence of any kind of response at 6 months, multidisciplinary counselling is recommended for adapting the management on a case-by-case basis (Level of evidence IV, Grade B).

### Response (partial vs complete vs no response)

- Hysteroscopic resection followed by progestins either by oral and/or intra-uterine device administration is recommended to achieve both the highest complete response rate and the highest live birth rate (Level of evidence II, Grade B).

- Weight control during fertility-sparing treatment is highly recommended to increase the chance of response (Level of evidence II, Grade A).

### Follow-up with maintenance treatment for patients willing or not willing to conceive immediately

- Two consecutive endometrial biopsies showing complete response with a minimal interval of 3 months are necessary to consider the success of the fertility-sparing treatment (Level of evidence IV, Grade C).
- The complete response is mandatory to consider follow-up with maintenance treatment until pregnancy is planned (Level of evidence II, Grade A).
- Clinical pelvic examination and US scan are recommended at every 3-month follow-up visit (Level of evidence IV, Grade B).
- Endometrial histological assessment should be performed every 3–6 months by hysteroscopy according to the results of imaging (Level of evidence IV, Grade B).
- MRI could be considered on a case-by-case basis (Level of evidence IV, Grade C).

### Pregnancy

- Women undergoing fertility-sparing treatment for endometrial hyperplasia or endometrial carcinoma should be encouraged to actively aim to conceive as soon as the complete response is achieved (Level of evidence V, Grade B).
- ART should be considered in order to improve success rate and reduce the interval to conception without a higher risk of recurrence (Level of evidence III, Grade B). However, natural conception may be considered in women with good reproductive potential within a defined time (6–9 months) (Level of evidence V, Grade C).
- Close surveillance by a multidisciplinary team should be continued and maintenance therapy with a levonorgestrel-intra-uterine device should be recommended to women who decline surgery after delivery and who do not plan their second pregnancy immediately after the first one (Level of evidence III, Grade B).

### Recurrence rate after fertility-sparing treatment

- The risk of recurrence after fertility-sparing treatment for endometrial carcinoma may be equal for progestins or a levonorgestrel-intra-uterine device (Level of evidence II, Grade B).

### Definitive and completion surgeries

- Definitive surgery is recommended in cases of non-responders, inability to conceive, recurrence or disease progression (Level of evidence II, Grade A).
- For patients with a strong desire to preserve fertility, a second conservative approach can be considered on a case-by-case basis (Level of evidence IV, Grade B).
- Completion surgery is recommended after completing childbearing (Level of evidence II, Grade A).
- Removal of ovaries should be considered on a case-by-case basis (Level of evidence III, Grade B).



## Special issues

Despite the small number of studies available, with evidence not as robust, conservative treatment may be considered in women with early-stage G2 endometrioid adenocarcinoma (stage IA G2 endometrial carcinoma) or with well-differentiated G1 endometrioid adenocarcinoma with minimal myometrial invasion (1–2 mm) (Casadio *et al.*, 2020; Shan *et al.*, 2021). Both these findings were exclusion criteria for conservative treatment in the past. The combined treatment described above, consisting of endometrial hysteroscopic resection followed by either oral/intra-uterine-released progestins or GnRH analogues, appears feasible and safe in these women.

A positive oestrogen receptor and progesterone receptor status is associated with a more favourable outcome in the majority of patients with type I endometrial carcinoma (Kleine *et al.*, 1990; Morice *et al.*, 2016). However, their prognostic significance is not universally accepted and remains unclear (Jeon *et al.*, 2006). Zhang *et al.* (2015) conducted a systematic review and meta-analysis for the expression rate of oestrogen receptors and progesterone receptors in endometrial carcinoma which included 48 and 38 studies, respectively. They showed that oestrogen receptor and progesterone receptor positivity was an independent favourable prognostic factor for survival.

A meta-analysis of 13 studies, which included 635 patients, showed that oestrogen receptor and progesterone receptor expressions are significantly predictive of response in endometrial hyperplasia and early endometrial carcinoma to conservative treatment using the levonorgestrel-intra-uterine device but not with oral progestins. However, the authors concluded that their accuracy is insufficient to be determined in clinical practice (Raffone *et al.*, 2019).

Hormonal treatment with progestins can be the treatment of choice for young women with endometrial hyperplasia or low-grade endometrial carcinoma who wish to preserve fertility. Yet the complete response and recurrence rates have been reported to range from 66.7% to 79.7% and 19% to 34%, respectively (Chung *et al.*, 2021). Thereafter, incorporating tumour biology into management algorithms might help in developing more accurate risk stratification models to guide treatment. There are insufficient data to support the routine use of several immunohistochemical predictive markers in clinical practice. The pre-treatment immunohistochemical evaluation of oestrogen receptor and progesterone receptor was not found to be accurate in predicting response to treatment, while their expression seems to be influenced by other parameters such as obesity (Busch *et al.*, 2017; Raffone *et al.*, 2019; Travaglini *et al.*, 2019). Research on other molecules reported to be involved in endometrial carcinogenesis, such as PTEN, ARID1A, LICAM and  $\beta$ -catenin may prove useful (Ayhan *et al.*, 2015; Karnezis *et al.*, 2017; Hu *et al.*, 2019). Specifically, mutational analysis of *CTNNB1* and *TP53* might help to identify a subset of patients with low-grade, early-stage endometrial carcinoma who are at higher risk of recurrence, while it was found that the immunohistochemical expression of  $\beta$ -catenin was significantly increased in patients with endometrial carcinoma with progression compared with those without progression after fertility-preserving treatment (Kumit *et al.*, 2017; Hu *et al.*, 2019).

The ProMisE molecular classifier has shown prognostic significance in endometrial carcinoma, thereby enabling early stratification of clinical trials, referral for hereditary cancer testing, and risk assignment to

direct care (Stelloo *et al.*, 2016; Kommos *et al.*, 2018; Britton *et al.*, 2019; Baxter *et al.*, 2020; Dyer *et al.*, 2021). It can be applied in endometrial biopsy or curettage specimens, with high concordance with hysterectomy material (Stelloo *et al.*, 2016; Talhouk *et al.*, 2017; Kommos *et al.*, 2018; Britton *et al.*, 2019; Dyer *et al.*, 2021). ProMisE identifies the four Cancer Genome Atlas-based molecular subtypes for endometrial carcinoma by using immunohistochemistry and sequencing for the POLE exonuclease domain (Talhouk *et al.*, 2015). The respective four subgroups are those with mismatch repair-deficient, POLE mutations associated with highly favourable outcomes, and wild-type or aberrant p53 expression (p53wt or p53abn, respectively), the latter associated with aggressive disease. As for the small group of tumours referred to as 'multiple classifiers', harbouring more than one molecular classifying feature, specifically those with a mismatch repair-deficient p53abn or POLEmut-p53abn profile, there was supporting evidence to categorise them as single classifier mismatch repair-deficient or POLEmut, since outcomes correspond to those predicted by the driver molecular subtype (Soslow *et al.*, 2019; Baxter *et al.*, 2020; Leon-Castillo *et al.*, 2020). Thereafter, all molecular tests should be done in conjunction.

In the younger age group with low-grade, Stage IA endometrial carcinomas the greatest benefit of progesterone management is seen in women harbouring p53 wild-type tumours. Since the rare p53abn tumours are more likely to progress, conservative therapy would probably be inappropriate, while for POLE-mutated carcinomas the treatment choice in the conservative era is still unclear (Britton *et al.*, 2019; Falcone *et al.*, 2019; Beinse *et al.*, 2020; Leon-Castillo *et al.*, 2020). As for mismatch repair-deficient tumours, they seem to be usually of higher stage, less responsive to progesterone therapy and highly predictive of recurrence after initial regression (Zakhour *et al.*, 2017; Chung *et al.*, 2021; Puechl *et al.*, 2021; Raffone *et al.*, 2021). Moreover, women with mismatch repair-deficient tumours should be tested for Lynch syndrome since they could be carriers of pathological mismatch repair-deficient gene variants (Ryan *et al.*, 2017; 2020). If Lynch syndrome is identified, appropriate counselling on the risk of developing additional cancers should be mandatory.

Unfortunately, the number of studies that have evaluated whether ProMisE classification could provide important information on treatment choice for young women with low-grade, low-stage endometrial carcinoma wishing to preserve fertility is limited. Available data now do not show that in the context of low-risk disease the molecular classification adds prognostic value. Large prospective studies are needed to validate its clinical usefulness (Amant *et al.*, 2021; Knez *et al.*, 2021).

### Recommendations

#### Oestrogen and/or progesterone receptors status

- Oestrogen and progesterone expressions seem to be predictive of response in conservative treatment and could be useful for patient counselling (Level of evidence III, Grade C).
- Negative oestrogen and progesterone expressions are not a contraindication for fertility-sparing treatment (Level of evidence III, Grade C).

#### Molecular profiling of early-onset endometrial carcinoma and correlation with response to treatment

- Performing the ProMisE molecular classifier in all young patients with Grade I, low-stage endometrial carcinoma who wish to preserve fertility is encouraged, although available data do not allow clinical applicability (Level of evidence IV, Grade B).
- Immunohistochemistry for the identification of mismatch repair-deficient tumours is mandatory in order to identify patients at high risk for Lynch syndrome (Level of evidence III, Grade A).
- If a Lynch syndrome is identified, patients should have an appropriate counselling on the risk of developing additional cancers (Level of evidence III, Grade A).
- In a tumour with p53abn phenotype, testing for MSH-H and *POLE* mutation should be considered in order to define whether the tumour belongs to the multiple classifiers or to the copy number high molecular subgroup (Level of evidence III, Grade A).
- In women harbouring copy number high (p53abn) tumours, conservative therapy would be inappropriate (Level of evidence IV, Grade D).

## Supplementary data

Supplementary data are available at *Human Reproduction Open* online.

## Data availability

All data relevant to the study are included in the article or uploaded as [Supplementary Information](#).

## Acknowledgements

The authors thank ESGO, ESHRE and ESGE for their support. ESGO office, especially Kamila Macku, provided invaluable logistical and administrative support throughout the process. The authors also wish to express sincere gratitude to the 95 international reviewers (physicians and patient representatives, [Supplementary Data 2](#)), the European Network of Individualised Treatment in Endometrial Cancer (ENITEC: <https://esgo.org/network/enitec/>) and the Centre PRÉservation de la FERtilité et cancer de l'Endomètre (PRÉFERE: <https://hupnvs.aphp.fr/centre-prefere/>) for their valuable comments and suggestions.

## Authors' roles

The development group (including all authors) is collectively responsible for the decision to submit for publication. A.R. (chair), K.L.T.M. (chair), G.S. (chair), F.P. (methodologist) and N.V. (methodologist) wrote the first draft of the manuscript. All other contributors have actively given personal input, reviewed the manuscript and have given final approval before submission. A.R. is guarantor.

## Funding

All costs relating to the development process were covered from ESGO, ESHRE and ESGE funds. There was no external funding of the development process or manuscript production.

## Conflict of interest

G.S. has reported grants from MSD Italia S.r.l., advisory boards for Storz, Bayer, Astrazeneca, Metronic, TESARO Bio Italy S.r.l and Johnson & Johnson, and honoraria for lectures from Clovis Oncology Italy S.r.l. M.G. has reported advisory boards for Gedeon Richter and Merck. The other authors have reported no conflicts of interest.

## References

- Alcazar JL, Gaston B, Navarro B, Salas R, Aranda J, Guerriero S. Transvaginal ultrasound versus magnetic resonance imaging for preoperative assessment of myometrial infiltration in patients with endometrial cancer: a systematic review and meta-analysis. *J Gynecol Oncol* 2017;**28**:e86.
- Alcazar JL, Orozco R, Martinez-Astorquiza Corral T, Juez L, Utrilla-Layna J, Minguez JA, Jurado M. Transvaginal ultrasound for preoperative assessment of myometrial invasion in patients with endometrial cancer: a systematic review and meta-analysis. *Ultrasound Obstet Gynecol* 2015;**46**:405–413.
- Alcazar JL, Perez L, Guell O, Haro N, Manzour N, Chacon E, Jurado M. Diagnostic performance of transvaginal ultrasound for detecting cervical invasion in women with endometrial carcinoma: a systematic review and meta-analysis. *J Ultrasound Med* 2019;**38**:179–189.
- Amant F, McCluggage WG, Werner HMJ, Kasiu JC, Krakstad C, Pijnenborg J. Incorporating molecular profiling into endometrial cancer management requires prospective studies. *Int J Gynecol Cancer* 2021;**31**:944–945.
- Amant F, Mirza MR, Koskas M, Creutzberg CL. Cancer of the corpus uteri. *Int J Gynaecol Obstet* 2018;**143**(Suppl 2):37–50.
- Auclair MH, Yong PJ, Salvador S, Thurston J, Colgan TTJ, Sebastianelli A. Guideline no. 390-classification and management of endometrial hyperplasia. *J Obstet Gynaecol Can* 2019;**41**:1789–1800.
- Ayhan A, Mao TL, Suryo Rahmanto Y, Zeppernick F, Ogawa H, Wu RC, Wang TL, Shih IM. Increased proliferation in atypical hyperplasia/endometrioid intraepithelial neoplasia of the endometrium with concurrent inactivation of ARID1A and PTEN tumour suppressors. *J Pathol Clin Res* 2015;**1**:186–193.
- Barr CE, Ryan NAJ, Derbyshire AE, Wan YL, MacKintosh ML, McVey RJ, Bolton J, Fitzgerald C, Awad D, Slade RJ et al. Weight loss during intrauterine progestin treatment for obesity-associated atypical hyperplasia and early-stage cancer of the endometrium. *Cancer Prev Res (Phila)* 2021;**14**:1041–1050.
- Baxter E, Brennan DJ, McAlpine JN, Mueller JJ, Amant F, van Gent M, Huntsman DG, Coleman RL, Westin SN, Yates MS et al. Improving response to progestin treatment of low-grade endometrial cancer. *Int J Gynecol Cancer* 2020;**30**:1811–1823.
- Behrouzi R, Ryan NAJ, Barr CE, Derbyshire AE, Wan YL, Maskell Z, Stocking K, Pemberton PW, Bolton J, McVey RJ et al. Baseline serum HE4 but not tissue he4 expression predicts response to the

- levonorgestrel-releasing intrauterine system in atypical hyperplasia and early stage endometrial cancer. *Cancers (Basel)* 2020;**12**:276.
- Beinse G, Rance B, Just PA, Izac B, Letourneur F, Saidu NEB, Chouzenoux S, Nicco C, Goldwasser F, Batteux F et al. Identification of TP53 mutated group using a molecular and immunohistochemical classification of endometrial carcinoma to improve prognostic evaluation for adjuvant treatments. *Int J Gynecol Cancer* 2020;**30**:640–647.
- Bergeron C, Nogales FF, Masseroli M, Abeler V, Duvillard P, Muller-Holzner E, Pickartz H, Wells M. A multicentric European study testing the reproducibility of the WHO classification of endometrial hyperplasia with a proposal of a simplified working classification for biopsy and curettage specimens. *Am J Surg Pathol* 1999;**23**: 1102–1108.
- Bettocchi S, Ceci O, Vicino M, Marelllo F, Impedovo L, Selvaggi L. Diagnostic inadequacy of dilatation and curettage. *Fertil Steril* 2001;**75**:803–805.
- Bi Q, Bi G, Wang J, Zhang J, Li H, Gong X, Ren L, Wu K. Diagnostic accuracy of MRI for detecting cervical invasion in patients with endometrial carcinoma: a meta-analysis. *J Cancer* 2021a;**12**:754–764.
- Bi Q, Chen Y, Chen J, Zhang H, Lei Y, Yang J, Zhang Y, Bi G. Predictive value of T2-weighted imaging and dynamic contrast-enhanced MRI for assessing cervical invasion in patients with endometrial cancer: a meta-analysis. *Clin Imaging* 2021b;**78**:206–213.
- Bi Q, Chen Y, Wu K, Wang J, Zhao Y, Wang B, Du J. The diagnostic value of MRI for preoperative staging in patients with endometrial cancer: a meta-analysis. *Acad Radiol* 2020;**27**:960–968.
- Britton H, Huang L, Lum A, Leung S, Shum K, Kale M, Burleigh A, Senz J, Yang W, McConechy M et al. Molecular classification defines outcomes and opportunities in young women with endometrial carcinoma. *Gynecol Oncol* 2019;**153**:487–495.
- Bus D, Nagy G, Poka R, Vajda G. Clinical impact of preoperative magnetic resonance imaging in the evaluation of myometrial infiltration and lymph-node metastases in stage I endometrial cancer. *Pathol Oncol Res* 2021;**27**:611088.
- Busch EL, Crous-Bou M, Prescott J, Chen MM, Downing MJ, Rosner BA, Mutter GL, De Vivo I. Endometrial cancer risk factors, hormone receptors, and mortality prediction. *Cancer Epidemiol Biomarkers Prev* 2017;**26**:727–735.
- Capozzi VA, Rosati A, Rumolo V, Ferrari F, Gullo G, Karaman E, Karaaslan O, Hacıoğlu L. Novelities of ultrasound imaging for endometrial cancer preoperative workup. *Minerva Med* 2021;**112**:3–11.
- Casadio P, Guasina F, Talamo MR, Paradisi R, Morra C, Magnarelli G, Seracchioli R. Conservative hysteroscopic treatment of stage I well differentiated endometrial cancer in patients with high surgical risk: a pilot study. *J Gynecol Oncol* 2019;**30**:e62.
- Casadio P, La Rosa M, Alletto A, Magnarelli G, Arena A, Fontana E, Fabbri M, Giovannico K, Virgilio A, Raimondo D et al. Fertility sparing treatment of endometrial cancer with and without initial infiltration of myometrium: a single center experience. *Cancers (Basel)* 2020;**12**:3571.
- Chang YN, Zhang Y, Wang YJ, Wang LP, Duan H. Effect of hysteroscopy on the peritoneal dissemination of endometrial cancer cells: a meta-analysis. *Fertil Steril* 2011;**96**:957–961.
- Chen WC, Hsu LT, Huang YT, Pan YB, Ueng SH, Chou HH, Chang TC. Prediction of myometrial invasion in stage I endometrial cancer by MRI: the influence of surgical diagnostic procedure. *Cancers (Basel)* 2021;**13**:3275.
- Chen M, Jin Y, Li Y, Bi Y, Shan Y, Pan L. Oncologic and reproductive outcomes after fertility-sparing management with oral progestin for women with complex endometrial hyperplasia and endometrial cancer. *Int J Gynaecol Obstet* 2016;**132**:34–38.
- Cho A, Lee SW, Park JY, Kim DY, Suh DS, Kim JH, Kim YM, Kim YT. Continued medical treatment for persistent early endometrial cancer in young women. *Gynecol Oncol* 2021;**160**:413–417.
- Christensen JW, Dueholm M, Hansen ES, Marinovskij E, Lundorf E, Ortoft G. Assessment of myometrial invasion in endometrial cancer using three-dimensional ultrasound and magnetic resonance imaging. *Acta Obstet Gynecol Scand* 2016;**95**:55–64.
- Chung YS, Woo HY, Lee JY, Park E, Nam EJ, Kim S, Kim SW, Kim YT. Mismatch repair status influences response to fertility-sparing treatment of endometrial cancer. *Am J Obstet Gynecol* 2021;**224**: 370.1–370.13.
- Clark TJ, Voit D, Gupta JK, Hyde C, Song F, Khan KS. Accuracy of hysteroscopy in the diagnosis of endometrial cancer and hyperplasia: a systematic quantitative review. *JAMA* 2002;**288**:1610–1621.
- Concin N, Creutzberg CL, Vergote I, Cibula D, Mirza MR, Marnitz S, Ledermann JA, Bosse T, Chargari C, Fagotti A et al. ESGO/ESTRO/ESP Guidelines for the management of patients with endometrial carcinoma. *Virchows Arch* 2021a;**478**:153–190.
- Concin N, Matias-Guiu X, Vergote I, Cibula D, Mirza MR, Marnitz S, Ledermann J, Bosse T, Chargari C, Fagotti A et al. ESGO/ESTRO/ESP guidelines for the management of patients with endometrial carcinoma. *Int J Gynecol Cancer* 2021b;**31**:12–39.
- Concin N, Matias-Guiu X, Vergote I, Cibula D, Mirza MR, Marnitz S, Ledermann J, Bosse T, Chargari C, Fagotti A et al. ESGO/ESTRO/ESP guidelines for the management of patients with endometrial carcinoma. *Radiother Oncol* 2021c;**154**:327–353.
- Corrado G, Marchetti C, Trozzi R, Scambia G, Fagotti A. Fertility preservation in patients with BRCA mutations or Lynch syndrome. *Int J Gynecol Cancer* 2021;**31**:332–338.
- Costas T, Belda R, Alcazar JL. Transvaginal three-dimensional ultrasound for preoperative assessment of myometrial invasion in patients with endometrial cancer: a systematic review and meta-analysis. *Med Ultrason* 2022;**24**:77–84.
- Cubo-Abert M, Diaz-Feijoo B, Bradbury M, Rodriguez-Mias NL, Vera M, Perez-Hoyos S, Gomez-Cabeza JJ, Gil-Moreno A. Diagnostic performance of transvaginal ultrasound and magnetic resonance imaging for preoperative evaluation of low-grade endometrioid endometrial carcinoma: prospective comparative study. *Ultrasound Obstet Gynecol* 2021;**58**:469–475.
- Di Spiezio Sardo A, De Angelis MC, Della Corte L, Carugno J, Zizolfi B, Guadagno E, Gencarelli A, Cecchi E, Simoncini T, Bifulco G et al. Should endometrial biopsy under direct hysteroscopic visualization using the grasp technique become the new gold standard for the preoperative evaluation of the patient with endometrial cancer? *Gynecol Oncol* 2020;**158**:347–353.
- Di Spiezio Sardo A, Saccone G, Carugno J, Pacheco LA, Zizolfi B, Haimovich S, Clark TJ. Endometrial biopsy under direct hysteroscopic visualisation versus blind endometrial sampling for the diagnosis of endometrial hyperplasia and cancer: systematic review and meta-analysis. *Facts Views Vis ObGyn* 2022;**14**:103–110.

- Dominguez-Valentin M, Sampson JR, Seppälä TT, ten Broeke SW, Plazzer J-P, Nakken S, Engel C, Aretz S, Jenkins MA, Sunde L et al. Cancer risks by gene, age, and gender in 6350 carriers of pathogenic mismatch repair variants: findings from the Prospective Lynch Syndrome Database. *Genet Med* 2020;**22**:15–25.
- Dyer BA, Feng CH, Eskander R, Sharabi AB, Mell LK, McHale M, Mayadev JS. Current status of clinical trials for cervical and uterine cancer using immunotherapy combined with radiation. *Int J Radiat Oncol Biol Phys* 2021;**109**:396–412.
- Dykewicz CA; American Society of Blood and Marrow Transplantation. Summary of the guidelines for preventing opportunistic infections among hematopoietic stem cell transplant recipients. *Clin Infect Dis* 2001;**33**:139–144.
- Emons G, Grundker C. The role of gonadotropin-releasing hormone (GnRH) in endometrial cancer. *Cells* 2021;**10**:292.
- Falcone F, Laurelli G, Losito S, Di Napoli M, Granata V, Greggi S. Fertility preserving treatment with hysteroscopic resection followed by progestin therapy in young women with early endometrial cancer. *J Gynecol Oncol* 2017;**28**:e2.
- Falcone F, Leone Roberti Maggiore U, Di Donato V, Perrone AM, Frigerio L, Bifulco G, Polterauer S, Casadio P, Cormio G, Masciullo V et al. Fertility-sparing treatment for intramucous, moderately differentiated, endometrioid endometrial cancer: a Gynecologic Cancer Inter-Group (GCIg) study. *J Gynecol Oncol* 2020;**31**:e74.
- Falcone F, Normanno N, Losito NS, Scognamiglio G, Esposito Abate R, Chicchinelli N, Casella G, Laurelli G, Scaffa C, Greggi S. Application of the Proactive Molecular Risk Classifier for Endometrial Cancer (ProMisE) to patients conservatively treated: Outcomes from an institutional series. *Eur J Obstet Gynecol Reprod Biol* 2019;**240**:220–225.
- Fang F, Xu H, Wu L, Hu L, Liu Y, Li Y, Zhang C. LNG-IUS combined with progesterone ameliorates endometrial thickness and pregnancy outcomes of patients with early-stage endometrial cancer or atypical hyperplasia. *Am J Transl Res* 2021;**13**:5412–5419.
- Fan Z, Li H, Hu R, Liu Y, Liu X, Gu L. Fertility-preserving treatment in young women with grade I presumed stage IA endometrial adenocarcinoma: a meta-analysis. *Int J Gynecol Cancer* 2018;**28**:385–393.
- Fan Y, Li X, Wang J, Wang Y, Tian L, Wang J. Analysis of pregnancy-associated factors after fertility-sparing therapy in young women with early stage endometrial cancer or atypical endometrial hyperplasia. *Reprod Biol Endocrinol* 2021;**19**:118.
- Ferrandina G, Zannoni GF, Gallotta V, Foti E, Mancuso S, Scambia G. Progression of conservatively treated endometrial carcinoma after full term pregnancy: a case report. *Gynecol Oncol* 2005;**99**:215–217.
- Floyd JL, Campbell S, Rauh-Hain JA, Woodard T. Fertility preservation in women with early-stage gynecologic cancer: optimizing oncologic and reproductive outcomes. *Int J Gynecol Cancer* 2021;**31**:345–351.
- Fruhauf F, Zikan M, Semeradova I, Dunder P, Nemejcova K, Dusek L, Cibula D, Fischerova D. The diagnostic accuracy of ultrasound in assessment of myometrial invasion in endometrial cancer: subjective assessment versus objective techniques. *Biomed Res Int* 2017;**2017**:1318203.
- Fukui Y, Taguchi A, Adachi K, Sato M, Kawata A, Tanikawa M, Sone K, Mori M, Nagasaka K, Matsumoto Y et al. Polycystic ovarian morphology may be a positive prognostic factor in patients with endometrial cancer who achieved complete remission after fertility-sparing therapy with progestin. *Asian Pac J Cancer Prev* 2017;**18**:3111–3116.
- Gallo A, Catena U, Saccone G, Di Spiezio Sardo A. Conservative surgery in endometrial cancer. *J Clin Med* 2021;**11**:183.
- Garcia TS, Appel M, Rivero R, Kliemann L, Wender MC. Agreement between preoperative endometrial sampling and surgical specimen findings in endometrial carcinoma. *Int J Gynecol Cancer* 2017;**27**:473–478.
- Garzon S, Uccella S, Zorzato PC, Bosco M, Franchi MP, Student V, Mariani A. Fertility-sparing management for endometrial cancer: review of the literature. *Minerva Med* 2021;**112**:55–69.
- Gastón B, Muruzábal JC, Lapeña S, Modroño A, Guarch R, García De Eulate I, Alcázar JL. Transvaginal Ultrasound Versus Magnetic Resonance Imaging for Assessing Myometrial Infiltration in Endometrioid Low Grade Endometrial Cancer. *J of Ultrasound Medicine* 2022;**41**:335–342.
- Giampaolino P, Di Spiezio Sardo A, Mollo A, Raffone A, Travaglio A, Boccellino A, Zizolfi B, Insabato L, Zullo F, De Placido G et al. Hysteroscopic endometrial focal resection followed by levonorgestrel intrauterine device insertion as a fertility-sparing treatment of atypical endometrial hyperplasia and early endometrial cancer: a retrospective study. *J Minim Invasive Gynecol* 2019;**26**:648–656.
- Gil RT, Cunha TM, Horta M, Alves I. The added value of diffusion-weighted imaging in the preoperative assessment of endometrial cancer. *Radiol Bras* 2019;**52**:229–236.
- Goel G, Rajanbabu A, Sandhya CJ, Nair IR. A prospective observational study evaluating the accuracy of MRI in predicting the extent of disease in endometrial cancer. *Indian J Surg Oncol* 2019;**10**:220–224.
- Goldstein SR. Modern evaluation of the endometrium. *Obstet Gynecol* 2010;**116**:168–176.
- Gonthier C, Walker F, Luton D, Yazbeck C, Madelenat P, Koskas M. Impact of obesity on the results of fertility-sparing management for atypical hyperplasia and grade I endometrial cancer. *Gynecol Oncol* 2014;**133**:33–37.
- Grevenkamp F, Kommos F, Lax S, Fend F, Wallwiener D, Schonfisch B, Kramer B, Brucker SY, Taran FA, Staebler A et al. Second opinion expert pathology in endometrial cancer: potential clinical implications. *Int J Gynecol Cancer* 2017;**27**:289–296.
- Gu H, Li J, Gu Y, Tu H, Zhou Y, Liu J. Survival impact of ovarian preservation on women with early-stage endometrial cancer: a systematic review and meta-analysis. *Int J Gynecol Cancer* 2017;**27**:77–84.
- Guillon S, Popescu N, Phelippeau J, Koskas M. A systematic review and meta-analysis of prognostic factors for remission in fertility-sparing management of endometrial atypical hyperplasia and adenocarcinoma. *Int J Gynaecol Obstet* 2019;**146**:277–288.
- Gunderson CC, Fader AN, Carson KA, Bristow RE. Oncologic and reproductive outcomes with progestin therapy in women with endometrial hyperplasia and grade I adenocarcinoma: a systematic review. *Gynecol Oncol* 2012;**125**:477–482.
- Guo Y, Wang P, Wang P, Gao W, Li F, Yang X, Ni H, Shen W, Guo Z. Myometrial invasion and overall staging of endometrial carcinoma: assessment using fusion of T2-weighted magnetic



- resonance imaging and diffusion-weighted magnetic resonance imaging. *Onco Targets Ther* 2017;**10**:5937–5943.
- Hardiman P, Pillay OC, Atiomo W. Polycystic ovary syndrome and endometrial carcinoma. *Lancet* 2003;**361**:1810–1812.
- Herrera Cappelletti E, Humann J, Torrejón R, Gambadauro P. Chances of pregnancy and live birth among women undergoing conservative management of early-stage endometrial cancer: a systematic review and meta-analysis. *Human Reproduction Update* 2022;**28**:282–295.
- Hu TWY, Li L, Yang E, Nie D, Li ZY. Molecular expression characteristics confirm the malignancy concealed by morphological alterations in endometrial cancer after fertility-preserving treatment. *Arch Gynecol Obstet* 2019;**299**:1673–1682.
- Hwang JY, Kim DH, Bae HS, Kim ML, Jung YW, Yun BS, Seong SJ, Shin E, Kim MK. Combined oral medroxyprogesterone/levonorgestrel-intrauterine system treatment for women with grade 2 stage IA endometrial cancer. *Int J Gynecol Cancer* 2017;**27**:738–742.
- Jeon YT, Park IA, Kim YB, Kim JW, Park NH, Kang SB, Lee HP, Song YS. Steroid receptor expressions in endometrial cancer: clinical significance and epidemiological implication. *Cancer Lett* 2006;**239**:198–204.
- Jónsdóttir B, Marcickiewicz J, Borgfeldt C, Bjurberg M, Dahm-Kähler P, Flöter-Rådestad A, Hellman K, Holmberg E, Kjølhedde P, Rosenberg P *et al*. Preoperative and intraoperative assessment of myometrial invasion in endometrial cancer—a Swedish Gynecologic Cancer Group (SweGCG) study. *Acta Obstet Gynecol Scand* 2021;**100**:1526–1533.
- Kalogera E, Dowdy SC, Bakkum-Gamez JN. Preserving fertility in young patients with endometrial cancer: current perspectives. *Int J Womens Health* 2014;**6**:691–701.
- Karnezis AN, Leung S, Magrill J, McConechy MK, Yang W, Chow C, Kobel M, Lee CH, Huntsman DG, Talhouk A *et al*. Evaluation of endometrial carcinoma prognostic immunohistochemistry markers in the context of molecular classification. *J Pathol Clin Res* 2017;**3**:279–293.
- Kelly RA, Contos GT, Walker CA, Ayoola-Adeola M, Kim S, Winer IS. Hysteroscopic morcellation in endometrial cancer diagnosis: increased risk? *J Minim Invasive Gynecol* 2021;**28**:1625–1632.
- Kendall BS, Ronnett BM, Isacson C, Cho KR, Hedrick L, Diener-West M, Kurman RJ. Reproducibility of the diagnosis of endometrial hyperplasia, atypical hyperplasia, and well-differentiated carcinoma. *Am J Surg Pathol* 1998;**22**:1012–1019.
- Kim SH, Kim HD, Song YS, Kang SB, Lee HP. Detection of deep myometrial invasion in endometrial carcinoma: comparison of transvaginal ultrasound, CT, and MRI. *J Comput Assist Tomogr* 1995;**19**:766–772.
- Kim SR, van der Zanden C, Ikiz H, Kuzelijevic B, Havelock J, Kwon JS. Fertility-sparing management using progestin for young women with endometrial cancer from a population-based study. *J Obstet Gynaecol Can* 2018;**40**:328–333.
- Kleine W, Maier T, Geyer H, Pfeleiderer A. Estrogen and progesterone receptors in endometrial cancer and their prognostic relevance. *Gynecol Oncol* 1990;**38**:59–65.
- Knez J, Al Mahdawi L, Takac I, Sobocan M. The perspectives of fertility preservation in women with endometrial cancer. *Cancers (Basel)* 2021;**13**:602.
- Kohn JR, Katebi Kashi P, Acosta-Torres S, Beavis AL, Christianson MS. Fertility-sparing surgery for patients with cervical, endometrial, and ovarian cancers. *J Minim Invasive Gynecol* 2021;**28**:392–402.
- Kommos S, McConechy MK, Kommos F, Leung S, Bunz A, Magrill J, Britton H, Grevenkamp F, Karnezis A, Yang W *et al*. Final validation of the ProMisE molecular classifier for endometrial carcinoma in a large population-based case series. *Ann Oncol* 2018;**29**:1180–1188.
- Koskas M, Uzan J, Luton D, Rouzier R, Darai E. Prognostic factors of oncologic and reproductive outcomes in fertility-sparing management of endometrial atypical hyperplasia and adenocarcinoma: systematic review and meta-analysis. *Fertil Steril* 2014;**101**:785–794.
- Kothari R, Seamon L, Cohn D, Fowler J, O'Malley DM. Stage IV endometrial cancer after failed conservative management: a case report. *Gynecol Oncol* 2008;**111**:579–582.
- Kurnit KC, Kim GN, Fellman BM, Urbauer DL, Mills GB, Zhang W, Broaddus RR. CTNNB1 (beta-catenin) mutation identifies low grade, early stage endometrial cancer patients at increased risk of recurrence. *Mod Pathol* 2017;**30**:1032–1041.
- La Russa M, Zapardiel I, Halaska MJ, Zalewski K, Laky R, Dursun P, Lindquist D, Sukhin V, Polterauer S, Biliatis I. Conservative management of endometrial cancer: a survey amongst European clinicians. *Arch Gynecol Obstet* 2018;**298**:373–380.
- Lago V, Martin B, Ballesteros E, Cardenas-Rebollo JM, Minig L. Tumor grade correlation between preoperative biopsy and final surgical specimen in endometrial cancer: the use of different diagnostic methods and analysis of associated factors. *Int J Gynecol Cancer* 2018;**28**:1258–1263.
- Lax SF, Kurman RJ, Pizer ES, Wu L, Ronnett BM. A binary architectural grading system for uterine endometrial endometrioid carcinoma has superior reproducibility compared with FIGO grading and identifies subsets of advance-stage tumors with favorable and unfavorable prognosis. *Am J Surg Pathol* 2000;**24**:1201–1208.
- Leon-Castillo A, Gilvazquez E, Nout R, Smit VT, McAlpine JN, McConechy M, Kommos S, Brucker SY, Carlson JW, Epstein E *et al*. Clinicopathological and molecular characterisation of 'multiple-classifier' endometrial carcinomas. *J Pathol* 2020;**250**:312–322.
- Li M, Guo T, Cui R, Feng Y, Bai H, Zhang Z. Weight control is vital for patients with early-stage endometrial cancer or complex atypical hyperplasia who have received progestin therapy to spare fertility: a systematic review and meta-analysis. *Cancer Manag Res* 2019;**11**:4005–4021.
- Lin G, Huang YT, Chao A, Lin YC, Yang LY, Wu RC, Lu HY, Ng SH, Ng KK, Lai CH. Endometrial cancer with cervical stromal invasion: diagnostic accuracy of diffusion-weighted and dynamic contrast enhanced MR imaging at 3T. *Eur Radiol* 2017;**27**:1867–1876.
- Lucchini SM, Esteban A, Nigra MA, Palacios AT, Alzate-Granados JP, Borla HF. Updates on conservative management of endometrial cancer in patients younger than 45 years. *Gynecol Oncol* 2021;**161**:802–809.
- MacKintosh ML, Derbyshire AE, McVey RJ, Bolton J, Nickkho-Amiry M, Higgins CL, Kamieniorz M, Pemberton PW, Kirmani BH, Ahmed B *et al*. The impact of obesity and bariatric surgery on circulating and tissue biomarkers of endometrial cancer risk. *Int J Cancer* 2019;**144**:641–650.
- Manfredi R, Mirk P, Maresca G, Margariti PA, Testa A, Zannoni GF, Giordano D, Scambia G, Marano P. Local-regional staging of

- endometrial carcinoma: role of MR imaging in surgical planning. *Radiology* 2004;**231**:372–378.
- Masroor I, Rashid S, Afzal S, Sufian SN, Azeemuddin M. Diagnostic accuracy of pelvic MRI for determination of the cervical involvement in endometrial cancer. *J Coll Physicians Surg Pak* 2018;**28**:262–265.
- Mazzon I, Corrado G, Morricone D, Scambia G. Reproductive preservation for treatment of stage IA endometrial cancer in a young woman: hysteroscopic resection. *Int J Gynecol Cancer* 2005;**15**:974–978.
- Mitsuhashi A, Habu Y, Kobayashi T, Kawarai Y, Ishikawa H, Usui H, Shozu M. Long-term outcomes of progestin plus metformin as a fertility-sparing treatment for atypical endometrial hyperplasia and endometrial cancer patients. *J Gynecol Oncol* 2019;**30**:e90.
- Mitsuhashi A, Sato Y, Kiyokawa T, Koshizaka M, Hanaoka H, Shozu M. Phase II study of medroxyprogesterone acetate plus metformin as a fertility-sparing treatment for atypical endometrial hyperplasia and endometrial cancer. *Ann Oncol* 2016;**27**:262–266.
- Morice P, Leary A, Creutzberg C, Abu-Rustum N, Darai E. Endometrial cancer. *Lancet* 2016;**387**:1094–1108.
- Mutter GL, Monte NM, Neuberg D, Ferenczy A, Eng C. Emergence, involution, and progression to carcinoma of mutant clones in normal endometrial tissues. *Cancer Res* 2014;**74**:2796–2802.
- Nagar R, Peters T, Nagar H, McCluggage WG, Gupta M. Diagnostic accuracy in assessment of depth of myometrial invasion in low-grade endometrioid carcinoma: a 2 center comparative study by MRI and intraoperative assessment. *Int J Gynecol Pathol* 2021;**40**:495–500.
- Nakamura K, Banno K, Yanokura M, Iida M, Adachi M, Masuda K, Ueki A, Kobayashi Y, Nomura H, Hirasawa A et al. Features of ovarian cancer in Lynch syndrome (Review). *Mol Clin Oncol* 2014;**2**:909–916.
- Naqvi A, MacKintosh ML, Derbyshire AE, Tsakiroglou AM, Walker TDJ, McVey RJ, Bolton J, Fergie M, Bagley S, Ashton G et al. The impact of obesity and bariatric surgery on the immune microenvironment of the endometrium. *Int J Obes (Lond)* 2022;**46**:605–612.
- Narice BF, Delaney B, Dickson JM. Endometrial sampling in low-risk patients with abnormal uterine bleeding: a systematic review and meta-synthesis. *BMC Fam Pract* 2018;**19**:135.
- Novikova OV, Nosov VB, Panov VA, Novikova EG, Krasnopolskaya KV, Andreeva YY, Shevchuk AS. Live births and maintenance with levonorgestrel IUD improve disease-free survival after fertility-sparing treatment of atypical hyperplasia and early endometrial cancer. *Gynecol Oncol* 2021;**161**:152–159.
- Obermair A, Baxter E, Brennan DJ, McAlpine JN, Mueller J, Amant F, van Gent M, Coleman RL, Westin SN, Yates MS et al. Fertility-sparing treatment in early endometrial cancer: current state and future strategies. *Obstet Gynecol Sci* 2020;**63**:417–431.
- Okamura Y, Saito F, Takaishi K, Motohara T, Honda R, Ohba T, Katabuchi H. Polycystic ovary syndrome: early diagnosis and intervention are necessary for fertility preservation in young women with endometrial cancer under 35 years of age. *Reprod Med Biol* 2017;**16**:67–71.
- Ordi J, Bergeron C, Hardisson D, McCluggage WG, Hollema H, Felix A, Soslow RA, Oliva E, Tavassoli FA, Alvarado-Cabrero I et al. Reproducibility of current classifications of endometrial endometrioid glandular proliferations: further evidence supporting a simplified classification. *Histopathology* 2014;**64**:284–292.
- Park JY, Seong SJ, Kim TJ, Kim JW, Kim SM, Bae DS, Nam JH. Pregnancy outcomes after fertility-sparing management in young women with early endometrial cancer. *Obstet Gynecol* 2013;**121**:136–142.
- Peiretti M, Congiu F, Ricciardi E, Maniglio P, Mais V, Angioni S. Conservative treatment for well-differentiated endometrial cancer: when and why it should be considered in young women. *Ecancermedicalscience* 2019;**13**:892.
- Piatek S, Michalski W, Sobiczewski P, Bidzinski M, Szewczyk G. The results of different fertility-sparing treatment modalities and obstetric outcomes in patients with early endometrial cancer and atypical endometrial hyperplasia: case series of 30 patients and systematic review. *Eur J Obstet Gynecol Reprod Biol* 2021;**263**:139–147.
- Pineda L, Alcázar JL, Caparrós M, Mínguez JA, Idoate MA, Quiceno H, Solórzano JL, Jurado M. Agreement between preoperative transvaginal ultrasound and intraoperative macroscopic examination for assessing myometrial infiltration in low-risk endometrioid carcinoma. *Ultrasound Obstet Gynecol* 2016;**47**:369–373.
- Piotto M, Focchi GRA, Marques RM, Teixeira AMS, Goncalves WJ, Nicolau SM. Assessment of preoperative endometrial histopathological sampling as a predictor of final surgical pathology in endometrial cancer. *Rev Bras Ginecol Obstet* 2020;**42**:642–648.
- Puechl AM, Spinosa D, Berchuck A, Secord AA, Drury KE, Broadwater G, Wong J, Whitaker R, Devos N, Corcoran DL et al. Molecular classification to prognosticate response in medically managed endometrial cancers and endometrial intraepithelial neoplasia. *Cancers (Basel)* 2021;**13**:2847.
- Qin Y, Yu Z, Yang J, Cao D, Yu M, Wang Y, Shen K. Oral progestin treatment for early-stage endometrial cancer: a systematic review and meta-analysis. *Int J Gynecol Cancer* 2016;**26**:1081–1091.
- Raffone A, Catena U, Travaglino A, Masciullo V, Spadola S, Della Corte L, Piermattei A, Insabato L, Zannoni GF, Scambia G et al. Mismatch repair-deficiency specifically predicts recurrence of atypical endometrial hyperplasia and early endometrial carcinoma after conservative treatment: a multi-center study. *Gynecol Oncol* 2021;**161**:795–801.
- Raffone A, Travaglino A, Saccone G, Mollo A, De Placido G, Insabato L, Zullo F. Should progesterone and estrogen receptors be assessed for predicting the response to conservative treatment of endometrial hyperplasia and cancer? A systematic review and meta-analysis. *Acta Obstet Gynecol Scand* 2019;**98**:976–987.
- Ramshaw N, Narayansingh G. The implications of hysteroscopy in the updated guidelines on heavy menstrual bleeding from the UK National Institute for Health and Care Excellence (NICE). *Case Rep Womens Health* 2019;**22**:e00117.
- Ribeiro LM, Sasaki LMP, Silva AA, Souza ES, Oliveira Lyrio A, C M G Figueiredo A, Gottems LBD. Overweight, obesity and assisted reproduction: a systematic review and meta-analysis. *Eur J Obstet Gynecol Reprod Biol* 2022;**271**:117–127.
- Rodolakis A, Biliatis I, Morice P, Reed N, Mangler M, Kesic V, Denschlag D. European Society of Gynecological Oncology Task Force for Fertility Preservation: clinical recommendations for fertility-sparing management in young endometrial cancer patients. *Int J Gynecol Cancer* 2015;**25**:1258–1265.

- Rodriguez-Trujillo A, Martinez-Serrano MJ, Martinez-Roman S, Marti C, Bunesch L, Nicolau C, Pahisa J. Preoperative assessment of myometrial invasion in endometrial cancer by 3D ultrasound and diffusion-weighted magnetic resonance imaging: a comparative study. *Int J Gynecol Cancer* 2016;**26**:1105–1110.
- Roh HJ, Yoon HJ, Jeong DH, Lee TH, Kwon BS, Suh DS, Kim KH. Prognostic factors of oncologic outcomes after fertility-preservative management with progestin in early-stage of endometrial cancer. *J Res Med Sci* 2021;**26**:48.
- Ryan NAJ, McMahon R, Tobi S, Snowsill T, Esquibel S, Wallace AJ, Bunstone S, Bowers N, Mosneag IE, Kitson SJ et al. The proportion of endometrial tumours associated with Lynch syndrome (PETALS): a prospective cross-sectional study. *PLoS Med* 2020;**17**: e1003263.
- Ryan NAJ, Morris J, Green K, Laloo F, Woodward ER, Hill J, Crosbie EJ, Evans DG. Association of mismatch repair mutation with age at cancer onset in lynch syndrome: implications for stratified surveillance strategies. *JAMA Oncol* 2017;**3**:1702–1706.
- Sanchez MF, Causa Andrieu PI, Latapie C, Saez Perrotta MC, Napoli N, Perrotta M, Chacon CRB, Wernicke A. Diagnostic yield of magnetic resonance imaging and intraoperative frozen section in the determination of deep myometrial invasion in endometrial cancer. *Radiologia (Engl Ed)* 2019;**61**:315–323.
- Sanderson PA, Critchley HO, Williams AR, Arends MJ, Saunders PT. New concepts for an old problem: the diagnosis of endometrial hyperplasia. *Hum Reprod Update* 2017;**23**:232–254.
- Scholten AN, Smit VT, Beerman H, van Putten WL, Creutzberg CL. Prognostic significance and interobserver variability of histologic grading systems for endometrial carcinoma. *Cancer* 2004;**100**: 764–772.
- Shan W, Wu P, Yang B, Zhang H, Sun L, Lv Q, Luo X, Cheng Y, Zhu Q, Chen X. Conservative management of grade 2 stage IA endometrial carcinoma and literature review. *J Obstet Gynaecol Res* 2021;**47**:984–991.
- Shao R, Li X, Billig H. Promising clinical practices of metformin in women with PCOS and early-stage endometrial cancer. *BBA Clin* 2014;**2**:7–9.
- Shim SH, Chae SH, So KA, Lee SJ, Lee JY, Kim TJ, Han ES, Kang SB. Optimal duration of fertility-sparing hormonal treatment for early-stage endometrioid endometrial cancer. *Gynecol Oncol* 2021;**161**: 810–816.
- Sobocan M, Ogrizek AM, Ledinek T, Takac I, Knez J. Importance of pre-operative ultrasound examination and pathological tumour evaluation in the management of women with endometrial cancer. *Eur J Obstet Gynecol Reprod Biol* 2021;**257**:121–126.
- Soslow RA, Tornos C, Park KJ, Malpica A, Matias-Guiu X, Oliva E, Parkash V, Carlson J, McCluggage WG, Gilks CB. Endometrial carcinoma diagnosis: use of FIGO grading and genomic subcategories in clinical practice: recommendations of the International Society of Gynecological Pathologists. *Int J Gynecol Pathol* 2019;**38**(Suppl 1):S64–S74.
- Stelloo E, Nout RA, Osse EM, Jurgenliemk-Schulz IJ, Jobsen JJ, Lutgens LC, van der Steen-Banasik EM, Nijman HW, Putter H, Bosse T et al. Improved risk assessment by integrating molecular and clinicopathological factors in early-stage endometrial cancer-combined analysis of the PORTEC cohorts. *Clin Cancer Res* 2016;**22**:4215–4224.
- Sundar S, Balega J, Crosbie E, Drake A, Edmondson R, Fotopoulou C, Gallos I, Ganesan R, Gupta J, Johnson N et al. BGCS uterine cancer guidelines: recommendations for practice. *Eur J Obstet Gynecol Reprod Biol* 2017;**213**:71–97.
- Sung H, Ferlay J, Siegel RL, Laversanne M, Soerjomataram I, Jemal A, Bray F. Global cancer statistics 2020: GLOBOCAN estimates of incidence and mortality worldwide for 36 cancers in 185 countries. *CA Cancer J Clin* 2021;**71**:209–249.
- Talhok A, McConechy MK, Leung S, Li-Chang HH, Kwon JS, Melnyk N, Yang W, Senz J, Boyd N, Karnezis AN et al. A clinically applicable molecular-based classification for endometrial cancers. *Br J Cancer* 2015;**113**:299–310.
- Talhok A, McConechy MK, Leung S, Yang W, Lum A, Senz J, Boyd N, Pike J, Anglesio M, Kwon JS et al. Confirmation of ProMisE: a simple, genomics-based clinical classifier for endometrial cancer. *Cancer* 2017;**123**:802–813.
- Tock S, Jadoul P, Squifflet JL, Marbaix E, Baurain JF, Luyckx M. Fertility sparing treatment in patients with early stage endometrial cancer, using a combination of surgery and GnRH agonist: a monocentric retrospective study and review of the literature. *Front Med (Lausanne)* 2018;**5**:240.
- Tong X, Wu X, Zhang Q. Value of preoperative staging of endometrial carcinoma with contrast-enhanced ultrasonography: A PRISMA compliant meta-analysis. *Medicine (Baltimore)* 2021;**100**:e25434.
- Travaglino A, Raffone A, Saccone G, Insabato L, Mollo A, De Placido G, Zullo F. Immunohistochemical predictive markers of response to conservative treatment of endometrial hyperplasia and early endometrial cancer: a systematic review. *Acta Obstet Gynecol Scand* 2019;**98**:1086–1099.
- Trimble CL, Kauderer J, Zaino R, Silverberg S, Lim PC, Burke JJ 2nd, Alberts D, Curtin J. Concurrent endometrial carcinoma in women with a biopsy diagnosis of atypical endometrial hyperplasia: a Gynecologic Oncology Group study. *Cancer* 2006;**106**:812–819.
- Ushijima K, Yahata H, Yoshikawa H, Konishi I, Yasugi T, Saito T, Nakanishi T, Sasaki H, Saji F, Iwasaka T et al. Multicenter phase II study of fertility-sparing treatment with medroxyprogesterone acetate for endometrial carcinoma and atypical hyperplasia in young women. *J Clin Oncol* 2007;**25**:2798–2803.
- van Weelden WJ, Massuger L, Pijnenborg JMA, Romano A. Anti-estrogen treatment in endometrial cancer: a systematic review. *Front Oncol* 2019;**9**:359.
- Vaugon M, Peigné M, Phelippeau J, Gonthier C, Koskas M. IVF impact on the risk of recurrence of endometrial adenocarcinoma after fertility-sparing management. *Reprod Biomed Online* 2021;**43**: 495–502.
- Wang LJ, Tseng YJ, Wee NK, Low JJH, Tan CH. Diffusion-weighted imaging versus dynamic contrast-enhanced imaging for pre-operative diagnosis of deep myometrial invasion in endometrial cancer: a meta-analysis. *Clin Imaging* 2021;**80**:36–42.
- Wang Y, Yu M, Yang JX, Cao DY, Yuan Z, Zhou HM, Zhang Y, Li L, Shen K, Wu H. Prolonged conservative treatment in patients with recurrent endometrial cancer after primary fertility-sparing therapy: 15-year experience. *Int J Clin Oncol* 2019;**24**:712–720.
- Wei J, Zhang W, Feng L, Gao W. Comparison of fertility-sparing treatments in patients with early endometrial cancer and atypical complex hyperplasia: a meta-analysis and systematic review. *Medicine (Baltimore)* 2017;**96**:e8034.

- World Health Organization. GLOBOCAN 2020: Estimated Cancer Incidence, Mortality and Prevalence Worldwide in 2020. 2020. <https://gco.iarc.fr/today/data/factsheets/cancers/24-Corpus-uteri-fact-sheet.pdf> (07 March 2022, date last accessed).
- Xu X, Li N, Chen Y, Ouyang H, Zhao X, Zhou J. Diagnostic efficacy of MRI for pre-operative assessment of ovarian malignancy in endometrial carcinoma: a decision tree analysis. *Magn Reson Imaging* 2019;**57**:285–292.
- Yang LY, Siow TY, Lin YC, Wu RC, Lu HY, Chiang HJ, Ho CY, Huang YT, Huang YL, Pan YB et al. Computer-aided segmentation and machine learning of integrated clinical and diffusion-weighted imaging parameters for predicting lymph node metastasis in endometrial cancer. *Cancers (Basel)* 2021;**13**:1406.
- Yang T, Tian S, Li Y, Tian X, Wang W, Zhao J, Pei M, Zhao M, Wang L, Quan S et al. Magnetic resonance imaging (MRI) and three-dimensional transvaginal ultrasonography scanning for preoperative assessment of high risk in women with endometrial cancer. *Med Sci Monit* 2019;**25**:2024–2031.
- Yen TT, Miyamoto T, Asaka S, Chui MH, Wang Y, Lin SF, Stone RL, Fader AN, Asaka R, Kashima H et al. Loss of ARID1A expression in endometrial samplings is associated with the risk of endometrial carcinoma. *Gynecol Oncol* 2018;**150**:426–431.
- Yildirim N, Saatli B, Kose S, Sancar C, Ulukus C, Koyuncuoglu M, Saygili U, Obuz F. Predictability of myometrial, lower uterine segment and cervical invasion with 3D transvaginal ultrasonography and magnetic resonance imaging in endometrial cancer patients: a prospective cohort study. *Med Ultrason* 2018;**20**:348–354.
- Yu M, Wang Y, Yuan Z, Zong X, Huo X, Cao DY, Yang JX, Shen K. Fertility-sparing treatment in young patients with grade 2 presumed stage IA endometrioid endometrial adenocarcinoma. *Front Oncol* 2020;**10**:1437.
- Zakhour M, Cohen JG, Gibson A, Walts AE, Karimian B, Baltayan A, Aoyama C, Garcia L, Dhaliwal SK, Elashoff D et al. Abnormal mismatch repair and other clinicopathologic predictors of poor response to progestin treatment in young women with endometrial complex atypical hyperplasia and well-differentiated endometrial adenocarcinoma: a consecutive case series. *BJOG* 2017;**124**:1576–1583.
- Zapardiel I, Cruz M, Diestro MD, Requena A, Garcia-Velasco JA. Assisted reproductive techniques after fertility-sparing treatments in gynaecological cancers. *Hum Reprod Update* 2016;**22**:281–305.
- Zhang Y, Li D, Yan Q, Song X, Tian W, Wang Y, Teng F, Wei L, Wang J, Zhang H et al. Weight loss improves pregnancy and livebirth outcomes in young women with early-stage endometrial cancer and atypical hyperplasia. *Cancer Manag Res* 2021;**13**:5711–5722.
- Zhang Q, Qi G, Kanis MJ, Dong R, Cui B, Yang X, Kong B. Comparison among fertility-sparing therapies for well differentiated early-stage endometrial carcinoma and complex atypical hyperplasia. *Oncotarget* 2017;**8**:57642–57653.
- Zhang Y, Zhao D, Gong C, Zhang F, He J, Zhang W, Zhao Y, Sun J. Prognostic role of hormone receptors in endometrial cancer: a systematic review and meta-analysis. *World J Surg Oncol* 2015;**13**:208.
- Zhou S, Xu Z, Yang B, Guan J, Shan W, Shi Y, Chen X. Characteristics of progestin-insensitive early stage endometrial cancer and atypical hyperplasia patients receiving second-line fertility-sparing treatment. *J Gynecol Oncol* 2021;**32**:e57.