Department of Human Genetics,

MRC Unit for

D Vilioen

R Ramesar

Correspondence to

Inherited Skeletal

Disorders, University of Cape Town Medical

School, South Africa.

Dr Viljoen, Department of Human Genetics, University of Cape Town Medical School, Observatory 7925, South Africa.

Received 7 August 1991.

Revised version accepted 14 October 1991.

Evidence for paternal imprinting in familial Beckwith-Wiedemann syndrome

Denis Viljoen, Rajkumar Ramesar

Abstract

A previously unreported family in which seven members in two generations have Beckwith-Wiedemann syndrome (BWS) is documented. Paternal imprinting of the gene responsible for BWS is involved as the mechanism responsible for the aberrant inheritance pattern in this kindred. A review of published reports showed 27 previously published pedigrees with two or more affected subjects with BWS. Paternal imprinting would explain the non-mendelian inheritance of BWS in all but four kindreds. The latter families are examined in more detail and in only one example is the evidence against imprinting totally unexplained.

Beckwith-Wiedemann syndrome (BWS) is characterised by variable clinical manifestations consisting of gigantism, macroglossia, exomphalos, visceromegaly, hemihypertrophy, earlobe grooves or pits, and occasional hypoglycaemia. Pathological features include hypertrophy or dysplasia of the islet cells of the pancreas, adrenal cortex, kidney, and liver, and a tendency to develop embryonal tumours.¹ Several hundred cases of BWS have been reported, most of which have occurred sporadically. At least 27 kindreds with BWS have been published where two or more subjects are affected.²⁻²³

In familial BWS the mode of inheritance is uncertain and various proposals include autosomal recessive,¹¹²⁰²⁴ autosomal dominant,²²¹²⁵ multifactorial,²²²⁶²⁷ and autosomal dominant sex dependent inheritance.¹⁴ Chromosomal duplications of the 11p15.4 region have also been associated with the BWS phenotype,²⁸ as have persons with 11p11 and 11p13 deletions.²⁹³⁰

Genetic imprinting has recently been implicated in the irregular inheritance patterns

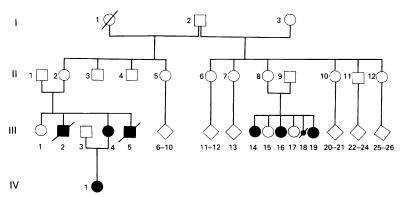

Figure 1 Pedigree of South African kindred with familial BWS.

found in several disorders.^{31 32} It can be defined as the functional difference between maternally and paternally derived chromosomes or their constituent parts. Imprinting may manifest through differential patterns of methylation and this mechanism is thought to account for the phenotypic differences in Prader-Willi and Angelman syndromes³¹ and for the phenomenon of 'normal transmitting males' in the fragile X syndrome.³² Genetic imprinting has been proposed to explain the non-mendelian pattern of inheritance in familial BWS.^{31 33}

We describe a further family in which seven subjects in two generations have BWS. In addition, 27 previously published pedigrees of familial BWS have been reviewed and concordance with the imprinting hypothesis has been found in all except four kindreds. The case for imprinting in such families is discussed in this paper.

Family study

The pedigree of the family under investigation is illustrated in fig 1. Two phenotypically normal half sisters (patients II.2 and II.8) who have a common father (I.2) have each produced three offspring with the characteristic clinical manifestations of BWS. Two affected boys (III.2 and III.5) died in early infancy. They showed conclusive evidence of the disorder at necropsy. The remaining five affected relatives are all female, the oldest of whom (III.4) has had a daughter with BWS. The latter pregnancy was carefully monitored and prenatal diagnosis based on the ultrasonographic findings was performed and has been previously reported.²⁵

The clinical manifestations of seven affected subjects are summarised in the table. The features most frequently found were macrosomia, macroglossia, and umbilical hernia. Creased ear lobes were evident in a few subjects, but ear lobe pits, omphalocele, hemihypertrophy, and hypoglycaemia were not features in our patients. Visceromegaly was noted in infancy but like hypertrophy of the tongue, these features became less pronounced in late childhood and reverted to normal in early adolescence. The clinical manifestations of patients III.4 (as an infant) and III.14, III.16, and III.19 are shown in figs 2 and 3, respectively.

Discussion

Seven members of the kindred described in this paper undoubtedly have BWS, with severe macroglossia representing the most

Clinical manifestations of BWS patients.

Pedigree No	Sex	Birth weight (g)	Age at examination	Height (cm)	Umbilical anomaly	Macroglossia	Ear lobe	Other features
III.2	м	3765	Died at 5 days	46	+	+ +	_	Septicaemia, kernicterus
III.4	F	4886	21 y	179	+	+	+	Gigantism, typical facies
III.5	М	1540	Stillborn at 28/52 gestation	-	+	+	-	-
III.14	F	4540	16 y	169	-	+	+	Typical facies
III.16	F	4800	10 y	177	-	+	+	Gigantism, typical facies
III.19	F	5300	5 w	64.5	+	+ +	+	Tucics
IV.1	F	5300	18 mth	87	+	+ +	+	Typical facies, gigantism

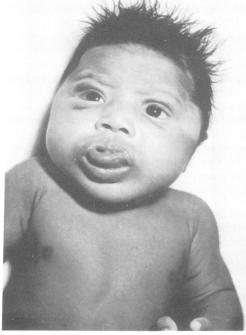

Figure 2 Patient III.4 as a neonate with signs of BWS.



Figure 3 Three sisters (patients III.14, III.16, and III.19) with the typical facies of BWS.

consistent clinical manifestation. The additional features of macrosomia, high birth weight, umbilical anomalies, creased ear lobes, and gigantism clinch the diagnosis. No instances of omphalocele, hemihypertrophy, or hypoglycaemia were recorded. The intrauterine ultrasonographic appearances of patient IV.1, which have been previously reported,²⁵ included visceromegaly affecting the liver and kidneys, macrosomia, and macroglossia.

Difficulty was experienced in providing genetic counselling to this kindred, as the disorder appeared to be segregating as an irregular dominant trait. A computerised search of medical publications was made in order to gain insight into estimations of genetic risk for future pregnancies. Twenty-seven previously published pedigrees of familial BWS were elicited in which two or more subjects were affected. These are depicted in fig 4 and the separate kindreds labelled from A to W. Isolated twin pregnancies were not included for analysis.

Several different descriptions of inheritance patterns in BWS have been reported previously. The original suggestion of autosomal recessive inheritance of Wiedemann²⁰ and Beckwith²⁴ was supported by subsequent reports.¹¹ Several authors²³⁸¹²¹⁴ ascribed an autosomal dominant mechanism to BWS while multifactorial inheritance may have played a role in families described by Wiedemann,²⁷ Gardner,²² and Berry *et al.*²⁶ Niikawa *et al.*² in a review of previously published pedigrees, strongly favoured autosomal dominant inheritance with variable expressivity to account for the inheritance anomalies.

Lubinsky *et al*¹⁴ proposed that autosomal dominant sex linked transmission could account for the inheritance pattern. These investigators postulated a 'two mutation' hypothesis in which the first mutation is transmitted in a dominant fashion and could involve a person of either sex, but who was phenotypically normal. The second mutation only occurred in the offspring of normal female carriers and the possibility of 'ovum mediated' expression of the disorder was hypothesised. Until recently, the 'two mutation' theory was generally accepted as the most probable explanation of the aberrant inheritance pattern in BWS.

Another rare association with BWS is duplication of the chromosome 11p15.5 region. The defect has been shown cytogenetically^{28-30 34 35} and by molecular means.^{33 36} Deletions of the 11p11²⁹ and 11p13 regions³⁰ have

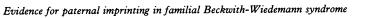

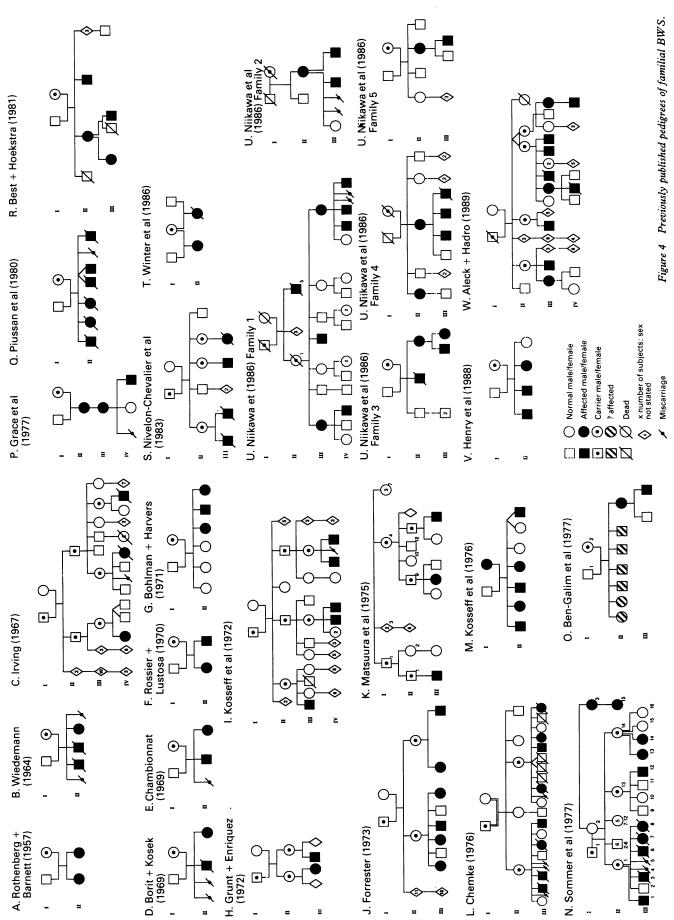

also been found in subjects with BWS. In most instances, mental retardation or congenital cardiac defects or both occurred, in the main sporadically. These features were not present in affected subjects in our family who were cytogenetically normal.

Increasingly, genetic imprinting has been postulated as the explanation for irregular or non-mendelian inheritance patterns in several unrelated disorders.^{31 32} Koufos et al³³ and Hall³¹ suggested that BWS and several other conditions such as glomus cell tumours, familial Wilms' tumour, and familial retinoblastoma may represent disorders where gene imprinting has occurred. Using this postulate, paternal imprinting of the BWS gene is the most likely explanation of the inheritance pattern seen in our family. If this scenario applied, the progenitor (patient I.2), who is phenotypically normal, would be a carrier for the imprinted gene and have a 50% chance of passing it on to his progeny, all of whom would lack stigmata of BWS. According to the hypothesis, a change of the imprint status of the BWS gene would occur in the germ line of female carriers (patients II.2 and II.8), and their own children, both male and female, would have a 50% risk of phenotypically manifesting the disorder (that is, 100% of gene carriers would be affected). Generation to generation transmission through affected females could occur, as between patients III.4 and IV.1, as the extant imprint status would be maintained. However, the imprint status of the BWS gene would be reversed in the germ line of affected or carrier males so that their progeny have a 50% risk of being carriers, but phenotypically normal.

A search of published reports has produced 27 kindreds of BWS patients (fig 4). The pedigrees have been reconstructed for the purposes of this paper indicating presumed male and female carriers in order to indicate the possibility of paternal imprinting. In all except four pedigrees (labelled K, N, O, and U family 1), the pattern of inheritance is consistent with paternal genetic imprinting. One family which does not conform in this way was reported by Sommer et al^{19} (pedigree N). If the male in generation I is imprinted, then patients I.3 and II.15 are inconsistent with the proposed hypothesis. A possible explanation is that both latter subjects, who were not clinically appraised by the authors, did not have BWS. Indeed, minor abdominal wall defects only were described (possible umbilical hernias). The remaining members of this kindred would fit the hypothesis of autosomal dominant inheritance and paternal imprinting.

Another previously published pedigree which was completely at variance with paternal imprinting as the mechanism of inheritance of familial BWS is that of Matsuura et al¹⁵ (pedigree K). There is no plausible explanation for the inheritance pattern in this kindred in which three ostensible carrier males (II.1, II.9, and II.12) have produced affected offspring.

In the family reported by Ben-Galim $et al^3$ (pedigree O), ear creases were said to be present in patient I.1 (the father). However, he had

no other stigmata of BWS and it is more probable that patient I.2 was the carrier of the deimprinted BWS gene which then became manifest in her progeny.

Another kindred in which an ostensibly affected male (II.5) is at variance with paternal imprinting was published by Niikawa et al² (pedigree U, family 1). This man had previously died and was not investigated by the authors. He had minimal signs of BWS according to the historical data collected. If this subject is excluded as being affected, the inheritance pattern is consistent with the imprinting hypothesis.

In conclusion, the retrospective published data and the kindred described in this paper provide strong supportive evidence for paternal imprinting in all but one instance of familial BWS. Acceptance of this hypothesis allows clear genetic counselling for subjects in BWS kindreds. In our family, five females in generation III are affected and they are all at a 50% risk of producing affected progeny. Both female carriers (patients II.2 and II.8) are similarly at risk should they have further offspring. No living males remain in generation III, but hypothetically such subjects would have a 50% chance of producing offspring who are carriers of BWS. Prenatal diagnosis is then feasible by ultrasonography232537 for any subject at risk, or through RFLP analysis.³³ The exact mechanism of imprinting in BWS is unknown at present but the possibility of differential methylation of the 11p15.5 region is currently being investigated using VNTR polymorphisms for that chromosomal region.

We are grateful to Nursing Sisters Young, Beatty, Balchin, Van Vuuren, and Naidoo for their help with the families, and to Bonita Plato for typing the manuscript. This research was supported by grants from the South African Medical Council, the Mauerberger Foundation, the Harry Crossley Foundation, and the University of Cape Town Staff Research Fund.

- 1 Jones KL. Beckwith-Wiedemann syndrome. In: Smith's recognizable patterns of human malformation. 4th ed. Phil-adelphia: Saunders, 1988:136-9.
- Niikawa N, Ishikiriyama S, Takahashi S, et al. The Wiedemann-Beckwith syndrome: pedigree studies on five families with evidence for autosomal dominant inherit-
- ramilies with evidence for autosomal dominant inheritance with variable expressivity. Am J Med Genet 1986;24:41-55.
 Ben-Galim E, Gross-Kieselstein E, Abrahamov A. Beckwith-Wiedemann syndrome in a mother and her son. Am J Dis Child 1977;131:801-3.
 Bohlmann H-G, Harvers W. Exomphalos-Makroglossie-Gigantismus-Syndrom (Wiedemann-Beckwith Syndrom) bei drei Geschwistern. Arch Kinderheilkd 1971;183:175-82.
 Bort A. Kosek I. Cytomegaly of the advance access. Access A. Kosek I. Cytomegaly of the advance access.
- Borit A, Kosek J. Cytomegaly of the adrenal cortex. Arch Pathol Lab Med 1969;88:58-64.
 Chambionnat D. A propos de deux nouveau cas d'un syndrome associant une omphalocèle, une macroglossie,
- une macrosomie-omphalocèle syndrome. J Genet Hum 1969;24:271-9.
- Genet Hum 1976;24:271-9.
 Forrester RM. Wiedemann-Beckwith syndrome. Lancet
- 1973;ii:47
- 9 Grace JB, Heroman WM, Kornblut AD. Macroglossia in the Beckwith-Wiedemann syndrome. Trans Am Acad Ophthalmol Otol 1977;84:116-9.
- 10 Grunt JA, Enriquez AR. Further studies of the hypoglyce-10 Grunt JA, Enriquez AK. Further studies of the hypotyce-mia in children with the exomphalos-macroglossia-gigantism syndrome. *Yale J Biol Med* 1972;45:15-21.
 11 Irving IM. Exomphalos with macroglossia: a study of eleven cases. *J Pediatr Surg* 1967;2:499-507.

- Kosseff AL, Herrmann J, Opitz JM. The Wiedemann-Beckwith syndrome: genetic considerations and a diagnostic sign. Lancet 1972;1:844.
 Kosseff AL, Hermann J, Gilbert EF, Visekul C, Lubinsky M, Opitz JM. Studies of malformation syndromes of man. XXIX. The Wiedemann-Beckwith syndrome. Clinical, genetic and pathogenetic studies of 12 cases. Eur *J Pediatr* 1976;123:139-66.
 Lubinsky M, Hermann J, Kosseff A, Opitz JM. Autosomal-dominant sex-dependent transmission of the Wiedemann-Beckwith syndrome. Lancet 1974;1:932.
 Matsuara N, Endo M, Okayasu T, Okuno A. Wiedemann-Beckwith syndrome. Lancet 1975;ii:508.
 Piussan Ch, Risbourg B, Lenaerts C, Delvallez N, Gontier MF, Viste M. Syndrome de Wiedemann et Beckwith: une nouvelle observation familiale. J Genet Hum 1980; 28:281-91.

- 28:281-91
- 28:281-91.
 17 Rossier A, Lustosa ML. Syndrome d'hypertrophie staturale avec macroglossie et omphalocèle (Wiedemann-Beckwith). Ann Pediatr (Paris) 1970;17:452-6.
 18 Rothenberg RE, Barnett T. Omphalocele in siblings. Report of two cases with surgical recovery. Arch Surg 1957;75:131-4.
 19 Sommer A, Cuyler FA, Cohen BL, Harner D, Backer C.
- 1956;15:131-4.
 19 Sommer A, Cutler EA, Cohen BL, Harper D, Backes C. Familial occurrence of the Wiedemann-Beckwith syn-drome and persistent fontanel. Am J Med Genet 1977;1:59-63.
- 1977;1:59-63.
 20 Wiedemann H-R. Complexe malformatif familial avec hernie ombilicale et macroglossie-un "syndrome nouveau"? J Genet Hum 1964;13:223-32.
 21 Aleck KA, Hadro TA. Dominant inheritance of Wiedemann-Beckwith syndrome: further evidence for transmission of "unstable premutation" through carrier women. Am J Med Genet 1989;33:155-60.
 22 Gardner LI. Pseudo-Beckwith-Wiedemann syndrome: interaction with maternal diabetes. Lancet 1973;ii:911-2.
 23 Nivelon-Chevallier A, Mavel A, Michiels R, Bethenod M. Syndrome de Wiedemann Beckwith-familial: diagnostic antenatal echographique et confirmation histologique. J Genet Hum 1983;31:397-402.
 24 Beckwith JB. Macroglossia, omphalocele, adrenal cytomegaly, gigantism, and hyperplastic visceromegaly. Birth

- megaly, gigantism, and hyperplastic visceromegaly. Birth Defects 1969;2:188–96.

- Viljoen DL, Jaquire Z, Woods DL. Prenatal diagnosis in autosomal dominant Beckwith-Wiedemann syndrome. Prenat Diagn 1991;11:167-75. 25
- Berry AC, Belton EM, Chantler C. Monozygotic twins 26 discordant for Wiedemann-Beckwith syndrome and the implications for genetic counselling. J Med Genet 1980;17:136-8.
- Wiedemann HR. EMG syndrome. Lancet 1973;ii:626-7.
- Turleau C, de Grouchy J, Chavin-Colin F, Martelli H, Voyer M, Charles R. Trisomy 11p15 and Beckwith-28 Wiedemann syndrome. A report of 2 cases. Hum Genet 1984:67:219-21.
- 29 Haas OA, Zoubek A, Grumayer ER, Gadner H. Constitutional interstitial deletion of 11p11 and pericentric inver-sion of chromosome 9, in a patient with Wiedemann-Beckwith syndrome and hepatoblastoma. *Cancer Genet Cytogenet* 1986;23:95–104.
- Schmutz SM. Deletion of chromosome 11 (p11p13) in a patient with Beckwith-Wiedemann syndrome. *Clin Genet* 1986;**30**:154–6.
- 31 Hall JG. How imprinting is relevant to human disease. Development 1990;(suppl):141-8.
- 32 Clarke A. Genetic imprinting in clinical genetics. Develop-
- Marke A. Schede inpriming in cantear generates. Second ment 1990;(suppl):131-9.
 33 Koufos A, Grundy P, Morgan K, et al. Familial Wiedemann-Beckwith syndrome and a second Wilms tumor locus both map to 11p15.5. Am J Hum Genet 1000-140711 0. 1989;44:711-9
- Waziri M, Patil SR, Hanson JW, Bartley JA. Abnormality 34 Wiedemann syndrome. J Pediatr 1983;102:873-6.
- Journel H, Lucas J, Allaire C, et al. Trisomy 11p15 and Beckwirth-Wiedemann syndrome: report of two new cases. Am J Hum Genet 1985;28:97–101.
- 36 Henry I, Jeanpierre M, Barichard F, et al. Duplication of HRAS1, INS, and IGF2 is not a common event in Beckwith-Wiedemann syndrome. Ann Genet (Paris) 1988;31:216-20.
- 7 Winter SC, Curry CJR, Smith JC, Kassel S, Miller L, Andrea J. Prenatal diagnosis of the Beckwith-Wiedemann syndrome. Am J Med Genet 1986;24:137–41.