Histopathological study of the human submandibular gland in graft versus host disease

R M Nagler, Y Sherman, A Nagler

Abstract

Major salivary gland dysfunction and severe xerostomia is one of the manifestations of graft versus host disease (GVHD). The histopathological evaluation of the major salivary gland in patients with GVHD has never been reported. The pathological findings of the submandibular glands in a GVHD patient who succumbed to the disease are described. Lymphocytic infiltration, parenchymal destruction, and fibrosis were observed, which may provide the pathophysiological mechanism for the xerostomia and hyposalivation observed in GVHD. (7 Clin Pathol 1999;52:395-397)

Keywords: graft versus host disease; lymphocyte infiltration; parenchymal destruction; submandibular salivary gland

Graft versus host disease (GVHD) is caused by donor graft T lymphocytes that recognise antigenic disparities between donor and recipient.¹² Tissue damage associated with GVHD is thought to be caused by T cell mediated cytotoxicity^{1 2} and it is possible that additional networks of inflammatory cytokines act as mediators.^{3 4} GVHD is viewed as a three step process: upregulation of HLA and leucocyte adhesion molecules on host target cells, followed by activation of donor immunocompetent T cells by host histocompatibility antigens which then proliferate, and finally these activated T cells secrete cytokines, recruit additional cells, induce the expression of histocompatibility antigens, and focus their attack on recipient targets.⁴ Xerostomia, hyposalivation, decreased levels of salivary immunoglobulins, and increased incidence of oral infections are integral parts of GVHD.5-8 Salivary gland involvement in GVHD is indicated by increased dryness of the oral cavity, a change in saliva composition, and histopathological changes in the minor labial salivary glands.⁷⁻¹⁰ These pathological changes resemble the alterations observed in a Sjögrenlike syndrome.^{11 12} In animal models of GVHD, lymphocytic infiltration of the major salivary glands has been demonstrated, mainly around the secretory ducts, where the cells express HLA class I antigens.¹³⁻¹⁶ To the best of our knowledge, histopathological evaluation of the major salivary gland in human GVHD has never been done.

Using sialometry and salivary gland scintigraphy, we recently assessed the effect of GVHD on the functional status of the major parotid and submandibular salivary glands in patients with GVHD and observed a significant reduction in the major salivary flow rates.¹⁷ In this study, we describe the histopathological findings in the submandibular gland in a patient who died from GVHD. The lymphocyte infiltration, parenchymal destruction, and fibrosis observed may explain the hyposalivation, xerostomia, and other oral findings previously reported in GVHD.

Case report

A 39 year old male with Philadelphia positive chronic myeloid leukaemia in the chronic phase was referred for bone marrow transplant. The conditioning protocol included cyclophosphamide 4200 mg \times 2 days, total lymph node irradiation 180 cGy \times 4 days, and total body irradiation 200 cGy \times 6 days. Twenty four hours after conditioning, he was transplanted $3.4 \times 108/\text{kg}$ T cell depleted with (CAMPATH-1; rat antihuman CDw2 monoclonal antibody) bone marrow cells from his HLA identical sister. Four weeks after the bone marrow transplant, he developed severe GVHD (grade IV) with watery diarrhoea (> 2 litre/day) and raised serum bilirubin (> 1000 µmol/litre) and urea (> 40 mmol/litre). Concomitantly, he began to complain of severe xerostomia accompanied by difficulties in mastication and swallowing, as well as a taste aberration and a burning sensation in the mouth. Severe intraoral mucositis, erythema, tongue surface depapillation, and lichenoid and lupuslike lesions were observed on physical examination of the oral cavity. Sialometric evaluation (eight weeks after the bone marrow transplant) showed reduced stimulated and unstimulated submandibular/sublingual flow rates (0.05 and 0.01 ml/min, respectively; normal values (mean (SD) are 0.52 (0.06) and 0.07 (0.02) ml/min, respectively¹⁷). He was treated with cyclosporin A (3 mg/kg) and intravenous solumedrol (2 mg/kg). Three months later, he developed a fever (40°C), tachypnoea, and dyspnoea. Bilateral pneumonia was diagnosed and antibiotic treatment initiated but with no improvement. His condition deteriorated and he died. Necropsy examination showed macroscopically organising diffuse alveolar damage with pleural effusion and tracheal haemorrhage, hepatosplenomegaly, intestinal and interperitoneal haemorrhage, cholaemic nephrosis, and left adrenal atrophy.

MICROSCOPY

Microscopic examination showed lymphoplasmacytoid infiltrations of the liver and gastrointestinal tract with total denudation of the intestinal epithelium. There was also profound cholestasis, hepatocyte dropout, sinusoidal

Department of Oral and Maxillofacial Surgery and the Oral Biochemistry Laboratory, Rambam Medical Centre and Faculty of Medicine, Technion-Israel Institute of Technology, Haifa, Israel R M Nagler

Department of Pathology, Hadassah University Hospital, Jerusalem, Israel Y Sherman

Bone Marrow Transplantation Department and Cancer Biology Research Laboratory, Hadassah University Hospital, Jerusalem, Israel A Nagler

Correspondence to: Dr Nagler.

Accepted for publication 10 February 1999

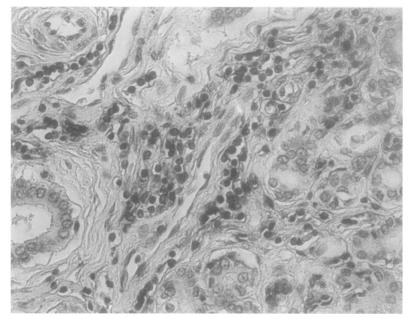

Figure 1 Lymphocytic infiltrate of T cell origin. The lymphoid cells labelled positively with CD45RO (haematoxylin and eosin stain; original magnification \times 400).

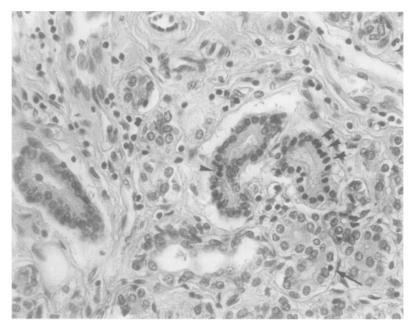

Figure 2 Photomicrograph of the submandibular salivary gland showing lymphocytic infiltrate dispersed around ductules and between acini. Lymphoid cells are seen invading the ductular epithelium (arrow), accompanied by isolated epithelial cell apoptosis (arrowheads). Note the parenchymal destruction (sparsity of acini) and fibrosis in the left upper field (haematoxylin and eosin stain; original magnification ×400).

fibrosis of the liver, and cell necrosis. Inflammatory reaction in the dermal–epidermal junction of the skin was observed.

Histopathological analysis of the submandibular salivary glands revealed lymphocytic infiltrates (mainly of T cell origin, fig 1), both perivascular and dispersed around ductules and between acini, with focal invasion of the ductular epithelium by lymphoid cells. Isolated epithelial cells, lining the affected ductules, showed signs of apoptosis. The infiltrates were accompanied by multiple foci of parenchymal destruction with replacement of the glandular tissue by fibrosis (fig 2).

Discussion

We report for the first time the results of a histopathological examination of the submandibular glands in a patient with GVHD, which revealed scattered lymphocytic infiltration around ductules and between acini and extensive destruction of the normal parenchyma with marked fibrosis. These findings may explain the xerostomia in a GVHD patient who developed other "classical" GVHD induced oral lesions. Xerostomia, hyposalivation, decreased levels of salivary immunoglobulins, and an increased incidence of oral infections have been reported in GVHD,^{2 7 8 10-12 17} and our histological findings are in accordance with previous pathological studies of salivary glands in animal models of GVHD, which showed mononuclear cell infiltration around the secretory ducts where the cells express class I antigens.¹³⁻¹⁶ They also accord with the findings of lymphocytic infiltration and expression of HLA-DR on the epithelium of minor lip salivary glands in patients with GVHD.8 18

The similarity between the pathological findings in humans and those shown in two rodent model studies^{19 20} are striking. In those studies, a direct correlation was shown between the severity of the GVHD induced in the animals, the magnitude of the lymphocytic infiltration in the parenchyma of the major salivary glands (accompanied by extensive parenchymal destruction and marked fibrosis), and the level of salivary hypofunction (xerostomia) of these specific glands.

Considering the possible contribution of the preconditioning total body irradiation to the observed xerostomia and lymphocytic infiltration, we feel that the relatively low dose of irradiation received-a total dose of only 7.2 Gy $(1.8 \text{ Gy} \times 4)$ —would not have reduced salivary function, even though the major salivary glands were probably within the irradiation field. It is widely accepted that the major salivary glands in humans are not affected significantly by doses lower than 30-40 Gy.²¹⁻³¹ However, when major salivary glands are affected by irradiation, the postirradiation sequelae are usually not characterised by lymphocytic infiltration.³²⁻³⁴ Furthermore, the patient's complaints of dry mouth started concomitantly with the development of GVHD symptoms at four to five weeks postirradiation, while it is well described in published reports that irradiation-induced xerostomia starts by the end of the first week of irradiation and may reach a functional reduction of 50-60% even at that early stage.^{21-29 31} In the GVHD animal studies of Nagler et al, in which the animals were exposed to 9 Gy irradiation, a 62.4% reduction in parotid gland function (p < 0.01)was found in animals which developed acute GVHD, while irradiated control animals, in which GVHD was not induced, did not experience a significant reduction in their parotid flow rate.²⁰ Additionally, the xerostomia was not the only oral/perioral symptom noted. Lichenoid and lupus-like lesions, as well as mucositis and erythema, were also noted. These could not be attributed to the irradiation effect, nor to oral conditions, as both salivary and oral-mucosal examinations failed to reveal fungal infection.

The pathophysiological mechanism of major salivary gland dysfunction in GVHD may be caused by HLA upregulation, mononuclear infiltration, and cytokine dysregulation.5 Recently, various cytokines including interleukin-6 and interleukin-2 have been shown to influence the production of saliva and local IgA immunoglobulins.^{35 36} Therefore, it is highly possible that massive lymphocytic infiltration and aberrant production of cytokines are responsible for the major salivary gland hypofunction in GVHD. Major salivary glands seem to be a target organ for the immunological reaction that takes place in GVHD, leading to their ultimate fibrosis and destruction.

This report is the first to describe lymphocyte infiltration, parenchymal destruction, and fibrosis in human submandibular glands in a patient with GVHD. These pathological findings may underlie the physiological mechanism leading to the hyposalivation and xerostomia observed in GVHD.

We thank Mrs M Perlmutter for her assistance in the preparation of this manuscript.

- 1 Slavin S, Nagler A. New developments in bone marrow transplantation. Curr Opin Oncol 1991;3:254–71. 2 O'Reilly RJ. Allogeneic bone marrow transplantation:
- current and future directions. *Blood* 1982;62:941-64. Barak V, Levi-Schaffer F, Nisman B, *et al.* Cytokine dysregulation in chronic graft-versus-host disease. Leuk Lymphoma 1995;17:169-73.
 4 Nagler A, Barak V, Slavin S. The role of cytokines in graft
- versus host reactions/bone marrow rejection. In: Puri RK, Aggarwal BB, eds. *Human cytokines: their role in disease and therapy*. Oxford: Blackwell Publications, 1995:153–61. Chaushu S, Chaushu G, Garfinkle AA, *et al.* Salivary immu-padobuling in recipients of them marrow are for the them.
- noglobulins in recipients of bone marrow grafts. I. A longi-tudinal follow-up. *Bone Marrow Transplant* 1994;14:871-6.
 Driezen S, McCredie KB, Dicke KA, et al. Oral complications of bone marrow transplantation. *Postgrad Med 3* 1979;**66**:187–96.
- 7 Izutsu KT, Sullivan KM, Schubert MM, et al. Disordered salivary immunoglobulin secretion and sodium transport in human disease graft-versus-host disease. *Transplant* 1983; 35:441-6
- 8 Sale GE, Shulman HM, Schubert MM, et al. Oral and ophthalmic pathology of graft-versus-host disease in man: pre-dictive value of lip biopsy. *Hum Pathol* 1981;12:1022–30.
 Nakhleh RE, Miller W, Snover DC. Significance of mucosal
- vs salivary gland changes in lip biopsies in the diagnosis of chronic graft-vs-host disease. Arch Pathol Lab Med 1989;113:932-4.
- 10 Barrett AP, Bilous AM. Oral patterns of acute and chronic
- artert Ar, bildus Aw. Oral patterns of acute and cellonic enformed and acute and service and acute acute
- chronic graft-versus-host disease. J Am Acad Dermatol 1992;6:49-55.
- 13 Sorenson I, Ussing AP, Prauss U, et al. Histopathological changes in exocrine glands of murine transplantation chimeras. I. The development of Sjorgen's syndrome-like changes secondary to GVHD-induced lupus syndrome. *Autoimmunity* 1992;11:261-71.

- 14 Fujiwara K, Sakaguchi N, Watanabe T. Sialoadenitis in experimental graft-versus-host disease. An animal model of Sjorgen's syndrome. Lab Invest 1991;65:710-19.
- Hirozane A, Fujikura Y, Sawada T, et al. Analysis of major histocompatibility complex (MHC) class I antigen in the 15 rat salivary gland. Arch Oral Biol 1992;37:147-51
- Saitoh T, Fujiwara M, Asakura H, Ductal lesions of exocrine 16 glands and insulitis induced by L3T4+ T cells following graft-versus-host reaction due to major histocompatibility complex class II disparity. Clin Immunol Immunopathol 1990:57:339-50.
- 17 Nagler R, Marmary Y, Krausz Y, et al. Major salivary gland dysfunction in human acute and chronic graft-versus disease (GVHD). Bone Marrow Transplant 1996;17:219-24.
- 18 Lindahl G, Lonnquist B, Hedfors E. Lymphocytic infiltration and HLA-DR expression of salivary glands in bone marrow transplant recipients: a prospective study. *Clin Exp Immunol* 1988;72:267-73.
- 19 Nagler RM, Laufer D, Nagler A. Parotid gland dysfunction in an animal model of chronic graft vs host disease. Arch Otolaryngol 1996;1122:1057-60.
- 20 Nagler RM, Laufer D, Nagler A. Parotid gland dysfunction in a murine model of acute graft vs host disease (aGVHD). Head Neck 1998;20:58-62.
- Valdex IH. Radiation-induced salivary dysfunction: clinical course and significance. Spec Care Dent 1991;11:252-5.
 Brown LR, Dreizen S, Rider LJ, et al. The effect of
- radiation-induced xerostomia on saliva and serum lys-ozyme and immunoglobulin levels. Oral Surg 1976;41:83-92
- 23 Ben-Aryeh H, Gutman D, Szargel R, et al. Effects of irradiation on saliva in cancer patients. Int J Oral Surg 1975;4:205-10.
- Dreizen S, Brown LR, Handler S, et al. Radiation-induced 24 xerostomia in cancer patients: effect on salivary and serum electrolytes. *Cancer* 1976;**38**:273–8.
- 25 Dreizen S, Brown LR, Daly TE, et al. Prevention of xerostomia-related dental caries in irradiated cancer patients. J Dent Res 1977;56:99-104.
- Shannon IL, Starcke EN, Wescott WB. Effect of radio-therapy on whole saliva flow. J Dent Res 1977;56:693. 26
- Mossman KL, Shatzman AR, Chencharick D. Long-term effects of radiotherapy on taste and salivary function in man. Int J Radiat Oncol Biol Phys 1982;8:991-7.
- Mossman KL, Shatzman AR, Chencharick D. Effects of radiotherapy on human parotid saliva. Radiat Res 1981;88: 403-12.
- Brown LR, Dreizen S, Rider L, et al. The effect of radiationinduced xerostomia on saliva and serum lysozyme and immunoglobulin levels. Oral Surg Oral Med Oral Pathol 1976;41:83-92.
- 30 Nagler RM, Baum BJ, Fox PC. Effects of x-irradiation on the function of rat salivary glands. Radiat Res 1993;136:42-
- 31 Nagler RM, Marmary Y, Fox PC, et al. Irradiation induced damage to the salivary glands: the role of redox-active iron and copper. Radiat Res 1997;147:468-75
- Phillips RM. X-ray-induced changes in function and structure of the rat parotid gland. J Oral Surg 1970;28:432-7.
 Rice JC, Izutsu KT, Truelove EL, et al. Rat parotid gland
- pathophysiology following 137Cs irradiation. Radiat Res 1982;90:330-8.
- Nagler RM. Short- and long-term functional vs morphometrical salivary effects of irradiation in a rodent model. Anticancer Res 1998;18:315-20.
- Ramsay AJ, Husband AJ, Ramshaw IA, et al. The role of interleukin-6 in mucosal IgA antibody responses in vivo. Science 1994;264:561-3
- Marmary Y, Nagler R, Nagler A, et al. The effect of interleukin-2 (hIL-2) and alpha interferon (α IFN) therapy on major salivary gland function in humans [abstract] Bone Marrow Transplant 1995;15:5148.