Figure 3

Osteoporotic fracture 3W



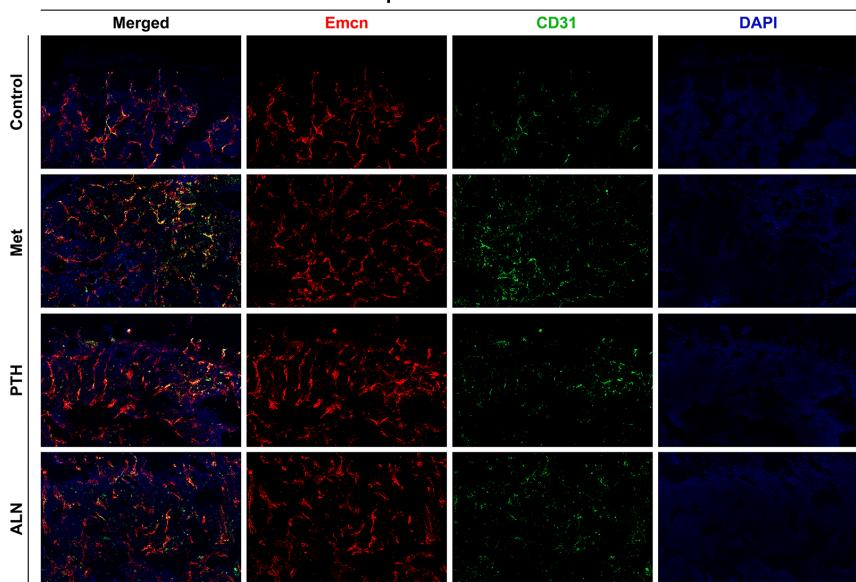

Osteoporotic fracture 6W



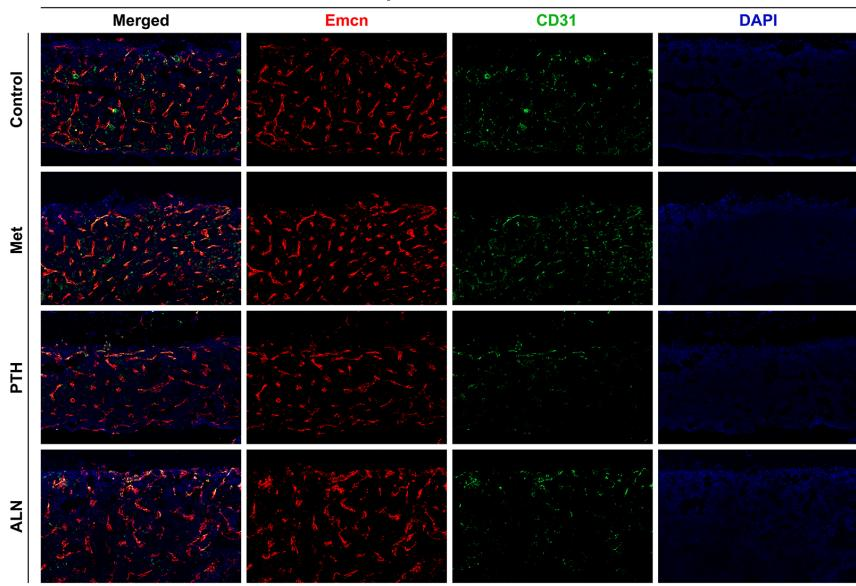

Osteoporotic fracture 9W

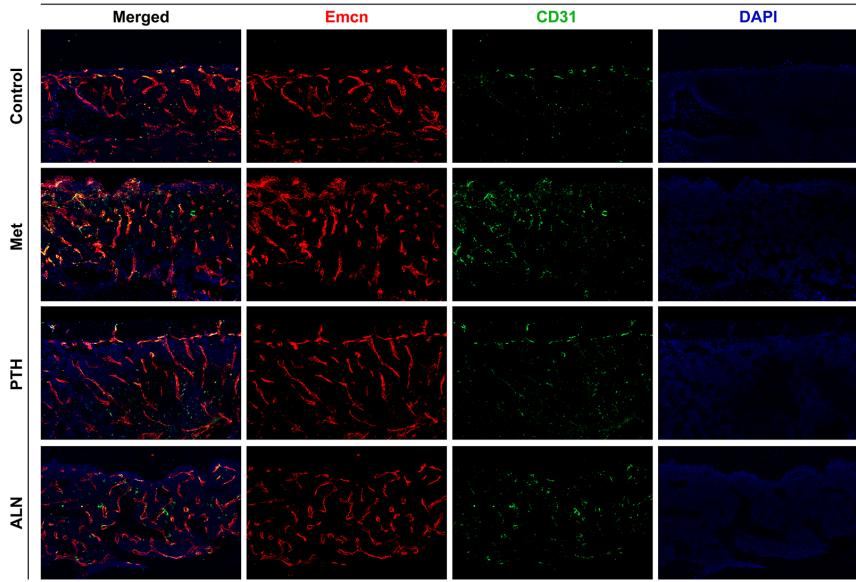

Figure 3

Osteoporotic fracture 3W



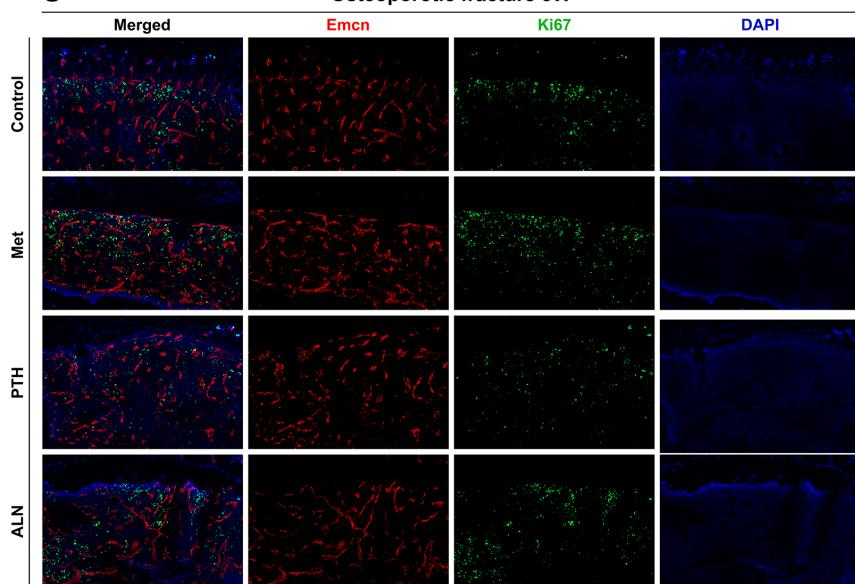

Osteoporotic fracture 6W



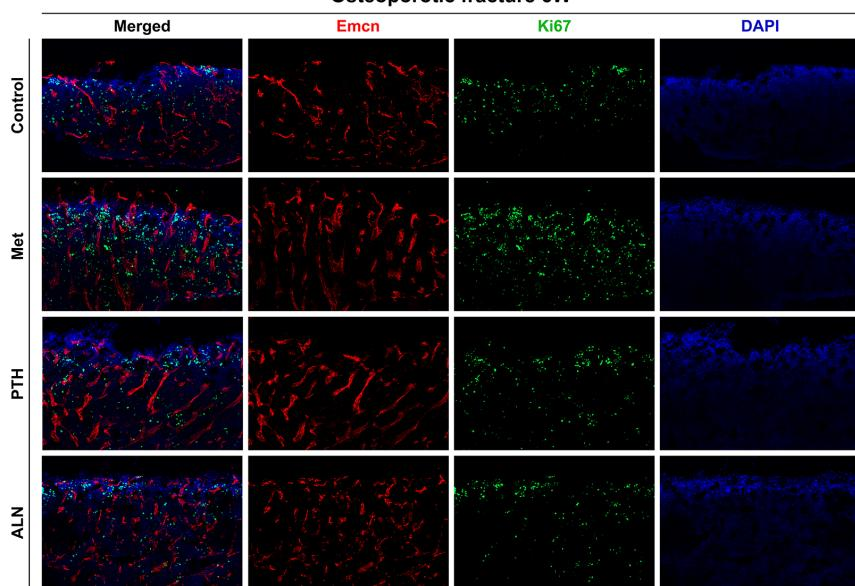

Osteoporotic fracture 9W

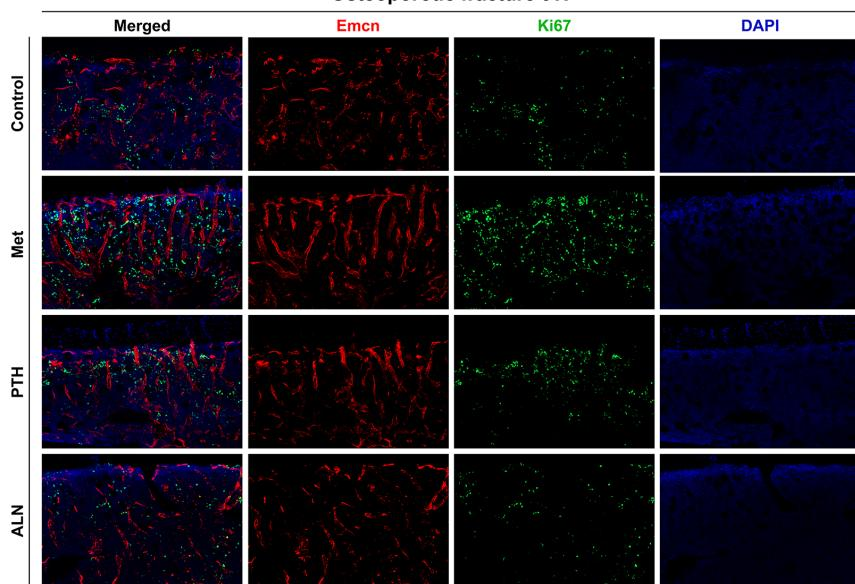

Figure 5

Osteoporotic fracture 3W



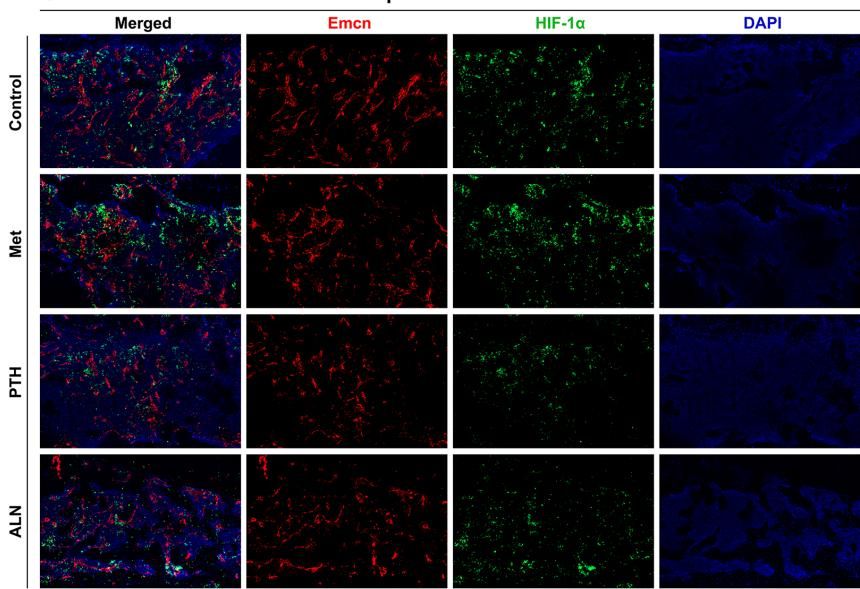

Osteoporotic fracture 6W



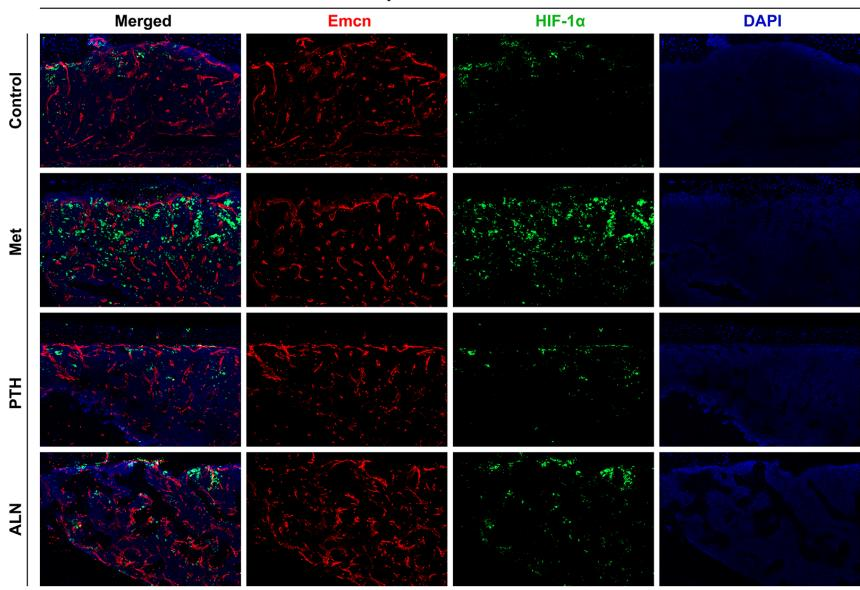

Osteoporotic fracture 9W

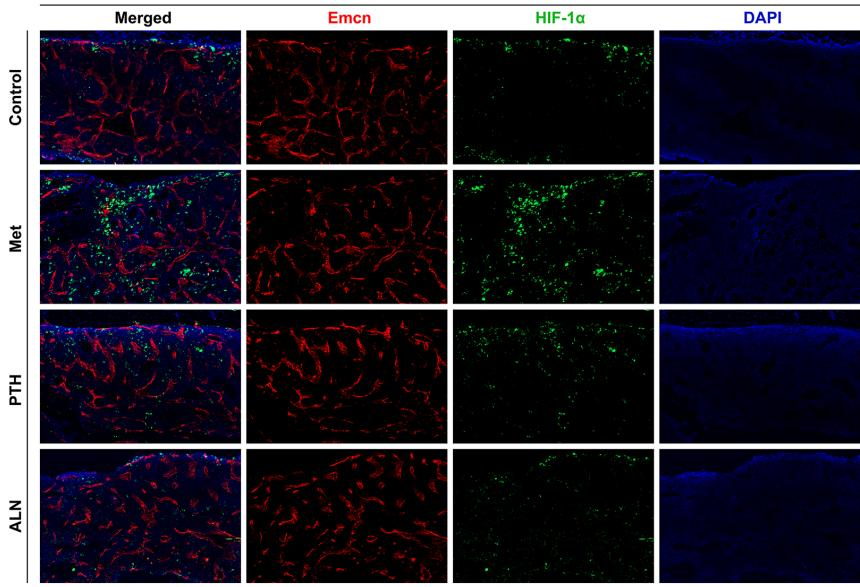

Figure 5

Osteoporotic fracture 3W



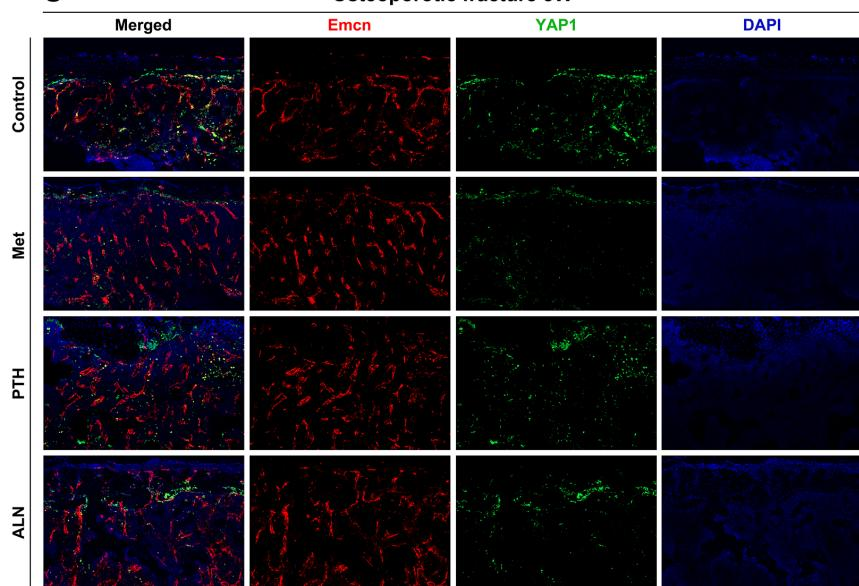

Osteoporotic fracture 6W



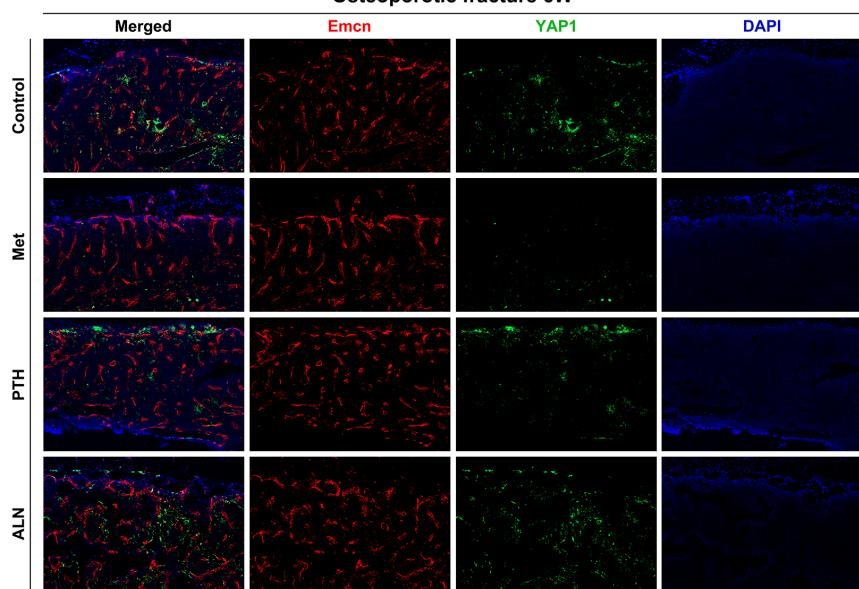

Osteoporotic fracture 9W

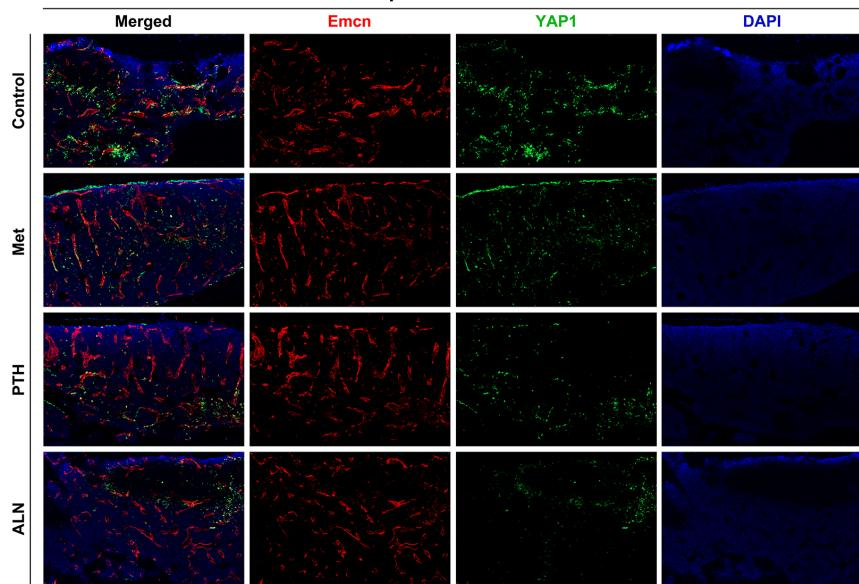

Figure 5

Osteoporotic fracture 3W



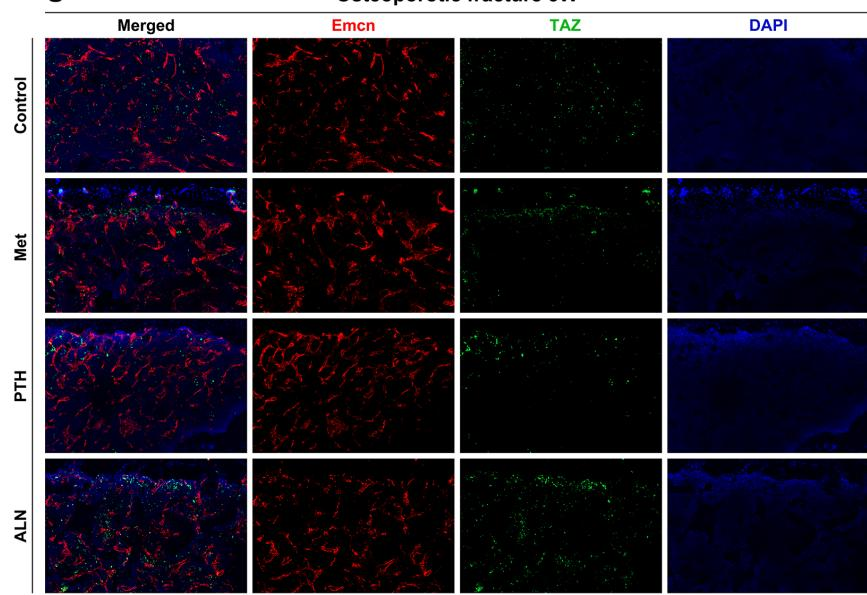

Osteoporotic fracture 6W



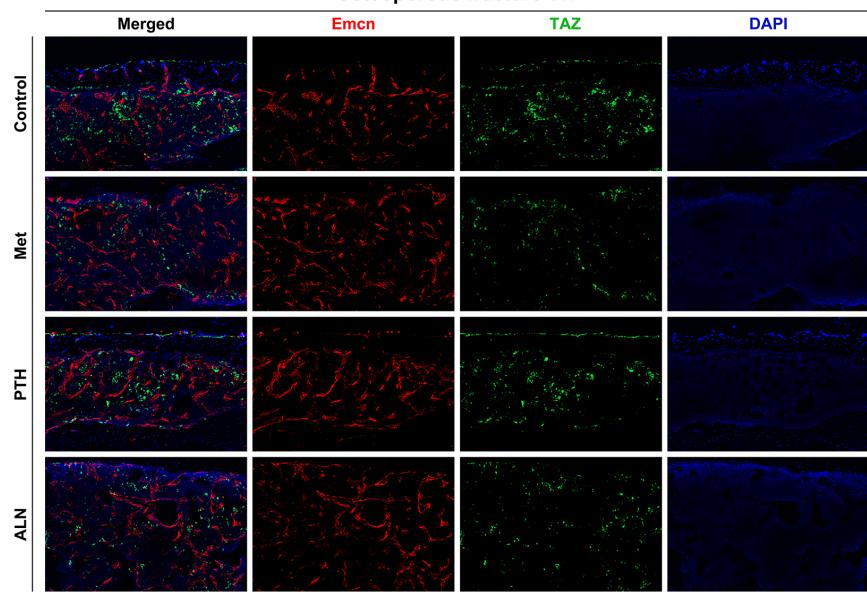

Osteoporotic fracture 9W

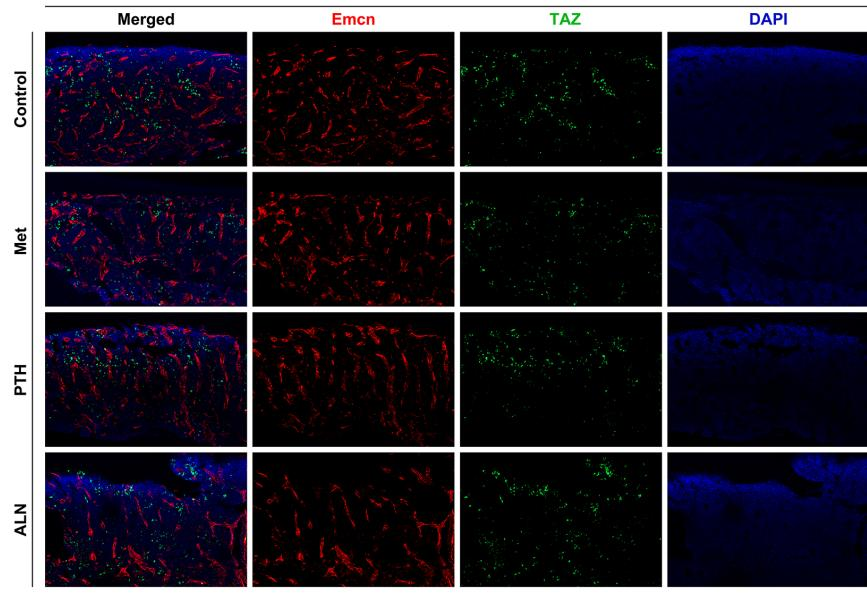

Figure 6

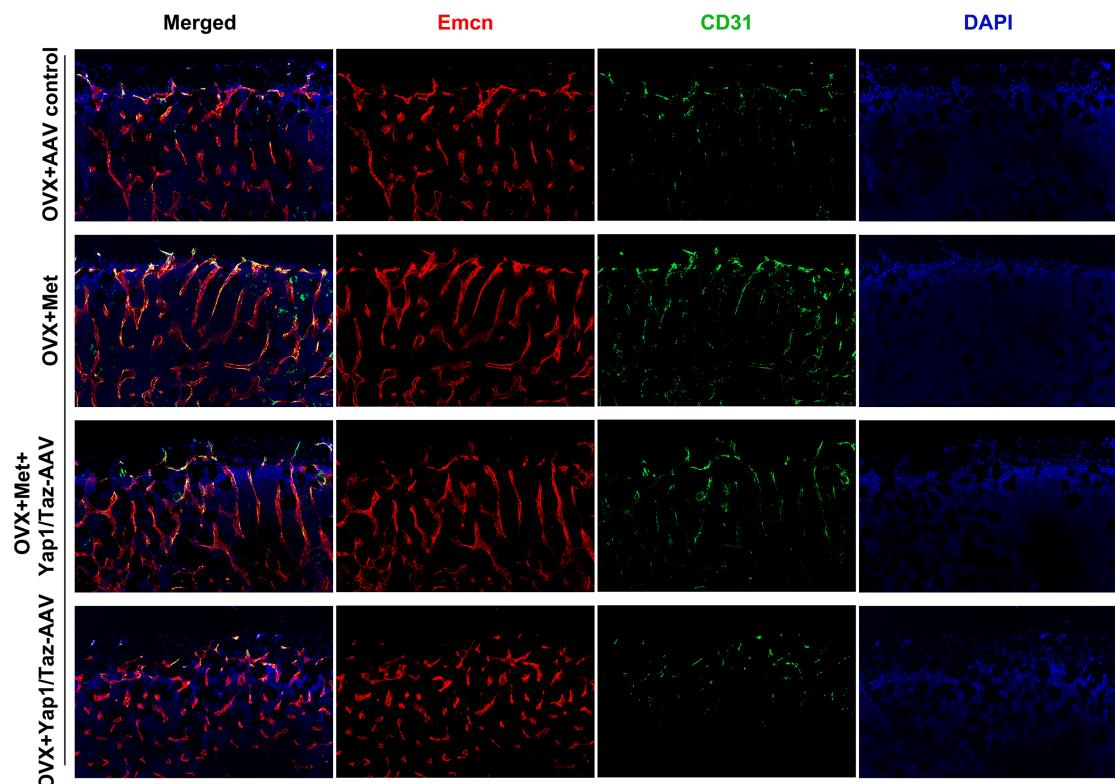

Figure 6

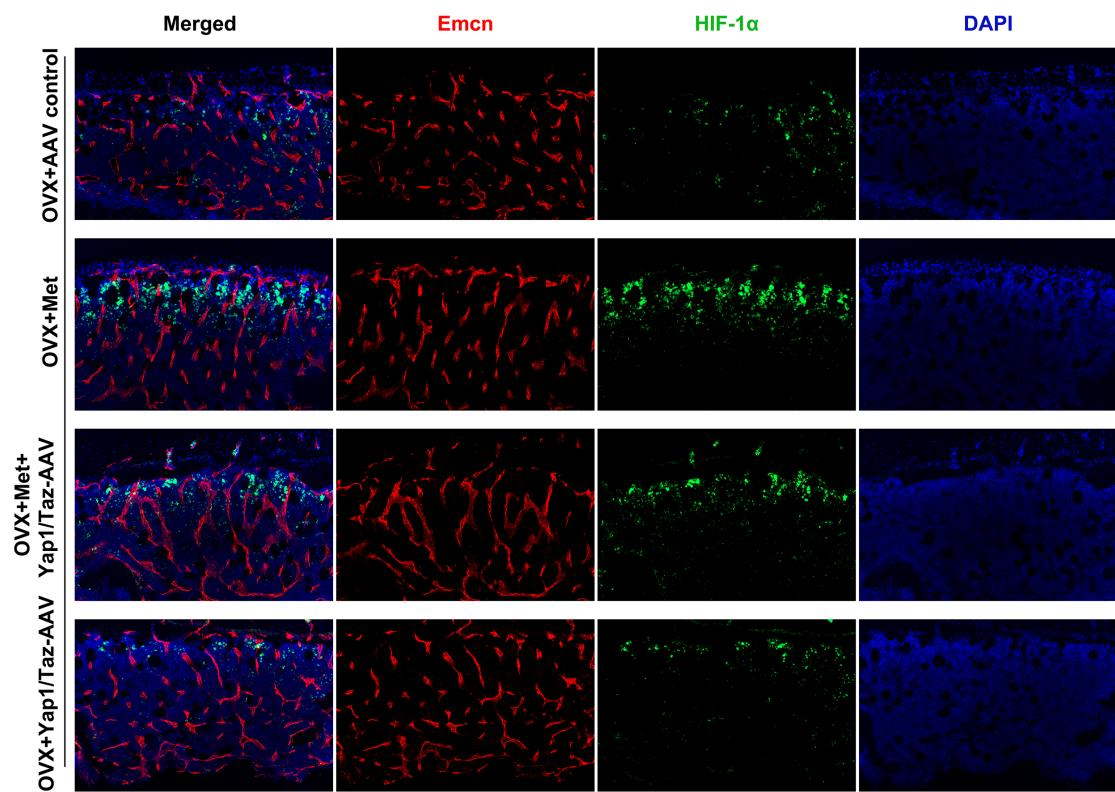

Figure 6

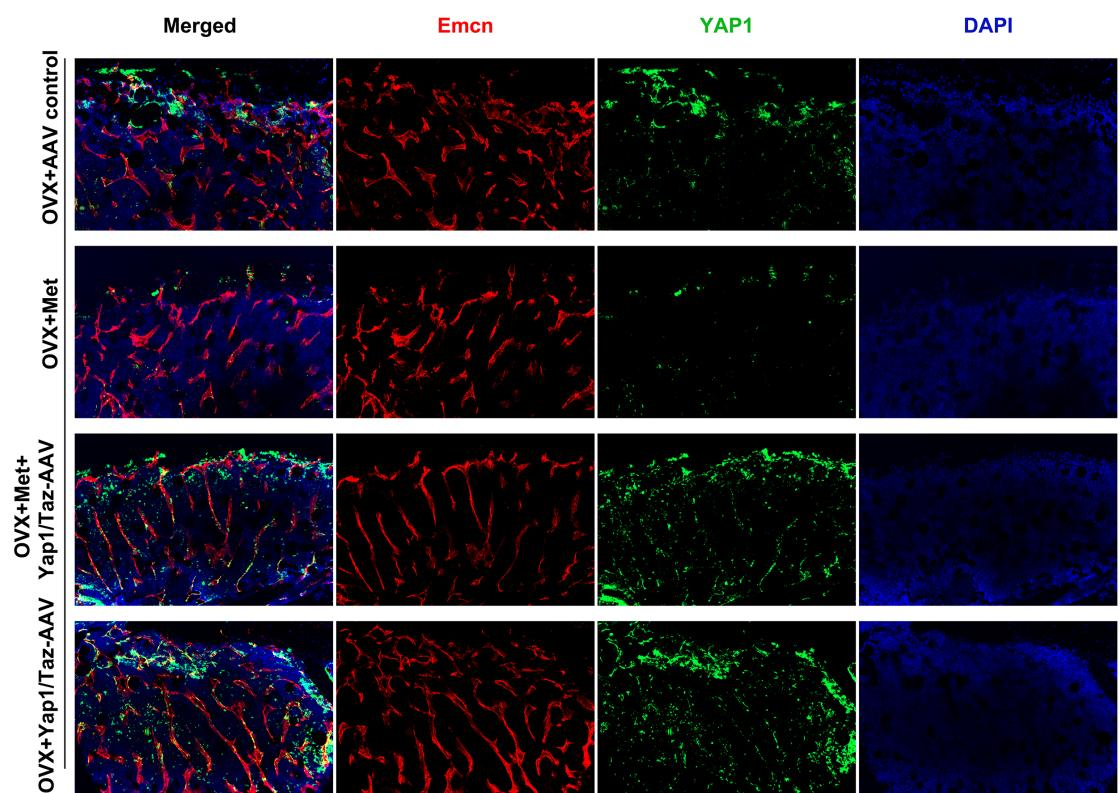

Figure 6

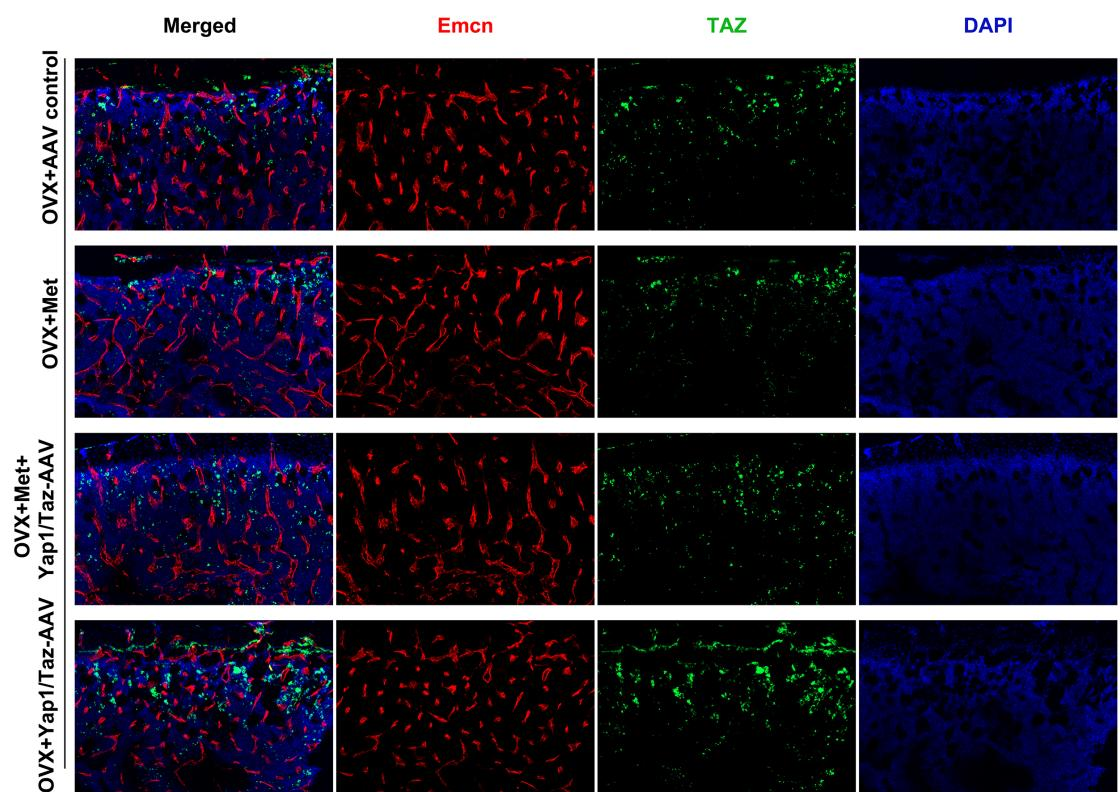

Figure 6

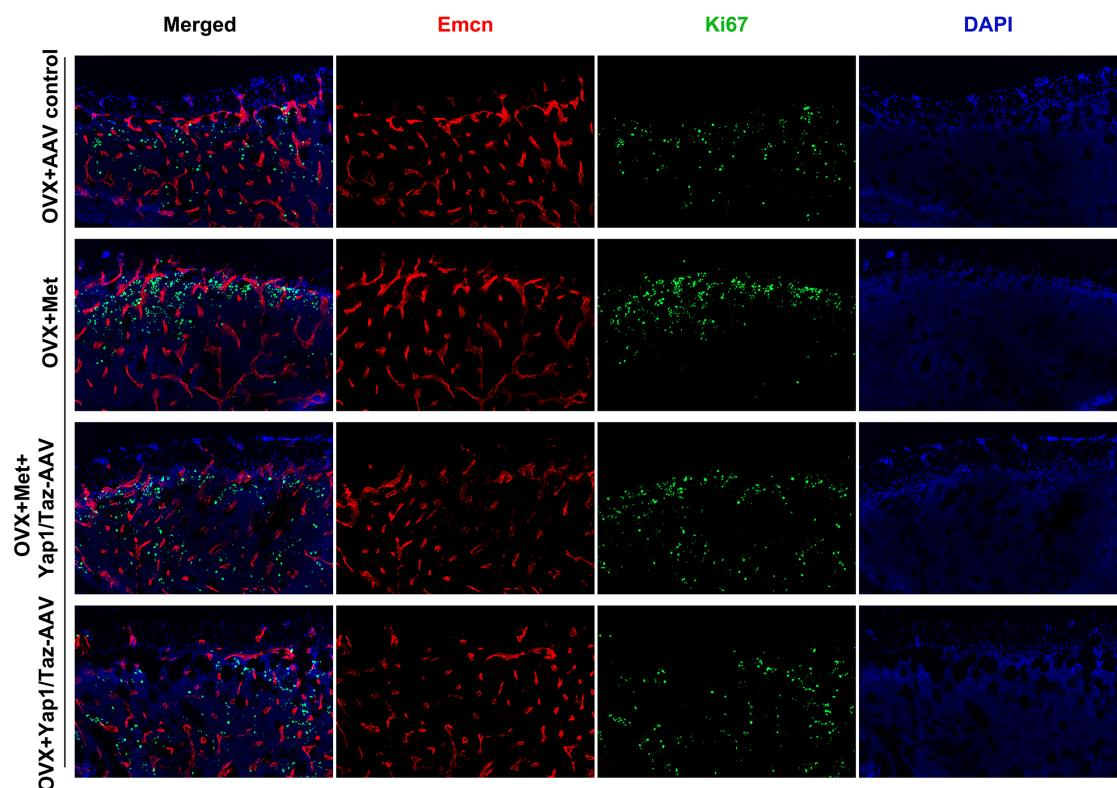

Figure S3

Normal fracture 2W



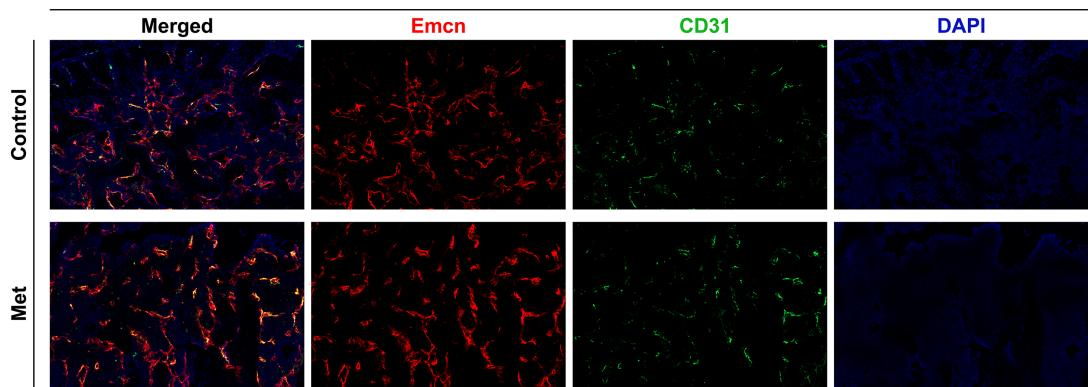

Normal fracture 4W



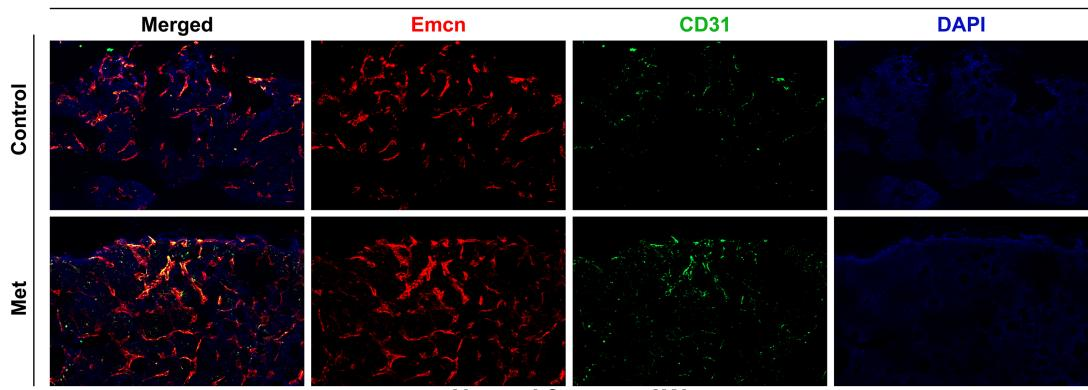

Normal fracture 6W

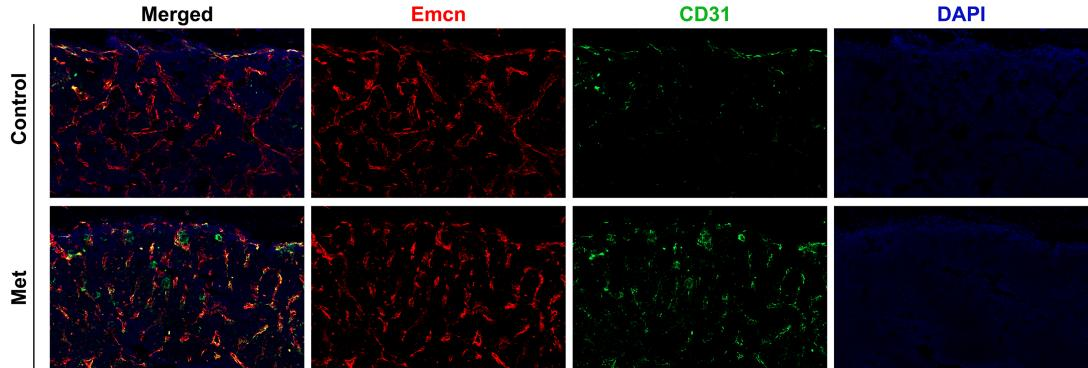

Figure S3

Normal fracture 2W



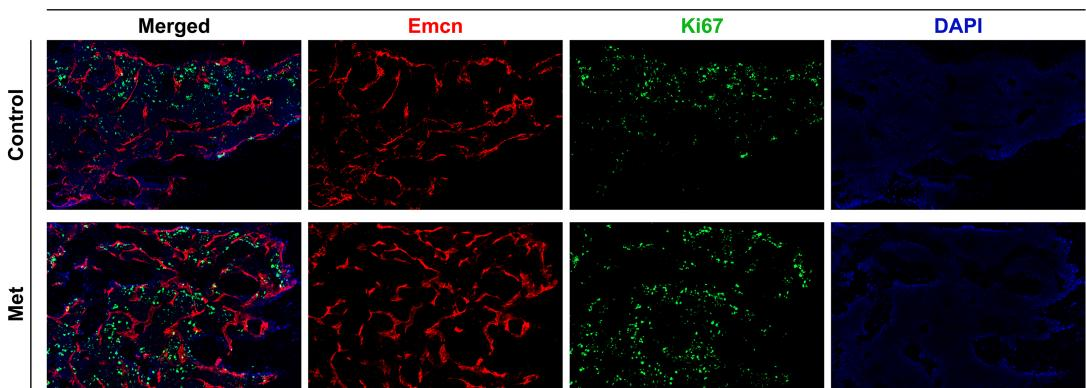

Normal fracture 4W



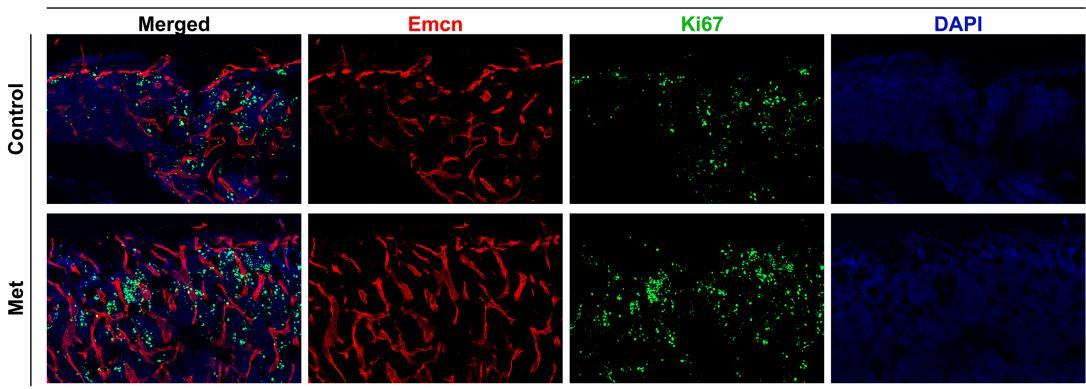

Normal fracture 6W

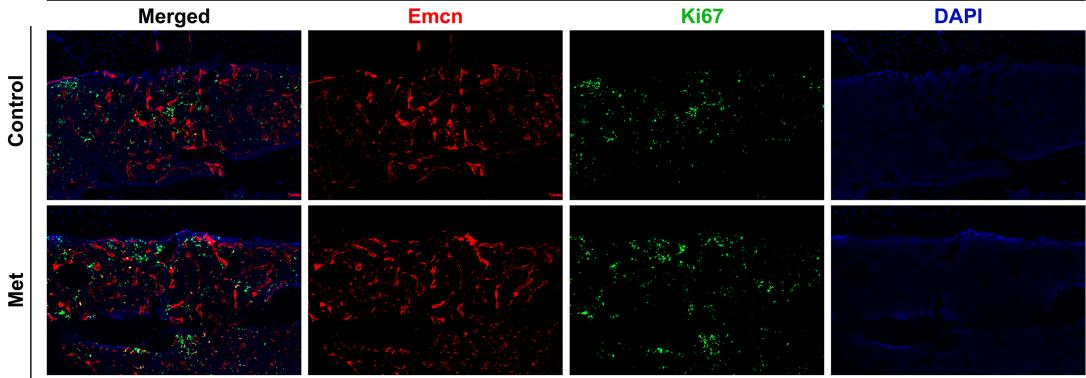

Figure S4

Normal fracture 2W



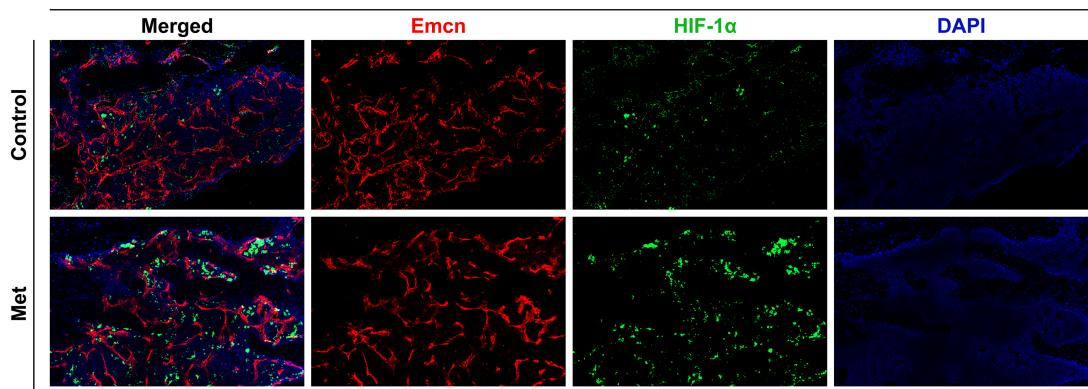

Normal fracture 4W



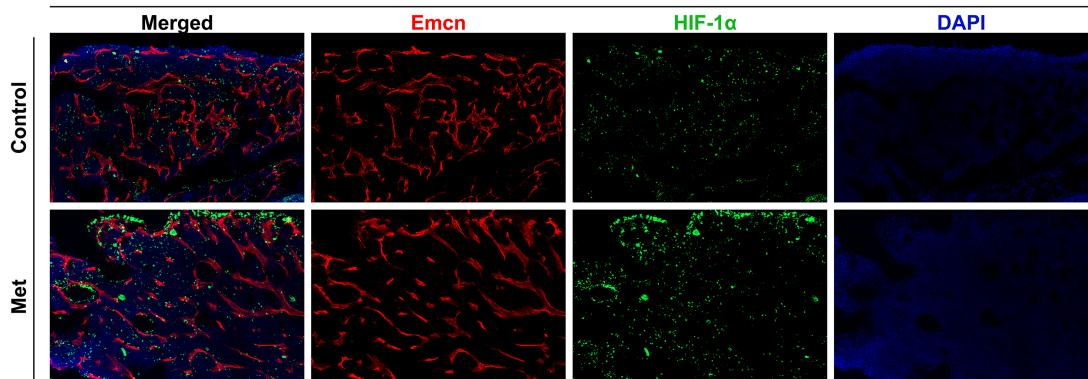

Normal fracture 6W

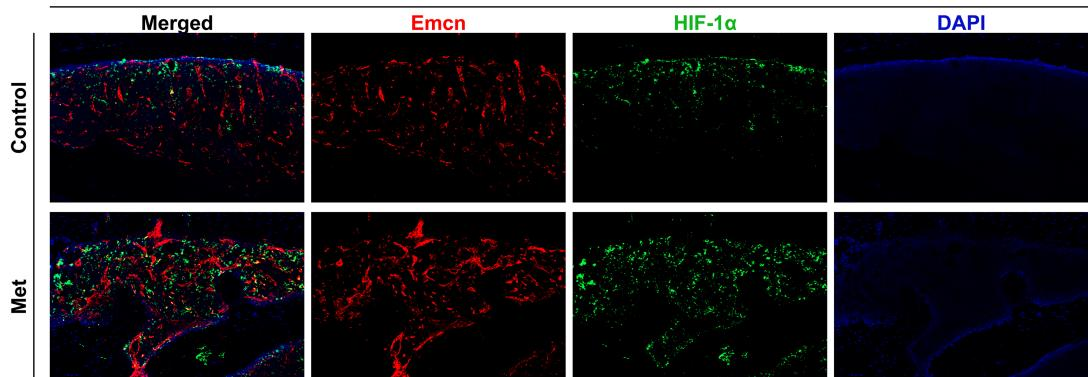

Figure S4

Normal fracture 2W



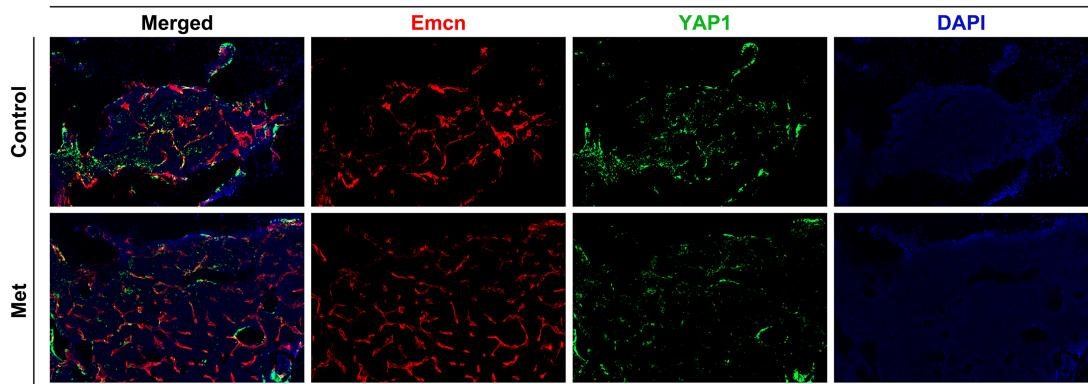

Normal fracture 4W



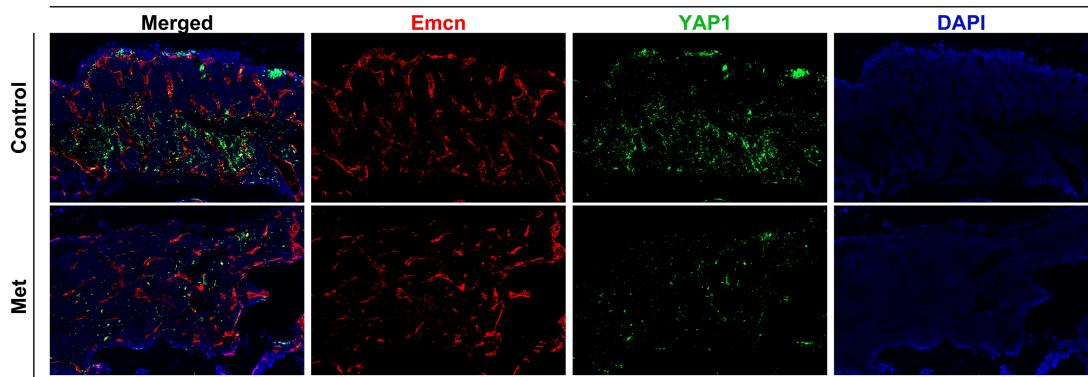

Normal fracture 6W

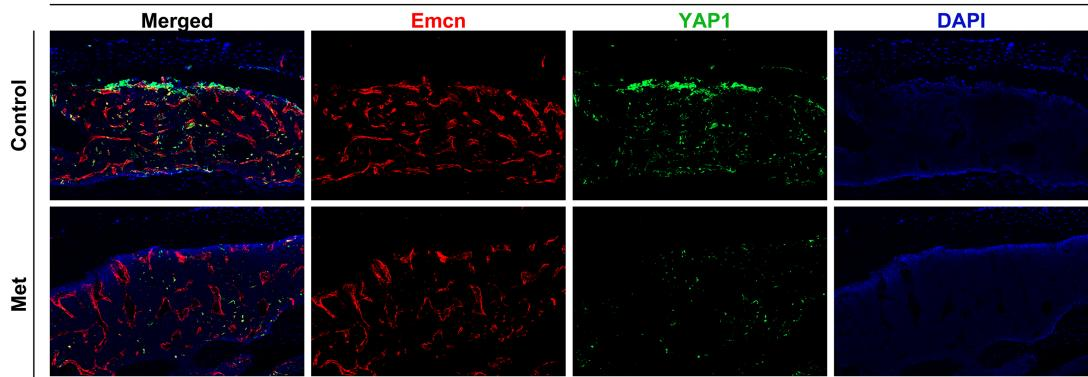

Figure S4

Normal fracture 2W



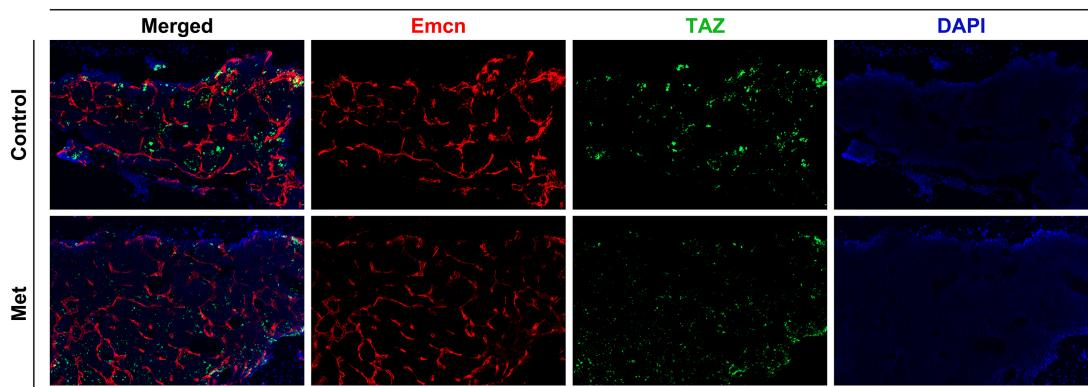

Normal fracture 4W



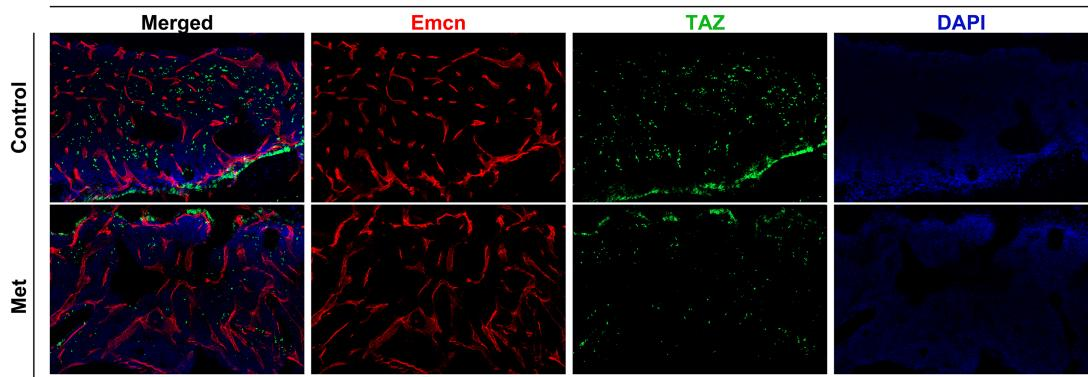

Normal fracture 6W

