Albright's hereditary osteodystrophy

Louise C Wilson, Richard C Trembath

History and terminology

In 1942 Albright *et al*¹ investigated a patient with seizures, hypocalcaemia, and hyperphosphataemia consistent with a diagnosis of hypoparathyroidism. Unexpectedly, repeated injections of bovine parathyroid extract failed to alter the serum calcium or phosphate levels. They concluded the patient was resistant to parathyroid hormone (PTH) rather than deficient and coined the term pseudohypoparathyroidism (PHP). Additional features, (a short stocky build, round face, cutaneous ossification, and metacarpophalangeal abnormalities) were sufficiently distinctive for two unrelated but phenotypically similar patients with hypocalcaemia to be recalled and shown to have PTH resistance. This physical appearance is known as Albright's hereditary osteodystrophy (AHO).

A decade later, Albright *et al*² described a further patient with typical features of AHO but normal serum calcium and phosphate. Recognising the phenotypic similarities but absence of PTH resistance, he named this disorder pseudopseudohypoparathyroidism (PPHP).

Subsequent reports of families where both conditions were segregating suggested an aetiological link.

Correspondence to Dr Wilson, Department of Genetics, University of Leicester, Leicester, LE17RH, UK.

Departments of

Medicine, University

Mothercare Unit for

Clinical Genetics and

of Leicester, Leicester

Genetics and

LE17RH. UK

R C Trembath

Fetal Medicine,

Street, London WC1N1EH, UK

L C Wilson

Institute of Child Health, 30 Guilford

C Wilson

Actiology PTH, like TSH and several other hormones,³

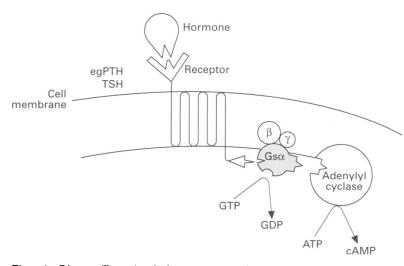

Figure 1 Diagram illustrating the hormone receptor-Gs-adenylyl cyclase pathway.

exerts its effects by stimulating adenylyl cyclase to produce the intracellular second messenger cAMP. Their receptors are coupled to adenylyl cyclase by a signal transducing protein known as Gs, one of a large family of heterotrimeric GTP binding G proteins.⁴⁻⁶ Gs comprises an α , β , and γ subunit (fig 1). The α subunit appears to determine both the receptor and effector specificity.

In 1980 two groups showed that Gs α activity in erythrocyte membranes from patients with PHP was reduced to 50% of normal controls.⁷⁸ Similar reductions have been found in membranes of platelets,⁹ fibroblasts,¹⁰ and renal cortex¹¹ from patients with PHP. Intriguingly, equivalent Gs α reductions have been found in membranes from patients with PPHP, despite their lack of hormone resistance.¹²

Diagnosis and classification

A diagnosis of PHP may be inferred in a patient who has hypocalcaemia, hyperphosphataemia,

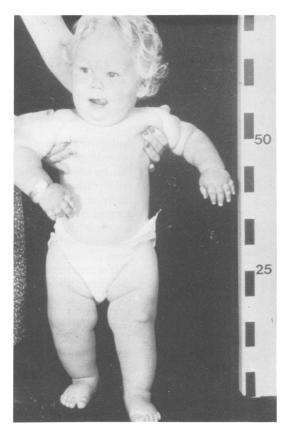

Figure 2 Male infant with AHO.

Table 1 Classification of pseudohypoparathyroidism

Туре	Response to PTH	Phenotype	Multiple hormone resistance	Gsa levels (% controls)	Aetiology
PHP Ia	Blunted cAMP Blunted Pi	АНО	Frequent	50	Deactivating Gsa gene mutation
PHP Ib	Blunted cAMP Blunted Pi	No AHO	No	100	? PTH receptor
PHP Ic	Blunted CAMP Blunted Pi	АНО	Frequent	100	? Defective adenylyl cyclase
PHP II	Normal cAMP Blunted Pi	N₀ AHO	No	100	? Distal to adenylyl cyclase ?phospholipase C pathway ¹⁷
РРНР	Normal cAMP Normal Pi	АНО	No	50	Deactivating Gsa gene mutation

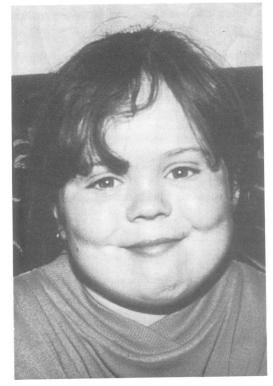

Figure 3 Child with AHO showing round face and short nose with low, flattened nasal bridge.

and raised serum immunoactive PTH levels, providing renal function is normal. Resistance can be shown more directly by assessing the renal response to exogenous PTH.¹³⁻¹⁵ Normally an intravenous bolus of PTH produces a rapid rise in plasma and urinary cAMP with a slower rise in urinary phosphate excretion. Subjects with PHP have blunting of one or both of these responses (table 1).

It is important to note that PHP is not always associated with AHO and in such instances the aetiology is likely to be different. The classification of PHP is therefore based on the response to PTH testing and Gs α levels (table 1).¹⁶⁻¹⁸ The majority of those with PTH resistance and AHO have PHP Ia.

Persons with PPHP have, in addition to the AHO phenotype, a normal renal response to PTH but reduced levels of $Gs\alpha$ (table 1). Use of the term PPHP to denote any person with AHO who is normocalcaemic is unhelpful since periods of normocalcaemia are frequent in

PHP, even when resistance to PTH has been established through PTH infusion testing.

Clinical features

Typical patients with AHO (figs 2 and 3) have a pleasant, affable nature, short, stocky build, round face with a low, flat nasal bridge, short neck, ectopic ossification, brachymetaphalangism, and developmental delay, with or without endocrine abnormalities, and these subjects pose little diagnostic difficulty. However, aspects of the phenotype may vary considerably from one patient to another.

GENERAL APPEARANCE

Fitch¹⁹ noted short stature in 39% of patients with AHO below the age of 18 years and 62% of adults. These findings and longitudinal studies²⁰²¹ suggest that advanced skeletal maturation is a contributing factor. There is typically a shortening of the extremities.²²²³ Occipitofrontal circumference is generally within the normal range but macrocephaly has been described.¹⁹ Obesity is usual and often arises in early childhood.¹⁹

NEUROMUSCULAR

Mental retardation has been reported in 52/66 (70%) hypocalcaemic and 19/64 (30%) normocalcaemic patients with AHO.¹⁹ In PHP Ia, mild to moderate mental retardation occurred in 9/14 (64%) patients.²⁴ There appeared to be a strong correlation with reduced Gs α activity since no patients with PHP Ib had mental retardation in spite of equivalent serum calcium and phosphate abnormalities. While untreated hypothyroidism may contribute to the degree

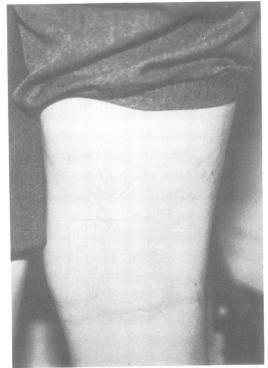

Figure 4 Multiple, small, plaque-like foci of intradermal ossification on the dorsal aspect of the thigh in a child with AHO.

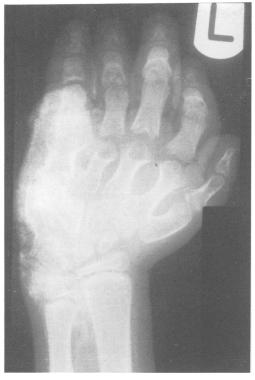

Figure 5 Plain radiograph of hand of a 4.7 year old female with AHO showing a large focus of subcutaneous ossification, brachymetaphalangism (involving all the metacarpals), phalangeal shortening, cone shaped epiphyses, and advanced bone age.

of mental retardation, it is unlikely to be the primary cause.¹⁸²⁴

Our own observations confirm that mental retardation in AHO may range from moderately severe delay to entirely normal educational ability, but is in general mild. Of 16 adults, many have needed remedial help or special schooling but 15/16 (94%) have subsequently been able to live independently, remain in employment and, care for families of their own.

Seizures, usually grand mal, occur in AHO and may be independent of hypocalcaemia. Tetany and largyngeal stridor¹ may occur secondary to hypocalcaemia and the latter, if unrecognised, may result in unnecessary tracheostomy.

ECTOPIC CALCIFICATION

Spranger²⁵ noted cutaneous calcification in 42% of reported patients with PHP and 27% with normocalaemic AHO, intracranial calcification occurring in 33% and 4% respectively.

Cutaneous calcification may be intradermal or subcutaneous, is frequently ossified,¹²⁶⁻²⁸ and has been noted within days of birth.²³ It is usually painless and often appears as multiple small superficial plaques (fig 4), easier to feel than see, with a predilection for the scalp, hands and feet, periarticular regions, abdomen, and chest wall. Larger lumps may occur, occasionally disrupting underlying structures (fig 5).

Intracranial calcification commonly involves the basal ganglia but may involve other structures including the dentate nucleus,²⁹ falx cerebrum,¹ dura, cerebral cortex, and cerebellum.³⁰ Calcification may occur at

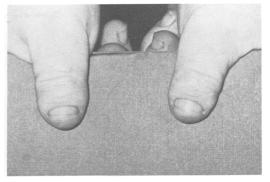

Figure 6 Short, broad thumb nails of an adult with AHO.

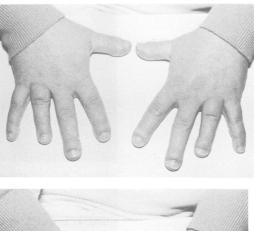

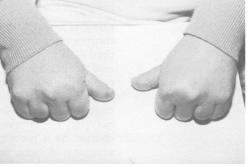

Figure 7 Hands of an adult with AHO showing marked shortening of the fourth metacarpal and distal phalanges with knuckle dimples in the clenched fists.

other sites including the sclera, choroid,³¹ and cardiac ventricular septum.³²

Soft tissue ossification appears to arise by a mechanism independent of serum calcium and phosphate levels since it occurs in PPHP, frequently precedes the biochemical abnormalities in PHP, and is rare in idiopathic hypoparathyroidism. Excision has been recommended for potentially troublesome or disfiguring foci¹⁹²⁸ and, unlike myositis ossificans, surgery does not appear to aggravate the condition (Wilson and Trembath, unpublished observations).³³ In contrast intracranial calcification is probably related to altered calcium/phosphate ratio.

BRACHYMETAPHALANGISM

Hand abnormalities in the PHP and PPHP forms of AHO appear indistinguishable,³⁴ involve both the phalanges and metacarpals, and may be asymmetrical. Shortening of the distal phalanx of the thumb, estimated to occur in 75% of AHO patients,³⁴ is as frequent as metacarpal shortening. This manifests as a short broad thumb nail (fig 6) which may be quan-

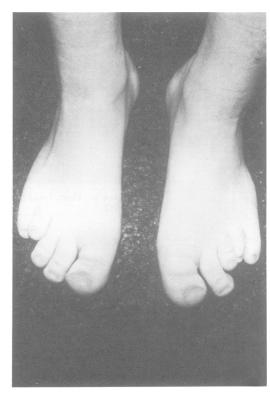

Figure 8 Feet of a child with AHO showing asymmetrical metatarsal shortening and shortened distal phalanges.

tified as a width to length ratio.³⁵ Metacarpal shortening most commonly involves the fourth then fifth metacarpals and least often the second,²³³⁴ but any combination or indeed shortening of all the metacarpals may be observed (figs 5 and 7). When marked it may be recognised by knuckle dimples in the clenched fist (fig 7). However, subtle or generalised shortening is more reliably detected by measurement of bone lengths on x ray and metacarpal pattern profiles.³⁴ It is important to note that the characteristic hand changes evolve with age and may not be apparent until at least 4 years.

Similar abnormalities of the feet (fig 8) occur in at least 70% of persons with AHO, shortening of the fourth then third metatarsals occurring most frequently.²⁹ Phalangeal shortening also occurs but is more difficult to evaluate owing to the wide range of normal variation.

OTHER FEATURES

Eve

Cataracts and lenticular opacities have been

Table 2 Common radiological findings in AHO

General	Hands/feet	Limbs	Axial	Skull
Ectopic calcification/	Metacarpal and phalangeal	Shortened ulna	Caudal narrowing of lumbar	Thickened calvarium with
ossification	shortening	Radial bowing	interpedicular distances	widened diploe
Advanced bone age	Cone shaped, absent,	Tibial bowing		Hyperostosis frontalis interna
Osteoporosis	prematurely fused epiphyses	Coxa vara		Intracranial
•		Coxa valga		calcification
Exostoses	Metacarpal thickening and			Retained teeth
Osteomalacia/ rickets	loss of diaphyseal constriction			Pulp calcifications
Osteitis fibrosa cystica				

described in PHP probably related to the hypocalcaemia/hyperphosphataemia.²⁵ Strabismus occurred in 10% in one series.³⁶ Scleral and choroidal calcification have been observed.³¹

Hearing/olfaction

In our experience a history of glue ear requiring grommets is common in AHO perhaps because of midfacial hypoplasia. Sensorineural hearing loss has been identifed in some patients with PHP Ia.³⁷ Weinstock *et al*³⁸ reported impaired olfaction in 5/5 patients with PHP Ia but 0/7 patients with PHP Ib; however, it is rarely recognised by patients.

Dental

The dental manifestations in PHP include small crowns, thin hypoplastic enamel, pulp calcifications, widened root canals, and delayed eruption of permanent teeth,²⁹³⁹⁻⁴¹ and resemble those of idiopathic hypoparathyroidism.

SKELETAL AND RADIOLOGICAL FEATURES

Radiological findings are summarised in table 2. Notably, in persons with PHP Ia, evidence of osteomalacia or rickets may arise owing to low levels of 1,25 vitamin D, secondary to renal PTH resistance. Conversely, findings of generalised osteoporosis and occasionally osteitis fibrosa cystica²⁹⁴² suggest some preservation of the skeletal remodelling response to the raised levels of circulating PTH.¹⁸⁴²⁴³

In both forms of AHO, bone age measured by the carpal bone (CB) score or the radiusulna-short (RUS) bone score is generally advanced,¹⁹²¹²⁹ the discrepancy with chronological age being greatest for the RUS score.²¹ The cone shaped, absent, and prematurely fused epiphyses in the hands and feet are thought to contribute to metacarpal and phalangeal shortening and, combined with decreased longitudinal growth, to explain the increasing prominence of these bony changes with age.

Exostoses are frequent in AHO but are not usually numerous and are generally distinguishable radiologically from multiple familial exostoses.²⁹

Endocrinological features

Resistance to hormones other than PTH occurs in PHP Ia with effects on the thyroid and gonadal axes being of clinical importance.

THYROID

Hypothyroidism secondary to TSH resistance is common in PHP Ia and has been the presenting feature in some neonates.⁴⁴⁴⁵ In a series of 13 persons with PHP Ia,⁴⁶ 69% were found to have reduced T4, 69% reduced T3, 85% raised TSH, and 92% had an exaggerated TSH response to TRH. Thyroid function should be tested regularly.

GONADAL

Gonadal dysfunction, particularly menstrual irregularity, has been described, probably sec-

ondary to gonadotrophin resistance.404748 In practice, investigation is probably only merited if problems arise.

GROWTH HORMONE

Growth hormone (GH) secretion and GH treatment for short stature in AHO has not been widely evaluated, possibly because short stature is also a feature of the hormone responsive form (PPHP).

Genetics

The human Gsa gene spanning 20kb and 13 exons was cloned in 1988.49 It has been localised to chromosome 20q13⁵⁰⁵¹ and is present in single copy per haploid genome. Heterozygous loss of function mutations of the Gsa gene have been found both in persons with PHP Ia and PPHP. These have predominantly been single base changes⁵²⁻⁵⁵ and small deletions⁵³⁵⁴⁵⁶ with a 43 bp deletion being the largest to date.⁵⁷ So far mutations have been unique to each family and there are no obvious mutation hot spots. Furthermore in five reported families, related persons with PHP Ia and PPHP have been found to have the same Gsa mutation.⁵²⁻⁵⁴ Additional factors therefore appear to influence the phenotype resulting from such Gsa gene mutations and one of these may be the parental origin.

An excess of maternal transmissions has long been recognised in AHO and until recently X linked dominant inheritance was commonly counselled. In a recent review of reported familial cases, offspring with PHP I were found to result exclusively from maternal transmission and the few offspring with PPHP from paternal transmission.⁵⁸ We have noted a concordance of phenotype in nine affected sibs from four different families and in one family have observed a switch in phenotype from PPHP in a female with a paternally derived Gsa abnormality to PHP Ia in her own offspring⁵

This suggests that the Gsa gene may be subject to a parent of origin effect, perhaps through imprinting. Localisation of GNAS, the mouse homologue of Gsa, to an imprinted region of distal mouse chromosome 2 provides some support for this theory.⁵⁹⁶⁰ However, since equivalent reductions in Gsa bioactivity have been found in PHP Ia and PPHP in all membranes so far tested, imprinting would necessarily be operating at a tissue or even cell specific level.⁴

Differential diagnosis

Confusion often arises between McCune-Albright syndrome and AHO although the two are clinically entirely distinct. Remarkably, both result from mutations in the Gsa gene; however, in the McCune-Albright syndrome these are gain of function mutations and occur on a somatic mosaic basis.⁶¹

There is considerable phenotypic overlap between PPHP and acrodysostosis⁶²⁶³ since short stature, brachymetaphalangism, advanced bone age, mental retardation, and many

Similar overlap occurs with the isolated brachydactyly syndromes E and D⁶⁵ since thev may be radiologically indistinguishable from AHO³⁴ and have been observed to segregate in families where AHO is segregating.⁶⁶ Acrodysostosis and the brachydactylies may represent poles of the phenotypic spectrum of AHO and Gsa evaluation will help to resolve this issue.

Other syndromes including Turner's syndrome and multiple familial exostoses are associated with short stature and metacarpal shortening but rarely cause diagnostic confusion.

The soft tissue ossification of myositis ossificans is distinguishable by its location in muscle and frequently painful, disabling nature.⁶⁷ Furthermore, the characteristic single phalanx, or phalangeal fusion of the big toe and shortening of the first metacarpal or proximal phalanx of the thumb in myositis ossificans contrasts with the pattern of shortening in AHO.

AHO has been observed in association with chromosomal abnormalities, specifically 15q68 and 2q69 deletions, but coincidental pathology was not excluded by Gsa measurement.

Other forms of PHP are distinguishable on endocrine and metabolic grounds (table 1).

LCW is an Medical Research Council Clinical Training Fellow. RCT gratefully acknowledges grant support of the Research Trust for Metabolic Diseases of Childhood. The authors wish to thank the many clinicians who have notified us of patients with AHO.

- Anorgane F, Burnett CH, Smith PH, Parson W. Pseudo-hypoparathyroidism—an example of 'Seabright-Bantam syndrome'. Endocrinology 1942;30:922-32.
 Albright F, Forbes AP, Henneman PH. Pseudo-pseudo-hypoparathyroidism. Trans Assoc Am Physicians 1952;65: 337-50.
- 3 Houslay MD. G-protein linked receptors: a family probed by molecular cloning and mutagenesis procedures. *Clin* Endocrinol 1992;**36**:525-34.
- 4 Spiegel AM, Weinstein LS, Shenker A. Abnormalities in G
- Spiegel AM, Weinstein LS, Shenker A. Abnormalities in G protein-coupled signal transduction pathways in human disease. J Clin Invest 1993;92:1119-25.
 Spiegel AM, Shenker A, Weinstein LS. Receptor-effector coupling by G proteins: implications for normal and ab-normal signal transduction. Endocr Rev 1992;13:536-65.
 Simon MI, Strathmann MP, Gautam N. Diversity of G proteins in signal transduction. Science 1991;252:802-8.
 Levine MA, Downs RW Jr, Marx SJ, Singer M, Aurbach GS, Spiegel AM. Deficient activity of guanine nucleotide regulatory protein in erythrocytes from patients with
- regulatory protein in erythrocytes from patients with pseudohypoparathyroidism. *Biochem Biophys Res Commun* 1980;**94**:1319-24.
- , Brickman AS, Kaslow HR, Brothers VM, Bourne 8 Farfel Z HR. Defect of receptor-cyclase coupling protein in pseudo-hypoparathyroidism. N Engl J Med 1980;303:237–42.
 arfel Z, Bourne HR. Deficient activity of receptor-cyclase
- coupling protein in platelets of patients with pseudo-hypoparathyroidism. *J Clin Endocrinol Metab* 1980;51: 1202-4.
- Bourne HR, Kaslow HR, Brickman AS, Farfel Z. Fibroblast defect in pseudohypoparathyroidism, type I: reduced ac-
- treduced activity of receptor-cyclase coupling protein. J Clin Endocrinol Metab 1981;53:636-40.
 Downs RW Jr, Levine MA, Drezner MK, Burch WM Jr, Spiegel AM. Deficient adenylate cyclase regulatory protein in renal membranes from a potient with provide in renal membranes from a patient with phypoparathyroidism. J Clin Invest 1983;71:231-5. with pseudo-

- 12 Levine MA, Jap TS, Mauseth RS, Downs RW, Spiegel AM. Activity of the stimulatory guanine nucleotide-protein is reduced in erythrocytes from patients with pseudohypoparathyroidism and pseudopseudohypo-parathyroidism: biochemical, endocrine, and genetic ana-
- baradrytousin. Obcilenticas, endoctine, and genetic analysis of Albright's hereditary osteodystropy in six kindreds. *J Clin Endocrinol Metab* 1986;62:497-502.
 Chase LR, Melson GL, Aurbach GD. Pseudo-hypoparathyroidism: defective excretion of 3',5'-AMP in response to parathyroid hormone. *J Clin Invest* 1969;48: 1832-44
- 1832-44.
 14 Mallette LE, Kirkland JL, Gagel RF, Law WM Jr, Heath H. III. Synthetic human parathyroid hormone-(1-34) for the study of pseudohypoparathyroidism. J Clin Endocrinol Metab 1988;67:964-72.
- 15 Tomlinson S, Hendy GN, O'Riordan JLH. A simplified assessment of response to parathyroid hormone in hypoparathyroid patients. Lancet 1976;1:62-4.
 Breslau NA. Pseudohypoparathyroidism: current concepts. Am J Med Sci 1989;298:130-40.
- 17 Abou Samra AB, Juppner H, Force T, et al. Expression cloning of a common receptor for parathyroid hormone and parathyroid hormone-related peptide from rat osteo-blast-like cells: a single receptor stimulates intracellular accumulation of both cAMP and inositol triphosphates and increases intracellular free calcium. Proc Natl Acad Sci USA 1992;89:2732–6.
- 18 Spiegel AM. Pseudohypoparathyroidism. In: Scriver CR, Beaudet AL, Sly WS, Valle D, eds. The metabolic basis of inherited disease. 6th ed. New York: McGraw Hill, 1989:
- Fitch N. Albright's hereditary osteodystrophy: a review. Am J Med Genet 1982;11:11-29.
 de Wijn EM, Steendijk R. Growth and development in a girl
- with pseudohypoparathyroidism and hypoparathyroidism. Acta Paediatr Scand 1982;71:657–60.
- 21 de Wijn EM, Steendijk R. Growth and maturation in pseudo-hypoparathyroidism; a longitudinal study in 5 patients. Acta Endocrinol 1982;101:223-6.
- Geomine L. Albright's hereditary poly-osteochondro-dystrophy. Acta Genet Med Geneillol 1965;14:226–81.
 Steinbach HL, Rudhe U, Jonsson M, Young DA. Evolution
- of skeletal lesions in pseudohypoparathyroidism. Radiology 1965;85:670-6.
- 1965;85:670-6.
 Farfel Z, Friedman E. Mental deficiency in pseudo-hypoparathyroidism type I is associated with Ns-protein deficiency. Ann Intern Med 1986;105:197-9.
 Spranger JW. Skeletal dysplasias and the eye: Albright's hereditary osteodystrophy. Birth Defects 1969;5:122-8.
 Eyre WG, Reed WB. Albright's hereditary osteodystrophy with currenceus hope formation. Arch Demend 1072;1104.
- with cutaneous bone formation. Arch Dermatol 1971;104: 635
- 635-42.
 Brook CGD, Valman HB. Osteoma cutis and Albright's hereditary osteodystrophy. Br J Dermatol 1971;85:471-5.
 Prendiville JS, Lucky AW, Mallory SB, Mughal Z, Mimouni F, Langman CB. Osteoma cutis as a presenting sign of pseudohypoparathyroidism. Pediatr Dermatol 1992;9: 11 9 11_8
- 29 Steinbach HL, Young DA. The roentgen appearance of Stenbach RL, Folding DR. The Toeffel appearance of pseudohypoparathyroidism (PH) and pseudo-pseudo-hypoparathyroidism (PPH). Differentiation from other syndromes associated with short metacarpals, metatarsals, and phalanges. Am *J Roentgenol* 1966;97:49-66.
 Illum F, Dupont E. Prevalences of CT-detected calcification in the basal ganglia in idiopathic hypoparathyroidism and pseudohymoprethyroidism. Neurocology 1095:27:32-7
- pseudohypoparathyroidism. Neuroradiology 1985;27:32-7. 31 Wong S, Zakov ZN, Albert DM. Scleral and choroidal calcifications in a patient with pseudohypoparathyroidism. Br J Ophthalmol 1979;63:177-80.
 32 Schuster V, Sandhage K. Intracardiac calcifications in a case
- of pseudohypoparathyroidism type Ia (PHP-Ia). Pediatr Cardiol 1992;13:237-9.

- Gardiol 1992;13:237-9.
 Hewitt M, Chambers TL. Early presentation of pseudo-hypoparathyroidism. J R Soc Med 1988;81:66-7.
 Poznanski AK, Werder EA, Giedion A. The pattern of shortening of the bones of the hand in PHP and PPHP a comparison with brachydactyly E, Turner syndrome, and acrodysostosis. Radiology 1977;123:707-18.
 Ray EW, Gardner LI. Pseudo-pseudo-hypoparathyroidism as an allelic form of pseudo-hypoparathyroidism: report of the youngest case, with description of a diagnosite screening technique. Am J Dis Child 1959;96:599-601.
 Drezner MK, Neelon FA. Pseudohypoparathyroidism. In: Stanbury JB, Wyngaarden JB, Fredrickson DS, Goldstein JL, Brown MS, eds. The metabolic basis of inherited disease. 5th ed. New York: McGraw Hill, 1983:1508-27.
 Koch T, Lehnhardt E, Bottinger H, et al. Sensorineural hearing loss owing to deficient G proteins in patients with pseudohypoparathyroidism: results of a multicentre study. Eur J Clin Invest 1990;20:416-21.
 Weinstock RS, Wright HN, Spiegel AM, Levine MA, Moses

- Eur J Clin Invest 1990;20:416-21.
 88 Weinstock RS, Wright HN, Spiegel AM, Levine MA, Moses AM. Olfactory dysfunction in humans with deficient guanine nucleotide-binding protein. Nature 1986;322:635-6.
 89 Ritchie GM. Dental manifestations of pseudohypoparathyroidism. Arch Dis Child 1965;40:565-72.
 40 Faull CM, Welbury RR, Paul B, Kendall-Taylor P. Pseudohypoparathyroidism: its phenotypic variability and associated disorders in a large family. Q J Med 1991;78: 251-64.
- sociated disorders in a large family. Q J Med 1991;78: 251-64.
 41 Croft LK, Witkop CJ Jr, Glas JE. Pseudohypopara-thyroidism. Oral Surg 1965;20:758-70.

- 42 Burnstein MI, Kottamasu SR, Pettifor JM, Sochett E, Ellis BI, Frame B. Metabolic bone disease in pseudo-hypoparathyroidism: radiologic features. *Radiology* 1985; 155:351-6
- Kerr D, Hosking DJ. Pseudohypoparathyroidism: clinical expression of PTH resistance. Q *J Med* 1987;65:889-94.
 Levine MA, Jap TS, Hung W. Infantile hypothyroidism in the provided of the second second
- Levine MA, Jap 13, Fung W. Infantule hypothyroldism in two sibs: an unusual presentation of pseudo-hypoparathyroidism type Ia. *J Pediatr* 1985;107:919-22.
 Weisman Y, Golander A, Spirer Z, Farfel Z. Pseudo-hypoparathyroidism type Ia presenting as congenital hypo-thyroidism. *J Pediatr* 1985;107:413-5.
 Levine MA, Downs RW Jr, Moses AM, et al. Resistance to multiple homographic participation of the pseudo-hypoparathyroidism type Ia presenting as congenital hypo-thyroidism. *J Pediatr* 1985;107:413-5.
- multiple hormones in patients with pseudohypo-parathyroidism. Association with deficient activity of guanine nucleotide regulatory protein. Am J Med 1983;74:
- 47 Shima M, Nose O, Shimizu K, Seino Y, Yabuuchi H, Saito T. Multiple associated endocrine abnormalities in a patient with pseudohypoparathyroidism type 1a. Eur J Pediatr 988;147:536-8.
- Wolfsdorf JI, Rosenfield RL, Fang VS, Kobayashi R, Razdan AK, Kim MH. Partial gonadotrophin-resistance in pseudohypoparathyroidism. Acta Endocrinol 1978;88:321– 48
- Kozasa T, Itoh H, Tsukamoto T, Kaziro Y. Isolation and characterization of the human G_{α} gene. Proc Natl Acad 49 Sci USA 1988:85:2081-5
- Sci USA 1988;35:2081-5.
 Gejman PV, Weinstein LS, Martinez M, et al. Genetic mapping of the Gs-a subunit gene (GNAS 1) to the distal long arm of chromosome 20 using a polymorphism detected by denaturing gradient gel electrophoresis. Genomics 1991;9:782-3.
 Bao, W. Schnitter S. Hangmann, L. G. protein Ge alpha
- Genomics 1991;9:'782-3.
 51 Rao VV, Schnittger S, Hansmann I. G protein Gs alpha (GNAS 1), the probable candidate gene for Albright hereditary osteodystrophy, is assigned to human chromo-some 20q12-q13.2. Genomics 1991;10:257-61.
 52 Patten JL, Johns DR, Valle D, et al. Mutation in the gene encoding the stimulatory G protein of adenylate cyclase in Albright's hereditary osteodystrophy. N Engl J Med 1000-327:1412-9
- 1990;322:1412-9. Weinstein LS, Gejman PV, Friedman E, *et al.* Mutations of
- the Gs alpha-subunit gene in Albright hereditary osteo-
- the Gs alpha-subunit gene in Albright hereditary osteo-dystrophy detected by denaturing gradient gel electro-phoresis. Proc Natl Acad Sci USA 1990;87:8287-90.
 54 Miric A, Vechio JD, Levine MA. Heterogeneous mutations in the gene encoding the alpha-subunit of the stimulatory G protein of adenylyl cyclase in the Albright hereditary osteodystrophy. J Clin Endocrinol Metab 1993;76:1560-8.
 55 Wilson LC, Oude Luttikhuis MEM, Fraser WD, Clayton PT, Trembath RC. Parental origin of Gss gene mutations in Albright's hereditary osteodystrophy. J Med Genet (in press)
- Weinstein LS, Gejman PV, de Mazancourt P, American N, 56
- Weinstein LS, Gejman PV, de Mazancourt P, American N, Spiegel AM. A heterozygous 4-bp deletion mutation in the Gs alpha gene (GNAS1) in a patient with Albright hereditary osteodystrophy. *Genomics* 1992;13:1319–21.
 Oude Luttikhuis MEM, Wilson LC, Leonard JV, Trembath RC. Characterization of a de novo 43 base pair deletion of the Gsα gene in Albright hereditary osteodystrophy. *Genomics* 1994:21;455–7.
- 58 Davies SJ, Hughes HE. Imprinting in Albright's hereditary osteodystrophy. *J Med Genet* 1993;30:101-3.
 59 Ashley PL, Ellison J, Sullivan KA, Bourne HR, Cox DR.
- Chromosomal assignment of the murine G_{α} and G_{α} genes. Implications for the obese mouse. J Biol Chem 1987;262:15299-301.
- Cattanach BM, Kirk M. Differential activity of maternally and paternally derived chromosome regions in mice. Nature 1985;315:446-8. Weinstein LS, Shenker A, Gejman PV, Merino MJ, Fried-
- 61 Weinstein LS, Shenker A, Geiman PV, Merino MJ, Friedman E, Spiegel AM. Activating mutations of the stimulatory G protein in the McCune-Albright syndrome. N Engl J Med 1991;325:1688-95.
 Robinow M, Pfeiffer RA, Gorlin RJ, et al. Acrodysostosis: a syndrome of peripheral dysostosis, nasal hypoplasia and mental retardation. Am J Dis Child 1971;121:195-203.
 Butler MG, Rames LJ, Wadlington WB. Acrodysostosis: report of a 13-year-old boy with review of literature and meacemental needed boy and mental retard and syndrome for the syndrome of the syndrome
- metacarpophalangeal pattern profile analysis. Am J Med Genet 1988;30:971-80.
- 64 Ablow RC, Hsia YE, Brandt IK. Acrodysostosis coinciding with pseudohypoparathyroidism and pseudo-pseudo-hypoparathyroidism. Am J Roentgenol 1977;128:95-9.
 65 Fitch N. Classification and identification of inherited bra-
- Graudal N, Milman N, Nielsen LS, Niebuhr E, Bonde J.
 Coexistent pseudohypoparathyroidism and D bra-chydactyly in a family. *Clin Genet* 1986;30:449–55.
 Connor JM, Evans DAP. Fibrodysplasia ossificans pro-
- 67 gressiva: the clinical features and natural history of 34 patients. *J Bone Joint Surg (Br)* 1982;64:76-83.
 68 Hedeland H, Berntorp K, Arheden K, Kristoffersson U. Pseudohypoparathyroidism type I and Albright's her-
- editary osteodystrophy with a proximal 15q chromosomal deletion in mother and daughter. Clin Genet 1992;42:: 129 - 34
- 69 Phelan MC, Rogers RC, Byrd LK. Albright hereditary osteodystrophy and del(2)(q37) in two unrelated in-dividuals. Am J Hum Genet 1993;53 (suppl): 484.