Supplementary Fig. 1



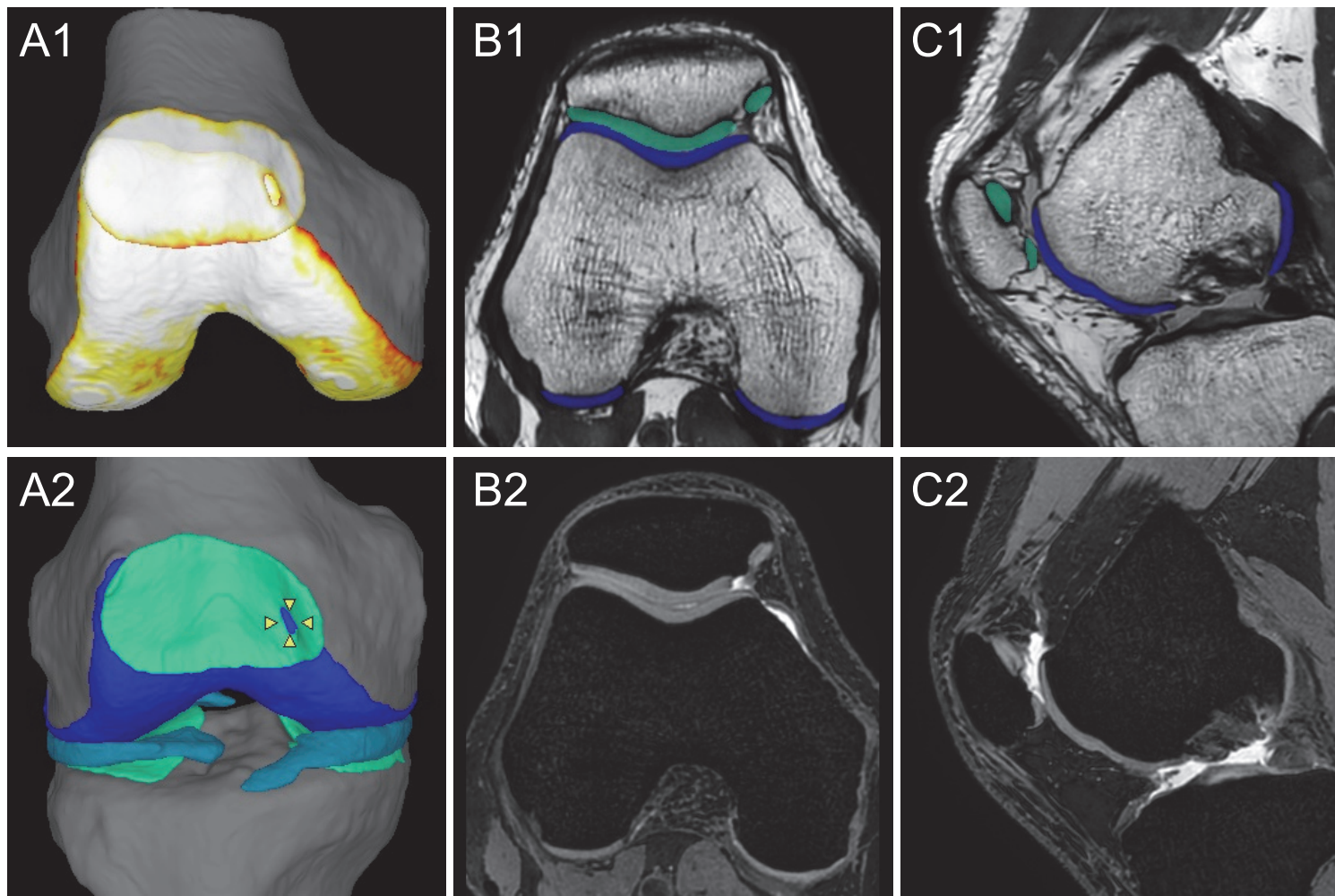

Supplementary Fig. 2-1 (continued)

Medial patellar cartilage lesions in all subjects



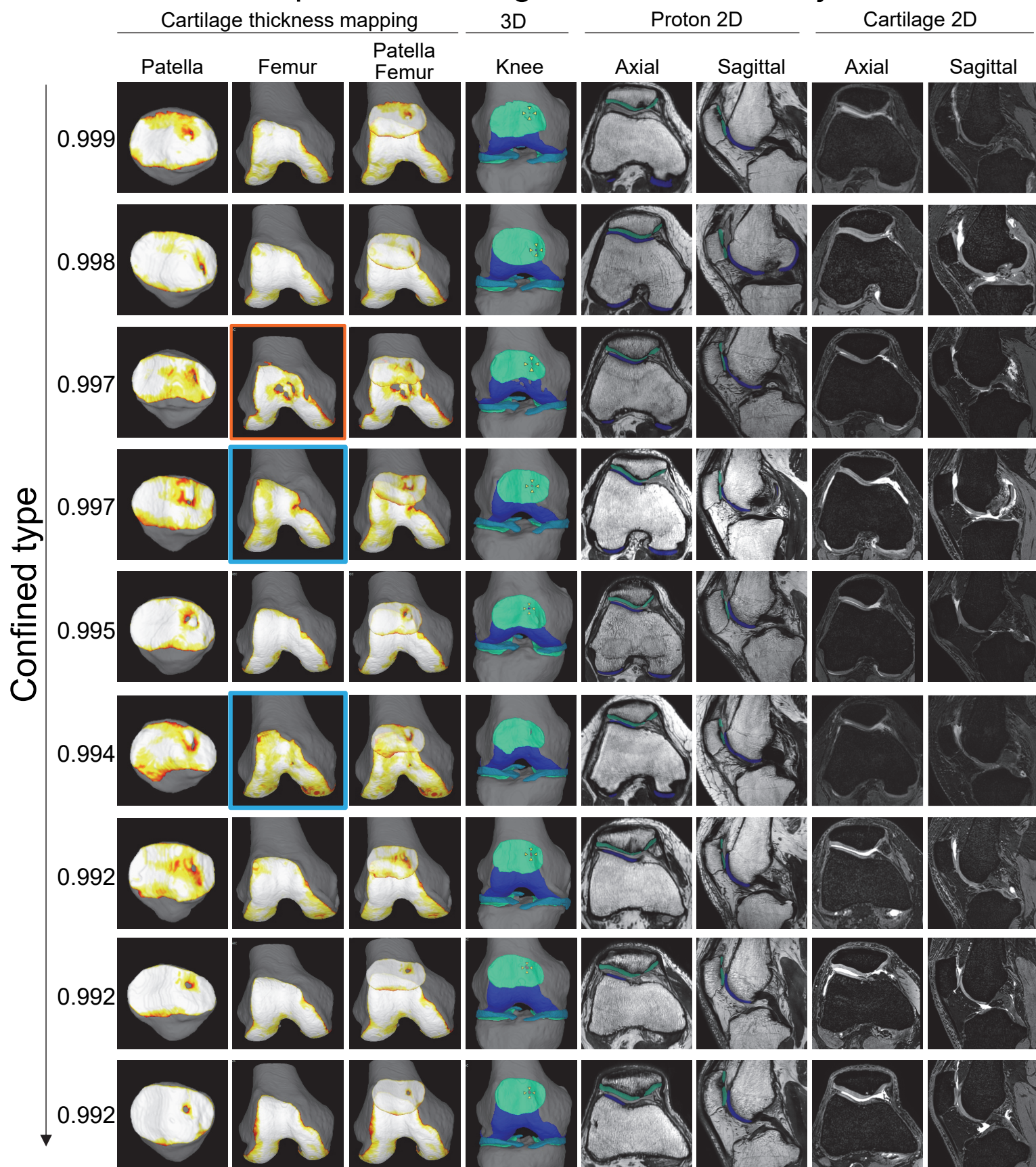

Supplementary Fig. 2-2 (continued)

Medial patellar cartilage lesions in all subjects



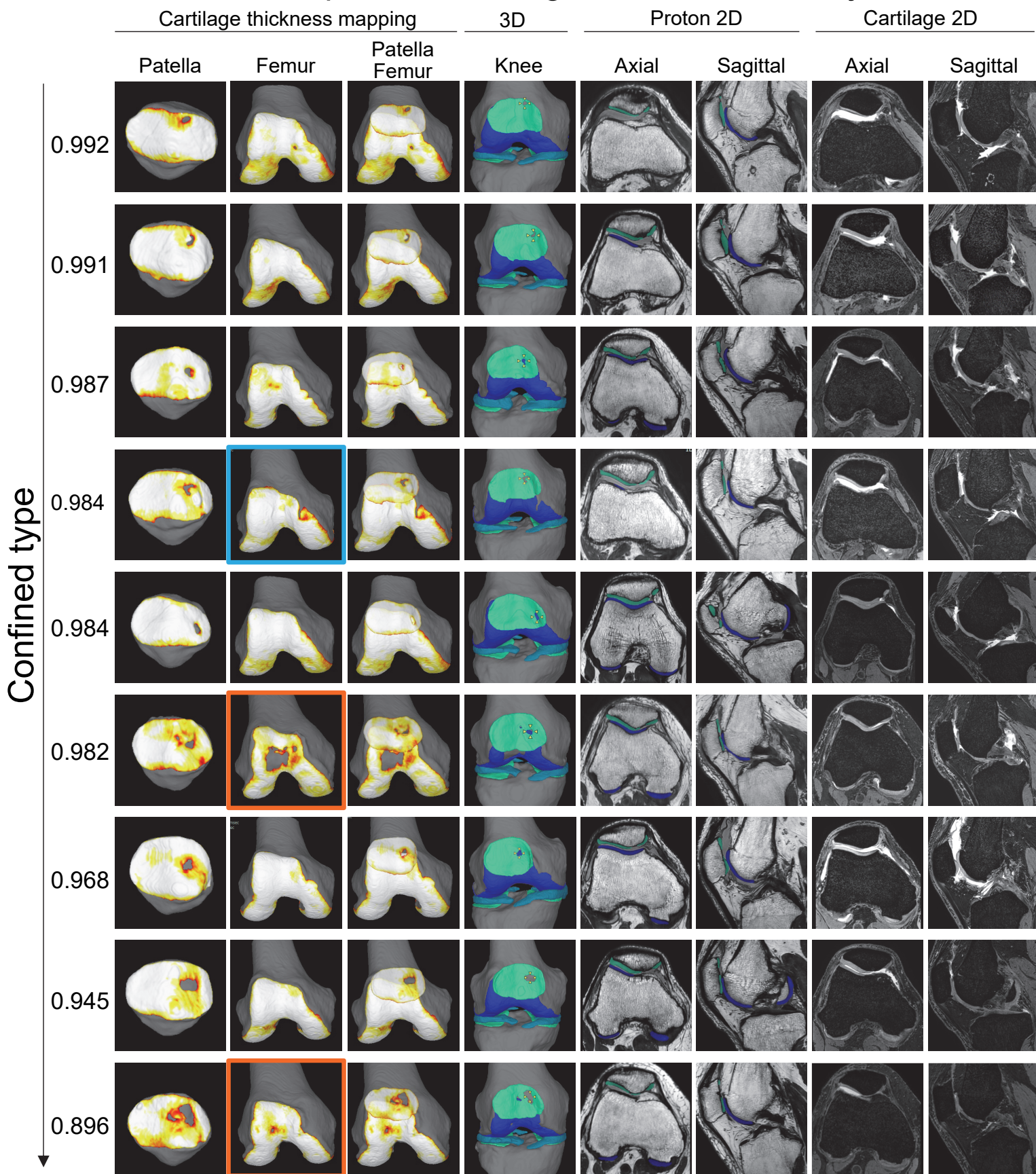

Supplementary Fig. 2-3

Medial patellar cartilage lesions in all subjects



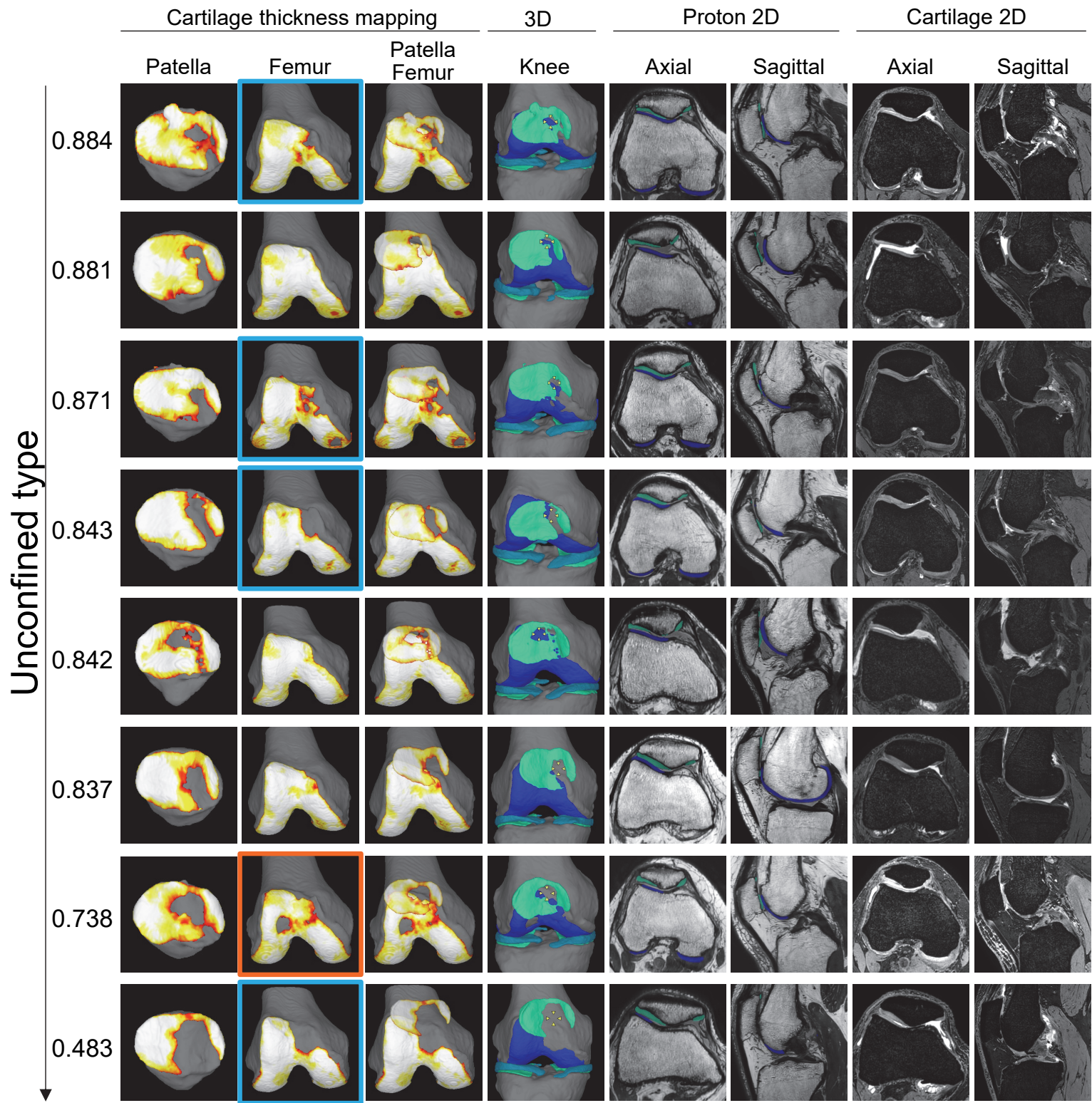

Supplementary Fig. 3

Lateral patellar cartilage lesions in all subjects

