



Supplemental Figure 1: RCA/SVC coronary fistula via cardiac MRI, axial. An axial slice from cardiac MRI showing the SVC (blue asterisk) and an abnormal connection (arrow).



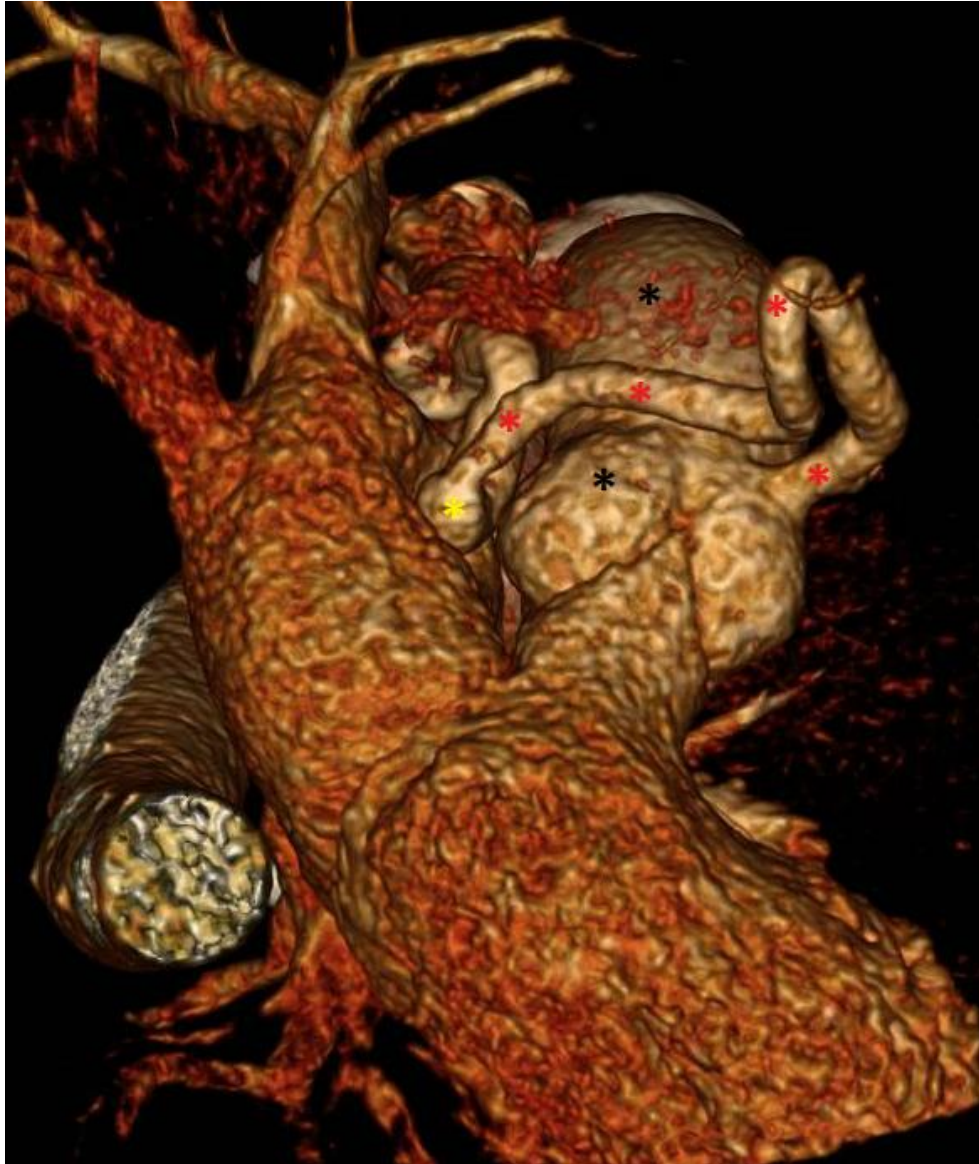

Supplemental Figure 2: EKG gated CTA chest, cranial view. Another 3D reconstruction from the EKG gated CTA showing an abnormal RCA-SVC connection (yellow asterisk) via a fistula (red asterix). The aorta (black asterix) is also visualized with its root.