## Supplementary Figure 1

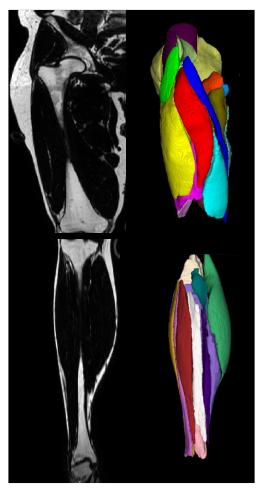

Coronal Dixon MRI fat images of the right upper and lower leg, with 3D muscle segmentation maps.