Letters to the Editor

The results accord with the suggestion that $C \ pylori$ is able to neutralise bactericidal gastric acid very rapidly by buffering H⁺ ions. The rapid alkalinisation of the microenvironment around $C \ pylori$ seems likely to be mediated by the great amount of active urease available in the outer membrane of the bacterium. Thus urease of $C \ pylori$ is a highly active enzyme that may be associated with virulence by different means: first, the urease activity protects the bacterium from the gastric acid; and secondly, the generated ammonia may then cause cytopathic effects like cell damage and possibly inflammation.⁵ G BODE

P MALFERTHEINER M NILIUS G LEHNHARDT H DITSCHUNEIT Department of Internal Medicine II, University Clinic Ulm, Steinhövelstr. 9, D-7900 Ulm, West Germany

References

- 1 Marshall BJ. Campylobacter pyloridis and gastritis. J Infect Dis 1986;53:650-7.
- 2 Taylor M, Karim QN. Urease activity of Campylobacter pylori. J Clin Pathol 1988;41:112.
- 3 Mobley HLT, Cortesia MJ, Rosenthal LE, Jones BD. Characterization of urease from Campylobacter pylori. J Clin Microbiol 1988;26:831-6.
- 4 McLean RJC, Cheng KJ, Gould WD, Nickel JC, Costerton JW. Histochemical and biochemical urease localization in the periplasma and outer membrane of two Proteus mirabilis strains. Can J Microbiol 1986; 32:772-8.
- 5 Barer MR, Elliott TSJ, Berkeley D, Thomas JE, Eastham EJ. Cytopathic effects of Campylobacter pylori urease. J Clin Pathol 1988;41:597.

Campylobacter pylori associated acute gastritis in a child

The frequent association between Campylobacter pylori and chronic gastritis is well documented.¹ Marshal et al showed that this organism can cause acute gastritis in volunteers.² Marshal et al suggested that chronic gastritis associated with C pylori is preceded by an acute phase which is usually undiagnosed.² We could find only one such case.³ In this case the micro-organism was not cultured and it was only shown by histological techniques. We report a case of C pyloriassociated acute gastritis occurring in a child, in whom the diagnosis was confirmed by histological and microbiological methods.

An 8 year old boy was admitted to hospital with a three week history of epigastric pain

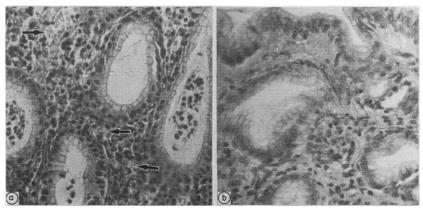

Figure (a) Antral mucosa before treatment. Presence of a dense, diffuse inflammatory infiltrate, mainly composed of polymorphonuclear leucocytes in the lamina propria and inside glands. Congested vessels are present (arrows). (b) Antral mucosa after treatment. Presence of a few mononuclear cells in the lamina propria. (Haematoxylin and eosin.)

and vomiting. The child was malnourished and there was no history of drug intake. A gastroduodenoscopy showed multiple erosions surrounded by red and friable mucosa in the antrum and body of the stomach. Biopsy specimens were taken from duodenum, stomach (fundus, body, and antrum), and oesophagus for histological assessment, immunoperoxidase staining,⁴ and bacteriology.⁵

Histologically, the antral mucosa showed oedema, hyperaemia, and an intense polymorphonuclear neutrophyl leucocyte infiltration in the lamina propria, mucus layer, and inside the glands (fig 1a). The oxyntic mucosa showed mononuclear inflammatory cells in the lamina propria. Immunoperoxidase staining showed C pylori as dark brown, curved, or spiralled bodies within the gastric mucus, adherent to the epithelial cell surface and inside the antral glands. Brush smears of antral gastric mucosa showed curved and spiral Gram negative micro-organisms. Preformed urease tests were positive in biopsy specimens from fundus, body and antrum, and negative from oesophagus and duodenum. Culture of the biopsy specimens from gastric fundus, body and antrum showed a heavy growth of Cpylori. The micro-organism had in vitro sensitivity to amoxycillin. No growth was observed in culture of specimens from oesophagus and duodenum. The patient was treated with oral amoxycillin (750 mg/day as three equal portions every eight hours, for one month). Within one week of treatment the symptoms. disappeared. Biopsy specimens after treatment showed antral mild residual gastritis (fig 1b). C pylori was not shown by immunoperoxidase technique,

Gram stain, preformed urease test, or by culture.

The patient presented a clinical, endoscopic, and histological picture of acute gastritis that was associated with *C pylori*. We believe that *C pylori* might be a more common causative agent of acute gastritis than previously thought.

AJA BARBOSA* DULCIENE MM QUEIRO2† EN MENDES† GA ROCHA† ANFRISINA ST CARVALHO‡ *Department of Pathology, tLaboratory of Research in Bacteriology, and ‡Department of Pediatrics, Faculdade de Medicina da UFMG, 30130 Belo Horizonte, Brazil

References

- Marshall BJ, Warren JR. Unidentified curved bacilli on gastric epithelium in active chronic gastritis. *Lancet* 1983;1:1273-5.
- 2 Marshall BJ, Armstrong JA, McGechie DB, Glancy RJ. Attempt to fulfil Koch's postulates for pyloric Campylobacter. Med J Aust 1985;142:436-9.
- 3 Salmeron M, Desplaces N, Lavergne A, Houdart R. Campylobacter like organisms and acute purulent gastritis. Lancet 1986;ii:975-6.
- 4 Barbosa AJA, Queiroz DMM, Mendes EN, Rocha GA, Lima GF Jr, Oliveira CA. Immunocytochemical identification of Campylobacter pylori in gastritis and correlation with culture. Arch Pathol Lab Med 1988;112:523-5.
- 5 Queiroz DMM, Mendes EN, Rocha GA. Indicator medium for isolation of Campylobacter pylori. J Clin Microbiol 1987;25:2378-9.