

Appendix 1



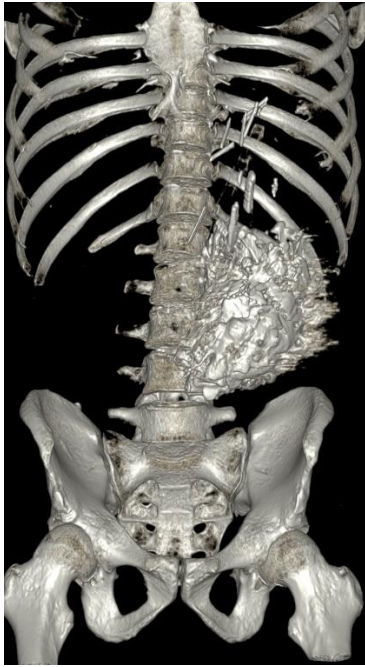

Supplemental Figure 1: Three-dimensional computed tomography showing the presence of hyperdense material at the gastric endoluminal site.



Supplemental Figure 2: Many plastic, wooden and metal objects were surgically removed from the patient's stomach.