SCIENTIFIC SECTION

REVIEW ARTICLE

Clinical and roentgenographic aspects of pseudogout: a study of 50 cases and a review

ADEL G. FAM, MD, MRCP[UK], FRCP[C], FACP; JAMES R. TOPP, MD, FRCP[C], FACP; HOWARD B. STEIN,* MD, FRCP[C]; A. HUGH LITTLE, MD, FRCP[C]

Pseudogout, defined as recurrent acute arthritis due to intrasynovial deposition of calcium pyrophosphate dihydrate crystals, is a relatively common arthritic disorder of the elderly. The clinical and roentgenographic aspects of 50 cases of pseudogout in hospitalized patients are reviewed in this paper. Oligoarticular and polyarticular episodes were observed in half of these patients. Antecedent problems included infection, trauma, surgery and vascular events. Consistent with previous reports, most patients had roentgenographic evidence of chondrocalcinosis. A third had asymptomatic capsular or periarticular calcific deposits or both, and a third had pyrophosphate arthropathy, a progressive, destructive, accelerated form of osteoarthritis. An attack of pseudogout may offer a clue to the presence of an unsuspected metabolic disease, such as primary hyperparathyroidism or idiopathic hemochromatosis.

La pseudo-goutte, définie comme étant une arthrite aiguë récidivante due au dépôt intrasynovial de cristaux de pyrophosphate de calcium dihydraté, est une affection arthritique relativement fréquente chez les gens âgés. On étudie ici les aspects cliniques et radiologiques de 50 cas de pseudo-goutte chez des patients hospitalisés. Des atteintes oligoarticulaires ou polyarticulaires ont été observées chez la moitié de ces patients. On a relevé des antécédents d'infection, de traumatisme, de chirurgie et de maladies vasculaires. En commun avec les rapports précédents, la plupart des patients montrait des signes radiologiques de chondrocalcinose. Un tiers avaient des dépôts capsulaires ou périarticulaires de calcium mais étaient asymptomatiques, et un tiers souffraient d'arthropathie à pyrophosphate, une forme d'arthrose destructrice et d'évolution accélérée. Une crise de pseudo-goutte peut être l'indice d'une maladie métabolique insoupçonnée telle que l'hyperparathyroïdie primaire ou l'hémochromatose idiopathique.

Calcium pyrophosphate dihydrate crystal deposition disease is a relatively common arthritic disorder that occurs most often in elderly patients. It may manifest clinically as attacks of acute arthritis asso-

From the department of medicine, University of Toronto and Sunnybrook Medical Centre, Toronto

*Now at St. Paul's Hospital, Vancouver

Reprint requests to: Dr. Adel G. Fam, Rheumatic disease unit, Sunnybrook Medical Centre, 2075 Bayview Ave., Toronto, Ont. M4N 3M5

ciated with the intra-articular deposition of calcium pyrophosphate dihydrate crystals (pseudogout syndrome).1,2 Roentgenographic features include articular chondrocalcinosis (calcification of hyaline or fibrous articular cartilage or both),1,3-11 capsular or periarticular calcific deposits or both,7,10-14 and pyrophosphate arthropathy, a progressive, destructive, accelerated form of osteoarthritis with distinctive roentgenographic ings. 7,9-11,15-26 Although most cases are idiopathic, there are rare familial forms,²⁷⁻²⁹ and the condition has been observed in coincidence with other metabolic disorders.³⁰ This report describes 50 hospitalized patients with acute pseudogout seen in the 7-year period 1972 through 1978.

Methods

All patients included in the study had acute pseudogout, as defined by the demonstration of intra-articular rhomboid, rod-shaped or needle-shaped crystals of calcium pyrophosphate dihydrate.31 The criteria for identifying the crystals were quite strict, requiring that they show both a triclinic form and a weakly positive birefringence when studied by compensated polarized light microscopy. Forty-seven patients met the diagnostic criteria for definite pseudogout.32 The other three had no calcinosis and fell into the "probable" category. The clinical data obtained from all 50 patients included their age and sex, any history of previous attacks, and information on the pattern of their articular symptoms, factors that precipitated these symptoms, associated metabolic diseases and the extent of clinical osteoarthritis. Laboratory investigations included: complete blood count; measurement of the erythrocyte sedimentation rate (by the Westergren method); determination of the serum urea nitrogen, calcium, phosphorus, alkaline phosphatase, albumin, uric acid

and iron concentrations and the serum iron-binding capacity; tests for rheumatoid factor (by latex fixation) and fluorescent antinuclear antibody; and synovial fluid analysis. The synovial fluid leukocyte count was determined using saline as a diluent. An "arthritis survey", including roentgenograms of hands, wrists, elbows, shoulders, hips, pelvis, knees, feet and spine, was obtained in 40 patients. The remaining 10 patients had limited roentgenographic studies. The knee roentgenograms were graded for the degree of osteoarthritis by the criteria of the Empire Rheumatism Council.33

Results

Clinical findings (Table I and Fig. 1)

Episodes of pseudogout involved a single joint in 25 patients, two joints in 16 and three or more

Age (yr)	No. of patients	Sex	
		Female	Male
50-59	2	1	1
60-69	9	5	4
7079	20	13	7
8089	18	12	6
90+	1	_	1

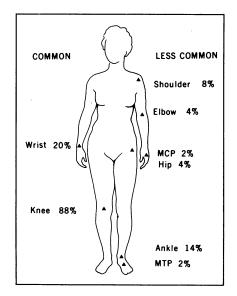

FIG. 1—Pattern of joint involvement in 50 patients with pseudogout. MCP = metacarpophalangeal, MTP = metatarsophalangeal.

joints in 9. The knee and wrist joints were the most commonly affected. The arthritis was characterized by a sudden onset of pain and swelling, associated with tenderness and variable degrees of warmth, redness and effusion. It was the first attack of pseudogout for 20 patients; the remaining 30 had had one or more previous attacks. In 35 patients the attacks occurred during the course of another illness for which the patient was already hospitalized. Antecedent events included an infection in 12 patients, acute myocardial infarction in 7, congestive cardiac failure in 4, nonoperative trauma in 4, a surgical procedure in 3, acute alcoholic intoxication in 2, and single cases of cerebral infarction, subarachnoid hemorrhage and pernicious anemia. The remaining 15 patients were in hospital because of the acute arthritis, which was often polyarticular. In three of these patients pseudogout was misdiagnosed as pyogenic arthritis because of a high synovial leukocyte count.

The pseudogout episodes responded well to joint aspiration and therapy with phenylbutazone, indomethacin or corticosteroids injected into the joint. Colchicine was tried in two patients, but the response was poor. With treatment the attacks lasted from 2 to 15 (mean 5.3) days.

Laboratory findings

A synovial fluid leukocyte count was available for 30 patients (Table II). The number of leukocytes varied with the duration of the patient's symptoms before joint aspiration: samples of fluid examined

Table II—Number of leukocytes in specimens of synovial fluid from 30 patients with pseudogout

No. of leukocytes/mm³ No. of samples

< 200 1
200-2000 5
2001-50 000 21
> 50 000 3

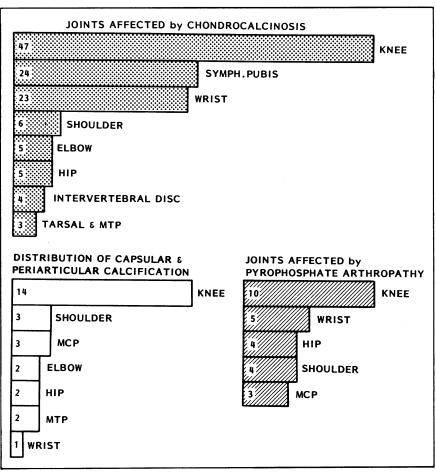

FIG. 2—Specific radiologic findings in 50 patients with pseudogout.

within 2 to 4 days of the onset of symptoms yielded higher counts than those studied a week or more later. Between 38% and 100% (mean 88.6%) of the leukocytes were neutrophils. Calcium pyrophosphate dihydrate crystals were seen both intra- and extracellularly. During acute episodes the erythrocyte sedimentation rate rose moderately in 44 patients. The results of rheumatoid factor tests were negative in 40 patients, weakly positive (titre less than 1:320) in 5 and unavailable in 5. Nine patients had diabetes mellitus, four had asymptomatic hyperuricemia, three had primary hyperparathyroidism and one had idiopathic hemochromatosis. In two of the three patients

B

FIG. 3—Chondrocalcinosis of (A) meniscus of knee, (B) hyaline articular cartilage of knee and (C) triangular fibrocartilage of wrist.

with primary hyperparathyroidism acute pseudogout was the first clue to the underlying metabolic disorder. The third patient had an attack of pseudogout 4 days after excision of a parathyroid adenoma.

Roentgenographic findings

Chondrocalcinosis: The roentgenograms of 47 patients showed bilateral, fairly symmetric, fine-todense calcification of articular fibrocartilage, most frequently in the

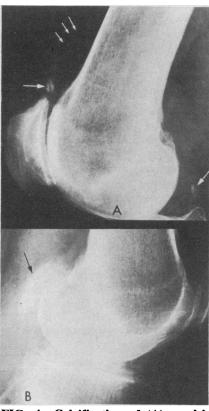

FIG. 4—Calcification of (A) quadriceps tendon, suprapatellar bursa and posterior capsule (arrows) and (B) posterior capsule (arrow) of knee.

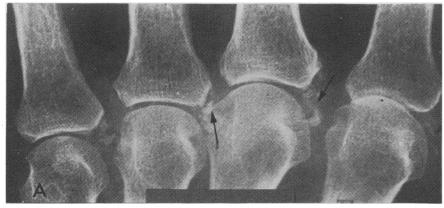

FIG. 5—Capsular calcification of metacarpophalangeal joints (arrows).

menisci of the knees (Figs. 2 and 3). Calcification of hyaline articular cartilage was observed less frequently. It appeared as either a continuous or a disrupted band of density following the contour of the underlying bone (Fig. 3), most frequently in the knee, elbow, shoulder and hip. In three patients who had acute pseudogout with intra-articular calcium pyrophosphate dihydrate crystals, extensive roentgenographic skeletal surveys failed to reveal chondrocalcinosis.

Capsular and periarticular calcification: This type of calcification was observed in 17 patients, including 1 with primary hyperparathyroidism (Figs. 2, 4 and 5). The knee was the most commonly affected joint. The deposits were frequently capsular and showed either a fine linear or a dense globular pattern. Synovial, tendinous, ligamentous

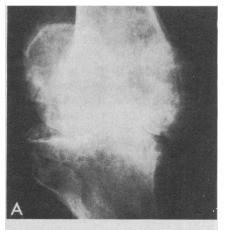

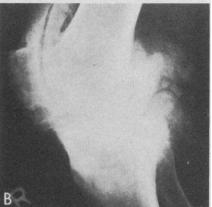

FIG. 6—Posteroanterior (A) and lateral views (B) of knee, showing pyrophosphate arthropathy, with loss of articular cartilage, subchondral sclerosis and bone collapse, osteophytes, subluxation and extensive synovial calcification simulating synovial chondromatosis.

and bursal calcifications were less common. One patient had extensive synovial calcification, with diffuse amorphous intra-articular densities of one knee (Fig. 6). Serial roentgenography in 5 of the 17 patients showed that the calcific deposits remained unchanged over 2 years.

Osteoarthritis and pyrophosphate arthropathy: The roentgenograms of 45 of the 50 patients showed bilateral, fairly symmetric osteoarthritis of the knee that ranged from grade 1 or 2 (28 patients) to grade 3 or 4 (17 patients). Of these patients 23 had Heberden's nodes and generalized osteoarthritis of the "primary" type.34 In addition, 16 of these 45 patients (10 women and 6 men, including the patient with idiopathic hemochromatosis) had a destructive form of osteoarthritis that suggested pyrophosphate arthropathy." Their roentgenograms were characterized by large subchondral bony cysts, collapse and fragmentation of subchondral bone, intra-articular osseous bodies and, frequently, large irregular osteophytes (Figs. 6 to 8). The knee was the most commonly affected joint, followed by wrist, then hip, shoulder and metacarpophalangeal joints (Fig. 2). The patient with idiopathic hemochromatosis had pyrophosphate arthropathy of the metacarpophalangeal and left hip joints. None of the remaining 15 patients had an underlying metabolic disease, neurologic abnormality or inflammatory arthritis, and none had received repeated intra-articular corticosteroid injections.

Discussion

The association of arthritis, chondrocalcinosis and the intra-articular deposition of calcium pyrophosphate dihydrate crystals is now well established. The spectrum of articular manifestations ranges from acute attacks of inflammatory arthritis ("pseudogout" or type "A" arthritis according to McCarty's classification³²) to calcification of fibrous or hyaline cartilage or both (chondrocalcinosis), capsular and periarticular calcifications, and a progressive, destructive type of osteoarthritis designated pyrophosphate arthropathy11 (corresponding McCarty's type "C" pseudoosteoarthritis and type "F" pseudoneuropathic joints).

This review describes the joint abnormalities in 50 hospitalized patients presenting with acute pseudogout. The disease commonly affects elderly patients; 1.4-8,11,16,24,35,36 39 of our patients were aged 70 years or older, and only 2 were less than 60 (Table 1). The preponderance

of women in this series may be due to the higher proportion of female patients in the hospital population rather than to a higher incidence of pseudogout in women. Others^{1,37,38} have confirmed our observation that pseudogout episodes are often triggered by surgical and nonsurgical trauma, acute infections, and cardiac and cerebrovascular events. In half of our patients more than one joint was affected, and attacks were often associated with fever, tachycardia and, occasionally, leukocytosis. Polyarticular attacks were described in other studies1.6,8,24,37 and seem to occur with greater frequency in pseudogout than in gout. Our experience indicates that phenylbutazone, indomethacin and the intra-articular administration corticosteroids are equally effective in controlling attacks of acute pseudogout. No prophylactic treatment has been proven effective, although temporary improvement may follow reduction of the number of crystals by joint lavage.39

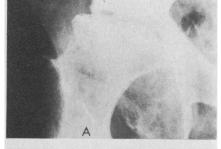

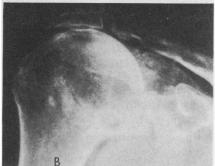

FIG. 8—Pyrophosphate arthropathy of (A) hip, with joint space narrowing, sclerosis, subchondral lucencies and gross destruction of the femoral head mimicking avascular necrosis, and of (B) shoulder, with calcifications in supraspinatus tendon, narrowing of glenohumeral joint space, sclerosis, subchondral lucencies, upward migration of humerus and pseudoarticulation between humeral head and acromion, indicating rotator cuff rupture.

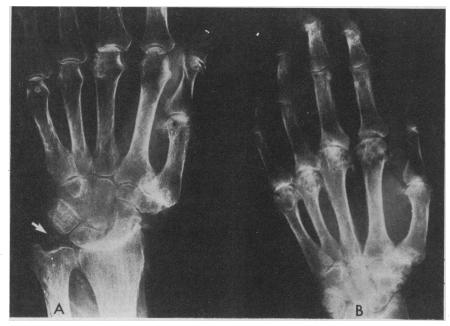

FIG. 7—Pyrophosphate arthropathy of (A) radiocarpal joint, with narrowing of joint space, calcification of triangular fibrocartilage and subchondral sclerosis with cysts, and of (B) metacarpophalangeal joints, with narrowing of interosseous space, sclerosis, subchondral cysts and hook-like osteophytes.

An association between pseudogout attacks and both primary hyperparathyroidism and idiopathic hemochromatosis has been well documented. 30,32,40-42 Among our 50 patients we found three cases of primary hyperparathyroidism (a frequency of 6%, which corresponds with that reported in other series 4,30,32) and one case of idiopathic hemochromatosis. It is therefore important to screen patients with pseudogout for unsuspected metabolic disorders.

In accordance with other published studies, 1,3-11 articular chondrocalcinosis was the most common and conspicuous roentgenographic feature. It is noteworthy that three of our patients had no identifiable local or distant chondrocalcinosis. Such cases are rare; in some of these patients roentgenographic calcification developed subsequently. 5-7.8,18,22,43

A third of our patients had capsular calcification and, less commonly, synovial, tendinous, ligamentous and bursal calcifications. Extensive synovial calcification simulating synovial chondromatosis was noted in one patient (Fig. 6) and in two previous cases.44 The deposits are often bilateral and asymptomatic, 7.10-15.43 though in rare cases they may cause local inflammation with pain and swelling.7,13 Limited pathological studies of these calcific deposits have shown that they contain masses of calcium pyrophosphate dihydrate tals.13.45 In a few cases similar deposits have been found in remote extra-articular sites.41.46 Although pathological and serial roentgenographic studies over extended periods were not done in this study it is our impression, and that of others,43 that these extra-articular deposits tend to appear later in the course of the disease, particularly in patients with advanced pyrophosphate arthropathy. The periarticular calcific deposits of hydroxyapatite-associated calcific periarthritis47 can be distinguished from those of calcium pyrophosphate dihydrate crystal deposition disease by their usually transient nature and homogeneous pattern, and by the absence of articular chondrocalcinosis.

In this study pseudogout was strongly associated with degenerative joint disease, especially of the knee, a frequent finding in almost all published reports. 4,7,8,11,16,18,24,30,36 As well, a third of our patients had an accelerated, destructive form of osteoarthritis, designated pyrophosphate arthropathy." The frequency of this type of arthritis among patients with pseudogout in other studies has varied from 13.5% to 77.5%. The arthropathy has an unusual distribution, with a predilection for knee, hip, radiocarpal, metacarpophalangeal and glenohumeral joints and, less commonly, elbow, talocalcaneal and ankle ioints.7,11,25,48 Other distinctive features include large subchondral cysts; collapse and fragmentation of subchondral bone with formation of osseous bodies; large, irregular and often exuberant osteophytes; and, at a later stage, gross destruction of the joint. Many of these features have now been included in the revised diagnostic criteria for calcium pyrophosphate dihydrate crysdeposition disease.32 In our patients pyrophosphate arthropathy of the knee was characterized by predominant involvement of the patellofemoral compartment; collapse of the tibial plateau and occasionally of the femoral condyle; osseous bodies; chondrocalcinosis; instability and deformity; and, at a later stage, disorganization of the joint (Fig. 6). Wrist arthropathy was associated with narrowing of the radiocarpal joint space, chondrocalcinosis and subchondral bony sclerosis with large cysts (Fig. 7). Metacarpophalangeal joint abnormalities consisted of narrowing of the interosseous space, sclerosis, subchondral radiolucencies fragmentation of the metacarpal heads with large hook-like osteophytes that produced a squared-off appearance (Fig. 7).10 Two of the four patients with hip arthropathy had partial dissolution of the femoral head mimicking avascular necrosis (Fig. 8A). Shoulder arthropathy was characterized by narrowing of the glenohumeral joint space, large subchondral cysts, variable osteophytosis and upward migration of the humeral head (Fig. 8B).

Conclusion

Pseudogout is a relatively common arthritic disorder in the elderly. It rarely occurs with roentgenographically identifiable articular chondrocalcinosis. Capsular and periarticular calcifications are fairly frequent and approximately a third of patients may have pyrophosphate arthropathy.

We thank Ian Whan and members of the medical arts and photography departments of Sunnybrook Medical Centre for providing technical assistance.

References

- 1. MCCARTY DJ JR, KOHN NN, FAIRES JS: The significance of calcium phosphate crystals in the synovial fluid of arthritic patients: the "pseudogout syndrome". I. Clinical aspects. Ann Intern Med 1962; 56: 711-737
- KOHN NN, HUGHES RE, MCCARTY DJ JR, FAIRES JS: The significance of calcium phosphate crystals in the synovial fluid of arthritic patients: the "pseudogout syndrome". II. Identification of crystals. Ibid: 738-745
- ZITNAN D, SITAJ S: Chondrocalcinosis articularis. Section I. Clinical and radiological study. Ann Rheum Dis 1963; 22: 142-152
- CURREY HLF, KEY JJ, MASON RM, SWETTENHAM KV: Significance of radiological calcification of joint cartilage. Ann Rheum Dis 1966; 25: 295-306
- Moskowitz RW, Katz D: Chondrocalcinosis and chondrocalsynovitis (pseudogout syndrome). Analysis of twenty-four cases. Am J Med 1967; 43: 322–334
- SKINNER M. COHEN AS: Calcium pyrophosphate dihydrate crystal deposition disease. Arch Intern Med 1969; 123: 636-644
- 7. Martel W. Champion CK, Thompson GR, Carter TL: A roentgenologically distinctive arthropathy in some patients with the pseudogout syndrome. *Am J Roentgen* 1970; 109: 587-605
- 8. Rubinstein HM, Shah DM: Pseudogout. Semin Arthritis Rheum 1972–73; 2: 259–280
- Jensen PS, Putnam CE: Current concepts with respect to chondrocalcinosis and the pseudogout syndrome. Am J Roentgenol Radium Ther Nucl Med 1975; 123: 531-539
- GENANT HK: Roentgenographic aspects of calcium pyrophosphate dihydrate crystal deposition disease (pseudogout). Arthritis Rheum 1976;
 (suppl): 307-328

- 11. RESNICK D, NIWAYAMA G, GEORGEN TG, UTSINGER PD, SHAPIRO RF, HASELWOOD DH, WIESNER KB: Clinical, radiographic and pathologic abnormalities in calcium pyrophosphate dihydrate deposition disease (CPPD): pseudogout. Radiology 1977; 122: 1–15
- 12. CURREY HLF: Pyrophosphate arthropathy and calcific periarthritis. Clin Orthop 1970; 71: 70-80
- GERSTER JC, BAUD CA, LAGIER R, BOUSSINA I, FALLET GH: Tendon calcifications in chondrocalcinosis. A clinical, radiologic, histologic, and crystallographic study. Arthritis Rheum 1977; 20: 717-722
- 14. McCarty DJ Jr. Calcium pyrophosphate dihydrate crystal deposition disease (pseudogout syndrome) clinical aspects. Clin Rheum Dis 1977; 3: 61–89
- MCCARTY DJ, HASKIN ME: The roentgenologic aspects of pseudogout (articular chondrocalcinosis). An analysis of 20 cases. Am J Roentgen 1963; 90: 1248–1257
- 16. ATKINS CJ, MCIVOR J, SMITH PM, HAMILTON E, WILLIAMS R: Chondrocalcinosis and arthropathy: studies in haemochromatosis and idiopathic chondrocalcinosis. Q J Med 1970; 153: 71-82
- ROBINSON RG: Calcium pyrophosphate crystal synovitis with articular chondrocalcinosis. Rheumatologie.
 Bull Ligue Int Contre Rheum 1971;
 1: 153-159
- Pachas WN: Pseudogout without chondrocalcinosis: a clinical, radiologic and pathologic study of 18 cases (abstr). Arthritis Rheum 1972;
 15: 121-122
- MENKES C-J, SIMON F, CHOURAKI M, ECOFFET M, AMOR B, DELBARRE F: The destructive arthropathies in chondrocalcinosis. Rev Rhum Mal Osteoartic 1973; 40: 115-123
- LAGIER R: Femoral cortical erosions and osteoarthrosis of the knee with chondrocalcinosis. An anatomo-radiological study of two cases. Fortschr Geb Roentgenstr Nuklearmed 1974; 120: 460-467
- 21. RICHARDS AJ, HAMILTON EG: Destructive arthropathy in chondrocalcinosis articularis. Ann Rheum Dis 1974; 33: 196-203
- 22. RESNICK D, UTSINGER PH: The wrist arthropathy of "pseudogout" occurring with and without chondrocalcinosis. *Radiology* 1974; 113: 633-641
- 23. Webb J, Deodhar S, Lee P: Chronic destructive polyarthritis due to pyrophosphate crystal arthritis ("pseudogout" syndrome). *Med J Aust* 1974; 2: 206–208
- 24. BJELLE A, SUNDÉN G: Pyrophosphate arthropathy: a clinical study of fifty cases. *J Bone Joint Surg* [Br] 1974; 56: 246-255

- 25. Menkes CJ, Simon F, Delrieu F, Forest M, Delbarre F: Destructive arthropathy in chondrocalcinosis articularis. *Arthritis Rheum* 1976; 19 (suppl): 329-348
- Gerster JC, Vischer TL, Fallet GH: Destructive arthropathy in generalized osteoarthritis with articular chondrocalcinosis. J Rheumatol 1975; 2: 265-269
- ZITŇAN D, SITAJ S: Chondrocalcinosis articularis. Acta Rheumatol Balneologica Pistiniana 1966; 2: 9–71
- REGINATO AM, VALENZUELA RF, MARTINEZ VC, PASSANO G, DAZA SK: Polyarticular and familial chondrocalcinosis. Arthritis Rheum 1970; 13: 197-213
- VAN DER KORST JK, GEERARDS J, DRIESSENS FCM: A hereditary type of idiopathic articular chondrocalcinosis. Survey of a pedigree. Am J Med 1974; 56: 307-314
- Hamilton EBD: Diseases associated with CPPD deposition disease. Arthritis Rheum 1976; 19 (suppl): 353– 357
- PHELPS P, STEELE AD, McCARTY DJ JR: Compensated polarized light microscopy. Identification of crystals in synovial fluid from gout and pseudogout. JAMA 1968; 203: 508– 512
- 32. McCarty DJ (ed): Calcium pyrophosphate crystal deposition disease: pseudogout: articular chondrocalcinosis. In Arthritis and Allied Conditions: A Textbook of Rheumatology, 9th ed, Lea & Febiger, Philadelphia, 1979: 1276-1299
- 33. Empire Rheumatism Council: The Epidemiology of Chronic Rheumatism: Atlas of Standard Radiographs of Arthritis, vol 2, Blackwell Sci Publ, Oxford, 1961: 10-11
- 34. Kellgren JH, Moore R: Generalized osteoarthritis and Heberden's nodes. *Br Med J* 1952; 1: 181–187
- 35. ANGEVINE CD, JACOX RF: Pseudogout in the elderly. Arch Intern Med 1973; 131: 693-696
- ELLMAN MH, LEVIN B: Chondrocalcinosis in elderly persons. Arthritis Rheum 1975; 18: 43-47
- O'DUFFY JD: Pseudogout syndrome in hospital patients. JAMA 1973; 226: 42-44
- 38. McCarty DJ Jr.: Calcium pyrophosphate dihydrate crystal deposition disease 1975. Arthritis Rheum 1976; 19 (suppl): 275-285
- 39. O'CONNOR RL: The arthroscope in the management of crystal-induced synovitis of the knee. *J Bone Joint Surg* [Am] 1973; 55: 1443-1449
- WANG C-A, MILLER LM, WEBER AL, KRANE SM: Pseudogout. A diagnostic clue to hyperparathyroidism. Am J Surg 1969; 117: 558-565

- 41. DYMOCK IW, HAMILTON EBD, LAWS JW, WILLIAMS R: Arthropathy of haemochromatosis. Clinical and radiological analysis of 63 patients with iron overload. Ann Rheum Dis 1970; 29: 469–476
- 42. Webb J, Corrigan AB, Robinson RG: Haemochromatosis and "pseudogout". Med J Aust 1972; 2: 24-29
- 43. ZITŇAN D, SITAJ S: Natural course of articular chondrocalcinosis. *Arthritis Rheum* 1976; 19 (suppl): 363–390
- 44. ELLMAN MH, KRIEGER MI, BROWN N: Pseudogout mimicking synovial chondrocalcinosis. J Bone Joint Surg [Am] 1975; 57: 863-865
- 45. McCarty DJ, Silcox DC: Gout and pseudogout. *Geriatrics* June 1973; 28: 110-120
- 46. Grahame R, Sutor DJ, Mitchener MB: Crystal deposition in hyper-parathyroidism. Ann Rheum Dis 1971; 30: 597-604
- 47. FAM AG, PRITZKER KPH, STEIN JL, HOUPT JB, LITTLE AH: Apatite-associated arthropathy: a clinical study of 14 cases and of 2 patients with calcific bursitis. *J Rheumatol* 1979; 6: 461-471
- 48. STOREY GO, HUSKISSON EC: Unusual presentations of pyrophosphate arthropathy. *Br Med J* 1977; 2: 21-22

BOOKS

This list is an acknowledgement of books received. It does not preclude review at a later date.

AUTHOR'S GUIDE TO JOURNALS IN THE HEALTH FIELD. Edited by Donald B. Ardell and John Y. James. 139 pp. The Haworth Press, Inc., New York, 1980. \$16.95. ISBN 0-917724-09-7

CARDIOVASCULAR PATHOPHYSIOL-OGY. Tjeerd Van Der Werf. 296 pp. Illust. Oxford University Press, Toronto, 1980. \$20.50, paperbound. ISBN 0-19-261229-8

CLINICAL PHARMACOKINETICS. Concepts and Applications. Malcolm Rowland and Thomas N. Tozer. 331 pp. Illust. Lea & Febiger, Philadelphia, 1980. \$35.50 (Can.). ISBN 0-8121-0681-4

DIAGNOSIS AND MANAGEMENT OF SEXUALLY TRANSMITTED DISEASES. A Manual for Health Workers. Published by authority of the Minister of National Health and Welfare, Health Programs Branch. 72 pp. Illust. Health and Welfare Canada, Ottawa, 1978. \$2.25, paperbound. ISBN 0-660-01757-1; catalogue number H31-16-1978E

continued on page 558