# Heterotopic gastric mucosa together with intestinal metaplasia and moderate dysplasia in the gall bladder: report of two clinically unusual cases with literature review

N Xeropotamos, A S Skopelitou, Ch Batsis, A M Kappas

#### Abstract

We report the clinicopathological findings of two patients with ectopic gastric mucosa within the gall ladder. The first patient, a 78 year old man, was asymptomatic. He was admitted to hospital for a colon adenocarcinoma. Intraoperatively, a firm nodule was palpable in the gall bladder. Histological examination of the resected specimen revealed a body type gastric mucosa in the submucosa, adjacent to which were extensive pyloric gland and intestinal metaplasia with mild to moderate dysplasia. The remaining gall bladder mucosa demonstrated changes of chronic cholecystitis. The second patient was a 62 year old woman with symptoms of chronic cholecystitis. The preoperative diagnosis was consistent with this diagnosis with a "polyp" at the junction of the neck and cystic duct. Cholecystectomy was performed and the histological examination of the resected specimen showed that the "polyp" consisted of heterotopic gastric mucosa with glands of body and fundus type. In the remaining mucosa, chronic cholecystitis was evident. To the best of our knowledge, this is the first report of a clinicopathological presentation of heterotopic gastric mucosa, pyloric gland type, and intestinal metaplasia with dysplastic changes in the gall bladder. As heterotopic tissue may promote carcinogenesis of the gall bladder, close attention should be paid to any occurrence of such lesions in this anatomical region. (Gut 2001;48:719-723)

Keywords: heterotopic gastric mucosa; gall bladder; intestinal metaplasia; dysplasia; precancerous lesion

Heterotopia, from the Greek "heteros" (different) and "topos" (location), is defined as the occurrence of normal tissue in an abnormal location. Synonymously, the term "choristoma", from the Greek "choristos" (separated), has also been used.

Gastric (body type) mucosa has been described in almost every part of the gastrointestinal tract, from the oral cavity to the rectum,1-6 including the gall bladder and liver.<sup>7-17</sup> Pseudopyloric or pyloric gland metaplastic epithelium in the gall bladder is most common, being found in 66-84% of cholecystectomy specimens,11 while intestinal metaplastic epithelium has been reported in 12-52% of gall bladders and is frequently associated with pyloric metaplasia.11 Heterotopic gastric mucosa, as well as intestinal metaplasia in the gall bladder, may be one of the causes of gall bladder cancer.<sup>18-23</sup> We present two unusual cases of gastric heterotopia in the gall bladder and review the literature.

In the first case, the asymptomatic presence of heterotopic gastric mucosa, together with pyloric gland and intestinal metaplasia followed by dysplasia, occurred at the same time as colon adenocarcinoma. In the second case, ectopic gastric mucosa was preoperatively interpreted as a benign gall bladder polyp. To date, in three other cases, ectopic gastric mucosa presented as an intraluminal polypoid lesion.<sup>14 23-25</sup>

## **Case reports**

### PATIENT NO 1

A78 year old man was admitted to our hospital for colon carcinoma. At operation, palpation of the gall bladder revealed an intramural firm nodule. Cholecystectomy was carried out together with colectomy. On gross examination the gall bladder specimen measured 3×1.3×0.8 cm and had a smooth and glistening serosa. After opening the specimen, at the body of the gall bladder, a firm nodular thickening of the wall was noticed, measuring 0.7 cm at its largest diameter. Histological examination revealed that the nodule was within the lamina propria and consisted of heterotopic gastric mucosa, with both body type and pyloric type gastric glands. The overlying mucosa was hyperplastic. In close proximity to this heterotopic mucosa, extensive pyloric gland and

Abbreviations used in this paper: PAS, periodic acid-Schiff.

Department of Surgery, Ioannina University Medical School, 45 110 Ioannina, Greece N Xeropotamos Ch Batsis A M Kappas

Department of Pathology, Ioannina University Medical School, 45 110 Ioannina, Greece A S Skopelitou

Correspondence to: Dr A S Skopelitou, PO Box 9, 45 002 Ioannina, Greece. antiskop@usa.net

Accepted for publication 8 August 2000

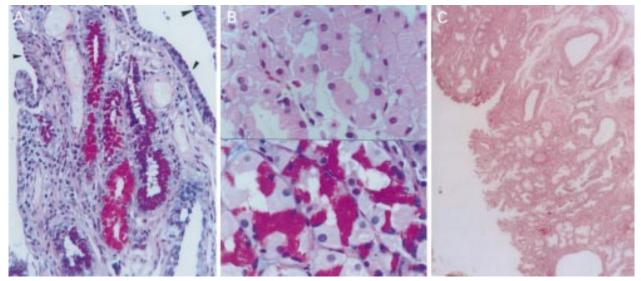

Figure 1 (A) Alcian blue-periodic acid-Schiff (PAS) stain in normal (arrowheads) and metaplastic gall bladder epithelium. The acid mucins of intestinal metaplasia are blue whereas neutral mucins of gastric metaplasia (pyloric type) are red ( $\times$ 320). (B) Heterotopic gastric mucosa of body type in the gall bladder; parietal cells (top) have a large pyramidal shape and plump eosinophilic cytoplasm (haematoxylin-eosin  $\times$ 480); same area (bottom) stained with Alcian blue-PAS ( $\times$ 480). (C) Polyp of the gall bladder consisting of heterotopic gastric mucosa (haematoxylin-eosin  $\times$ 180).

intestinal metaplasia (fig 1A, B) together with mild to focally moderate dysplastic changes in the metaplastic epithelium were observed (fig 2 A–C). In the remaining mucosa, typical features of chronic cholecystitis were obvious. Cholelithiasis was not found.

## PATIENT NO 2

A 62 year old woman presented to our hospital with vague dyspeptic symptoms and intermittent postprandial right upper quadrant abdominal discomfort that was described as dullaching, radiating sometimes through the back, and associated with nausea. She only rarely experienced vomiting. Physical examination revealed a positive Murphy's sign. Oral cholangiogram showed abnormal gall bladder function with a filling defect suggesting a polyp at the junction of the neck and cystic duct. A sonogram clearly demonstrated a polyp at the same junction. Cholecystectomy was carried out for cholecystitis and gall bladder polyp.

The cholecystectomy specimen measured  $8 \times 2 \times 0.9$  cm with a smooth gray-whitish glistening serosa. On opening, a smooth velvety green mucosa was found, measuring 0.4 cm in thickness, except at the region of the neck and the orifice of the cystic duct where a polypoid nodule of red-grayish colour was noticed measuring 0.8 cm at its greatest diameter. Gall stones were not observed.

Histological examination revealed that the polypoid lesion consisted of gastric heterotopic mucosa with parietal and columnar mucous secreting cells, almost identical to those observed in the previous case (fig 1B, C). The adjacent gall bladder mucosa showed typical features of chronic cholecystitis.

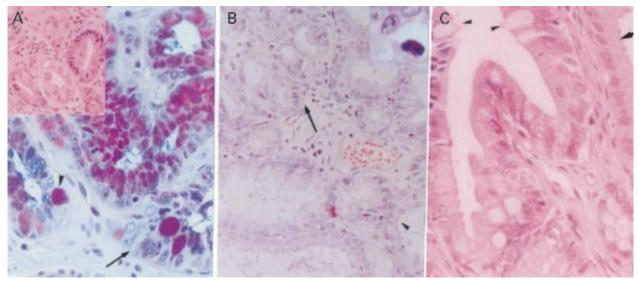

Figure 2 (A) Mild and focally moderately dysplastic epithelium (arrow), occurring in intestinal metaplasia (arrowheads) (Alcian blue-periodic acid-Schiff (PAS) stain  $\times$ 320) (inset: mild dysplasia developing in pyloric type metaplastic epithelium (haematoxylin-eosin  $\times$ 320). (B) In this field the transition between normal (arrowhead) and metaplastic epithelium (arrow) can be seen (haematoxylin-eosin  $\times$ 320); mild dysplasia is focally well discerned (inset: haematoxylin-eosin  $\times$ 850). (C) Intestinal metaplasia of a tubule (arrowheads) in close proximity to the normal gall bladder epithelium (haematoxylin-eosin  $\times$ 540).

## Discussion

Heterotopic gastric mucosa in the gall bladder is extremely unusual. It was first described by Egyedi in 1934.<sup>7</sup> Since then it has been reported in various organs and sites in the gastrointestinal tract, including the tongue,<sup>1</sup> oesophagus,<sup>2</sup> epiglottis,<sup>3</sup> small bowel,<sup>4</sup> vermiform appendix,<sup>5</sup> rectum,<sup>3 6</sup> and gall bladder.<sup>7-17</sup> <sup>24-34</sup> A survey of the world literature revealed 45 reports, including the present cases, and interestingly none shared the broad spectrum of clinical and histological findings of our cases.

There is a wide range in patient age, clinical presentation and symptoms, and roentgenographic and pathological findings. From the six extended reviews,<sup>6 9 12 15 16 34</sup> it is apparent that the sex distribution is approximately equal with a slight female preponderance, with an age range of 6–77 years (most patients being  $\leq 30$ years). Most patients have upper quadrant abdominal pain, often of a colicky type, or vague discomfort that may be postprandial and accompanied by nausea, vomiting or, in some cases, obstructive symptoms with jaundice.9 In younger patients (that is, those less than 25 years), ectopic gastric mucosa tends to be the only pathological finding and clinical symptoms seem to be relatively short or even acute,<sup>9 12</sup> while in older patients this may be an incidental finding together with chronic cholecystitis and/or cholelithiasis.9 15 Gall stones are present in almost one third of cases. Intraoperative findings comprise a normal, checkered, nodular, or multiloculated gall bladder, or adherent to other organs, with localised or diffuse thickening of the wall. The heterotopic tissue usually protrudes into the lumen or is sessile, ranging in size from 0.5 to 2.0 cm, and is often situated in the neck or fundus of the gall bladder.9

The characteristic feature of heterotopic gastric mucosa is the histological presence of fundic glands with both parietal and chief cells as well as pyloric glands,<sup>9</sup> <sup>10</sup> and most investigators have reported that heterotopic gastric mucosa involves all of these components (fundic type).<sup>10</sup> APUD cells have been demonstrated in five cases,<sup>12</sup> thyroid tissue in one,<sup>30</sup> and pancreatic tissue in two.<sup>16</sup> <sup>17</sup> In three cases there was peptic ulceration of the wall of the gall bladder.<sup>26</sup> <sup>27</sup> <sup>29</sup>

Embryologically, the gall bladder arises from the hepatic primordium. The latter originates from the ventral surface of the foregut in the 2.5 mm embryo, some distance caudal to the developing stomach. Both are in close proximity to the septum transversum during the later stage of development. It seems therefore that heterotopia could result either by entrapment of primitive gastric tissue, by heterotopic differentiation within the primitive gall bladder,<sup>12</sup> or by metaplastic differentiation.<sup>15 19</sup>

Recently, the correct diagnosis of gastric heterotopia was made preoperatively, with detection of gastric mucosa in a Meckel's diverticulum by the use of pertechnetate scintigraphy, associated with  $H_2$  receptor blocking agent.<sup>33</sup> The differential diagnosis of gastric heterotopia in general includes fixed gall stone or (rarely) a neoplasm,<sup>9</sup> and for the

In our first case, ectopic gastric mucosa with body type epithelium was found together with pyloric type gastric mucosa and colonic type intestinal metaplasia. In the latter, foci of dysplastic changes—that is, crowding and hyperchromasia of nuclei with little to moderate pseudostratification and mitotic figures were evident while in the remaining mucosa, histological features of chronic cholecystitis were obvious. As expected, the heterotopic gastric type mucosa stained red with Alcian blue-periodic acid-Schiff (PAS), indicating that neutral mucins were present, whereas the acidic mucins of intestinal metaplasia reacted strongly with Alcian blue (figs 1A, B, 2A).

It is well established that there is a strong association between gall bladder carcinoma, premalignant epithelial or metaplastic inflammatory lesions, and cholelithiasis, the incidence varying among different ethnic groups. Acute and xanthogranulomatous cholecystitis, adenomyomatosis, pseudopyloric and intestinal metaplasia, hyperplastic polyps, dysplasia, tubular adenomas, and in situ and invasive carcinoma appear to be more frequent when cholelithiasis is present.<sup>23</sup> Interestingly, none of our patients had cholelithiasis. Also, the extent of metaplasia seems to depend in part on the age of the patient. Antral type and intestinal metaplasia seem to be more extensive and more severe in patients older than 50 years of age,20 as in our cases. Also, hyperplasia of metaplastic pyloric type glands is often seen in the vicinity of gall bladder carcinoma.35

A heteroplastic pathway rather than a developmental defect could explain the coexistence of gastric heterotopia together with metaplastic and dysplastic changes of the gall bladder mucosa with complete absence of clinical symptoms in our first case. The metaplastic changes in chronically inflamed epithelia are well established.<sup>11</sup> The close relationship between early gall bladder cancer and metaplasia, in the setting of chronic inflammation, has been emphasised many times.<sup>18-21</sup><sup>23</sup>

However, pyloric type metaplasia has less of a relationship with the bases of carcinogenesis than with those of intestinal metaplasia.<sup>19</sup> But Kijima and colleagues<sup>21</sup> have shown that gastric mucosa metaplasia gives rise to early and microinvasive carcinomas of the gall bladder. In such cases, the metaplastic type carcinomas seem to be more frequent in females and the survival rate is better than in non-metaplastic type carcinomas.<sup>14</sup>

Because of the importance of p53 protein in gall bladder cancer and its precursor lesions and that our patient (first case) was operated on for colon carcinoma, we performed immunohistochemistry in both lesions. We used a monoclonal antibody (DO-7; Dako M7001) at an optimal dilution of 1:50. Immunohistochemical staining was performed using the streptavidin-biotin peroxidase method, as previously described.<sup>36</sup> p53 nuclear immunoreactivity was found only in colon adenocarcinoma (well differentiated, Duke's A stage). These results are expected as it is well known that p53 immunoreactivity is detected in approximately 47-50% of colorectal carcinomas, tends to increase with tumour stage, and seems to be a late event in colon carcinogenesis.37

p53 protein expression was absent in both cases of gall bladder metaplastic and dysplastic epithelium. Wee and colleagues<sup>36</sup> have reported that significant p53 immunostaining was less common in dysplastic gall bladder epithelium (28%) compared with either carcinoma in situ or invasive carcinoma but most of these premalignant lesions were associated with invasive carcinomas. In fact, only one of seven carcinomas in situ and six of 18 dysplasias corresponded to lesions not found adjacent to invasive carcinoma. Furthermore, no evidence of p53 overexpression has been found in normal or metaplastic gall bladder epithelium.<sup>38-40</sup> Concerning both our cases, the absence of p53 protein expression from metaplastic and low to moderately dysplastic epithelium is in keeping with the results of other investigators.<sup>41-43</sup> This may suggest that p53 abnormality, as demonstrated by protein immunostaining, is not the earliest event in the pathogenesis of gall bladder carcinoma or that the metaplastic changes are not a prerequisite in the pathogenesis of gall bladder cancer.

In contrast, the histological changes observed in our cases could be explained by the multidirectional differentiation of gall bladder epithelium during inflammation. Metaplasia could progress to dysplasia and hence to adenocarcinoma via a multistep process which may result from accumulation of genetic abnormalities. It is interesting that the opposite has also been observed-that is, most gall bladder adenocarcinomas in the series studied by Kushima and colleagues<sup>22</sup> displayed gastric and/or intestinal type differentiation, both immunohistochemically and morphologicallysuggesting that gall bladder adenocarcinomas develop and progress under induction of gastric and intestinal differentiation. Numerous studies on this subject have appeared in the literature. We believe that further investigations of the molecular biology of gall bladder precancerous lesions should be undertaken to better understand its pathogenesis.

To the best of our knowledge, this is the fourth incidentally found case in the literature,25 and the first demonstrating a wide spectrum of epithelial changes, including metaplasia and dysplasia.

Our second patient was not symptomatic until admission to hospital. This is curious given the role of acid secreting parietal cells in the production of symptoms. In terms of a developmental abnormality during organogenesis-that is, entrapment of gastric mucosa in the gall bladder-one could expect a clinically active lesion, secreting acid and producing symptoms. If it is the case, why did this lesion remain silent for so many years? A reduced number of parietal cells could be a possible explanation, as has previously been reported.8 In our case, a paucity of parietal cells was not observed. This histological finding, in relation to the non-specific clinical signs and late symptoms, was challenging and

led us to hypothesise that this ectopic gastric mucosa could represent a heteroplastic or metaplastic process, due to a developmental error of multipotential/multidirectional mesenchymal cells, rather than a congenital defect.

In conclusion, we have presented the first report of asymptomatic heterotopic gastric mucosa in the gall bladder accompanied by pyloric and intestinal metaplasia together with dysplasia, and the first clinically silent, probably of metaplastic origin, gastric mucosa in the gall bladder, presenting as a polyp. Both conditions emphasise the role of inflammation in the sequence metaplasia  $\rightarrow$  hyperplasia  $\rightarrow$  $dysplasia \rightarrow carcinogenesis$  of the gall bladder. Furthermore, we propose that the term choristoma, in its etymological sense, could also be applied to lesions derived through a heteroplastic process, and not only to congenital tissue development error.<sup>10</sup>

- Gorlin RJ, Kalnins V, Izant RJ. Occurrence of heterotopic gastric mucosa in the tongue. *J Pediatr* 1964;64:604–6.
   Wyndham N. Significance of the gastric mucosa in oesoph-
- agus. Br J Surg 1956;43:409–12. 3 Picard EJ, Picard JJ, Jorissen J, et al. Heterotopic gastric mucosa in the epiglottis and rectum. Am J Dig Dis 1978;23:217-21.
- 4 Johansen A, Hansen O. Macroscopically demonstrated heterotopic gastric mucosa in the duodenum. Scand J Gastr enterol 1973;8:59-63.
- 5 Droga BW, Levine S, Baber JJ. Heterotopic gastric and esophageal tissue in the vermiform appendix. Am J Clin Pathol 1963;40:190-3.
- 6 Wolff M. Heterotopic gastric epithelium in the rectum: a report of three new cases and review of 87 cases of gastric heterotopia in the alimentary canal. Am 7 Clin Pathol 1971; 55:605–16.
- 7 Egyedi L. Case of polypus of gallbladder containing gastric mucosa membrane tissue. *Gyogyaszat* 1934;74:596–9.
   Runge PM, Schwartz JN, Seigler HF, *et al.* Gallbladder with
- ectopic gastric mucosa: ultrastructural analysis. Arch Pathol Lab Med 1978;102:209–11.
- Boyle L, Gallivan MVN, Chun B, et al. Heterotopia of gastric mucosa and liver involving the gallbladder: report of two cases with literature review. Arch Pathol Lab Med 1992; 116:138-42
- 10 Wakiyama S, Yoshimura K, Shimada M, et al. Heterotopic gastric mucosa in a gallbladder with an anomalous union of the pancreatobiliary duct: a case report. *Hepato-Gastroenterology* 1998;45:1488-91.
- Scott HS. Gallbladder and extrahepatic biliary tree. In: Sternberg S. Sternberg's diagnostic surgical pathology. New York: Raven Press, 1989:1212–13. 11
- Valera DU, Dawson PJ, Path FRC. Gastric heterotopia in the gallbladder: case report and review of the literature. Pathol Res Pract 1992;188:49-52.
- Keramidas DC, Skondras C, Anagnostou D, et al. Gastric heterotopia in gallbladder. J Pediatr Surg 1977;12:759–62.
   Yamamoto M, Nakajo S, Tahara E. Histological classifi-
- cation of epithelial polypoid lesions of the gallbladder. *Acta Pathol Jpn* 1988;**38**:181–92.
- 15 Christensen AH, Ishak KG. Benign tumors and pseudotumors of the gallbladder: report of 180 cases. Arch Pathol 1970:90.423-32
- 16 Faust DB, Mudgett CS. Aberrant pancreas with review of literature and report of a case. Ann Intern Med 1940;14: 717 - 28
- 17 Jarvi O, Meurman L. Heterotopic gastric mucosa and pancreas in the gallbladder with reference to the question of heterotopias in general. Ann Acad Sci Fenn 1964;106(suppl  $22):1-4\bar{2}$
- Yamagiwa H, Tomiyama H. Intestinal metaplasia-dysplasiacarcinoma sequence of the gallbladder. Acta Pathol Jpn 1986;36:989-97.
- Tomiyama H, Yamagiwa H. Histogenesis of metaplastic and cancerous changes in the gallbladder. *Gan No Rinsho* 1985; 19 31:827-32
- 20 Duarte I, Llanos O, Domke H, et al. Metaplasia and precursor lesions of gallbladder carcinoma. *Cancer* 1993;72:1878– 84.
- 21 Kijima H, Watanabe H, Iwafushi M, et al. Histogenesis of gallbladder carcinoma from investigation of early carci-noma and microcarcinoma. Acta Pathol Jpn 1989;39:235-44
- 22 Kushima R, Lohe B, Borchard F. Differentiation towards gastric foveolar mucopeptic and intestinal goblet cells in gallbladder adenocarcinoma. *Histopathology* 1996;29:443-8.
- 23 Leyman P, Saint-Marc O, Hannoun L, et al. Heterotopic gastric mucosa presenting as gallbladder polyps. Acta Chir Belg 1996;96:128-9.

- 24 Yamamoto M, Murakami H, Ito M, et al. Ectopic gastric mucosa of the gallbladder: comparison with metaplastic polyp of the gallbladder. Am J Gastroenterol 1989;84:1423-
- 25 Ushiyama S, Imai S, Suzuki T, et al. Heterotopic gastric mucosa of the gallbladder. J Gastroenterol 1995;30:543-6.
- Gitlitz AJ. Peptic ulcer in gallbladder diverticulum. J Mt Sinai Hosp N Y 1957;24:875–87.
   Larsen EH, Diederich PJB, Sorensen FB. Peptic ulcer in the gallbladder. A case report. Acta Chir Scand 1985;151:575–
- 28 Mooney B, O'Malley E, Dempsey J. Gastric heterotopia in a gallbladder. Ir J Med Sci 1979;148:50–3.
  29 Kehrer JKW, De Minjer A. Peptic ulcer of the gallbladder. Arch Chir Neerl 1951;3:151–6.

- Arch Chir Neer 1951;3:151-0.
  30 Williams MJ, Humm JJ. Heterotopia composed of gastric epithelium and smooth muscle in the wall of gallbladder. *Surgery* 1953;34:133-5.
  31 Bentivegna S, Hirschi S. Heterotopic gastric mucosa in the gallbladder presenting as a symptom-producing tumor. *Am J Gastroenteol* 1972;57:423-8.
  22 Oscillar LE, Shero L, Letrostopic former in also

- Gastroenterol 1972;57:423-8.
   Curtis LE, Sheahan DG. Heterotopic tissues in the gallbladder. Arch Pathol 1969;88:677-83.
   Ishii Y, Ohmori K, Suzuki M, et al. Heterotopic gastric mucosa in the wall of the gallbladder: a case report and review of the literature. Nippon Geka Gakkai Zasshi (J fpn Surg Soc) 1985;7:868-76.
   Rampin L, Donner D, Zucchetta P, et al. 99mTc pertechnetate scintigraphy and premedication for the search for ectopic gastric mucosa in Meckel's diverticulum. Minerva Chir 1998;53:877-82.

- 35 Wistuba I, Miquel JF, Gazdar A, et al. Gallbladder adenomas have molecular abnormalities different from those present in gallbladder carcinomas. Hum Pathol 1999;
- 30:21-5.
  36 Wee A, The M, Raju GC. Clinical importance of p53 protein in gallbladder carcinoma and its precursor lesions. *J Clin Oncol* 1994;47:453-6.
- 37 Zeng Z, Sarkis AS, Zhang Z, et al. P53 nuclear overexpression: an independent predictor of survival in lymph node-positive colorectal cancer patients. J Clin Oncol 1994;12:2043-7.
- Wistuba I, Gazdar A, Roa I, et al. p53 protein overexpres-38 sion in gallbladder carcinoma and its precursor lesions. Hum Pathol 1996;27:360-5.
- 39 Gao H, Wang LD, Zhou Q, et al. P53 tumor suppressor gene mutation in early oesophageal precancerous lesions and carcinoma among high-risk populations in Henan, China. *Cancer Res* 1994;54:4342-6.
- 40 Zheng J, Shu Q, Li ZH, et al. Patterns of p53 mutations in squamous cell carcinoma of the lung: acquisition at a rela-tively early age. Am J Pathol 1994;145:1444–9.
- Onoyama H, Yamamoto M, Takada M, et al. Diagnostic imaging of early gallbladder cancer: retrospective study of 53 cases. World J Surg 1999;23:708–12.
   Ajiki T, Onoyama H, Yamamoto M, et al. P53 protein expres-ion and personesia in cellbadder canceria personesia.
- sion and prognosis in gallbladder carcinoma and premalig-
- and provide and provide the second second second provide the second secon 43