- 15 Roberts S, Menage J, Eisenstein SM. The cartilage end-plate and intervertebral disc in scoliosis: calcification and other sequelae. J Orthop Res 1993;11:747–57.
- 16 Prahinski JR, Polly DW Jr, McHale KA, et al. Occult intraspinal anomalies in congenital scoliosis. J Pediatr Orthop 2000;20:59-63
- Bush CH, Kalen V. Three-dimensional computed tomography in the assessment of congenital scoliosis. *Skeletal Radiol* 1999;28:632–7.
 Lawhon SM, MacEwen GD, Bunnel WP. Orthopedic aspects of the VATER association. *J Bone Joint Surg Am* 1986;68:424–9.
 Theiss SM, Smith MD, Winter RB. The long-term follow up of patients
- with Klippel-Feil syndrome and congenital scoliosis. Spine 1997;**22**:1219–22.
- 20 Thomsen MN, Schneider U, Weber M, et al. Scoliosis and congenital anomalies associated with Klippel-Feil syndrome types I-III. Spine 1997:22:396-401
- 21 Chaumien JP, Rigault P, Maroteaux P, et al. The so called Klippel-Feil syndrome and its orthopedic incidences. Rev Chir Orthop Reparatrice Áppar Mot 1990;**76**:3[']0–8.
- 22 Van Kerckhoven MF, Fabry G. The Klippel-Feil syndrome: c constellation of deformities. *Acta Orthop Belg* 1989;**55**:107–18. 23 Winter RB, Moe JH, Lonstein JE. The incidence of Klippel-Feil syndrome
- in patients with congenital scoliosis and kyphosis. *Spine* 1884;9:363–6. 24 **Hensinger RN**, Lang JE, MacEwen GD. Klippel-Feil syndrome: a
- constellation of associated anomalies. J Bone Joint Surg Am 1974;56:1246-53.
- 25 Bernard TN Jr, Burke SW, Johnston CE 3rd, et al. Congenital spinal deformities. A review of 47 cases. Orthopedics 1985;8:777–83.
 Sussman M. Duchenne muscular dystrophy. J Am Acad Orthop Surg
- 2002;10:138-51
- 27 Furderer S, Hopf C, Zollner J, et al. Scoliosis and hip flexion contractures in Duchenne muscular dystrophy. Z Orthop Ihre Grenzgeb 2000;138:131-5.

- 28 Johnson ER, Abresch RT, Carter GT, et al. Profiles of neuromuscular diseases. Myotonic dystrophy. Am J Phys Med Rehabil 1995;**74**:S104–16
- 29 Merlini L, Mattutini P, Bongfiglioli S, et al. Non-progressive central core disease with severe congenital scoliosis: a case report. Dev Med Child Neurol 1987;**29**:106–9ั
- 30 Nogami H, Ogasawara N, Kasai T, et al. Lipid storage myopathy associated with scoliosis and multiple joint contractures. Acta Neuropathol (Berl) 1983;61:305–10.
- Lapunzina P, Musante G, Pedraza A, et al. Semilobar 31 holoprosencephaly, coronal craniosynostosis, and multiple congenital anomalies: a severe expression of the Genoa syndrome or a newly ecognized syndrome? Am J Med Genet 2001;102:258-60
- 32 Fisher K, Esham RH, Thorneycroft I. Scoliosis associated with typical Mayer-Rokintansky-Kuster-Hauser syndrome. South Med J 2000;93:243-6.
- 33 Haga N, Nakamura K, Taniguchi K, et al. Enchondromatosis with features of dysspondyloenchondromatosis and Maffucci syndrome. Clin Dysmorphol 1998;7:65-8.
- Winter RB, Moe JH, Eilers VE. Congenital scoliosis. A study of 234 patients treated and untreated. J Bone Joint Surg Am 1968;50:1–15.
 Owange-Iraka JW, Harrison A, Warner JO. Lung function in congenital and idiopathic scoliosis. Eur J Pediatr 1984;142:198–200.
- 36 Muirhead A, Conner AN. The assessment of lung function in children with scoliosis. J Bone Joint Surg Br 1985;67:699–702.
 37 Jaskwhich D, Ali RM, Patel TC, et al. Congenital scoliosis. Curr Opin
- Pediatr 2000;**12**:61–6. 38 McMaster MJ. Congenital scoliosis caused by a unilateral failure of
- vertebral segmentation with contralateral hemivertebrae. Spine 1998;**23**:998–1005.
- 39 Sana A, Rengachary SS. The history of spinal biomechanics. Neurosurgery 1996;39:657–69.

IMAGES IN MEDICINE.....

Superior lumbar hernia of Grynfellt

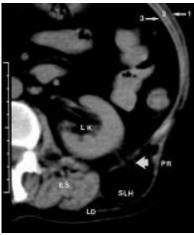

Figure 1 Abdominal computed tomogram showing superior lumbar hernia (SLH). ĽK, left kidney; PR, perirenal fat passing through transversalis aponeurosis to form SLH (arrowed); ES, erector spinae; LD, latissimus dorsi. (1) External oblique, (2) internal oblique, (3) transversus abdominis.

44 year old woman was investigated for a soft, non-tender, reducible swelling, measuring 5 cm in diameter in her left lumbar region. There was no cough impulse. An abdominal computed tomogram revealed a superior lumbar hernia, first described by Grynfellt. The hernial content was retroperitoneal fat from around left kidney, which had prolapsed through the transversalis aponeurosis. The external oblique (1), internal oblique (2), and the transversus abdominis (3) lie anteriorly (see fig 1). The erector spinae (ES) forms the posterior boundary. The superior border is formed by the 12th rib and the iliac crest forms the inferior border. The defect was repaired using interrupted non-absorbable sutures after retracting the latissimus dorsi. The patient has been followed up for a period of 16 weeks and there has been no recurrence

Superior lumbar hernia is rare and may easily be misdiagnosed as a lipoma if a strong index of suspicion is not kept.

> V Laughlin Lagan Valley Hospital, Hillsborough Road, Lisburn, Co Antrim BT28 1JP, UK; ashishpitale@lycos.com

A Pitale