# Amyloidosis and the respiratory tract

Julian D Gillmore, Philip N Hawkins

Amyloidosis is a generic term for a heterogeneous group of disorders associated with deposition of protein in an abnormal fibrillar form.<sup>1</sup> The diverse spectrum of amyloid related diseases is now recognised to include Alzheimer's disease, type II diabetes, and the transmissible spongiform encephalopathies. Amyloidosis can be hereditary or acquired, localised or systemic, and potentially lethal or merely an incidental finding.

Amyloid deposits consist mainly of protein fibrils, the varying peptide subunits of which constitute the basis for its classification (table 1).<sup>2</sup> Despite much heterogeneity among their respective precursor proteins, all amyloid fibrils have a remarkably similar adopted ultrastructure and share many physicochemical properties attributable to their acquired rich  $\beta$ -sheet content.<sup>3</sup> Certain glycosaminoglycans (GAGs) are invariably associated with the fibrils and, in addition, all amyloid deposits contain the normal plasma protein serum amvloid P component (SAP). The specific binding interaction between SAP and all amyloid fibrils is the basis for our development of radiolabelled SAP as a diagnostic nuclear medicine tracer.<sup>4</sup>

There have been many recent advances in amyloidosis including elucidation of the structure and properties of amyloid fibrils, the role of GAGs and SAP, and substantial improvements in clinical diagnosis and management. Although a specific generic treatment for the disease is not yet available, compelling evidence that amyloid deposits frequently regress when the supply of the respective fibril precursor protein is reduced has encouraged a much more positive approach to patient care.<sup>5</sup>

#### Pathogenesis of amyloidosis

Amyloidosis is a disorder of protein folding which breaks the traditional dogma that amino acid sequence is the sole determinant of a protein's tertiary form. Amyloid fibril proteins can evidently exist as two radically different stable structures-a normal soluble form and the highly abnormal fibril conformation.

The pathogenesis of amyloidosis thus centres around "off pathway" folding of the various fibril precursor proteins into an alternative conformation rich in  $\beta$ -sheet structure which can form the characteristic fibrils by auto-aggregating in a highly ordered fashion.<sup>6</sup> Fibril diffraction studies have confirmed that the  $\beta$ -strands within the  $\beta$ -sheets are arranged specifically, and that all amyloid fibrils share an essentially similar core structure.7 8 This underlies their distinctive physicochemical properties including their ability to bind Congo red in a spatially organised manner,9 relative resistance to proteolysis, and capacity to bind SAP.<sup>1</sup> Most fibril precursor proteins will form amyloid fibrils in vitro and in some instances the fibrils in vivo are composed of intact whole precursor molecules-for example, variants of transthyretin (TTR) and lysozyme in hereditary amyloidosis and  $\beta_2$ -microglobulin in dialysis related amyloidosis (DRA).<sup>10-12</sup> More often the precursor proteins undergo partial cleavage, although it is not known exactly when this occurs.<sup>13</sup><sup>14</sup>

Although the amino acid sequence underlies the potential for a protein to form amyloid, and an essential prerequisite for its development is a sustained supply of the respective fibril precursor, little is known about the genetic or environmental factors that determine

Table 1 Classification of the more common types of amyloid and amyloidosis

	Type	Fibril precursor protein	Clinical syndrome
	AA	Serum amyloid A protein	Reactive systemic amyloidosis associated with hereditary or acquired chronic inflammatory disease
	AL	Monoclonal immunoglobulin light chains;	
		Produced systemically	Systemic amyloidosis associated with monoclonal gammopathy, myeloma, etc.
Immunological Medicine Unit,		Produced locally	Amyloidosis localised to the urogenital tract, skin, eyes, respiratory tract, etc.
Division of Medicine,	ATTR	Normal plasma transthyretin	Senile systemic amyloidosis with prominent cardiac involvement
ICSM, Hammersmith		Genetically variant transthyretin	Autosomal dominant hereditary amyloidosis; familial amyloid
Hospital, London			polyneuropathy, often with significant cardiac and/or renal
W12 0NN, UK			amyloidosis
J D Gillmore	$A\beta_2M$	$\beta_2$ -microglobulin	Systemic amyloidosis with predominant periarticular involvement
P N Hawkins	A 0	(0) 1:1	associated with renal failure and long term dialysis
	Αβ	(β-)amyloid precursor protein	Cerebrovascular and intracerebral plaque amyloid associated with Alzheimer's disease
Correspondence to: Dr J D Gillmore.	AIAPP	Islet amyloid polypeptide	Amyloid in islets of Langerhans in type II diabetes mellitus

individual susceptibility to amyloid, or those which govern its anatomical distribution and clinical effects. For example, only a small proportion of patients with chronic inflammatory disease develop AA amyloidosis, and can do so at any time from one year to many decades after acquiring the underlying disorder.<sup>11</sup> However, parenteral injection of a minute extract of amyloidotic tissue primes mice for explosively rapid AA amyloid deposition within days of a single brief acute phase stimulus, and although the significance of this so called "amyloid enhancing factor" (AEF)<sup>16</sup> has long been appreciated, it remains surprisingly poorly characterised. AEF evidently promotes amyloidogenic off pathway folding of susceptible proteins, possibly by capturing them on to an "amyloid template" when they transiently populate unstable partly unfolded forms. Since amyloid is massively rich in AEF, the conditions necessary for amyloid formation in vivo are probably self-perpetuating once an initial nucleus of amyloid material has been laid down, depending only on continued supply of the fibril precursor protein. It is of interest that some normal tissues contain low levels of AEF,<sup>17</sup> raising the possibility that proteins may quite commonly be processed transiently in an amyloid-like manner.

The universal presence in amyloid of certain GAGs, notably heparan and dermatan sulphate, and SAP has long suggested that these moieties might contribute to its pathogenesis. The role of SAP has lately been confirmed in SAP "knock-out" mice in which experimentally induced AA amyloidosis was substantially reduced.<sup>18</sup> Similarly, there is indirect evidence that the fibril associated GAGs enhance amyloidogenesis.<sup>19</sup> Although neither SAP nor GAGs are required for amyloid fibrillogenesis per se, they both remain valid therapeutic targets.<sup>20</sup>

Many of the pathological effects of amyloid can be attributed to its physical presence. The deposits accumulate in the extracellular space, progressively disrupting tissue architecture, and can both impair organ function and produce space occupying effects. Amyloid fibrils may also be cytotoxic, possibly by promoting apoptosis,<sup>21</sup> which could account for their damaging consequences in Alzheimer's disease in which the deposits are scanty.

The typically progressive nature of amyloidosis has given rise to the notion that amyloid is inert and irreversible, although in reality this more closely reflects the unremitting character of the various conditions which underlie it. Regression of amyloid has been described in numerous case reports, and systematic radiolabelled SAP scans in over 1000 patients (see below) have lately confirmed that the deposits can regress quite rapidly when the supply of fibril precursors is reduced. Although amyloid deposits are unusually stable, they do turn over continuously in vivo, albeit at a low and variable rate which is readily exceeded by the rate of deposition. HEREDITARY AMYLOIDOSIS AS A MODEL OF PATHOGENESIS

Genetic variants of certain proteins such as TTR and lysozyme, form amyloid fibrils very readily and cause distinct autosomal dominant hereditary amyloidosis syndromes. Although hereditary amyloidosis is extraordinarily rare, it represents an invaluable model for studying the pathogenesis of amyloidosis generally. At the molecular level, genetically variant proteins with a strong propensity to form amyloid can be compared with their wild-type counterparts. Variants of TTR have been studied most widely, but comparison with the wild-type protein, which forms fibrils in senile systemic amyloidosis,<sup>22</sup> is not ideal. The recent discovery of hereditary systemic amyloidosis caused by human lysozyme mutations<sup>12</sup> promised much since, like TTR, its complete three dimensional structure was known, but wild-type lysozyme is not associated with amyloidosis.

The amyloidogenic lysozyme variants Thr56 and His67 proved to be less stable than wild-type and can form amyloid fibrils in vitro either following heating or prolonged standing at 4°C.12 These variants can unfold partially in vitro whilst retaining secondary structure, suggesting they are able to adopt a molten globule intermediate form (fig 1). It is thought that both mutations destabilise lysozyme sufficiently for this to happen transiently in vivo enabling intermediates, which retain major elements of the  $\beta$ -structure of the native fold, to restabilise themselves by intermolecular aggregation and thereby producing the cross- $\beta$  fold typical of amyloid fibrils. Remarkably, this process is completely reversible since fully functional soluble lysozyme His67 can be recovered in vitro from isolated ex vivo amyloid fibrils under specific conditions.3 Elucidation of the intermolecular  $\beta$ -sheet association that occurs between pre-fibril intermediates may assist the development of generic fibrillogenesis inhibitors.

#### SPECTRUM OF AL AMYLOIDOSIS

AL amyloidosis is the most heterogeneous form of the disease, consistent with the fibril protein being unique in each patient. Virtually any organ system excluding the brain can be involved, and in almost any combination. The clonal B cell diseases that underlie AL amyloid also vary enormously in that they can be benign or malignant, localised or generalised, and relatively chemosensitive or refractory to treatment.

Localised AL amyloidosis is most often identified in the upper respiratory, urogenital and gastrointestinal tracts, the skin, and orbit.<sup>1</sup> In such circumstances the amyloidogenic light chains are produced by a subtle clone of lymphoplasmacytes that is localised in proximity to the amyloid deposits.<sup>8</sup> <sup>23</sup> <sup>24</sup> This type of amyloid is frequently nodular in character, but can occur quite diffusely throughout a particular tissue when it is associated with a more contiguous infiltrate of clonal cells.<sup>25</sup> <sup>26</sup> The AL nature of localised amyloid can often be confirmed immunohistochemically or by sequencing the fibril protein, but it may not be

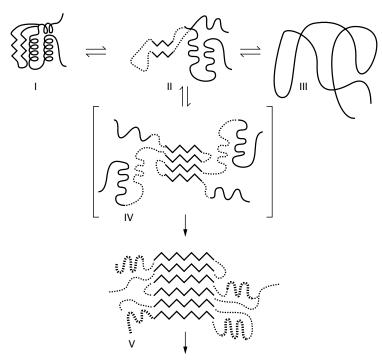

#### Further assembly of protofilaments

Figure 1 Proposed mechanism for lysozyme amyloid fibril formation. A partly folded, molten globule-like form of the protein (II), distinct from the native (I) and denatured (III) states, self-associates through the  $\beta$ -domain (IV) to initiate fibril formation. This provides the template for further deposition of protein and for the development of the stable, mainly  $\beta$ -sheet, core structure of the fibril (V). Reprinted with permission from Booth et al, Nature 1997;385:787–793. Copyright (1997) Macmillan Magazines Ltd.

possible to characterise the associated clonal cells due to their scanty nature.

In contrast, the fibrils in systemic AL amyloidosis are derived from circulating monoclonal light chains that are usually produced by a low grade intramedullary clonal plasma cell dyscrasia. Although organ involvement in systemic AL amyloidosis is extremely heterogeneous, the deposits are widespread in every case. Even when the function of only a single organ is demonstrably impaired, there is always diffuse involvement of blood vessels and occult deposits in other organs frequently become

#### Table 2 Respiratory tract amyloidosis syndromes

Amyloid type	Distribution of amyloid (radiology +/- bronchoscopy)	Clinical significance		
AL	Laryngeal	Nodular or diffuse infiltrative form. Usually localised, sometimes extending into tracheobronchial tree, associated with focal clonal immunocyte dyscrasia		
	Tracheobronchial	Nodular or diffuse infiltrative form. Amyloid deposits usually confined to respiratory tract in association with focal clonal immunocyte dyscrasia		
ATTR, AA,	Parenchymal			
	Nodular	Solitary or multiple nodules, usually confined to respiratory tract in association with focal clonal immunocyte dyscrasia		
	Diffuse alveolar septal	Diffuse alveolar septal distribution usually a manifestation of systemic AL amyloidosis associated with low grade monoclonal gammopathy, myeloma, etc.		
	Intrathoracic lymphadenopathy	Usually a manifestation of systemic AL amyloidosis		
	Parenchymal			
	Diffuse alveolar septal	Usually an incidental histological finding. Clinically evident disease and radiological abnormalities extremely rare		

significant under the stress of surgery, infections, or failure of another system.

## Respiratory tract amyloidosis

### CLASSIFICATION

Amyloid localised to the respiratory tract was recognised by Lesser in 1877, since when various classifications have been proposed based radiographic upon or bronchoscopic findings.27 28 Although amyloidosis is now formally classified by fibril protein (table 1),<sup>2</sup> there are some characteristic clinical syndromes in respiratory amyloidosis that point strongly to their molecular basis (table 2). Inclusion of pulmonary vascular amyloidosis as a clinical syndrome is confusing since this is a histological finding that occurs to some extent in all its systemic forms.

There have been a few reports of systemic AA amyloidosis affecting the lungs but fibril typing has generally been imperfect  $^{29\text{--}31}$  and all studies in which the fibril protein has been sequenced identified AL type.<sup>32-34</sup> Respiratory tract involvement has not been a clinical feature in over 200 patients with systemic AA amyloidosis evaluated in our unit and, likewise, pulmonary TTR amyloid occurs histologically in senile systemic amyloidosis but its clinical significance is doubtful.<sup>29 35</sup> Prominent lung disease is not a recognised feature of hereditary amyloidosis. In most situations, therefore, respiratory amyloidosis will be of AL type although the presence of chronic inflammatory disease or a family history or extreme old age should signal other possibilities.

#### LARYNGEAL AMYLOIDOSIS

Amyloid represents 0.5-1% of benign laryngeal disease, increasing with age but occasionally affecting young adults.<sup>36</sup> Symptomatic laryngeal amyloidosis is usually localised but rarely can be a manifestation of systemic AL type.37 38 Discrete nodular and diffuse infiltrative types of laryngeal amyloid were described in 1919,39 the diffuse pattern with an intact mucosa being more common, sometimes with tracheobronchial extension.37 Symptomatic laryngeal amyloidosis is usually localised but can rarely be a manifestation of systemic AL type.<sup>37 38</sup> The amyloid deposits occur most commonly in the supraglottic larynx and usually present with hoarseness or stridor, but can cause a sensation of "fullness" in the throat, choking, and dyspnoea on exertion.37 The disorder is usually relatively benign but can be progressive or recur after treatment. Fatal haemorrhage has been reported.<sup>40</sup>

#### TRACHEOBRONCHIAL AMYLOIDOSIS

Tracheobronchial amyloidosis is an uncommon diagnosis.<sup>27 41</sup> A literature review in 1983 identified only 67 cases worldwide, of which 57 were diffusely infiltrative (multifocal submucosal plaques) and the remainder were nodular or "tumour-like".<sup>28</sup> The disorder has been associated with tracheobronchopathia osteoplastica, which is characterised by calcified or cartilaginous submucosal nodules within the airways.<sup>42-44</sup>

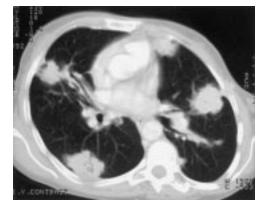

Figure 2 Nodular parenchymal amyloidosis. CT scan of a patient showing multiple, bilateral, subpleural soft tissue densities, histological analysis of which confirmed the presence of amyloid.

Tracheobronchial amyloidosis typically presents after the fifth decade with dyspnoea, cough and, occasionally, haemoptysis. Narrowing of the airways can cause distal atelectasis or recurrent pneumonia, and solitary nodules may be mistaken for endobronchial neoplasia.45 Although histological involvement of airways is probably frequent in systemic AL amyloidosis,46 symptomatic tracheobronchial amyloidosis is usually localised. However, its course is not necessarily benign: three of seven cases followed up by Hui died of respiratory failure or secondary pneumonia,<sup>30</sup> and three of four patients at the Mayo Clinic died within 79 months of diagnosis.<sup>27</sup> In contrast, three of four patients followed up by Cordier for a median of eight years remained well.<sup>41</sup>

#### PARENCHYMAL AMYLOIDOSIS

Amyloid involving the lung parenchyma is the most frequently diagnosed respiratory amyloidosis syndrome. It remains useful to distinguish it radiographically into solitary/multiple nodules or a diffuse alveolar septal pattern

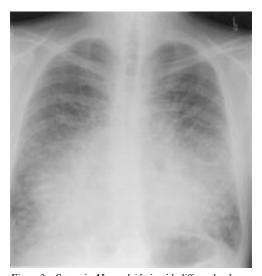

Figure 3 Systemic AL amyloidosis with diffuse alveolar septal parenchymal lung involvement. Digital chest radiograph of a patient who presented with dyspnoea and cough showing diffuse interstitial shadowing causing loss of definition of the cardiac borders. A bronchoscopic biopsy specimen revealed amyloid and bone marrow examination revealed a monoclonal lymphoplasmacytoid population.

since the former is usually localised AL type and the latter usually a manifestation of systemic amyloidosis. In one series of 48 patients with localised respiratory tract amyloidosis, 34 had parenchymal deposits of which 28 cases were nodular and six were diffuse alveolar septal.<sup>30</sup> None of the latter were reported in a similar series of 17 patients from the Mayo Clinic<sup>27</sup> and Cordier found a systemic (AL) aetiology in the majority of 15 patients with diffuse alveolar septal amyloidosis.<sup>41</sup>

Amyloid nodules in the lung parenchyma are usually an incidental finding that need to be distinguished from neoplasia. They are usually peripheral and subpleural, occur more frequently in the lower lobes, may be bilateral, and range in diameter from 0.4 cm to 15 cm (fig 2). They grow slowly and frequently cavitate or calcify.<sup>47-49</sup> Larger nodules can occasionally produce space occupying effects.

Autopsy series have confirmed that diffuse parenchymal amyloid is common histologically in systemic AL amyloidosis.<sup>29 46</sup> Clinical involvement is rare but can be confused with pulmonary oedema and/or fibrosis (fig 3). Signs are often scanty. Respiratory function tests may, but not always, reveal a restrictive defect with impaired gas exchange,<sup>41</sup> but it can be difficult to determine the relative

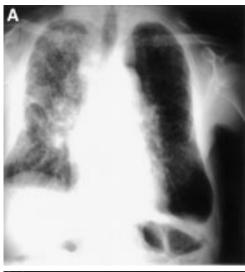

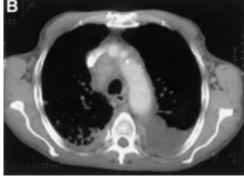

Figure 4 (A) Plain radiograph and (B) thoracic CT scan of a patient who presented with generalised lymphadenopathy and progressive dyspnoea revealing paratracheal and hilar lymphadenopathy associated with diffuse lung infiltration and pleural effusions. Histological examination of the lymph nodes confirmed AL amyloidosis.

#### MEDIASTINAL AND HILAR AMYLOIDOSIS

The lymphatic system is frequently affected in systemic AL amyloidosis although predominant lymph node deposition is unusual (fig 4).<sup>50 51</sup> Hilar or mediastinal adenopathy is rarely associated with localised pulmonary amyloidosis<sup>28 52</sup> and its discovery should prompt a search for a systemic aetiology. Amyloid lymphadenopathy can also represent localised AL deposition in association with solitary or multifocal B cell lymphomas.

Hilar adenopathy can be unilateral or bilateral and may calcify.<sup>53 54</sup> Although usually asymptomatic, there have been occasional reports of tracheal compression and superior vena caval obstruction.

#### Diagnosis

The diagnosis of amyloidosis usually requires histological confirmation, and Congo red staining that produces green birefringence

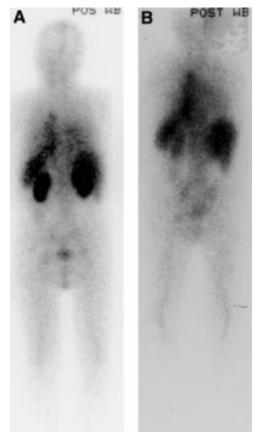

Figure 5 Serial SAP scintigraphs two years apart in a 66 year old man with systemic AL anyloidosis who presented with advanced renal impairment (serum creatinine 260 µmoll). The baseline posterior whole body scintigraph (A) showed the renal anyloid deposits which regressed to almost undetectable levels following treatment with standard dose vincristine, adnamycin, and dexamethasone chemotherapy (B). The patient's renal function recovered completely.

under crossed polarised light remains the gold standard.<sup>55</sup> Most tissue specimens, ranging from needle biopsies to open surgical resections,<sup>27</sup> can be studied for amyloid al-though small biopsy specimens are open to significant sampling error. Furthermore, false positive results do occur in routine practice, usually due to poor Congo red methodology. Amyloidotic tissues can bleed following biopsy sampling and, although this is unlikely after fine needle aspiration,<sup>56-58</sup> the possibility should be considered when endobronchial and transbronchial biopsy specimens are taken.<sup>27</sup>

Positive histology results for amyloid must be followed up by immunohistochemical analysis to determine the fibril type. Suitable antibodies are widely available but unfortunately AL deposits often do not stain, presumably because these fibrils are derived from variable domain monoclonal light chain fragments that are unique in each case.<sup>59</sup> However, immunohistochemical exclusion of AA and ATTR makes a diagnosis of AL type overwhelmingly likely.

Anatomical and functional evaluation of the tissues/organs affected by amyloid need to be tailored to each case and, in amyloidosis of the respiratory tract, are likely to include plain radiography, CT scanning, endoscopy, and comprehensive respiratory function tests. Evidence of systemic disease should be sought clinically, including urinalysis, and by performing haematological and biochemical profiles. The intramedullary clone of plasma cells that underlies systemic AL amyloidosis is typically very subtle and should be sought by bone marrow examination and immunofixation of serum and urine for a monoclonal protein. Immunoglobulin gene rearrangement studies may identify subtle clones in either the bone marrow or, in the case of localised AL, within the amyloidotic (respiratory tract) tissue itself.60

Radiolabelled SAP localises specifically to amyloid deposits in vivo in proportion to the quantity of amyloid present and thereby enables diagnosis, quantification, and monitoring of amyloid to be performed scintigraphically.61 Labelled SAP uptake does not depend on ongoing amyloid deposition and the technique provides a macroscopic whole body survey that is diagnostic in most patients with systemic forms of the disease. It is most sensitive for solid viscera such as the liver, kidneys and spleen, and even though it is poor for imaging the lungs, it remains useful to determine whether amyloid is present in other organ systems. Serial SAP scintigraphy in over 1000 patients with various types of systemic amyloidosis has confirmed that amyloid deposits do regress, albeit relatively slowly, in the majority of cases when the supply of the respective fibril precursor protein is reduced (fig 5).4 62 63 This has been demonstrated systematically in patients with AA amyloidosis following intensive anti-inflammatory therapy, in patients with AL amyloidosis following chemotherapy, and in patients with familial amyloid polyneuropathy and dialysis amyloidosis following liver and renal transplantation, respectively.6

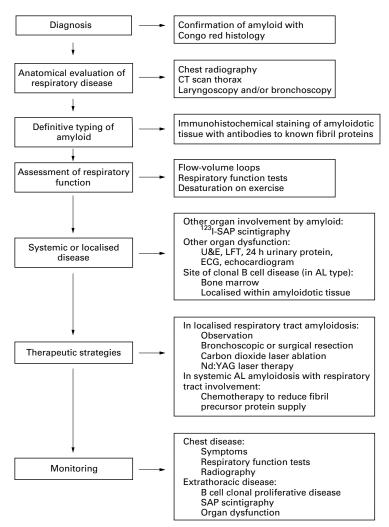

Figure 6 Scheme for management of patients with respiratory tract amyloidosis.

Electrocardiography (ECG) and echocardiography provide sensitive and quite specific information on cardiac involvement which occurs to some extent in most patients with systemic AL amyloidosis, and is a major prognostic determinant.<sup>65 66</sup> The key to effective monitoring of amyloidosis and its treatment is relatively frequent (approximately six monthly) repetition of these investigations, bearing in mind that organ function may not closely reflect amyloid load. A scheme for managing the patient with respiratory amyloidosis is shown in fig 6.

#### Management

Thorough evaluation of respiratory tract amyloidosis is required to determine the type and need for treatment. The paucity of controlled clinical trials means that management decisions have to be made on an individual empirical basis. Broadly, systemic chemotherapy is indicated for systemic AL amyloidosis<sup>67</sup> and local intervention for its localised forms.

Symptomatic laryngeal amyloidosis is usually amenable to endoscopic surgery.<sup>68</sup> <sup>69</sup> Larger masses may be removed by laryngofissure but staged endoscopic excisions are probably as effective and cause less morbidity.<sup>70</sup> <sup>71</sup> Carbon dioxide laser evaporation may be particularly The management of tracheobronchial amyloidosis is also largely dependent upon symptoms and may involve intermittent bronchoscopic resection, surgical resection, carbon dioxide laser ablation, and Nd:YAG laser therapy.<sup>75 76</sup> Repeated bronchoscopic intervention is thought to be preferable and safer than open surgery.<sup>28</sup> Stenting may have a role for narrowing of the airways and complications thereof.

Once the diagnosis is clear, nodular parenchymal amyloidosis rarely requires intervention.<sup>28</sup> <sup>77</sup> In contrast, diffuse parenchymal amyloidosis is usually a systemic phenomenon with a poor prognosis.<sup>29</sup> Treatment with corticosteroids or irradiation do not influence its course<sup>48</sup> and, assuming that it is of AL type, chemotherapy to suppress the underlying plasma cell dyscrasia should be considered. Low dose oral melphalan and prednisolone

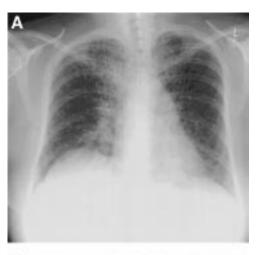

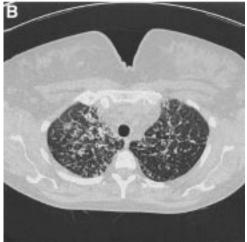

Figure 7 (A) Chest radiograph and (B) thoracic CT scan of a patient with systemic AL amyloidosis who presented with cough and dyspnoea due to diffuse pulmonary parenchymal involvement. She undervent treatment with high dose melphalan and autologous stem cell rescue with subsequent improvement in symptoms and respiratory function. She remains completely well 19 months after treatment.

produces a clinical response in only 20-30% of patients, whereas more intensive (but less well studied) infusional chemotherapy regimens and peripheral stem cell transplantation are more promising (figs 5 and 7).67 78 79

Recognition that amyloid deposition may have a vital role in Alzheimer's disease has led to new vigour in the search for novel antiamyloid drugs, some of which have already been tested in vivo. Agents are presently being sought that could stabilise amyloid precursor proteins in their normal conformation, inhibit fibril formation or propagation, or enhance the fibril degradation that evidently does occur in most patients. Candidate drugs under development include highly charged polysulphonated GAG mimetics and SAP binding inhibitors. It has been confirmed that SAP contributes to amyloidogenesis in vivo,18 and that small molecules which compete with the naturally occurring GAGs in their binding to amyloid fibrils substantially inhibit amvloid deposition.<sup>19 80</sup> Sophisticated assays that can distinguish amyloid fibril formation and propagation have been reported and will hopefully enable generic fibrillogenesis inhibitors to be identified within the near future.

There is an online support and discussion group for patients with amyloidosis and their relatives which is also subscribed to by many treating physicians; the address is http:// www.acor.org/amyloid.html. In addition, the International Myeloma Foundation (IMF) has an increasing interest in amyloidosis.

#### Conclusions and prospects for the future

The manifestations, clinical significance, and prognosis of respiratory tract amyloidosis vary substantially depending on its aetiology and anatomical distribution. Each patient therefore requires thorough evaluation to determine their optimal management. Although treatment is presently restricted to supportive and local measures, along with endeavours to suppress the supply of fibril precursors, this approach is frequently very successful.

However, new approaches to treatment are required and agents that could stabilise amyloid precursor proteins in their normal conformation, inhibit fibril formation or propagation, and/or enhance fibril degradation are currently being sought. Such "anti-amyloid" drugs, some of which are presently under development, should be available for treatment of patients with amyloidosis in the near future.

This work was supported in part by Medical Research Council Programme grant G7900510 to MBP and PNH. We thank Dr C Cousins, Consultant Radiologist, Hammersmith Hospital for resistence with the order that assistance with the radiology.

- 1 Pepys MB. Amyloidosis. In: Weatherall DJ, Ledingham JGG, Warrell DA, eds. Oxford textbook of medicine. 3rd ed. Oxford: Oxford University Press, 1995: 1512–24.
- 2 Husby G. Nomenclature and classification of amyloid and amyloidoses. *J Intern Med* 1992;**232**:511–2. 3 Booth D, Sunde M, Bellotti V, *et al.* Instability, unfolding,
- and aggregation of human lysozyme variants underlying amyloid fibrillogenesis. *Nature* 1997;**385**:787–93.
- 4 Hawkins PN, Lavender JP, Pepys MB. Evaluation of systemic amyloidosis by scintigraphy with <sup>123</sup>I-labeled serum amyloid P component. N Engl J Med 1990;323:508-13.
- 5 Hawkins PN. Studies with radiolabelled serum amyloid P component provide evidence for turnover and regression of amyloid deposits in vivo. Clin Sci 1994;87:289-95.

- 6 Sunde M, Blake CC. From the globular to the fibrous state: protein structure and structural conversion in amyloid for-
- mation. Q Rev Biophys 1998;31:1-39. Glenner GG. Amyloid deposits and amyloidosis: the 7  $\beta$ -fibrilloses. I. *N Engl J Med* 1980;**302**:1283–92. 8 Glenner GG. Amyloid deposits and amyloidosis: the
- β-fibrilloses. II. N Engl J Med 1980;302:1333–43
- 9 Glenner GG, Eanes ED, Page DL. The relation of the properties of congo red stained amyloid fibrils to the  $\beta$ -conformation. J Histochem Cytochem 1972;20:821–6.
- 10 Saraiva MJM, Birken S, Costa PP, et al. Amyloid fibril protein in familial amyloid polyneuropathy, Portuguese type. Definition of molecular abnormality in transthyretin
- (prealbumin). *J Clin Invest* 1984;74:104–19. Gorevic PD, Casey TT, Stone WJ, *et al.* Beta-2 microglobu-The second se
- 12 Pepys MB, Hawkins PN, Booth DR, et al. Human lysozyme gene mutations cause hereditary systemic amyloidosis. Nature 1993;**362**:553–7.
- 13 Husebekk A, Skogen B, Husby G, et al. Transformation of amyloid precursor SAA to protein AA and incorporation in amyloid fibrils in vivo. Scand J Immunol 1985;21: 283 - 7
- 14 Mori H, Takio K, Ogawara M, et al. Mass spectrometry of purified amyloid β protein in Alzheimer's disease. *J Biol* Chem 1992;**26**7:17082–6. Hawkins PN, Pepys MB. Amyloidosis. In: Malpas JS, Berg-
- sagel DE, Kyle RA, eds. Myeloma. Oxford: Oxford Univer-sity Press, 1995: 477–506.
- 16 Axelrad MA, Kisilevsky R, Willmer J, et al. Further characterisation of amyloid-enhancing factor. Lab Invest 1982;47:
- 17 Baltz ML, Caspi D, Hind CRK, et al. Isolation and characterisation of amyloid enhancing factor. In: Glenner GG, Osserman EF, Benditt EP, et al, eds. Amyloidosis. New York: Plenum Press, 1986: 115-21.
- 18 Botto M, Hawkins PN, Bickerstaff MC, et al. Amyloid deposition is delayed in mice with targeted deletion of the serum amyloid P component gene. *Nature Med* 1997;3: 855-9.
- Inoue S, Hultin PG, Szarek WA, et al. Effect of poly(vinylsulfonate) on murine AA amyloid: a high resolution ultrastructural study. *Lab Invest* 1996;74:1081–90.
- 20 Kisilevsky R. Anti-amyloid drugs: potential in the treatment of diseases associated with aging. Drugs & Aging 1996;8: 75-83.
- Lorenzo A, Razzaboni B, Weir GC, et al. Pancreatic islet cell 21 toxicity of amylin associated with type-2 diabetes mellitus. Nature 1994;**368**:756-60.
- Westermark P, Sletten K, Johansson B, et al. Fibril in senile systemic amyloidosis is derived from normal transthyretin. Proc Natl Acad Sci USA 1990;87:2843-5.
- Pasternak S, White VA, Gascoyne RD, et al. Monoclonal origin of localised orbital amyloidosis detected by molecu-lar analysis. Br J Opthalmol 1996;80:1013–7.
   Hamidi K, Liepnicks JJ, Bihrle R, et al. Local synthesis of
- 24 Hannu K, Lepinexs JJ, Binne K, et al. Local synthesis of amyloid fibril precursor in AL amyloidosis of the urinary tract. Int *J Exp Clin Invest* 1998;5:49–54.
  25 Duke M. Tumoral amyloidosis of the lungs: a case report. Arch Pathol Lab Med 1959;67:110–7.
  26 Lee SC, Johnson HA. Multiple nodular pulmonary amyloidosis: a case report and comparison with diffuse
- alveolar-septal pulmonary amyloidosis. Thorax 1975;30: 178 - 85
- 27 Utz JP, Swensen SJ, Gertz MA. Pulmonary amyloidosis: the Mayo Clinic experience from 1980–1993. Ann Intern Med 1996;124:407–13.
- 28 Thompson PJ, Citron KM. Amyloid and the lower respiratory tract. Thorax 1983;38:84-7. Smith RR, Hutchins GM, Moore GW, et al. Type and
- 29 distribution of pulmonary parenchymal and vascular amyloid. Am J Med 1979;66:96–104.
   Hui AN, Koss MN, Hochholzer L, et al. Amyloidosis
- presenting in the lower respiratory tract; clinicopathologic, radiologic, immunohistochemical, and histochemical studies on 48 cases. Arch Pathol Lab Med 1986;**110**: 212 - 8
- Fukumura M, Mieno T, Suzuki T, et al. Primary diffuse tra-31 Fuching A., Michol, S., Statik, F., et al. Timinal yorkise rad-cheobronchial amyloidosis treated by bronchoscopic Nd-YAG laser irradiation. *Jpn J Med* 1990;29:620–2.
  Schulz C, Hauck RW, Nathrath WB, et al. Combined amy-
- loidosis of the upper and lower respiratory tract. Respiration 1995;**62**:163–6.
- Troxler RF, Kane K, Berg AM, et al. Localised amyloidosis of the larynx: evidence for light chain composition. Ann Otol Rhinol Laryngol 1993;102:884–9.
   Toyoda M, Ebihara Y, Kato H, et al. Tracheobronchial AL
- amyloidosis: histological, immunohistochemical, ultra-structural and immunoelectron microscopic observations. Hum Pathol 1993;24:970-6
- Kunze WP. Senile pulmonary amyloidosis. Pathol Res Pract 1979:164:413–22.
- 36 McAlpine JC, Fuller AP. Localised laryngeal amyloidosis, a report of a case with a review of the literature. J Laryngol Otol 1964;78:296-314.
- Lewis JE, Olsen KD, Kurtin PJ, et al. Laryngeal amyloidosis: a clinicopathologic and immunohistochemical review. Otolaryngol Head Neck Surg 1992;106:372–7.
   Talbot AR, Laryngeal amyloidosis. J Laryngol Otol 1990; 37
- 104:147-9
- New GB. Amyloid tumours of the upper air passages. 39 Laryngoscope 1919;29:327-41.

- 40 Chow LT, Chow W, Shum DM. Fatal massive upper respi-ratory tract haemorrhage: an unusual complication of localised amyloidosis of the larynx. J Laryngol Otol 1993;107:51-3.
- 41 Cordier JF, Loire R, Brune J. Amyloidosis of the lower res-piratory tract. Clinical and pathologic features in a series of 21 patients. *Chest* 1986;90:827–31.
- 42 Jones AW, Chatterji AN. Primary tracheobronchial amyloidosis with tracheobronchopathia osteoplastica. Br J Dis Chest 1977;71:268-72.
- 43 Nienhuis DM, Prakash UB, Edell ES. Tracheobroncho-pathia osteochondroplastica. Ann Otol Rhinol Laryngol 1990;99:689–94.
- 44 Sakula A. Tracheobronchopathia osteoplastica: its relationship to primary tracheobronchial amyloidosis. *Thorax* 1968;23:105–10.

- 48 Rubinow A, Celli BR, Cohen AS, et al. Localised amyloidosis of the lower respiratory tract. Am Rev Respir Dis 1978;**118**:603-11.
- 49 Ayuso MC, Gilabert R, Bombi JA, et al. CT appearance of localised pulmonary amyloidosis. J Comput Assist Tomogr 1987;11:197–9.
- Dosai RA, Mahajan VK, Benjamin S, et al. Pulmonary amyloidoma and hilar adenopathy. Chest 1979;76:170–3.
   Khan JA, Shamsi SH, Rana TA, et al. Pulmonary amyloidosis: a case with hilar and mediastinal involvement
- and review of the literature. *Clin Pulm Med* 1996;2:66–9. 52 Gallego FG, Canelas JC. Hilar enlargement in amyloidosis.
- N Engl J Med 1974;**291**:531. 53 Urban BA, Fishman EK, Goldman SM, et al. CT evaluation of amyloidosis: spectrum of disease. *Radiographics* 1993;13: 1295–308.
- 54 Gross BH. Radiographic manifestations of lymph node involvement in amyloidosis. *Radiology* 1981;138:11-4.
- Puchtler H, Sweat F, Levine M. On the binding of Congo red by amyloid. J Histochem Cytochem 1962;10:355-64.
   Bierny JP, Multinodular primary amyloidosis of the lung;
- diagnosis by needle biopsy. Am J Roentgenol 1978;131: 1082 - 3. 57 Kaw YT, Esparza AR. Solitary pleural amyloid nodules
- occurring as coin lesions diagnosed by fin aspiration biopsy. *Diagn Cytopathol* 1991;7:304-7. fine-needle
- 58 Dahlgren SE, Lewenhaupt A, Ovenfors CO. Fine needle biopsy diagnosis in nodular pulmonary amyloidosis. Acta Path Microbiol Scand 1970;78:1–5.
- 59 Tan SY, Pepys MB. Amyloidosis. Histopathology 1994;25: 403 - 14
- 403-14.
  60 Vigushin DM, Vulliamy T, Kaeba JS, et al. Immunoglobulin gene rearrangement analysis in AL amyloidosis. In: Kisilev-sky R, Benson MD, Frangione B, et al, eds. Amyloid and amyloidosis 1993. Pearl River, New York: Parthenon Publishing, 1994: 287-9.
  61 Hawkins PN, Myers MJ, Lavender JP, et al. Diagnostic radionuclide imaging of amyloid: biological targeting by circulating human serum amyloid P component. Lancet 1988:11413-8
- 1988;i:1413-8.

- 62 Hawkins PN, Richardson S, MacSweeney JE, et al. Scintigraphic quantification and serial monitoring of human visceral amyloid deposits provide evidence for turnover and regression. Q J Med 1993;86:365–74. 63 Hawkins PN, Rydh A, Persey MR, et al. SAP scintigraphy in
- 43 patients with TTR-asscociated FAP. Neuromusc Disord 1996;6:S54.
- Rydh A, Suhr O, Hietala S, et al. Serum amyloid P compo-64 nent scintigraphy in familial amyloid polyneuropathy: regression of visceral amyloid following liver transplantation. Eur 7 Nucl Med 1998;25:709-13.
- Kyle R, Gertz MA. Primary systemic amyloidosis: clinical 65 and laboratory features in 474 cases. Semin Haem 1995;32: 45-59.
- Cueto-Garcia L, Reeder GS, Kyle RA, et al. Echocardio-66 graphic findings in systemic amyloidosis: spectrum of cardiac involvement and relation to survival. J Am Coll Cardiol 1985;6:737-43.
- Kyle R, Gertz M, Greipp P, et al. A trial of three regimes for primary amyloidosis: colchicine alone, melphalan and prednisolone, and melphalan, prednisolone and colchicine. N Engl J Med 1997;**336**:1202–7
- 68 Calderalli DD, Friedberg SA, Harris AA. Medical and surgical aspects of granular disease in the larynx. Otolaryngol Clin North Am 1979;12:778. Fernandez CM, Pirie D, Piudifin DJ. Laryngeal amyloido-
- 69 sis. J Laryngol Otol 1982;96:1165-75
- 70 D'Arcy F. Localised amyloidosis of the larynx. J Laryngol Otol 1972;86:929-31.
- Walker PA, Courey MS, Ossoff RH. Staged endoscopic treatment of laryngeal amyloidosis. Otolaryngol Head Neck Surg 1996;114:801-5.
- 72 Finn DG, Farmer JC. Management of amyloidosis of the larynx and trachea. Arch Otolaryngol Head Neck Surg 1982; 108:54-6.
- 73 McIlwain JC, Shepperd HW. Laser treatment of primary amyloidosis of the larynx. J Laryngol Otol 1986;100:1079-
- 74 Mitrani M, Biller HF. Laryngeal amyloidosis. Laryngoscope 1985:95.1346-7
- Nugent AM, Elliott H, McGuigan JA, et al. Pulmonary 75 amyloidosis: treatment with laser therapy and systemic steroids. *Respir Med* 1996;90:433-5.
- Breuer R, Simpson GT, Rubinow A, et al. Tracheobronchial 76 amyloidosis: treatment by carbon dioxide laser photoresection. Thorax 1985;40:870-1.
- Dyke PC, Demaray MJ, Delavan JW, et al. Pulmonary amyloidoma. Am J Clin Pathol 1974;61:301-5.
- 78 Comenzo RL, Vosburgh E, Falk RH, et al. Dose-intensive melphalan with blood stem-cell support for the treatment of AL (amyloid light-chain) amyloidosis: survival and responses in 25 patients. *Blood* 1998;**91**:3662–70.
- Gillmore JD, Davies J, Iqbal A, et al. Allogeneic bone marrow transplantation for systemic AL amyloidosis. Br J Haematol 1998;100:226-8.
- Kisilevsky R, Lemieux LJ, Fraser PE, et al. Arresting amyloidosis in vivo using small-molecule anionic sulpho-nates or sulphates: implications for Alzheimer's disease. Nature Med 1995;1:143-8.