evidence of actual peritoneal invasion. Several glands along the lesser curvature are slightly enlarged.

"Histologically the tumour is a carcinoma of great cellularity. In general the structure is spheroidal-celled ('encephaloid cancer'), but there is occasional acinar formation, and in places there is an abundant fibrous stroma. The tumour tissue has completely penetrated the muscular coat over large areas, but nowhere is there a cancer-cell-free sclerotic mass indicative of pre-existing simple ulceration. Many nerve fibres are embedded in the surface layers of the growth subscrosally, where there are also some touch-corpuscles in close relation to it. Three lymph glands examined microscopically show extensive invasion."

On November 1st, 1927, I admitted this man to the Leeds General Infirmary for investigation, as I was curious to find out, if I could, how he had compensated for the complete absence of his stomach. At this time he had gained about 1 st. in weight, was feeling fit, and cating ordinary food, though slowly and in small quantities. If he ate hurriedly or large amounts he felt distended and uncomfortable; however, he soon became hungry again. He had a craving for sugar and salt.

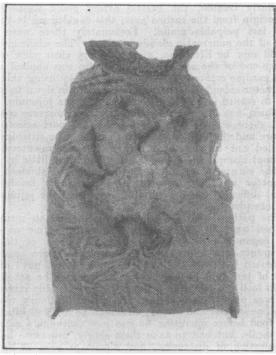

Fig. 1.—Showing the extent of the growth after laying open

The following results were obtained from various investigations, and I wish to express my thanks to Dr. Scargill, radiologist at the Leeds General Infirmary, and to Dr. Foweather and Dr. Hartfall, pathologists at the same institution, for their valuable help in this respect.

X-ray Report, November 3rd, 1927.

1. A solid cachet was given. This passed straight into the jejunum; no delay at the anastomosis.

2. Fluid meal. This floods the upper small intestine at once; none is seen to pass backwards into the duodenum.

3. Four hours after giving the barium meal, all the barium is in the lower ileum.

4. Six hours after giving the barium meal, caccum filled; some still in the lower ileum (normal findings).

Blood Examination, November 2nd, 1927.

Blood Examination, November 2nd, 1927.

The blood count showed red cells 4,500,000 per c.mm., leucocytes 2,900 per c.mm., haemoglobin 76 per cent., colour index 0.84.

Film: The red cells show slight variation in size and shape, but they stain well and evenly. The leucocytes show nothing for special comment beyond leucopenia.

Differential count: Eosinophil polymorphs 1 per cent., neutrophils 59.5 per cent., large mononuclears 5 per cent., lymphocytes 34.5 per cent.

Blood Examination, November 2nd, 1927.

Blood sugar: 0.11 per cent. (normal 0.08 to 0.12 per cent.). Blood cholesterol: 15 per cent. Urea nitrogen: 19.6 mg. per 100 c.cm. blood (normal 10 to

20 mg.). CO₂ combining power: 57.5 c.cm. of CO₂ bound as bicarbonate by 100 c.cm. of plasma (normal 60 to 70 c.cm.).

The saliva on November 2nd, 1927, showed alkalinity equivalent to 0.08 per cent, sodium carbonate (normal 0.08 to 0.1 per cent.).

On November 9th an eighteen-hour culture of faeces showed

On November 9th an eighteen-hour culture of faeces showed growth of *B. coli*; no pathogenic organisms were isolated; bile salts present. Total solid matter 40.7 per cent. of dried faeces, containing: fatty acids as soaps 17.3 per cent., free fatty acids 16.3 per cent., neutral fats 7.1 per cent. of dry faeces. The faeces contained 17.07 per cent. of dry matter. Fat-splitting appears normal, but there is some deficiency in absorption of the split fat. Microscopic examination showed some undigested muscle fibres present, apparently in greater number than usual. Undigested vegetable material was also present. The urine on the same date was normal.

An attempt was made to recover some of the contents of the jejunum after giving a test meal on the lines of the usual gastric test meal; it was found impossible to get sufficient for examination, I assume because of the rapid passage onward of the food.

I think this case is worthy of publication as the number of cases of successful complete gastreetomy for carcinoma of the stomach is very small. It is remarkable how efficient has been the compensation for total absence of the stomach. Six months after operation, apart from slight anaemia and leucopenia and a little deficiency in fat-splitting, there seems to be no noticeable alteration in the functions of his various systems so far as these can be determined. Possibly the fact that he consumed large quantities of dilute hydrochloric acid at and between meals is partly responsible. It was found impossible to get him to continue this after he had returned to work.

It is now about eighteen months since the operation, and he is apparently quite fit and able to do reasonably hard work, and enjoys his food. He is free from anything which would suggest recurrence, and shows no sign of anaemia, though a blood examination has not been made since last November.

CYSTICERCOSIS OF THE BRAIN:

WITH REPORT OF A CASE.

W. BROUGHTON-ALCOCK, M.B.CANTAB. D.C.M.S. (PATH.), MINISTRY OF PENSIONS:

W. E. STEVENSON, M.B., B.S.Durh., MEDICAL SUPERINTENDENT, MINISTRY OF PENSIONS HOSPITAL, MAGHULL

C. WORSTER-DROUGHT, M.A., M.D.CANTAB., M.R.C.P., PHYSICIAN, WEST END HOSPITAL FOR DISEASES OF THE NERVOUS SYSTEM AND METROPOLITAN HOSPITAL, AND NEUROLOGIST, MINISTRY OF PENSIONS.

(With Special Plate.)

Cysticercus cellulosae is rarely met with in this country, and, so far as we can ascertain, the following case is the only one for many years that has come to necropsy in England.

Description of Case.

Description of Case.

History.—The patient enlisted in the army in June, 1918, at the age of 18, and proceeded to India in 1919. In July, 1921, he developed enteric fever, which was complicated by thrombosis of the right leg. In June, 1922, the vision of his left eye became rapidly impaired (vision 6/60), and a report states "atrophy of the retina due to retinitis"; but it is admitted in a note made in the following month (July) that "the diagnosis at present is not definite." Later the eye condition appears to have been attributed to an embolus of the retinal artery, but a further report in October, 1923, states "left vitreous occupied by mass of vascularized fibrous tissue." Eventually the cye was enucleated at the Royal London Ophthalmic Hospital on July 26th, 1924. Dr. H. Coverdale, from the records of this hospital, kindly informs us that the left eye showed ciliary injection, old keratitis punctata, posterior synechiae, and cataract, with no perception of light. The right eye was normal. Unfortunately the pathological notes are missing. In view of his subsequent history, however, it is practically certain that the eye was affected by cysticercus. In April, 1923, his first epileptic fit occurred on the ship returning from India. The fits recurred from time to time at variable intervals; he would have as many as seven in twenty-four hours, but might be free for as long as six weeks; they were both diurnal and nocturnal.

Description of Fit.—A warning usually occurred with loss of nocturnal.

nocturnal.

Description of Fit.—A warning usually occurred with loss of power in either hand or in the right leg; unconsciousness followed and during the attack he frequently bit his tongue and passed urine. The fit was invariably followed by severe headache, and occasionally by paresis of the right arm lasting up to half an hour. After a series of seven fits he once had complete loss of power in

J. L. THOMAS: DIAPHRAGMATIC HERNIA.

(See page 985.)

(Illustrating the article by W. Broughton-Alcock, W. E. Stevenson, and C. Worster-Drought, printed at page 980.) CYSTICERCOSIS OF THE BRAIN.

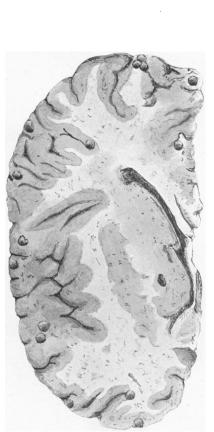

Fig. 1.-Longitudinal section through right cerebral hemisphere, showing cysticerci.



Fig. 3.—Scolex of cysticercus, showing suckers and hooklets. (\times 55 diameters.)

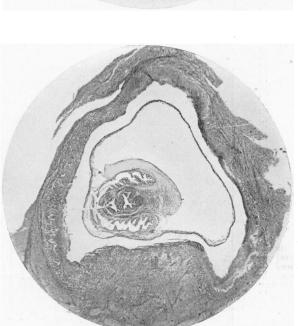

Fig. 2.—Section of pons through cyst, showing adventitious membrane and invaginated scolex. (x 12 diameters.)

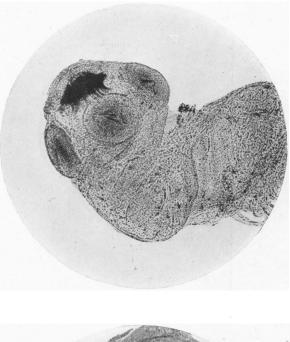

the left arm and hand lasting three days, with gradual recovery. Occasionally he would vomit within twenty-four hours of the fit. In November, 1925, two definite attacks were witnessed by a resident physician in hospital; they were both Jacksonian in type affecting the right side of the face, followed by a period of unconsciousness, but no generalized convulsion. During the latter part of 1927 the fits became more frequent, and his speech became affected

Physical Signs (March 27th, 1928).—Cranial nerves: Right pupil sluggish to light; left eye absent. No nystagmus. Slight right-sided facial weakness. Speech of "bulbar" type. No muscular weakness of limbs. Deep reflexes brisk, but equal. Right plantar flexor; left doubtful. No definite inco-ordination. Mentally he was very dull and able to give but little account of himself. During the next two weeks he complained continuously of headache, vomited on one occasion, became very lethargic, and died suddenly on April 11th, aged 28.

Pathological Description.

The right half of the brain and a cyst attached to the dura mater were received for detailed examination.

mater were received for detailed examination.

On inspection of the cortex forty rounded white nodules, in size from that of a lentil to that of a pea, and lying both in sulci and in the middle of gyri, are seen irregularly embedded in the cortex, and in the greater number over the vertex of the hemisphere. On the mesial surface similar cysts are irregularly scattered, but are less numerous than on the outer surface. There is no macroscopic evidence of pus or inflammatory redness, nor of softening in the brain substance surrounding the cysts; and none of the cysts seen shows calcification. They are firm to the touch, giving one an impression rather than a thought of tuberous sclerosis. sclerosis

It may here be added that at necropsy cysts were visible on the dura of the vertex as soon as the skull cap was removed. The one sent with the brain is from among those found in the basal membranes. The left hemisphere was cut up, examined, and then thrown away. It is reported to have been similarly inflated.

on section of the right cerebral hemisphere a few cysts are seen scattered about the cerebral substance, and appear almost exclusively confined to the grey matter; when present in white matter they are at the border of grey matter (Fig. 1). A few cysts occur in the mesial portion of the occipital and frontal lobe, and in the basal ganglia there are relatively as many as in the cortex; they are present in both the lenticular nucleus and optic thalamus. In the pons, on section, a single cyst the size of a small pea is found lying nearer the ventral than the dorsal surface, about two-thirds the distance from the superior limit of the pons to the medulla. None are seen in the medulla. As far as we can estimate the number of cysts in the half-brain is about 100.

On the cortex of the cerebellum are three cysts, each the size

On the cortex of the cerebellum are three cysts, each the size of a lentil, while on section one cyst is seen deep in the substance

of the organ.

No cyst in the cutaneous and muscular structures or other organs was detected at necropsy; the spinal cord was not examined. In the old clinical notes no mention is made of Taunia

solium occurring in the intestine.

On section the cysts in the brain substance show the interior of the cystic envelope or adventitious membrane to be smooth and

On section the cysts in the brain substance show the interior of the cystic envelope or adventitious membrane to be smooth and glistening, and to contain little if any clear fluid. Attached within this envelope at one site are much smaller, clear, brownish, circular cysts, varying in size, and rounded or ovoid in shape; some appear as swollen grains of rice covered with a Irownish membrane, others that are larger are more balloon-like, and contain more fluid, the invaginated scolex lying like a grain of rice within, or partly within and partly without, the balloon-like membrane or cysticercus outer wall (Fig. 2).

By direct examination typical characters of the scolex with its hooklets and four suckers are seen (Fig. 3). An interesting feature in two of the cysticerci examined microscopically is the presence of numerous ovoid and round bodies, some of the larger with modified centres, of all shades of colour from clear to quite black. These bodies are not ova, but we understand are of a calcium substance, which forms gas on the addition of acid. They lie especially in and towards the invaginated head of the scolex. In other details the cysticerci resemble descriptions given in many textbooks. The cystic envelope or adventitious membrane is adherent to and formed from the surrounding brain tissue. As our microscopical findings do not conform to that which we understand is the more typical histological structure of this envelope we may report that sections of three complete cysts were made, and each shows a very heavy cell infiltration around the connective tissue stroma and extending for a short distance into brain substance; and, when a free vessel is present a little beyond this, perivascular infiltration is apparent. The majority of infiltration cells are plasma cells with fewer small round cells, and a fair number of endothelial cells are also present, while in one section two giant cells with massed nuclei are seen. The characteristic cosinophilia is present in one envelope only, and red blood cells are ext two grant cells with massed nuclei are seen. The characteristic cosinophilia is present in one envelope only, and red blood cells are extremely rare. In one section a small vessel on the external border of the envelope shows a moderate degree of endarteritis. In one envelope the sclerotic tissue is much developed and has a pronounced cell infiltration external to this. In this cyst only an occasional chalk body is seen in the cysticercus, but a line of cuboid haematoxylin staming bodies are present.

(Our acknowledgements are due to Dr. C. Lovell and Mr. Crowe of Bethlem Royal Hospital Pathological Laboratory for their kind assistance in preparing the photomicrographs appearing as Fig. 2 and Fig. 3.)

COMMENTARY.

Cysticercus cellulosae is excessively rare in this country; it occurs chiefly in eastern Europe, India, and South America. Its occurrence in man has apparently been known since 1558,1 and there is scarcely an organ in which the parasite has not been observed. The brain is one of the situations most commonly affected. Thus in 155 cases of cysticercosis compiled by Stiles,2 the brain was involved in 117, the muscles in 32, the heart in 9, the subcutaneous tissues in 5, and the liver in 2. In Dressel's series of 87 cases the brain was affected in 72 and the muscles in 13; while K. Müller, in 36 cases, found the parasite 21 times in the brain, 12 times in the muscles, and thrice in the heart. In Vosgien's series' the following was the incidence of the organs involved: eyes and adjoining structure 46 per cent., nervous system 40.9 per cent., skin and cellular tissues 6.32 per cent., muscles 3.7 per cent., and other organs 3.2 per cent. Titu Vasilu⁵ (1921), in an analysis of 330 cases of cysticercosis of the nervous system, described the brain and meninges as affected in 279, cerebral ventricles in 41, pons and medulla in 5, and the spinal cord

In a prolonged experience of men disabled following temporary military service we have only once met with a case of cysticercosis, and in this case the cysts were in the subcutaneous tissues. Lieut.-Colonel MacArthur, R.A.M.C..6 however, informs us that he has diagnosed clinically 5 cases of cysticercus infection with definite signs of central nervous system involvement amongst soldiers whose service in India and other places abroad has been more prolonged.

E. J. H. Roth records a remarkable case in a man, aged 44, who had suffered from epileptiform fits for ten years. The patient had served with the army in India from 1908 to 1911, and came under observation in 1926 on account of pain in the left knee-joint of about five years' duration, with a discharging sinus which had appeared two months previously. Cysticercus infection was diagnosed from the radiogram of the knee-joint; scattered throughout the muscles around the joint were numerous opaque and ovoid bodies which were undoubtedly of the nature of calcifications. Further radiograms showed a similar condition in nearly every part, but with the main grouping of the calcified nodules on the extremities as far down as the ankles and wrists. The diagnosis of cysticercosis was confirmed by excision and microscopical examination of one of the cysts from the right forearm. C. J. Hill Aitken* has recently recorded the case of a

young man who had served in the army and complained of severe headache, diplopia, and "fits." Some small subcutaneous nodules were discovered, which on examination and patholigical examination proved to be cysticerci.

Since von Graefe first demonstrated the presence of ysticercus in the vitreous of the eye, several similar cases have been recorded, and there can be no doubt that in the present case the enucleated eve showed the first symptoms of cysticercus infection.

When the brain is affected the symptoms are usually vague and general, and cases have been said to simulate hysteria, epilepsy, cerebral tumour, basal meningitis, and general paralysis. Transient tonic spasms and automatic movements have been described by Wollenberg. In Roth's case, radiograms showed at least three calcified cysts lying in the pia mater; one was localized in the middle of the motor area on the left side. In the present case the main symptoms appear to have been those of focal epilepsy, but with no constancy in the particular site affected.

Mental impairment is also a common symptom in cerebral cysticercosis, and usually consists of a simple weakness of intellect: conditions of excitement, confusion, and hallucination, however, have all been described. F. Hartmann's has recorded severe disturbance of orientation, impairment of stereoscopic vision, and a form of mind blindness. Involvement of the fourth ventricle by cysticercus appears to be frequent, and in this situation may lead to sudden death. Cases have been recorded by Hammer, Meyer, Rothmann, and others, while Burns, Oppenheim, Gerhardt, and Henneberg¹⁰ have described combinations of symptoms arising from involvement of the cerebellum and medulla.

In the present case no involvement of the medulla was found. Extensive fibrous meningitis resembling gummatous basilar meningitis has also been described by Askanazy¹¹ Rosenblath, 12 Henneberg, 10 and others. As far as is known, the cysts are very little toxic, although it appears that pyrexia occurred at the onset of infection or early in the course of a case of disseminated cysticercosis described by Major R. Priest¹³ in 1926.

The case we record proved fatal after nearly six years of symptoms; but the parasites, especially when localized in the eve or brain, may live for long periods, very rare cases being noted up to twenty years (Küchenmeister, Roth-Ivanoff, Pfeifer, and others).

REFERENCES.

- Rümler: Obs. Med., liii, 32 (quoted by Fantham, Stephens, and Theobald, The Animal Parasites of Man, London, 1916).
- Stiles: Quoted by W. Osler, Principles and Practice of Medicine. Fantham, Stephens, and Theobald: The Animal Parasites of Man, London, 1915, p. 334.
- 4 Vosgien : Quoted by Brumpt, Précis de Parasitologie, Paris, 1927.
- ⁵ Titu Vasilu: Quoted by Brumpt.
 ⁶ MacArthur, Lieut.-Colonel W. P.: Personal communication.
- ⁷ Roth, E. J. II.: *British Medical Journal*, 1926, ii, 470. ⁸ Aitken, C. J. IIIII: Ibid., 1928, i, 943.
- Hartmann. F.: Quoted by Oppenheim, Text-book of Nervous Diseases, Edin., 1911, ii, 942.

- Henneberg: Charite-Annalen, vol. xxx.
 Askanazy: Ziegler's Beitr., vol. vii.
 Rosenbleth: Zeitschr. f. Neurol., vol. xxii.
- 13 Priest, Major R.: Eritish Medical Journal, 1926, ii, 471,

A CASE OF PNEUMOCONIOSIS. RESULT OF THE INHALATION OF ASBESTOS DUST.

H. E. SEILER, M.B., CH.B., D.P.H.CAMB., ASSISTANT MIDICAL OFFICER, PUBLIC HEALTH DEPARTMENT, GLASGOW. (With Special Plate.)

THE asbestos industry has been in existence for over two thousand years, and it is remarkable that the possibility of damage to the lungs, arising from the inhalation of dust during its manufacturing process, has not been investigated until within comparatively recent years. Very tew cases of pneumoconiosis due to asbestos dust have been recorded in medical literature, and for this reason the notes on the following case may be of some interest.

The first recorded case was that reported by the late Dr. Montague Murray of Charing Cross Hospital in 1900. No other case was reported, and the inference that asbestos dust might be the cause of an extensive pulmonary fibrosis was lost eight of for some time. In 19241 and 19272 Dr. W. E. Cooke published his exhaustive reports on another case, and described in detail the pathological changes and his "curious bodies," which are apparently a unique feature of the microscopical picture. This stimulated other investigations, and Simson's has reported similar findings in workers employed in the crushing of asbestos rock, as apart from the manufacturing processes. In most of the cases hitherto reported the extensive fibrosis has been associated either with pulmonary tuberculosis or an unresolved pneumonia, and there has always been the slight doubt as to whether the inhalation of asbestos dust was the primary cause of the fibrosis.

The patient, a man aged 40 years, was sent for an opinion of his chest condition to the tuberculosis dispensary. The question of tuberculosis was raised as a consequence of his complaint of cough and breathlessness, combined with loss of weight and lassitude, extending over a period of several months.

Previous History.—There was no history of tuberculosis in the family. No history could be elicited of any illness in early life which might have led to a pulmonary fibrosis, and, apart from the symptoms which he considered to be associated with his occupation as an asbestos worker, he has had no other illnesses.

Occupation.—When a boy he had worked for a very short period in a glass works. Thereafter, for a period of twenty-two years, he has been associated with the asbestos industry. During this period he has been employed in the various processes of

asbestos work: for four and a half years he worked at a carding machine, which is considered the dustiest part of the work; for seven and a half years at the weaving of asbestos cloth, and for the remainder of the period at the manufacture of the millboard. The various processes differ considerably in their degree of dustiness, and therefore in the amount of asbestos dust inhaled by the various types of workers. As, however, a number of different processes, evolving a varying amount of dust, may be carried out in the same room, the dust produced at any one process may affect workers at another process. It will be noted that this man must have worked in the asbestos industry for a period during which less importance was paid to the prevention of dust than at the present time.

History of Present Illness .- The patient has had a cough from History of Present Illness.—The patient has had a cough from within a few months of starting work at asbestos, but he states that this was "from the throat," and appeared to have been purely the result of dust irritation. Within recent years the cough has increased in severity, and there has been a little sputum first thing in the morning. The first symptom to cause anxiety was breathlessness, which developed five years ago, and this has become accentuated since then. His general condition has remained satisfactory, and his particular symptoms were not sufficiently severe to interfere with his employment until a few months ago. At this time he complained of lassitude, loss of weight, frequent night sweatings, and an occasional slight aching of the left shoulder. On no occasion has there been haemoptysis.

Notes on Examination.—He is a spare-built man; weight 7 st. 11 lb.; temperature, pulse, and respirations within normal limits. No obvious dyspnoea noted on examination. Cyanosis of lips and cheeks, but not a marked feature. Well-marked finger clubbing noticed by the patient for at least two years. Sputum scanty, and of a mucoid nature. Tubercle bacillus absent on frequent examination.

Examination of Chest.—Inspection showed expansion to be poor generally (one inch by measurement); there was hypertrophy of generally (one inch by measurement); there was hypertrophy of the extraordinary muscles of respiration; the supraclavicular fossae were markedly hollowed; the heart apex beat was in the fifth intercostal space within the nipple line. The percussion note was fattened throughout; there was relative dullness over the right upper lobe, both in front and behind. On auscultation the respiratory murmur was diminished generally, and of a harsh quality over the right upper lobe anteriorly and posteriorly; expiration was prolonged all over the chest; rhonchi were general, with fine pleural friction at both bases.

Other Systems.—Examination of other systems was negative.

X-Ray Examination.—The radiogram of the chest shows a fine mottling of a silicotic type throughout both lungs, more marked on the right side and at both bases, with indication of a definite fibrosis, especially on the right side. (See special plate.)

Progress.—The patient was admitted to hospital for observation, and has now been an in-patient for six months. During this period his general condition has improved considerably, and he has gained over 1 st. in weight. The cyanosis which had been noted on first examination has to a great extent disappeared, but there is still some evidence on the cheeks and lips. The cough, which is now manifestly less troublesome, is still present, and there is a scanty mucoid sputum. Physical examination of the chest reveals no new feature apart from the absence of bronchitic sounds. The temperature and pulse remained within normal limits during the period of observation and treatment in hospital. in hospital.

Conclusion.

There seems little doubt that this is a definite case of pulmonary fibrosis, the result of the inhalation of asbestos dust. The recent development of symptoms of toxacmia, associated with long-standing pulmonary symptoms, was at first suggestive of a chronic pulmonary tuberculosis with an acute exacerbation. However, the physical signs, the persistent absence of the tubercle bacillus in the sputum, and the maintenance of temperature and pulse within normal limits demanded further investigation. The typical radiographic features (signs more marked in the basal portions of the lungs) and his long period of employment with asbestos point definitely in the direction of a fibrosis of occupational origin, especially as there is neither a history of other illnesses in childhood or adolescence to support a more common cause of pulmonary fibrosis, nor does this correlation of history, symptoms, and physical signs occur in these latter cases. Toxaemic symptoms in the absence of a tuberculous affection are of special interest; whether they are the result of the absorption of some constituent of the asbestos rock or not is a point which requires further investigation.

REFERENCES.

- Cooke, W. E.: Fibrosis of the Lungs due to the Inhalation of Asbestos Dust, British Medical Journal, 1924, ii. 147.
 Cooke, W. E., Stuart McDonald, and Sir T. Oliver: Pulmonary
- Asbestosis, British Medical Journal, 1927, ii, 1024.
 3 Simson, F. W.: Pulmonary Asbestosis in South Africa, British Medical
- Journal, 1923, i, 885.