

Appendix 1: Radiographs showing (A) transverse fracture of the distal radius without significant angulation and (B) minimally angulated greenstick fracture of the distal radius.

A



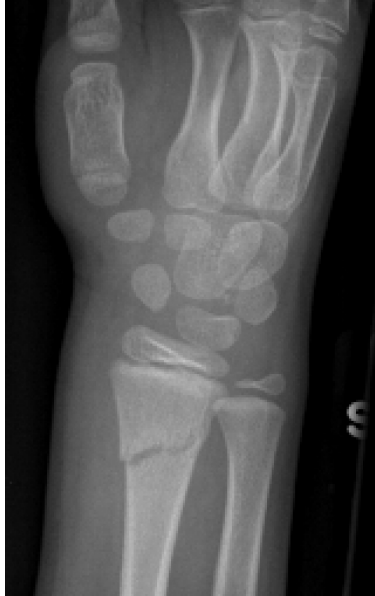

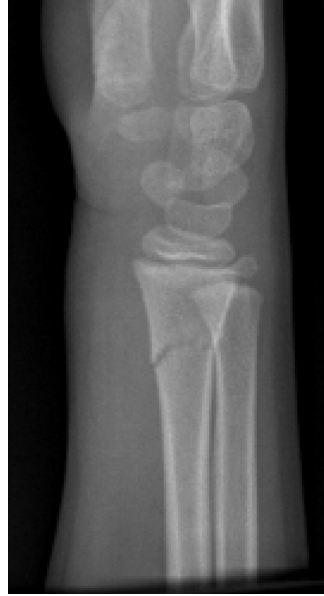

B

