Supplementary Fig. 2. T_2 -weighted MR images in the coronal plane of SF188/V+ human glioma xenografts in a rat at different time points post-implantation (3 million cells implanted). The tumor was visual at 2 and 3 weeks post-implantation, but it almost disappeared at 6 weeks post-implantation.

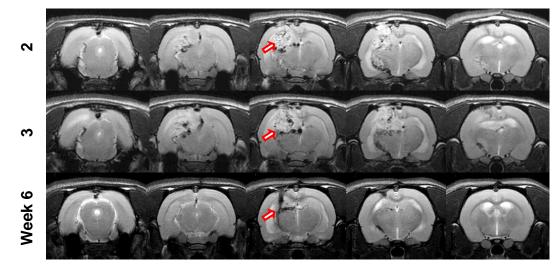

Posterior to anterior