Supplementary Figure-S1

A

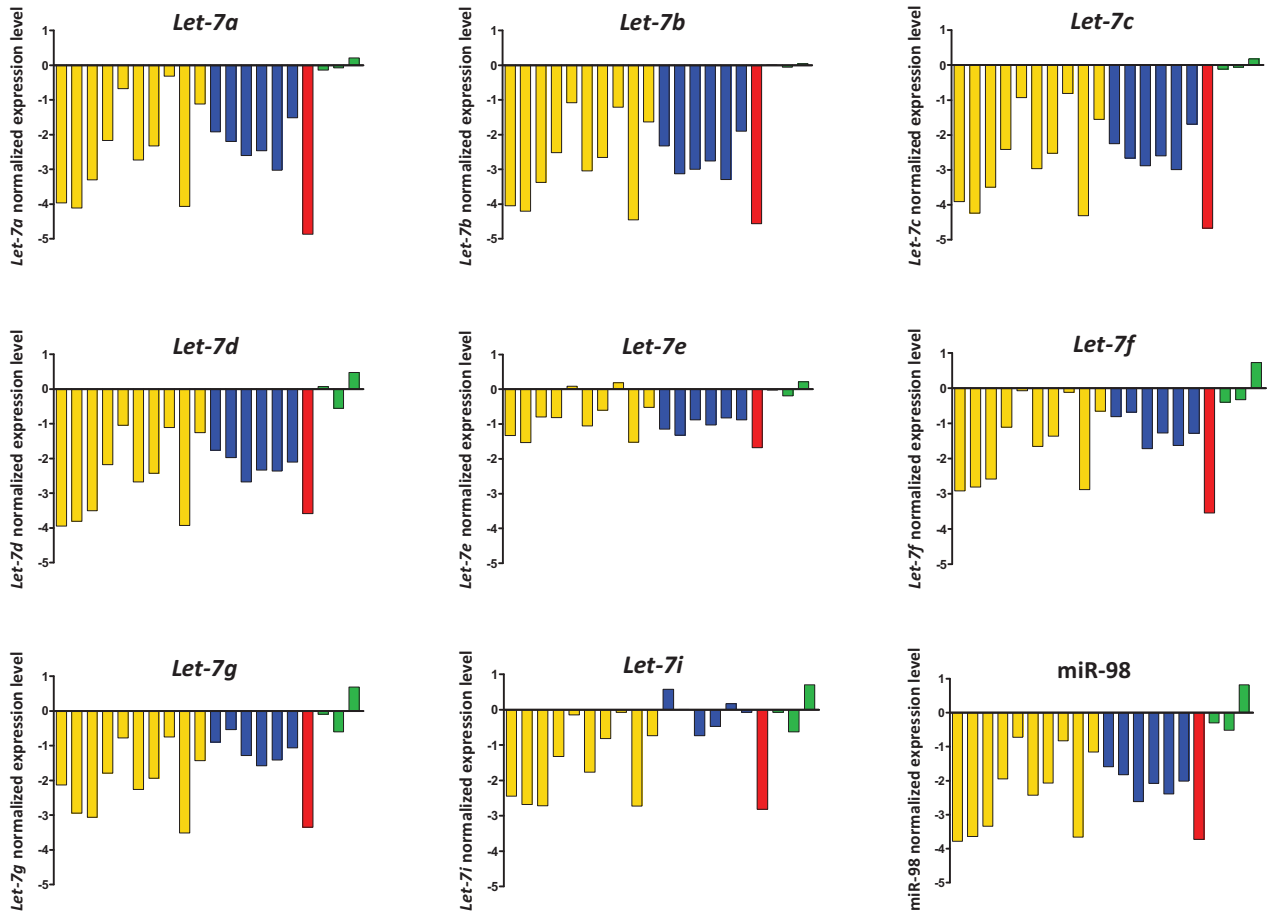

B



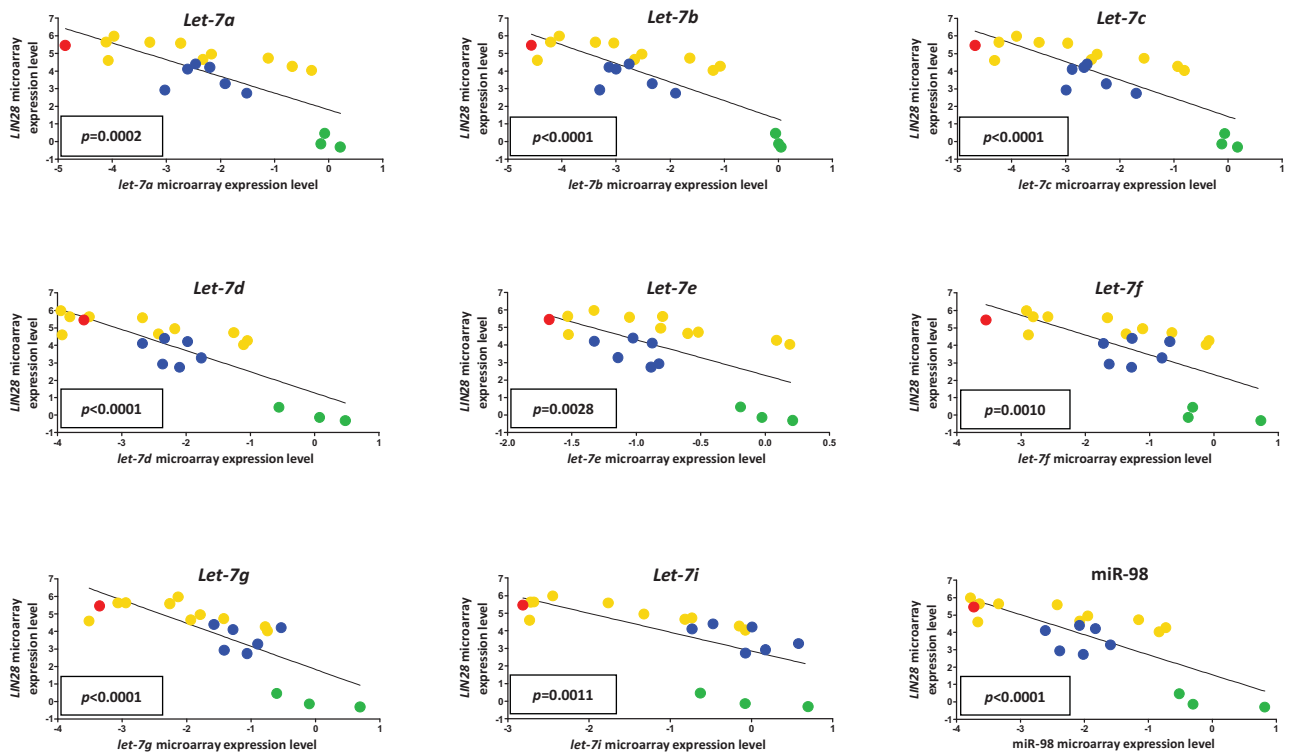

Yolk sac tumor
 Germinoma
 Embryonal carcinoma
 Normal gonad

Supplementary Figure-S2

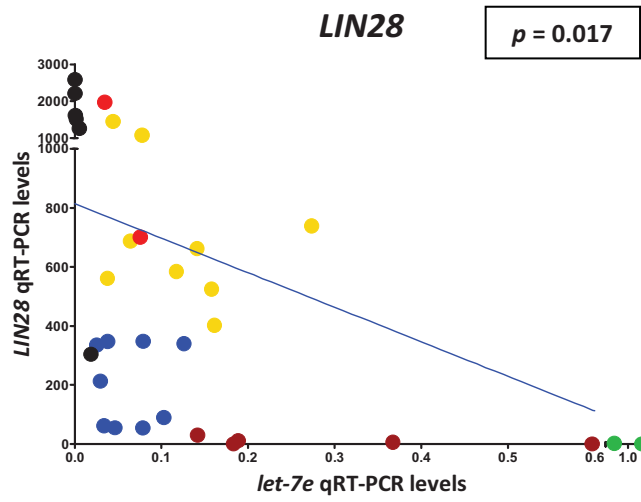

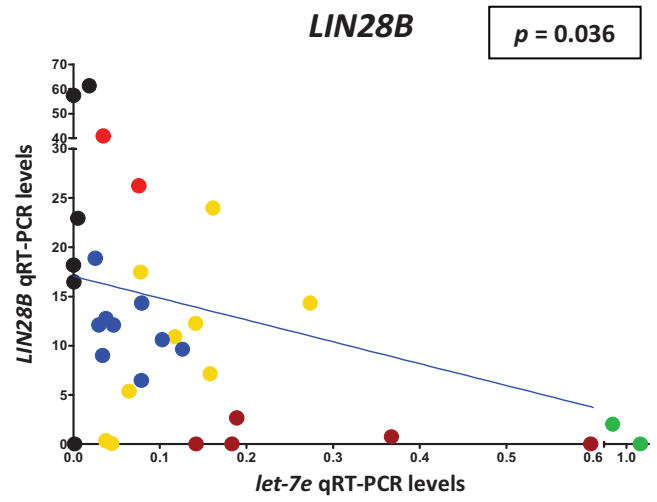

Yolk sac tumor Germinoma Embryonal ca GCT cell line Teratoma Normal gonad

Supplementary Figure-S3

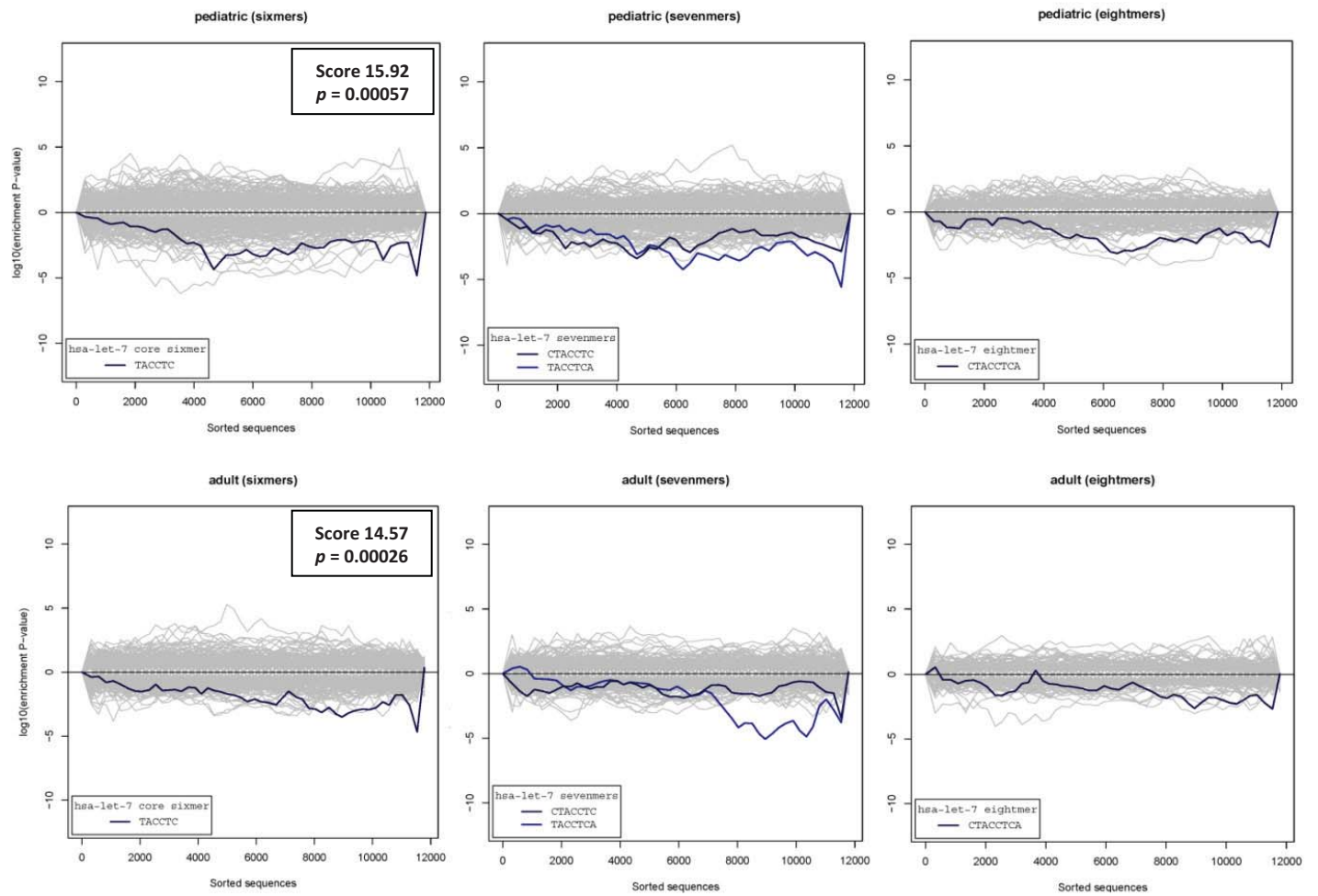

Supplementary Figure-S4

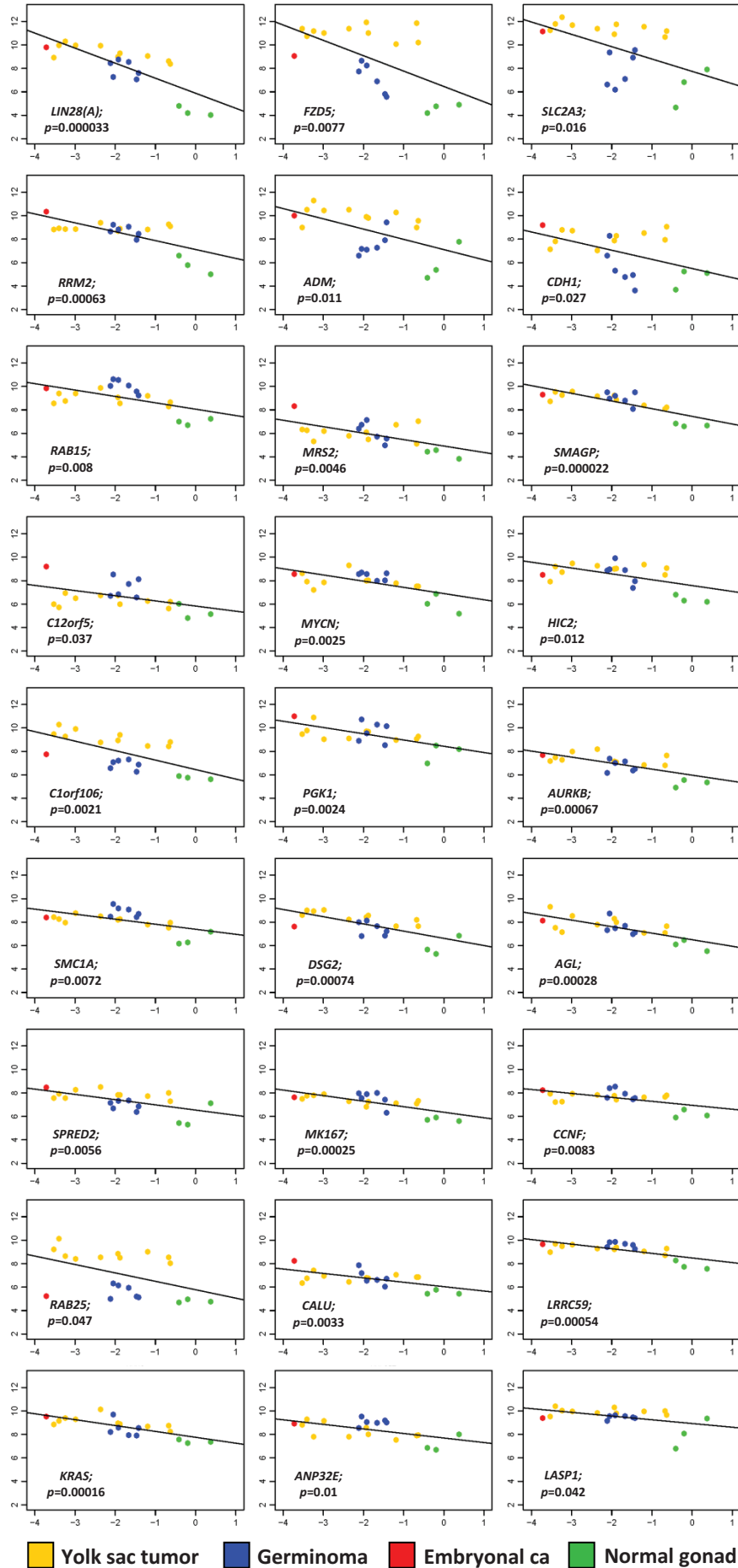

Supplementary Figure-S5

A



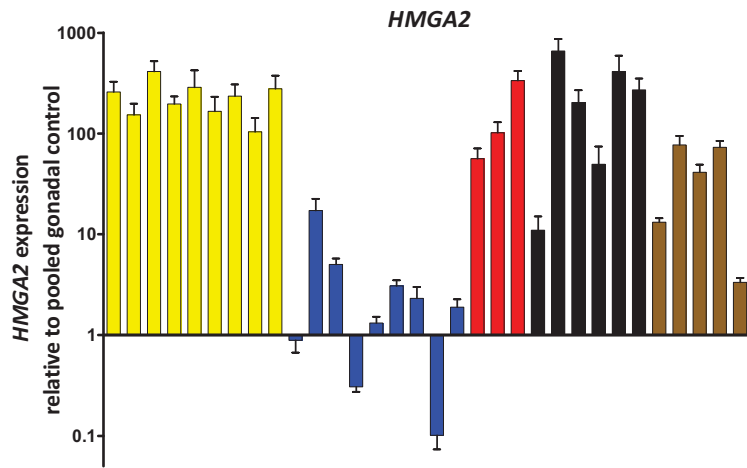

B

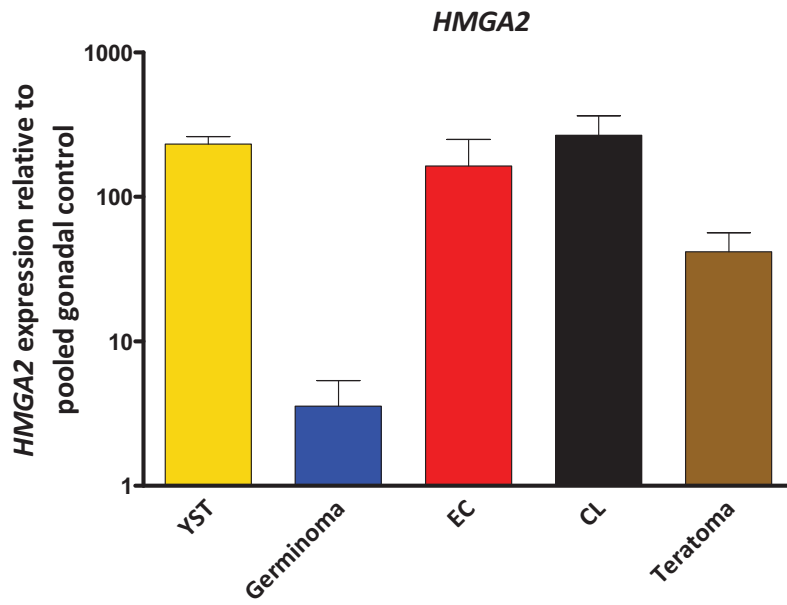

C



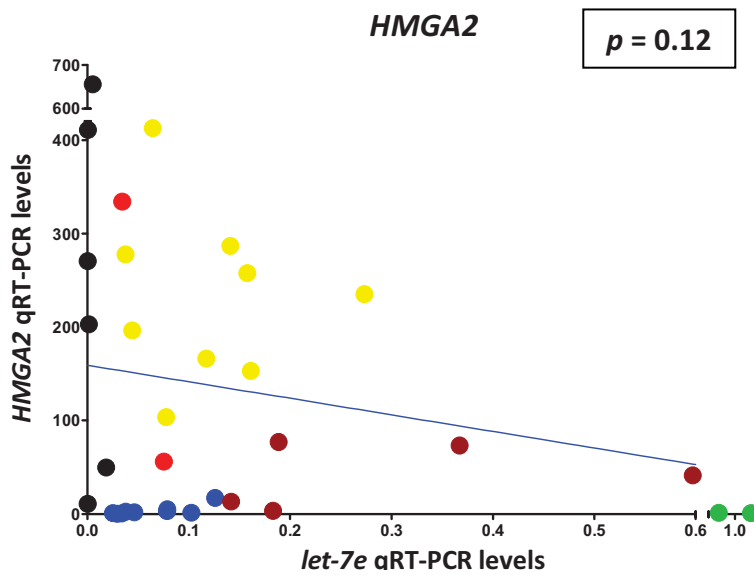

■ Yolk sac tumor
 ■ Germinoma
 ■ Embryonal ca
 ■ GCT cell line
 ■ Teratoma
 ■ Normal gonad

Supplementary Figure-S6

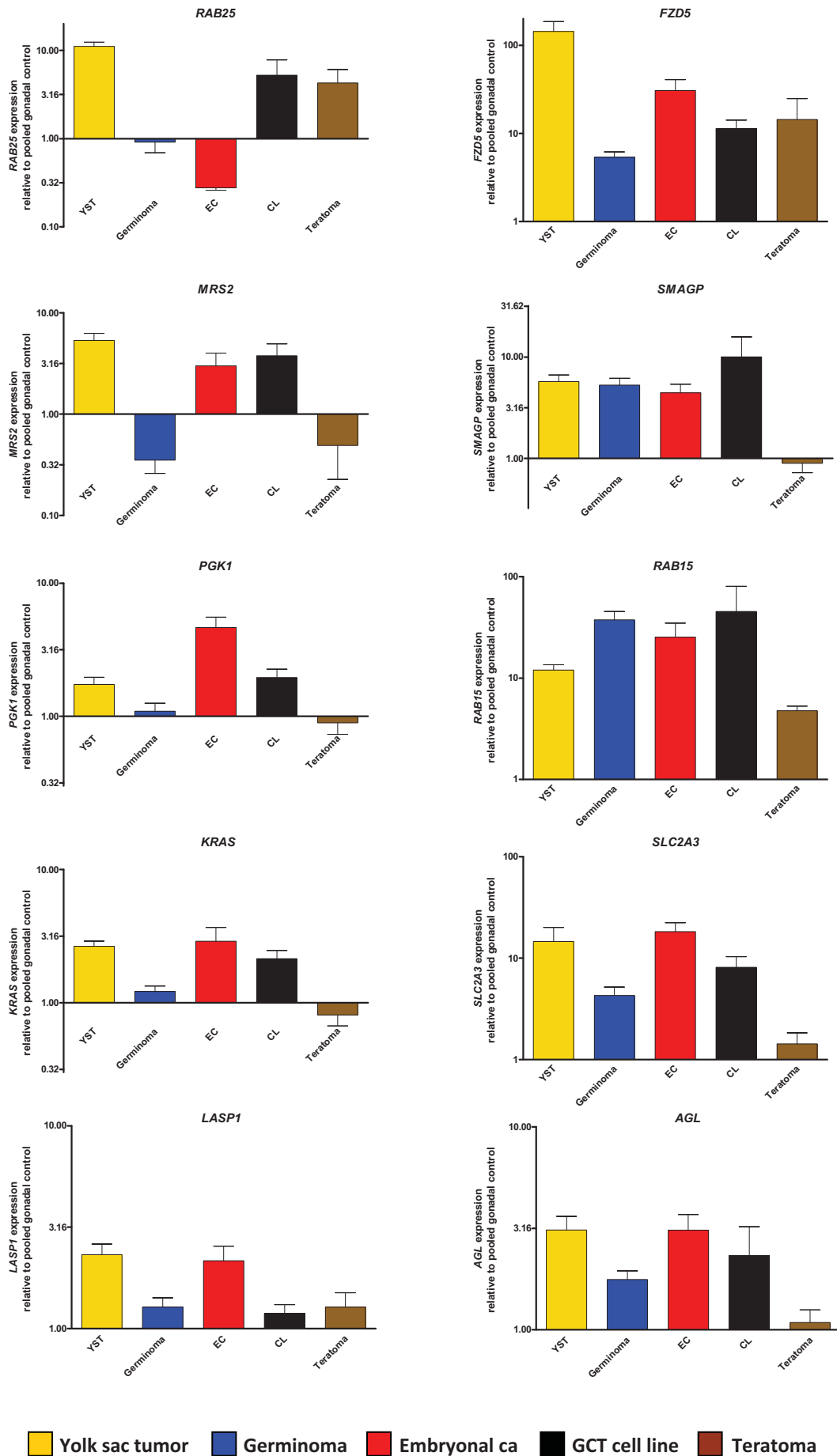

Supplementary Figure-S7

A



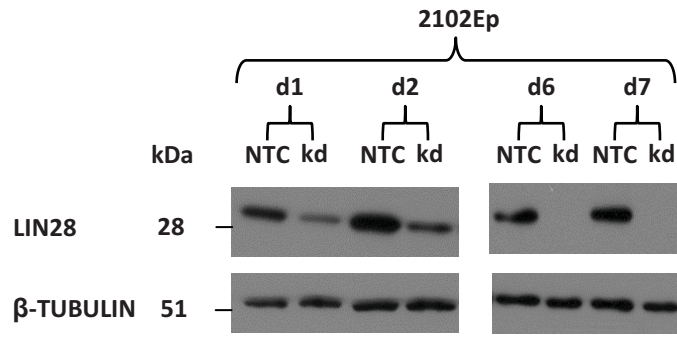

B



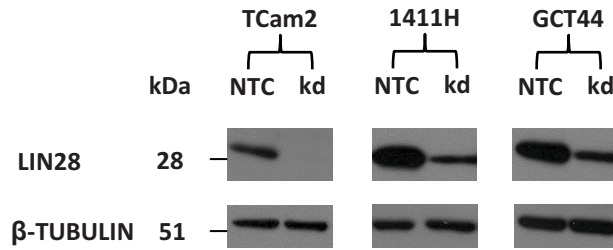

C

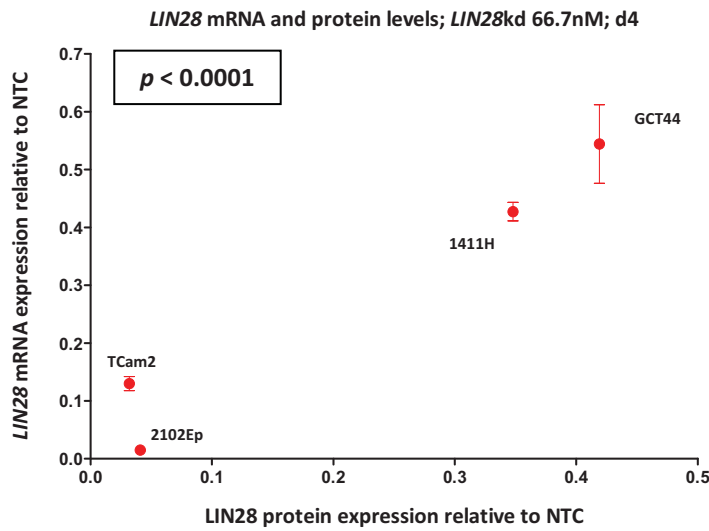

D

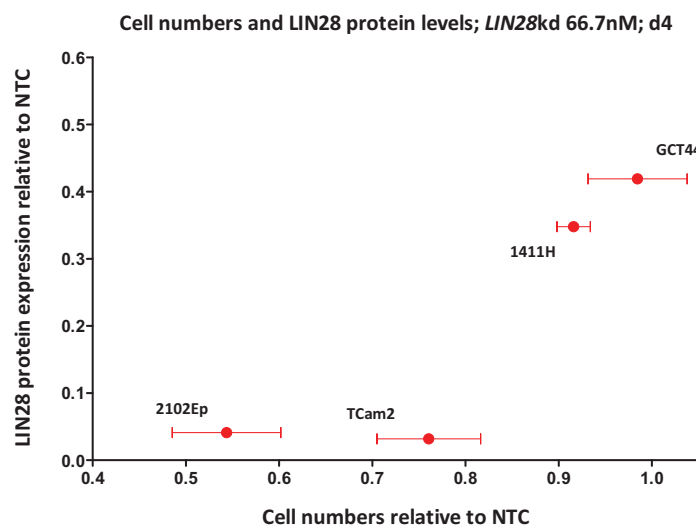

Supplementary Figure-S8

A



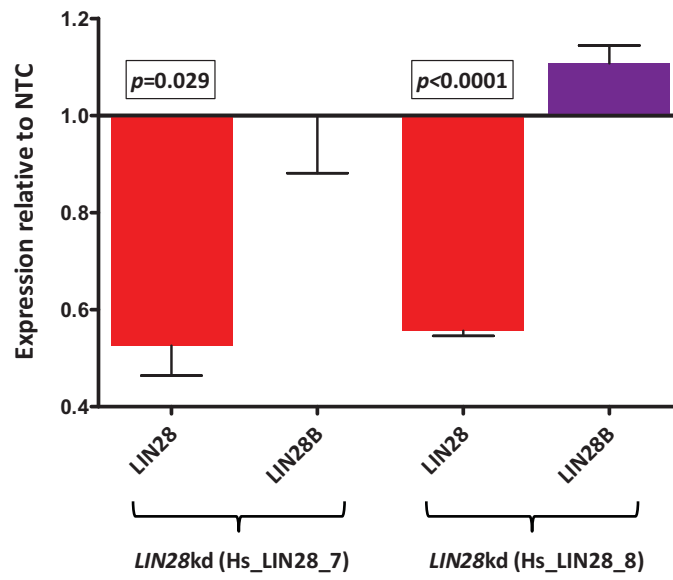

B



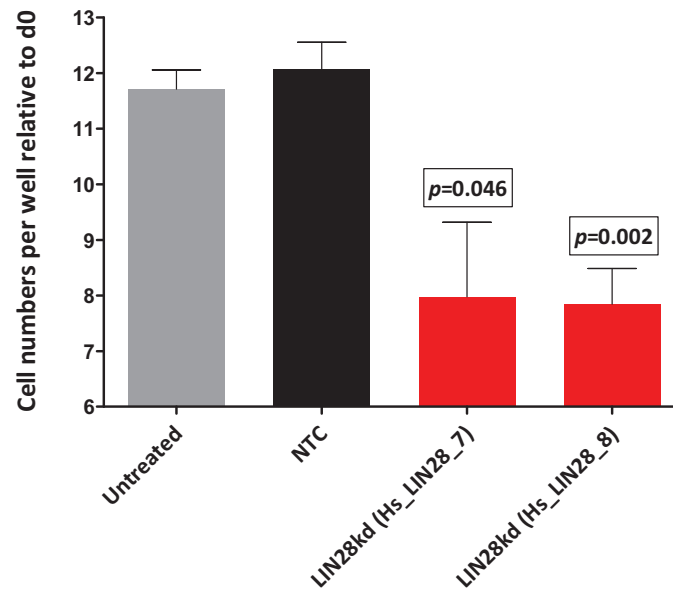

C



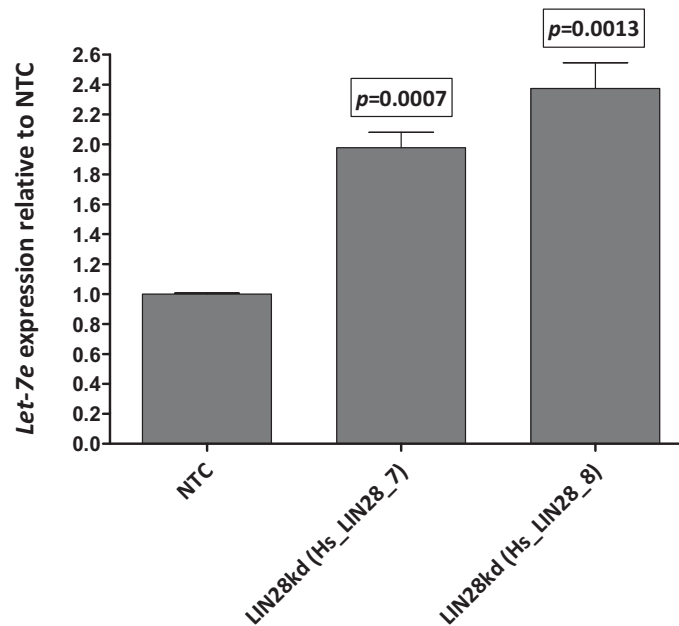

A



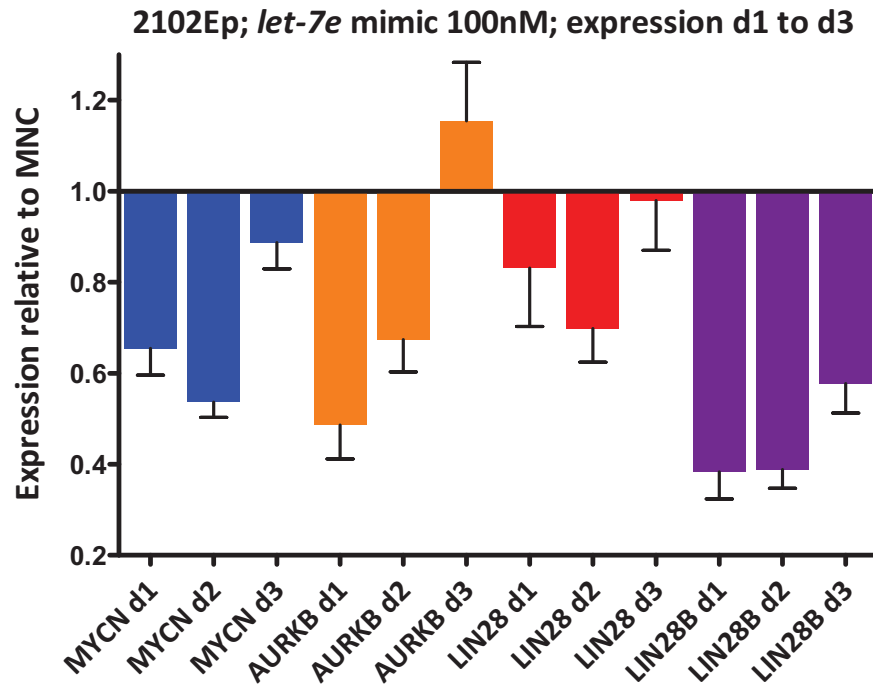

B



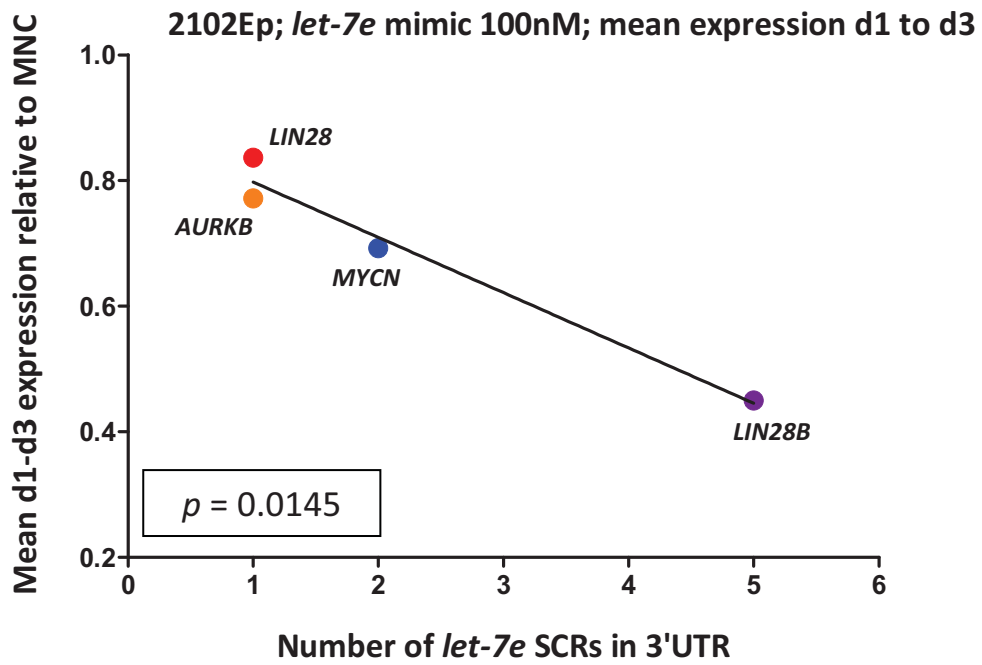

C



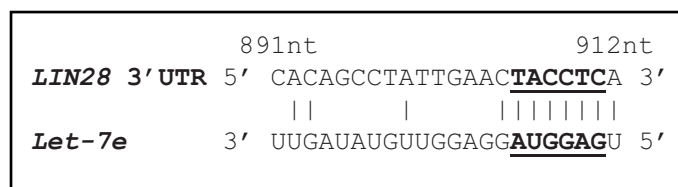

Supplementary Figure-S10



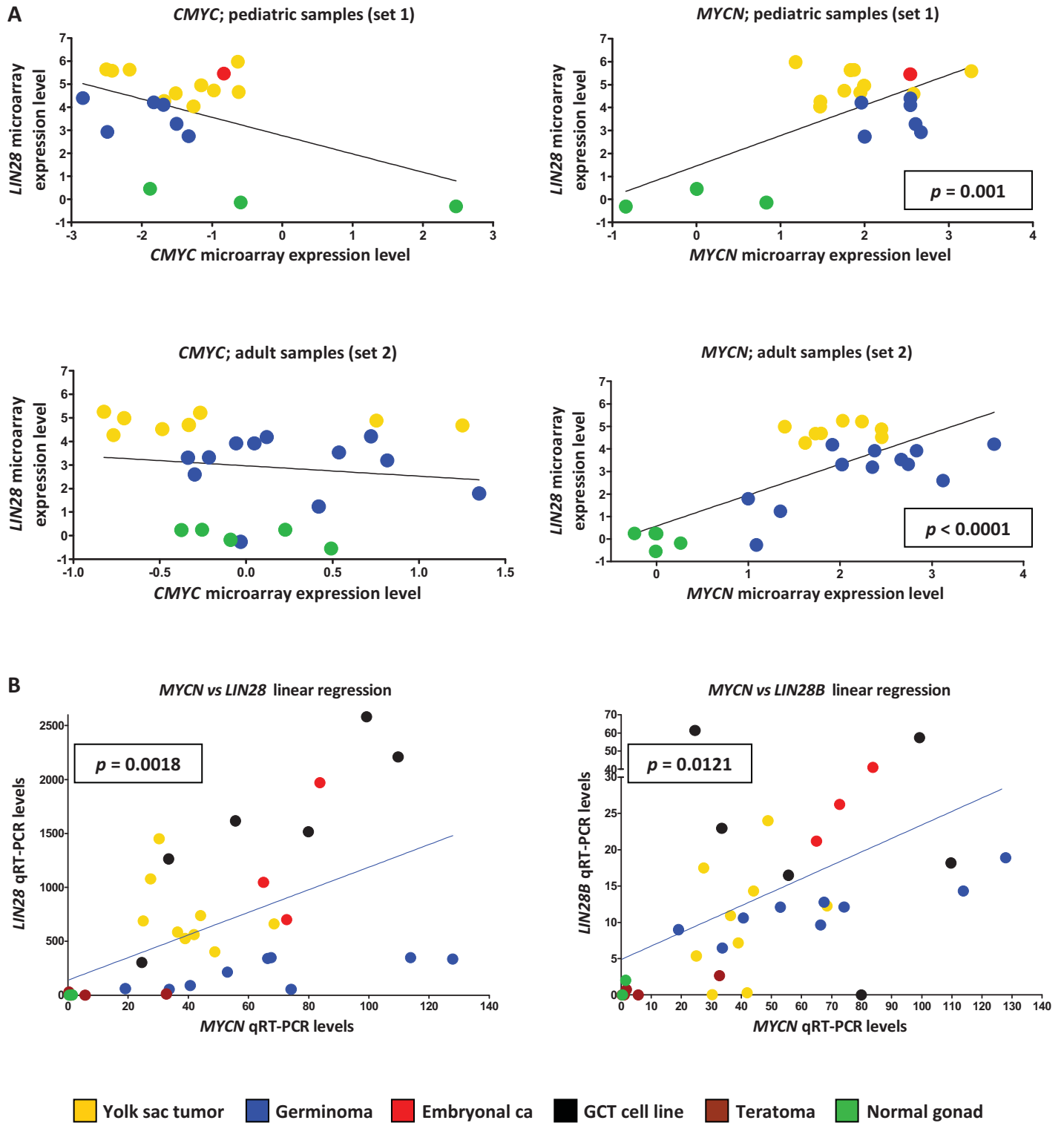

Supplementary Figure-S11



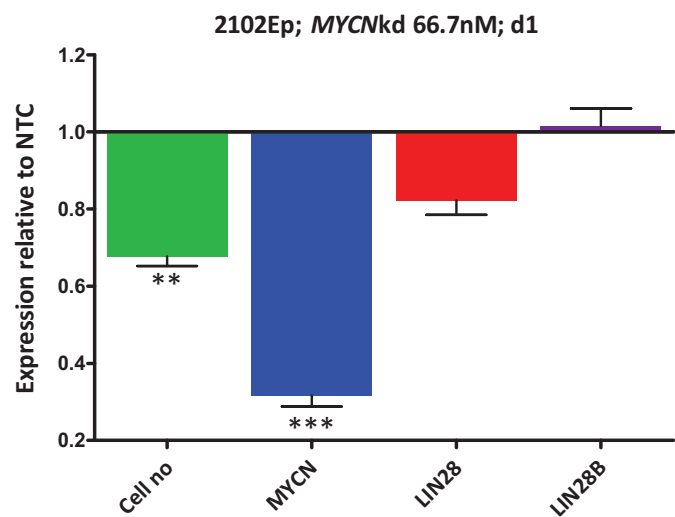

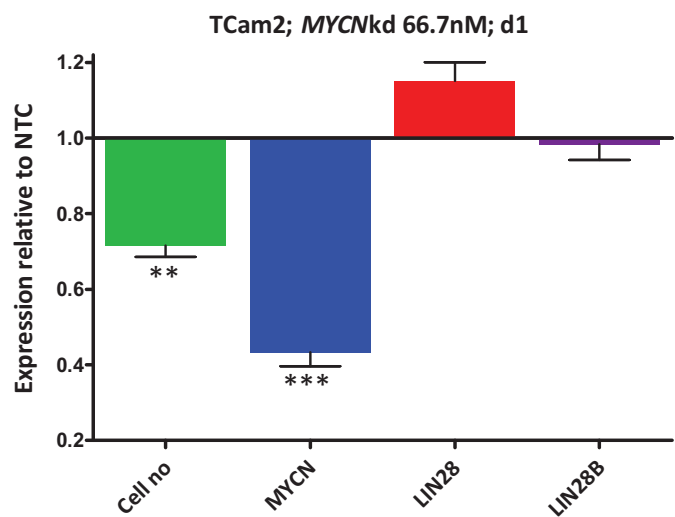

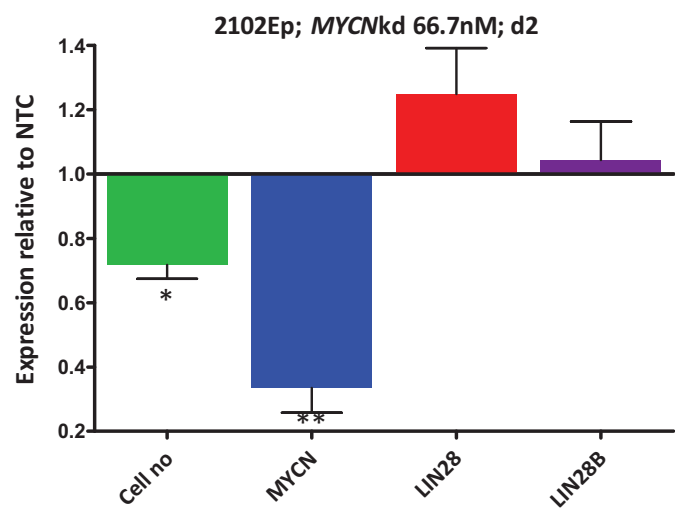

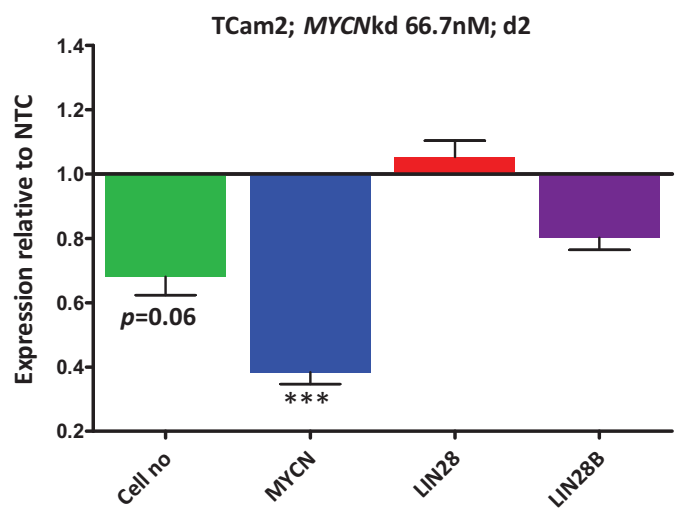

Supplementary Figure-S12

