Center of weight bearing area
(medial joint)



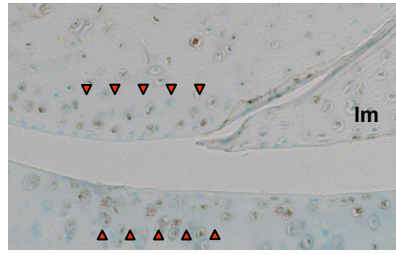

Center of weight bearing area
(lateral joint)



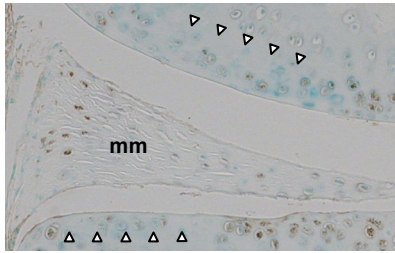

Peripheral weight bearing area



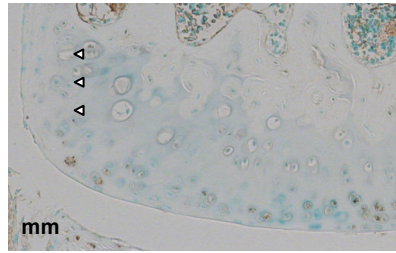

Edge of femoral condyle



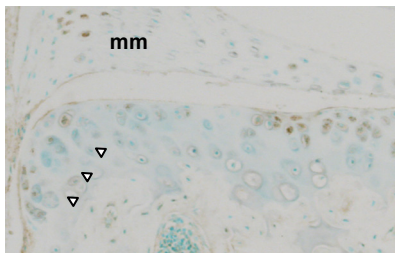

Edge of tibial plateau



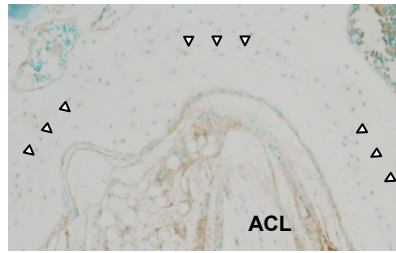

Intercondylar cartilage in femur

Figure S6.