<i>Patient</i>	<i>Age/Sex</i>	<i>Tumor type and site</i>	<i>TNM</i>
HN 19	59/M	Squamous cell carcinoma, right lateral tongue	N/A
HN 20	92/F	Squamous cell carcinoma, floor of mouth	N/A
HN 21	50/M	Squamous cell carcinoma, lateral tongue	N/A
HN 24	59/M	Squamous cell carcinoma, larynx	T2N0M0
HN 26	49/F	Squamous cell carcinoma, lateral surface of tongue	T4N2M0
HN 34	71/M	Squamous cell carcinoma, anterior floor of the mouth	T4N1M0
HN 36	58/M	Squamous cell carcinoma, floor of the mouth	T4N0M0

A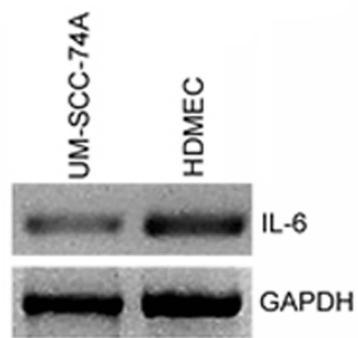 **B**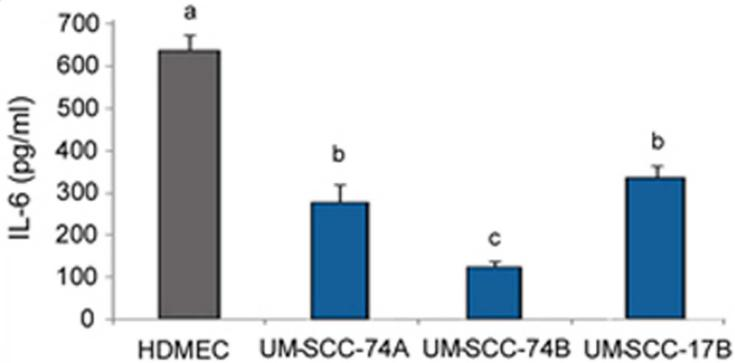 **C**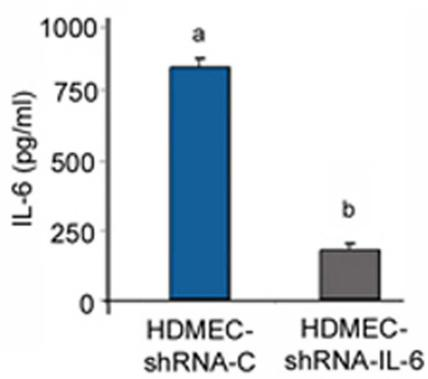 **D**



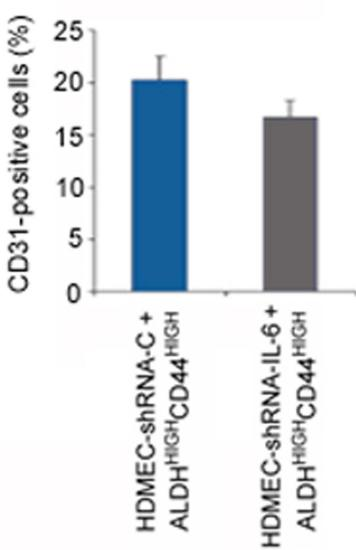

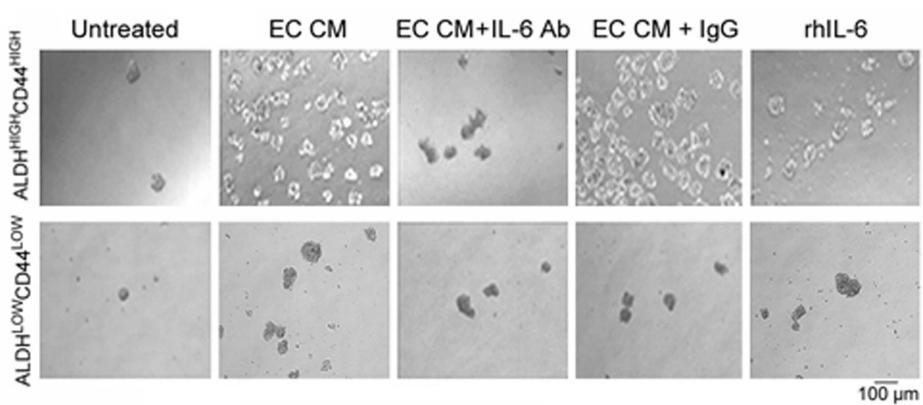

Supplementary Figure S3 - Krishnamurthy et al

